



INTERNATIONAL LABOUR ORGANIZATION

Sectoral Activities Programme

See text links
below.

ILO/WHO/D.2/1997

Guidelines for Conducting Pre-sea and Periodic Medical Fitness Examinations for Seafarers

Part 6

Annex D

Minimum requirements for the medical examination of seafarers

Name (last, first, middle): RAHMAN . MD ASHIK UR

Date of birth (day/month/year): 25 / 12 / 1994 Sex: ☒ male ☐ female

Home address: UTTAR SADAR CHAR, WARD NO: 02,

SHIBPUR, SADHAR CHAR-1630, NARSINGDI

Passport No./Discharge Book No.: A 01102098 / seaman book no: C/0/10222

Type of ship (container, tanker, passenger, fishing):

Trade area (e.g., coastal, tropical, worldwide):

Examinee's personal declaration

(Assistance should be offered by medical staff)

Have you ever had any of the following conditions•

Condition	Yes	No	Condition	Yes	No
1. Eye/vision problem	☐	☒	18. Sleep problems	☐	☒
2. High blood pressure	☐	☒	19. Do you smoke?	☐	☒
3. Heart/vascular disease	☐	☒	20. Operation/surgery	☐	☒
4. Heart surgery	☐	☒	21. Epilepsy/seizures	☐	☒
5. Varicose veins	☐	☒	22. Dizziness/fainting	☐	☒
6. Asthma/bronchitis	☐	☒	Loss of consciousness	☐	☒

04.2023.4726



- | | | | | | |
|------------------------------------|--------------------------|-------------------------------------|------------------------------|--------------------------|-------------------------------------|
| 7. Blood disorder | ☐ | ☒ | 24. Psychiatric problems | ☐ | ☒ |
| 8. Diabetes | ☐ | ☒ | 25. Depression | ☐ | ☒ |
| 9. Thyroid problem | ☐ | ☒ | 26. Attempted suicide | ☐ | ☒ |
| 10. Digestive disorder | ☐ | ☒ | 27. Loss of memory | ☐ | ☒ |
| 11. Kidney problem | ☐ | ☒ | 28. Balance problem | ☐ | ☒ |
| 12. Skin problem | ☐ | ☒ | 29. Severe headaches | ☐ | ☒ |
| 13. Allergies | ☐ | ☒ | 30. Ear/nose/throat problems | ☐ | ☒ |
| 14. Infectious/contagious diseases | ☐ | ☒ | 31. Restricted mobility | ☐ | ☒ |
| 15. Hernia | ☐ | ☒ | 32. Back problems | ☐ | ☒ |
| 16. Genital disorders | ☐ | ☒ | 33. Amputation | ☐ | ☒ |
| 17. Pregnancy | ☐ | ☒ | 34. Fractures/dislocations | ☐ | ☒ |

If any of the above questions were answered "yes", please give details.

Additional questions

- | | Yes | No |
|---|-------------------------------------|-------------------------------------|
| 35. Have you ever been signed off as sick or repatriated from a ship? | ☐ | ☒ |
| 36. Have you ever been hospitalized? | ☐ | ☒ |
| 37. Have you ever been declared unfit for sea duty? | ☐ | ☒ |
| 38. Has your medical certificate ever been restricted or revoked? | ☐ | ☒ |
| 39. Are you aware that you have any medical problems, diseases or illnesses? | ☐ | ☒ |
| 40. Do you feel healthy and fit to perform the duties of your designated position/occupation? | ☒ | ☐ |
| 41. Are you allergic to any medications? | ☐ | ☒ |

Comments:

Fit FOR DUTY ON BOARD SHIP

42. Are you taking any non-prescription or prescription medications?



If yes, please list the medications taken and the purpose(s) and dosage(s).

I hereby certify that the personal declaration above is a true statement to the best of my knowledge.

Signature of examinee: MD. ASHIK-UR-RAHMAN Date (day/month/year): 06 SEP 2023

Witnessed by: (Signature) [Signature] Name: (Typed or printed) DR. MIR. MD. RAIHAN
MBBS (DU), DPM, CCD (Birdem), PGT (Ophth)
BMDC A-55144, MMC-BGD-016
DG Shipp.ng Bangladesh Approved
General Physician
Radical Hospitals Limited.

I hereby authorize the release of all my previous medical records from any health professionals, health institutions and public authorities to Dr. DR. MIR. MD. RAIHAN (the approved medical examiner).

Signature of examinee: MD. ASHIK-UR-RAHMAN Date (day/month/year): 06 SEP 2023

Witnessed by: (Signature) [Signature] Name: (Typed or printed) DR. MIR. MD. RAIHAN
MBBS (DU), DPM, CCD (Birdem), PGT (Ophth)
BMDC A-55144, MMC-BGD-016
DG Shipp.ng Bangladesh Approved
General Physician
Radical Hospitals Limited.

Medical examination

☒ Pre-sea ☐ Periodic ☐ Other

Sight

	Visual acuity						Visual fields	
	Unaided			Aided			Normal	Defective
	Right eye	Left eye	Binocular	Right eye	Left eye	Binocular		
Distant	6/6	6/6	✓				✓	
Near	15	15	✓				✓	

Colour vision: ☐ Not tested ☒ Normal ☐ Doubtful ☐ Defective

Hearing

	Pure tone and audio metry (threshold values in dB)						Speech and whisper test (metres)	
	500 Hz	4,000 Hz	2,000 Hz	3,000 Hz	4,000 Hz	6,000 Hz	Normal	Whisper
Right ear	20	20	20	20			4	4
Left ear	20	20	20	20			4	4



Height: 165 (cm) Weight: 65 (kg)
Pulse rate: 78 (/minute) Rhythm: Regular
Blood pressure: Systolic: 100 (mm Hg) Diastolic: 70 (mm Hg)
Urinalysis: Glucose: Nil Protein: Nil

	Normal	Abnormal		Normal	Abnormal
Head	☒	☐	Varicose veins	☒	☐
Sinuses, nose, throat	☒	☐	Vascular (inc. pedal pulses)	☒	☐
Mouth/teeth	☒	☐	Abdomen and viscera	☒	☐
Ears (general)	☒	☐	Hernia	☒	☐
Tympanic membrane	☒	☐	Anus (not rectal exam.)	☒	☐
Eyes	☒	☐	G-U system	☒	☐
Ophthalmoscopy	☒	☐	Upper and lower extremities	☒	☐
Pupils	☒	☐	Spine (C/S, T/S and L/S)	☒	☐
Eye movement	☒	☐	Neurologic (full brief)	☒	☐
Lungs and chest	☒	☐	Psychiatric	☒	☐
Breast examination	☒	☐	General appearance	☒	☐
Heart	☒	☐			
Skin	☒	☐			

Chest X-ray: ☐ Not performed ☒ Performed on (day/month/year): 06/SEP/2023

Results:

Normal

Other diagnostic test(s) and result(s):

Test Breathurine Result Normal

Medical examiner's comments:

Fit for duty on board ship

Vaccination status recorded:

☒ Yes

☐ No

Assessment of fitness for service at sea

On the basis of the examinee's personal declaration, my clinical examination and the diagnostic test results recorded above, I declare the examinee medically:



☒ Fit for look-out duty

☐ Not fit for look-out duty

Deck service

Engine service

Catering service

Other services

Fit

☐

☒

☐

☐

Unfit

☐

☐

☐

☐

Without restrictions

With restrictions ☐

Describe restrictions (e.g., specific position, type of ship, trade area)

Action taken by medical examiner (e.g., referral):

Place of examination: **RADICAL HOSPITAL LIMITED**
Uttara, Dhaka, Bangladesh

Date of examination (day/month/year): **06 SEP 2023**

Medical certificate's date of expiration (day/month/year): **05 SEP 2025**

Official stamp (also print name of medical examiner if not legible):

DR. MIR. MD. RAIHAN
MBBS (DU), DFM, CCD (Birdem), PGT (Ophth)
BMDC A-55144, MMC-BGD-016
DG Shipping Bangladesh Approved
General Physician
Radical Hospitals Limited.

Signature of medical examiner:

Authorized by: **DR. MIR. MD. RAIHAN** (competent authority)



[ABOUT SECTOR](#) | [SECTORS](#) | [MEETINGS](#) | [PUBLICATIONS](#) | [WHATS NEW](#)



For further information, please contact the Sectoral Activities Department (SECTOR)
at Tel: Fax: or email: sector@ilo.org

Disclaimer | webinfo@ilo.org

This page was created by BR/PL. It was approved by BW/BKN. It was last updated Tues, 17 Jun 1999.





**MEDICAL CERTIFICATE FOR PERSONNEL SERVICE ON BOARD
REPUBLIC OF PANAMA**

SURNAME: RAHMAN		GIVEN NAME (S): MD ASHIK UR	
DATE OF BIRTH: DAY 25 MONTH 12 YEAR 1994		PLACE OF BIRTH CITY NARSINGDI COUNTRY BANGLADESH	SEX MALE ☒ FEMALE ☐
POSITION ON BOARD: MASTER ☐ DECK OFFICER ☐ ENGINEERING OFFICER ☐ RADIO OPERATOR ☐ RATING ☐		MAILING ADDRESS OF APPLICANT: UTTAR SADAR CHAR, WARD NO:02, SHIBPUR, SADHARCHAR-1630, NARSINGDI	

DECLARATION OF THE AUTHORIZED PHYSICIAN

VISION		COLOR TEST TYPE		HEARING	
WITHOUT GLASSES	WITH GLASSES	☐ BOOK		RIGHT EAR	LEFT EAR
6/6	—	☐ LANTERN		MR	MR
6/6	—	YELLOW MR	RED MR		
		GREEN MR	BLUE MR		

Confirmation that identification documents were checked at the point of examination: YES ☐ NO ☐

Hearing meets the standards in STCW Code, Section A-1/9? YES ☐ NO ☐ NOT APPLICABLE ☐

Unaided hearing satisfactory? YES ☐ NO ☐

Visual acuity meets standards in STCW Code, Section A-1/9? YES ☐ NO ☐

Colour vision meets standards in STCW Code, Section A-1/9? YES ☐ NO ☐
(the visual test it is required every six years)

Date of the last colour vision test: (Day/Month/Year) **06 SEP 2023**

Are glasses or contact lenses necessary to meet the required vision standards? YES ☐ NO ☐

Able for watchkeeping? YES ☐ NO ☐

Is applicant taking any non-prescription or prescription medications? YES ☐ NO ☒

Is the seafarer free from any medical condition likely to be aggravated by service at sea or to render the seafarers unfit for such service or to endanger the health of other persons on board? YES ☐ NO ☐

Hereby I declare that I am in knowledge of the contents of the Physical Examination.

MD. ASHIK-UR-RAHMAN

Signature of Applicant

MD ASHIK UR RAHMAN

Name of Applicant

06-09-2023

Date

CIRCLE APPROPRIATE CHOICE: (HE / SHE) IS FOUND TO BE (FIT / NOT FIT) FOR DUTY AS A (MASTER / DECK OFFICER / ENGINEERING OFFICER / RADIO OPERATOR / RATING) (WITHOUT ANY / WITH THE FOLLOWING) RESTRICTIONS:

FIT FOR DUTY ON BOARD SHIP

NAME AND DEGREE OF PHYSICIAN: **DR. MIR MD. RAIHAN MBBS, (DU), DFM REG: A-55144**

ADDRESS: **RADICAL HOSPITAL LIMITED SECTOR-12, UTTARA, DHAKA-1230**

NAME OF PHYSICIAN'S CERTIFYING AUTHORITY: **DG SHIPPING BANGLADESH**

DATE OF ISSUE PHYSICIAN'S CERTIFICATE: **06-MAY-2014**

SIGNATURE OF PHYSICIAN:

STAMP OF PHYSICIAN:

DATE: **06 SEP 2023**

EXPIRY DATE OF CERTIFICATE: **05 SEP 2025**

This certificate is issued by the Panama Maritime Authority in compliance with the requirements of the STCW Convention, 1978, as amended and the Maritime Labour Convention, 2006.

DR. MIR. MD. RAIHAN
MBBS (DU), DFM, CCD (Birdem), PGT (Ophth)
BMDC A-55144, MMC-BGD-016
DG Shipping Bangladesh Approved
General Physician
Radical Hospitals Limited.

Id No : 23090245 **Date** : 06-Sep-2023 **D.Date** : 06-Sep-2023
Patient's Name : MD ASHIK UR RAHMAN **Age** : 28Y 8M 12D **Gender** : Male
Specimen : Blood
Doctor Name : Dr. Mir Md. Raihan MBBS,(DU),CCD(BIRDEM),PGT(Eye),DFM CDC NO;C/O/10222

Haematology Report

(Relevant estimations were carried out by Mythic-One Auto Haematology Analyzer & checked manually)

Parameter Name	Results	Reference Range
Hemoglobin (Hb)	15.5 gm/dl	M:13-18 gm/dl. F:11.5-16.5 gm/dl. Child:10-13 gm/dl. Infant: (One year):8-10 gm/dl. Male:0-10, F:0-20 mm/1st hr.
ESR(Westergreen)	05 mm/1st hr	Adult: 4000 - 11000/cumm. Children: 5,000-15,000/cumm Infant(One Year): 6,000-18,000/cumm
Total WBC Count(TC)	6,200 /cumm	
Differential WBC Count (DC)		
Neutrophils	69 %	Child: 25-66 %, Adult: 40-75 %
Lymphocytes	27 %	Child: 52-62 %, Adult: 20-50 %
Monocytes	02 %	Child: 03-07 %, Adult: 02-10 %
Eosinophils	02 %	Child: 01-03 %, Adult: 01-06 %
Basophils	00 %	Adult: 00-01 %
Total Cir. Eosinophils	124 /cumm	50-450/cumm
Total RBC Count	4.66 m/ul	M: 4.5-6.5, F:3.8-5.8 m/ul
HCT/PCV	41.5 %	M: 40-54%, F:37-47%
MCV	89.1 fL	76 - 94 fL
MCH	33.3 pg	27 - 32 pg
MCHC	37.3 g/dL	29 - 34 g/dL
RDW	12.4 %	11 - 16 %
PDW	14.2 fL	35 - 56 fL
Total Platelete Count (PC)	1,82,000 /cumm	150,000-450,000/cumm
MPV	10.2 fL	7.0 - 11.0 fL
PCT	0.124 %	0.1 - 0.4 %



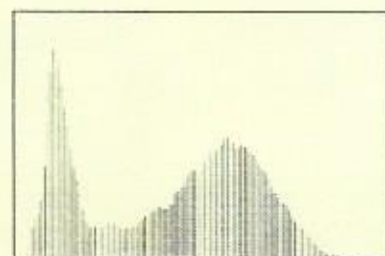

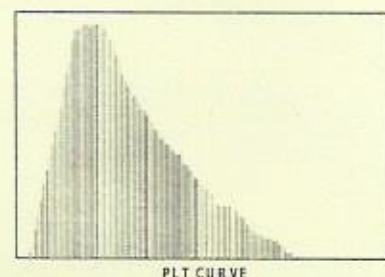

Checked By
Medical Technologist

Dr. Sumaiya Khatun
MBBS,MD(Gold Medalist) (BSMMU)
Associate Professor
Dept. Of Microbiology
East West Medical College & Hospital.

Bill No	DIA23090245	Received Date	06/09/2023
Patient's Name	MD ASHIK UR RAHMAN		
Patient's Age	28Y 8M 12D	Patient's Sex	Male
Ref. by	Dr. Mir Md. Raihan MBBS,(DU),CCD(BIRDEM),PGT(Eye),DFM CDC NO:C/O/10222		
Sample	Blood		

SEROLOGYCAL REPORTTest NameResult

HBsAg (Method : (ICT)	Negative
-----------------------	----------

RADICAL
HOSPITAL
LIMITED

Checked By

Medical Technologist
Radical Hospitals Ltd.

Dr. Sumaiya Khatun
MBBS, MD (Microbiology)
Associate Professor
Dept. of Microbiology
East West Medical College and Hospital

Bill No	DIA23090245	Received Date	06/09/2023
Patient's Name	MD ASHIK UR RAHMAN		
Patient's Age	28Y 8M 12D	Patient's Sex	Male
Ref. by	Dr. Mir Md. Raihan MBBS,(DU),CCD(BIRDEM),PGT(Eye),DFM CDC NO:C/O/10222		
Sample	URINE		

DRUG ABUSE TEST

METHOD: Immunochromatographic Assay (Rapid one Step Test)

Test Name	Result
-----------	--------

Drug Level of Urine

Cocaine	Negative
Morphine	Negative
Marijuana	Negative
Barbiturates	Negative
Amphetamines	Negative
Phencyclidine	Negative
Alcohol	Negative
Benzodiazepines	Negative
Methadone	Negative
Propoxyphene	Negative

Checked By


  Medical Technologist
 Radical Hospitals Ltd.


  Dr. Sumaiya Khatun
 MBBS, MD (Microbiology)
 Associate Professor
 Dept. of Microbiology
 East West Medical College and Hospital

Bill No	DIA23090245	Received Date	06/09/2023
Patient's Name	MD ASHIK UR RAHMAN		
Patient's Age	28Y 8M 12D	Patient's Sex	Male
Ref. by	Dr. Mir Md Raihan MBBS, (DU), CCD (BIRDEM), PGT (Eye), DFM	CDC NO:	C/O/10222
Sample	URINE		

URINE ROUTINE EXAMINATION**PHYSICAL EXAMINATION MICROSCOPIC EXAMINATION**

Quantity	Sufficient	CELLS / HPF	
Color	Straw	R B C	Nil
Appearance	Clear	Pus Cells	2-3/HPF
Sediment	Nil	Epithelial	1-2/HPF

CHEMICAL EXAMINATION CASTS / LPF

Reaction	Acidic	R B C	Nil
Albumin	NIL	W B C	Nil
Sugar	NIL	Epithelial	Nil
Ex. Phosphate	Nil	Granular	Nil
		Hyaline	Nil

ON REQUEST CRYSTALS & OTHERS

Bile Salt	Not Done	Urates	Nil
Bile Pigment	Not Done	Uric Acid	Nil
Ketones	Not Done	Calcium oxalate	Nil
Urobilinogen	Not Done	Amor. Phos	Nil
B.J. Protein	Not Done	Hippurate crystal	NIL

Checked By


  Medical Technologist
 Radical Hospitals Ltd.


  Dr. Sunjaya Khatun
 MBBS, MD (Microbiology)
 Associate Professor
 Dept. of Microbiology
 East West Medical College and Hospital

DEPARTMENT OF RADIOLOGY & IMAGING

ID. No. : 23090245 Receive: Print: 06/09/2023
 Patient's Name : **MD ASHIK UR RAHMAN**
 Age : 28 YRS Sex : M
 Refd. by : Dr. Mir Md. Raihan MBBS,(DU),CCD(BIRDEM),PGT(Eye),DFM

ELECTROCARDIOGRAM (E.C.G) REPORT

Rate : 67 b/min

Rhythm : Regular

P-Wave : Normal

P-R Interval : Normal

QRS Complex : Normal

ST. Segment : Is electric

T. Wave : Normal

Impression : Findings are within normal limit.



Dr. Debashish Paul

MBBS, MD (Cardiology)

Associate Professor

Department of Cardiology

Sylhet Women's Medical College Hospital

ID: 178
05-09-2023 12:44:04
Mr. P. M. K. C. T. K. K. K.
Male 28 Years

HR : 67 bpm
P : 118 ms
PR : 152 ms
QRS : 94 ms
QT/QTc : 394/416 ms
P/QRS/T : 29/53/25 °
RV5/SV1 : 1.19/1.0681 mV

Diagnosis Information:
Sinus rhythm
Normal ECG

Report Confirmed by:



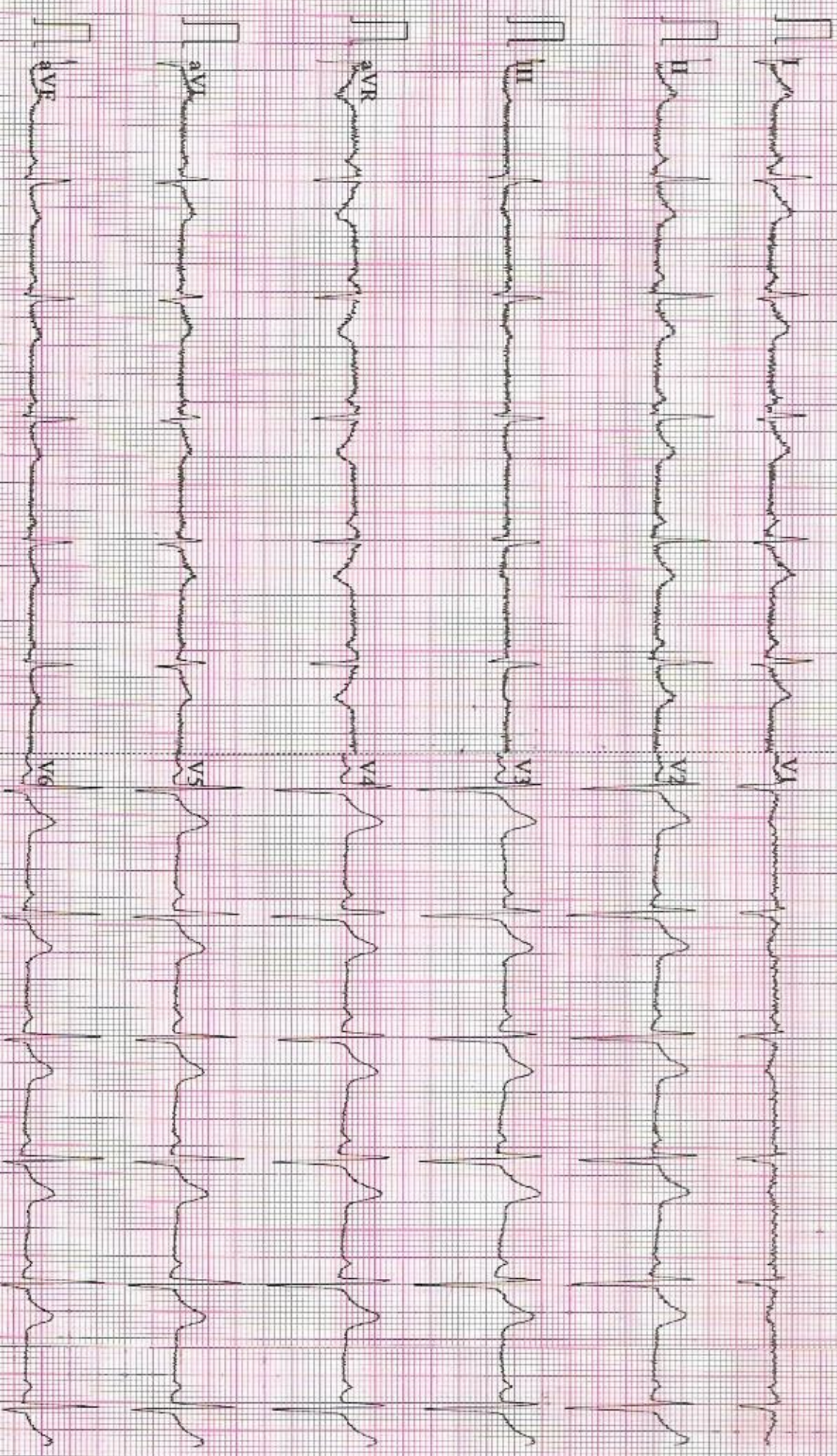

DEPARTMENT OF RADIOLOGY & IMAGING

ID. No.	: 23090245	Receive: 06/09/2023	Print: 06/09/2023
Patient's Name	: MD ASHIK UR RAHMAN		
Age	: 28 Yrs	Sex	: M
Refd. by	: Dr. Mir Md. Raihan MBBS,(DU),CCD(BIRDEM),PGT(Eye),DFM		

X-RAY OF CHEST (DIGITAL)

Diaphragm : Both hemidiaphragm are normal in position.
C-P angles are clear.

Heart : Normal in T.D.

Lung : Lung fields are clear.

Bony thorax : Reveals no abnormality.

Comments : Normal chest skiagram.



Prof. Dr. Md. Mojibor Rahman
 MBBS. DMRD (Radiology & Imaging)
 Head of the Department (Radiology & Imaging)
 Sylhet Women's Medical College Hospital