

Date: 26.10.2023

TO WHOM IT MAY CONCERN

THIS IS TO CERTIFY THAT HE **MR. AHAMMED HOSSEN RAYHAN**, CAME FOR MEDICAL CHECK-UP. ON PHYSICAL EXAMINATION AND SOME RELEVANT INVESTIGATIONS HE IS PHYSICALLY AND MENTALLY FIT TO CONTINUE HIS ACADEMIC LIFE.

THIS IS FOR YOUR KIND INFORMATION AND TAKE NECESSARY ACTION PLEASE.



Dr. Mir Md. Raihan

MBBS, (DU) DFM, CCD (Birdem), PGT (Ophth)

Reg- A55144 BGD-016 (MMC)

DG Shipping Bangladesh Approved

Malaysian Medical Council Approved

General Physician

Radical Hospitals Limited

Id No : 0972 **Date** : 26-Oct-2023 **D.Date** : 26-Oct-2023
Patient's Name : AHAMMED HOSSEN RAYHAN **Age** : 17Y 1M 17D **Gender** : Male
Specimen : Blood
Doctor Name : Dr. Mir Md. Raihan MBBS,(DU),CCD(BIRDEM),PGT(Eye),DFM-

Haematology Report

(Relevant estimations were carried out by Mythic-One Auto Haematology Analyzer & checked manually)

Parameter Name	Results	Reference Range
Hemoglobin (Hb)	15.2 gm/dl	M:13-18 gm/dl. F:11.5-16.5 gm/dl. Child:10-13 gm/dl.
ESR(Westergreen)	05 mm/1st hr	Infant: (One year):8-10 gm/dl. Male:0-10, F:0-20 mm/1st hr.
Total WBC Count(TC)	6,800 /cumm	Adult: 4000 - 11000/cumm. Children: 5,000-15,000/cumm Infant(One Year): 6,000-18,000/cumm
Differential WBC Count (DC)		
Neutrophils	63 %	Child: 25-66 %, Adult: 40-75 %
Lymphocytes	32 %	Child: 52-62 %, Adult: 20-50 %
Monocytes	03 %	Child: 03-07 %, Adult: 02-10 %
Eosinophils	02 %	Child: 01-03 %, Adult: 01-06 %
Basophils	00 %	Adult: 00-01 %
Total Cir. Eosinophils	136 /cumm	50-450/cumm
Total RBC Count	5.01 m/ul	M: 4.5-6.5, F:3.8-5.8 m/ul
HCT/PCV	40.8 %	M: 40-54%, F:37-47%
MCV	81.4 fL	76 - 94 fL
MCH	30.3 pg	27 - 32 pg
MCHC	37.3 g/dL	29 - 34 g/dL
RDW	12.0 %	11 - 16 %
PDW	14.6 fL	35 - 56 fL
Total Platelete Count (PC)	2,23,000 /cumm	150,000-450,000/cumm
MPV	8.8 fL	7.0 - 11.0 fL
PCT	0.196 %	0.1 - 0.5 %
Bleeding Time(BT)	%	10 - 18 %
Cloting Time(CT)	%	0.1- 0.2 %



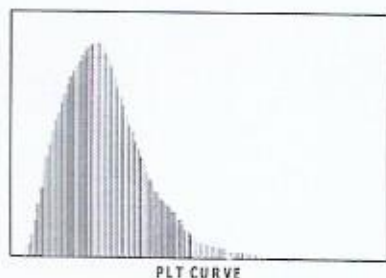

Checked By 

Medical Technologist


Dr. Sumaiya Khatun
MBBS,MD(Gold Medalist) (BSMMU)
Associate Professor
Dept. Of Microbiology
East West Medical College & Hospital.

Bill No	DIA23100972	Received Date	26/10/2023
Patient's Name	AHAMMED HOSSEN RAYHAN		
Patient's Age	17Y 1M 17D	Patient's Sex	Male
Ref. by	Dr. Mir Md. Raihan MBBS,(DU),CCD(BIRDEM),PGT(Eye),DFM CDC NO: C/O/		
Sample	BLOOD		

BIOCHEMISTRY REPORT

Test Name	Result	Reference Range
Random Blood Sugar (RBS)	5.4 mmol/l	4.2 – 6.4 mmol/l
Serum Bilirubin (Total)	0.60 mg/dl	0.2 - 1.1 mg/dl
Serum ALT (SGPT)	25 U/L	Up to 40 U/L
Serum AST (SGOT)	21.0U/L	Up to 37 U/L
Serum Alkaline Phosphatase	153 U/L	98 - 279 U/L

REMARKS (IF ANY)

IN VIEW OF THE LIVER FUNCTION TEST RESULT, HIS BLOOD IS FREE FROM TOXIC EFFECT OF CHEMICALS.

Checked By

Medical Technologist.
Radical Hospitals Ltd.


Dr. Sumaiya Khatun
MBBS, MD (Microbiology)
Associate Professor
Dept. of Microbiology
East West Medical College and Hospital.

Bill No	DIA23100972	Received Date	26/10/2023
Patient's Name	AHAMMED HOSSEN RAYHAN		
Patient's Age	17Y 1M 17D	Patient's Sex	Male
Ref. by	Dr. Mir Md. Raihan MBBS, (DU), CCD(BIRDEM), PGT(Eye), DFM		
Sample	BLOOD	CDC NO: C/O/	

SEROLOGICAL REPORT

Test Name

Result

HBsAg (Method : (ICT)	Negative
-----------------------	----------

RADICAL
HOSPITAL
LIMITED

Checked By

Medical Technologist

Dr. Sumaiya Khatun
MBBS, MD (Microbiology)
Associate Professor
Dept. of Microbiology

Bill No	DIA23100972	Received Date	26/10/2023
Patient's Name	AHAMMED HOSSEN RAYHAN		
Patient's Age	17Y 1M 17D	Patient's Sex	Male
Ref. by	Dr. Mir Md. Raihan MBBS, (DU), CCD(BIRDEM), PGT(Eye), DFM CDC NO: C/O/		
Sample	URINE		

URINE ROUTINE EXAMINATION

PHYSICAL EXAMINATION MICROSCOPIC EXAMINATION

Quantity	Sufficient	CELLS / HPF	
Color	Straw	RBC	Nil
Appearance	Clear	Pus Cells	0-1/HPF
Sediment	Nil	Epithelial	0-1/HPF

CHEMICAL EXAMINATION CASTS / LPF

Reaction	Acidic	RBC	Nil
Albumin	NIL	WBC	Nil
Sugar	NIL	Epithelial	Nil
Ex.Phosphate	Nil	Granular	Nil
		Hyaline	Nil

ON REQUEST CRYSTALS & OTHERS

Bile Salt	Not Done	Urates	Nil
Bile Pigment	Not Done	Uric Acid	Nil
Ketones	Not Done	Calcium oxalate	Nil
Urobilinogen	Not Done	Amor. Phos	Nil
B.J. Protein	Not Done	Hippurate crystal	NIL

Checked By

Medical Technologist.
Radical Hospitals Ltd.



Dr. Sumaiya Khatun
MBBS, MD (Microbiology)
Associate Professor
Dept. of Microbiology
East West Medical College and Hospital.

Bill No	DIA23100972	Received Date	26/10/2023
Patient's Name	AHAMMED HOSSEN RAYHAN		
Patient's Age	17Y 1M 17D	Patient's Sex	Male
Ref. by	Dr. Mir Md. Raihan MBBS,(DU),CCD(BIRDEM),PGT(Eye),DFM CDC NO: C/O/		
Sample	URINE		

DRUG ABUSE TEST

METHOD: Immunochromatographic Assay (Rapid one Step Test)

Test Name	Result
-----------	--------

Drug Level of Urine

Cocaine	Negative
Morphine	Negative
Marijuana	Negative
Barbiturates	Negative
Amphetamines	Negative
Phencyclidine	Negative
Alcohol	Negative
Benzodiazepines	Negative
Methadone	Negative
Propoxyphene	Negative

Checked By

Medical Technologist,
Radical Hospitals Ltd.


Dr. Sumaiya Khatun
MBBS, MD (Microbiology)
Associate Professor
Dept. of Microbiology
East West Medical College and Hospital.

Date: 26/10/2023

EYE EXAMINATION REPORT

NAME:	AHAMMED HOSSEN RAYHAN
AGE:	17 YRS

VISUAL ACUTY: RIGHT LEFT

UNAIDED 6/6 6/6

AIDED

COLOUR VISION: NORMAL / ~~BLIND~~

OPINION : ~~UNFIT~~ / FIT FOR EMPLOYMENT ON BOARD



Dr. Mir Md. Raihan
MBBS, PGT (Ophthalmology)
Assistant Registrar (EX)
East west Medical College & Hospital

DEPARTMENT OF RADIOLOGY & IMAGING

ID. No. : 23100972 Receive: 26/10/2023 Print: 26/10/2023
Patient's Name : AHAMMED HOSSEN RAYHAN
Age : 17 Yrs Sex : M
Refd. by : Dr. Mir Md. Raihan MBBS,(DU),CCD(BIRDEM),PGT(Eye),DFM

X-RAY OF CHEST (DIGITAL)

Diaphragm : Both hemidiaphragm are normal in position.
C-P angles are clear.

Heart : Normal in T.D.

Lung : Lung fields are clear.

Bony thorax : Reveals no abnormality.

Comments : Normal chest skiagram.

Prof. Dr. Md. Mojibor Rahman
MBBS, DMRD (Radiology & Imaging)
Head of the Department (Radiology & Imaging)
Sylhet Women's Medical College Hospital

Shen Ronghua

26-10-2023 11:23:59

HR : 78 bpm
P : 86 ms
PR : 116 ms
QRS : 102 ms
QT/QTc : 350/399 ms
P/QRS/T : 16/71/33 °
RV5/SV1 : 1.488/0.866 mV

Diagnosis Information:
Sinus rhythm
Normal ECG

Report Confirmed by:



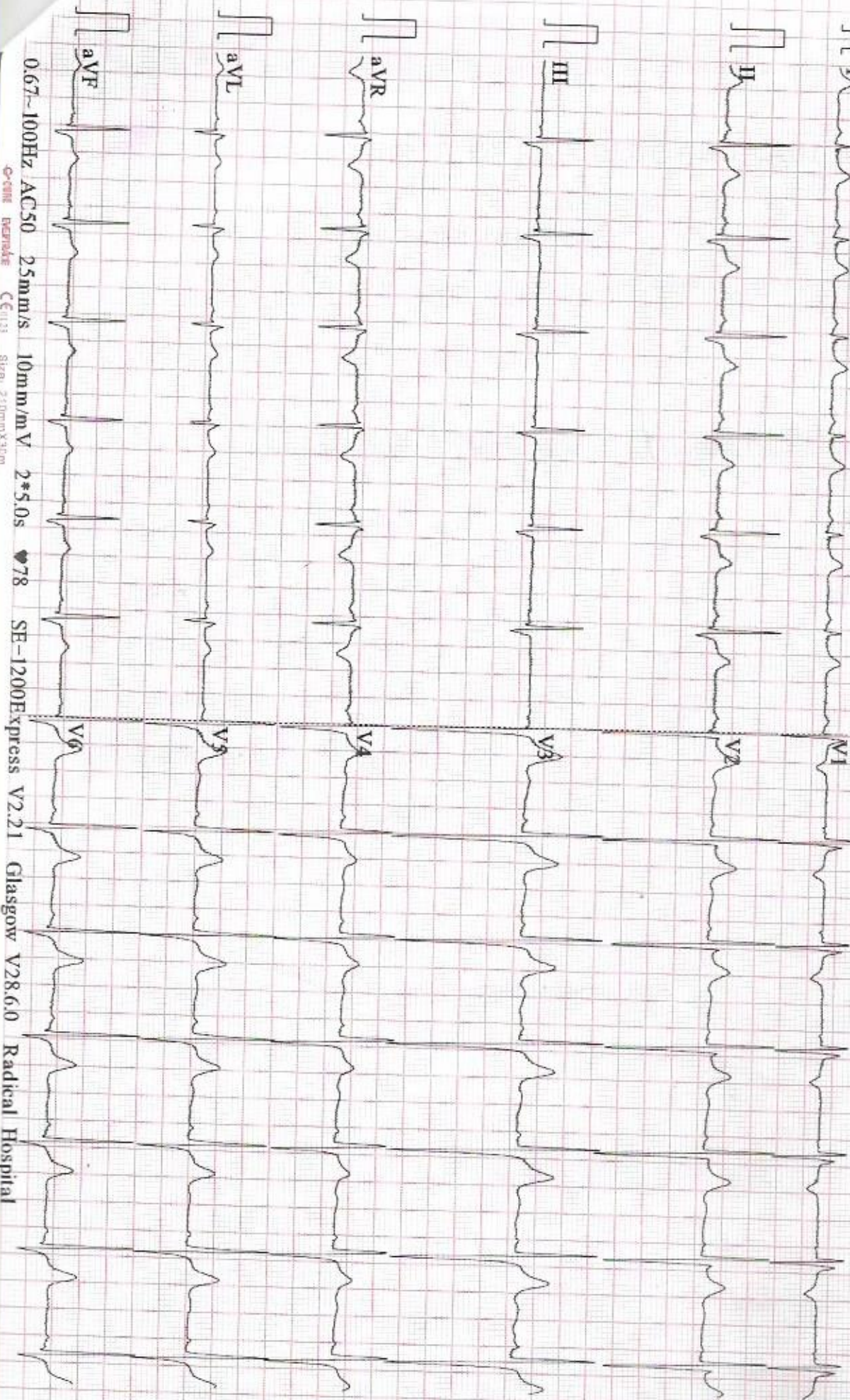

DEPARTMENT OF RADIOLOGY & IMAGING

ID. No. : 23100972 Receive: Print: 26/10/2023
 Patient's Name : **AHAMMED HOSSEN RAYHAN**
 Age : 17 YRS Sex : M
 Refd. by : Dr. Mir Md. Raihan MBBS,(DU),CCD(BIRDEM),PGT(Eye),DFM

ELECTROCARDIOGRAM (E.C.G) REPORT

Rate : 78 b/min

Rhythm : Regular

P-Wave : Normal

P-R Interval : Normal

QRS Complex : Normal

ST. Segment : Is electric

T. Wave : Normal

Impression : Findings are within normal limit.



Dr. Debashish Paul
 MBBS, MD (Cardiology)
 Associate Professor
 Department of Cardiology
 Sylhet Women's Medical College Hospital

AUDIOLOGICAL REPORT

Patient Name : AHAMMED HOSSEN RAYHAN

26/10/2023

Age : 17 YRS

Address : RHL, UTTARA

Referred By : Dr. Mir Md. Raihan, MBBS,(DU), DFM



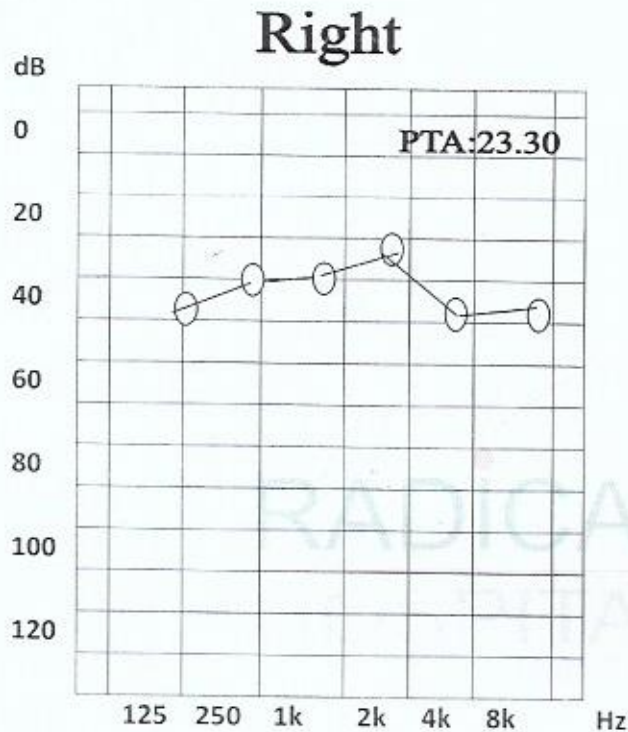

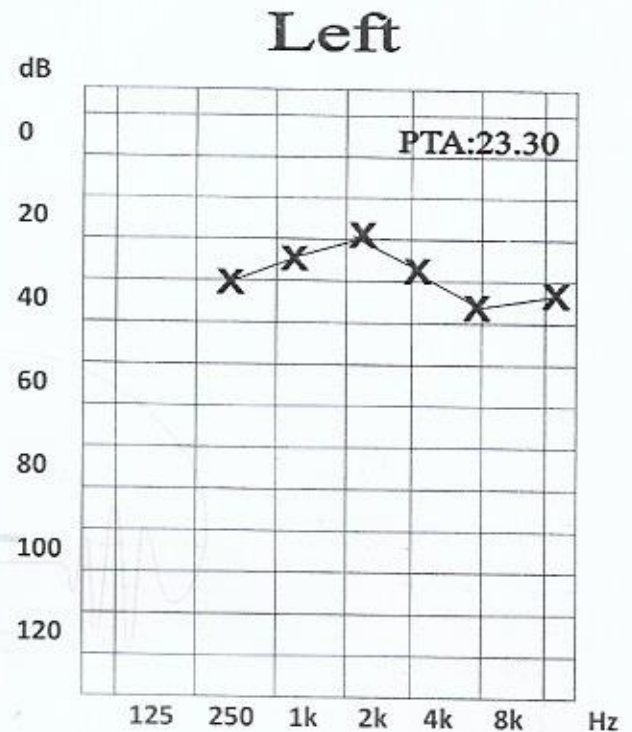

0-25= Normal Hearing.
26-40= Mild Hearing Loss.
41-55= Moderate Hearing Loss.
56-70= Moderately Severe Hearing Loss.
71-90= Severe Hearing Loss.
91-120= Profound Hearing Loss.

	Right Ear	Left Ear
Air Unmasking OX		
Bone Unmasking		
Air Masking OX		
Bone Masking ΔΔ		

Remark's:-

Right Ear: Normal Hearing.

Left Ear: Normal Hearing.