

REPORT OF MEDICAL EXAMINATION OF SEAFARER BY AN APPROVED MEDICAL EXAMINER.

As per Merchant Shipping (Medical Examination) Rules 2000 and ISM / STCW code 1/9 and ILO convention 147 (MLC 2006)

DR. MIR MD. RAIHAN MBBS,(DU), DFM

RADICAL HOSPITAL LIMITED,

35 SHAH MAKDUM AVENUE, UTTARA, DHAKA-1230.

TEL: +88027920116, +88 01955567000. EMAIL: radical_hospitals@yahoo.com

Name: SYED OBTADUL BARI Sex: M Serial No: _____
 Date of Birth: 01/07/1963 PP/CDC: C10/01177 Rank: MASTER
 Vessel: MT. SRI WASHI-II Type: TANKER Route: _____
 Home Address: HO-06, Apt-8/A, Road-10, Sector-06, Uttara Dhaka-1230.
 Company Name: BSM SINGAPORE

Medical History

Please answer the following to the best of your knowledge.

Is there any past / present history of any of the following	Candidate Declaration		Examiner Record			Candidate Declaration		Examiner Record	
	Yes	No	Yes	No		Yes	No	Yes	No
Severe one-sided headaches (Migraine)		☒		☒	Hernia / Hydrocoele / Appendicitis		☒		☒
Head Injury / Concussion / Loss of Memory		☒		☒	High / Low blood pressure / Heart disease		☒		☒
Fits / Epilepsy / Dizziness / Fainting		☒		☒	Asthma / Bronchitis / Tuberculosis		☒		☒
Eye / Vision Problems (Glasses, etc)		☒		☒	Allergy / Skin disease		☒		☒
Hearing Impairment		☒		☒	Infection / Contagious Disease		☒		☒
Ear / Nose / Throat problems		☒		☒	Addiction to alcohol / drugs / tobacco		☒		☒
Stomach / Bowel disorders		☒		☒	Fracture / Dislocation / Injury / Amputation		☒		☒
Gall stones / Kidney disorders		☒		☒	Major / Minor Operation		☒		☒
Jaundice / Liver Disease		☒		☒	Diabetes		☒		☒
Piles / Varicose veins		☒		☒	Nervous / Mental disease / Sleep disorder		☒		☒
Blood Disorder		☒		☒	Malignant disease (Cancer)		☒		☒
Female Disorder		☒		☒	Signed off on medical grounds / Declared Unfit		☒		☒
Notes									

Medical Examination

Height	Weight in Kgs	Chest Insp-Exp	Blood Pressure in mm of Hg	Pulse-Beats / min	Resp.Rate / min	General Condition							
162cm	72kg	43-41 cms	130/85 mmHg	78 b/min	19 b/min	Good							
Distant Vision	Uncorrected	Corrected	Field of Vision	Audiometry	Hz	500	1000	2000	3000	4000	5000	6000	8000
Right Eye		6/6	Normal	Right Ear	dB	20	20	20					
Left Eye		6/6	Abnormal	Left Ear	dB	20	20	20					
Colour Vision	Ishihara	Normal	Abnormal	Hearing	Right Ear				Left ear				
	Other	Normal	Abnormal										

Systemic Examination

	Normal	Abnormal	Notes		Normal	Abnormal
Head & Neck	☒		FIT FOR SEA SERVICE AS MASTER AS PER MLC 2006 Enhanced GARD Medicals done	Respiratory system	☒	
Eyes	☒			Cardiovascular system	☒	
Ears / Nose / Throat	☒			Per Abdomen	☒	
Teeth / Oral Cavity	☒			Genito-urinary system	☒	
Musculo-Skeletal system	☒			Others	☒	
Nervous system	☒			Hernia / Hydrocoele	☒	
Reflexes	☒			Varicose Veins	☒	
Skin	☒			Fissure/Fistula/Piles	☒	

Investigations

Blood	Result	Normal	Urine
Hemoglobin	13.0 gm%	14-16 gm %	Colour
Total WBC count	6.500 cu.mm	4000-11000 / cu.mm	Specific Gravity
Neu %	25 %	Eos 02 %	pH
% Lymph	02 %	Ba 00 %	Albumin
Malarial parasite	NOT FOUND	Mo 02 %	Sugar
ESR	08 mm / 1st hour	1 - 15 mm / hr	Bile pigment
SGPT	29 U/L	9--43 U / L	Bile salts
S.Cholesterol	N/E mg/dl	145--260 mg / dl	Occult blood
S.Triglycerides	N/E mg/dl	upto 200 mg /dl	RBC cells
Blood Sugar	RBS N/ PPBS -	upto 125 mg %	Leucocytes
HbsAg	NEGATIVE		Others
HIV I & II	NEGATIVE		
VDRL	NEGATIVE		
Others	NOT REVEAL		
Blood Group		GGTP U/L	Spirometry:

ECG: Normal TMT: N/D

X-Ray Chest: Normal

Spirometry: N/D

Drugs of Abuse: Negative

USG: Normal

Result of Medical Examination

On the basis of the examinee's history, clinical examination and diagnostic tests, I, Dr. MIR MD Raihan, hereby declare the examinee medically FIT Unfit Temporarily unfit Permanently unfit Should be re-examined in _____ days / weeks / months.

Remarks / Recommendations

I, Doctor's Name: DR. MIR MD. RAIHAN certify that all information required under Annexure E & F of M.S. (Medical Examination) Rules 2000 is incorporated in this Certificate

This certificate is valid till: 12 MAY 2024

Candidate's Signature

Doctor's signature:

Date: 13 MAY 2023

DR. MIR MD. RAIHAN
 MBBS (DU), DFM, CCD (Birdem), PGT (Ophth)
 BMDC A-55144, MMC-BGD-016
 DG Shipp.ng Bangladesh Approved
 General Physician
 Radical Hospitals Limited

104.2023.3958



MARITIME AND PORT AUTHORITY OF SINGAPORE

ANNEX C

SEAFARER'S MEDICAL CERTIFICATE

This certificate is issued by the undersigned recognized medical practitioner to the named seafarer on behalf of the Maritime and Port Authority of Singapore and meets both the requirements of the International Convention on Standards of Trainings, Certification and Watchkeeping for Seafarers, 1978, as amended (STCW Convention) and the Maritime Labour Convention, 2006.

Seafarer's Name : (Last, first, middle) BARI, SYED OBAYDUL		Gender: ☒ Male / ☐ Female
Date of Birth: (Day/month/year) 01-07-1963	Nationality: BANGLADESHI	Place of Birth: JASHORE

Declaration of the recognized medical practitioner:

		Yes	No
1	Identification documents were checked at the point of examination?	☒	☐
2	Hearing meets the standards in STCW Code Section A-I/9?	☒	☐
3	Unaided hearing satisfactory?	☒	☐
4	Visual acuity meets the standards in STCW Code Section A-I/9?	☒	☐
5	Colour vision meets the standards in STCW Code Section A-I/9?	☒	☐
	Date of last colour vision test:	13 MAY 2023	
6	Fit for look-out duty?	☒	☐
7	Is the seafarer free from any medical condition likely to be aggravated by service at sea or to render the seafarer unfit for such service or endanger the life of person onboard?	☒	☐
8	No limitations or restrictions on fitness?	☒	☐
	If "no" specify limitations or restrictions		
9	Date of examination: (day/month/year)	13 MAY 2023	
10	Expiry of certificate: (day/month/year) ** Maximum two years from date of examination unless the seafarer is under the age of 18	12 MAY 2024	

13 MAY 2023

DR. MIR. MD. RAIHAN
MBBS (DU), DFM, CCD (Birdem), PGT (Ophth)
BMDC A-55144, MMC-BGD-016
DG Shipp.ng Bangladesh Approved
General Physician
Radical Hospitals Limited.

Date

Signature of Authorised
Medical PractitionerMedical Practitioner's Official stamp
(name, licence number, address etc)

I have been informed of the content of the certificate and of the right to a review.

Signature of Seafarer

* Delete as appropriate

04.2023.3958



**MARITIME AND PORT AUTHORITY OF SINGAPORE
SHIPPING DIVISION**
RECORD OF MEDICAL EXAMINATIONS OF SEAFARER
MPA
SINGAPORE

Part A – to be completed by the Seafarer who is responsible for answering each question accurately.

Seafarer's Name : (Last, first, middle) BARI, SYED OBAIDUL		Gender: Male/Female*
Date of Birth: day/month/year 01-07-1963		Place of Birth: JASHORE Nationality: BANGLADESHI
*Type of ID documents: NRIC No. for Singaporeans and PRs (e.g. SXXXX567A) / Passport No. for Foreigners:	Dept: ☒ Deck / ☒ Engine / ☒ Catering / ☒ others Rank: MASTER	Type of ship: TANKER
Home Address: HOUSE-06, APT-8/A ROAD-10, SECTOR-06, UTTALA DHAKA - 1230	Routine and emergency duties:	Trading area: e.g. coastal / worldwide ☒

*For identity verification purpose

Seafarer's Declarations (please tick)

Have you ever had any of the following conditions?

	Yes	No		Yes	No
1. Eye/vision problem		☒	18. Sleep problem		☒
2. High blood pressure		☒	19. Do you smoke, use alcohol or drugs?		☒
3. Heart/vascular disease		☒	20. Operation/surgery		☒
4. Heart Surgery		☒	21. Epilepsy/seizures		☒
5. Varicose veins/piles		☒	22. Dizziness/fainting		☒
6. Asthma/bronchitis		☒	23. Loss of consciousness		☒
7. Blood disorder		☒	24. Psychiatric problems		☒
8. Diabetes		☒	25. Depression		☒
9. Thyroid problem		☒	26. Attempted suicide		☒
10. Digestive disorder		☒	27. Loss of memory		☒
11. Kidney problem		☒	28. Balance problem		☒
12. Skin Problem		☒	29. Severe headaches		☒
13. Allergies		☒	30. Ear/hearing, tinnitus/nose/throat problem		☒
14. Infectious / contagious diseases		☒	31. Restricted mobility		☒
15. Hernia		☒	32. Back or joint problem		☒
16. Genital disorder		☒	33. Amputation		☒
17. Pregnancy	☒	☒	34. Fracture/dislocations		☒

If you answer "yes" to any of the above questions, please provide details:



Additional questions	Yes	No
35. Have you ever been signed off as sick or repatriated from a ship?		☒
36. Have you ever been hospitalized?		☒
37. Have you ever been declared unfit for sea duty?		☒
38. Has your medical certificate even been restricted or revoked?		☒
39. Are you aware that you have any medical problems, diseases or illnesses?		☒
40. Do you feel healthy and fit to perform the duties of your designated position/occupation?	☒	
41. Are you allergic to any medication?		☒
42. Are you using any non-prescription or prescription medication?		☒

If you answer "yes", please list the medications taken, the purpose(s) and the dosage:

I hereby declare that the personal declaration above is a true statement to the best of my knowledge.

13 MAY 2023

Date


Signature of Seafarer

DR. MIR. MD. RAIHAN
MBBS (DU), DFM, CCD (Birdem), PGT (Ophth)
BMDC A-55144, MMC-BGD-016
DG Shipping Bangladesh Approved
General Physician
Radical Hospitals Limited
Name and Signature of Witness

I hereby authorize the release of all my previous medical records (including my last Seafarer Medical Certificate) from any health professional, health institutions and public authorities to Dr. DR. MIR. MD. RAIHAN.

13 MAY 2023

Date


Signature of Seafarer


DR. MIR. MD. RAIHAN
MBBS (DU), DFM, CCD (Birdem), PGT (Ophth)
BMDC A-55144, MMC-BGD-016
DG Shipping Bangladesh Approved
General Physician
Radical Hospitals Limited
Name and Signature of Witness



Part B – Result of medical examinations

Eyesight

Use of glasses or contact lenses

☐ No

☒ Yes Type Purpose

Visual Acuity

Unaided			Aided		
Right eye	Left eye	Binocular	Right eye	Left eye	Binocular
Distant			Distant	6/6	6/6
Near			Near	NS	NS

Visual fields

	Normal	Defective
Right eye	✓	
Left eye	✓	

Colour Vision (please tick)

☐ Not tested ☒ Normal ☐ Doubtful ☐ Defective

Hearing

Pure tone and audiometry (threshold values in dB)				
	500 Hz	1,000 Hz	2,000 Hz	3,000 Hz
Right ear	20	20	20	
Left ear	20	20	20	

Speech and whisper test (metres)

	Normal	Whisper
Right ear	4	4
Left ear	4	4

Clinical Findings

Height	162	(cm)	Weight	72	(kg)	Regular
Pulse rate		(per minute)	78 b/m	Rhythm		
Blood Pressure Systolic		(mm Hg)	130	Diastolic	(mm Hg)	
Urinalysis:	Glucose :	Nil	Protein:	Nil	Blood:	Nil

	Normal	Abnormal
Head	✓	
Sinus, nose, throat	✓	
Mouth/teeth		

Ears (general)	✓	
Tympanic membrane	✓	
Eyes	✓	
Ophthalmoscopy	✓	
Pupils	✓	
Eye movement	✓	
Lungs and chest	✓	
Breast examination	N/A	
Heart	✓	
Skin	✓	
Varicose Vein	✓	
Vascular (inc. pedal pulse)	✓	
Abdomen and viscera	✓	
Hernia	✓	
Anus (not rectal exam)	✓	
G-U system	✓	
Upper and lower extremities	✓	
Spine (C/s, T/S, L/S)	✓	
Neurologic (full/brief)	✓	
Psychiatric	✓	
General appearance	✓	

Chest X-ray

13 MAY 2023

☐ Not performed

☒ Performed on (day/month/year):

Results: Normal chest X-ray

Other diagnostic test(s) and result(s):

Test: Blood + urine

Results: Normal

Medical practitioner's comments and assessment of fitness, with reasons for any limitations.

FIT FOR DUTY ON BOARD SHIP

Assessment of fitness for service at sea (please tick)

On the basis of the seafarer's personal declaration, my clinical examination and diagnostic test results recorded above, I declare the seafarer medically:

☒ Fit for look out duty

☐ Unfit for lookout duty

☒ Visual aid required

☐ Visual aid not required

	Deck Service	Engine Service	Catering Service	Other Service
Fit	✓			
Unfit				



☒ Without restrictions

☐ With restrictions

Description of restrictions (e.g. specific position, type of ship, trading area etc.)

13 MAY 2023



DR. MIR, MD. RAIHAN
MBBS (D.U.), DFM, CCD (Biderm), PGT (Ophth)
BMDC A-55144, MMC-BGD-016
DG Shipping Bangladesh Approved
General Physician
Radical Hospitals Limited

Date

Signature of
Medical Practitioner

Medical Practitioner's name, licence number, address

Id No : 0388 **Date** : 13-May-2023 **D.Date** : 13-May-2023
Patient's Name : SYED OBAIDUL BARI **Age** : 59Y 10M 12D **Gender** : Male
Specimen : Blood
Doctor Name : Dr. Mir Md. Raihan MBBS,(DU),CCD(BIRDEM),PGT(Eye),DFM CDC NO:C/O/01177

Haematology Report

(Relevant estimations were carried out by Mythic-One Auto Haematology Analyzer & checked manually)

Parameter Name	Results	Reference Range
Hemoglobin (Hb)	13.0 gm/dl	M:13-18 gm/dl. F:11.5-16.5 gm/dl. Child:10-13 gm/dl.
ESR(Westergreen)	08 mm/1st hr	Infant: (One year):8-10 gm/dl. Male:0-10, F:0-20 mm/1st hr.
Total WBC Count(TC)	6,500 /cumm	Adult: 4000 - 11000/cumm. Children: 5,000-15,000/cumm Infant(One Year): 6,000-18,000/cumm
Differential WBC Count (DC)		
Neutrophils	71 %	Child: 25-66 %, Adult: 40-75 %
Lymphocytes	25 %	Child: 52-62 %, Adult: 20-50 %
Monocytes	02 %	Child: 03-07 %, Adult: 02-10 %
Eosinophils	02 %	Child: 01-03 %, Adult: 01-06 %
Basophils	00 %	Adult: 00-01 %
Total Cir. Eosinophils	130 /cumm	50-450/cumm
Total RBC Count	4.35 m/ul	M: 4.5-6.5, F:3.8-5.8 m/ul
HCT/PCV	34.6 %	M: 40-54%, F:37-47%
MCV	79.5 fL	76 - 94 fL
MCH	29.9 pg	27 - 32 pg
MCHC	37.6 g/dL	29 - 34 g/dL
RDW	14.0 %	11 - 16 %
PDW	14.7 fL	35 - 56 fL
Total Platelete Count (PC)	2,70,000 /cumm	150,000-450,000/cumm
MPV	7.7 fL	7.0 - 11.0 fL
PCT	0.208 %	0.1 - 0.2 %
Bleeding Time(BT)	%	10 - 18 %
Cloting Time(CT)	%	0.1 - 0.2 %



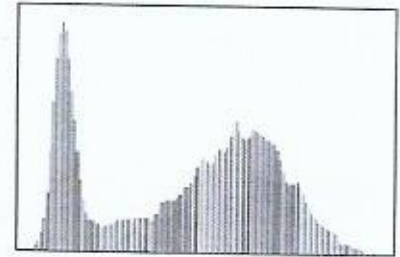

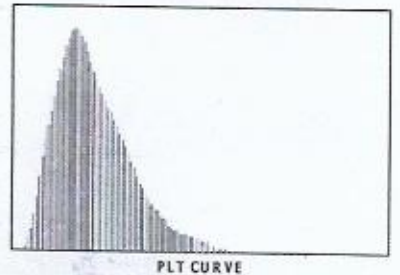

Checked By
 Medical Technologist

Dr. Sumaiya Khatun
 MBBS,MD(Gold Medalist) (BSMMU)
 Associate Professor
 Dept. Of Microbiology
 East West Medical College & Hospital.

Bill No	DIA23050388	Received Date	13/05/2023
Patient's Name	SYED OBAIDUL BARI		
Patient's Age	59Y 10M 12D	Patient's Sex	Male
Ref. by	Dr. Mir Md. Raihan MBBS, (DU), CCD(BIRDEM), PGT(Eye), DFM		
Sample	BLOOD	CDC NO: C/O/01177	

BIOCHEMISTRY REPORT

Test Name	Result	Reference Range
Serum Bilirubin (Total)	0.8mg/dl	0.2 - 1.1 mg/dl
Serum ALT (SGPT)	29 U/L	Up to 40 U/L
Serum Alkaline Phosphatase	182 U/L	98 - 279 U/L
Serum AST (SGOT)	32 U/L	Up to 37 U/L

REMARKS (IF ANY)

IN VIEW OF THE LIVER FUNCTION TEST RESULT, HIS BLOOD IS FREE FROM TOXIC EFFECT OF CHEMICALS.

Checked By

Medical Technologis


Dr. Sumaiya Khatun
M BBS, MD (Microbiology)
Associate Professor
Dept. of Microbiology

Bill No	DIA23050388	Received Date	13/05/2023
Patient's Name	SYED OBAIDUL BARI		
Patient's Age	59Y 10M 12D	Patient's Sex	Male
Ref. by	Dr. Mir Md. Raihan MBBS, (DU), CCD(BIRDEM), PGT(Eye), DFM		
Sample	BLOOD	CDC NO: C/O/01177	

SEROLOGICAL REPORT

HIV 1 & 2 (Method : (ICT)	Negative
HBsAg (Method : (ICT)	Negative
VDRL	Non-reactive

RADICAL
HOSPITAL
LIMITED

Checked By

Medical Technologis
Radical Hospitals Ltd.

Dr. Sumaiya Khatun
MBBS, MD (Microbiology)
Associate Professor
Dept. of Microbiology
East West Medical College and Hospital

Bill No	DIA23050388	Received Date	13/05/2023
Patient's Name	SYED OBAIDUL BARI		
Patient's Age	59Y 10M 12D	Patient's Sex	Male
Ref. by	Dr. Mir Md. Raihan MBBS,(DU),CCD(BIRDEM),PGT(Eye),DFM		CDC NO:C/O/01177
Sample	Blood		

CHEMICAL TEST

TEST NAME

RESULTS

CARCINOGENIC	NORMAL
ISOCYANATE	NORMAL
VINYL ACETATE	NORMAL
EPICHLOROHYDRIN	NORMAL
PHENOLS CRESOLS	NORMAL

Checked By



Medical Technologis
Radical Hospitals Ltd.

Dr. Sumaiya Khatun
MBBS, MD (Microbiology)
Associate Professor
Dept. of Microbiology

East West Medical College and Hospital

Bill No	DIA23050388	Received Date	13/05/2023
Patient's Name	SYED OBAIDUL BARI		
Patient's Age	59Y 10M 12D	Patient's Sex	Male
Ref. by	Dr. Mir Md. Raihan MBBS,(DU),CCD(BIRDEM),PGT(Eye),DFM CDC NO:C/O/01177		
Sample	URINE		

URINE ROUTINE EXAMINATION

PHYSICAL EXAMINATIONMICROSCOPIC EXAMINATION

Quantity	Sufficient	CELLS / HPF	
Color	Straw	R B C	Nil
Appearance	Clear	Pus Cells	2-3/HPF
Sediment	Nil	Epithelial	1-2/HPF

CHEMICAL EXAMINATIONCASTS / LPF

Reaction	Acidic	R B C	Nil
Albumin	NIL	W B C	Nil
Sugar	NIL	Epithelial	Nil
Ex.Phosphate	Nil	Granular	Nil
		Hyaline	Nil

ON REQUESTCRYSTALS & OTHERS

Bile Salt	Not Done	Urates	Nil
Bile Pigment	Not Done	Uric Acid	Nil
Ketones	Not Done	Calcium oxalate	Nil
Urobilinogen	Not Done	Amor. Phos	Nil
B.J. Protein	Not Done	Hippurate crystal	NIL

Checked By

[Signature]

Medical Technologist
Radical Hospitals Ltd.

[Signature]
Dr. Sumaiya Khatun
MBBS, MD (Microbiology)
Associate Professor
Dept. of Microbiology

East West Medical College and Hospital

Bill No	DIA23050388	Received Date	13/05/2023
Patient's Name	SYED OBAIDUL BARI		
Patient's Age	59Y 10M 12D	Patient's Sex	Male
Ref. by	Dr. Mir Md. Raihan MBBS,(DU),CCD(BIRDEM),PGT(Eye),DFM		CDC NO:C/O/01177
Sample	Urine		

DRUG ABUSE TEST

METHOD: Immunochromatographic Assay (Rapid one Step Test)

Test Name	Result
-----------	--------

Drug Level of Urine

Cocaine	Negative
Morphine	Negative
Marijuana	Negative
Barbiturates	Negative
Amphetamines	Negative
Phencyclidine	Negative
Alcohol	Negative
Benzodiazepines	Negative
Methadone	Negative
Propoxyphene	Negative

Checked By



Medical Technologist
Radical Hospitals Ltd.


Dr. Sumaiya Khatun
MBBS, MD (Microbiology)
Associate Professor
Dept. of Microbiology

East West Medical College and Hospital

AUDIOLOGICAL REPORT

Patient Name : SYED OBAIDUL BARI

13/05/2023

Age : 60 Yrs

Address : RHL, UTTARA

Referred By : Dr. Mir Md. Raihan, MBBS,(DU), DFM

Right



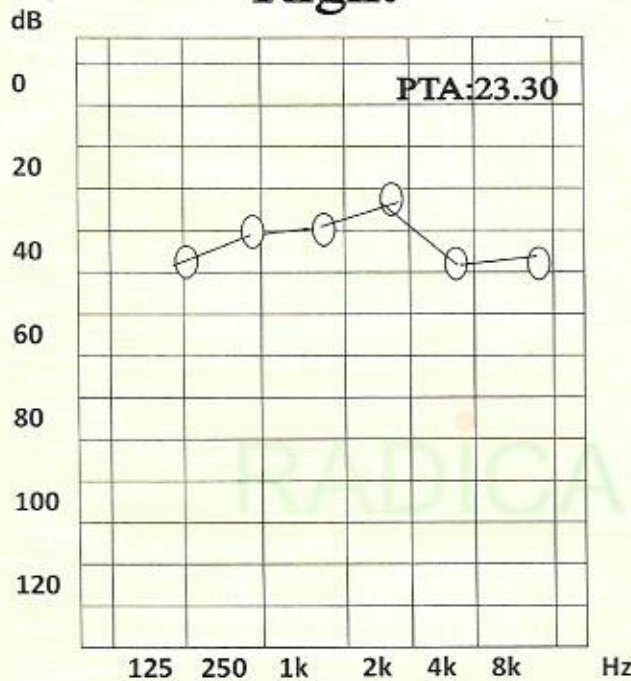

Left



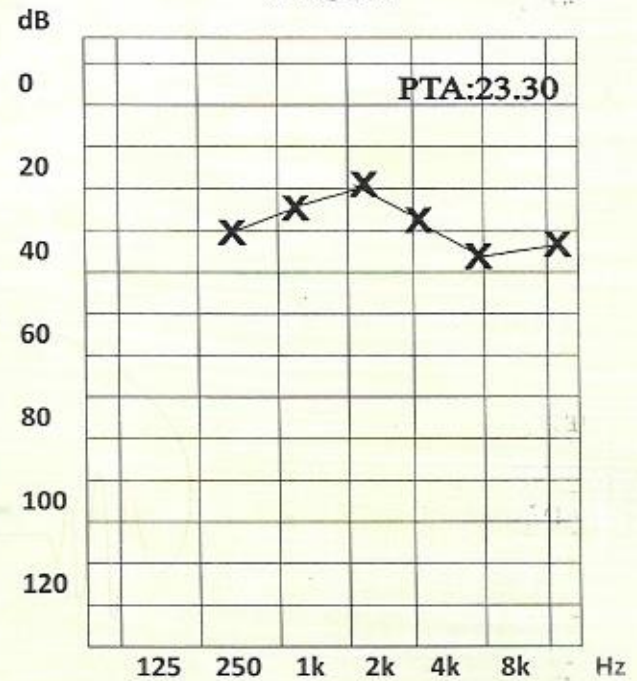

0-25= Normal Hearing.
26-40= Mild Hearing Loss.
41-55= Moderate Hearing Loss.
56-70= Moderately Severe Hearing Loss.
71-90= Severe Hearing Loss.
91-120= Profound Hearing Loss.

	Right Ear	Left Ear
Air Unmasking OX		
Bone Unmasking		
Air Masking OX		
Bone Masking ΔΔ		

Remark's:-

Right Ear: Normal Hearing.

Left Ear: Normal Hearing.

(Signature)
DR. MIR. MD. RAIHAN
MBBS (DU), DFM, CCD (Birdem), PGT (Ophth)
BMDC A-55144, MMC-BGD-016
DG Shipping Bangladesh Approved
General Physician
Radical Hospitals Limited

Date: 13/05/2023

EYE EXAMINATION REPORT

NAME:	SYED OBAIDUL BARI		
AGE:	60 YRS	RANK: MASTER	CDC NO: C/O/01177

VISUAL ACUITY: RIGHT LEFT

UNAIDED

AIDED

6/6 6/6

COLOUR VISION: NORMAL / ~~BLIND~~

OPINION : ~~UNFIT~~ / FIT FOR EMPLOYMENT ON BOARD



Dr. Mir Md. Raihan
MBBS, PGT (Ophthalmology)
Assistant Registrar (EX)
East west Medical College & Hospital

ID: 23050627

13-05-2023 12:56:49 PM

Sgt *Stephen Perle*
Male 60 Years

Diagnosis Information:

Sinus rhythm
Normal ECG

HR	: 67	bpm
P	: 102	ms
PR	: 128	ms
QRS	: 106	ms
QT/QTc	: 402/425	ms
P/QRS/T	: 58/29/24	°
RV5/SV1	: 2.098/0.924	mV

Report Confirmed by:



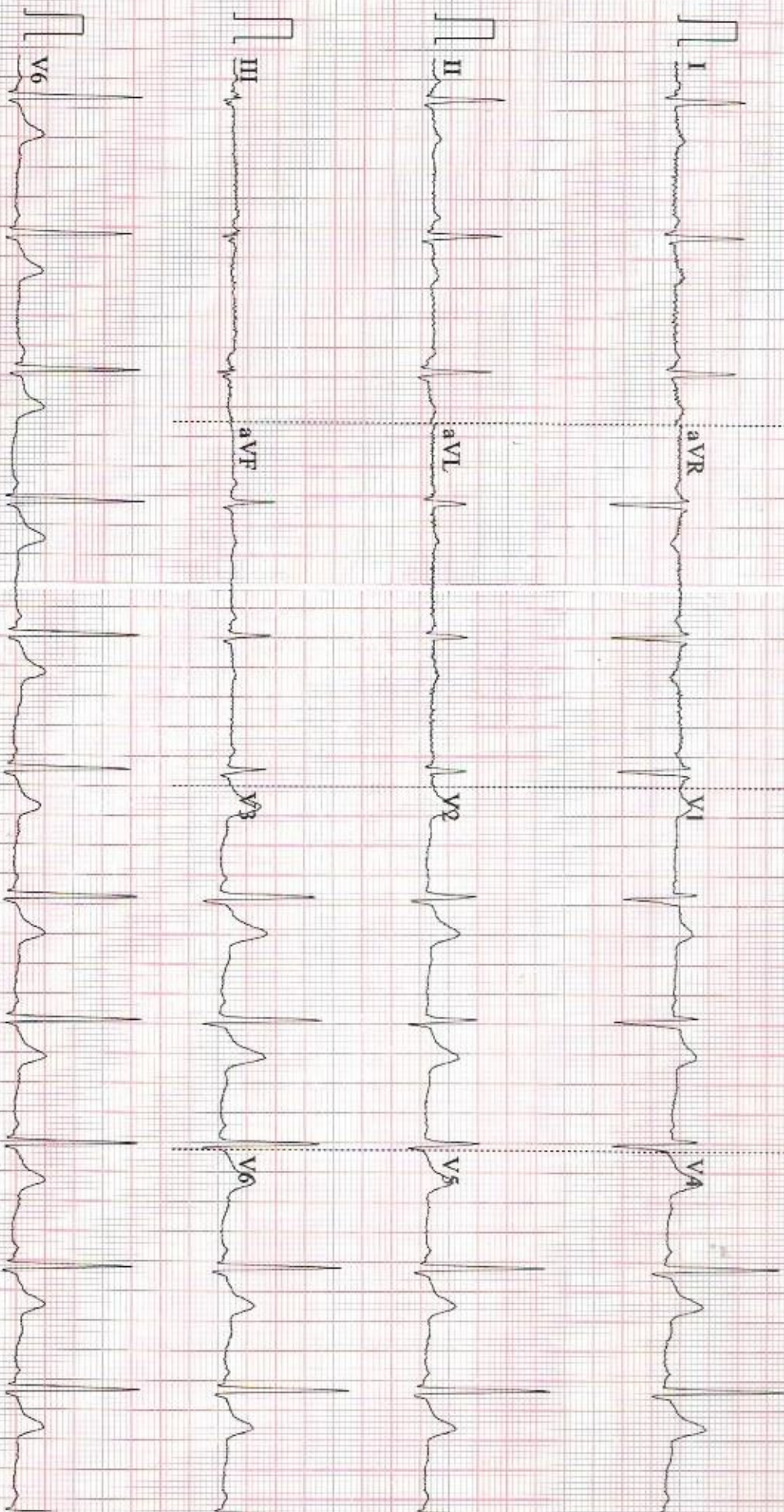

DEPARTMENT OF RADIOLOGY & IMAGING

ID. No.	: 23050388	Receive: 13/05/2023	Print: 13/05/2023
Patient's Name	: SYED OBAIDUL BARI		
Age	: 60 Yrs	Sex	: M
Refd. by	: Dr. Mir Md. Raihan MBBS,(DU),CCD(BIRDEM),PGT(Eye),DFM		

X-RAY OF CHEST (DIGITAL)

Diaphragm : Both hemidiaphragm are normal in position.
C-P angles are clear.

Heart : Normal in T.D.

Lung : Lung fields are clear.

Bony thorax : Reveals no abnormality.

Comments : Normal chest skiagram.



Prof. Dr. Md. Mojibor Rahman
 MBBS. DMRD (Radiology & Imaging)
 Head of the Department (Radiology & Imaging)
 Sylhet Women's Medical College Hospital

DEPARTMENT OF RADIOLOGY & IMAGING

ID. No. : 23050388 Receive: Print: 13/05/2023
Patient's Name : SYED OBAIDUL BARI
Age : 60 YRS Sex : M
Refd. by : Dr. Mir Md. Raihan MBBS,(DU),CCD(BIRDEM),PGT(Eye),DFM

ELECTROCARDIOGRAM (E.C.G) REPORT

Rate : 67 b/min
Rhythm : Regular
P-Wave : Normal
P-R Interval : Normal
QRS Complex : Normal
ST. Segment : Is electric
T. Wave : Normal

Impression : Findings are within normal limit.


Dr. Debashish Paul
MBBS, MD (Cardiology)
Associate Professor
Department of Cardiology
Sylhet Women's Medical College Hospital