

As per Merchant Shipping (Medical Examination) Rules 2000 and ISM / STCW code 1/9 and ILO convention 147 (MLC 2006)

RADICAL HOSPITAL LIMITED.

TEL: +88027920116, +88 01955567000. EMAIL: radical_hospitals@yahoo.com

Name: AHMED MOHTOUNDIN

Sex: MALE Serial No: _____

Date of Birth: 20 / 12 / 2000

PP/CDC: T / 34966

Rank: TR. WIPER

Vessel: MY. FASLINE LIANYUNGANG type: CONTAINER

Route: WORLD WIDE

Home Address: KALDANGA, BONGRAM, KALIA, NARAIL

Company Name: EASLINE SHIP MANAGEMENT CO. LTD

Medical History

Please answer the following to the best of your knowledge.

[illegible]

Medical Examination

Height		Weight in Kgs	Chest	Insp-Exp	Blood Pressure in mm of Hg		Pulse-Beats /min		Resp.Rate / min		General Condition						
178cm		80kg	43-41		110/80 mmg		78 6/min		15 6/min		G.W.O.						
Distant Vision		Uncorrected	Corrected	Field of Vision			Audiometry		Hz	500	1000	2000	3000	4000	5000	6000	8000
Right Eye		6/6		Normal			Right Ear		dB	20	20	20					
Left Eye		6/6		Abnormal			Left Ear		dB	20	20	20					
Colour Vision		Ishihara		Normal	Abnormal			Hearing		Right Ear				Left ear			
		Other		Normal	Abnormal					9				9			

Systemic Examination

Head & Neck	✓	FIT FOR SEA SERVICE AS AS PER MLC 2006 Enhanced GARD Medicals done	Respiratory system	✓
Eyes	✓		Cardiovascular system	✓
Ears / Nose / Throat	✓		Per Abdomen	✓
Teeth / Oral Cavity	✓		Genito-urinary system	✓
Musculo-Skeletal system	✓		Others	✓
Nervous system	✓		Hernia / Hydrocoele	✓
Reflexes	✓		Varicose Veins	✓
Skin	✓		Fissure/Fistula/Piles	✓

Investigations

Blood	Result	Normal	Urine
Hemoglobin	17.0 gm%	14-16 gm %	Colour
Total WBC count	16.500/cu.mm	4000-11000 / cu.mm	Specific Gravity
Neu 69 % Lymph 27 % Eos 02 % Bas 00 % Mo 02 %			pH
Malarial parasite	Not found		Albumin
ESR	06 mm / 1st hour	1 - 15 mm / hr	Sugar
SGPT	19 U/L	9-43 U / L	Bile pigment
S.Cholesterol	mg/dl	145-260 mg / dl	Bile salts
S.Triglycerides	mg/dl	upto 200 mg /dl	Occult blood
Blood Sugar	RBS 5.1 PPBS	upto 125 mg %	RBC cells
HbsAg	negative		Leucocytes
HIV I & II	negative		Others
VDRL	Not Revt.		
Others		GGTP U/L	Spirometry:
Blood Group			Drugs of

ECG :	Normal	TMT:	N/A
-------	--------	------	-----

X-Ray	Chest:		

-------	--------	---	---

Result of Medical Examination	2/20/2012
-------------------------------	-----------

Result of Medical Examination

On the basis of the examinee's history, clinical examination and diagnostic tests, I, Dr. MIR MD Raihan, hereby declare that the examinee medically Fit Unfit Temporarily unfit Permanently unfit Should be re-examined in days / weeks / months.

Remarks / Recommendations

I, Doctor's Name: DR. MIR MD. RAHMAN certify that all information required under Annexure E & F of M.S. (Medical Examination) Rules 2000 is incorporated in this Certificate

This certificate is valid till: 13 MAY 2025

Candidate's Signature Mahmudi Ahmed

Date: 14 MAY 2023

Doctor's Signature: _____

DR. MIR. MD. RAIHAN

MBBS (DU), DFM, CCD (Birdem), PGT (Ophth)

BMDC A-55144, MMC-BGD-016

Shipping Bangladesh App
General Physician
Radical Hospitals Limited

04 . 2023 . 3963

Id No : 0439 **Date** : 14-May-2023 **D.Date** : 14-May-2023
Patient's Name : MOHOUDIN AHMED **Age** : 22Y 4M 24D **Gender** : Male
Specimen : Blood
Doctor Name : Dr. Mir Md. Raihan MBBS,(DU),CCD(BIRDEM),PGT(Eye),DFM CDC NO:T/34966

Haematology Report

(Relevant estimations were carried out by Mythic-One Auto Haematology Analyzer & checked manually)

Parameter Name	Results	Reference Range
Hemoglobin (Hb)	17.0 gm/dl	M:13-18 gm/dl. F:11.5-16.5 gm/dl. Child:10-13 gm/dl. Infant: (One year):8-10 gm/dl. Male:0-10, F:0-20 mm/1st hr.
ESR(Westergreen)	06 mm/1st hr	
Total WBC Count(TC)	10,500 /cumm	Adult: 4000 - 11000/cumm. Children: 5,000-15,000/cumm Infant(One Year): 6,000-18,000/cumm
Differential WBC Count (DC)		
Neutrophils	69 %	Child: 25-66 %, Adult: 40-75 %
Lymphocytes	27 %	Child: 52-62 %, Adult: 20-50 %
Monocytes	02 %	Child: 03-07 %, Adult: 02-10 %
Eosinophils	02 %	Child: 01-03 %, Adult: 01-06 %
Basophils	00 %	Adult: 00-01 %
Total Cir. Eosinophils	210 /cumm	50-450/cumm
Total RBC Count	6.26 m/ul	M: 4.5-6.5, F:3.8-5.8 m/ul
HCT/PCV	44.6 %	M: 40-54%, F:37-47%
MCV	71.2 fL	76 - 94 fL
MCH	27.2 pg	27 - 32 pg
MCHC	38.1 g/dL	29 - 34 g/dL
RDW	11.5 %	11 - 16 %
PDW	11.9 fL	35 - 56 fL
Total Platelete Count (PC)	2,26,000 /cumm	150,000-450,000/cumm
MPV	8.3 fL	7.0 - 11.0 fL
PCT	0.188 %	0.1 - 0.5 %
Bleeding Time(BT)	%	10 - 18 %
Cloting Time(CT)	%	0.1- 0.2 %



Checked By
Medical Technologist

Dr. Sumaiya Khatun
MBBS,MD(Gold Medalist) (BSMMU)
Associate Professor
Dept. Of Microbiology
East West Medical College & Hospital.

Bill No	DIA23050439	Received Date	14/05/2023
Patient's Name	MOHOUDIN AHMED		
Patient's Age	22Y 4M 24D	Patient's Sex	Male
Ref. by	Dr. Mir Md. Raihan MBBS,(DU),CCD(BIRDEM),PGT(Eye),DFM		CDC NO:T/34966
Sample	BLOOD		

BIOCHEMISTRY REPORT

<u>Test Name</u>	<u>Result</u>	<u>Reference Range</u>
Random Blood Sugar (RBS)	5.6 mmol/l	4.2 – 6.4 mmol/l
Serum Bilirubin (Total)	0.9 mg/dl	0.2 - 1.1 mg/dl
Serum ALT (SGPT)	19 U/L	Up to 40 U/L

REMARKS (IF ANY)

IN VIEW OF THE LIVER FUNCTION TEST RESULT, HIS BLOOD IS FREE FROM TOXIC EFFECT OF CHEMICALS.

Checked By



Medical Technologist
Radical Hospitals Ltd.


  Dr. Sumaiya Khatun
 M BBS, MD (Microbiology)
 Associate Professor
 Dept. of Microbiology
 East West Medical College and Hospital



Bill No	DIA23050439	Received Date	14/05/2023
Patient's Name	MOHOUDIN AHMED		
Patient's Age	22Y 4M 24D	Patient's Sex	Male
Ref. by	Dr. Mir Md. Raihan MBBS,(DU),CCD(BIRDEM),PGT(Eye),DFM		
Sample	BLOOD	CDC NO:T/34966	

SEROLOGICAL REPORT

HBsAg (Method : (ICT)	Negative
-----------------------	----------

RADICAL
HOSPITAL
LIMITED

Checked By

Medical Technologist
Radical Hospitals Ltd.

Dr. Sumaiya Khatun
MBBS, MD (Microbiology)
Associate Professor
Dept. of Microbiology
East West Medical College and Hospital



Bill No	DIA23050439	Received Date	14/05/2023
Patient's Name	MOHOUDIN AHMED		
Patient's Age	22Y 4M 24D	Patient's Sex	Male
Ref. by	Dr. Mir Md. Raihan MBBS,(DU),CCD(BIRDEM),PGT(Eye),DFM CDC NO:T/34966		
Sample	URINE		

URINE ROUTINE EXAMINATION

PHYSICAL EXAMINATIONMICROSCOPIC EXAMINATION

Quantity	Sufficient	CELLS / HPF	
Color	Straw	R B C	Nil
Appearance	Clear	Pus Cells	1-2/HPF
Sediment	Nil	Epithelial	2-4/HPF

CHEMICAL EXAMINATIONCASTS / LPF

Reaction	Acidic	R B C	Nil
Albumin	NIL	W B C	Nil
Sugar	NIL	Epithelial	Nil
Ex.Phosphate	Nil	Granular	Nil
		Hyaline	Nil

ON REQUESTCRYSTALS & OTHERS

Bile Salt	Not Done	Urates	Nil
Bile Pigment	Not Done	Uric Acid	Nil
Ketones	Not Done	Calcium oxalate	Nil
Urobilinogen	Not Done	Amor. Phos	Nil
B.J. Protein	Not Done	Hippurate crystal	NIL

Checked By

Medical Technologist
Radical Hospitals Ltd.

Dr. Sumaiya Khatun
MBBS, MD (Microbiology)
Associate Professor
Dept. of Microbiology
East West Medical College and Hospital

Bill No	DIA23050439	Received Date	14/05/2023
Patient's Name	MOHOUDIN AHMED		
Patient's Age	22Y 4M 24D	Patient's Sex	Male
Ref. by	Dr. Mir Md. Raihan MBBS,(DU),CCD(BIRDEM),PGT(Eye),DFM		CDC NO:T/34966
Sample	Urine		

DRUG ABUSE TEST

METHOD: Immunochromatographic Assay (Rapid one Step Test)

Test Name	Result
-----------	--------

Drug Level of Urine

Cocaine	Negative
Morphine	Negative
Marijuana	Negative
Barbiturates	Negative
Amphetamines	Negative
Phencyclidine	Negative
Alcohol	Negative
Benzodiazepines	Negative
Methadone	Negative
Propoxyphene	Negative

Checked By



Medical Technologist
Radical Hospitals Ltd.



Dr. Sumaiya Khatun
MBBS, MD (Microbiology)
Associate Professor
Dept. of Microbiology
East West Medical College and Hospital

DEPARTMENT OF RADIOLOGY & IMAGING

ID. No. : 23050439 Receive: 14/05/2023 Print: 14/05/2023
Patient's Name : **MOHOUDIN AHMED**
Age : 22 Yrs Sex : M
Refd. by : Dr. Mir Md. Raihan MBBS,(DU),CCD(BIRDEM),PGT(Eye),DFM

X-RAY OF CHEST (DIGITAL)

Diaphragm : Both hemidiaphragm are normal in position.
C-P angles are clear.

Heart : Normal in T.D.

Lung : Lung fields are clear.

Bony thorax : Reveals no abnormality.

Comments : Normal chest skiagram.



Prof. Dr. Md. Mojibor Rahman
MBBS, DMRD (Radiology & Imaging)
Head of the Department (Radiology & Imaging)
Sylhet Women's Medical College Hospital

ID: 230511

Mr Robert James

Male 22 Years

14-05-2023 19:20:30

HR	: 96	bpm
P	: 94	ms
PR	: 136	ms
QRS	: 96	ms
QT/QTc	: 328/415	ms
P/QRS/T	: 49/44/26	°
RV5/SV1	: 1.009/0.930	mV

Diagnosis Information:

Sinus rhythm
rSr'(V1) - probable normal variant
Normal ECG

Report Confirmed by:



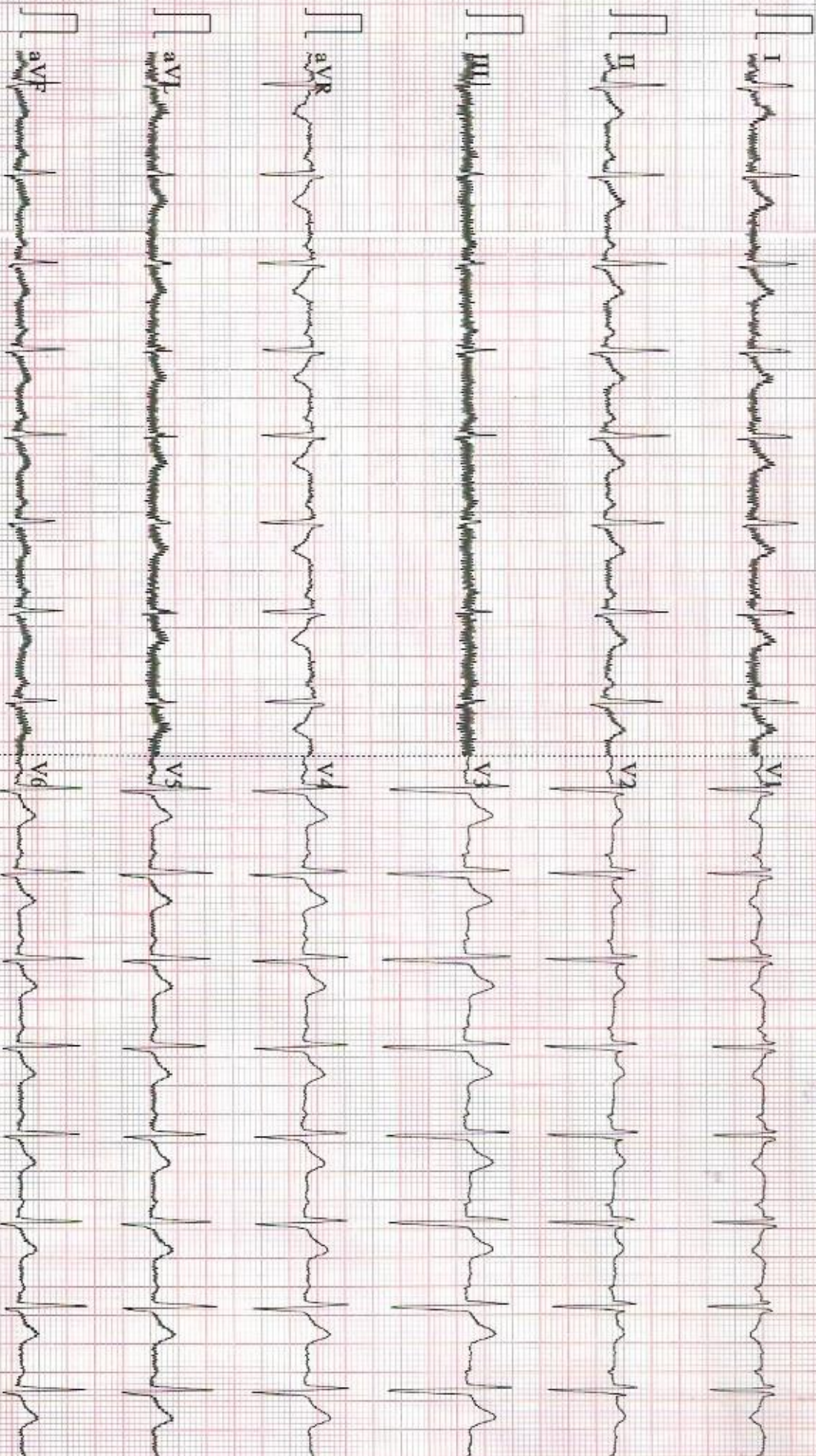

DEPARTMENT OF RADIOLOGY & IMAGING

ID. No. : 23050439 Receive: Print: 14/05/2023
Patient's Name : **MOHOUDIN AHMED**
Age : 22 YRS Sex : M
Refd. by : Dr. Mir Md. Raihan MBBS,(DU),CCD(BIRDEM),PGT(Eye),DFM

ELECTROCARDIOGRAM (E.C.G) REPORT

Rate : 96 b/min
Rhythm : Regular
P-Wave : Normal
P-R Interval : Normal
QRS Complex : Normal
ST. Segment : Is electric
T. Wave : Normal

Impression : Findings are within normal limit.



Dr. Debashish Paul
MBBS, MD (Cardiology)
Associate Professor
Department of Cardiology
Sylhet Women's Medical College Hospital