

REPORT OF MEDICAL EXAMINATION OF SEAFARER BY AN APPROVED MEDICAL EXAMINER.

As per Merchant Shipping (Medical Examination) Rules 2000 and ISM / STCW code 1/9 and ILO convention 147 (MLC 2006)

DR. MIR MD. RAIHAN MBBS, (DU), DFM

RADICAL HOSPITAL LIMITED,

35 SHAH MAKDUM AVENUE, UTTARA, DHAKA-1230.

TEL: +88027920116, +88 01955567000. EMAIL: radical_hospitals@yahoo.com

Name: RAHMAN MD TAHMINEZ Sex: M Serial No: _____
 Sumane First Name Middle Initial

Date of Birth: 03/01/1985 PP/CDC: C1014496 Rank: 2/E

Vessel: _____ Type: CONTAINER Route: WORLDWIDE

Home Address: H-41/5-B-2-4, BLOCK-C

Company Name: CHAMIA HOUSING, MDHARIMADPUR, DHAKA-1207

AG-MARITIME PRIVATE LIMITED

Medical History

Please answer the following to the best of your knowledge.

Is there any past / present history of any of the following	Candidate Declaration		Examiner Record			Candidate Declaration		Examiner Record	
	Yes	No	Yes	No		Yes	No	Yes	No
Severe one-sided headaches (Migraine)		/		/	Hernia / Hydrocoele / Appendicitis		/		/
Head Injury / Concussion / Loss of Memory		/		/	High / Low blood pressure / Heart disease		/		/
Fits / Epilepsy / Dizziness / Fainting		/		/	Asthma / Bronchitis / Tuberculosis		/		/
Eye / Vision Problems (Glasses, etc.)		/		/	Allergy / Skin disease		/		/
Hearing Impairment		/		/	Infection / Contagious Disease		/		/
Ear / Nose / Throat problems		/		/	Addiction to alcohol / drugs / tobacco		/		/
Stomach / Bowel disorders		/		/	Fracture / Dislocation / Injury / Amputation		/		/
Gall stones / Kidney disorders		/		/	Major / Minor Operation		/		/
Jaundice / Liver Disease		/		/	Diabetes		/		/
Piles / Varicose veins		/		/	Nervous / Mental disease / Sleep disorder		/		/
Blood Disorder		/		/	Malignant disease (Cancer)		/		/
Female Disorder		/		/	Signed off on medical grounds / Declared Unfit		/		/
Notes									

Medical Examination

Height	Weight in Kgs	Chest Insp-Exp	Blood Pressure in mm of Hg	Pulse-Beats / min	Resp.Rate / min	General Condition							
<u>172cm</u>	<u>78kg</u>	<u>241-41</u>	<u>120/80mm</u>	<u>78b/min</u>	<u>14b/min</u>	<u>Good</u>							
Distant Vision	Uncorrected	Corrected	Field of Vision	Audiometry	Hz	500	1000	2000	3000	4000	5000	6000	8000
Right Eye	<u>6/6</u>		Normal	Right Ear	dB	<u>20</u>	<u>20</u>	<u>20</u>					
Left Eye	<u>6/6</u>		Abnormal	Left Ear	dB	<u>20</u>	<u>20</u>	<u>20</u>					
Colour Vision	Ishihara	Normal	Abnormal	Hearing	Right Ear								
	Other	Normal	Abnormal		Left ear								

Systemic Examination	Normal	Abnormal	Notes	Normal	Abnormal
Head & Neck	/	/	FIT FOR SEA SERVICE AS 2ND ENGINEER AS PER MLC 2006 Enhanced GARD Medicals done	Respiratory system	/
Eyes	/	/		Cardiovascular system	/
Ears / Nose / Throat	/	/		Per Abdomen	/
Teeth / Oral Cavity	/	/		Genito-urinary system	/
Musculo-Skeletal system	/	/		Others	/
Nervous system	/	/		Hernia / Hydrocoele	/
Reflexes	/	/		Varicose Veins	/
Skin	/	/		Fissure/Fistula/Piles	/

Investigations

Blood	Result	Normal	Urine
Hemoglobin	<u>14.1</u> gm%	14-16 gm %	Colour <u>Straw</u>
Total WBC count	<u>10,100</u> cu.mm	4000-11000 / cu.mm	Specific Gravity <u>Nil</u>
Neu <u>60</u> % Lymph <u>30</u> % Eos <u>02</u> % Ba <u>09</u> % Mo <u>02</u> %			pH <u>Nil</u>
Malarial parasite	<u>Not Found</u>		Albumin <u>Nil</u>
ESR	<u>06</u> mm / 1st hour	1-15 mm / hr	Sugar <u>Nil</u>
SGPT	<u>29</u> U/L	9-43 U / L	Bile pigment <u>Nil</u>
S.Cholesterol	<u>163</u> mg/dl	145-260 mg / dl	Bile salts <u>Nil</u>
S.Triglycerides	<u>130</u> mg/dl	upto 200 mg / dl	Occult blood <u>Nil</u>
Blood Sugar	RBS <u>5.6</u> PPBS	upto 125 mg %	RBC cells <u>Nil</u>
HbsAg	<u>Negative</u>		Leucocytes <u>Nil</u>
HIV I & II	<u>Negative</u>		Others <u>Nil</u>
VDRL	<u>Non Reac.</u>		
Others		GGTP U/L	
Blood Group	<u>B+ve</u>		

ECG: Normal TMT: Negative Spirometry: Normal

X-Ray Chest: Normal Drugs of Abuse: Negative USG: Normal

Result of Medical Examination

On the basis of the examinee's history, clinical examination and diagnostic tests, I, Dr. MIR MD Raihan, hereby declare the examinee medically Fit / Unfit / Temporarily unfit / Permanently unfit / Should be re-examined in _____ days / weeks / months.

Remarks / Recommendations

I, Doctor's Name: DR. MIR MD. RAIHAN certify that all information required under Annexure E & F of M.S. (Medical Examination) Rules 2000 is incorporated in this Certificate

This certificate is valid till: 12 MAY 2025

Candidate's Signature: Rahman Official Stamp: Radical Hospitals Ltd Doctor's signature: Dr. Mir Md. Raihan

Date: 13 MAY 2023

104.2023.3957



DR. MIR MD. RAIHAN
 MBBS (DU), DFM, CCD (Birdem), PGT (Ophth)
 BMDC A-55144, MMC-BGD-016
 DG Shipping Bangladesh Approved
 General Physician
 Radical Hospitals Limited.



MARITIME AND PORT AUTHORITY OF SINGAPORE

ANNEX C

SEAFARER'S MEDICAL CERTIFICATE

This certificate is issued by the undersigned recognized medical practitioner to the named seafarer on behalf of the Maritime and Port Authority of Singapore and meets both the requirements of the International Convention on Standards of Trainings, Certification and Watchkeeping for Seafarers, 1978, as amended (STCW Convention) and the Maritime Labour Convention, 2006.

Seafarer's Name : (Last, first, middle) RAHMAN, MD, TAHMINUR		Gender: MALE Male/Female*
Date of Birth: (Day/month/year) 03/01/1985	Nationality: BANGLADESHI	Place of Birth: DINAJUR

Declaration of the recognized medical practitioner:

		Yes	No
1	Identification documents were checked at the point of examination?	☒	☐
2	Hearing meets the standards in STCW Code Section A-I/9?	☒	☐
3	Unaided hearing satisfactory?	☒	☐
4	Visual acuity meets the standards in STCW Code Section A-I/9?	☒	☐
5	Colour vision meets the standards in STCW Code Section A-I/9?	☒	☐
	Date of last colour vision test:	13 MAY 2023	
6	Fit for look-out duty?	☒	☐
7	Is the seafarer free from any medical condition likely to be aggravated by service at sea or to render the seafarer unfit for such service or endanger the life of person onboard?	☒	☐
8	No limitations or restrictions on fitness?	☒	☐
	If "no" specify limitations or restrictions		
9	Date of examination: (day/month/year)	13 MAY 2023	
10	Expiry of certificate: (day/month/year) ** Maximum two years from date of examination unless the seafarer is under the age of 18	12 MAY 2025	

13 MAY 2023

Date

Signature of Authorised
Medical PractitionerDR. MIR. MD. RAIHAN
MBBS (DU), DPM, CCD (Birdem), PGT (Ophth)
BMDC A-55144, MMC-BGD-016
DG Shipp.ng Bangladesh Approved
General Physician
Radical Hospitals LimitedMedical Practitioner's Official stamp
(name, licence number, address etc)

I have been informed of the content of the certificate and of the right to a review.

Signature of Seafarer

* delete as appropriate



04.2023.3957

MARITIME AND PORT AUTHORITY OF SINGAPORE
SHIPPING DIVISIONM P A
SINGAPORE

RECORD OF MEDICAL EXAMINATIONS OF SEAFARER

Part A – to be completed by the Seafarer who is responsible for answering each question accurately.

Seafarer's Name : (Last, first, middle) RAHMAN, MD. TAHMINUR		Gender: MALE Male/Female*
Date of Birth: day/month/year 03/01/1985	Place of Birth: DINAJUR	Nationality: BANGLADESHI
Type of ID documents: NRIC No. / Passport No.: B00754815	Dept: Deck / Engine / Catering / others Rank: 2/E	Type of ship: CONTAINER
Home Address: H-41/S-6, R-4 BLOCK-C, CHANNIA HOUSING, MONAMATI	Routine and emergency duties:	Trading area: e.g coastal / world wide WORLD WIDE

Seafarer's Declarations (please tick)

Have you ever had any of the following conditions?

	Yes	No		Yes	No
1. Eye/vision problem		☒	18. Sleep problem		☒
2. High blood pressure		☒	19. Do you smoke, use alcohol or drugs?		☒
3. Heart/vascular disease		☒	20. Operation/surgery		☒
4. Heart Surgery		☒	21. Epilepsy/seizures		☒
5. Varicose veins/piles		☒	22. Dizziness/fainting		☒
6. Asthma/bronchitis		☒	23. Loss of consciousness		☒
7. Blood disorder		☒	24. Psychiatric problems		☒
8. Diabetes		☒	25. Depression		☒
9. Thyroid problem		☒	26. Attempted suicide		☒
10. Digestive disorder		☒	27. Loss of memory		☒
11. Kidney problem		☒	28. Balance problem		☒
12. Skin Problem		☒	29. Severe headaches		☒
13. Allergies		☒	30. Ear/hearing, tinnitus/nose/throat problem		☒
14. Infectious / contagious diseases		☒	31. Restricted mobility		☒
15. Hernia		☒	32. Back or joint problem		☒
16. Genital disorder		☒	33. Amputation		☒
17. Pregnancy		☒	34. Fracture/dislocations		☒

If you answer "yes" to any of the above questions, please provide details:

Additional questions

	Yes	No
35. Have you ever been signed off as sick or repatriated from a ship?		☒
36. Have you ever been hospitalized?		☒



37. Have you ever been declared unfit for sea duty?		✓
38. Has your medical certificate even been restricted or revoked?		✓
39. Are you aware that you have any medical problems, diseases or illnesses?		✓
40. Do you feel healthy and fit to perform the duties of your designated position/occupation?	✓	
41. Are you allergic to any medication?		✓
42. Are you using any non-prescription or prescription medication?		✓

If you answer "yes", please list the medications taken, the purpose(s) and the dosage:

I hereby declare that the personal declaration above is a true statement to the best of my knowledge.

13 MAY 2023

Date

Raihan

Signature of Seafarer

Raihan
DR. MIR. MD. RAIHAN
 MBBS (DU), DFM, CCD (Birdem), PGT (Ophth)
 BMDC A-55144, MMC-BGD-016
 DG Shipp.ng Bangladesh Approved
 General Physician
 Radical Hospitals Limited

Name and Signature of Witness

I hereby authorize the release of all my previous medical records (including my last Seafarer Medical Certificate) from any health professional, health institutions and public authorities to Dr.

DR. MIR. MD. RAIHAN.

13 MAY 2023

Date

Raihan

Signature of Seafarer

Raihan
DR. MIR. MD. RAIHAN
 MBBS (DU), DFM, CCD (Birdem), PGT (Ophth)
 BMDC A-55144, MMC-BGD-016
 DG Shipp.ng Bangladesh Approved
 General Physician
 Radical Hospitals Limited

Name and Signature of Witness



Part B – Result of medical examinations

Eyesight

Use of glasses or contact lenses

☒ No

☐ Yes Type Purpose

Visual Acuity

Unaided			Aided		
Right eye	Left eye	Binocular	Right eye	Left eye	Binocular
Distant	6/6	6/6	Distant		
Near	NS	NS	Near		

Visual fields

	Normal	Defective
Right eye	☒	
Left eye	☒	

Colour Vision (please tick)

☐ Not tested ☒ Normal ☐ Doubtful ☐ Defective

Hearing

Pure tone and audiometry (threshold values in dB)				
	500 Hz	1,000 Hz	2,000 Hz	3,000 Hz
Right ear	20	20	20	
Left ear	20	20	20	

Speech and whisper test (metres)

	Normal	Whisper
Right ear	4	4
Left ear	4	4

Clinical Findings

Height	172 (cm)	Weight	78 (kg)
Pulse rate	(per minute) 78	Rhythm	Regular
Blood Pressure Systolic (mm Hg)	120	Diastolic (mm Hg)	80
Urinalysis: Glucose :	Nil	Protein:	Nil
		Blood:	Nil

	Normal	Abnormal
Head	☒	
Sinus, nose, throat	☒	
Mouth/teeth	☒	



Ears (general)	/	
Tympanic membrane	/	
Eyes	/	
Ophthalmoscopy	/	
Pupils	/	
Eye movement	/	
Lungs and chest	/	
Breast examination	N/A	
Heart	/	
Skin	/	
Varicose Vein	/	
Vascular (inc. pedal pulse)	/	
Abdomen and viscera	/	
Hernia	/	
Anus (not rectal exam)	/	
G-U system	/	
Upper and lower extremities	/	
Spine (C/s, T/S, L/S)	/	
Neurologic (full/brief)	/	
Psychiatric	/	
General appearance	/	

Chest X-ray

☐ Not performed

☒ Performed on (day/month/year): 13 MAY 2023

Results: Normal chest x-ray

Other diagnostic test(s) and result(s):

Test: Blood + urine

Results: Normal

Medical practitioner's comments and assessment of fitness, with reasons for any limitations.

FIT FOR DUTY ON BOARD SHIP

Assessment of fitness for service at sea (please tick)

On the basis of the seafarer's personal declaration, my clinical examination and diagnostic test results recorded above, I declare the seafarer medically:

☒ Fit for look out duty

☐ Unfit for lookout duty

☐ Visual aid required

☒ Visual aid not required

	Deck Service	Engine Service	Catering Service	Other Service
☒ Fit				
☐ Unfit				





Without restrictions



With restrictions

Description of restrictions (e.g. specific position, type of ship, trading area etc.)

13 MAY 2023

Date



Signature of
Medical Practitioner

DR. MIR. MD. RAIHAN

MSBS (DU), DFM, CCD (Birdem), PGT (Ophth)

BMDC A-55144, MMC-BGD-016

DG Shipping Bangladesh Approved

General Physician

Radical Hospitals Limited.

Medical Practitioner's name, licence number, address

Id No : 0386 **Date** : 13-May-2023 **D.Date** : 13-May-2023
Patient's Name : MD TAHMINUR RAHMAN **Age** : 38Y 4M 10D **Gender** : Male
Specimen : Blood
Doctor Name : Dr. Mir Md. Raihan MBBS,(DU),CCD(BIRDEM),PGT(Eye),DFM CDC NO:C/O/4456

Haematology Report

(Relevant estimations were carried out by Mythic-One Auto Haematology Analyzer & checked manually)

Parameter Name	Results	Reference Range
Hemoglobin (Hb)	14.1 gm/dl	M:13-18 gm/dl. F:11.5-16.5 gm/dl. Child:10-13 gm/dl.
ESR(Westergreen)	06 mm/1st hr	Infant: (One year):8-10 gm/dl. Male:0-10, F:0-20 mm/1st hr.
Total WBC Count(TC)	10,100 /cumm	Adult: 4000 - 11000/cumm. Children: 5,000-15,000/cumm Infant(One Year): 6,000-18,000/cumm
Differential WBC Count (DC)		
Neutrophils	66 %	Child: 25-66 %, Adult: 40-75 %
Lymphocytes	30 %	Child: 52-62 %, Adult: 20-50 %
Monocytes	02 %	Child: 03-07 %, Adult: 02-10 %
Eosinophils	02 %	Child: 01-03 %, Adult: 01-06 %
Basophils	00 %	Adult: 00-01 %
Total Cir. Eosinophils	202 /cumm	50-450/cumm
Total RBC Count	4.58 m/ul	M: 4.5-6.5, F:3.8-5.8 m/ul
HCT/PCV	38.0 %	M: 40-54%, F:37-47%
MCV	83.0 fL	76 - 94 fL
MCH	30.8 pg	27 - 32 pg
MCHC	37.1 g/dL	29 - 34 g/dL
RDW	13.5 %	11 - 16 %
PDW	15.5 fL	35 - 56 fL
Total Platelete Count (PC)	2,72,000 /cumm	150,000-450,000/cumm
MPV	9.0 fL	7.0 - 11.0 fL
PCT	0.245 %	0.1 - 0.4 %
Bleeding Time(BT)	%	10 - 18 %
Cloting Time(CT)	%	0.1- 0.2 %



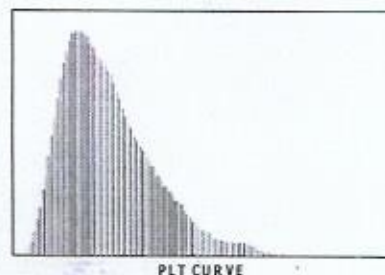

Checked By
 Medical Technologist

Dr. Sumaiya Khatun
 MBBS,MD(Gold Medalist) (BSMMU)
 Associate Professor
 Dept. Of Microbiology
 East West Medical College & Hospital.



Bill No	DIA230450386	Received Date	13/05/2023
Patient's Name	MD TAHMINUR RAHMAN		
Patient's Age	38Y 4M 10D	Patient's Sex	Male
Ref. by	Dr. Mir Md. Raihan MBBS,(DU),CCD(BIRDEM),PGT(Eye),DFM	CDC NO	C/O/4496
Sample	BLOOD		

BIOCHEMISTRY REPORT

<u>Test Name</u>	<u>Result</u>	<u>Reference Range</u>
HbA1C	5.9 %	4.0- 6.0 %
Serum Creatinine	0.76 mg/dl	0.3 - 1.3 mg/dl
<u>Liver Function Test</u>		
Serum ALT (SGPT)	29 U/L	Up to 40 U/L
<u>Lipid profile</u>		
Serum Cholesterol	163 mg/dl	up to 200 mg/dl
Serum HDL- Cholesterol	41 mg/dl	>35 mg/dl
Serum Triglyceride	139 mg/dl	upto 220 mg/dl
Serum LDL- Cholesterol	90 mg/dl	<130 mg/dl

Checked By

Medical Technologis
Radical Hospitals Ltd.

Dr. Sumaiya Khatun
M BBS, MD (Microbiology)
Associate Professor
Dept. of Microbiology
East West Medical College and Hospital

Bill No	DIA23050386	Received Date	13/05/2023
Patient's Name	MD TAHMINUR RAHMAN		
Patient's Age	38Y 4M 10D	Patient's Sex	Male
Ref. by	Dr. Mir Md. Raihan MBBS,(DU),CCD(BIRDEM),PGT(Eye),DFM CDC NO:C/O/4496		
Sample	BLOOD		

SEROLOGICAL REPORT

HIV 1 & 2 (Method : (ICT)	Negative
HBsAg (Method : (ICT)	Negative
VDRL	Non-reactive
Syphilis	Negative
HAV (Method : (ICT)	Negative

BLOOD GROUPING Result

ABO Blood Group	"A" (+ve)
Rh(D)Factor	Positive

Checked By



Medical Technologist
Radical Hospitals Ltd.



Dr. Sumaiya Khatun
MBBS, MD (Microbiology)
Associate Professor
Dept. of Microbiology
East West Medical College and Hospital

Bill No	DIA23050386	Received Date	13/05/2023
Patient's Name	MD TAHMINUR RAHMAN		
Patient's Age	38Y 4M 10D	Patient's Sex	Male
Ref. by	Dr. Mir Md. Raihan MBBS,(DU),CCD(BIRDEM),PGT(Eye),DFM CDC NO:C/O/4496		
Sample	URINE		

URINE ROUTINE EXAMINATION

PHYSICAL EXAMINATIONMICROSCOPIC EXAMINATION

Quantity	Sufficient	CELLS / HPF	
Color	Straw	R B C	Nil
Appearance	Clear	Pus Cells	2-3/HPF
Sediment	Nil	Epithelial	2-4/HPF

CHEMICAL EXAMINATIONCASTS / LPF

Reaction	Acidic	R B C	Nil
Albumin	NIL	W B C	Nil
Sugar	NIL	Epithelial	Nil
Ex.Phosphate	Nil	Granular	Nil
		Hyaline	Nil

ON REQUESTCRYSTALS & OTHERS

Bile Salt	Not Done	Urates	Nil
Bile Pigment	Not Done	Uric Acid	Nil
Ketones	Not Done	Calcium oxalate	Nil
Urobilinogen	Not Done	Amor. Phos	Nil
B.J. Protein	Not Done	Hippurate crystal	NIL

Checked By



Medical Technologist
Radical Hospitals Ltd.


Dr. Sumaiya Khatun
MBBS, MD (Microbiology)
Associate Professor
Dept. of Microbiology

East West Medical College and Hospital

Bill No	DIA23050386	Received Date	13/05/2023
Patient's Name	MD TAHMINUR RAHMAN		
Patient's Age	38Y 4M 10D	Patient's Sex	Male
Ref. by	Dr. Mir Md. Raihan MBBS,(DU),CCD(BIRDEM),PGT(Eye),DFM CDC NO:C/O/4496		
Sample	Urine		

DRUG ABUSE TEST

METHOD: Immunochromatographic Assay (Rapid one Step Test)

Test Name	Result
-----------	--------

Drug Level of Urine

Cocaine	Negative
Morphine	Negative
Marijuana	Negative
Barbiturates	Negative
Amphetamines	Negative
Phencyclidine	Negative
Alcohol	Negative
Benzodiazepines	Negative
Methadone	Negative
Propoxyphene	Negative

Checked By


Medical Technologist
Radical Hospitals Ltd.


Dr. Sumaiya Khatun
MBBS, MD (Microbiology)
Associate Professor
Dept. of Microbiology
East West Medical College and Hospital

Bill No	DIA23050386	Received Date	13/05/2023
Patient's Name	MD TAHMINUR RAHMAN		
Patient's Age	38Y 4M 10D	Patient's Sex	Male
Ref. by	Dr. Mir Md. Raihan MBBS,(DU),CCD(BIRDEM),PGT(Eye),DFM	CDC NO	C/O/4496
Sample	stool		

STOOL ANALYSIS

Physical Examination:

Color	: Brown
Consistency	: Soft
Worm	: Nil
Mucus	: Nil
Blood	: Nil

Chemical Examination:

Reaction	: Acid
Occult Blood Test (OBT)	: Not done
Reducing Substance (RS)	: Not done

Microscopic Examination:

Ova	: Not found	Mucus flakes	: Nil
Cyst	: Not found	Cyst of Giardia	: Not found
Protozoa (Trophozoite)	: Not found	Macrophage	: Not found
Larva	: Not found	Fat Globules	: (+)
Epithelial Cell	: Nil	Vegetable Cell	: Nil
Pus Cell	: Nil	Starch	: Nil
RBC	: Nil	Muscle fibre	: Nil

Checked By

Medical Technologist
Radical Hospitals Ltd.

Dr. Sumaiya Khatun
MBBS, MD (Microbiology)
Associate Professor
Dept. of Microbiology
East West Medical College and Hospital



Date: 13/05/2023

EYE EXAMINATION REPORT

NAME:	MD TAHMINUR RAHMAN		
AGE:	38 YRS	RANK: 2 ND ENG	CDC NO: C/O/4496

VISUAL ACUITY:

RIGHT

LEFT

UNAIDED

6/6

6/6

AIDED

COLOUR VISION: NORMAL / ~~BLIND~~OPINION : ~~UNFIT~~ / FIT FOR EMPLOYMENT ON BOARD

Dr. Mir Md. Raihan
MBBS, PGT (Ophthalmology)
Assistant Registrar (EX)
East west Medical College & Hospital

DEPARTMENT OF RADIOLOGY & IMAGING

ID. No. : 23050386 Receive: 13/05/2023 Print: 13/05/2023
Patient's Name : MD TAHMINUR RAHMAN
Age : 38 Yrs Sex : M
Refd. by : Dr. Mir Md. Raihan MBBS,(DU),CCD(BIRDEM),PGT(Eye),DFM

X-RAY OF CHEST (DIGITAL)

Diaphragm : Both hemidiaphragm are normal in position.
C-P angles are clear.

Heart : Normal in T.D.

Lung : Lung fields are clear.

Bony thorax : Reveals no abnormality.

Comments : Normal chest skiagram.



Prof. Dr. Md. Mojibor Rahman
MBBS. DMRD (Radiology & Imaging)
Head of the Department (Radiology & Imaging)
Sylhet Women's Medical College Hospital

DEPARTMENT OF RADIOLOGY & IMAGING

ID. No. : 23050386 Receive: Print: 13/05/2023
Patient's Name : MD TAHMINUR RAHMAN
Age : 38 YRS Sex : M
Refd. by : Dr. Mir Md. Raihan MBBS,(DU),CCD(BIRDEM),PGT(Eye),DFM

ELECTROCARDIOGRAM (E.C.G) REPORT

Rate : 69 b/min
Rhythm : Regular
P-Wave : Normal
P-R Interval : Normal
QRS Complex : Normal
ST. Segment : Is electric
T. Wave : Normal

Impression : Findings are within normal limit.


Dr. Debashish Paul
MBBS, MD (Cardiology)
Associate Professor
Department of Cardiology
Sylhet Women's Medical College Hospital

This report has been electronically signed

Page 1 of 1

ID: 23050626

Mr. Tahmineh Rahmar

Male 88 Years

13-05-2023 12:28:29 PM

HR : 69 bpm

P : 114 ms

PR : 150 ms

QRS : 86 ms

QT/QTc : 386/414 ms

P/QRS/T : 69/13/22 °

RV5/SV1 : 1.823/0.217 mV

Diagnosis Information:

Sinus rhythm

Normal ECG

Report Confirmed by:



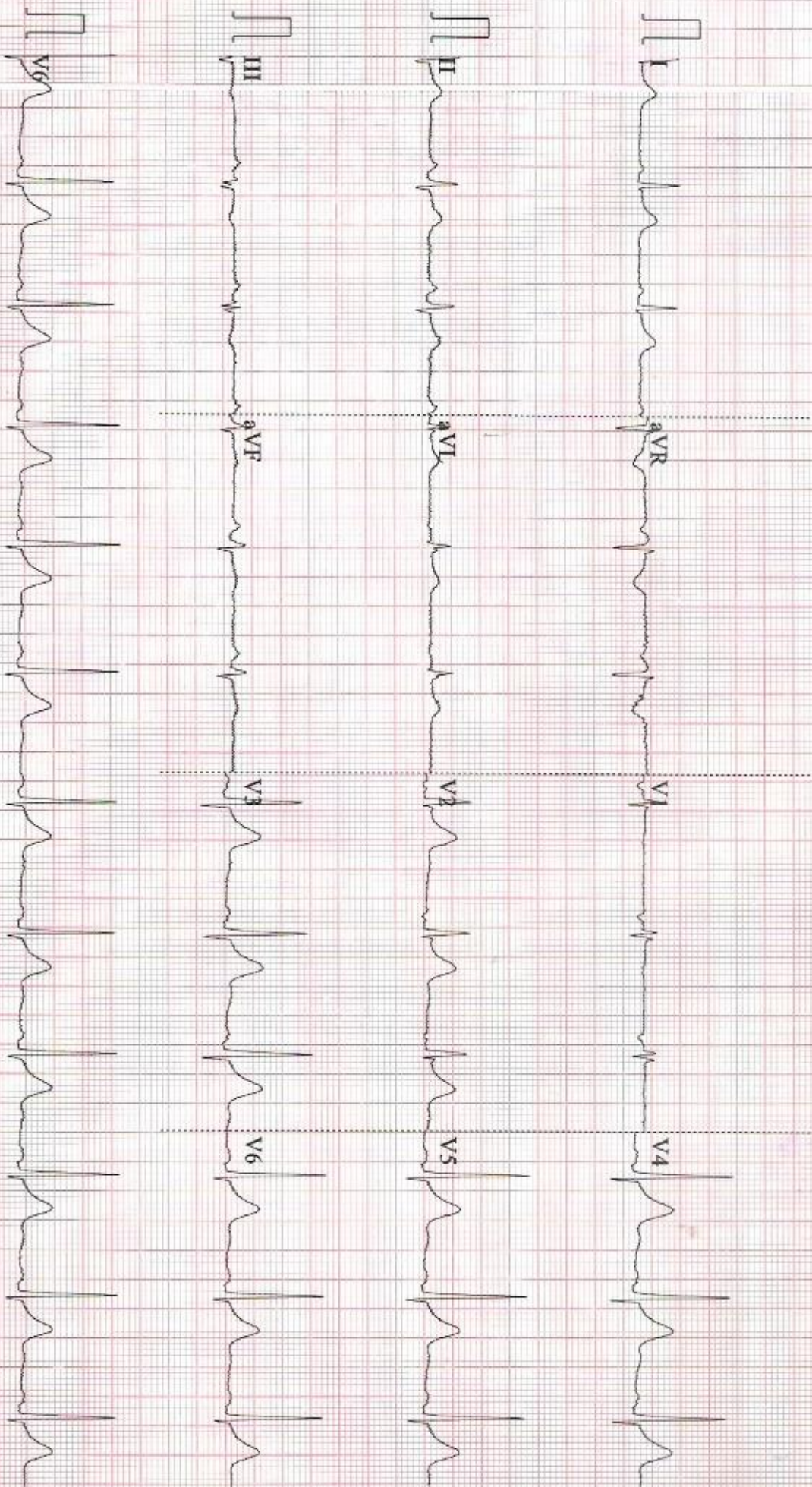

0.67-45Hz AC50 25mm/s 10mm/mV 4*2.5s+1r 69

SE-1200Express V2.21 Glasgow V28.6.0 Radical Hospital

AUDIOLOGICAL REPORT

Patient Name : MD TAHMINUR RAHMAN

13/05/2023

Age : 38 Yrs

Address : RHL, UTTARA

Referred By : Dr. Mir Md. Raihan , MBBS,(DU), DFM

Right



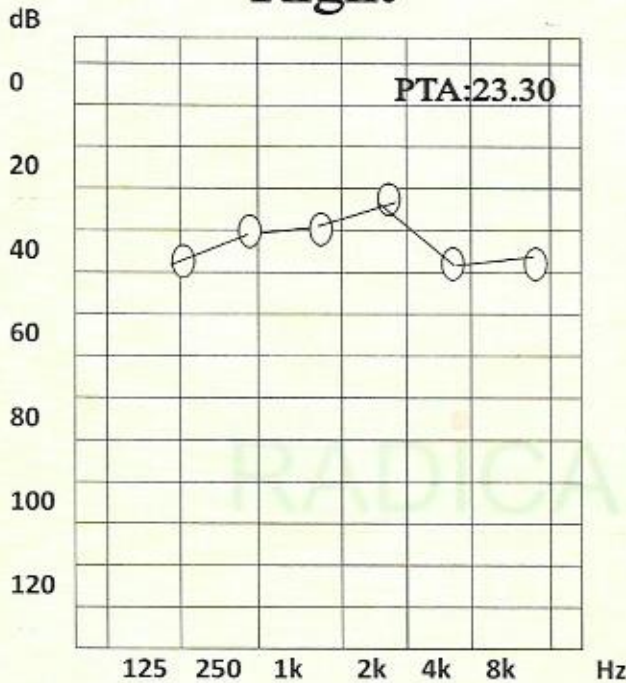

Left



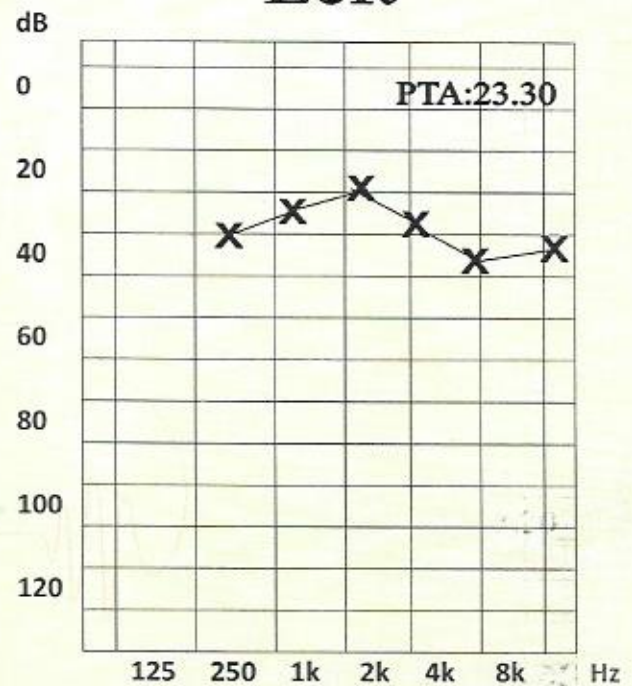

0-25= Normal Hearing.
26-40= Mild Hearing Loss.
41-55= Moderate Hearing Loss.
56-70= Moderately Severe Hearing Loss.
71-90= Severe Hearing Loss.
91-120= Profound Hearing Loss.

	Right Ear	Left Ear
Air Unmasking OX		
Bone Unmasking		
Air Masking OX		
Bone Masking ΔΔ		

Remark's:-

Right Ear: Normal Hearing.

Left Ear: Normal Hearing.

DR. MIR. MD. RAIHAN
MBBS (DU), DFM, CCD (Burdem), PGT (Ophth)
BMDC A-55144, MMC-BGD-016
DG Shipp.ng Bangladesh Approved
General Physician
Radical Hospitals Limited.

Patient's Name	:	MD TAHMINUR RAHMAN		
Age	:	38 Yrs	Date	: 13/05/2023
Sex	:	Male	CDC NO:C/O/4496	
Referred by	:	Dr. Mir Md. Raihan - MBBS, (DU), DFM		

Psychometric Test

Test Name	Remarks
1.APTITUDE TEST	
Numerical Reasoning test	Poor /Good / very good /excellent
Verbal Reasoning test	Poor /Good / very good /excellent
Inductive reasoning test	Poor /Good / very good /excellent
Diagrammatic Reasoning test	Poor /Good / very good /excellent
Logical Reasoning test.	Poor /Good / very good /excellent
Error checking test	Poor /Good / very good /excellent
2.Skill Test	Poor /Good / very good /excellent
3.Personality Test	INFJ / ENFJ / ISFJ / ENTP/ ESFJ /ESFP
4.Watson Glaser test(Critical Thinking Test)	
Arguments	Poor /Good / very good /excellent
Assumptions	Poor /Good / very good /excellent
Deductions	Poor /Good / very good /excellent
Interpreting Information's	Poor /Good / very good /excellent
Inferences	Poor /Good / very good /excellent
5.Situational Judgment Test.	Poor /Good / very good /excellent
Poor: <6 Good: 6-7 very good: 7-8 excellent: 8-10	

COMMENTS: HE IS MENTALLY FIT FOR SHIP JOB



Dr. Mir Md. Raihan

MBBS (DU), DFM, CCD (Birdem), PGT (ophth)

Reg- A55144 BGD-016(MMC)

DG Shipping Bangladesh Approved

Malaysian Medical Council Approved

General Physician

Radical Hospitals Limited

Patient's Name	:	MD TAHMINUR RAHMAN	ID NO	:	23050386
Age	:	38 Yrs	Date	:	13/05/2023
Sex	:	Male			
Referred by	:	Dr. Mir Md. Raihan - MBBS (DU), DFM			
Nature of Specimen	:				

Dental Examination Reports

On Examination

1. Dental Caries : Absent
2. Calculus : Absent
3. Missing : Absent
4. Gum Condition : Normal
5. Filling : No
6. Root Canal Treatment : No
7. Any Bridge/Denture/Crown : No
8. Oral Hygiene : Normal

Comments : Normal



Dr. Mir Md. Raihan

MBBS (DU), CCD (Birdem), PGT (ophth)
 Reg- A55144 BGD-016(MMC)
 DG Shipping Bangladesh Approved
 Malaysian Medical Council Approved
 General Physician
 Radical Hospitals Limited

Patient's Name	: MD TAHMINUR RAHMAN	ID NO	: 23050386
Age	: 38 Yrs	Date	: 13/05/2023
Sex	: Male		
Referred by	: Dr. Mir Md. Raihan MBBS,(DU), DFM		
Nature of Specimen	:		

PULMONARY FUNCTION TEST (SPIROMETRY)

FVC = 6
FEV = 5
FEV/FVC = 80%

Comments: Normal Lung Function

Checked By



Dr. Mir Md. Raihan

MBBS (DU) CCD(Birdem),PGT (ophth)
Reg- A55144 BGD-016(MMC)
DG Shipping Bangladesh Approved
Malaysian Medical Council Approved
General Physician
Radical Hospitals Limited

TREADMILLSTRESS TEST

Patient ID	23050386	Test Date	13-05-2023	
Patient Name	MD TAHMINUR RAHMAN	Age	38 Yrs	Sex Male
Attending Dr.	Dr. ROSEYAT PERVEEN			

Total Exercise Time : 09:10 Min
Max.HR attained : 163 bpm.
% of max.pred. hR : 98 %
Max. Pred HR : 167 bpm.
Maximum BP : 150/90 mmHg.
Max. work load attained : 13.10METS.
Indication : Screening for IHD.
Risk Factors :
Reason for Termination : Attainment of THR.
Test Profile : BRUCE
Symptoms :

Summary Result ⇒ **NEGATIVE**

Comments :

- MD TAHMINUR RAHMAN performed stress test in Bruce protocol for the evaluation of IHD (angina pectoris).
- Exercise capacity was good.
- Inotropic and chronotropic responses were normal.
- Stress test was terminated because of Attainment of THR
- ECG at rest showed no abnormality.
- ECG during exercise & Recovery showed no significant ST-T changes.

Conclusion : Stress test is **NEGATIVE** for ECG evidence of promotable myocardial ischemia.

Dr. ROSEYAT PERVEEN

MBBS, MD (Cardiology), NICVD, Dhaka
Consultant, IBN SINA D-Lab, Uttara, Dhaka

Patient ID	23050386	Voucher No	
Test Name	USG OF WHOLE ABDOMEN	Delivery Date	13/05/2023
Patient Name	MD TAHMINUR RAHMAN		
Age	38 YRS	Sex	Male
Refd. By	Dr. Mir Md. Raihan MBBS,(DU),CCD(BIRDEM),PGT(Eye),DFM		

THANK YOU FOR THE COURTESY OF THIS REFERRAL

LIVER :- Normal in size 12.6 cm, regular in shape and normal position. The echogenicity of the parenchyma is normal. Intrahepatic biliary channel are not dilated. No focal lesion is seen.

GALL BLADDER : Normal size regular in shape. Lumen is normal. Wall thickens is normal.

No echogenic structure is seen within lumen. CBD is not dilated.

PANCREASE :- Normal size regular in shape. Echogenecity is homogenous. PD not dilated.

SPLEEN :- Is normal in size (7.2 x 3.5)cm and uniform in echo-texture.

BOTH KIDNEYS :-Are normal in size RK-9.9cm, LK-10.3 cm regular in shape. The cortical echogenicity are normal with clear cortico-medullar differentiation. The cortical thicknesses are normal. The renal sinus shows normal echogenicity and thickness.

P-C systems are not dilated.

URINARY BLADDER : Is well filled. Wall thickness is normal. No intravesicle lesion is seen

PROSTATE: Normal in size and volume is 16.7 cc, regular in shape. Echogenicity is homogenous.

No area of calcification is seen.

IMPRESSION: Normal study.



Dr. Farzana Rahman
 MBBS,CMU,DMU(DU)
 PGT(Radiology & Imaging)
 Consultant Sonologist

**INTERNATIONAL CERTIFICATE OF VACCINATION OR REVACCINATION
AGAINST YELLOW FEVER
CERTIFICAT INTERNATIONAL DE VACCINATION OU DE REVACCINATION
CONTRE LA FIEVRE JAUNE**

MD. TAHMINE RAHMAN

This is to certify that JE Soussigne' (e) certifie que _____ date of birth / 03/01/1985 Sex / M
no' (e) le / sexe

Whose signature follows / Whose signature follows
don't la signature suit / don't la signature suit

has on the Date indicated been vaccinated or revaccinated against cholera
a e'te' vaccine (e) ar revaccine' (e) contre le fièvre jaune a la date indiquée.

Date	Signature and professional Stahtus of Vaccinator Signature et titre du vaccinateur	Manufacturer and batch no of vaccine Fabricant du vaccin et numm ro du lot	Official sump of vaccinating centre Cachet officiel du centre de vaccination
13 MAY 2023	  DR. MIR. MD. RAIHAN MBBS (DU), DFM, CCD (Biderm), PGT (Opth) BMDC A-55144, MMC-BGD-016 DG Shipping Bangladesh Approved General Physician Medical Hospitals Limited		
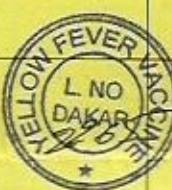

2			
3			
4			

This certificate is valid only if the vaccine used has been approved by the world I calih organization and vaccinating centre has been designated by health administration for the territory in which that centre is situated.

The validity of his certificate shall extend for a period of ten years, beginning in days after the date of vaccination or in the event of a revaccination within sch period often years, from the date of the revaccination.

*This certificate must be signed by a medical practitioner in his own hand; his official stamp is not an accepted substitute for die signature.

Any amendment of this certificate, or erasure, of failure to complete any part of it, may render it invalid.

Ce certificate n' est avalable que si lc vaccina employe' a c- 'c', a approve' par l' organisa_ tion Mondiale de la sanc' et sile centre a' uaiif, aion ae' tc' tra6fiiiie pali-aminsralion sanitaire du (errilore dans lcquel' ce centre est situe'.

La validite' de ce certilcat couvr une pe'riode de dix ans comencant dix joursaprcs la date de, la vaccination ou, dans le cas dune reiaccinaion, u. ou., a. -cittc lie, iio, i. a' dix ans. lejour de cettc revaccination.

Ca certificate do it ctrc signc' uq' un me' decin de sa propre main, son cachet officiar nc pouvant cue conside' comme lcnant lieu de signature.

Toute eorecion ou rahire sur le certificate ou l'omission d' une quelconque des mentions qu'il

**INTERNATIONAL CERTIFICATE OF VACCINATION OR REVACCINATION
AGAINST CHOLERA
CERTIFICAT INTERNATIONUAUX DE VACCINATION OU DE REVACCINATION
CON IRE LE CHOLERA**

MD. TAHMINEZ RAHMAN

This is to certify that
JE Soussigne' (e) certifie que | | date of birth | 03/01/1985 | Sex | M |
no' (e) le | | sexe |
Whose signature follows | [Signature] |
dont la signature suit | |

has on the Date indicated been vaccinated or revaccinated against cholera
a e'te' vaccine (e) ar revaccine' (e) contre le fièvre jaune a ia date indiquée.

Date	Signature and professional Status of Vaccinator Signature et qualite profess- sionelle vaccinateur	Approved Stamp Cachet d'authentification
13 MAY 2023	<u>[Signature]</u>	ORAL CHOLERA "DUKORAL" Valid Upto 2 yrs
2	DR. MIR. MD. RAIHAN MBBS (DU), DFM, CCD (Birdem), PGT (Ophth) BMDC A-55144, MMC-BGD-016 DG Shipping Bangladesh Approved General Physician Radical Hospitals Limited	

3		
4		

The validity of this certificate shall extend for a period of two years, beginning six days after the first injection of vaccine or in the event of revaccination within such period of two years, on the date of that revaccination.

Notwithstanding the above provision in the case of a pilgrim, this certificate shall indicate that two injections have been given at an interval of seven days and its validity shall commence from the date of the second injection.

The approved stamp mentioned above must be in a form prescribed by the health administration of the territory in which the vaccination is performed.

Any amendment of this certificate or erasure or failure to complete any part of it, may render it invalid.

La validité de ce certificat couvre une période de six mois commençant six jours après la première injection du vaccin ou, dans le cas d'une revaccination, à compter de la date de cette revaccination.

Nonobstant les dispositions ci-dessus dans le cas d'un pèlerin le présent certificat doit faire mention de deux injections espacées à sept jours d'intervalle et sa validité commence le jour de la seconde injection.

Le cachet d'authentification doit être conforme au modèle présent par l'administration sanitaire du territoire où la vaccination est effectuée.

Toute correction ou rature sur le certificat ou l'omission d'une quelconque des mentions qui il comporte peut entraîner sa validité.