Id No : 0434 **Date** : 14-May-2023 **D.Date** : 14-May-2023
Patient's Name : MD. WAHIDUL ISLAM KHAN **Age** : 41Y 10M 5D **Gender** : Male
Specimen : Blood
Doctor Name : Dr. Mir Md. Raihan MBBS,(DU),CCD(BIRDEM),PGT(Eye),DFM CDC NO:C/O/4087

Haematology Report

(Relevant estimations were carried out by Mythic-One Auto Haematology Analyzer & checked manually)

Parameter Name	Results	Reference Range
Hemoglobin (Hb)	14.3 gm/dl	M:13-18 gm/dl, F:11.5-16.5 gm/dl. Child:10-13 gm/dl. Infant: (One year):8-10 gm/dl.
ESR(Westergreen)	08 mm/1st hr	Male:0-10, F:0-20 mm/1st hr.
Total WBC Count(TC)	4,500 /cumm	Adult: 4000 - 11000/cumm. Children: 5,000-15,000/cumm Infant(One Year): 6,000-18,000/cumm
Differential WBC Count (DC)		
Neutrophils	51 %	Child: 25-66 %, Adult: 40-75 %
Lymphocytes	43 %	Child: 52-62 %, Adult: 20-50 %
Monocytes	04 %	Child: 03-07 %, Adult: 02-10 %
Eosinophils	02 %	Child: 01-03 %, Adult: 01-06 %
Basophils	00 %	Adult: 00-01 %
Total Cir. Eosinophils	90 /cumm	50-450/cumm
Total RBC Count	4.74 m/ul	M: 4.5-6.5, F:3.8-5.8 m/ul
HCT/PCV	39.5 %	M: 40-54%, F:37-47%
MCV	83.3 fL	76 - 94 fL
MCH	30.2 pg	27 - 32 pg
MCHC	36.2 g/dL	29 - 34 g/dL
RDW	12.9 %	11 - 16 %
PDW	16.7 fL	35 - 56 fL
Total Platelete Count (PC)	240000 /cumm	150,000-450,000/cumm
MPV	10.1 fL	7.0 - 11.0 fL
PCT	0.126 %	0.1 - 0.2 %
Bleeding Time(BT)	%	10 - 18 %
Clotting Time(CT)	%	0.1- 0.2 %



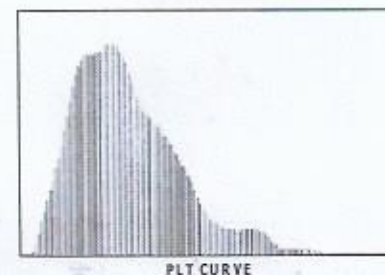

[Signature]

Checked By
Medical Technologist

[Signature]

Dr. Sumaiya Khatun
MBBS,MD(Gold Medalist) (BSMMU)
Associate Professor
Dept. Of Microbiology
East West Medical College & Hospital.



Bill No	DIA23050434	Received Date	14/05/2023
Patient's Name	MD. WAHIDUL ISLAM KHAN		
Patient's Age	41Y 10M 5D	Patient's Sex	Male
Ref. by	Dr. Mir Md. Raihan MBBS,(DU),CCD(BIRDEM),PGT(Eye),DFM		CDC NO:C/O/4087
Sample	Blood		

BIOCHEMISTRY REPORT

Test Name	Result	Reference Range
Random Blood Sugar (RBS)	5.7 mmol/l	4.2 – 6.4 mmol/l
Serum Bilirubin (Total)	0.7 mg/dl	0.2 - 1.1 mg/dl
Serum AST (SGOT)	32 U/L	Up to 37 U/L
HbA1C	5.3 %	4.2 - 6.7 %

REMARKS (IF ANY)

IN VIEW OF THE LIVER FUNCTION TEST RESULT, HIS BLOOD IS FREE FROM TOXIC EFFECT OF CHEMICALS.

Checked By

Medical Technologist
Radical Hospitals Ltd.

Dr. Sumaiya Khatun
M BBS, MD (Microbiology)
Associate Professor
Dept. of Microbiology
East West Medical College and Hospital

Bill No	DIA23050434	Received Date	14/05/2023
Patient's Name	MD. WAHIDUL ISLAM KHAN		
Patient's Age	41Y 10M 5D	Patient's Sex	Male
Ref. by	Dr. Mir Md. Raihan MBBS,(DU),CCD(BIRDEM),PGT(Eye),DFM		
Sample	BLOOD	CDC NO:C/O/4087	

SEROLOGICAL REPORT

HIV 1 & 2 (Method : (ICT)	Negative
VDRL	Non-reactive
HBsAg (Method : (ICT)	Negative

BLOOD GROUPING Result	
ABO Blood Group	"B" (+ve)
Rh(D)Factor	Positive

Checked By

[Signature]

Medical Technologist
Radical Hospitals Ltd.

[Signature]

Dr. Sumaiya Khatun
MBBS, MD (Microbiology)
Associate Professor
Dept. of Microbiology
East West Medical College and Hospital

Bill No	DIA23050434	Received Date	14/05/2023
Patient's Name	MD. WAHIDUL ISLAM KHAN		
Patient's Age	41Y 10M 5D	Patient's Sex	Male
Ref. by	Dr. Mir Md. Raihan MBBS, (DU), CCD(BIRDEM), PGT(Eye), DFM CDC NO:C/O/4087		
Sample	URINE		

URINE ROUTINE EXAMINATION

PHYSICAL EXAMINATIONMICROSCOPIC EXAMINATION

Quantity	Sufficient	CELLS / HPF	
Color	Straw	R B C	Nil
Appearance	Clear	Pus Cells	1-3/HPF
Sediment	Nil	Epithelial	1-2/HPF

CHEMICAL EXAMINATIONCASTS / LPF

Reaction	Acidic	R B C	Nil
Albumin	NIL	W B C	Nil
Sugar	NIL	Epithelial	Nil
Ex.Phosphate	Nil	Granular	Nil
		Hyaline	Nil

ON REQUESTCRYSTALS & OTHERS

Bile Salt	Not Done	Urates	Nil
Bile Pigment	Not Done	Uric Acid	Nil
Ketones	Not Done	Calcium oxalate	Nil
Urobilinogen	Not Done	Amor. Phos	Nil
B.J. Protein	Not Done	Hippurate crystal	NIL

Checked By



Medical Technologist
Radical Hospitals Ltd.

Dr. Sumaiya Khatun
MBBS, MD (Microbiology)
Associate Professor
Dept. of Microbiology

East West Medical College and Hospital

Bill No	DIA23050434	Received Date	14/05/2023
Patient's Name	MD. WAHIDUL ISLAM KHAN		
Patient's Age	41Y 10M 5D	Patient's Sex	Male
Ref. by	Dr. Mir Md. Raihan MBBS,(DU),CCD(BIRDEM),PGT(Eye),DFM		CDC NO:C/O/4087
Sample	Urine		

DRUG ABUSE TEST

METHOD: Immunochromatographic Assay (Rapid one Step Test)

Test Name	Result
Drug Level of Urine	
Cocaine	Negative
Morphine	Negative
Marijuana	Negative
Barbiturates	Negative
Amphetamines	Negative
Phencyclidine	Negative
Alcohol	Negative
Benzodiazepines	Negative
Methadone	Negative
Propoxyphene	Negative

Checked By



Medical Technologist
Radical Hospitals Ltd.


Dr. Sumaiya Khatun
MBBS, MD (Microbiology)
Associate Professor
Dept. of Microbiology

East West Medical College and Hospital

Bill No	DIA23050434	Received Date	14/05/2023
Patient's Name	MD. WAHIDUL ISLAM KHAN	Delivery Date	21/05/2023
Patient's Age	41Y 10M 5D	Patient's Sex	Male
Ref. by	Dr. Mir Md. Raihan MBBS,(DU),CCD(BIRDEM),PGT(Eye),DFM	CDC NO:C/O/4087	
Sample	BLOOD		

QuantiFERON-TB Gold (TB-IGRA)TEST REPORT

Investigation	Result
QuantiFERON -TB Gold(TB-IGRA)	Negative

Method : ELISA

Interpretation:

1. In this sample positive control (P) is 536.3, Negative control (N) is 7.20, Patient value (T) is 7.37 pg/ml. Result calculation are done according to WANTA TB -IGRA test protocol.
2. This assay can not be differentiate between latent infection and active tuberculosis.
3. False negative may be obtained if sample is taken prior to development of immune response.
4. Negative result does not preclude the possibility of mycobacterium tuberculosis infection.

-----End of Report -----

Checked By

Medical Technologist
Radical Hospitals Ltd.

Dr. Sunfarya Khatun
MBBS, MD (Microbiology)
Associate Professor
Dept. of Microbiology
East West Medical College and Hospital

**DEPARTMENT OF RADIOLOGY & IMAGING**

ID. No. : 23050434 Receive: 14/05/2023 Print: 14/05/2023
Patient's Name : MD WAHIDUL ISLAM KHAN
Age : 41 Yrs Sex : M
Refd. by : Dr. Mir Md. Raihan MBBS, (DU), CCD (BIRDEM), PGT (Eye), DFM

X-RAY OF CHEST (DIGITAL)

Diaphragm : Both hemidiaphragm are normal in position.
C-P angles are clear.

Heart : Normal in T.D.

Lung : Lung fields are clear.

Bony thorax : Reveals no abnormality.

Comments : Normal chest skiagram.

Prof. Dr. Md. Mojibor Rahman
MBBS, DMRD (Radiology & Imaging)
Head of the Department (Radiology & Imaging)
Sylhet Women's Medical College Hospital

ID: 230508

14-05-2023 15:52:35

Prof. Wainwright
Male 41 Years *Khan*

HR : 84 bpm
P : 124 ms
PR : 160 ms
QRS : 90 ms
QT/QTc : 350/414 ms
P/QRS/T : 46/42/26 °
RV5/SV1 : 1.863/0.905 mV

Diagnosis Information:

Sinus rhythm
Normal ECG

Report Confirmed by:



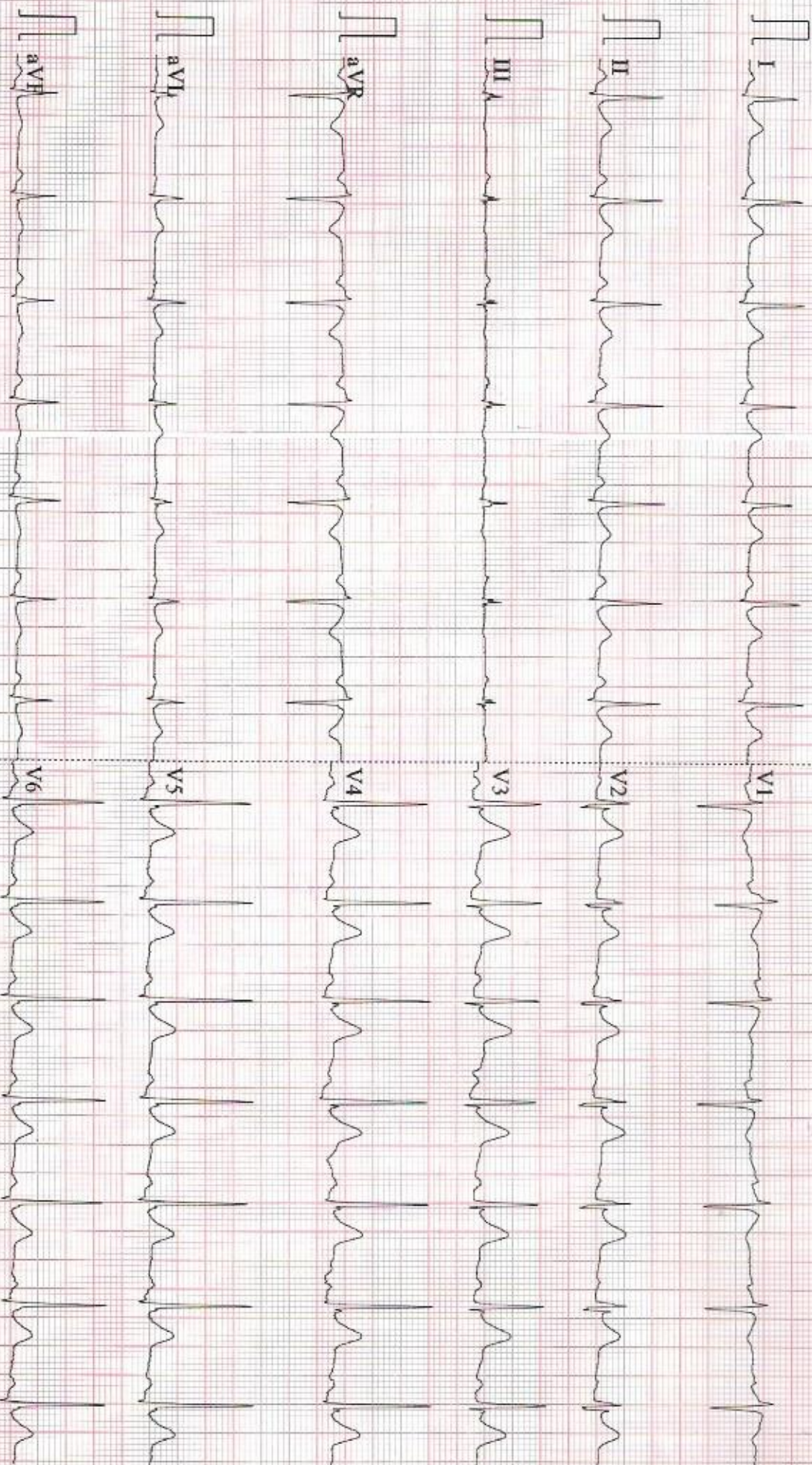

REF: MV. SUMMIT LNG

DATE: 14/05/2023

M/S. HAQUE & SONS LTD.
RUMMANA HAQUE TOWER
1267/A, GOSHAIL DANGA
AGRABAD C/A, CHITTAGONG.

EYE EXAMINATION REPORT

NAME:	MD WAHIDUL ISLAM KHAN	RANK: CH.OFF	CDC NO: C/O/4087
-------	-----------------------	--------------	------------------

VISUAL ACUITY:

RIGHT

LEFT

UNAIDED

6/6

6/6

AIDED

COLOUR VISION: NORMAL / BLIND

OPINION : UNFIT / FIT FOR EMPLOYMENT ON BOARD


Dr. Mir Md. Raihan
MBBS, PGT (Ophthalmology)
Assistant Registrar (EX)
East west Medical College & Hospital