



HAQUE & SONS LTD.

Rumana Haque Tower, 1267/A, Goshaildanga, Agrabad C/A, Chattogram, Bangladesh.

Tel : +880 31 716214-6, Fax : +880 31 710530



Accredited By : BMDC
Accreditation No. A 55144

PATIENT CONTROL NUMBER:
H2350

MEDICAL EXAMINATION CERTIFICATE

SURNAME HOSSAIN	FIRST NAME MD	MIDDLE NAME IBRAHIM
PLACE AND DATE OF BIRTH FENI 12-Nov-1996	PASSPORT NUMBER B00567938	SEAMAN'S BOOK NUMBER CO10411
NATIONALITY : BANGLADESHI	SEX : ☒ Male ☐ Female	VESSEL TYPE : CHEM. TANKER TRADING AREA : WORLD WIDE
PERMANENT HOME ADDRESS : C/O/ NAYEB BARI, VILL. SOLIA, WARD NO. 04, P.O. SHOLIA, P.S. PARSHURAM, DIST. FENI, BANGLADESH.		CONTACT NUMBER : 01521-320247 (SELF)/015
		RANK : JR 3RD OFFICER

Have you ever had any of the following conditions?

Condition	YES	NO	Condition	YES	NO
1 Eye/vision problem	☐	☒	18 Sleep problems	☐	☒
2 High blood pressure	☐	☒	19 Do you smoke?	☐	☒
3 Heart/vascular disease	☐	☒	20 Operation/surgery	☐	☒
4 Heart surgery	☐	☒	21 Epilepsy/seizures	☐	☒
5 Varicose veins	☐	☒	22 Dizziness/fainting	☐	☒
6 Asthma/bronchitis	☐	☒	23 Loss of consciousness	☐	☒
7 Blood disorder	☐	☒	24 Psychiatric problems	☐	☒
8 Diabetes	☐	☒	25 Depression	☐	☒
9 Thyroid problem	☐	☒	26 Attempted suicide	☐	☒
10 Digestive disorder	☐	☒	27 Loss of memory	☐	☒
11 Kidney problem	☐	☒	28 Balance problem	☐	☒
12 Skin problem	☐	☒	29 Severe headaches	☐	☒
13 Allergies	☐	☒	30 Ear/nose/throat problems	☐	☒
14 Infectious/contagious diseases	☐	☒	31 Restricted mobility	☐	☒
15 Hernia	☐	☒	32 Back problems	☐	☒
16 Genital disorders	☐	☒	33 Amputation	☐	☒
17 Pregnancy	☐	☒	34 Fractures/dislocations	☐	☒

If any of the above questions were answered "yes", please give details.

Additional questions

Question	YES	NO
35 Have you ever been signed off as sick or repatriated from a ship?	☐	☒
36 Have you ever been hospitalised?	☐	☒
37 Have you ever been declared unfit for sea duty?	☐	☒
38 Has your medical certificate ever been restricted or revoked?	☐	☒
39 Are you aware that you have any medical problems, diseases or illnesses?	☐	☒
40 Do you feel healthy and fit to perform the duties of your designated position/occupation?	☒	☐
41 Are you allergic to any medications?	☐	☒

Comments:

FIT FOR DUTY ON BOARD SHIP

42 Are you taking any non-prescription or prescription medications?	☐	☒
---	--------------------------	-------------------------------------

If yes, please list the medications taken and the purpose(s) and dosage(s)

I hereby authorize the release of all my previous medical records from any health professionals, health institutions and public authorities to Dr. Mir Md. Raihan (approved medical practitioner) I also certify that my history contained above is true and any false statement will disqualify me from my employment, benefits and claims.

[Signature]

Signature of Seafarer

MEDICAL EXAMINATION

Weight 76 kg	Height (cm) 172	BMI 25.3	Blood Pressure: Systolic 110 mm	Diastolic 80 mm	PULSE: 78 bpm																								
<table border="1"> <thead> <tr> <th colspan="2">Ear</th> <th colspan="4">Hearing by Audiometry</th> <th colspan="2">Hearing by Whisper Test</th> </tr> <tr> <th>Right</th> <th>Left</th> <th>500</th> <th>1000</th> <th>2000</th> <th>3000</th> <th>Adequate</th> <th>Inadequate</th> </tr> </thead> <tbody> <tr> <td>☐ Adequate ☐ Inadequate</td> <td>☐ Adequate ☐ Inadequate</td> <td></td> <td></td> <td></td> <td></td> <td>☒ Adequate ☐ Inadequate</td> <td>☐ Adequate ☐ Inadequate</td> </tr> </tbody> </table>						Ear		Hearing by Audiometry				Hearing by Whisper Test		Right	Left	500	1000	2000	3000	Adequate	Inadequate	☐ Adequate ☐ Inadequate	☐ Adequate ☐ Inadequate					☒ Adequate ☐ Inadequate	☐ Adequate ☐ Inadequate
Ear		Hearing by Audiometry				Hearing by Whisper Test																							
Right	Left	500	1000	2000	3000	Adequate	Inadequate																						
☐ Adequate ☐ Inadequate	☐ Adequate ☐ Inadequate					☒ Adequate ☐ Inadequate	☐ Adequate ☐ Inadequate																						
Hearing meets the standards as laid down in STCW Code Section A-1/9 ? YES ☒ NO ☐																													

Visual acuity				Visual fields	
Unaided		Aided		Normal	Defective
Right eye	Left eye	Right eye	Left eye		
Distant	6/6	6/6		☒	☐
Near				☒	☐

Visual acuity meets the standard laid down in STCW Code Section A-1/9
 Colour vision as per STCW CODE Section A-1/9: ☒ Normal ☐ Doubtful ☐ Defective

 Date of last colour vision test: Date (day/month/year) 12 MAY 2023

	Normal	Abnormal		Normal	Abnormal
Head	☒	☐	Varicose veins	☒	☐
Sinuses, nose, throat	☒	☐	Vascular (inc. pedal pulses)	☒	☐
Mouth/teeth	☒	☐	Abdomen and viscera	☒	☐
Ears (general)	☒	☐	Hernia	☒	☐
Tympanic membrane	☒	☐	Anus (not rectal exam)	☒	☐
Eyes	☒	☐	G-U system	☒	☐
Ophthalmoscopy	☒	☐	Upper and lower extremities	☒	☐
Pupils	☒	☐	Spine (C/S, T/S and L/S)	☒	☐
Eye movement	☒	☐	Neurologic (full brief)	☒	☐
Lungs and chest	☒	☐	Psychiatric	☒	☐
Breast examination	☒	☐	General appearance	☒	☐
Heart	☒	☐	Skin	☒	☐

RESULTS OF ANCILLARY EXAMINATIONS

Chest X-Ray	<u>NAD</u>	BIO CHEMICAL (LIVER FUNCTION TEST)	Marijuana	☐ Positive ☒ Negative
ECG	<u>NAD</u>	BILIRUBIN	Alcohol Test	☐ Positive ☒ Negative
BLOOD R/E		SGPT	URINE R/E	<u>NAD</u>
DC (differential count)	<u>NAD</u>	SGOT	OTHERS	
HAEMOGLOBIN (HGB)	<u>15.7</u>	DRUG AND ALCOHOL TEST		
ESR (WESTERGREN)	<u>0.8</u>	Morphine	☐ Positive ☒ Negative	HBsAg
WBC	<u>9.200</u>	Amphetamine	☐ Positive ☒ Negative	HIV / AIDS Test
BLOOD GLUCOSE LEVEL		Phencyclidine	☐ Positive ☒ Negative	VDRL
RANDOM	<u>5.0</u>	Barbiturates	☐ Positive ☒ Negative	Blood Type
HBA1C	<u>4.8%</u>	Cocaine	☐ Positive ☒ Negative	Psychological Exam
				Others (KUB Ultrasound)

Hereby I declare that I am in knowledge of the contents of the Physical examinations:

 Signature of Seafarer [Signature]

 Name of Seafarer MD IBRAHIM HOSSAIN

 Date 12 MAY 2023

Assessment of fitness for service at sea:

On the basis of the examinee's personal declaration, my clinical examination and the diagnostic test results recorded above, I declare the examinee medically:

☒ Fit for lookout duties ☐ Not fit for lookout duties

	Deck service	Engine service	Catering service	Other services
Fit	☒	☒	☒	☒
Unfit	☐	☐	☐	☐

☒ Without restrictions ☐ With restrictions

Is the Seafarer free from any medical conditions likely to be aggravated by service at sea or to render the seafarer unfit for such service or to endanger the health of other persons on board?

Yes ☒	No ☐
---	-----------------------------

Describe restrictions (e.g., specific position, type of ship, trade area):

Action taken by medical examiner (e.g., referral):

 Fitness Date: 12 MAY 2023

Valid Until:

11 MAY 2025

Name and Signature of Authorized Physician

DR. MIR. MD. RAHMAN

In Accordance with Medical Examination (Seafarers) Convention 1958 (No. 178) and STCW 1978/1996 as Amended, MLC 2006

BMDC A-55144, MMC-BGD-016

DG Shipping Bangladesh Approved

 General Physician
 Radical Hospitals Limited.

MEDICAL CERTIFICATE FOR PERSONNEL SERVICE ON BOARD

SURNAME: HOSSAIN		GIVEN NAME (S): MD IBRAHIM	
DATE OF BIRTH: DAY 12 MONTH 11 YEAR 1996		PLACE OF BIRTH CITY FENI COUNTRY BANGLADESH	SEX MALE FEMALE
POSITION ON BOARD: MASTER DECK OFFICER ENGINEERING OFFICER RADIO OPERATOR RATING		MAILING ADDRESS OF APPLICANT: C/O/ NAYEB BARI, VILL. SOLIA, WARD NO. 04, P.O. SHOLIA, P.S. PARSHURAM, DIST. FENI, BANGLADESH. BANGLADESH.	

DECLARATION OF THE AUTHORIZED PHYSICIAN

VISION		COLOR TEST TYPE	HEARING
	WITHOUT GLASSES	WITH GLASSES	
RIGHT EYE	6/6	—	RIGHT EAR
LEFT EYE	6/6	—	LEFT EAR

COLOR TEST TYPE:
 BOOK ☒
 LANTERN ☒
 YELLOW ☒ RED ☒
 GREEN ☒ BLUE ☒

Confirmation that identification documents were checked at the point of examination: YES ☒ NO ☐

Hearing meets the standards in STCW Code, Section A-1/9? YES ☒ NO ☐ NOT APPLICABLE ☐

Unaided hearing satisfactory? YES ☒ NO ☐

Visual acuity meets standards in STCW Code, Section A-1/9? YES ☒ NO ☐

Colour vision meets standards in STCW Code, Section A-1/9? YES ☒ NO ☐

(the visual test it is required every six years)

Date of the last colour vision test: (Day/Month/Year) 12 MAY 2023

Are glasses or contact lenses necessary to meet the required vision standards? YES ☐ NO ☒

Able for watchkeeping? YES ☒ NO ☐

Is applicant taking any non-prescription or prescription medications? YES ☐ NO ☒

Is the seafarer free from any medical condition likely to be aggravated by service at sea or to render the seafarers unfit for such service or to endanger the health of other persons on board? YES ☒ NO ☐

Hereby I declare that I am in knowledge of the contents of the Physical Examination.

	 MD IBRAHIM HOSSAIN	12-May-2023
Signature of Applicant	Name of Applicant	Date

CIRCLE APPROPRIATE CHOICE: (HE / SHE) IS FOUND TO BE (FIT / NOT FIT) FOR DUTY AS A (MASTER / DECK OFFICER / ENGINEERING OFFICER / RADIO OPERATOR / RATING) (WITHOUT ANY / WITH THE FOLLOWING) RESTRICTIONS:

FIT FOR DUTY ON BOARD SHIP

NAME AND DEGREE OF PHYSICIAN: DR. MIR MD. RAIHAN; M.B.B.S.(D.U.), REG. NO. A-55144	
ADDRESS: REDICAL HOSPITALS LIMITED, 35, SHAH MAKHDUM AVENUE, SECTOR-12, UTTARA, DHAKA-1230, BANGLADESH.	
NAME OF PHYSICIAN'S CERTIFYING AUTHORITY: DG SHIPPING BANGLADESH	
DATE OF ISSUE PHYSICIAN'S CERTIFICATE: 06-05-2014	
SIGNATURE OF PHYSICIAN: 	 STAMP OF PHYSICIAN: 

EXPIRY DATE OF CERTIFICATE: 11 MAY 2025	DATE: 12 MAY 2023

This certificate is issued in compliance with the requirements

of the STCW Convention, 1978, as amended and the Maritime Labour Convention, 2006.

DR. MIR MD. RAIHAN
 MBBS (DU), DPM, CCD (Bardem), PGT (Ophth)
 BMDC A-55144, MMC-BGD-016
 DG Shipping Bangladesh Approved
 General Physician
 Radical Hospitals Limited

Id No : 0367 **Date** : 12-May-2023 **D.Date** : 12-May-2023
Patient's Name : MD IBRAHIM HOSSAIN **Age** : 26Y 6M 0D **Gender** : Male
Specimen : Blood
Doctor Name : Dr. Mir Md. Raihan MBBS,(DU),CCD(BIRDEM),PGT(Eye),DFM CDC NO: C/O/ 10411

Haematology Report

(Relevant estimations were carried out by Mythic-One Auto Haematology Analyzer & checked manually)

Parameter Name	Results	Reference Range
Hemoglobin (Hb)	15.7 gm/dl	M:13-18 gm/dl. F:11.5-16.5 gm/dl. Child:10-13 gm/dl.
ESR(Westergreen)	08 mm/1st hr	Infant: (One year):8-10 gm/dl. Male:0-10, F:0-20 mm/1st hr.
Total WBC Count(TC)	9,200 /cumm	Adult: 4000 - 11000/cumm. Children: 5,000-15,000/cumm Infant(One Year): 6,000-18,000/cumm
Differential WBC Count (DC)		
Neutrophils	65 %	Child: 25-66 %, Adult: 40-75 %
Lymphocytes	30 %	Child: 52-62 %, Adult: 20-50 %
Monocytes	03 %	Child: 03-07 %, Adult: 02-10 %
Eosinophils	02 %	Child: 01-03 %, Adult: 01-06 %
Basophils	00 %	Adult: 00-01 %
Total Cir. Eosinophils	184 /cumm	50-450/cumm
Total RBC Count	5.36 m/ul	M: 4.5-6.5, F:3.8-5.8 m/ul
HCT/PCV	41.3 %	M: 40-54%, F:37-47%
MCV	77.1 fL	76 - 94 fL
MCH	29.3 pg	27 - 32 pg
MCHC	38.0 g/dL	29 - 34 g/dL
RDW	14.2 %	11 - 16 %
PDW	15.9 fL	35 - 56 fL
Total Platelete Count (PC)	2,38,000 /cumm	150,000-450,000/cumm
MPV	7.9 fL	7.0 - 11.0 fL
PCT	0.188 %	0.1 - 0.2 %
Bleeding Time(BT)	%	10 - 18 %
Cloting Time(CT)	%	0.1- 0.2 %



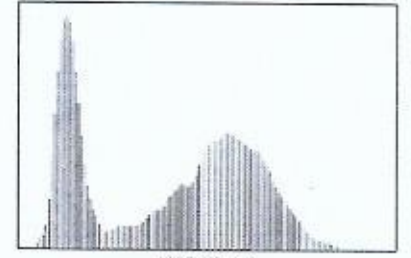

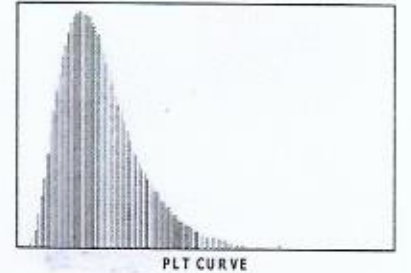

Checked By
Medical Technologist

Dr. Sumaiya Khatun
MBBS,MD(Gold Medalist) (BSMMU)
Associate Professor
Dept. Of Microbiology
East West Medical College & Hospital.



Bill No	DIA23050367	Received Date	12/05/2023
Patient's Name	MD IBRAHIM HOSSAIN		
Patient's Age	26Y 6M 0D	Patient's Sex	Male
Ref. by	Dr. Mir Md. Raihan MBBS,(DU),CCD(BIRDEM),PGT(Eye),DFM		CDC NO:C/O/10411
Sample	BLOOD		

BIOCHEMISTRY REPORT

Test Name	Result	Reference Range
Random Blood Sugar (RBS)	5.0 mmol/l	4.2 – 6.4 mmol/l
Serum Bilirubin (Total)	0.9 mg/dl	0.2 - 1.1 mg/dl
Serum AST (SGOT)	21 U/L	Up to 37 U/L
Serum ALT (SGPT)	33 U/L	Up to 40 U/L
HbA1C	4.8 %	4.2 - 6.7 %

REMARKS (IF ANY)

IN VIEW OF THE LIVER FUNCTION TEST RESULT, HIS BLOOD IS FREE FROM TOXIC EFFECT OF CHEMICALS.

Checked By

Medical Technologist
Radical Hospitals Ltd.

Dr. Sumaiya Khatun
M BBS, MD (Microbiology)
Associate Professor
Dept. of Microbiology
East West Medical College and Hospital

Bill No	DIA23050367	Received Date	12/05/2023
Patient's Name	MD IBRAHIM HOSSAIN		
Patient's Age	26Y 6M 0D	Patient's Sex	Male
Ref. by	Dr. Mir Md. Raihan MBBS,(DU),CCD(BIRDEM),PGT(Eye),DFM CDC NO:C/O/10411		
Sample	BLOOD		

SEROLOGYCAL REPORT

HIV 1 & 2 (Method : (ICT)	Negative
VDRL	Non-reactive
HBsAg (Method : (ICT)	Negative

BLOOD GROUPING Result

ABO Blood Group	"B" (+ve)
Rh(D)Factor	Positive

Checked By

Medical Technologist
 Radical Hospitals Ltd.


  Dr. Sumaiya Khatun
 MBBS, MD (Microbiology)
 Associate Professor
 Dept. of Microbiology
 East West Medical College and Hospital

Bill No	DIA23050367	Received Date	12/05/2023
Patient's Name	MD IBRAHIM HOSSAIN		
Patient's Age	26Y 6M 0D	Patient's Sex	Male
Ref. by	Dr. Mir Md. Raihan MBBS,(DU),CCD(BIRDEM),PGT(Eye),DFM CDC NO:C/O/10411		
Sample	urine		

URINE ROUTINE EXAMINATION**PHYSICAL EXAMINATIONMICROSCOPIC EXAMINATION**

Quantity	Sufficient	CELLS / HPF	
Color	Straw	R B C	Nil
Appearance	Clear	Pus Cells	0-2/HPF
Sediment	Nil	Epithelial	2-3/HPF

CHEMICAL EXAMINATIONCASTS / LPF

Reaction	Acidic	R B C	Nil
Albumin	NIL	W B C	Nil
Sugar	NIL	Epithelial	Nil
Ex.Phosphate	Nil	Granular	Nil
		Hyaline	Nil

ON REQUESTCRYSTALS & OTHERS

Bile Salt	Not Done	Urates	Nil
Bile Pigment	Not Done	Uric Acid	Nil
Ketones	Not Done	Calcium oxalate	Nil
Urobilinogen	Not Done	Amor. Phos	Nil
B.J. Protein	Not Done	Hippurate crystal	NIL

Checked By


  Medical Technologist
 Radical Hospitals Ltd.


  Dr. Sumaiya Khatun
 MBBS, MD (Microbiology)
 Associate Professor
 Dept. of Microbiology
 East West Medical College and Hospital

Bill No	DIA23050367	Received Date	12/05/2023
Patient's Name	MD IBRAHIM HOSSAIN		
Patient's Age	26Y 6M 0D	Patient's Sex	Male
Ref. by	Dr. Mir Md. Raihan MBBS,(DU),CCD(BIRDEM),PGT(Eye),DFM		CDC NO:C/O/10411
Sample	Urine		

DRUG ABUSE TEST

METHOD: Immunochromatographic Assay (Rapid one Step Test)

Test Name	Result
-----------	--------

Drug Level of Urine

Cocaine	Negative
Morphine	Negative
Marijuana	Negative
Barbiturates	Negative
Amphetamines	Negative
Phencyclidine	Negative
Alcohol	Negative
Benzodiazepines	Negative
Methadone	Negative
Propoxyphene	Negative

Checked By

Medical Technologist
Radical Hospitals Ltd.

Dr. Sumaiya Khatun
MBBS, MD (Microbiology)
Associate Professor
Dept. of Microbiology
East West Medical College and Hospital

DEPARTMENT OF RADIOLOGY & IMAGING

ID. No. : 23050367 Receive: 12/05/2023 Print: 12/05/2023
Patient's Name : MD IBRAHIM HOSSAIN
Age : 27 Yrs Sex : M
Refd. by : Dr. Mir Md. Raihan MBBS, (DU), CCD (BIRDEM), PGT (Eye), DFM

X-RAY OF CHEST (DIGITAL)

Diaphragm : Both hemidiaphragm are normal in position.
C-P angles are clear.

Heart : Normal in T.D.

Lung : Lung fields are clear.

Bony thorax : Reveals no abnormality.

Comments : Normal chest skiagram.



Prof. Dr. Md. Mojibor Rahman
MBBS, DMRD (Radiology & Imaging)
Head of the Department (Radiology & Imaging)
Sylhet Women's Medical College Hospital

ID: 143
mohammad ibrahim
Male Years

12-05-2023 12:30:04 PM

HR	: 57	bpm
P	: 114	ms
PR	: 150	ms
QRS	: 96	ms
QT/QTc	: 404/394	ms
P/QRS/T	: 4/52/25	°
RV5/SV1	: 1.529/0.626	mV

Diagnosis Information:
Sinus bradycardia
Normal ECG except for rate

Report Confirmed by:



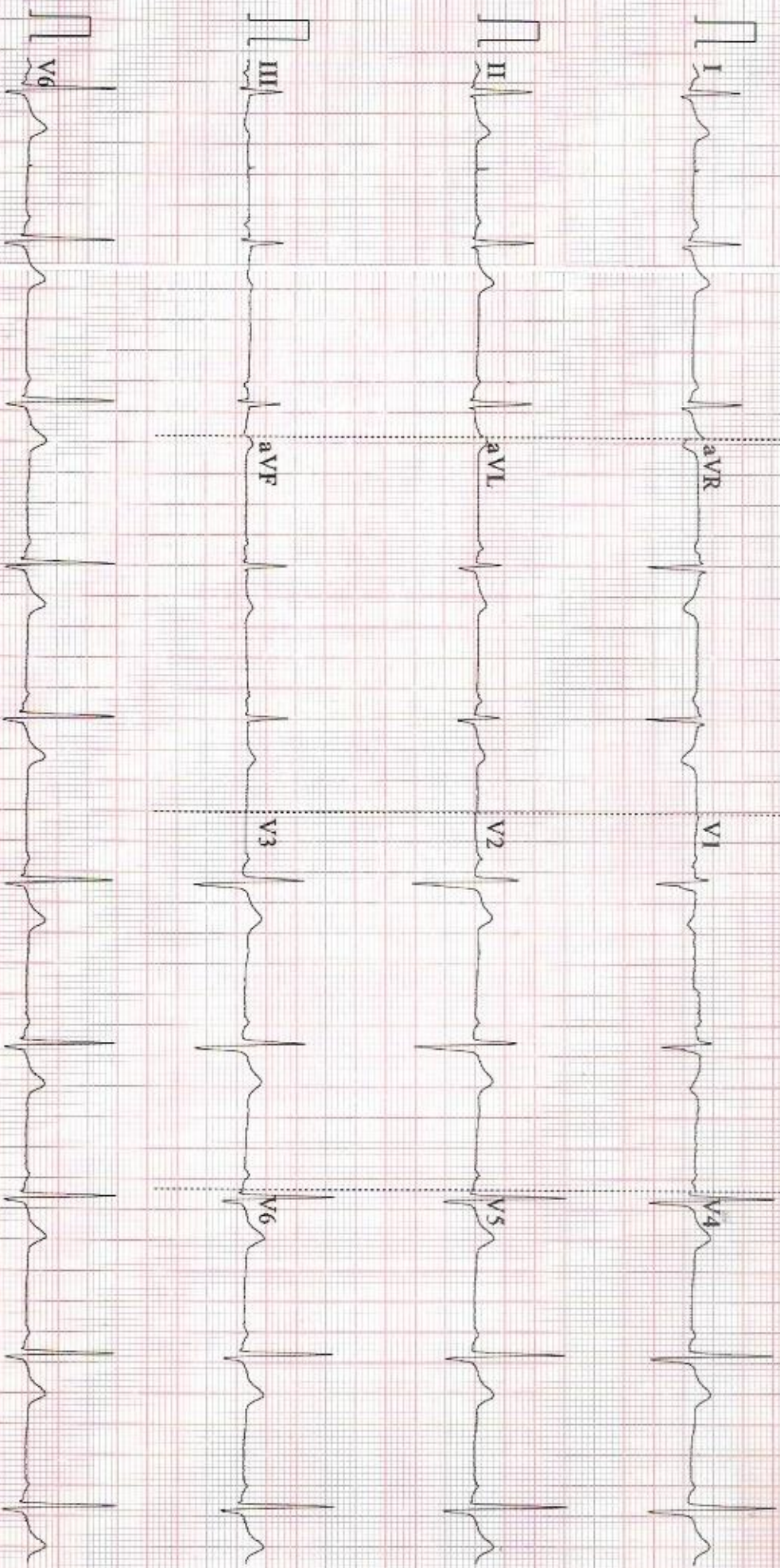

REF: MT. AZALEA GALAXY

DATE: 12/05/2023

M/S. HAQUE & SONS LTD.
RUMMANA HAQUE TOWER
1267/A, GOSHAIL DANGA
AGRABAD C/A, CHITTAGONG.

EYE EXAMINATION REPORT

NAME: MD IBRAHIM HOSSAIN

RANK: JR 3RD OFF

CDC NO: C/O/10411

VISUAL ACUITY:

RIGHT

LEFT

UNAIDED

6/6

6/6

AIDED

COLOUR VISION: NORMAL / BLIND

OPINION : UNFIT / FIT FOR EMPLOYMENT ON BOARD



Dr. Mir Md. Raihan
MBBS, PGT (Ophthalmology)
Assistant Registrar (EX)
East west Medical College & Hospital

Patient ID	23050367	Voucher No	
Test Name	USG OF KUB	Delivery Date	12/05/2023
Patient Name	MD. IBRAHIM HOSSAIN		
Age	27 Yrs	Sex	Male
Refd. By	Dr. Mir Md. Raihan MBBS,(DU),CCD(BIRDEM),PGT(Eye),DFM		

THANK YOU FOR THE COURTESY OF THIS REFERRAL

RT KIDNEY: - Is normal in size regular in shape and position. Bipolar length –(8.0x3.4)cm. The cortical echogenicity are normal with clear cortico–medullar differentiation. The cortical thicknesses are normal. The renal sinus shows normal echogenicity and thickness.
P-C systems are not dilated.

LT KIDNEY: - Is normal in size regular in shape and position. Bipolar length – (8.0x4.0)cm. The cortical echogenicity are normal with clear cortico–medullar differentiation. The cortical thicknesses are normal. The renal sinus shows normal echogenicity and thickness.
P-C systems are not dilated.

URETER: There is no dilatation in both ureter.

URINARY BLADDER: Is well filled. Wall thickness is regular and within normal limit.
No intravesicle lesion is seen

PROSTATE: Normal in size, volume is 17.5cc, regular in shape. Echogenicity is homogenous. No area of calcification is seen.

COMMENT:Normal study.



Sonologist
Dr. Farzana Rahman
MBBS,CMU,DMU
PGT(Radiology &Imagine)

INTERNATIONAL CERTIFICATE OF VACCINATION OR REVACCINATION AGAINST CHOLERA

MD IBRAHIM HOSSAIN

This is to certify that
whose signature follows

Date of birth 12-11-1996 Sex Male

has on the date indicated been vaccinated or revaccinated against Cholera

Date	Signature and Professional status of vaccinator	Approved Stamp	
1	  Dr. Md. Rafiqul Islam M.B.B.S. A.M.C. (Part-1) Satarar's Medical Practitioner Approved By D.G. Shipping Dhaka Regd No : A 22539		

2			
3	  DR. MIR. MD. RAIHAN MBBS (DU), DPM, CCD (Birm), PGT (Cythi) BMDC A-55144, MMC-BGD-016 DG Shipping Bangladesh Approved General Physician Radical Hospitals Limited.		 4
5		5	6
6			
7		7	8
8			

Continued overleaf Suite our erso