

DATE: 04/05/2023

Ref No: 224

TO WHOM IT MAY CONCERN

THIS IS TO CERTIFY THAT HE IS MR. MD MAZHARUL HAQUE, AGE 60+ YEARS MALE, CDC NO: C/O/2736, PASSPORT NO: A07581884, SEAMAN CAME TO ME FOR MEDICAL CHECK-UP. ON PHYSICAL EXAMINATION AND ON RELEVANT INVESTIGATIONS HE IS MEDICALLY FIT TO CONTINUE SHIP JOB.

THIS IS FOR YOUR KIND INFORMATION AND TAKE NECESSARY ACTION PLEASE.



DR. MIR MD. RAIHAN
MBBS (DU), DFM, CCD
Reg. No. A-55144 (BMDC)
Reg. No. BGD-016 (MMC)
DG, Shipping Approved (BD)
General Physician
Radical Hospitals Limited.

Id No : 0040 **Date** : 02-May-2023 **D.Date** : 02-May-2023
Patient's Name : MD MAZHARUL HAQUE **Age** : 60Y 4M 29D **Gender** : Male
Specimen : Blood
Doctor Name : Dr. Mir Md. Raihan MBBS,(DU),CCD(BIRDEM),PGT(Eye),DFM CDC NO:C/O/2736

Haematology Report

(Relevant estimations were carried out by Mythic-One Auto Haematology Analyzer & checked manually)

Parameter Name	Results	Reference Range
Hemoglobin (Hb)	13.8 gm/dl	M:13-18 gm/dl. F:11.5-16.5 gm/dl. Child:10-13 gm/dl.
ESR(Westergreen)	07 mm/1st hr	Infant: (One year):8-10 gm/dl. Male:0-10, F:0-20 mm/1st hr.
Total WBC Count(TC)	9,500 /cumm	Adult: 4000 - 11000/cumm. Children: 5,000-15,000/cumm Infant(One Year): 6,000-18,000/cumm
Differential WBC Count (DC)		
Neutrophils	62 %	Child: 25-66 %, Adult: 40-75 %
Lymphocytes	33 %	Child: 52-62 %, Adult: 20-50 %
Monocytes	03 %	Child: 03-07 %, Adult: 02-10 %
Eosinophils	02 %	Child: 01-03 %, Adult: 01-06 %
Basophils	00 %	Adult: 00-01 %
Total Cir. Eosinophils	190 /cumm	50-450/cumm
Total RBC Count	5.20 m/ul	M: 4.5-6.5, F:3.8-5.8 m/ul
HCT/PCV	36.6 %	M: 40-54%, F:37-47%
MCV	70.4 fL	76 - 94 fL
MCH	26.5 pg	27 - 32 pg
MCHC	37.7 g/dL	29 - 34 g/dL
RDW	14.0 %	11 - 16 %
PDW	18.3 fL	35 - 56 fL
Total Platelete Count (PC)	2,10,000 /cumm	150,000-450,000/cumm
MPV	9.6 fL	7.0 - 11.0 fL
PCT	0.202 %	0.1 - 0.2 %
Bleeding Time(BT)	%	10 - 18 %
Cloting Time(CT)	%	0.1- 0.2 %



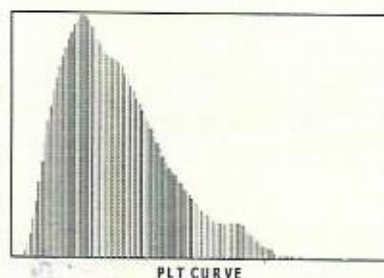

Checked By/
Medical Technologist

Dr. Sumaiya Khatun
MBBS,MD(Gold Medalist) (BSMMU)
Associate Professor
Dept. Of Microbiology
East West Medical College & Hospital.

Bill No	DIA23050040	Received Date	02/05/2023
Patient's Name	MD MAZHARUL HAQUE		
Patient's Age	60Y 4M 29D	Patient's Sex	Male
Ref. by	Dr. Mir Md. Raihan MBBS,(DU),CCD(BIRDEM),PGT(Eye),DFM		CDC NO: C/O/2736
Sample	BLOOD		

BIOCHEMISTRY REPORT

Test Name	Result	Reference Range
Random Blood Sugar (RBS)	6.2 mmol/l	4.2 – 6.4 mmol/l
Serum Bilirubin (Total)	0.9 mg/dl	0.2 - 1.1 mg/dl
Serum AST (SGOT)	33 U/L	Up to 37 U/L
HbA1C	4.8 %	4.2 - 6.7 %

REMARKS (IF ANY)

IN VIEW OF THE LIVER FUNCTION TEST RESULT, HIS BLOOD IS FREE FROM TOXIC EFFECT OF CHEMICALS

Checked By



Medical Technologist
Radical Hospitals Ltd.


Dr. Sumaiya Khatun
M BBS, MD (Microbiology)
Associate Professor
Dept. of Microbiology

East West Medical College and Hospital

Bill No	IDA23050040	Received Date	02/05/2023
Patient's Name	MD MAZHARUL HAQUE		
Patient's Age	60Y 4M 29D	Patient's Sex	Male
Ref. by	Dr. Mir Md. Raihan MBBS,(DU),CCD(BIRDEM),PGT(Eye),DFM CDC NO:C/O/2736		
Sample	BLOOD		

SEROLOGICAL REPORT

HIV 1 & 2 (Method : (ICT)	Negative
HBsAg (Method : (ICT)	Negative
VDRL	Non-reactive

BLOOD GROUPING Result

ABO Blood Group	"A" (+ve)
Rh(D)Factor	Positive

✓ Checked By

  Medical Technologist
 Radical Hospitals Ltd.


  Dr. Sumaiya Khatun
 MBBS, MD (Microbiology)
 Associate Professor
 Dept. of Microbiology
 East West Medical College and Hospital

Bill No	DIA23050040	Received Date	02/05/2023
Patient's Name	MD MAZHARUL HAQUE		
Patient's Age	60Y 4M 29D	Patient's Sex	Male
Ref. by	Dr. Mir Md. Raihan MBBS, (DU), CCD(BIRDEM), PGT(Eye), DFM		CDC NO: C/O/2736
Sample	URINE		

URINE ROUTINE EXAMINATION

PHYSICAL EXAMINATIONMICROSCOPIC EXAMINATION

Quantity	Sufficient	CELLS / HPF	
Color	Straw	R B C	Nil
Appearance	Clear	Pus Cells	2-4/HPF
Sediment	Nil	Epithelial	0-1/HPF

CHEMICAL EXAMINATIONCASTS / LPF

Reaction	Acidic	R B C	Nil
Albumin	NIL	W B C	Nil
Sugar	NIL	Epithelial	Nil
Ex.Phosphate	Nil	Granular	Nil
		Hyaline	Nil

ON REQUESTCRYSTALS & OTHERS

Bile Salt	Not Done	Urates	Nil
Bile Pigment	Not Done	Uric Acid	Nil
Ketones	Not Done	Calcium oxalate	Nil
Urobilinogen	Not Done	Amor. Phos	Nil
B.J. Protein	Not Done	Hippurate crystal	NIL

Checked By

Medical Technologist
Radical Hospitals Ltd.

Dr. Sumaiya Khatun
MBBS, MD (Microbiology)
Associate Professor
Dept. of Microbiology

East West Medical College and Hospital

DEPARTMENT OF RADIOLOGY & IMAGING

ID. No. : 23050040 Receive: 02/05/2023 Print: 02/05/2023
 Patient's Name : MD MAZHARUL HAQUE
 Age : 60 Yrs Sex : M
 Refd. by : Dr. Mir Md. Raihan MBBS,(DU),CCD(BIRDEM),PGT(Eye),DFM

X-RAY OF CHEST (DIGITAL)

Diaphragm : Both hemidiaphragm are normal in position.
 C-P angles are clear.

Heart : Normal in T.D.

Lung : Lung fields are clear.

Bony thorax : Reveals no abnormality.

Comments : Normal chest skiagram.



Prof. Dr. Md. Mojibor Rahman
 MBBS. DMRD (Radiology & Imaging)
 Head of the Department (Radiology & Imaging)
 Sylhet Women's Medical College Hospital

ID: 581
02-05-2023 11:53:45 AM
Mr. Mazharul Hossain
Male 60, Years

HR : 72 bpm
P : 126 ms
PR : 186 ms
QRS : 72 ms
QT/QTc : 366/401 ms
P/QRS/T : 56/60/77 °
RV5/SVI : 1.12/10.843 mV

Diagnosis Information:
Sinus rhythm
Septal T wave abnormality is nonspecific
Borderline ECG

Report Confirmed by:



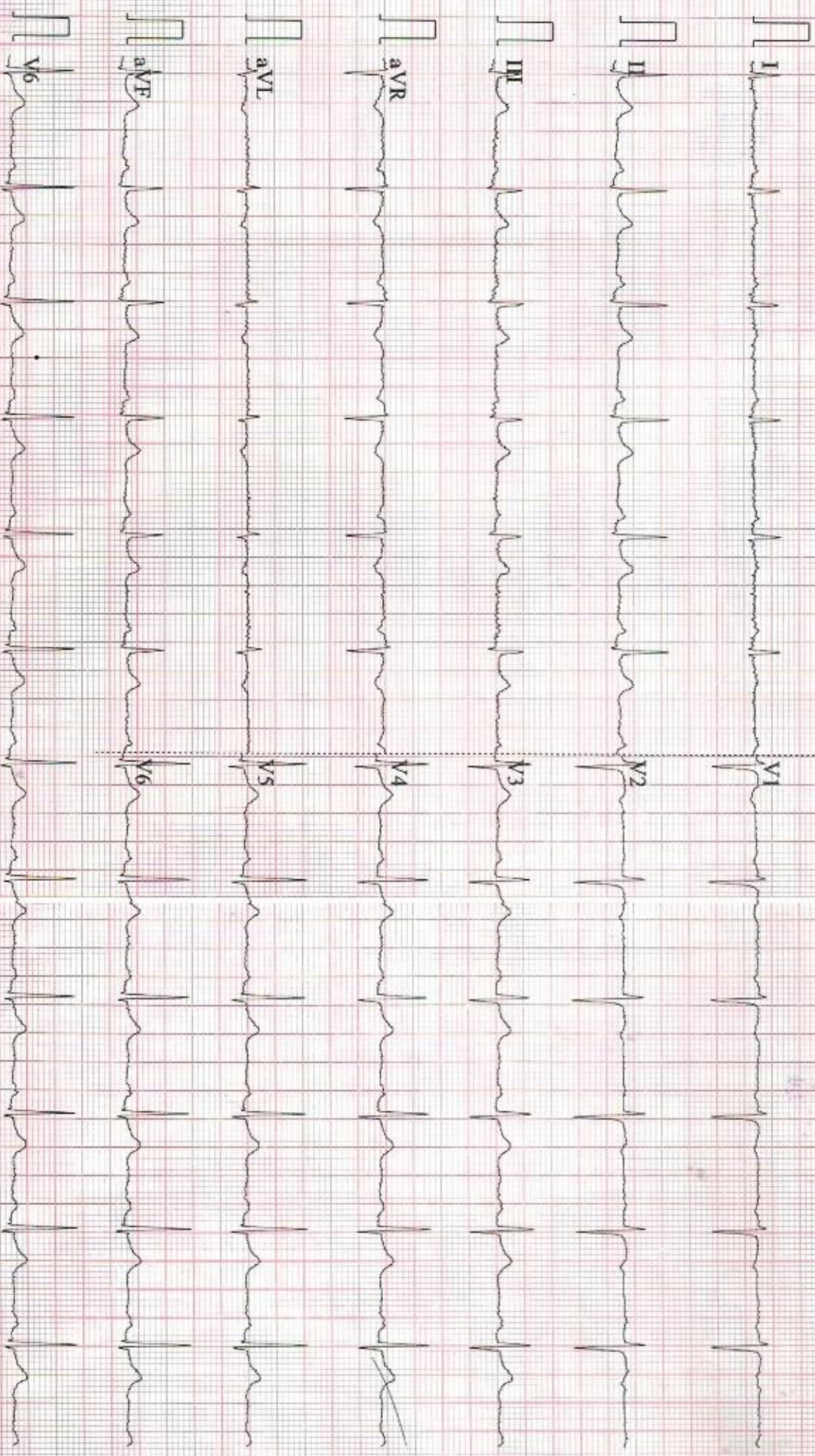

DEPARTMENT OF RADIOLOGY & IMAGING

ID. No. : 23050040 Receive: Print: 02/05/2023
Patient's Name : MD MAZHARUL HAQUE
Age : 60 YRS Sex : M
Refd. by : Dr. Mir Md. Raihan MBBS,(DU),CCD(BIRDEM),PGT(Eye),DFM

ELECTROCARDIOGRAM (E.C.G) REPORT

Rate : 72 b/min

Rhythm : Regular

P-Wave : Normal

P-R Interval : Normal

QRS Complex : Normal

ST. Segment : Is electric

T. Wave : Normal

Impression : Findings are within normal limit.



Dr. Debashish Paul

MBBS, MD (Cardiology)

Associate Professor

Department of Cardiology

Sylhet Women's Medical College Hospital

IBN SINA D. LAB & CONSULTATION CENTER, UTTARA

TREADMILL STRESS TEST



U9992691718

I.D. No	: U999269	Received date	: 3 May 2023	Printed date	: 3 May 2023 09:48PM
Name of Pt.	: MD MAZHARUL HAQUE	Age	: 60 y(s), 1 m(s)	Sex	: Male
Ref. By	: RADICAL HOSPITAL LTD				
Ref. By	: ETT				

Total Exercise Time	: 9:03 Min	Max.HR attained	: 170 Bpm.
% of max. pred. HR	: 106 %	Max. Pred HR	: 160 Bpm.
Maximum BP	: 140/90 mmhg.	Max. work load attained	: 12.0 METS
Indication	: Screening for IHD.		
Risk Factors	: Nil		
Reason for Termina.	: Attainment of THR.		
Test Profile	: BRUCE		
Symptoms	: Nil		

Summary Result ⇒ **NEGATIVE**

Comments:

- ☐ MD MAZHARUL HAQUE performed stress test in Bruce protocol for the evaluation of IHD (angina pectoris).
- ☐ Exercise capacity was good.
- ☐ Inotropic and chronotropic responses were normal.
- ☐ Stress test was terminated because of attainment of THR.
- ☐ ECG at rest shows no abnormality.
- ☐ ECG during exercise & recovery shows no significant ST depression.

Conclusion : Stress test is **NEGATIVE** for ECG evidence of provokable myocardial ischaemia.

Dr. Md. Aminur Razzaque

MBBS. MD (Cardiology) NICVD,

Assistant Professor (Cardiology), NICVD

Advance training on Echocardiography JROP (India)

Consultant, IBN SINA D.Lab & Consultation center, Uttara.

Bangladesh Eye Hospital Uttara Limited

PRESCRIPTION

PID	U4052023000068	Prescription No.	PRES002137801	Date	02-MAY-2023	
Name	MD. MAZHARUL HAQUE			Age	60YY,4MM,29DD	
Sex	Male	Contact	01911905102	APPT	A0520232633922	
Consultant Dr.Tanvir Ahmed,M.B.B.S, DO, MCPS, Fellow Vitreo – Retina,Retina Specialist and Phaco Surgeon						

Chief Complaint:

Dimness of vision both eyes ,

Rx,

Visual Acuity: Aided

Right Eye: 6/9p. Left Eye: 6/9p

CONJUNCTIVA: OD: Normal. OS: Normal

IOP: OD: 19mm of Hg. OS: 19 mm of Hg

LENS: OD: Early Lental Opacity. OS: Early lental opacity

Fundus: OD: Temporal crescent. OS: Temporal crescent

Diagnosis:

1. Myopia with Amblyopia (Both Eyes)

	Eye	Sphere	Cylinder	Axis	Acuity
Distance	Right	-2.25			6/9p
	Left	-2.25			6/9p

	Eye	Addition	Acuity
Near	Right		
	Left		

IPD:68

Glasses:Unifocal

Signature

Dr. Tanvir Ahmed
M.B.B.S, DO, MCPS
Fellow Vitreo-Retina
Retina Specialist and Phaco Surgeon