



DATE: 02/05/2023

Ref No: 223

TO WHOM IT MAY CONCERN

THIS IS TO CERTIFY THAT HE IS MR. MD KAMRUL FARUK, AGE 63+ YEARS MALE, CDC NO: E/16507, PASSPORT NO: EB0739095, SEAMAN CAME TO ME FOR MEDICAL CHECK-UP. ON PHYSICAL EXAMINATION AND ON RELEVANT INVESTIGATIONS HE IS MEDICALLY FIT TO CONTINUE SHIP JOB.

THIS IS FOR YOUR KIND INFORMATION AND TAKE NECESSARY ACTION PLEASE.

DR. MIR MD. RAIHAN
MBBS (DU), DFM, CCD
Reg. No. A-55144 (BMDC)
Reg. No. BGD-016 (MMC)
DG, Shipping Approved (BD)
General Physician
Radical Hospitals Limited.



Id No : 0720 **Date** : 30-Apr-2023 **D.Date** : 30-Apr-2023
Patient's Name : MD KAMRUL FARUK **Age** : 63Y 9M 28D **Gender** : Male
Specimen : Blood
Doctor Name : Dr. Mir Md. Raihan MBBS,(DU),CCD(BIRDEM),PGT(Eye),DFM CDC NO:E/16507

Haematology Report

(Relevant estimations were carried out by Mythic-One Auto Haematology Analyzer & checked manually)

Parameter Name	Results	Reference Range
Hemoglobin (Hb)	13.7 gm/dl	M:13-18 gm/dl. F:11.5-16.5 gm/dl. Child:10-13 gm/dl.
ESR(Westergreen)	07 mm/1st hr	Infant: (One year):8-10 gm/dl. Male:0-10, F:0-20 mm/1st hr.
Total WBC Count(TC)	8,300 /cumm	Adult: 4000 - 11000/cumm. Children: 5,000-15,000/cumm Infant(One Year): 6,000-18,000/cumm
Differential WBC Count (DC)		
Neutrophils	64 %	Child: 25-66 %, Adult: 40-75 %
Lymphocytes	32 %	Child: 52-62 %, Adult: 20-50 %
Monocytes	02 %	Child: 03-07 %, Adult: 02-10 %
Eosinophils	02 %	Child: 01-03 %, Adult: 01-06 %
Basophils	00 %	Adult: 00-01 %
Total Cir. Eosinophils	166 /cumm	50-450/cumm
Total RBC Count	4.70 m/ul	M: 4.5-6.5, F:3.8-5.8 m/ul
HCT/PCV	37.9 %	M: 40-54%, F:37-47%
MCV	80.6 fL	76 - 94 fL
MCH	29.1 pg	27 - 32 pg
MCHC	36.1 g/dL	29 - 34 g/dL
RDW	13.4 %	11 - 16 %
PDW	13.6 fL	35 - 56 fL
Total Platelete Count (PC)	3,01,000 /cumm	150,000-450,000/cumm
MPV	7.7 fL	7.0 - 11.0 fL
PCT	0.232 %	0.1 - 0.2 %
Bleeding Time(BT)	%	10 - 18 %
Cloting Time(CT)	%	0.1- 0.2 %

Checked By
 Medical Technologist

Dr. Sumaiya Khatun
 MBBS,MD(Gold Medalist) (BSMMU)
 Associate Professor
 Dept. Of Microbiology
 East West Medical College & Hospital.

Bill No	DIA23040720	Received Date	30/4/2023
Patient's Name	MD KAMRUL FARUK		
Patient's Age	63Y 9M 28D	Patient's Sex	Male
Ref. by	Dr. Mir Md. Raihan MBBS,(DU),CCD(BIRDEM),PGT(Eye),DFM	CDC NO	E/16507
Sample	BLOOD		

BIOCHEMISTRY REPORT

<u>Test Name</u>	<u>Result</u>	<u>Reference Range</u>
Random Blood Sugar (RBS)	5.9 mmol/l	4.2 – 6.4 mmol/l
HbA1C	5.6 %	4.0- 6.0 %
Serum Creatinine	0.76 mg/dl	0.3 - 1.3 mg/dl

Lipid profile

Serum Cholesterol	163 mg/dl	up to 200 mg/dl
Serum HDL- Cholesterol	41 mg/dl	>35 mg/dl
Serum Triglyceride	139 mg/dl	upto 220 mg/dl
Serum LDL- Cholesterol	90 mg/dl	<130 mg/dl

Checked By

Medical Technologist
Radical Hospitals Ltd.

Dr. Sumaiya Khatun
M BBS, MD (Microbiology)
Associate Professor
Dept. of Microbiology
East West Medical College and Hospital

Bill No	DIA23040720	Received Date	30/4/2023
Patient's Name	MD KAMRUL FARUK		
Patient's Age	63Y 9M 28D	Patient's Sex	Male
Ref. by	Dr. Mir Md. Raihan MBBS,(DU),CCD(BIRDEM),PGT(Eye),DFM	CDC NO	E/16507
Sample	BLOOD		

SEROLOGICAL REPORT

HBsAg (Method : (ICT)	Negative
-----------------------	----------

Checked By

Medical Technologist
Radical Hospitals Ltd.

Dr. Sumaiya Khatun
MBBS, MD (Microbiology)
Associate Professor
Dept. of Microbiology
East West Medical College and Hospital

Bill No	DIA23040720	Received Date	30/4/2023
Patient's Name	MD KAMRUL FARUK		
Patient's Age	63Y 9M 28D	Patient's Sex	Male
Ref. by	Dr. Mir Md. Raihan MBBS,(DU),CCD(BIRDEM),PGT(Eye),DFM	CDC NO	E/16507
Sample	URINE		

URINE ROUTINE EXAMINATION

PHYSICAL EXAMINATIONMICROSCOPIC EXAMINATION

Quantity	Sufficient	CELLS / HPF	
Color	Straw	R B C	Nil
Appearance	Clear	Pus Cells	2-4/HPF
Sediment	Nil	Epithelial	0-1/HPF

CHEMICAL EXAMINATIONCASTS / LPF

Reaction	Acidic	R B C	Nil
Albumin	NIL	W B C	Nil
Sugar	NIL	Epithelial	Nil
Ex.Phosphate	Nil	Granular	Nil
		Hyaline	Nil

ON REQUESTCRYSTALS & OTHERS

Bile Salt	Not Done	Urates	Nil
Bile Pigment	Not Done	Uric Acid	Nil
Ketones	Not Done	Calcium oxalate	Nil
Urobilinogen	Not Done	Amor. Phos	Nil
B.J. Protein	Not Done	Hippurate crystal	NIL

Checked By

Medical Technologist
Radical Hospitals Ltd.

Dr. Sumaiya Khatun
MBBS, MD (Microbiology)
Associate Professor
Dept. of Microbiology

East West Medical College and Hospital

DEPARTMENT OF RADIOLOGY & IMAGING

ID. No. : 23040720 Receive: 30/04/2023 Print: 30/04/2023
 Patient's Name : MD KAMRUL FARUK
 Age : 62 Yrs Sex : M
 Refd. by : Dr. Mir Md. Raihan MBBS,(DU),CCD(BIRDEM),PGT(Eye),DFM

X-RAY OF CHEST (DIGITAL)

Diaphragm : Both hemidiaphragm are normal in position.
 C-P angles are clear.

Heart : Normal in T.D.

Lung : Lung fields are clear.

Bony thorax : Reveals no abnormality.

Comments : Normal chest skiagram.



Prof. Dr. Md. Mojibor Rahman
 MBBS, DMRD (Radiology & Imaging)
 Head of the Department (Radiology & Imaging)
 Sylhet Women's Medical College Hospital

ID: 576

30-04-2023 10:31:36 PM

Male

Years

Mr. Kamal Patel

HR : 61 bpm

Diagnosis Information:

P : 118 ms

Sinus rhythm

PR : 162 ms

Normal ECG

QRS : 90 ms

QT/QTc : 384/387 ms

P/QRS/T : 40/-7/8 °

RV5/SVI : 0.719/0.563 mV

Report Confirmed by:



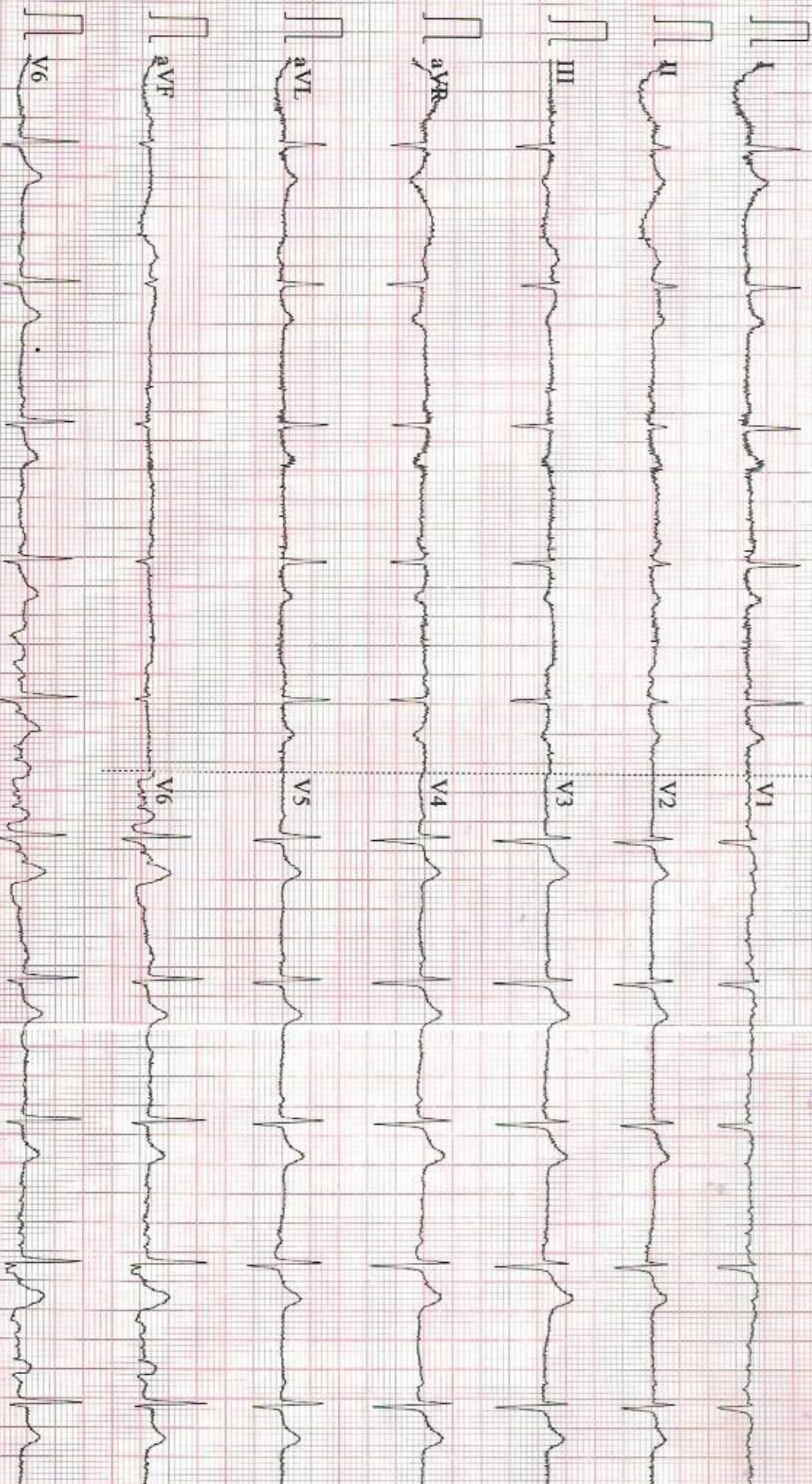

0.67~45Hz AC50 25mm/s 10mm/mV 2*5.0s+1r 61

SE-1200Express V2.21 Glasgow V28.6.0 Radical Hospital

DEPARTMENT OF RADIOLOGY & IMAGING

ID. No. : 23040720 Receive: Print: 30/04/2023
Patient's Name : MD KAMRUL FARUK
Age : 62 YRS Sex : M
Refd. by : Dr. Mir Md. Raihan MBBS,(DU),CCD(BIRDEM),PGT(Eye),DFM

ELECTROCARDIOGRAM (E.C.G) REPORT

Rate : 61 b/min
Rhythm : Regular
P-Wave : Normal
P-R Interval : Normal
QRS Complex : Normal
ST. Segment : Is electric
T. Wave : Normal

Impression : Findings are within normal limit.

Dr. Debashish Paul
MBBS, MD (Cardiology)
Associate Professor
Department of Cardiology
Sylhet Women's Medical College Hospital

Prescription of Spectacles

চশমার ব্যবস্থাপত্র

Name : MD KAMRUL FARUK .

Age : 62Yrs MRN : 203059

Eye	Sph	Cyl	Axis	Add Near	Vision
Right	+1.50			+2.50	6/6p
Left	+1.25			+2.50	6/6p

IPD : Distance: 64 mm. Near: 60 mm.

Remarks : Unifocal / Bifocal / Progressive / Lenticular / Aspheric
Clear / Photochromic / Crookes / ARC / High index / SRC

Instructions : Distance & Near / Distance only / Reading only
Seperate for Distance & Near

Attention : Please preserve this prescription for future reference.

Please bring the spectacles for verification by lensometer.

চশমার এই ব্যবস্থাপত্রটি ভবিষ্যতের জন্য সংরক্ষণ করুন।

লেন্সমিটারের সাহায্যে চশমার পাওয়ার পরীক্ষা করিয়ে নিন।



Date : 30/04/2023

Authorized Signature

অধ্যাপক ডাঃ হারুন-উর-রশীদ

এমএস (চক্ষু), ডিও (আইপিজিএমআর), এফজিও (ভারত)

মাইল, ল্যাসিক, ফ্যাকো ও গ্লোকমা বিশেষজ্ঞ

সিনিয়র কনসালটেন্ট, ঢাকা আই কেয়ার হাসপাতাল

Age : 62Yrs

Date : 30/04/2023

Wearing Glasses - BE for 5 years

Age Related Cataract - BE

Nothing contributory

Cataract - Father

Nothing contributory

Nothing contributory

140/80 mmHg

Glasses

Max Eye Drop

সকালে ও রাতে - উভয় চোখে - ১ মাস

Visual acuity in BE is 6/6p with glass. Colour vision is normal in both eyes.

Next Visit : Date : 30/10/2023 Time : 2:00 pm

Prof. Dr. Harun-Ur-Rashid

32 Rabindra Sarani, Sector 7, Uttara, Dhaka, Bangladesh ☐ Tel : 48963975, 48964409, 01716845974, 01716845917

☐ Web : www.dhakaeyecarehospital.org ☐ E-mail : info@dhakaeyecarehospital.org ☐ Consultation Hours : 9 am to 10 pm

৩২ রবীন্দ্র সরণী, সেক্টর ৭, উত্তরা, ঢাকা। ফোন : ৪৮৯৬৩৯৭৫, ৪৮৯৬৪৪০৯, ০১৭১৬৮৪৫৯৭৪, ০১৭১৬৮৪৫৯১৭। বিশেষজ্ঞ পরামর্শের সময় : সকাল ৯টা - রাত ১০টা।



IBN SINA D. LAB & CONSULTATION CENTER, UTTARA

TREADMILL STRESS TEST



U9963301710

I.D. No	: U996330	Received date	: 1 May 2023	Printed date	: 1 May 2023 09:01PM
Name of Pt.	: MD. KAMRUL FARUK	Age	: 62 y(s)	Sex	: Male
Exam	: ETT				
Ref. By	: ASST. PROF. DR. MIR MD. RAIHAN MBBS, DFM, CCD, PGT				

Total Exercise Time : 9.42 Min
 % of max. pred. HR : 113 %
 Maximum BP : 150/95 mmhg.
 Indication : Screening for IHD.
 Risk Factors : None.
 Reason for Termina. : Attainment of THR.
 Test Profile : BRUCE
 Symptoms : None.

Max.HR attained : 180 Bpm.
 Max. Pred HR : 158 Bpm.
 Max. work load attained : 14.8 METS

Summary Result ⇒ **NEGATIVE**

Comments:

- ☐ MD. KAMRUL FARUK performed stress test in Bruce protocol for the evaluation of IHD (angina pectoris).
- ☐ Exercise capacity was good.
- ☐ Inotropic and chronotropic responses were normal.
- ☐ Stress test was terminated because of attainment of THR.
- ☐ ECG at rest shows no abnormality.
- ☐ ECG during exercise & recovery shows no significant ST depression.

Conclusion : Stress test is **NEGATIVE** for ECG evidence of provokable myocardial ischaemia.

DR. ROSEYAT PERVEEN

MBBS, BCS (Health), MD (Cardiology)

Assistant Professor & Head of the Dept.(Cardiology)

Sheikh Hasina Medical College, Tangail.

Consultant, IBN SINA D-Lab, Uttara, Dhaka.

IBN SINA D. LAB & CONSULTATION CENTER, UTTARA

ECHO-CARDIOGRAPHY REPORT

2-D & M-MODE, DOPPLER & COLOUR FLOW IMAGING



09965671696

I.D. No	: U996567	Received date	: 1 May 2023	Printed date	: 1 May 2023 07:59PM
Name of Pt.	: MD. KAMRUL FARUK	Age	: 62 y(s), 10 m(s)	Sex	: Male
Exam	: ECHO 2D				
Ref. By	: ASST. PROF. DR. MIR MD. RAIHAN MBBS, DFM, CCD, PGT				

PROCEDURES: 2D & M-MODE STUDY

M-MODE & 2D FINDINGS:

AO	: 38	mm	LVIDd	: 52	mm	RVIDd	:	mm	MVA	:	cm2
LA	: 38	mm	LVIDs	: 31	mm	RVOT	:	mm	MV annulus	:	mm
IVST	: 10	mm	EF	: 72	%	PA	:	mm	AV ring	:	mm
PWT	: 10	mm	FS	: 41	%	TAPSE	: 25	mm	ACS	: 20	mm

DESCRIPTION:

CHAMBERS:

LA : Normal LV : Normal in chamber dimension, morphology and motion.
RA : Normal RV : Normal in chamber dimension, morphology and motion. (TAPSE - 25 mm).

VALVES : All valves are normal.

IAS : Intact IVS : Intact

GREAT VESSEL : Great arteries are normal in size and relationship.

PERICARDIUM : No effusion seen.

THROMBUS/VEGETATION/OTHER MASS: Not seen.

IMPRESSION:

1. No regional wall motion abnormality.
2. Good LV & RV systolic function.

[Signature] 01/05/2023
DR. ROSEYAT PERVEEN

MBBS, BCS (Health), MD (Cardiology)
Assistant Professor & Head of the Dept.(Cardiology)
Sheikh Hasina Medical College, Tangail.
Consultant, IBN SINA D-Lab, Uttara, Dhaka.