

DATE: 27/05/2023

Ref No: 227

TO WHOM IT MAY CONCERN

THIS IS TO CERTIFY THAT HE IS MR. MD ABDUL MANNAN MIAZEE, AGE 60+ YEARS MALE, CDC NO: C/O/2181, PASSPORT NO: A07370715, SEAMAN CAME TO ME FOR MEDICAL CHECK-UP. ON PHYSICAL EXAMINATION AND ON RELEVANT INVESTIGATIONS HE IS MEDICALLY FIT TO CONTINUE SHIP JOB.

THIS IS FOR YOUR KIND INFORMATION AND TAKE NECESSARY ACTION PLEASE.



Dr. Mir Md. Raihan

MBBS, (DU) DFM, CCD (Birdem), PGT (Ophth)

Reg- A55144 BGD-016 (MMC)

DG Shipping Bangladesh Approved

Malaysian Medical Council Approved

General Physician

Radical Hospitals Limited



Id No : 0741 **Date** : 27-May-2023 **D.Date** : 27-May-2023
Patient's Name : MD ABDUL MANNAN MIAZEE **Age** : 60Y 4M 26D **Gender** : Male
Specimen : Blood
Doctor Name : Dr. Mir Md. Raihan MBBS,(DU),CCD(BIRDEM),PGT(Eye),DFM **CDC NO**:C/O/2181

Haematology Report

(Relevant estimations were carried out by Mythic-One Auto Haematology Analyzer & checked manually)

Parameter Name	Results	Reference Range
Hemoglobin (Hb)	13.1 gm/dl	M:13-18 gm/dl. F:11.5-16.5 gm/dl. Child:10-13 gm/dl.
ESR(Westergreen)	07 mm/1st hr	Infant: (One year):8-10 gm/dl. Male:0-10, F:0-20 mm/1st hr.
Total WBC Count(TC)	6,500 /cumm	Adult: 4000 - 11000/cumm. Children: 5,000-15,000/cumm Infant(One Year): 6,000-18,000/cumm
Differential WBC Count (DC)		
Neutrophils	55 %	Child: 25-66 %, Adult: 40-75 %
Lymphocytes	41 %	Child: 52-62 %, Adult: 20-50 %
Monocytes	02 %	Child: 03-07 %, Adult: 02-10 %
Eosinophils	02 %	Child: 01-03 %, Adult: 01-06 %
Basophils	00 %	Adult: 00-01 %
Total Cir. Eosinophils	130 /cumm	50-450/cumm
Total RBC Count	4.65 m/ul	M: 4.5-6.5, F:3.8-5.8 m/ul
HCT/PCV	35.4 %	M: 40-54%, F:37-47%
MCV	76.1 fL	76 - 94 fL
MCH	28.2 pg	27 - 32 pg
MCHC	37.0 g/dL	29 - 34 g/dL
RDW	14.0 %	11 - 16 %
PDW	17.6 fL	35 - 56 fL
Total Platelete Count (PC)	2,48,000 /cumm	150,000-450,000/cumm
MPV	9.9 fL	7.0 - 11.0 fL
PCT	0.246 %	0.1 - 0.5 %
Bleeding Time(BT)	%	10 - 18 %
Cloting Time(CT)	%	0.1- 0.2 %

Checked By
Medical Technologist

Dr. Sumaiya Khatun
MBBS,MD(Gold Medalist) (BSMMU)
Associate Professor
Dept. Of Microbiology
East West Medical College & Hospital.

Bill No	DIA23050841	Received Date	27/05/2023
Patient's Name	MD ABDUL MANNAN MIAZEE		
Patient's Age	60Y 4M 26D	Patient's Sex	Male
Ref. by	Dr. Mir Md. Raihan MBBS,(DU),CCD(BIRDEM),PGT(Eye),DFM	CDC NO	C/O/2181
Sample	BLOOD		

BIOCHEMISTRY REPORT

Test Name	Result	Reference Range
Random Blood Sugar (RBS)	5.7 mmol/l	4.2 – 6.4 mmol/l
HbA1C	4.9 %	4.0- 6.0 %
Serum Creatinine	1.0 mg/dl	0.3 - 1.3 mg/dl
Lipid profile		
Serum Cholesterol	142mg/dl	up to 200 mg/dl
Serum HDL- Cholesterol	41 mg/dl	>35 mg/dl
Serum Triglyceride	125 mg/dl	upto 220 mg/dl
Serum LDL- Cholesterol	90 mg/dl	<130 mg/dl

Checked By

Medical Technologis
Radical Hospitals Ltd.


Dr. Sumaiya Khatun
M BBS, MD (Microbiology)
Associate Professor
Dept. of Microbiology
East West Medical College and Hospital

Bill No	DIA23050841	Received Date	27/05/2023
Patient's Name	MD ABDUL MANNAN MIAZEE		
Patient's Age	60Y 4M 26D	Patient's Sex	Male
Ref. by	Dr. Mir Md. Raihan MBBS,(DU),CCD(BIRDEM),PGT(Eye),DFM	CDC NO	C/O/2181
Sample	BLOOD		

SEROLOGICAL REPORT

HBsAg (Method : (ICT)	Negative
-----------------------	----------



Checked By

Medical Technologis
Radical Hospitals Ltd.

Dr. Sumaiya Khatun
MBBS, MD (Microbiology)
Associate Professor
Dept. of Microbiology
East West Medical College and Hospital.

Bill No	DIA23050841	Received Date	27/05/2023
Patient's Name	MD ABDUL MANNAN MIAZEE		
Patient's Age	60Y 4M 26D	Patient's Sex	Male
Ref. by	Dr. Mir Md. Raihan MBBS,(DU),CCD(BIRDEM),PGT(Eye),DFM	CDC NO	C/O/2181
Sample	URINE		

URINE ROUTINE EXAMINATION**PHYSICAL EXAMINATIONMICROSCOPIC EXAMINATION**

Quantity	Sufficient	CELLS / HPF	
Color	Straw	R B C	Nil
Appearance	Clear	Pus Cells	0-1/HPF
Sediment	Nil	Epithelial	2-3/HPF

CHEMICAL EXAMINATIONCASTS / LPE

Reaction	Acidic	R B C	Nil
Albumin	NIL	W B C	Nil
Sugar	NIL	Epithelial	Nil
Ex.Phosphate	Nil	Granular	Nil
		Hyaline	Nil

ON REQUESTCRYSTALS & OTHERS

Bile Salt	Not Done	Urates	Nil
Bile Pigment	Not Done	Uric Acid	Nil
Ketones	Not Done	Calcium oxalate	Nil
Urobilinogen	Not Done	Amor. Phos	Nil
B.J. Protein	Not Done	Hippurate crystal	NIL

Checked By



  Medical Technologist
 Radical Hospitals Ltd.


  Dr. Sumaiya Khatun
 MBBS, MD (Microbiology)
 Associate Professor
 Dept. of Microbiology
 East West Medical College and Hospital

DEPARTMENT OF RADIOLOGY & IMAGING

ID. No. : 23050741 Receive: Print: 27/05/2023
 Patient's Name : **MD ABDUL MANNAN MIAZEE**
 Age : 60 YRS Sex : M
 Refd. by : Dr. Mir Md. Raihan MBBS,(DU),CCD(BIRDEM),PGT(Eye),DFM

ELECTROCARDIOGRAM (E.C.G) REPORT

Rate : 68 b/min
 Rhythm : Regular
 P-Wave : Normal
 P-R Interval : Normal
 QRS Complex : Normal
 ST. Segment : Is electric
 T. Wave : Normal

Impression : Findings are within normal limit.



Dr. Debashish Paul
 MBBS, MD (Cardiology)
 Associate Professor
 Department of Cardiology
 Sylhet Women's Medical College Hospital

ID: 23066

27-05-2023 18:09:06

Dr. Abdul Mannan
Male 60 Years MACE

HR	: 68	bpm
P	: 92	ms
PR	: 186	ms
QRS	: 88	ms
QT/QTc	: 378/402	ms
P/QRS/T	: 1/56/29	°
RV5/SV1	: 1.143/0.268	mV

Diagnosis Information:
Sinus arrhythmia
Normal ECG

Report Confirmed by:



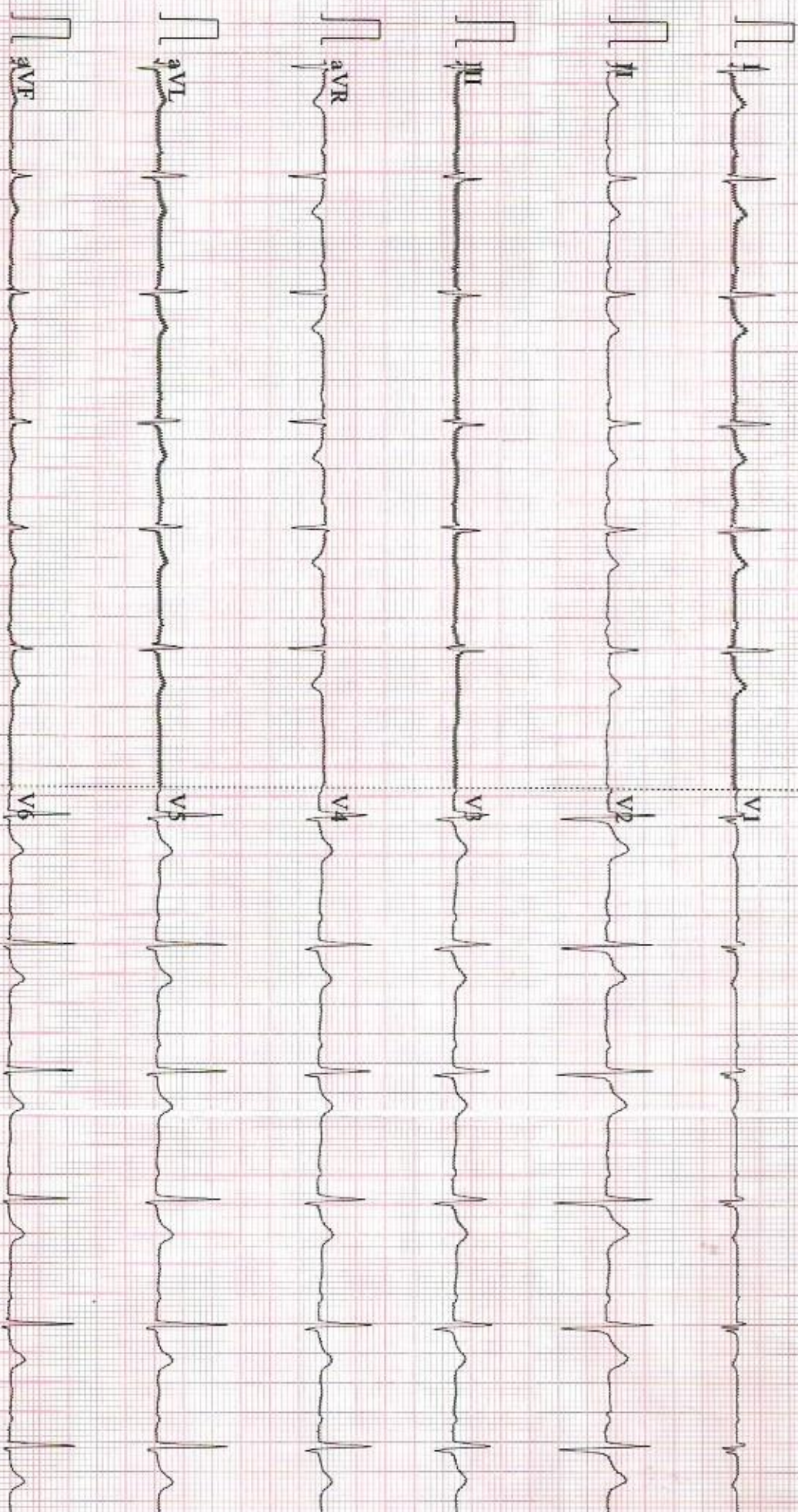

DEPARTMENT OF RADIOLOGY & IMAGING

ID. No. : 23050741 Receive: 27/05/2023 Print: 27/05/2023
Patient's Name : MD ABDUL MANNAN MIAZEE
Age : 60 Yrs Sex : M
Refd. by : Dr. Mir Md. Raihan MBBS,(DU),CCD(BIRDEM),PGT(Eye),DFM

X-RAY OF CHEST (DIGITAL)

Diaphragm : Both hemidiaphragm are normal in position.
C-P angles are clear.

Heart : Normal in T.D.

Lung : Lung fields are clear.

Bony thorax : Reveals no abnormality.

Comments : Normal chest skiagram.



Prof. Dr. Md. Mojibor Rahman
MBBS. DMRD (Radiology & Imaging)
Head of the Department (Radiology & Imaging)
Sylhet Women's Medical College Hospital



GUK EYE HOSPITAL

গাক চক্ষু হাসপাতাল

প্রট-৩১, রোড নং-১৪, সেক্টর-১৩, উত্তরা, ঢাকা

মোবাইল নম্বরঃ ০১৩২৪-৪৪৯১৩৫

Optical Advice

M.R. No. 1900

Patient's Name: MD: Abdul Mannan.

Date 27.05.23,

Age: 60y ☒ Male ☐ Female

	OD (RE)					OS (LE)				
	SPH	CYL	AXIS	V/A	PRISM	SPH	CYL	AXIS	V/A	PRISM
DV	±	-0.50	90°	6/6	/	Plano	—	—	6/6	/
NV	+2.50	-0.50	90°	N5	/	+2.50	←	—	N5.	/

Dist PD RE: 34mm LE: 34mm Near PD RE: 32mm LE: 32mm

Lens: ☐ Glass ☒ Plastic ☒ White ☐ Tint ☐ Photochromic ☐ AR Coat ☐ Blue Coat

Multifocal:

Instructions: ☐ Distance only ☐ NV only ☒ Constant wear ☐ Vocational use

“ছোট চোখের বৃহৎ দান, সময় থাকতে চোখ বাঁচান”

রোগী দেখার সময়ঃ শুক্রবার ব্যতিত প্রতিদিন সকাল ৭.৩০ থেকে বিকাল ৫.০০টা পর্যন্ত

Dr. Md. Abdulla Al Mahbub
 MBBS (BUP)
 BMDC No- 111214
 Medical Officer
 Guk Eye Hospital, Uttara, Dhaka
 Ophthalmologist

ETT REPORT

Patient's Name : Md. Abdul Mannan Miazee.
Age : 60 years.
Referral Doctor : SELF.

Indication : Evaluation of Chest Pain
Medicine : None.
Risk Factor : None.
Protocol : Bruce.
Resting ECG : Within Normal Limit.
Resting BP & Heart Rate : 120/80 mm of Hg & 82 bpm.
Target Heart Rate : Attained (136 bpm).
Total Exercise Time : 09.00 minutes.
Exercise Capacity : Good (completed upto stage-III).
METS : 10.1 METS.
Chronotropic Response : Appropriate.
ECG changes during exercise : None.
Cause of Termination of ETT : Fatigue.
Recovery Phase : Uneventful.
Chest pain During Exercise. : None.

Final Impression:

ETT is "**Negative**" for the ECG evidence of provokable Myocardial Ischemia.

Reported By:

25.05.2023

Dr. Md. Nasim Bhuiya.
MBBS, D-CARD