

REPORT OF MEDICAL EXAMINATION OF SEAFARER BY AN APPROVED MEDICAL EXAMINER.

As per Merchant Shipping (Medical Examination) Rules 2000 and ISM / STCW code 1/9 and ILO convention 147 (MLC 2006)

DR. MIR MD. RAIHAN MBBS, (DU), DFM

RADICAL HOSPITAL LIMITED,

35 SHAH MAKHDUM AVENUE, UTTARA, DHAKA-1230.

TEL: +88027920116, +88 01955567000. EMAIL: radical_hospitals@yahoo.com

Name: ALFAHAD Sex: MALE Serial No: _____
 Date of Birth: 20/11/1998 PP/CDC: T/32548 Rank: OILER
 Vessel: M.V 2ARAAR HANIF Type: BULK Route: WORLDWIDE
 Home Address: Vill. Pachal, P.O. JALIN, P.S. DHAMRAI, DIST. DHAKA
 Company Name: _____

Medical History

Please answer the following to the best of your knowledge.

Is there any past / present history of any of the following	Candidate Declaration		Examiner Record			Candidate Declaration		Examiner Record	
	Yes	No	Yes	No		Yes	No	Yes	No
Severe one-sided headaches (Migraine)		/		/	Hernia / Hydrocoele / Appendicitis		/		/
Head Injury / Concussion / Loss of Memory		/		/	High / Low blood pressure / Heart disease		/		/
Fits / Epilepsy / Dizziness / Fainting		/		/	Asthma / Bronchitis / Tuberculosis		/		/
Eye / Vision Problems (Glasses, etc.)		/		/	Allergy / Skin disease		/		/
Hearing Impairment		/		/	Infection / Contagious Disease		/		/
Ear / Nose / Throat problems		/		/	Addiction to alcohol / drugs / tobacco		/		/
Stomach / Bowel disorders		/		/	Fracture / Dislocation / Injury / Amputation		/		/
Gall stones / Kidney disorders		/		/	Major / Minor Operation		/		/
Jaundice / Liver Disease		/		/	Diabetes		/		/
Piles / Varicose veins		/		/	Nervous / Mental disease / Sleep disorder		/		/
Blood Disorder		/		/	Malignant disease (Cancer)		/		/
Female Disorder		/		/	Signed off on medical grounds / Declared Unfit		/		/

Medical Examination

Height		Weight in Kgs	Chest Insp-Exp	Blood Pressure in mm of Hg	Pulse-Beats / min	Resp.Rate / min	General Condition							
170cm		69kg	40-40	100/70mm	78b/min	14b/min	Good							
Distant Vision		Uncorrected	Corrected	Field of Vision	Audiometry	Hz	500	1000	2000	3000	4000	5000	6000	8000
Right Eye		6/6		Normal	Right Ear	dB	20	20	20					
Left Eye		6/6		Abnormal	Left Ear	dB	20	20	20					
Colour Vision		Ishihara	Normal	Abnormal	Hearing	Right Ear					Left ear			
		Other	Normal	Abnormal		4					4			

Systemic Examination

Systemic Examination	Normal	Abnormal	Notes		Normal	Abnormal
Head & Neck	/	/	FIT FOR SEA SERVICE AS AS PER MLC 2006 Enhanced GARD Medicals done		Respiratory system	/
Eyes	/	/			Cardiovascular system	/
Ears / Nose / Throat	/	/			Per Abdomen	/
Teeth / Oral Cavity	/	/			Genito-urinary system	/
Musculo-Skeletal system	/	/			Others	/
Nervous system	/	/			Hernia / Hydrocoele	/
Reflexes	/	/			Varicose Veins	/
Skin	/	/			Fissure/Fistula/Piles	/

Investigations

Blood	Result	Normal	Urine
Hemoglobin	<u>14.5 gm%</u>	14-16 gm %	Colour
Total WBC count	<u>8.200 cu.mm</u>	4000-11000 / cu.mm	Specific Gravity
Neu % Lymph	<u>38%</u>	Eos 02 Ba 00 Mo 02 %	pH
Malarial parasite	<u>NOT FOUND</u>		Albumin
ESR	<u>09 mm / 1st hour</u>	1-15 mm / hr	Sugar
SGPT	<u>21 U/L</u>	9-43 U / L	Bile pigment
S.Cholesterol	<u>NIE mg/dl</u>	145-260 mg / dl	Bile salts
S.Triglycerides	<u>NIE mg/dl</u>	upto 200 mg / dl	Occult blood
Blood Sugar	<u>RBS 4.5 PPBS</u>	upto 125 mg %	RBC cells
HbsAg	<u>NEGATIVE</u>		Leucocytes
HIV I & II	<u>NEGATIVE</u>		Others
VDRL	<u>NOT FOUND</u>		
Others		GGTP U/L	
Blood Group			

ECG: NORMAL TMT: NIE

X-Ray Chest: NORMAL

Spirometry: NORMAL

Drugs of Abuse: NIE

USG: NIE



Result of Medical Examination

On the basis of the examinee's history, clinical examination and diagnostic tests, I, Dr. MIR MD Raihan, hereby declare the examinee medically Fit / Unfit / Temporarily unfit / Permanently unfit / Should be re-examined in _____ days / weeks / months.

Remarks / Recommendations

I, Doctor's Name: DR. MIR MD. RAIHAN certify that all information required under Annexure E & F of M.S. (Medical Examination) Rules 2000 is incorporated in this Certificate

This certificate is valid till: 23 MAY 2025

Candidate's Signature: [Signature]

Date: 24 MAY 2023



Doctor's signature: [Signature]
 DR. MIR MD. RAIHAN
 MBBS (DU), DFM, CCD (Birdem), PGT (Ophth)
 BMDG A-55144, MMC-BGD-016
 DG Shipping Bangladesh Approved
 General Physician
 Radical Hospitals Limited

04.2023.4061

Id No : 0740 **Date** : 24-May-2023 **D.Date** : 24-May-2023
Patient's Name : AL-FAHAD **Age** : 24Y 6M 4D **Gender** : Male
Specimen : Blood
Doctor Name : Dr. Mir Md. Raihan MBBS,(DU),CCD(BIRDEM),PGT(Eye),DFM **CDC NO:**T/32548

Haematology Report

(Relevant estimations were carried out by Mythic-One Auto Haematology Analyzer & checked manually)

Parameter Name	Results	Reference Range
Hemoglobin (Hb)	14.5 gm/dl	M:13-18 gm/dl. F:11.5-16.5 gm/dl. Child:10-13 gm/dl. Infant: (One year):8-10 gm/dl. Male:0-10, F:0-20 mm/1st hr.
ESR(Westergreen)	09 mm/1st hr	Adult: 4000 - 11000/cumm. Children: 5,000-15,000/cumm Infant(One Year): 6,000-18,000/cumm
Total WBC Count(TC)	8,200 /cumm	
Differential WBC Count (DC)		
Neutrophils	56 %	Child: 25-66 %, Adult: 40-75 %
Lymphocytes	38 %	Child: 52-62 %, Adult: 20-50 %
Monocytes	04 %	Child: 03-07 %, Adult: 02-10 %
Eosinophils	02 %	Child: 01-03 %, Adult: 01-06 %
Basophils	00 %	Adult: 00-01 %
Total Cir. Eosinophils	164 /cumm	50-450/cumm
Total RBC Count	4.75 m/ul	M: 4.5-6.5, F:3.8-5.8 m/ul
HCT/PCV	39.9 %	M: 40-54%, F:37-47%
MCV	84.0 fL	76 - 94 fL
MCH	30.5 pg	27 - 32 pg
MCHC	36.3 g/dL	29 - 34 g/dL
RDW	12.1 %	11 - 16 %
PDW	13.9 fL	35 - 56 fL
Total Platelete Count (PC)	1,58,000 /cumm	150,000-450,000/cumm
MPV	12.3 fL	7.0 - 11.0 fL
PCT	0.145 %	0.1 - 0.2 %
Bleeding Time(BT)	%	10 - 18 %
Cloting Time(CT)	%	0.1- 0.2 %




Checked By
Medical Technologist


Dr. Sumaiya Khatun
MBBS,MD(Gold Medalist) (BSMMU)
Associate Professor
Dept. Of Microbiology
East West Medical College & Hospital.

Bill No	DIA23050740	Received Date	24/05/2023
Patient's Name	AL-FAHAD		
Patient's Age	24Y 6M 4D	Patient's Sex	Male
Ref. by	Dr. Mir Md. Raihan MBBS,(DU),CCD(BIRDEM),PGT(Eye),DFM		CDC NO:T/32548
Sample	BLOOD		

BIOCHEMISTRY REPORT

<u>Test Name</u>	<u>Result</u>	<u>Reference Range</u>
Random Blood Sugar (RBS)	4.3 mmol/l	4.2 – 6.4 mmol/l
Serum Bilirubin (Total)	0.68 mg/dl	0.2 - 1.1 mg/dl
Serum AST (SGOT)	21 U/L	Up to 37 U/L

REMARKS (IF ANY)

IN VIEW OF THE LIVER FUNCTION TEST RESULT, HIS BLOOD IS FREE FROM TOXIC EFFECT OF CHEMICALS.

Checked By

Medical Technologists
Radical Hospitals Ltd.

Dr. Sumaiya Khatun
M BBS, MD (Microbiology)
Associate Professor
Dept. of Microbiology
East West Medical College and Hospital



Bill No	DIA23050740	Received Date	24/05/2023
Patient's Name	AL-FAHAD		
Patient's Age	24Y 6M 4D	Patient's Sex	Male
Ref. by	Dr. Mir Md. Raihan MBBS,(DU),CCD(BIRDEM),PGT(Eye),DFM		CDC NO.T/32548
Sample	BLOOD		

SEROLOGICAL REPORT

HBsAg (Method : (ICT)	Negative
-----------------------	----------

RADICAL
HOSPITAL
LIMITED

Checked By

Medical Technologist
Radical Hospitals Ltd.

Dr. Sumaiya Khatun
MBBS, MD (Microbiology)
Associate Professor
Dept. of Microbiology
East West Medical College and Hospital

Bill No	DIA23050740	Received Date	24/05/2023
Patient's Name	AL-FAHAD		
Patient's Age	24Y 6M 4D	Patient's Sex	Male
Ref. by	Dr. Mir Md. Raihan MBBS,(DU),CCD(BIRDEM),PGT(Eye),DFM		CDC NO:T/32548
Sample	URINE		

URINE ROUTINE EXAMINATION

PHYSICAL EXAMINATIONMICROSCOPIC EXAMINATION

Quantity	Sufficient	CELLS / HPF	
Color	Straw	R B C	Nil
Appearance	Clear	Pus Cells	0-1/HPF
Sediment	Nil	Epithelial	0-1/HPF

CHEMICAL EXAMINATIONCASTS / LPF

Reaction	Acidic	R B C	Nil
Albumin	NIL	W B C	Nil
Sugar	NIL	Epithelial	Nil
Ex.Phosphate	Nil	Granular	Nil
		Hyaline	Nil

ON REQUESTCRYSTALS & OTHERS

Bile Salt	Not Done	Urates	Nil
Bile Pigment	Not Done	Uric Acid	Nil
Ketones	Not Done	Calcium oxalate	Nil
Urobilinogen	Not Done	Amor. Phos	Nil
B.J. Protein	Not Done	Hippurate crystal	NIL

Checked By


Medical Technologist


Dr. Sumaiya Khatun
MBBS, MD (Microbiology)
Associate Professor
Dept. of Microbiology



Bill No	DIA23050740	Received Date	24/05/2023
Patient's Name	AL-FAHAD		
Patient's Age	24Y 6M 4D	Patient's Sex	Male
Ref. by	Dr. Mir Md. Raihan MBBS,(DU),CCD(BIRDEM),PGT(Eye),DFM		CDC NO:T/32548
Sample	URINE		

DRUG ABUSE TEST

METHOD: Immunochromatographic Assay (Rapid one Step Test)

Test Name	Result
-----------	--------

Drug Level of Urine

Cocaine	Negative
Morphine	Negative
Marijuana	Negative
Barbiturates	Negative
Amphetamines	Negative
Phencyclidine	Negative
Alcohol	Negative
Benzodiazepines	Negative
Methadone	Negative
Propoxyphene	Negative

Checked By

Medical Technologist
Radical Hospitals Ltd.

Dr. Sumaiya Khatun
MBBS, MD (Microbiology)
Associate Professor
Dept. of Microbiology

East West Medical College and Hospital

DEPARTMENT OF RADIOLOGY & IMAGING

ID. No.	: 23050740	Receive: 24/05/2023	Print: 24/05/2023
Patient's Name	: AL FAHAD		
Age	: 24 Yrs	Sex	: M
Refd. by	: Dr. Mir Md. Raihan MBBS,(DU),CCD(BIRDEM),PGT(Eye),DFM		

X-RAY OF CHEST (DIGITAL)

Diaphragm : Both hemidiaphragm are normal in position.
C-P angles are clear.

Heart : Normal in T.D.

Lung : Lung fields are clear.

Bony thorax : Reveals no abnormality.

Comments : Normal chest skiagram.



Prof. Dr. Md. Mojibor Rahman

MBBS. DMRD (Radiology & Imaging)

Head of the Department (Radiology & Imaging)

Sylhet Women's Medical College Hospital

ID: 23050680

24-05-2023 12:18:40

Dr. Pasha
Male 29 Years

HR	: 73	bpm
P	: 90	ms
PR	: 146	ms
QRS	: 86	ms
QT/QTc	: 366/404	ms
P/QRS/T	: 52/44/44	°
RV5/SV1	: 1.354/1.368	mV

Diagnosis Information:
Sinus rhythm
Normal ECG

Report Confirmed by:



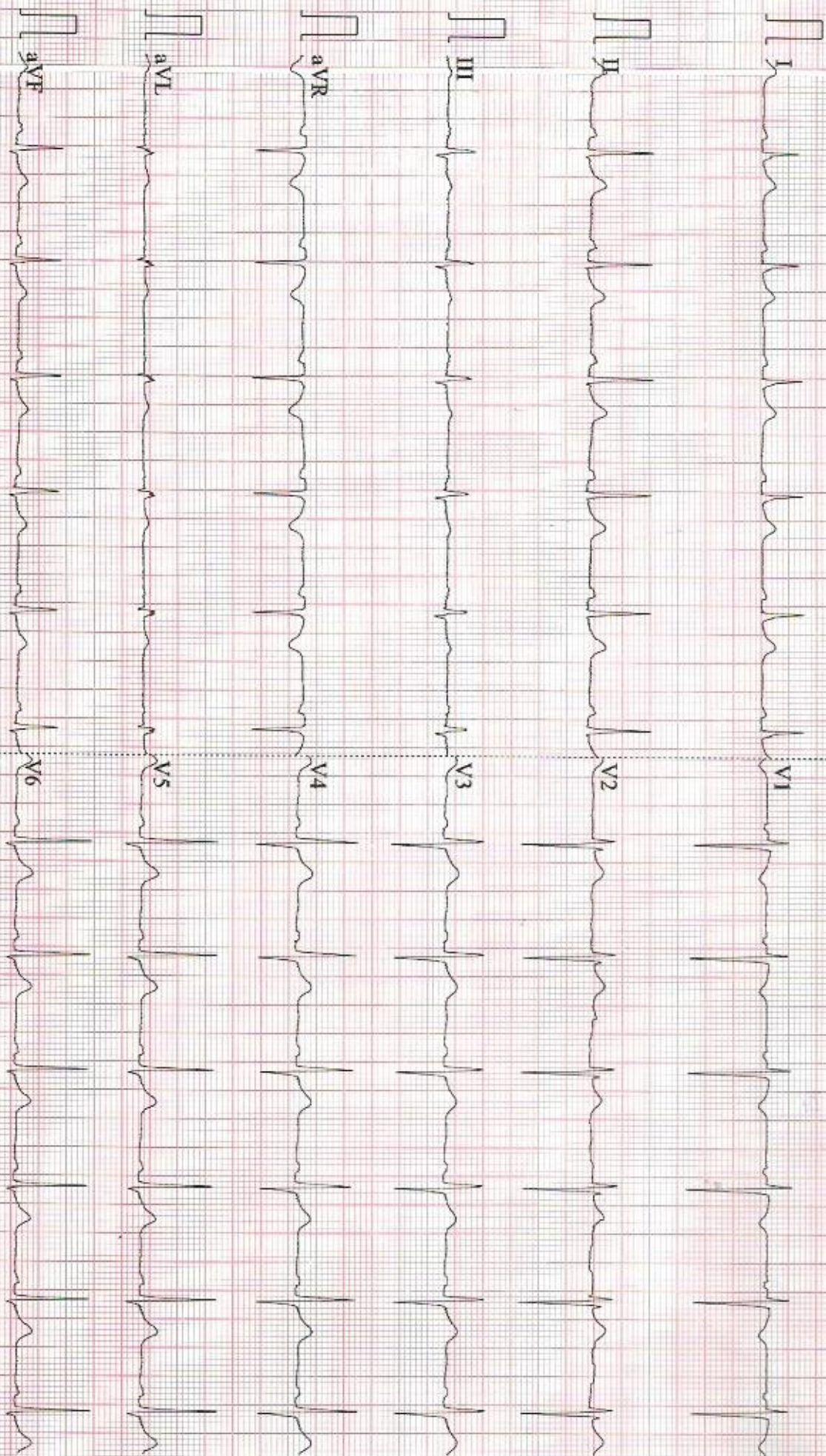

DEPARTMENT OF RADIOLOGY & IMAGING

ID. No. : 23050740 Receive: Print: 24/05/2023
 Patient's Name : **AL FAHAD**
 Age : 24 YRS Sex : M
 Refd. by : Dr. Mir Md. Raihan MBBS,(DU),CCD(BIRDEM),PGT(Eye),DFM

ELECTROCARDIOGRAM (E.C.G) REPORT

Rate : 73 b/min
 Rhythm : Regular
 P-Wave : Normal
 P-R Interval : Normal
 QRS Complex : Normal
 ST. Segment : Is electric
 T. Wave : Normal

Impression : Findings are within normal limit.


Dr. Debashish Paul
 MBBS, MD (Cardiology)
 Associate Professor
 Department of Cardiology
 Sylhet Women's Medical College Hospital

INTERNATIONAL CERTIFICATE OF VACCINATION OR REVACCINATION

Al Rahab

AGAINST CHOLERA

This is to certify that
whose signature follows

Date of birth 20-11-1998 Sex Male

[Signature]

has on the date indicated been vaccinated or revaccinated against Cholera

08 NOV 2020
24 MAY 2023

Date	Signature and Professional status of vaccinator	Approved Stamp
	  DR. MD. AYUBUR RAHMAN M.B.B.S; P.G.T (Medicine) Taher Chamber 10, Agrabad C/A, Chittagong. Regn. No. A-11620	  ORAL CHOLERA "DUKORAL" Valid Upto 2 Yrs.
	  DR. MIR. MD. RAIHAN MBBS (DU), DFM, CCD (Birdem), PGT (Ophth) BMDC A-55144, MMC-BGD-016 DG Shipping Bangladesh Approved General Physician Radical Hospitals Limited.	  ORAL CHOLERA "DUKORAL" Valid Upto 2 yrs

3				
4				3 4
5				
6				
7				
8				

Continued overleaf Suite our erso

**INTERNATIONAL CERTIFICATE OF VACCINATION OR REVACCINATION
AGAINST YELLOW-FEVER**

H. Rahad

This is to certify that
whose signature follows

Date of birth 20-11-1978

Sex Male

[Signature]

has on the date indicated been vaccinated or revaccinated against yellow-fever

Date	Signature and Professional status of vaccinator	Signature and Professional status of vaccinator	Official stamp of vaccination centre
1 <i>08 NOV 2020</i>	<i>[Signature]</i> DR. MD. AYUBUR RAHMAN M.B.B.S.; P.G.T (Medicine) Taher Chamber 10, Agrabad C/A, Chittagong. Regn. No. A-11820		 1 2 

2			
3			3 4
4			

This certificate is valid on only if the vaccine used has been approved by the World Health Organization and if the vaccinating centre has been designated by the health administration for the territory in which that centre is situated.

The validity of this certificate shall extend for a period of ten years. beginning ten days after date vaccination or in the extent of a revaccination within such period of ten years, from the date of that revaccination.

Any amendment of this certificate, or ensure, of failure to complete any part of it may render it invalid.