

Date: 03.03.2023

TO WHOM IT MAY CONCERN

THIS IS TO CERTIFY THAT HE **MR. MAJBAH UDDIN NILOY**, CAME FOR MEDICAL CHECK-UP. ON PHYSICAL EXAMINATION AND SOME RELEVANT INVESTIGATIONS HE IS PHYSICALLY AND MENTALLY FIT TO CONTINUE HIS ACADEMIC LIFE.

THIS IS FOR YOUR KIND INFORMATION AND TAKE NECESSARY ACTION PLEASE.



Dr. Mir Md. Raihan

MBBS, (DU) DFM, CCD (Birdem), PGT (Ophth)

Reg- A55144 BGD-016 (MMC)

DG Shipping Bangladesh Approved

Malaysian Medical Council Approved

General Physician

Radical Hospitals Limited

DEPARTMENT OF RADIOLOGY & IMAGING

ID. No. : 23030069 Receive: 03/03/2023 Print: 03/03/2023
Patient's Name : MAJBAH UDDIN NILOY
Age : 17 Yrs Sex : M
Refd. by : Dr. Mir Md. Raihan MBBS,(DU),CCD(BIRDEM),PGT(Eye),DFM

X-RAY OF CHEST (DIGITAL)

Diaphragm : Both hemidiaphragm are normal in position.
C-P angles are clear.

Heart : Normal in T.D.

Lung : Lung fields are clear.

Bony thorax : Reveals no abnormality.

Comments : Normal chest skiagram.



Prof. Dr. Md. Mojibor Rahman
MBBS. DMRD (Radiology & Imaging)
Head of the Department (Radiology & Imaging)
Sylhet Women's Medical College Hospital

ID: 4
majbah uddin miloy
Male Years

03-03-2023 04:17:59 PM
HR : 60 bpm
P : 100 ms
PR : 124 ms
QRS : 88 ms
QT/QTc : 394/394 ms
P/QRS/T : 42/78/72 °
RV5/SV1 : 1.719/1.429 mV

Diagnosis Information:
Sinus rhythm
Normal ECG

Report Confirmed by:



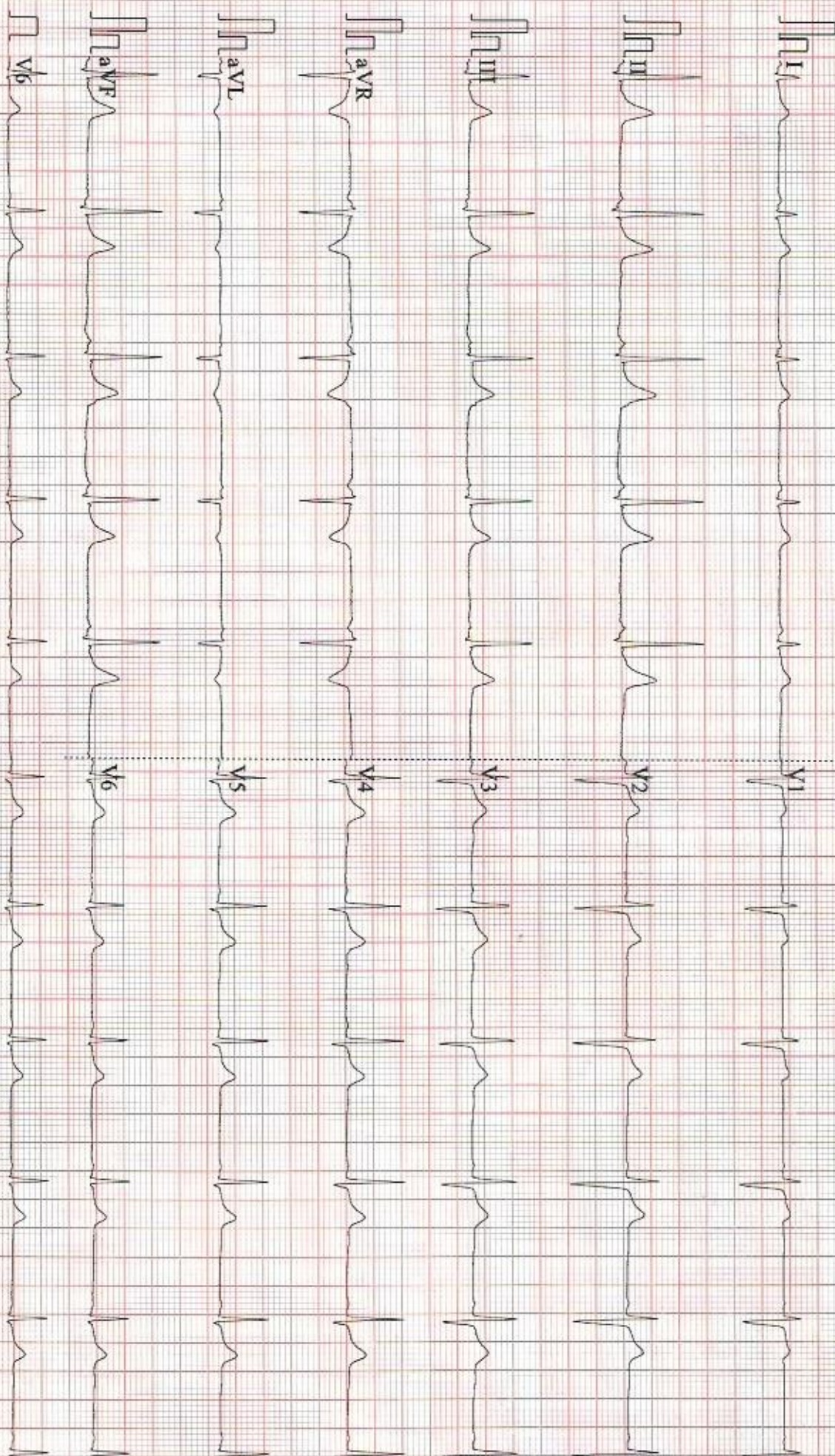

DEPARTMENT OF RADIOLOGY & IMAGING

ID. No. : 23030069 Receive: Print: 03/03/2023
Patient's Name : **MAJBAH UDDIN NILOY**
Age : 17 YRS Sex : M
Refd. by : Dr. Mir Md. Raihan MBBS,(DU),CCD(BIRDEM),PGT(Eye),DFM

ELECTROCARDIOGRAM (E.C.G) REPORT

Rate : 60 b/min

Rhythm : Regular

P-Wave : Normal

P-R Interval : Normal

QRS Complex : Normal

ST. Segment : Is electric

T. Wave : Normal

Impression : Findings are within normal limit.



Dr. Debashish Paul
MBBS, MD (Cardiology)
Associate Professor
Department of Cardiology
Sylhet Women's Medical College Hospital

This report has been electronically signed

Page 1 of 1

Date: 03/03/2023

EYE EXAMINATION REPORT

NAME:	MAJBAH UDDIN NILOY
AGE:	17 YRS

VISUAL ACUITY: RIGHT LEFT

UNAIDED

6/6

6/6.

AIDED

COLOUR VISION: NORMAL / BLIND

OPINION : UNFIT / FIT FOR EMPLOYMENT ON BOARD



Dr. Mir Md. Raihan
MBBS, PGT (Ophthalmology)
Assistant Registrar (EX)
East west Medical College & Hospital

AUDIOLOGICAL REPORT

Patient Name : MAJBAH UDDIN NILOY

03/03/2023

Age : 17 Yrs

Address : RHL, UTTARA

Referred By : Dr. Mir Md. Raihan, MBBS,(DU), DFM

Right



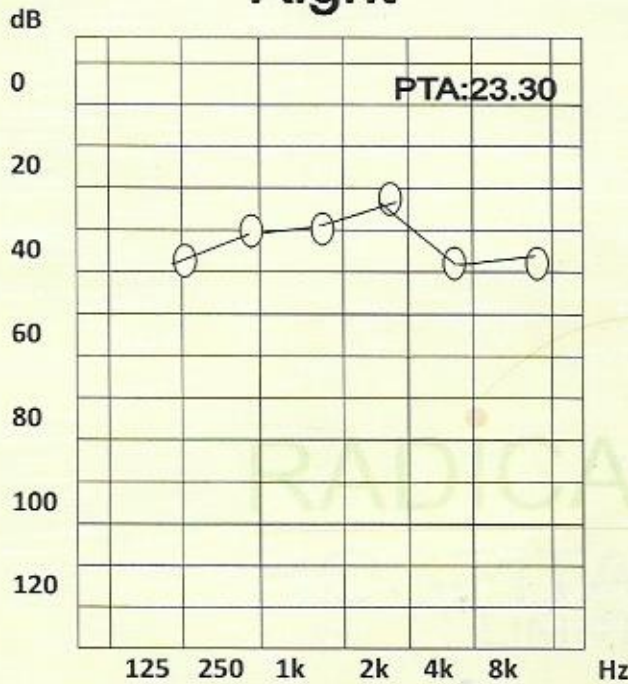

Left



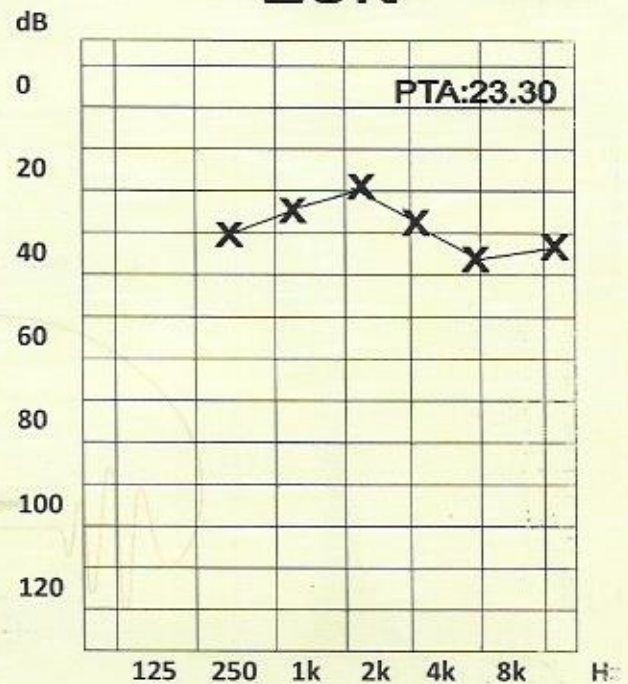

0-25= Normal Hearing.
26-40= Mild Hearing Loss.
41-55= Moderate Hearing Loss.
56-70= Moderately Severe Hearing Loss.
71-90= Severe Hearing Loss.
91-120= Profound Hearing Loss.

	Right Ear	Left Ear
Air Unmasking OX		
Bone Unmasking		
Air Masking OX		
Bone Masking ΔΔ		

Remark's:-

Right Ear: Normal Hearing.

Left Ear: Normal Hearing.

Signature
DR. MIR. MD. RAIHAN
MBBS (DU), DFM, CCD (Bircem), PGT (Ophth)
BMDC A-55144, MMC-BGD-016
DG Shipping Bangladesh Approved
General Physician
Radical Hospitals Limited

Id No : 0069 **Date** : 03-Mar-2023 **D.Date** : 03-Mar-2023
Patient's Name : MAJBAH UDDIN NILOY **Age** : 16Y 11M 0D **Gender** : Male
Specimen : Blood
Doctor Name : Dr. Mir Md. Raihan MBBS,(DU),CCD(BIRDEM),PGT(Eye),DFM

Haematology Report

(Relevant estimations were carried out by Mythic-One Auto Haematology Analyzer & checked manually)

Parameter Name	Results	Reference Range
Hemoglobin (Hb)	14.7 gm/dl	M:13-18 gm/dl. F:11.5-16.5 gm/dl. Child:10-13 gm/dl.
ESR(Westergreen)	05 mm/1st hr	Infant: (One year):8-10 gm/dl. Male:0-10, F:0-20 mm/1st hr.
Total WBC Count(TC)	8,500 /cumm	Adult: 4000 - 11000/cumm. Children: 5,000-15,000/cumm Infant(One Year): 6,000-18,000/cumm
Differential WBC Count (DC)		
Neutrophils	60 %	Child: 25-66 %, Adult: 40-75 %
Lymphocytes	35 %	Child: 52-62 %, Adult: 20-50 %
Monocytes	03 %	Child: 03-07 %, Adult: 02-10 %
Eosinophils	02 %	Child: 01-03 %, Adult: 01-06 %
Basophils	00 %	Adult: 00-01 %
Total Cir. Eosinophils	170 /cumm	50-450/cumm
Total RBC Count	5.77 m/ul	M: 4.5-6.5, F:3.8-5.8 m/ul
HCT/PCV	40.8 %	M: 40-54%, F:37-47%
MCV	70.7 fL	76 - 94 fL
MCH	25.5 pg	27 - 32 pg
MCHC	36.0 g/dL	29 - 34 g/dL
RDW	13.3 %	11 - 16 %
PDW	16.4 fL	35 - 56 fL
Total Platelete Count (PC)	3,35,000 /cumm	150,000-450,000/cumm
MPV	8.7 fL	7.0 - 11.0 fL
PCT	0.291 %	0.1 - 0.2 %
Bleeding Time(BT)	%	10 - 18 %
Clotting Time(CT)	%	0.1- 0.2 %



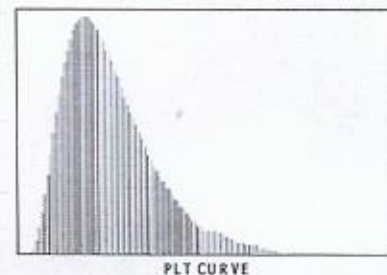

Checked By
Medical Technologist

Dr. Sumaiya Khatun
MBBS,MD(Gold Medalist) (BSMMU)
Associate Professor
Dept. Of Microbiology
East West Medical College & Hospital.

Bill No	DIA23030069	Received Date	03/03/2023
Patient's Name	MAJBAH UDDIN NILOY		
Patient's Age	16Y 11M 0D	Patient's Sex	Male
Ref. by	Dr. Mir Md. Raihan MBBS,(DU),CCD(BIRDEM),PGT(Eye),DFM		
Sample	BLOOD		

BIOCHEMISTRY REPORT

Test Name	Result	ReferenceRange
Random Blood Sugar (RBS)	6.0 mmol/l	4.2 – 6.4 mmol/l
HbA1C	5.6%	4.2 - 6.7 %
Serum Creatinine	1.1 mg/dl	0.3 - 1.3 mg/dl
Liver Function Test		
Serum Bilirubin (Total)	0.9 mg/dl	0.2 - 1.1 mg/dl
Serum AST (SGOT)	18 U/L	Up to 37 U/L

REMARKS (IF ANY)

IN VIEW OF THE LIVER FUNCTION TEST RESULT, HIS BLOOD IS FREE FROM TOXIC EFFECT OF CHEMICALS.

Checked By

Medical Technologist
Radical Hospitals Ltd.

[Signature]

Dr. Sumaiya Khatun
MBBS, MD (Microbiology)
Associate Professor
Dept. of Microbiology
East West Medical College and Hospital

Bill No	DIA23030069	Received Date	03/03/2023
Patient's Name	MAJBAH UDDIN NILOY		
Patient's Age	16Y 11M 0D	Patient's Sex	Male
Ref. by	Dr. Mir Md. Raihan MBBS,(DU),CCD(BIRDEM),PGT(Eye),DFM		
Sample	BLOOD		

SEROLOGICAL REPORT

Test Name

Result

HIV 1 & 2 (Method : (ICT)	Negative
HBsAg (Method : (ICT)	Negative
VDRL	Non-reactive
TB (Method : (ICT)	Negative

Checked By

Medical Technologist
Radical Hospitals Ltd.


  Dr. Sumaiya Khatun
 MBBS, MD (Microbiology)
 Associate Professor
 Dept. of Microbiology
 East West Medical College and Hospital



Bill No	DIA23030069	Received Date	03/03/2023
Patient's Name	MAJBAH UDDIN NILOY		
Patient's Age	16Y 11M 0D	Patient's Sex	Male
Ref. by	Dr. Mir Md. Raihan MBBS,(DU),CCD(BIRDEM),PGT(Eye),DFM		
Sample	URINE		

URINE ROUTINE EXAMINATION

PHYSICAL EXAMINATIONMICROSCOPIC EXAMINATION

Quantity	Sufficient	CELLS / HPF	
Color	Straw	R B C	Nil
Appearance	Clear	Pus Cells	1-2/HPF
Sediment	Nil	Epithelial	2-3/HPF

CHEMICAL EXAMINATIONCASTS / LPF

Reaction	Acidic	R B C	Nil
Albumin	NIL	W B C	Nil
Sugar	NIL	Epithelial	Nil
Ex.Phosphate	Nil	Granular	Nil
		Hyaline	Nil

ON REQUESTCRYSTALS & OTHERS

Bile Salt	Not Done	Urates	Nil
Bile Pigment	Not Done	Uric Acid	Nil
Ketones	Not Done	Calcium oxalate	Nil
Urobilinogen	Not Done	Amor. Phos	Nil
B.J. Protein	Not Done	Hippurate crystal	NIL

Checked By

Medical Technologist
Radical Hospitals Ltd.

Dr. Sumaiya Khatun
MBBS, MD (Microbiology)
Associate Professor
Dept. of Microbiology
East West Medical College and Hospital

Bill No	DIA23030069	Received Date	03/03/2023
Patient's Name	MAJBAH UDDIN NILOY		
Patient's Age	16Y 11M 0D	Patient's Sex	Male
Ref. by	Dr. Mir Md. Raihan MBBS,(DU),CCD(BIRDEM),PGT(Eye),DFM		
Sample	URINE		

DRUG ABUSE TEST

METHOD: Immunochromatographic Assay (Rapid one Step Test)

Test Name	Result
-----------	--------

Drug Level of Urine

Cocaine	Negative
Morphine	Negative
Marijuana	Negative
Barbiturates	Negative
Amphetamines	Negative
Phencyclidine	Negative
Alcohol	Negative
Benzodiazepines	Negative
Methadone	Negative
Propoxyphene	Negative

Checked By

Medical Technologist
Radical Hospitals Ltd.

Dr. Sumaiya Khatun
MBBS, MD (Microbiology)
Associate Professor
Dept. of Microbiology
East West Medical College and Hospital