REPORT OF MEDICAL EXAMINATION OF SEAFARER BY AN APPROVED MEDICAL EXAMINER.

As per Merchant Shipping (Medical Examination) Rules 2000 and ISM / STCW code 1/9 and ILO convention 147 (MLC 2006)

DR. MIR MD. RAIHAN MBBS,(DU), DFM

RADICAL HOSPITAL LIMITED,
35 SHAH MAKDUM AVENUE, UTTARA, DHAKA-1230.
TEL: +88027920116, +88 01955567000. EMAIL: radical_hospitals@yahoo.com

Name: HASAN (Surname) MD ASHIK (First Name) Sex: M Serial No:

Date of Birth: 07/03/1996 PP/CDC: C10/9168 (Middle Initial) Rank: JUNIOR OFFICER

Vessel: MT HONG KONG DAWN Type: CRUDE OIL TANKER Route: WORLD WIDE

Home Address: GANGANANDOPUR, NOHATA, MOHAMMADPUR MAGURA

Company Name : WALLEM SHIPMANAGEMENT

Medical History

Please answer the following to the best of your knowledge.

Is there any past / present history of any of the following	Candidate Declaration Yes	Candidate Declaration No	Examiner Record Yes	Examiner Record No
Severe one-sided headaches (Migraine)		✓		✓
Head Injury / Concussion / Loss of Memmory		✓		✓
Fits / Epilepsy / Dizziness / Fainting		✓		✓
Eye / Vision Problems (Glasses, etc)		✓		✓
Hearing Impairment		✓		✓
Ear / Nose / Throat problems		✓		✓
Stomach / Bowel disorders		✓		✓
Gall stones / Kidney disorders		✓		✓
Jaundice / Liver Disease		✓		✓
Piles / Varicose veins		✓		✓
Blood Disorder		✓		✓
Female Disorder		✓		✓
Notes				

	Candidate Declaration Yes	Candidate Declaration No	Examiner Record Yes	Examiner Record No
Hernia / Hydrocoele / Appendicitis		✓		✓
High / Low blood pressure / Heart disease		✓		✓
Asthama / Bronchitis / Tuberculosis		✓		✓
Allergy / Skin disease		✓		✓
Infection / Contagious Disease		✓		✓
Addiction to alcohol / drugs / tobacco		✓		✓
Fracture / Dislocation / Injury / Amputation		✓		✓
Major / Minor Operation		✓		✓
Diabetes		✓		✓
Nervous / Mental disease / Sleep disorder		✓		✓
Mallignant disease (Cancer)		✓		✓
Signed off on medical grounds / Declared Unfit		✓		✓

Medical Examination

Height	Weight in Kgs	Chest Insp-Exp	Blood Pressure in mm of Hg	Pulse--Beats / min	Resp.Rate / min	General Condition
167cm	87kg.	43-41 cms	120/80 mmHg	78 b/mi	19 b/min	Good

Distant Vision	Uncorrected	Corrected
Right Eye	6/6	
Left Eye	6/6	

Field of Vision: Normal / Abnormal

Colour Vision		Normal	Abnormal
	Ishihara		
	Other	Normal	Abnormal

Audiometry	Hz	500	1000	2000	3000	4000	5000	6000	8000
Right Ear	dB	20	20	20					
Left Ear	dB	20	20	25					

Hearing	Right Ear	Left ear
	4	4

Systemic Examination

	Normal	Abnormal
Head & Neck	✓	
Eyes	✓	
Ears / Nose / Throat	✓	
Teeth / Oral Cavity	✓	
Musculo-Skeletal system	✓	
Nervous system	✓	
Reflexes	✓	
Skin	✓	

Notes

FIT FOR SEA SERVICE
AS
AS PER MLC 2006
Enhanced GARD Medicals done

	Normal	Abnormal
Respiratory system	✓	
Cardiovascular system	✓	
Per Abdomen	✓	
Genito-urinary system	✓	
Others	✓	
Hernia / Hydrocoele	✓	
Varicose Veins	✓	
Fissure/Fistula/Piles	✓	

Investigations

Blood	Result	Normal
Hemoglobin	14.5 gm%	14-16 gm %
Total WBC count	7100 cu.mm	4000-11000 / cu.mm
Neu 67 % Lymp 29 % Eos 02 Baso 00 % Mo 02 %		
Malarial parasite	Not Found	
ESR	08 mm / 1st hour	1- - 15 mm / hr
SGPT	22 U/L	9--43 U / L
S.Cholesterol	165 mg/dl	145--260 mg / dl
S.Triglycerides	86 mg/dl	upto 200 mg /dl
Blood Sugar	RBS 5.5 PPBS	upto 125 mg %
HbsAg	Negative	
HIV I & II	Negative	
VDRL	Not Reactive	
Others		
Blood Group	B+VE	GGTP U/L

Urine	
Colour	Straw
Specific Gravity	N/A
pH	N/A
Albumin	Nil
Sugar	Nil
Bile pigment	Nil
Bile salts	Nil
Occult blood	Nil
RBC cells	Nil
Leucocytes	Nil
Others	

ECG : Normal. **TMT:** N/D

X-Ray Chest: Normal

Spirometry: N/D

Drugs of Abuse: Negative

USG: Normal

Result of Medical Examination

On the basis of the examinee's history, clinical examination and diagnostic tests, I,Dr. MIR MD Raihan , hereby declare the examinee medically

Fit Unfit Temporarily unfit Permanently unfit Should be re-examined in days / weeks / months.

Remarks / Recommendations

I, Doctor's Name: DR.MIR MD. RAIHAN certify that all information required under Annexure E & F of M.S. (Medical Examination) Rules 2000 is incorporated in this Certificate

This certificate is valid till: 02 MAR 2025

Candidate's Signature

Date: 03 MAR 2023

Radical Hospitals Ltd. ★ As Per-MLC-2006 ★ Approved by Department of Shipping

Doctor's signature:

DR. MIR. MD. RAIHAN
MBBS (DU), DFM, CCD (Birdem), PGT (Ophth)
BMDC A-55144, MMC-BGD-016
DG Shipping Bangladesh Approved
General Physician
Radical Hospitals Limited

04.2023.3488

MEDICAL CERTIFICATE FOR PERSONNEL SERVICE ON BOARD
REPUBLIC OF PANAMA

SURNAME: HASAN	GIVEN NAME (S): MD ASHIK
DATE OF BIRTH: DAY 07 MONTH 03 YEAR 1996	PLACE OF BIRTH CITY MAGURA COUNTRY BGD / SEX MALE ☑ FEMALE ☐
POSITION ON BOARD: MASTER ☐ DECK OFFICER ☑ ENGINEERING OFFICER ☐ RADIO OPERATOR ☐ RATING ☐	MAILING ADDRESS OF APPLICANT: GANGANANDOPUR NOHATA, MOHAMMADPUR, MAGURA

DECLARATION OF THE AUTHORIZED PHYSICIAN

VISION			COLOR TEST TYPE	HEARING
	WITHOUT GLASSES	WITH GLASSES	☑ BOOK	
RIGHT EYE	6/6	—	☑ LANTERN	RIGHT EAR MH
			YELLOW MH RED MH	
LEFT EYE	6/6	—	GREEN MH BLUE MH	LEFT EAR MH

Confirmation that identification documents were checked at the point of examination: YES ☑ NO ☐

Hearing meets the standards in STCW Code, Section A-1/9? YES ☑ NO ☐ NOT APLICABLE ☐

Unaided hearing satisfactory? YES ☑ NO ☐

Visual acuity meets standards in STCW Code, Section A-1/9? YES ☑ NO ☐

Colour vision meets standards in STCW Code, Section A-1/9? YES ☑ NO ☐
(the visual test it is required every six years)
Date of the last colour vision test: (Day/Month/Year) 03 MAR 2023

Are glasses or contact lenses necessary to meet the required vision standards? YES ☐ NO ☑

Able for watchkeeping? YES ☑ NO ☐

Is applicant taking any non-prescription or prescription medications? YES ☐ NO ☑

Is the seafarer free from any medical condition likely to be aggravated by service at sea or to render the seafarers unfit for such service or to endanger the health of other persons on board? YES ☑ NO ☐

Hereby I declare that I am in knowledge of the contents of the Physical Examination.

Signature of Applicant	Name of Applicant	Date
	HASAN MD ASHIK	03 MAR 2023

CIRCLE APPROPIATE CHOICE: (HE / SHE) IS FOUND TO BE (FIT / NOT FIT) FOR DUTY AS A (MASTER / DECK OFFCIER / ENGINEERING OFFICER / RADIO OPERATOR / RATING) (WITHOUT ANY / WITH THE FOLLOWING) RESTRICTIONS:

FIT FOR DUTY ON BOARD SHIP

NAME AND DEGREE OF PHYSICIAN: DR. MIR MD. RAIHAN MBBS,(DU), DFM REG: A-55144

ADDRESS: RADICAL HOSPITAL LIMITED SECTOR-12, UTTARA, DHAKA-1230

NAME OF PHYSICIAN'S CERTIFICATING AUTHORITY: DG SHIPPING BANGLADESH

DATE OF ISSUE PHYSICIAN'S CERTIFICATE: 06-MAY-2014

SIGNATURE OF PHYSICIAN: | STAMP OF PHYSICIAN: Radical Hospitals Ltd. As Per MLC-2006 | DATE: 03 MAR 2023

EXPIRY DATE OF CERTIFICATE: 02 MAR 2025

This certificate is issued by the Panama Maritime Authority in compliance with the requirements of the STCW Convention, 1978, as amended and the Maritime Labour Convention, 2006.

DR. MIR. MD. RAIHAN
MBBS (DU), DFM, CCD (Birdem), PGT (Ophth)
BMDC A-55144, MMC-BGD-016
DG Shipping Bangladesh Approved
General Physician
Radical Hospitals Limited

RADICAL HOSPITAL LIMITED

radical_hospitals@yahoo.com, www.radicalhospital.com

Id No : 0065	**Date :** 03-Mar-2023	**D.Date :** 03-Mar-2023
Patient's Name : HASAN MD ASHIK	**Age :** 26Y 11M 24D	**Gender:** Male
Specimen : Blood		
Doctor Name : Dr. Mir Md. Raihan MBBS,(DU),CCD(BIRDEM),PGT(Eye),DFM	CDC NO:C/O/9168	

Haematology Report

(Relevant estimations were carried out by Mythic-One Auto Haematology Analyzer & checked manually)

Parameter Name	Results	Reference Range
Hemoglobin (Hb)	**14.5** gm/dl	M:13-18 gm/dl. F:11.5-16.5 gm/dl. Child:10-13 gm/dl. Infant: (One year):8-10 gm/dl.
ESR(Westergreen)	**08** mm/1st hr	Male:0-10, F:0-20 mm/1st hr.
Total WBC Count(TC)	**7,100** /cumm	Adult: 4000 - 11000/cumm. Children: 5,000-15,000/cumm Infant(One Year): 6,000-18,000/cumm
Differential WBC Count (DC)		
Neutrophils	**67** %	Child: 25-66 %, Adult: 40-75 %
Lymphocytes	**29** %	Child: 52-62 %, Adult: 20-50 %
Monocytes	**02** %	Child: 03-07 %, Adult: 02-10 %
Eosinophils	**02** %	Child: 01-03 %, Adult: 01-06 %
Basophils	**00** %	Adult: 00-01 %
Total Cir. Eosinophils	**142** /cumm	50-450/cumm
Total RBC Count	**4.82** m/ul	M: 4.5-6.5, F:3.8-5.8 m/ul
HCT/PCV	**39.4** %	M: 40-54%, F:37-47%
MCV	**81.7** fL	76 - 94 fL
MCH	**30.1** pg	27 - 32 pg
MCHC	**36.8** g/dL	29 - 34 g/dL
RDW	**13.1** %	11 - 16 %
PDW	**17.7** fL	35 - 56 fl
Total Platelete Count (PC)	**1,10,000** /cumm	150,000-450,000/cumm
MPV	**12.3** fL	7.0 - 11.0 fL
PCT	**0.135** %	0.1 - 0.%
Bledding Time(BT)	%	10 - 18 %
Cloting Time(CT)	%	0.1- 0.2 %

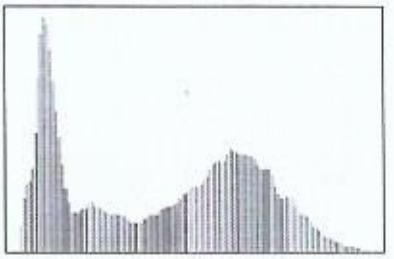

WBC CURVE

RBC CURVE

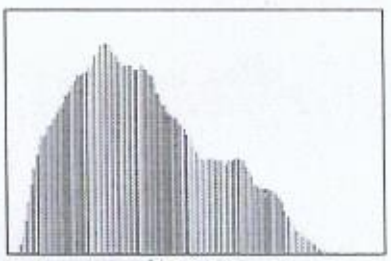

PLT CURVE

Checked By
Medical Technologist

Dr. Sumaiya Khatun
MBBS,MD(Gold Medalist) (BSMMU)
Associate Professor
Dept. Of Microbiology
East West Medical College & Hospital.

RADICAL HOSPITAL LIMITED

radical_hospitals@yahoo.com, www.radicalhospital.com

Bill No	DIA23030065	Received Date	03/03/2023
Patient's Name	HASAN MD ASHIK		
Patient's Age	26Y 11M 24D	Patient's Sex	Male
Ref. by	Dr. Mir Md. Raihan MBBS,(DU),CCD(BIRDEM),PGT(Eye),DFM	CDC NO	C/O/9168
Sample	**BLOOD**		

BIOCHEMISTRY REPORT

Test Name	Result	Reference Range
Random Blood Sugar (RBS)	5.5 mmol/l	4.2 – 6.4 mmol/l
HbA1C	5.1%	4.2 - 6.7 %
Serum Creatinine	0.9 mg/dl	0.3 - 1.3 mg/dl
Liver Function Test		
Serum Bilirubin (Total)	0.7 mg/dl	0.2 - 1.1 mg/dl
Serum ALT (SGPT)	32 U/L	Up to 40 U/L
Serum AST (SGOT)	29 U/L	Up to 37 U/L
Serum Alkaline Phosphatase	155 U/L	98 - 279 U/L
Lipid profile		
Serum Cholesterol	165 mg/dl	up to 200 mg/dl
Serum HDL- Cholesterol	41 mg/dl	>35 mg/dl
Serum Triglyceride	138 mg/dl	50 - 150 mg/dl
Serum LDL- Cholesterol	96 mg/dl	<130 mg/dl

REMARKS (IF ANY)

IN VIEW OF THE LIVER FUNCTION TEST RESULT, HIS BLOOD IS FREE FROM TOXIC EFFECT OF CHEMICALS.

Checked By

Medical Technologis
Radical Hospitals Ltd.

Dr. Sumaiya Khatun
M BBS, MD (Microbiology)
Associate Professor
Dept. of Microbiology
East West Medical College and Hospital

RADICAL HOSPITAL LIMITED

radical_hospitals@yahoo.com, www.radicalhospital.com

Bill No	DIA23030065	Received Date	03/03/2023
Patient's Name	HASAN MD ASHIK		
Patient's Age	26Y 11M 24D	Patient's Sex	Male
Ref. by	Dr. Mir Md. Raihan MBBS,(DU),CCD(BIRDEM),PGT(Eye),DFM		CDC NO:C/O/9168
Sample	BLOOD		

BIOCHEMISTRY REPORT

Test Name	Result	Reference Range
HbA1C	5.2 %	4.2 - 6.7 %
Gamma GT	34 U/L	Adult Males : <55
Total Protein	6.4 g/dl	6.3-7.9 g/dl
Renal Funtion Test		
Serum (BUN)	21 mg/dl	7-23 mg/dl
Serum Creatinine	0.9 mg/dl	0.3 - 1.3 mg/dl
Serum Uric Acid	4.3 mg/dl	2.5-6.8 mg/dl

Checked By

Medical Technologis
Radical Hospitals Ltd.

Dr. Sumaiya Khatun
MBBS, MD (Microbiology)
Associate Professor
Dept. of Microbiology
East West Medical College and Hospital

RADICAL HOSPITAL LIMITED

radical_hospitals@yahoo.com, www.radicalhospital.com

Bill No	IDA221203065	Received Date	03/03/2022
Patient's Name	HASAN MD ASHIK		
Patient's Age	26Y 11M 24D	Patient's Sex	Male
Ref. by	Dr. Mir Md. Raihan MBBS,(DU),CCD(BIRDEM),PGT(Eye),DFM		CDC NO:C/O/9168
Sample	BLOOD		

SEROLOGYCAL REPORT

Test Name	Result
HIV 1 & 2 (Method : (ICT)	Negative
HBsAg (Method : (ICT)	Negative
VDRL	Non-reactive
Hept C Virus	Negative

BLOOD GROUPINGResult	
ABO Blood Group	"A" (+ve)
Rh(D)Factor	Positive

Checked By

Medical Technologis
Radical Hospitals Ltd.

Dr. Sumaiya Khatun
MBBS, MD (Microbiology)
Associate Professor
Dept. of Microbiology
East West Medical College and Hospital

radical_hospitals@yahoo.com, www.radicalhospital.com

RADICAL HOSPITAL LIMITED

Bill No	DIA23030065	Received Date	03/03/2023
Patient's Name	HASAN MD ASHIK		
Patient's Age	26Y 11M 24D	Patient's Sex	Male
Ref. by	Dr. Mir Md. Raihan MBBS,(DU),CCD(BIRDEM),PGT(Eye),DFM	CDC NO	C/O/ 9168
Sample	URINE		

URINE ROUTINE EXAMINATION

PHYSICAL EXAMINATIONMICROSCOPIC EXAMINATION

Quantity	Sufficient	CELLS / HPF	
Colo	Straw	R B C	Nil
Appearance	Clear	Pus Cells	1-2/HPF
Sediment	Nil	Epithelial	2-3/HPF

CHEMICAL EXAMINATIONCASTS / LPF

Reaction	Acidic	R B C	Nil
Albumin	NIL	W B C	Nil
Sugar	NIL	Epithelial	Nil
Ex.Phosphate	Nil	Granular	Nil
		Hyaline	Nil

ON REQUESTCRYSTALS & OTHERS

Bile Salt	Not Done	Urates	Nil
Bile Pigment	Not Done	Uric Acid	Nil
Ketones	Not Done	Calcium oxalate	**Nil**
Urobilinogen	Not Done	Amor. Phos	Nil
B.J. Protein	Not Done	Hippurate crystal	NIL

Checked By

Medical Technologis
Radical Hospitals Ltd.

Dr. Sumaiya Khatun
MBBS, MD (Microbiology)
Associate Professor
Dept. of Microbiology
East West Medical College and Hospital

Bill No	DIA23030065	Received Date	03/03/2023
Patient's Name	HASAN MD ASHIK		
Patient's Age	26Y 11M 24D	Patient's Sex	Male
Ref. by	Dr. Mir Md. Raihan MBBS,(DU),CCD(BIRDEM),PGT(Eye),DFM	CDC NO	C/O/ 9168
Sample	URINE		

DRUG ABUSE TEST

METHOD: Immunochromatographic Assay (Rapid one Step Test)

Test Name	Result
Drug Level of Urine	
Cocaine	Negative
Morphine	Negative
Marijuana	Negative
Barbiturates	Negative
Amphetamines	Negative
Phencyclidine	Negative
Alcohol	Negative
Benzodiazepines	Negative
Methadone	Negative
Propoxyphene	Negative

Checked By

Medical Technologis
Radical Hospitals Ltd.

Dr. Sumaiya Khatun
MBBS, MD (Microbiology)
Associate Professor
Dept. of Microbiology
East West Medical College and Hospital

RADICAL HOSPITAL LIMITED
radical_hospitals@yahoo.com, www.radicalhospital.com

Date: 03/03/2023

EYE EXAMINATION REPORT

NAME:	**HASAN MD ASHIK**		
AGE:	**27 YRS**	**RANK: JR. OFF**	**CDC NO: C/O/9168**

VISUAL ACUITY: RIGHT LEFT

UNAIDED 6/6 6/6.

AIDED

COLOUR VISION: NORMAL / BLIND

OPINION : UNFIT / FIT FOR EMPLOYMENT ON BOARD

Dr. Mir Md. Raihan
MBBS, PGT (Ophthalmology)
Assistant Registrar (EX)
East west Medical College & Hospital

radical_hospitals@yahoo.com, www.radicalhospital.com

RADICAL HOSPITAL LIMITED

Patient's Name	:	**HASAN MD ASHIK**	ID NO	:	**23030065**
Age	:	**27 Yrs**	Date	:	**03/03/2023**
Sex	:	**Male**			
Referred by	:	**Dr. Mir Md. Raihan - MBBS (DU), DFM**			
Nature of Specimen	:				

Dental Examination Reports

On Examination

1. Dental Caries : Absent
2. Calculus : Absent
3. Missing : Absent
4. Gum Condition : Normal
5. Filling : No
6. Root Canal Treatment : No
7. Any Bridge/Denture/Crown : No
8. Oral Hygine : Normal

Comments : Normal

Dr. Mir Md. Raihan
MBBS (DU,) CCD (Birdem), PGT (opth)
Reg- A55144 BGD-016(MMC)
DG Shipping Bangladesh Approved
Malaysian Medical Council Approved
General Physician
Radical Hospitals Limited

RADICAL HOSPITAL LIMITED
radical_hospitals@yahoo.com, www.radicalhospital.com

DEPARTMENT OF RADIOLOGY & IMAGING

ID. No.	:	23030065	Receive:03/03/2023	Print: 03/03/2023
Patient's Name	:	**HASAN MD ASHIK**		
Age	:	27 Yrs	*Sex*	: M
Refd. by	:	Dr. Mir Md. Raihan MBBS,(DU),CCD(BIRDEM),PGT(Eye),DFM		

X-RAY OF CHEST (DIGITAL)

Diaphragm : Both hemidiaphragm are normal in position.
C-P angles are clear.

Heart : Normal in T.D.

Lung : Lung fields are clear.

Bony thorax : Reveals no abnormality.

Comments : **Normal chest skiagram.**

Prof. Dr. Md. Mojibor Rahman
MBBS. DMRD (Radiology & Imaging)
Head of the Department (Radiology & Imaging)
Sylhet Women's Medical COllege Hospital

This report has been electronically signed.

RADICAL HOSPITAL LIMITED
radical_hospitals@yahoo.com, www.radicalhospital.com

TREADMILLSTRESS TEST

Patient ID	23030065	Test Date	03-03-2023		
Patient Name	HASAN MD ASHIK	Age	27 Yrs	Sex	Male
Attending Dr.	Dr. ROSEYAT PERVEEN				

Total Exercise Time : 09:10 Min
Max.HR attained : 163 bpm.
% of max.pred. hR : 98 %
Max. Pred HR : 167 bpm.
Maximum BP : 150/90 mmHg.
Max. work load attained :13.10METS.
Indication : Screening for IHD.
Risk Factors :
Reason for Termina : Attainment of THR.
Test Profile : BRUCE
Symptoms :
Summary Result ⇒ **NEGATIVE**
Comments :

- **HASAN MD ASHIK** performed stress test in Bruce protocol for the evaluation of IHD (angina pectoris).
- Exercise capacity was good.
- Inotropic and chronotropic responses were normal.
- Stress test was terminated because of Attainment of THR
- ECG at rest showed no abnormality.
- ECG during exercise & Recovery showed no significant ST-T changes.

Conclusion : Stress test is **NEGATIVE** for ECG evidence of promotable myocardial ischemia.

Dr. ROSEYAT PERVEEN
MBBS, MD (Cardiology), NICVD, Dhaka
Consultant, IBN SINA D-Lab, Uttara, Dhaka

ID: 230300
ASHIK HASAN
Male 27Years

03-03-2023 11:24:47 AM

HR	: 88	bpm
P	: 100	ms
PR	: 122	ms
QRS	: 98	ms
QT/QTc	: 338/409	ms
P/QRS/T	: 48/17/13	°
RV5/SV1	: 1.511/1.340	mV

Diagnosis Information:
Sinus rhythm
Normal ECG

Report Confirmed by:

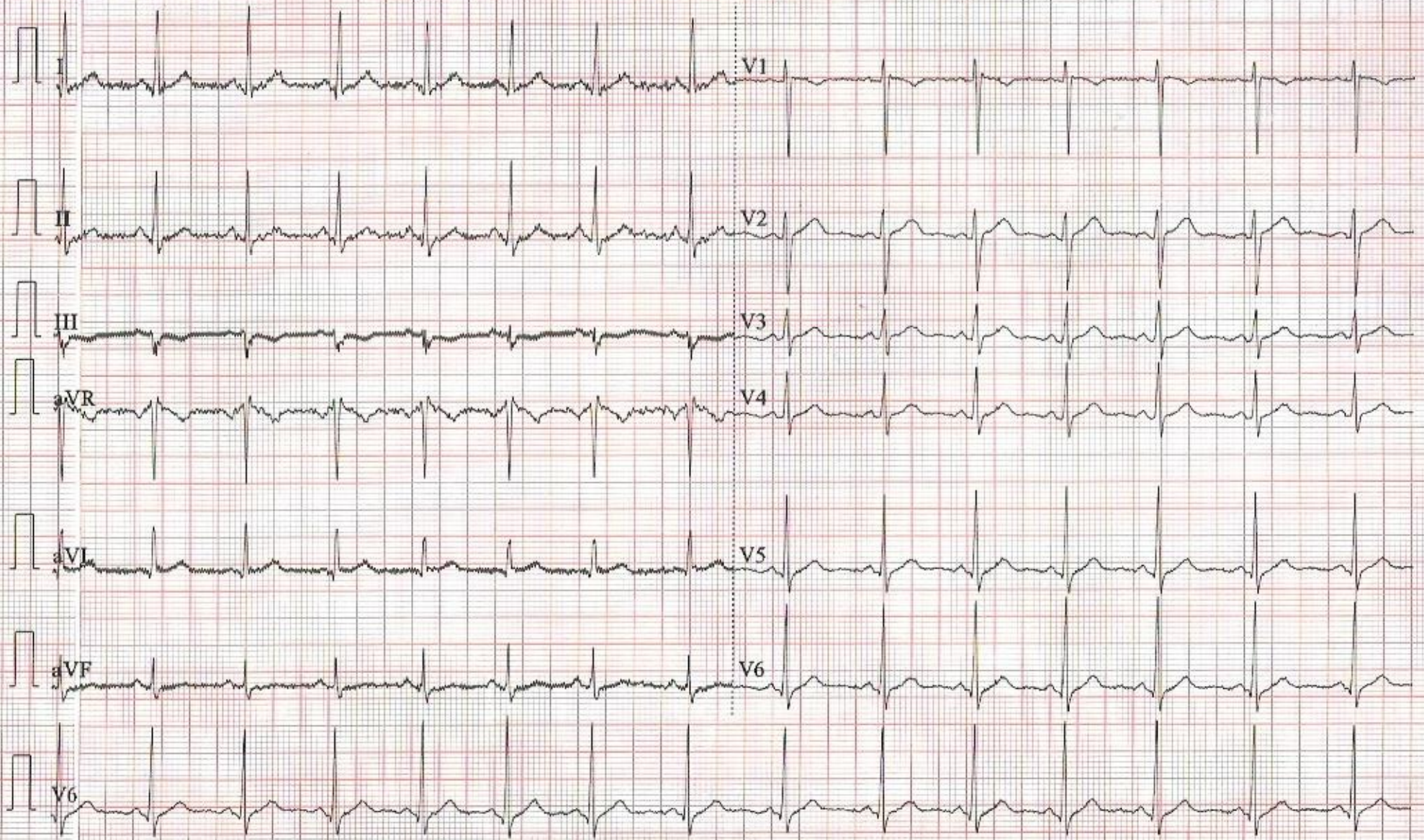

0.67 45Hz AC50 25mm/s 10mm/mV 2*5.0s+1r ♥88 SE-1200Express V2.21 Glasgow V28.6.0 Radical Hospital

radical_hospitals@yahoo.com, www.radicalhospital.com

RADICAL HOSPITAL LIMITED

DEPARTMENT OF RADIOLOGY & IMAGING

ID. No.	:	23030065	Receive: Print: 03/03/2023		
Patient's Name	:	**HASAN MD ASHIK**			
Age	:	27 YRS	*Sex*	:	M
Refd. by	:	**Dr. Mir Md. Raihan MBBS,(DU),CCD(BIRDEM),PGT(Eye),DFM**			

ELECTROCARDIOGRAM (E.C.G) REPORT

Rate	:	88 b/min
Rhythm	:	Regular
P-Wave	:	Normal
P-R Interval	:	Normal
QRS Complex	:	Normal
ST. Segment	:	Is electric
T. Wave	:	Normal

Impression : **Findings are within normal limit.**

Dr. Debashish Paul
MBBS, MD (Cardiology)
Associate Professor
Department of Cardiology
Sylhet Women's Medical College Hospital

This report has been electronically signed

RADICAL HOSPITAL LIMITED
radical_hospitals@yahoo.com, www.radicalhospital.com

AUDIOLOGICAL REPORT

Patient Name : **HASAN MD ASHIK** **03/03/2023**
Age : **27 Yrs**
Address : RHL, UTTARA
Referred By : Dr. Mir Md. Raihan , MBBS,(DU), DFM

Right

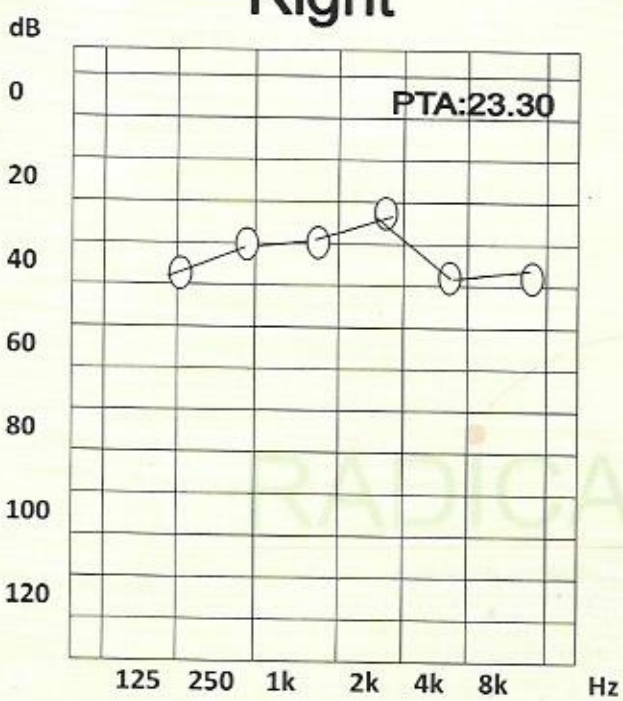

Left

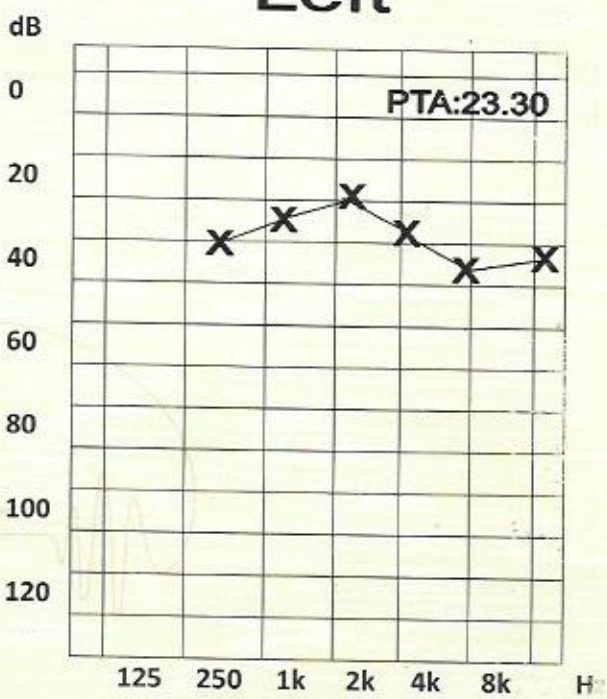

0-25= Normal Hearing.
26-40= Mild Hearing Loss.
41-55= Moderate Hearing Loss.
56-70= Moderately Severe Hearing Loss.
71-90= Severe Hearing Loss.
91-120= Profound Hearing Loss.

	Right Ear	Left Ear
Air Unmasking OX		
Bone Unmasking		
	Right Ear	**Left Ear**
Air MaskingOX		
Bone Masking ΔΔ		

Remark's:-

Right Ear: Normal Hearing.

Left Ear: Normal Hearing.

radical_hospitals@yahoo.com, www.radicalhospital.com

RADICAL HOSPITAL LIMITED

Patient's Name	:	**HASAN MD ASHIK**	ID NO	:	23030065
Age	:	**27 Yrs**	Date	:	03/03/2023
Sex	:	Male			
Referred by	:	**Dr. Mir Md. Raihan MBBS,(DU), DFM**			
Nature of Specimen	:				

PULMONARY FUNCTION TEST (SPIROMETRY)

FVC	= 6
FEV	= 5
FEV/FVC	= 80%

Comments: Normal Lung Function

Checked By

Dr. Mir Md. Raihan
MBBS (DU) CCD(Birdem),PGT (opth)
Reg- A55144 BGD-016(MMC)
DG Shipping Bangladesh Approved
Malaysian Medical Council Approved
General Physician
Radical Hospitals Limited

RADICAL HOSPITAL LIMITED

radical_hospitals@yahoo.com, www.radicalhospital.com

Patient ID	23030065	Voucher No	
Test Name	USG OF WHOLE ABDOMEN	Delivery Date	03/03/2023
Patient Name	HASAN MD ASHIK		
Age	27 YRS	Sex	Male
Refd. By	DR. MIR MD. RAIHAN MBBS,(DU),DFM		

THANK YOU FOR THE COURTESY OF THIS REFERRAL

LIVER :- Is normal in size 13.1cm shape and position. The echogenicity of the parenchyma is normal. Intrahepatic biliary channel are not dilated. No focal lesion is seen.

GALL BLADDER :- Normal size regular in shape. **Lumen is normal**.

Wall thickens is normal.

CBD & Intrahepatic biliary trees are not dilated. Diameter of CBD is normal.

PANCREASE :- Is normal in size margin are regular parenchyma show normal echo-texture pancreatic duct is not dilated. No focal area of altered echogenicity or calcification is seen.

SPLEEN :- Is normal in size and shape uniform in echo-texture.

BOTH KIDNEYS :- Are normal in size. RK-8.9cm, LK-9.2cm The cortical echogenicity are normal with clear cortico–medullar differentiation. The cortical thicknesses are normal. The renal sinus shows normal echogenicity and thickness. P-C systems are not dilated.

URINARY BLADDER : Is well filled. Wall thickness is within normal limit. No intravesicle lesion is seen

Prostate: Normal size regular in shape. Echogenicity is homogenous.

COMMENT: Normal Study.

Sonologist

Dr. Asma Ahmed
MBBS,CMU,DMU
PGT(Gynae & obs)
Advanced Training in TVS

INTERNATIONAL CERTIFICATE OF VACCINATION OR REVACCINATION AGAINEST CHOLERA
CERTIFICAT INTERNATIONUAX DE VACCINATION OU DE REVACCINATION CON IRE LE CHOLERA

HASAN MD ASHIK

This is to certify that / JE Soussigne' (e) certifie que | date of birth / no' (e) le 07/03/1996 | Sex / sexe M

Whose signature follows / dont la signature suit

has on the Date indicated been vaccinated or revaccinated against cholera
a e'te' vaccine (e) ar revaccine' (e) contre le fievre jaune a la datc indiquee.

Date	Signature and professional Status of Vaccinator Signature et qualite profess-sionelle vaccinateur	Approved Stamp Cechet d'authentiftcation
1	03 MAR 2023	CENTER FOR VACCINATION 35, Shahid Abdullah Avenue Uttara, Dhaka BANGLADESH
2	DR. MD. RAIHAN MBBS, DPH, CCD (Denmark), PGT (Germany) BMDC A-55144, MMC-BGD-016 DG Shop-oo Bangladesh Approved General Physician Evercare Hospitals Limited	ORAL CHOLERA "DUKORAL" Valid Upto 2 yrs
3		
4		

The validity of this certificate shall extend for a period of two years, beginning six days after the first injection of vaccine or in the ev6nt of revaccination within such period of two years, on the date of that revaccination.

Notwithstanding the above provision in the case of a pilgrim,.tins certificate shall indicate that two injections have been given at an interval of seven days and its validity shall commence from the date of the second injection.

The approved stamp mentioned above must be in a form prescribed by the health administration of the territory in which the vaccination is perfomed.
Any amendment of this certificate or erasure or failure to complete any pan of it. May render in invalid.

La validity dece certificate couvre unc period de six mois commencent six Jours a prea is premiere injection du vaccin ou, dans le cai a" une revaccination a, cour. d;;gtte period do six mois jour de cettc revaccination.

Nonobstant les. despositions ci-dessue dans le cas d' un pelerin le present certificate dottlalre mention de deux injections partiquees a sept jours d'. intervaile et sa validite cofllmence lejour dc la seconde. injection:

De cachet d' authentificalion doit etre c_anforme au modele present per I, administration sanitaite du territoire ou la vaccination est effectuee. j

Toute correction ou rahfe sur le certificate ou I o. mission d' une quclconquc des mantions qu il comporte pe ut effectersa validite.

INTERNATIONAL CERTIFICATE OF VACCINATION OR REVACCINATION AGAINEST YELLOW FEVER
CERTIFICAT INTERNATIONUAX DE VACCINATION OU DE REVACCINATION CONTRE LA FIEVRE JAUNE

HASAN MD ASHIK

This is to certify that / JE Soussigne' (e) certifie que | date of birth / no' (e) le 07/03/1996 | Sex / sexe M

Whose signature follows / don't la signature suit

has on the Date indicated been vaccinated or revaccinated against cholera
a e'te' vaccine (e) ar revaccine' (e) contre le fievre jaune a ia datc indiquee.

Date	Signature and professional Stahtus of Vaccinator Signature et titre du vaccinateur	Manufacturer and batch no of vaccine Fabricanl du vaccin et nunnc' ro du lot	Official sump of vaccinating centre Cachet officicl du centre de vaccination
1	03 MAR 2023	YELLOW FEVER VACCINE L NO DAKAR	CENTER FOR VACCINATION 35, Shah Makhdum Avenue Uttara, Dhaka BANGLADESH
2	DR. MIR MD. RAIHAN MBBS (DU), DFM, CCD (Badem), PGT (Ophth) BMDC A-55144, MMC-BGD-016 DG Shipping Bangladesh Approved General Physician Radical Hospitals Limited		
3			
4			

This certificate is valid only if the vaccine used has been approved by the world I Icalih organization and vaccinating.centre has been designated by health administration for the territory in which that centre Is situated.

The validity of his certificate shall extend for a period of ten years, beginning in days after the date of vaccination or in the event of a revaccination within sch period often years, from the date of the revaccinalion.

This certificate must be signed by a medical practitioner in his own hand; his official stamp is not an accepted substitute for die signature.

Any amendment of this certificate, or erasure, of failure to complete any part of it, may render it invalid.

Ce certificate n' est avalable que si Ic vaccina employe" a c-' tc,' a approve" par I' organisa_ tion Mondiale de la santc" et sile centre a" uaiiif,aiion ae" tc'tra6fiiiie pali-aminsIralion sanitaire du (erriloire dans Icqucl'ce centre est siture;.

La validite' de ce certilicat couvrc une pe'riodc de dix ans comencant dix joursaprcs la date de,la vaccination ou, dans le cas dune reiaccinaiion.u .ou., a.-cittc lie,iio,i. a" dix ans. lejour de cettc revaccination.

Ca certificate do it ctrc signc'uq1 un me'decin de sa propre main, son cachet offiiciar nc pouvant cue conside' commc Icnant lieu de signature.

Toute eoreciion ou rahire sur Ic certificate ou I'omission d' une quelconque des mentions qu'il comporte pent allectcr sa validite.