

REPORT OF MEDICAL EXAMINATION OF SEAFARER BY AN APPROVED MEDICAL EXAMINER.

As per Merchant Shipping (Medical Examination) Rules 2000 and ISM / STCW code 1/9 and ILO convention 147 (MLC 2006)

DR. MIR MD. RAIHAN MBBS, (DU), DFM

RADICAL HOSPITAL LIMITED,

35 SHAH MAKDUM AVENUE, UTTARA, DHAKA-1230.

TEL: +88027920116, +88 01955567000. EMAIL: radical_hospitals@yahoo.com

Name: CHANDLER DILIP ANANDA Sex: M Serial No: _____
 Surname First Name Middle Initial
 Date of Birth: 12/01/1960 PP/CDC: C/O/O 764 Rank: MASTER
 Vessel: MIRUNA LIBERTY Type: BUCK CARRIER Route: WORLDWIDE
 Home Address: FLAT 5A 2 PLOT 307, ROAD 4, AVENUE 4
MIRUNA DOHS
 Company Name: U.S.AIP

Medical History

Please answer the following to the best of your knowledge.

Is there any past / present history of any of the following	Candidate Declaration		Examiner Record			Candidate Declaration		Examiner Record	
	Yes	No	Yes	No		Yes	No	Yes	No
Severe one-sided headaches (Migraine)		☒		☒	Hernia / Hydrocoele / Appendicitis		☒		☒
Head Injury / Concussion / Loss of Memory		☒		☒	High / Low blood pressure / Heart disease		☒		☒
Fits / Epilepsy / Dizziness / Fainting		☒		☒	Asthma / Bronchitis / Tuberculosis		☒		☒
Eye / Vision Problems (Glasses, etc)		☒		☒	Allergy / Skin disease		☒		☒
Hearing Impairment		☒		☒	Infection / Contagious Disease		☒		☒
Ear / Nose / Throat problems		☒		☒	Addiction to alcohol / drugs / tobacco		☒		☒
Stomach / Bowel disorders		☒		☒	Fracture / Dislocation / Injury / Amputation		☒		☒
Gall stones / Kidney disorders		☒		☒	Major / Minor Operation		☒		☒
Jaundice / Liver Disease		☒		☒	Diabetes		☒		☒
Piles / Varicose veins		☒		☒	Nervous / Mental disease / Sleep disorder		☒		☒
Blood Disorder		☒		☒	Malignant disease (Cancer)		☒		☒
Female Disorder		☒		☒	Signed off on medical grounds / Declared Unfit		☒		☒
Notes									

Medical Examination

Height	Weight in Kgs	Chest Insp-Exp	Blood Pressure in mm of Hg	Pulse--Beats / min	Resp.Rate / min	General Condition	
<u>164cm</u>	<u>78kg</u>	<u>43-91</u>	<u>130/85/mm</u>	<u>78 b/min</u>	<u>19 b/min</u>	<u>Good</u>	
Distant Vision	Uncorrected	Corrected	Field of Vision	Audiometry	Hz	500	1000
Right Eye		<u>6/6</u>	Normal	Right Ear	dB	<u>20</u>	<u>20</u>
Left Eye		<u>6/6</u>	Abnormal	Left Ear	dB	<u>20</u>	<u>20</u>
Colour Vision	Ishihara	Other	Normal	Hearing	Right Ear		Left ear
			Abnormal		<u>4</u>		<u>4</u>

Systemic Examination

	Normal	Abnormal	Notes			Normal	Abnormal
Head & Neck	☒		FIT FOR SEA SERVICE AS MASTER AS PER MLC 2006 Enhanced GARD Medicals done		Respiratory system	☒	
Eyes	☒				Cardiovascular system	☒	
Ears / Nose / Throat	☒				Per Abdomen	☒	
Teeth / Oral Cavity	☒				Genito-urinary system	☒	
Musculo-Skeletal system	☒				Others	☒	
Nervous system	☒				Hernia / Hydrocoele	☒	
Reflexes	☒				Varicose Veins	☒	
Skin	☒				Fissure/Fistula/Piles	☒	

Investigations

Blood	Result	Normal	Urine	
Hemoglobin	<u>13.5</u> gm%	14-16 gm %	Colour	<u>Yellow</u>
Total WBC count	<u>4,900</u> cu.mm	4000-11000 / cu.mm	Specific Gravity	<u>1.011</u>
Neu <u>61</u> % Lymph	<u>34</u> % Eos <u>03</u> Ba <u>00</u> % Mo <u>02</u> %		pH	<u>7.1</u>
Malarial parasite	<u>Not Found</u>		Albumin	<u>0</u>
ESR	<u>18</u> mm / 1st hour	1-15 mm / hr	Sugar	<u>0</u>
SGPT	<u>20</u> U/L	9-43 U / L	Bile pigment	<u>0</u>
S.Cholesterol	<u>200</u> mg/dl	145-260 mg / dl	Bile salts	<u>0</u>
S.Triglycerides	<u>100</u> mg/dl	upto 200 mg / dl	Occult blood	<u>0</u>
Blood Sugar	<u>100</u> mg/dl	upto 125 mg %	RBC cells	<u>0</u>
HbsAg	<u>Not Found</u>		Leucocytes	<u>0</u>
HIV I & II	<u>Not Found</u>		Others	
VDRL	<u>Not Found</u>		Spirometry:	<u>N/D</u>
Others		GGTP U/L	Drugs of Abuse:	<u>Negative</u>
Blood Group			USG:	<u>Normal</u>
ECG:	<u>Normal</u>	TMT:		
X-Ray Chest:	<u>Normal</u>			

Result of Medical Examination

On the basis of the examinee's history, clinical examination and diagnostic tests, I, Dr. MIR MD Raihan, hereby declare the examinee medically
 Fit Unfit Temporarily unfit Permanently unfit Should be re-examined in days / weeks / months

Remarks / Recommendations

I, Doctor's Name: DR. MIR MD. RAIHAN certify that all information required under Annexure E & F of M.S. (Medical Examination) Rules 2000 is incorporated in this Certificate

This certificate is valid till: 30 MAR 2024

Candidate's Signature: [Signature]

Date: 31 MAR 2023



Doctor's Signature: [Signature]
DR. MIR MD. RAIHAN
 MBBS (DU), DFM, CCD (Birdam), PGT (Ophth)
 BMDC A-55144, MMC-BGD-016
 DG Shipping Bangladesh Approved
 General Physician
 Radical Hospitals Limited.

04.2023.3700

Id No : 0804 **Date** : 31-Mar-2023 **D.Date** : 31-Mar-2023
Patient's Name : DILIR AHMED CHOWDHURY **Age** : 62Y 5M 27D **Gender** : Male
Specimen : Blood
Doctor Name : Dr. Mir Md. Raihan MBBS,(DU),CCD(BIRDEM),PGT(Eye),DFM CDC NO: C/O/ 0764

Haematology Report

(Relevant estimations were carried out by Mythic-One Auto Haematology Analyzer & checked manually)

Parameter Name	Results	Reference Range
Hemoglobin (Hb)	13.5 gm/dl	M:13-18 gm/dl. F:11.5-16.5 gm/dl. Child:10-13 gm/dl. Infant: (One year):8-10 gm/dl. Male:0-10, F:0-20 mm/1st hr.
ESR(Westergreen)	10 mm/1st hr	Adult: 4000 - 11000/cumm. Children: 5,000-15,000/cumm Infant(One Year): 6,000-18,000/cumm
Total WBC Count(TC)	4,900 /cumm	
Differential WBC Count (DC)		
Neutrophils	61 %	Child: 25-66 %, Adult: 40-75 %
Lymphocytes	34 %	Child: 52-62 %, Adult: 20-50 %
Monocytes	03 %	Child: 03-07 %, Adult: 02-10 %
Eosinophils	02 %	Child: 01-03 %, Adult: 01-06 %
Basophils	00 %	Adult: 00-01 %
Total Cir. Eosinophils	98 /cumm	50-450/cumm
Total RBC Count	4.71 m/ul	M: 4.5-6.5, F:3.8-5.8 m/ul
HCT/PCV	37.3 %	M: 40-54%, F:37-47%
MCV	79.2 fL	76 - 94 fL
MCH	29.7 pg	27 - 32 pg
MCHC	37.5 g/dL	29 - 34 g/dL
RDW	11.1 %	11 - 16 %
PDW	16.5 fL	35 - 56 fL
Total Platelete Count (PC)	1,52,000 /cumm	150,000-450,000/cumm
MPV	11.5 fL	7.0 - 11.0 fL
PCT	0.129 %	0.1 - 0.6 %
Bleeding Time(BT)	%	10 - 18 %
Clotting Time(CT)	%	0.1- 0.2 %

Checked By
Medical Technologist

Dr. Sumaiya Khatun
MBBS,MD(Gold Medalist) (BSMMU)
Associate Professor
Dept. Of Microbiology
East West Medical College & Hospital.

Bill No	DIA23030804	Received Date	31/03/2023
Patient's Name	DILIR AHMED CHOWDHURY		
Patient's Age	62Y 5M 27D	Patient's Sex	Male
Ref. by	Dr. Mir Md. Raihan MBBS,(DU),CCD(BIRDEM),PGT(Eye),DFM	CDC NO	C/O/ 0764
Sample	BLOOD		

BIOCHEMISTRY REPORT

Test Name	Result	Reference Range
Liver Function Test		
Serum Bilirubin (Total)	0.6 mg/dl	0.2 - 1.1 mg/dl
Serum ALT (SGPT)	29 U/L	Up to 40 U/L
Serum AST (SGOT)	21 U/L	Up to 37 U/L
Serum Alkaline Phosphatase	182 U/L	98 - 279 U/L

REMARKS (IF ANY)

IN VIEW OF THE LIVER FUNCTION TEST RESULT, HIS BLOOD IS FREE FROM TOXIC EFFECT OF CHEMICALS

Checked By

Medical Technologist
Radical Hospitals Ltd.

Dr. Sumaiya Khatun
M BBS, MD (Microbiology)
Associate Professor
Dept. of Microbiology
East West Medical College and Hospital

Bill No	DIA23030804	Received Date	31/03/2023
Patient's Name	DILIR AHMED CHOWDHURY		
Patient's Age	62Y 5M 27D	Patient's Sex	Male
Ref. by	Dr. Mir Md. Raihan MBBS,(DU),CCD(BIRDEM),PGT(Eye),DFM	CDC NO	C/O/ 0764
Sample	BLOOD		

SEROLOGICAL REPORT

HIV 1 & 2 (Method : (ICT)	Negative
VDRL	Non-reactive

Checked By

Medical Technologist
Radical Hospitals Ltd.

Dr. Sumaiya Khatun
MBBS, MD (Microbiology)
Associate Professor
Dept. of Microbiology
East West Medical College and Hospital

Bill No	DIA23030804	Received Date	31/03/2023
Patient's Name	DILIR AHMED CHOWDHURY		
Patient's Age	62Y 5M 27D	Patient's Sex	Male
Ref. by	Dr. Mir Md. Raihan MBBS,(DU),CCD(BIRDEM),PGT(Eye),DFM	CDC NO	C/O/ 0764
Sample	URINE		

URINE ROUTINE EXAMINATION

PHYSICAL EXAMINATIONMICROSCOPIC EXAMINATION

Quantity	Sufficient	CELLS / HPF	
Color	Straw	R B C	Nil
Appearance	Clear	Pus Cells	0-2/HPF
Sediment	Nil	Epithelial	1-2/HPF

CHEMICAL EXAMINATIONCASTS / LPF

Reaction	Acidic	R B C	Nil
Albumin	NIL	W B C	Nil
Sugar	NIL	Epithelial	Nil
Ex.Phosphate	Nil	Granular	Nil
		Hyaline	Nil

ON REQUESTCRYSTALS & OTHERS

Bile Salt	Not Done	Urates	Nil
Bile Pigment	Not Done	Uric Acid	Nil
Ketones	Not Done	Calcium oxalate	Nil
Urobilinogen	Not Done	Amor. Phos	Nil
B.J. Protein	Not Done	Hippurate crystal	NIL

Checked By

Medical Technologist
Radical Hospitals Ltd.

Dr. Sumaiya Khatun
MBBS, MD (Microbiology)
Associate Professor
Dept. of Microbiology
East West Medical College and Hospital

Bill No	DIA23030804	Received Date	31/03/2023
Patient's Name	DILIR AHMED CHOWDHURY		
Patient's Age	62Y 5M 27D	Patient's Sex	Male
Ref. by	Dr. Mir Md. Raihan MBBS,(DU),CCD(BIRDEM),PGT(Eye),DFM	CDC NO	C/O/ 0764
Sample	URINE		

DRUG ABUSE TEST

METHOD: Immunochromatographic Assay (Rapid one Step Test)

Test Name	Result
-----------	--------

Drug Level of Urine

Cocaine	Negative
Morphine	Negative
Marijuana	Negative
Barbiturates	Negative
Amphetamines	Negative
Phencyclidine	Negative
Alcohol	Negative
Benzodiazepines	Negative
Methadone	Negative
Propoxyphene	Negative

Checked By

Medical Technologist
Radical Hospitals Ltd.

Dr. Sumaiya Khatun
MBBS, MD (Microbiology)
Associate Professor
Dept. of Microbiology
East West Medical College and Hospital

Date: 31/03/2023

EYE EXAMINATION REPORT

NAME:	DILIR AHMED CHOWDHURY		
AGE:	63 YRS	RANK: MASTER	CDC NO:C/O/0764

VISUAL ACUITY: RIGHT LEFT

UNAIDED

AIDED

6/6 6/6

COLOUR VISION: NORMAL / BLIND

OPINION : UNFIT / FT FOR EMPLOYMENT ON BOARD


Dr. Mir Md. Raihan
MBBS, PGT (Ophthalmology)
Assistant Registrar (EX)
East west Medical College & Hospital

DEPARTMENT OF RADIOLOGY & IMAGING

ID. No. : 23030804 Receive: 31/03/2023 Print: 31/03/2023
Patient's Name : DILIR AHMED CHOWDHURY
Age : 63 Yrs Sex : M
Refd. by : Dr. Mir Md. Raihan MBBS, (DU), CCD (BIRDEM), PGT (Eye), DFM

X-RAY OF CHEST (DIGITAL)

Diaphragm : Both hemidiaphragm are normal in position.
C-P angles are clear.

Heart : Normal in T.D.

Lung : Lung fields are clear.

Bony thorax : Reveals no abnormality.

Comments : Normal chest skiagram.



Prof. Dr. Md. Mojibor Rahman
MBBS, DMRD (Radiology & Imaging)
Head of the Department (Radiology & Imaging)
Sylhet Women's Medical College Hospital

AUDIOLOGICAL REPORT

Patient Name : DILIR AHMED CHOWDHURY

31/03/2023

Age : 63 Yrs

Address : RHL, UTTARA

Referred By : Dr. Mir Md. Raihan, MBBS,(DU), DFM



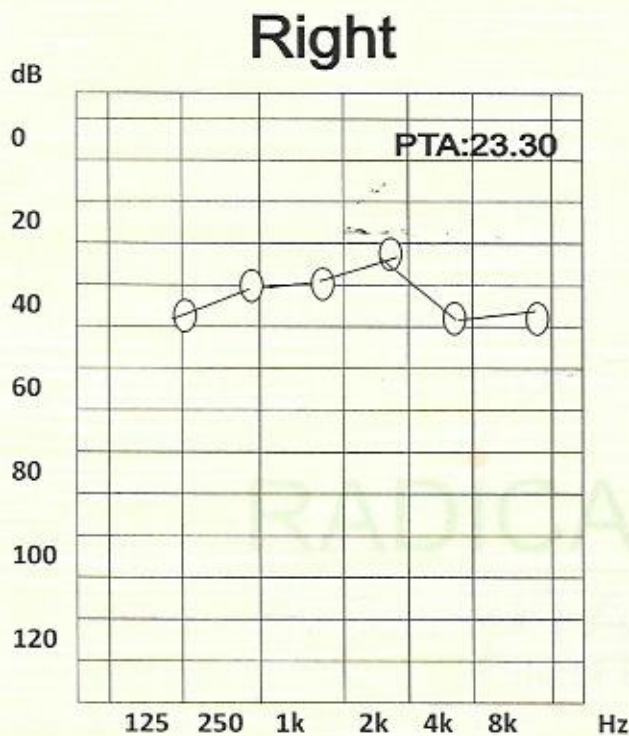

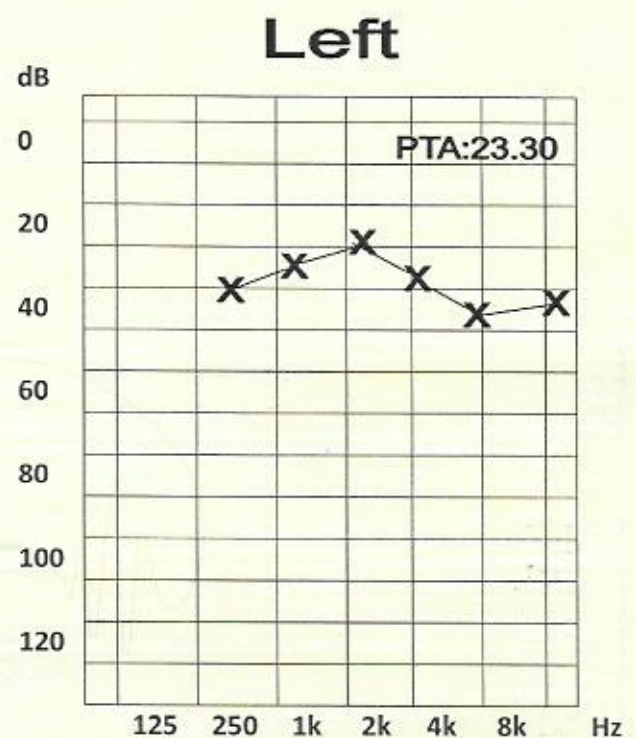

0-25= Normal Hearing.
26-40= Mild Hearing Loss.
41-55= Moderate Hearing Loss.
56-70= Moderately Severe Hearing Loss.
71-90= Severe Hearing Loss.
91-120= Profound Hearing Loss.

	Right Ear	Left Ear
Air Unmasking OX		
Bone Unmasking		
Air Masking OX		
Bone Masking ΔΔ		

Remark's:-

Right Ear: Normal Hearing.

Left Ear: Normal Hearing.

9 26 FEB 2023 Dr. Mohammad Saifuddin (Sabuj) MBSB (CU), PGT (Medicine), CCD (BIRDEM) BMDC, Reg. No. A41434 Approved Medical Physician DG Shipping Bangladesh New Popular Medical Services, Dhaka	10 ORAL CHOLERA/ "DUKORAL" Valid Upto 2 Year
--	--

Any amendment of this certificate, or erasure, or failure to complete any part of it, may render it invalid.

[illegible]

INTERNATIONAL CERTIFICATE OF VACCINATION OR REVACCINATION AGAINST YELLOW-FEVER

This is to certify that
whose signature follows

Date of birth

12.01.1980

Sex

M

has on the date indicated been vaccinated or revaccinated against yellow-fever

Date	Signature and Professional status of vaccinator	Origin and batch no. of vaccine	Official stamp of vaccination centre
1 28 NOV 2016	  DR. MIR MD. RAIHAN MBBS (DU), Reg. No. A-55144 (BMDC) Reg. No. BGD-016 (MMC) DG Shipping Approved (BD) General Physician Radical Hospitals Ltd.		

2			
3			3 4
4			

This certificate is valid on only if the vaccine used has been approved by the World Health Organization and if the vaccinating centre has been designated by the health administration for the territory in which that centre is situated.

The validity of this certificate shall extend for a period of ten years, beginning ten days after date vaccination or in the extent of a revaccination within such period of ten years, from the date of that revaccination.

Any amendment of this certificate, or erasure, or failure to complete any part of it may render it invalid.