#### REPORT OF MEDICAL EXAMINATION OF SEAFARER BY AN APPROVED MEDICAL EXAMINER. As per Merchant Shipping (Medical Examination ) Rules 2000 and ISM / STCW code 1/9 and ILO convention 147 (MLC 2006) DR. MIR MD. RAIHAN MBBS, (DU), DFM RADICAL HOSPITAL LIMITED. 35 SHAH MAKDUM AVENUE, UTTARA, DHAKA-1230. TEL: +88027920116, +88 01955567000. EMAIL: radical\_hospitals@yahoo.com Name: PALMA CHANDAN **JAMES** Sex: MALE Serial No: First Name 1977 PP/CDC: BY0162466 02 Date of Birth: Rank: STEWARD Vessel: Type: Route: VILL: BHADON NAIPARA, P.O: PUBAIL, P.S: JOYDEBPUR, DIST: GAZIPUR Company Name Medical History Please answer the following to the best of your knowledge. Is there any past / present history of any of Candidate Examiner Examiner Declaration Record Declaration the following Record Yes No Yes Yes No Yes | No Severe one-sided headaches (Migraine) Hemia / Hydrocoele / Appendicitis Head Injury / Concussion / Loss of Memmory High / Low blood pressure / Heart disease Fits / Epilepsy / Dizziness / Fainting Asthama / Bronchitis / Tuberculosis Eye / Vision Problems (Glasses, etc. Allergy / Skin disease Hearing Impairment Infection / Contagious Disease Ear / Nose / Throat problems Addication to alcohol / drugs / tobacco Stomach / Bowel disorders Fracture / Dislocation / Injury / Amputation Gall stones / Kidney disorders Major / Minor Operation Jaundice / Liver Disease Diabetes Piles / Varicose veins Nervous / Mental disease / Sleep disorder Blood Disorder Mallignant disease ( Cancer) Female Disorder Signed off on medical grounds / Declared Unfit Notes Medical Examination Height Weight in Ko Jeneral Condition 13-41 188em 80 mm 130/ 80/m LOVI 194min 2000 3000 Distant Vision orrected Field of Vision Audiometry Ttz | 500 1000 5000 6000 8000 Right Eye dB 20 Right Ear 20 Abnormal 20 20 Left Ear Ishihara Normal Abnormal Right Ear Left ear Colour Vision Hearing Normal Abnormal 4 Systemic Examination Normal Abnormal Notes Normal Abnormal Head & Neck FIT FOR SEA SERVICE Respiratory system ardiovascular system Ears / Nose / Throat Per Abdomen AS Steward Teeth / Oral Cavity Genito-urinary system Musculo-Skeletal system AS PER MLC 2006 Nervous system Hemia / Hydrocoele nhanced GARD Medicals done Varicose Veins Fissure/Fistula/Piles Investigations Blood Result Normal Urine Hemoglobin 14-16 gm % gm% Colour Total WBC count cu.mm 4000-11000 / cu.mm Specific Gravity Neu 2 // Malarial parasite Eos 02 % Mo23 Ba 00 nH<sub>1</sub> Albumin 05 36 U/L 12/ mg/dl ESR 1- - 15 mm / hr mm / 1st hour Sugar SGPT 9--43 U / L Bile pigment S.Cholesterol 145--260 mg / dl Bile salts S.Triglycerides 132-mg/dl ना upto 200 mg /dl Occult blood Blood Sugar 6.3 upto 125 mg % RBC cells NI Negaces Ve giorio HbsAg Leucocytes HIVI & II Others Spirometry: GGTP U/L Blood Group Drugs of Normal ECG: TMT: Abuse: Chest: Nonm USG: Result of Medical Examination On the basis of the examinee's history, clinical examination and diagnostic tests, I,Dr, MIR MD Raihan , hereby declare the examinee medically Temporarily unfit Permanently unfit Should be re-examined in days / weeks / months. Remarks / Recommendations THAN certify that all information required under Anacoure S. F. of M.S. (Medical Examination) Rules 2000 is incorporated in this Certificate 10 MAR 2025 Hospital This certificate is valid till: DR. MIR. MD. RAIHAN MBBS (DU), DFM, CCD (Birdem), PGT (Ophth) BMDC A-55144, MMC-BGD-016 DG Shipping Resolution Candidate's Signature Official Sta Chan As Per-MLC-2006 Date: 11 MAR 2023 DG Shipping Bangladesh Approved General Physician O Department of Radical Hospitals Limited. 04.2023.3551

# MEDICAL SERVICES UNIT Form – A. ABROAD RECRUITMENT PRE EMPLOYMENT HEALTH SCREENING QUESTIONNAIRE



This questionnaire is only intended to screen the candidates for their health status during recruitment abroad. It is not designed, nor intended to replace subsequent medical assessment including physical examination and laboratory / radiology investigations that are highly specific to evaluate candidate ability to perform identified tasks as per the position applied for within ADNOC or its group companies.

The final fitness certificate shall be released subject to repeating medical assessment/investigations at ADNOC and receiving medical clearance from related government entities after arriving in UAE, with no additional liability in whatsoever means, to ADNOC or its group companies.

| First Name: CHANDAN  |                                     | Middle Name: JAMES              |                 |                       | Family Name: PALMA                            |   |  |            |        |
|--|-------------------------------------|---------------------------------|-----------------|-----------------------|---|---|--|------------|--------|
| Date of birth: 28-FEB-1977   |                                     |                                 | Gende           | er: MAL               | E   |   | Nationality: BANGLADESH  |            |        |
| Company: ADNOC Job 1   |                                     |                                 | Job Tit         | le: STE               | WARD  |   |  | IARRIE     |        |
| Home Addre   | ess (Mobil                          | e):                             | E-mail          | chandanja             | mespalma@s                                    | gmail.con                                 | Reason for examina   | ation:     |        |
| Previous Em  | nlovmen                             | 128                             |                 |                       |   |   | MEDICAL CHI  | ECK-UP     |        |
| obs  | -projinten                          |                                 | Compa           | anv                   |   |   | From (Year)  | T- 1       |        |
| . STEW/  | ARD                                 |                                 |                 | NOC                   |   |   | The second secon | To (year   |        |
| 100  |                                     |                                 | 110             | 1100                  |   | _   | 30-AUG-2009  | TILL N     | OW     |
|  |                                     |                                 |                 |                       |   |   |  |            |        |
|  |                                     |                                 |                 |                       |   |   |  |            |        |
|  |                                     |                                 | -               |                       |   |   |  |            |        |
| revious Ex   |                                     |                                 |                 | CHEST .               |   | SUE I                                     |  |            |        |
|  |                                     | xposed to: (Tick                | (if Yes)        |                       |   |   |  |            |        |
| Noise  |                                     | Heavy Metals                    |                 | ☐Skin Inf             | fections                                      | □Ev                                       | er Industrial / Accide   | nt compe   | nsatio |
| Chemicals 3  | 5 C                                 | Radiation                       |                 | □Dust                 |   |   | er found unfit for em  |            |        |
| Registere  | d Disable,                          | if yes specify N                | 0:              |                       |   |   | Sime for ell   | ProAttiett | 0      |
|  | 14                                  |                                 |                 |                       |   |   |  |            |        |
| amily Hickory  |                                     |                                 | A               |                       |   |   |  |            |        |
|  | ory                                 |                                 |                 |                       | Maria A                                       |   |  |            |        |
| ck if Yes  |                                     |                                 |                 |                       | Maria a                                       |   |  |            | 0      |
| <i>ck if Yes</i><br>lHeart dise  |                                     | □Asthma                         | □Di             | abetes                | □Hig  | h Blood F                                 | ressure 🗆 Tube   | rculosis   | OR T   |
| ck if Yes<br>Heart dise  | ase                                 | □Asthma<br>□Cancer              |                 | abetes<br>ental Disor | 315 THE RESERVE TO 1                          | h Blood F                                 | Carling and a second   | rculosis   | OES    |
| <i>ick if Yes</i><br>]Heart dise   | ase                                 |                                 | □м              | ental Disor           | NO. 12 P. S. W. S. L.                         |   | Carling and a second   |            |        |
| ick if Yes<br>]Heart dise<br>]Allergy  | ase                                 | Cancer State of Heal            | □M<br>th - Caus | ental Disor           | rder □Oth                                     | ers (spec                                 | sify):<br>State of Health - Co   |            |        |
| ick if Yes<br>IHeart dise<br>IAllergy<br>other   | Age                                 | Cancer State of Heal Death NORM | □M<br>th - Caus | ental Disor           | wife /  | Age                                       | sify):<br>State of Health - Co   |            | ,      |
| ck if Yes IHeart dise IAllergy other   | Age 70                              | State of Heal Death             | □M<br>th - Caus | ental Disor           | rder □Oth                                     | Age                                       | sify):<br>State of Health - Co   |            | ,      |
| ick if Yes<br>DHeart dise<br>DAllergy<br>Other   | Age 70                              | Cancer State of Heal Death NORM | □M<br>th - Caus | ental Disor           | wife /  | Age 37                                    | sify):<br>State of Health - Co   |            | ,      |
| ick if Yes<br>DHeart dise<br>DAllergy<br>Other   | Age 70                              | Cancer State of Heal Death NORM | □M<br>th - Caus | ental Disor           | wife /  | Age                                       | sify):<br>State of Health - Co   |            | ,      |
| ck if Yes lHeart dise lAllergy other   | Age 70                              | Cancer State of Heal Death NORM | □M<br>th - Caus | ental Disor           | wife /  | Age 37                                    | sify):<br>State of Health - Co   |            |        |
| ick if Yes Theart dise Theart dise Theart dise Theart dise Theart | 70 67                               | Cancer State of Heal Death NORM | □M<br>th - Caus | ental Disor           | wife /  | Age 37                                    | sify):<br>State of Health - Co   |            | ,      |
| amily Historick if Yes IHeart dise IAllergy ather Iother iblings ersonal History the past?   | Age 70 67                           | Cancer State of Heal Death NORM | □M<br>th - Caus | ental Disor           | Wife /<br>Husband<br>Children                 | Age 37 7 3                                | sify):<br>State of Health - Co   |            | No     |
| ick if Yes IHeart dise IAllergy Ither Iother Iother Iblings Iersonal His Io you have Ithe past?  | Age 70 67                           | State of Heal Death  NORM  NORM | □M<br>th - Caus | ental Disor           | Wife /<br>Husband<br>Children                 | are s (special Age 37 7 3                 | cify): State of Health - Co Death  r have you ever had   | ause of    | No     |
| ck if Yes lHeart dise lAllergy other other blings ersonal His o you have the past? gh Blood p  | Age 70 67 story e or have poressure | State of Heal Death  NORM  NORM | □M<br>th - Caus | ental Disor           | Wife / Husband Children  Do you in the Kidner | Age  37  7  3  u have or past?            | cify): State of Health - Co Death  r have you ever had   | ause of    | No     |
| ick if Yes Theart dise Theart dise Theart dise Theart dise Theart | Age 70 67 story oressure st pain)   | State of Heal Death  NORM  NORM | □M<br>th - Caus | ental Disor           | Wife / Husband Children  Do yo in the Kidne   | 37 7 3 u have or past? y disease y stones | sify):  State of Health - Co Death  r have you ever had  ssion/ Phobias/   | ause of    | No     |

Page 1 of 2

MSU/QRM/OHU/ARQ/1.1/16

| Do you have or have you ever had in the past?                                  | Yes                                    | No  | Do you have or have you ever had in the past?   | Yes      | No                    |
|--|--|---|---|----------|-----------------------|
| Asthma   |  | 1   | Do you have any eye sight problems not corrected by glasses/contact lenses?   |          |                       |
| Chronic Bronchitis   |  |   | Other eye problems / Glaucoma /<br>Keratoconus / Restricted vision  |          | ~                     |
| Tuberculosis   |  |   | Do you have any hear problems?  |          | -                     |
| Peptic ulcer   |  | 1   | Tinnitus  |          | 1                     |
| Hepatitis B/C  |  |   | Chronic ear infection   |          |                       |
| Piles / Hemorrhoids  |  | 1   | Diabetes (☐Insulin dependent) Diabetes (☐Non-Insulin dependent)   |          | _                     |
| Hernia   |  |   | Thyroid Disease   |          | 1                     |
| Chronic constipation   |  |   | Anemia  |          | -                     |
| Chronic diarrhea   |  |   | Thalassemia   |          | 1                     |
| Other bowel disease  |  | 1   | Sickle cell   |          | 1                     |
| Epilepsy   |  | 1   | Allergies that required medical advice  |          | 1                     |
| Stroke   |  | 1   | Are you taking any medication on regular basis? If yes, please specify  |          | ~                     |
| Migraine   |  | 1   | Are you having any hospital<br>treatment or investigations at the<br>moment? If yes, please specify   |          | 1                     |
| Vertigo/balance problem  |  |   | Are you waiting for any hospital treatment or investigation? If yes, please specify   |          | 1                     |
| Back problems (neck/shoulder problems)   |  |   | Do you have any other medical conditions? If yes, please specify  |          | 1                     |
| Joint problems (Flat-Feet)   |  |   | Do you smoke? If yes, please specify the daily amounts.   |          | _                     |
| Fractures / Deformities  |  | 1   | Do you drink alcohol? If yes, please specify the daily amounts.   |          | -                     |
| Eczema   |  | 1   | Do you/have you taken any drugs? If yes, which one?   |          | _                     |
| Vitiligo   |  |   | Others, skin condition  |          |                       |
| FEMALES  |  |   |   |          |                       |
| Date of Last period  |  |   | Is menstrual Blood loss heavy   | Yes      | □No                   |
| Are the periods regular  √rés □No  | Are the                                | periods painful   | Are you taking contraceptive pills  | Yes      | □No-                  |
| Number of pregnancy:   |  |   | Number of Live birth(s):  | -        |                       |
| line with ADNOC policies or pertinent<br>ADNOC or the assessing Physician from | Ministry o<br>m any lega<br>and acknov | f Health Laws or<br>Il liability by doin<br>vledge that furnis<br>NOC Policy. | dical information to relevant departments a<br>local regulatory agency requirements. I ding so. I also declare the above provided in<br>shing falsified information would have seri | o hereby | y release<br>on to be |
| 1 1 MAR 2023   |  | Si  | gnature: Chun   |          |                       |

Page 2 of 2



### MEDICAL SERVICES UNIT Form B - RECRUITMENT ABROAD PRE EMPLOYMENT MEDICAL ASSESSMENT



| Date of             | Examination:  |                                |  |
|---------------------|---|--------------------------------|--|
| First Na            | me: CHANDAN   | Middle Name: JAMES             | Family Name: PALMA                         |
| Date of             | Birth: 28-FEB-1977  | Gender: Male Female            |  |
| Company: ADNOC      |   | Job Title: STEWARD             | Marital Status: MARRIED                    |
| Job Title           | - Contract of the contract of | 0.0.1140                       |  |
|                     | 90 BEACH STREET   | Reason for Examination: MED    | ICAL CHECK-UP                              |
| Home A              | ddress:   | VILL: BHADON NAIPARA, P.O: PUB | AIL, P.S: JOYDEBPUR, DIST: GAZIPUR         |
| Illnesses           | since last Examination:   | 22-MAY-2021                    | 2  |
| System              | Examination   | Findings                       | Comment on Abnormal Findings or<br>History |
|                     | Pulse   | 786/2.                         |  |
| Cardiovascular      | Blood Pressure  | 130/8V mm.                     |  |
| asc                 | Heart Apex  | Nonm 1                         |  |
| 9                   | Heart Sounds  | N.E                            |  |
| brd                 | Heart Murmurs   | N. F                           |  |
| Ü                   | Varicose Veins  | 4.5                            |  |
|                     | Nasal Airway  | Norm                           |  |
|                     | Thyroid   | Norm                           |  |
| <u>}</u>            | Trachea   | Nunmi                          |  |
| Respiratory         | Chest Shape/Movement  |                                |  |
| pir                 | Percussion  | Normi                          |  |
| Res                 | Air Entry   | Nunmel                         |  |
|                     | Breath Sounds   | yaumi                          |  |
|                     | Adventitia  | Norm.                          |  |
| Bisabil             | Teeth   | Normal.                        |  |
|                     | Tongue/Fauces   | Normal                         |  |
| >                   | Abdomen   | nonmi                          |  |
| mentary             | Liver   | Nonmal                         |  |
| neı                 | Spleen  | Nonmel                         |  |
| Alir                | Lymphadenopathy   | Monm                           |  |
|                     | Hernial Orifices  | Imnoh                          |  |
|                     | Anus, Rectum/P.R.   | Nonmel                         |  |
| _                   | Kidney  | Normal                         |  |
| 0.0                 | Genitalia   |                                |  |
| -                   | Hair  | normal                         |  |
| INTGN               | Skin  | yound                          |  |
| Z                   | Nails   | nonmi.                         |  |
|                     | Hands   | Normal                         |  |
| 0 T                 | Limbs   | numul                          |  |
| scu                 | Back  | Hormey                         |  |
| Muscuo-<br>skeletal | Joints  | Normal                         |  |
|                     | Injuries  | Norm 1                         |  |
| Page 1 of 2         |   | Hospitals Constitution         | MSU/QRM/OHU/ARA/1.1/16                     |
|                     |   | As Per-MLC-2006                |  |



|   | Canadal  | NI   |   | 1 .  |  |  |   | _             |             |   |                     |        |
|---|--|--|---|--|--|--|---|---------------|-------------|---|---------------------|--------|
|   | Cranial  | werves   |   | 1  | 11   | III  | IV  | ٧             | VI          |   |                     |        |
|   | Reflexes   |  | ВІ  | VII  | VIII   | IX   | X   | XI            | XII         |   |                     |        |
| E   |  |  | Rt  | 12   | Sup  | Kn   | An  | PI            | -           |   |                     |        |
| Nervous System  | 4  |  | -   | +  | _  |  | - ,   |               | _           |   |                     |        |
| S   | Power  |  | Lt  |  | 0  | -  |   | _             |             |   |                     |        |
| ono   | Tone   |  |   | -  |  |  | m   |               |             |   |                     |        |
| erv   | Coordin  |  |   | +  | -  |  | M   |               |             |   |                     |        |
| Z   | Sensatio   |  | - 75  | +  |  |  | m   |               |             |   |                     |        |
|   | Emotion  |  | otta.                                       | +  | -  |  | Jw~   | -             |             |   |                     |        |
|   | Intellige  |  | omity                                       |  |  |  | VW.   |               | -           |   |                     |        |
| A COLUMN  | Meatus   |  |   |  |  |  | Inw   |               |             |   |                     |        |
| S   | Ear Drui   | 2  | COULD ST                                    |  | 1000   |  | nn  |               |             |   |                     |        |
| Ears  | Webber   |  |   | - D.   | 100  | - 1  | m   | 1             | -           |   |                     |        |
|   |  |  |   | Rt   | -  | (A)  | Lt.   | W             | -           |   |                     |        |
|   | Hearing  |  |   | Rt   |  | MD   | Lt.   | 0             | (w          |   |                     |        |
| S   | Light Re<br>Accomn   |  | -   |  |  | W.   |   |               |             |   |                     |        |
| Eyes  |  |  | п   | -  |  |  | mu  | -             | _           |   |                     |        |
|   | Nystagn<br>Fundi   | iius   |   | -  |  | the state of the state of  | Y)YV  | _             |             |   |                     |        |
|   | Fundi  |  | 16  |  |  | Va   | w   | 4             |             |   | -                   |        |
|   |  |  | Visual A                                    | lear   | -  |  | 21-4-   | 70            |             |   | r Vision            |        |
| Jncorre   | cted   | R  | - 1   | lear<br>N  | ,  | - 1  | Distar  | ice           | -           | Normal  | Abr                 | normal |
| 244Ce7117e8   |  | L  | 1   | VS   | No   | . '  | 2   | 6             | - 1         |   |                     |        |
| orrecte   | ed   | R  |   | N  | - }  |  | 1/  | 70            | -           |   |                     |        |
|   |  | -20  |   | VAL  | )  | - 1  | 9 7/  | 10            | - 1         | ./  |                     |        |
|   |  | L  | 1   | 0  | -  |  | (   | 0.000         | - 1         | ~   |                     |        |
|   |  | L  |   | U-   |  |  | ι   |               |             |   |                     |        |
| Jaioba  | 410  |  |   | 03   |  |  | aneo  | Marie Control |             |   |                     |        |
| leight:   | 1680   | w cm   | eight:                                      |  | 2  | MI:  | 27  | .6            |             | Pulse: 7-8  | BP:                 | 130/80 |
| Chest Ex  | xpansion:  | w cm   | eight:                                      |  | 2. [   | MI:  | 2 %<br>d E  | .6            |             | Pulse: 7–8<br>Chest X-ray:                                  | BP:                 | 130/80 |
| hest Ex   | or core core   | W Vi   | tal Capac                                   | ity:   | 2 E  | orce<br>olun   | 2 %<br>d E  | .6            |             | Chest X-ray:  | BP:                 | 130/80 |
| hest Ex<br>43<br>Audiom   | etry:  | W Vi   | tal Capac<br>4.                             | ity:   | 2: E   | orce<br>orce<br>olun<br>CG:  | 2 7<br>d Ex<br>ne:  | kpira         | tory        | Chest X-ray:  |                     | , ,w   |
| thest Ex<br>43<br>Audiom  | etry:  | W Vi   | tal Capac<br>4.<br>Onwo                     | ity:   | F   E  | orce<br>orce<br>olun<br>CG:  | 2 %<br>d E  | kpira         | tory        | Chest X-ray:  | Protein:            | 13.80  |
| Audiom  | etry:  | W Vi   | tal Capac<br>4.<br>Onwo                     | ity:   | F   E  | orce<br>orce<br>olun<br>CG:  | 2 7<br>d Ex<br>ne:  | kpira         | tory        | Chest X-ray:  | Protein:            | , ,w   |
| Audiom<br>Blood G<br>lepatiti   | etry: roup: s B: Ne  | W Vi   | tal Capac<br>4.<br>Onwo<br>aemoglob         | oin:   | F   E   C   C   C   C   C   C   C   C   C  | orce<br>orce<br>olun<br>CG:<br>Urine   | 2 A<br>d Ex<br>ne:<br>Sugar   | kpira         | tory        | Chest X-ray:  | Protein:            |        |
| Audiomobile Slood G   | etry: roup: s B: Nea   | W Vi   | tal Capac<br>4.1                            | oin:<br>epatitis                                     | F   E   C   C   C   C   C   C   C   C   C  | orce<br>orce<br>orce<br>orce<br>or<br>or<br>or<br>or<br>or<br>or<br>or<br>or<br>or<br>or<br>or<br>or<br>or | ZZ<br>d Ex<br>ne:<br>Sugar  | xpira         | tory<br>Hep | Chest X-ray:  Non  Urine F patitis A (Food han              | Protein:            |        |
| Audiom<br>Blood G<br>depatiti<br>Examini  | etry: roup: s B: Nea   | W Vi   | tal Capac<br>4.1                            | oin:<br>epatitis                                     | F   E   C   C   C   C   C   C   C   C   C  | orce<br>orce<br>orce<br>orce<br>or<br>or<br>or<br>or<br>or<br>or<br>or<br>or<br>or<br>or<br>or<br>or<br>or | ZZ<br>d Ex<br>ne:<br>Sugar  | xpira         | tory<br>Hep | Chest X-ray:  Non  Urine F patitis A (Food han              | Protein:            | , ww   |
| Audiomos Blood Glepatiti Examini Trit for   | retry: roup: s B: Nea  | W Vi   | tal Capac<br>4.1                            | oin:<br>epatitis                                     | F C:   | orce<br>olun<br>CG:<br>Urine<br>A/<br>ation  | ZZ<br>d Ex<br>ne:<br>Sugar  | xpira         | tory<br>Hep | Chest X-ray:  Non  Urine F patitis A (Food han              | Protein:            | , ww   |
| Audioma<br>Blood G<br>Hepatiti<br>Examini   | etry: roup: s B: Nea   | W Vi   | tal Capac<br>4.1                            | oin:<br>epatitis                                     | F C:   | orce<br>olun<br>CG:<br>Urine<br>A/<br>ation  | ZZ<br>d Ex<br>ne:<br>Sugar  | xpira         | tory<br>Hep | Chest X-ray:  Non  Urine F patitis A (Food han              | Protein:            |        |
| Audioma<br>Blood G<br>Hepatiti<br>Examini   | retry: roup: s B: Nea  | W Vi   | tal Capac<br>4.1                            | oin:<br>epatitis                                     | F C:   | orce<br>olun<br>CG:<br>Urine<br>A/<br>ation  | ZZ<br>d Ex<br>ne:<br>Sugar  | xpira         | tory<br>Hep | Chest X-ray:  Non  Urine F patitis A (Food han              | Protein:            | , ww   |
| Audiomes Blood Gepatiti Examini Fit for Unfit   | retry: roup: s B: Nea ing Physicia r the job for the job orarily unf   | W Vi   | aluation/                                   | oin:<br>epatitis<br>Recom                            | F C:   | SMI: orce<br>folunce:<br>CG:<br>Urine<br>A/<br>ation   | Sugar   | r:            | Hep<br>5HII | Chest X-ray:  Nonman  Urine Food han                        | Protein:            | , ww   |
| Audiomes Blood Gepatiti Examini Fit for Unfit   | retry: roup: s B: Nea  | W Vi   | aluation/                                   | oin:<br>epatitis<br>Recom                            | F C:   | SMI: orce<br>folunce:<br>CG:<br>Urine<br>A/<br>ation   | Sugar   | r:            | Hep<br>5HII | Chest X-ray:  Non  Urine F patitis A (Food han              | Protein:            | , ww   |
| Audiomobile Slood Gelepatiti Examini Trit for Unfit Temp  | retry: roup: s B: Nea rethe job for the job orarily unf  | W Vi   | demoglobaluation/                           | ity:  pin: epatitis  Recom                           | E GC:  | SMI: Sorce Volume CG: Urine A/   | Sugar   | kpira<br>r:   | Hep<br>5HII | Chest X-ray:  Nonmy.  Urine Foothan  D. Ray                 | Protein:            | , ww   |
| Audiomobile Slood Gelepatiti Examini Trit for Unfit Temp  | retry: roup: s B: Nea ing Physicia r the job for the job orarily unf   | W Vi   | demoglobaluation/                           | ity:  join: epatitis  Recom  revaluate               | For the second s | orce orce orce orce orce orce orce orce  | Sugar<br>Sugar<br>Sugar   | ARD Chone     | Hep<br>5HII | Chest X-ray:  Nonmy.  Urine F  patitis A (Food han)  D. Ray | Protein:<br>dlers): | , ,w   |
| Audiomos Blood Gepatiti Examini Fit for Unfit Temp Physicia   | retry: roup: s B: Nea rethe job for the job orarily unf  | W Vi   | tal Capaci<br>Onwo<br>eemoglob<br>aluation/ | ity:  pin: epatitis  Recom  revaluate                | C:   | SMI: orce /olun CG: Urine A/   | Sugar<br>Sugar<br>Sugar<br>Sugar<br>HAN   | ARD Phone     | Hep<br>5HII | Chest X-ray:  Nonmy.  Urine F  patitis A (Food han)  D. Ray | Protein:<br>dlers): | , ww   |
| Audiomos Blood Glepatiti Examini Fit for Unfit Temp Physicia Physicia   | r the job<br>for the job<br>for arily unformally u | W Vi Ha  The service of the service  | aluation/ o be re-e                         | ity:  pin: epatitis  Recom  Valuate  MIR. U. DEM. C. | CC:  | Onter Cont   | Sugar<br>Sugar<br>Sugar<br>Sugar<br>Sugar<br>Sugar<br>Sugar<br>Sugar<br>Sugar<br>Sugar<br>Sugar<br>Sugar<br>Sugar<br>Sugar<br>Sugar<br>Sugar<br>Sugar<br>Sugar<br>Sugar<br>Sugar<br>Sugar<br>Sugar<br>Sugar<br>Sugar<br>Sugar<br>Sugar<br>Sugar<br>Sugar<br>Sugar<br>Sugar<br>Sugar<br>Sugar<br>Sugar<br>Sugar<br>Sugar<br>Sugar<br>Sugar<br>Sugar<br>Sugar<br>Sugar<br>Sugar<br>Sugar<br>Sugar<br>Sugar<br>Sugar<br>Sugar<br>Sugar<br>Sugar<br>Sugar<br>Sugar<br>Sugar<br>Sugar<br>Sugar<br>Sugar<br>Sugar<br>Sugar<br>Sugar<br>Sugar<br>Sugar<br>Sugar<br>Sugar<br>Sugar<br>Sugar<br>Sugar<br>Sugar<br>Sugar<br>Sugar<br>Sugar<br>Sugar<br>Sugar<br>Sugar<br>Sugar<br>Sugar<br>Sugar<br>Sugar<br>Sugar<br>Sugar<br>Sugar<br>Sugar<br>Sugar<br>Sugar<br>Sugar<br>Sugar<br>Sugar<br>Sugar<br>Sugar<br>Sugar<br>Sugar<br>Sugar<br>Sugar<br>Sugar<br>Sugar<br>Sugar<br>Sugar<br>Sugar<br>Sugar<br>Sugar<br>Sugar<br>Sugar<br>Sugar<br>Sugar<br>Sugar<br>Sugar<br>Sugar<br>Sugar<br>Sugar<br>Sugar<br>Sugar<br>Sugar<br>Sugar<br>Sugar<br>Sugar<br>Sugar<br>Sugar<br>Sugar<br>Sugar<br>Sugar<br>Sugar<br>Sugar<br>Sugar<br>Sugar<br>Sugar<br>Sugar<br>Sugar<br>Sugar<br>Sugar<br>Sugar<br>Sugar<br>Sugar<br>Sugar<br>Sugar<br>Sugar<br>Sugar<br>Sugar<br>Sugar<br>Sugar<br>Sugar<br>Sugar<br>Sugar<br>Sugar<br>Sugar<br>Sugar<br>Sugar<br>Sugar<br>Sugar<br>Sugar<br>Sugar<br>Sugar<br>Sugar<br>Sugar<br>Sugar<br>Sugar<br>Sugar<br>Sugar<br>Sugar<br>Sugar<br>Sugar<br>Sugar<br>Sugar<br>Sugar<br>Sugar<br>Sugar<br>Sugar<br>Sugar<br>Sugar<br>Sugar<br>Sugar<br>Sugar<br>Sugar<br>Sugar<br>Sugar<br>Sugar<br>Sugar<br>Sugar<br>Sugar<br>Sugar<br>Sugar<br>Sugar<br>Sugar<br>Sugar<br>Sugar<br>Sugar<br>Sugar<br>Sugar<br>Sugar<br>Sugar<br>Sugar<br>Sugar<br>Sugar<br>Sugar<br>Sugar<br>Sugar<br>Sugar<br>Sugar<br>Sugar<br>Sugar<br>Sugar<br>Sugar<br>Sugar<br>Sugar<br>Sugar<br>Sugar<br>Sugar<br>Sugar<br>Sugar<br>Sugar<br>Sugar<br>Sugar<br>Sugar<br>Sugar<br>Sugar<br>Sugar<br>Sugar<br>Sugar<br>Sugar<br>Sugar<br>Sugar<br>Sugar<br>Sugar<br>Sugar<br>Sugar<br>Sugar<br>Sugar<br>Sugar<br>Sugar<br>Sugar<br>Sugar<br>Sugar<br>Sugar<br>Sugar<br>Sugar<br>Sugar<br>Sugar<br>Sugar<br>Sugar<br>Sugar<br>Sugar<br>Sugar<br>Sugar<br>Sugar<br>Sugar<br>Sugar<br>Sugar<br>Sugar<br>Sugar<br>Sugar<br>Sugar<br>Sugar<br>Sugar<br>Sugar<br>Sugar<br>Sugar<br>Sugar<br>Sugar<br>Sugar<br>Sugar<br>Sugar<br>Sugar<br>Sugar<br>Sugar<br>Sugar<br>Sugar<br>Sugar<br>Sugar<br>Sugar<br>Sugar<br>Sugar<br>Sugar<br>Sugar<br>Sugar<br>Sugar<br>Sugar<br>Sugar<br>Sugar<br>Sugar<br>Sugar<br>Sugar<br>Sugar<br>Sugar<br>Sugar<br>Sugar<br>Sugar<br>Sugar<br>Sugar<br>Sugar<br>Sugar<br>Sugar<br>Sugar<br>Sugar<br>Sugar<br>Sugar<br>Sugar<br>Sugar<br>Sugar<br>Sugar<br>Sugar<br>Sugar<br>Sugar<br>Sugar<br>Sugar<br>Sugar<br>Sugar<br>Sugar<br>Sugar<br>Sugar<br>Sugar<br>Sugar<br>Sugar<br>Sugar<br>Sugar<br>Sugar<br>Sugar<br>Sugar<br>Sugar<br>Sugar<br>Sugar<br>Sugar<br>Sugar<br>Sugar<br>Sugar<br>Sugar<br>Sugar<br>Sugar<br>Sugar<br>Sugar<br>Sugar<br>Sugar<br>Sugar<br>Sugar<br>Sugar<br>S<br>Sugar<br>Sugar<br>Sugar<br>Sugar<br>Sugar<br>Sugar<br>Sugar<br>Sugar<br>Sugar<br>Sugar<br>Suga | ARD Chone     | Hep<br>5HII | Chest X-ray:  Nonmy.  Urine F  patitis A (Food han)  D. Ray | Protein:<br>dlers): | , ww   |
| Audiomobile Slood Gilepatiti Examini Examini Tremp Physicia Physicia Facility I   | r the job<br>for the job<br>orarily unf  | an's Evanta and the control of the c | aluation/ o be re-e                         | MIR. U) DFM. C A-551                                 | MD   | orce orce orce orce orce orce orce orce  | Sugar<br>Sugar<br>Sugar<br>Sugar<br>Sugar<br>Sugar<br>Sugar<br>Sugar<br>Sugar<br>Sugar<br>Sugar<br>Sugar<br>Sugar<br>Sugar<br>Sugar<br>Sugar<br>Sugar<br>Sugar<br>Sugar<br>Sugar<br>Sugar<br>Sugar<br>Sugar<br>Sugar<br>Sugar<br>Sugar<br>Sugar<br>Sugar<br>Sugar<br>Sugar<br>Sugar<br>Sugar<br>Sugar<br>Sugar<br>Sugar<br>Sugar<br>Sugar<br>Sugar<br>Sugar<br>Sugar<br>Sugar<br>Sugar<br>Sugar<br>Sugar<br>Sugar<br>Sugar<br>Sugar<br>Sugar<br>Sugar<br>Sugar<br>Sugar<br>Sugar<br>Sugar<br>Sugar<br>Sugar<br>Sugar<br>Sugar<br>Sugar<br>Sugar<br>Sugar<br>Sugar<br>Sugar<br>Sugar<br>Sugar<br>Sugar<br>Sugar<br>Sugar<br>Sugar<br>Sugar<br>Sugar<br>Sugar<br>Sugar<br>Sugar<br>Sugar<br>Sugar<br>Sugar<br>Sugar<br>Sugar<br>Sugar<br>Sugar<br>Sugar<br>Sugar<br>Sugar<br>Sugar<br>Sugar<br>Sugar<br>Sugar<br>Sugar<br>Sugar<br>Sugar<br>Sugar<br>Sugar<br>Sugar<br>Sugar<br>Sugar<br>Sugar<br>Sugar<br>Sugar<br>Sugar<br>Sugar<br>Sugar<br>Sugar<br>Sugar<br>Sugar<br>Sugar<br>Sugar<br>Sugar<br>Sugar<br>Sugar<br>Sugar<br>Sugar<br>Sugar<br>Sugar<br>Sugar<br>Sugar<br>Sugar<br>Sugar<br>Sugar<br>Sugar<br>Sugar<br>Sugar<br>Sugar<br>Sugar<br>Sugar<br>Sugar<br>Sugar<br>Sugar<br>Sugar<br>Sugar<br>Sugar<br>Sugar<br>Sugar<br>Sugar<br>Sugar<br>Sugar<br>Sugar<br>Sugar<br>Sugar<br>Sugar<br>Sugar<br>Sugar<br>Sugar<br>Sugar<br>Sugar<br>Sugar<br>Sugar<br>Sugar<br>Sugar<br>Sugar<br>Sugar<br>Sugar<br>Sugar<br>Sugar<br>Sugar<br>Sugar<br>Sugar<br>Sugar<br>Sugar<br>Sugar<br>Sugar<br>Sugar<br>Sugar<br>Sugar<br>Sugar<br>Sugar<br>Sugar<br>Sugar<br>Sugar<br>Sugar<br>Sugar<br>Sugar<br>Sugar<br>Sugar<br>Sugar<br>Sugar<br>Sugar<br>Sugar<br>Sugar<br>Sugar<br>Sugar<br>Sugar<br>Sugar<br>Sugar<br>Sugar<br>Sugar<br>Sugar<br>Sugar<br>Sugar<br>Sugar<br>Sugar<br>Sugar<br>Sugar<br>Sugar<br>Sugar<br>Sugar<br>Sugar<br>Sugar<br>Sugar<br>Sugar<br>Sugar<br>Sugar<br>Sugar<br>Sugar<br>Sugar<br>Sugar<br>Sugar<br>Sugar<br>Sugar<br>Sugar<br>Sugar<br>Sugar<br>Sugar<br>Sugar<br>Sugar<br>Sugar<br>Sugar<br>Sugar<br>Sugar<br>Sugar<br>Sugar<br>Sugar<br>Sugar<br>Sugar<br>Sugar<br>Sugar<br>Sugar<br>Sugar<br>Sugar<br>Sugar<br>Sugar<br>Sugar<br>Sugar<br>Sugar<br>Sugar<br>Sugar<br>Sugar<br>Sugar<br>Sugar<br>Sugar<br>Sugar<br>Sugar<br>Sugar<br>Sugar<br>Sugar<br>Sugar<br>Sugar<br>Sugar<br>Sugar<br>Sugar<br>Sugar<br>Sugar<br>Sugar<br>Sugar<br>Sugar<br>Sugar<br>Sugar<br>Sugar<br>Sugar<br>Sugar<br>Sugar<br>Sugar<br>Sugar<br>Sugar<br>Sugar<br>Sugar<br>Sugar<br>Sugar<br>Sugar<br>Sugar<br>Sugar<br>Sugar<br>Sugar<br>Sugar<br>Sugar<br>Sugar<br>Sugar<br>Sugar<br>Sugar<br>Sugar<br>Sugar<br>Sugar<br>Sugar<br>Sugar<br>Sugar<br>Sugar<br>Sugar<br>Sugar<br>Sugar<br>Sugar<br>Sugar<br>Sugar<br>Sugar<br>Sugar<br>Sugar<br>Sugar<br>Sugar<br>Sugar<br>Sugar<br>Sugar<br>Sugar<br>Sugar<br>Sugar<br>Sugar<br>Sugar<br>Sugar<br>Sugar<br>Sugar<br>Sugar<br>Sugar<br>Sugar<br>Sugar<br>Sugar<br>Sugar<br>Sugar<br>Sugar<br>Sugar<br>Sugar<br>Sugar<br>Sugar<br>Sugar<br>Sugar<br>Sugar<br>Sugar<br>Sugar<br>Sugar<br>Sugar<br>Sugar<br>Sugar<br>Sugar<br>Sugar<br>S<br>Sugar<br>Sugar<br>Sugar<br>Sugar<br>Sugar<br>Sugar<br>Sugar<br>Sugar<br>Sugar<br>Sugar<br>Suga | ARD Chone     | Hep<br>5HII | Chest X-ray:  Nonmy.  Urine Food han  D. Ray                | Protein: dlers):    | , ww   |
| Audiomobile Slood Gilepatiti Examini Examini Tremp Physicia Physicia Facility I   | r the job<br>for the job<br>orarily unf  | W Vi Ha  The service of the service  | aluation/ DR: MBBS (D BMDC DG:Shi           | MIR: U) DFM. C A-5514 pp.ng-B                        | MD   | orce orce orce orce orce orce orce orce  | Sugar<br>Sugar<br>Sugar<br>Sugar<br>Sugar<br>Sugar<br>Sugar<br>Sugar<br>Sugar<br>Sugar<br>Sugar<br>Sugar<br>Sugar<br>Sugar<br>Sugar<br>Sugar<br>Sugar<br>Sugar<br>Sugar<br>Sugar<br>Sugar<br>Sugar<br>Sugar<br>Sugar<br>Sugar<br>Sugar<br>Sugar<br>Sugar<br>Sugar<br>Sugar<br>Sugar<br>Sugar<br>Sugar<br>Sugar<br>Sugar<br>Sugar<br>Sugar<br>Sugar<br>Sugar<br>Sugar<br>Sugar<br>Sugar<br>Sugar<br>Sugar<br>Sugar<br>Sugar<br>Sugar<br>Sugar<br>Sugar<br>Sugar<br>Sugar<br>Sugar<br>Sugar<br>Sugar<br>Sugar<br>Sugar<br>Sugar<br>Sugar<br>Sugar<br>Sugar<br>Sugar<br>Sugar<br>Sugar<br>Sugar<br>Sugar<br>Sugar<br>Sugar<br>Sugar<br>Sugar<br>Sugar<br>Sugar<br>Sugar<br>Sugar<br>Sugar<br>Sugar<br>Sugar<br>Sugar<br>Sugar<br>Sugar<br>Sugar<br>Sugar<br>Sugar<br>Sugar<br>Sugar<br>Sugar<br>Sugar<br>Sugar<br>Sugar<br>Sugar<br>Sugar<br>Sugar<br>Sugar<br>Sugar<br>Sugar<br>Sugar<br>Sugar<br>Sugar<br>Sugar<br>Sugar<br>Sugar<br>Sugar<br>Sugar<br>Sugar<br>Sugar<br>Sugar<br>Sugar<br>Sugar<br>Sugar<br>Sugar<br>Sugar<br>Sugar<br>Sugar<br>Sugar<br>Sugar<br>Sugar<br>Sugar<br>Sugar<br>Sugar<br>Sugar<br>Sugar<br>Sugar<br>Sugar<br>Sugar<br>Sugar<br>Sugar<br>Sugar<br>Sugar<br>Sugar<br>Sugar<br>Sugar<br>Sugar<br>Sugar<br>Sugar<br>Sugar<br>Sugar<br>Sugar<br>Sugar<br>Sugar<br>Sugar<br>Sugar<br>Sugar<br>Sugar<br>Sugar<br>Sugar<br>Sugar<br>Sugar<br>Sugar<br>Sugar<br>Sugar<br>Sugar<br>Sugar<br>Sugar<br>Sugar<br>Sugar<br>Sugar<br>Sugar<br>Sugar<br>Sugar<br>Sugar<br>Sugar<br>Sugar<br>Sugar<br>Sugar<br>Sugar<br>Sugar<br>Sugar<br>Sugar<br>Sugar<br>Sugar<br>Sugar<br>Sugar<br>Sugar<br>Sugar<br>Sugar<br>Sugar<br>Sugar<br>Sugar<br>Sugar<br>Sugar<br>Sugar<br>Sugar<br>Sugar<br>Sugar<br>Sugar<br>Sugar<br>Sugar<br>Sugar<br>Sugar<br>Sugar<br>Sugar<br>Sugar<br>Sugar<br>Sugar<br>Sugar<br>Sugar<br>Sugar<br>Sugar<br>Sugar<br>Sugar<br>Sugar<br>Sugar<br>Sugar<br>Sugar<br>Sugar<br>Sugar<br>Sugar<br>Sugar<br>Sugar<br>Sugar<br>Sugar<br>Sugar<br>Sugar<br>Sugar<br>Sugar<br>Sugar<br>Sugar<br>Sugar<br>Sugar<br>Sugar<br>Sugar<br>Sugar<br>Sugar<br>Sugar<br>Sugar<br>Sugar<br>Sugar<br>Sugar<br>Sugar<br>Sugar<br>Sugar<br>Sugar<br>Sugar<br>Sugar<br>Sugar<br>Sugar<br>Sugar<br>Sugar<br>Sugar<br>Sugar<br>Sugar<br>Sugar<br>Sugar<br>Sugar<br>Sugar<br>Sugar<br>Sugar<br>Sugar<br>Sugar<br>Sugar<br>Sugar<br>Sugar<br>Sugar<br>Sugar<br>Sugar<br>Sugar<br>Sugar<br>Sugar<br>Sugar<br>Sugar<br>Sugar<br>Sugar<br>Sugar<br>Sugar<br>Sugar<br>Sugar<br>Sugar<br>Sugar<br>Sugar<br>Sugar<br>Sugar<br>Sugar<br>Sugar<br>Sugar<br>Sugar<br>Sugar<br>Sugar<br>Sugar<br>Sugar<br>Sugar<br>Sugar<br>Sugar<br>Sugar<br>Sugar<br>Sugar<br>Sugar<br>Sugar<br>Sugar<br>Sugar<br>Sugar<br>Sugar<br>Sugar<br>Sugar<br>Sugar<br>Sugar<br>Sugar<br>Sugar<br>Sugar<br>Sugar<br>Sugar<br>Sugar<br>Sugar<br>Sugar<br>Sugar<br>Sugar<br>Sugar<br>Sugar<br>Sugar<br>Sugar<br>Sugar<br>Sugar<br>Sugar<br>Sugar<br>Sugar<br>Sugar<br>Sugar<br>Sugar<br>Sugar<br>Sugar<br>Sugar<br>Sugar<br>Sugar<br>Sugar<br>Sugar<br>Sugar<br>Sugar<br>Sugar<br>Sugar<br>Sugar<br>Sugar<br>Sugar<br>S<br>Sugar<br>Sugar<br>Sugar<br>Sugar<br>Sugar<br>Sugar<br>Sugar<br>Sugar<br>Sugar<br>Sugar<br>Suga | ARD Chone     | Hep<br>5HII | Chest X-ray:  Nonmy.  Urine F  patitis A (Food han)  D. Ray | Protein: dlers):    | , ww   |
| Audiomobile Standard | r the job for the job orarily unformatic Name & St. Nam       | an's Evanta and the control of the c | aluation/ DR: MBBS (D BMDC DG:Shi           | MIR. U) DFM. C A-551                                 | MD   | orce orce orce orce orce orce orce orce  | Sugar<br>Sugar<br>Sugar<br>Sugar<br>Sugar<br>Sugar<br>Sugar<br>Sugar<br>Sugar<br>Sugar<br>Sugar<br>Sugar<br>Sugar<br>Sugar<br>Sugar<br>Sugar<br>Sugar<br>Sugar<br>Sugar<br>Sugar<br>Sugar<br>Sugar<br>Sugar<br>Sugar<br>Sugar<br>Sugar<br>Sugar<br>Sugar<br>Sugar<br>Sugar<br>Sugar<br>Sugar<br>Sugar<br>Sugar<br>Sugar<br>Sugar<br>Sugar<br>Sugar<br>Sugar<br>Sugar<br>Sugar<br>Sugar<br>Sugar<br>Sugar<br>Sugar<br>Sugar<br>Sugar<br>Sugar<br>Sugar<br>Sugar<br>Sugar<br>Sugar<br>Sugar<br>Sugar<br>Sugar<br>Sugar<br>Sugar<br>Sugar<br>Sugar<br>Sugar<br>Sugar<br>Sugar<br>Sugar<br>Sugar<br>Sugar<br>Sugar<br>Sugar<br>Sugar<br>Sugar<br>Sugar<br>Sugar<br>Sugar<br>Sugar<br>Sugar<br>Sugar<br>Sugar<br>Sugar<br>Sugar<br>Sugar<br>Sugar<br>Sugar<br>Sugar<br>Sugar<br>Sugar<br>Sugar<br>Sugar<br>Sugar<br>Sugar<br>Sugar<br>Sugar<br>Sugar<br>Sugar<br>Sugar<br>Sugar<br>Sugar<br>Sugar<br>Sugar<br>Sugar<br>Sugar<br>Sugar<br>Sugar<br>Sugar<br>Sugar<br>Sugar<br>Sugar<br>Sugar<br>Sugar<br>Sugar<br>Sugar<br>Sugar<br>Sugar<br>Sugar<br>Sugar<br>Sugar<br>Sugar<br>Sugar<br>Sugar<br>Sugar<br>Sugar<br>Sugar<br>Sugar<br>Sugar<br>Sugar<br>Sugar<br>Sugar<br>Sugar<br>Sugar<br>Sugar<br>Sugar<br>Sugar<br>Sugar<br>Sugar<br>Sugar<br>Sugar<br>Sugar<br>Sugar<br>Sugar<br>Sugar<br>Sugar<br>Sugar<br>Sugar<br>Sugar<br>Sugar<br>Sugar<br>Sugar<br>Sugar<br>Sugar<br>Sugar<br>Sugar<br>Sugar<br>Sugar<br>Sugar<br>Sugar<br>Sugar<br>Sugar<br>Sugar<br>Sugar<br>Sugar<br>Sugar<br>Sugar<br>Sugar<br>Sugar<br>Sugar<br>Sugar<br>Sugar<br>Sugar<br>Sugar<br>Sugar<br>Sugar<br>Sugar<br>Sugar<br>Sugar<br>Sugar<br>Sugar<br>Sugar<br>Sugar<br>Sugar<br>Sugar<br>Sugar<br>Sugar<br>Sugar<br>Sugar<br>Sugar<br>Sugar<br>Sugar<br>Sugar<br>Sugar<br>Sugar<br>Sugar<br>Sugar<br>Sugar<br>Sugar<br>Sugar<br>Sugar<br>Sugar<br>Sugar<br>Sugar<br>Sugar<br>Sugar<br>Sugar<br>Sugar<br>Sugar<br>Sugar<br>Sugar<br>Sugar<br>Sugar<br>Sugar<br>Sugar<br>Sugar<br>Sugar<br>Sugar<br>Sugar<br>Sugar<br>Sugar<br>Sugar<br>Sugar<br>Sugar<br>Sugar<br>Sugar<br>Sugar<br>Sugar<br>Sugar<br>Sugar<br>Sugar<br>Sugar<br>Sugar<br>Sugar<br>Sugar<br>Sugar<br>Sugar<br>Sugar<br>Sugar<br>Sugar<br>Sugar<br>Sugar<br>Sugar<br>Sugar<br>Sugar<br>Sugar<br>Sugar<br>Sugar<br>Sugar<br>Sugar<br>Sugar<br>Sugar<br>Sugar<br>Sugar<br>Sugar<br>Sugar<br>Sugar<br>Sugar<br>Sugar<br>Sugar<br>Sugar<br>Sugar<br>Sugar<br>Sugar<br>Sugar<br>Sugar<br>Sugar<br>Sugar<br>Sugar<br>Sugar<br>Sugar<br>Sugar<br>Sugar<br>Sugar<br>Sugar<br>Sugar<br>Sugar<br>Sugar<br>Sugar<br>Sugar<br>Sugar<br>Sugar<br>Sugar<br>Sugar<br>Sugar<br>Sugar<br>Sugar<br>Sugar<br>Sugar<br>Sugar<br>Sugar<br>Sugar<br>Sugar<br>Sugar<br>Sugar<br>Sugar<br>Sugar<br>Sugar<br>Sugar<br>Sugar<br>Sugar<br>Sugar<br>Sugar<br>Sugar<br>Sugar<br>Sugar<br>Sugar<br>Sugar<br>Sugar<br>Sugar<br>Sugar<br>Sugar<br>Sugar<br>Sugar<br>Sugar<br>Sugar<br>Sugar<br>Sugar<br>Sugar<br>Sugar<br>Sugar<br>Sugar<br>Sugar<br>Sugar<br>Sugar<br>Sugar<br>Sugar<br>Sugar<br>Sugar<br>Sugar<br>Sugar<br>Sugar<br>Sugar<br>Sugar<br>Sugar<br>Sugar<br>Sugar<br>S<br>Sugar<br>Sugar<br>Sugar<br>Sugar<br>Sugar<br>Sugar<br>Sugar<br>Sugar<br>Sugar<br>Sugar<br>Suga | ARD Chone     | Hep<br>5HII | Chest X-ray:  Nonmy.  Urine Food han  D. Ray                | Protein: dlers):    | , ,w   |

# MEDICAL SERVICES UNIT RECRUITMENT ABROAD PRE EMPLOYMENT MEDICAL FITNESS REQUIREMENT



### INFORMATION FOR APPLICANTS:

The following medical information (including lab/radiology and related assessment reports) must be provided in original to proceed further with your recruitment formalities:

- FORM A Pre-Employment Health Screening Questionnaire to be completed and signed by the candidate.
- FORM B- Pre-Employment Medical Assessment to be completed, signed & stamped by the examining Physician of the healthcare facility.
- 3. Laboratory Investigations:
  - a) Complete Blood Count
  - b) Blood Group
  - c) FBS
  - d) Lipid profile
  - e) Liver function tests
  - f) Gamma GT
  - g) Creatinine
  - h) Urea Nitrogen
  - i) Urates
  - j) HBsAg & Anti-HCV IGM
  - k) Anti-HJV (1&2)
  - 1) Thyroid Hormones (for candidates over 50 years of age)
  - m) PSA (for candidates over 50 years of age)
  - n) HbA1C (for candidates over 40 years or diabetic)
  - o) Urinalysis (general)

#### 4. Other tests:

- a) Audiometry test (audiogram)
- b) Vision Acuity & Color vision test
- c) Spirometry (Vitalograph)
- d) Resting ECG

#### 5. Special tests

- Stress ECG (for candidates above 35 years of age and for job titles including drivers (heavy & light duty), crane operators, fire fighters, forklift drivers –irrespective of age.
- b) Stool general and culture for food handlers

#### 6. Radiology Investigations:

Chest x-ray (P.A) — All candidates shall undergo chest X-ray in their home country only if indicated and/or as per the recommendation of examining Physician. According to the visa screening standard of Health Authority Abu Dhabi (HAAD) all candidates shall undergo chest x-ray upon arrival in UAE as a part of their medical fitness assessment.

#### SPECIAL NOTE ON MEDICAL FITNESS:

All the above mentioned requirements are only intended to screen the candidates for their health status during recruitment abroad. It is not designed, nor intended to replace subsequent medical assessment including physical examination and laboratory / radiology investigations the result be conducted upon arrival in UAE.

The final fitness certificate shall only be released select to reason and receiving medical clearance from related government entition whatsoever means, to ADNOC or its group contains a selection of the selecti

or medical assessment/investigations at ADNOC at a deciding the arriving in UAE), with no additional liability

Page 1 of 1

PRE EMPLOYMENT MEDICAL FITNESS REQUIREMENT.



Invoice No : DIA23030283 Bed /Ward: Inv.Date: 11-03-2023 Outdoor Patient's : CHANDAN JAMES PALMA Age 46Y 0M Gender: Male : Dr. Mir Md. Raihan MBBS,(DU),CCD (BIRDEM),PGT(Eye),DFM (Forensic Medicine) Associate Ref. By Specimen

**Haematology Report** 

(Relevent Estimations were carried out by Automated Mythic-18 Haematology Analyzer & Verified manually)

| Test Name                             | Result   |       | Reference Range                    |  |
|---------------------------------------|----------|-------|------------------------------------|--|
| Haemoglobin                           | 10.2     | g/dl  | Female:12-16, Male:14-18 g/dl      |  |
| <u>Total Count</u><br>TOTAL WBC COUNT | 5,300    | /cumm | Adult : 4,000 - 11,000/cumm        |  |
| Differential Count                    |          |       |                                    |  |
| Neutrophils                           | 70       | %     | Adult: 40-75%                      |  |
| Lymphocytes                           | 25       | %     | Adult: 20-40%                      |  |
| Monocytes                             | 03       | %     | Adult: 02-08%                      |  |
| Eosinophils                           | 02       | %     | Adult: 01-06%                      |  |
| Basophil                              | 00       | %     | Adult: 00-01%                      |  |
| Others                                |          |       |                                    |  |
| Platelet Count                        | 2,32,000 | /cumm | 150,000 - 450,000/cumm             |  |
| MPV                                   | 7.5      | fl    | 7.0 - 11.0 fl                      |  |
| PDW                                   | 16.6     | %     | 10 - 18%                           |  |
| PCT                                   | 0.174    | %     | 0.2-0.5%                           |  |
| RBC COUNT                             | 3.72     | m/µl  | Male: 4.5-6.5, Female: 3.8-5.8m/µl |  |
| HCT/PCV                               | 29.1     | %     | Male: 40-54%, Female: 37-47%       |  |
| MCV                                   | 78.2     | fl    | 76-94 fl                           |  |
| MCH                                   | 27.4     | pg    | 27 - 32pg                          |  |
| MCHC                                  | 35.1     | g/dl  | 29 - 34g/dl                        |  |
| RDW                                   | 12.7     | %     | 10 - 16%                           |  |

Medical Technologist Radical Hospitals Ltd. Uttara Dhaka

Dr. Sumaiya Khatun



#### Result

Invoice No : DIA23030283 Bed/Ward No: Outdoor Inv.Date : 11-03-2023

Patient's Name : CHANDAN JAMES PALMA Age

Age: 46Y 0M 11D Gender: Male

Ref. By : Dr. Mir Md. Raihan MBBS,(DU),CCD (BIRDEM),PGT(Eye),DFM (Forensic Medicine) Associate

Specimen : Blood

### **Biochemical Report**

| Test Name  | Result | Unit   | Normal Value       |  |  |
|--|--------|--------|--------------------|--|--|
| Plasma Glucose Fasting                               | 6.2    | mmol/L | 4.2 - 6.2          |  |  |
| HbA1C  | 5.8    | %      | <6.5               |  |  |
| Gamma Glutamyl Transferase(GGT) <u>LIPID PROFILE</u> | 37     | U/L    | 0 - 55 U/L         |  |  |
| Total Cholesterol                                    | 121    | mg/dL  | Upto 200           |  |  |
| HDL Cholesterol                                      | 44     | mg/dL  | M:35-55<br>F:40-65 |  |  |
| LDL Cholesterol                                      | 49     | mg/dL  | <150               |  |  |
| Triglyceride   | 138    | mg/dL  | 50-150             |  |  |
| Liver Function Test                                  |        |        |                    |  |  |
| S. Bilirubin (Total)                                 | 1.2    | mg/dl  | 0.2-1.1            |  |  |
| SGPT (ALT)   | 36     | U/L    | Up to 40           |  |  |
| SGOT (AST)   | .29    | U/L    | Up to 37           |  |  |
| S. Alkaline Phosphatase                              | 157    | U/L    | Up to 270          |  |  |

Medical Technologist Radical Hospitals Ltd.

Uttara, Dhaka

Dr. Sumaiya Khatun



#### Result

Invoice No : DIA23030283 Bed/Ward No: Outdoor Inv.Date : 11-03-2023

Patient's Name : CHANDAN JAMES PALMA Age: 46Y 0M 11D Gender; Male

Ref. By : Dr. Mir Md. Raihan MBBS,(DU),CCD (BIRDEM),PGT(Eye),DFM (Forensic Medicine) Associate

Specimen : Blood

## **Biochemical Report**

| Test Name           | Result Unit |        | Normal Value                    |
|---------------------|-------------|--------|---------------------------------|
| Renal Function Test |             |        |                                 |
| S.Creatinine        | 1.2         | mg/dl  | Male:0.6-1.3<br>Female: 0.5-1.2 |
| S.Urea              | 23          | mg/dl  | 10-40                           |
| S. Sodium           | 136         | mmol/L | 135-146                         |
| S. Potassium        | 3.8         | mmol/L | 3.5-5.5                         |
| S. Chloride         | 97          | mmol/L | 96-110                          |
|                     |             |        |                                 |

Medical Technologist Radical Hospitals Ltd, Uttara. Dhaka Dr. Sumaiya Khatun



Invoice No : DIA23030283 Bed / Ward: Outdoor Inv. Date : 11-03-2023

Patient's Name : CHANDAN JAMES PALMA Age : 46Y 0M 11D Gender: Male

Ref. By : Dr. Mir Md. Raihan MBBS,(DU),CCD (BIRDEM),PGT(Eye),DFM (Forensic Medicine) Associat

Specimen : Blood

### Serological Report

| Test Name               | Result   | Unit     | Normal Value    |
|-------------------------|----------|----------|-----------------|
| HBsAg (ICT Method)      | Negative |          |                 |
| ICT for Syphilis        | Negative |          |                 |
| HIV 1/2 (ICT Method)    | Negative |          |                 |
| ТРНА                    | Negative |          |                 |
| Anti HCV (ELISA)        | 0.1      | OD Ratio | Negative: <1.0  |
| Blood Group & Rh Factor |          |          | Positive; >=1.0 |
| Blood Group (ABO)       | ANUAL    |          |                 |
| Rh Factor (D)           | Positive |          |                 |

Medical Technologist Radical Hospitals Ltd. Uttara Dhaka

Dr. Sumaiya Khatun



| Invoice No     | : | DIA23030283                          | Bed / Ward No     | H    |                  | Inv. Date     | :   | 11-03-2023   |
|----------------|---|--------------------------------------|-------------------|------|------------------|---------------|-----|--------------|
| Patient's Name | : | CHANDAN JAMES PALMA                  | Aç                | ge : | 46Y 0M 11D       | Gender        | :   | Male         |
| Reff. By       | : | Dr. Mir Md. Raihan MBBS,(DU),CC      | D (BIRDEM),PGT(Ey | e),D | PFM (Forensic Me | dicine) Assoc | iat | te Professor |
| Specimen       | : | (Forensic Medicine Department) Urine |                   |      |                  |               |     |              |

| URINE EX                      | MAMINATION REPORT   |   |
|-------------------------------|---------------------|---|
| Ph                            | ysical Examination  |   |
| Colour                        | Straw               |   |
| Appearance                    | Clear               |   |
| Sediment                      | Nil                 |   |
| Specific Gravity              | Not Done            |   |
| Ch                            | emical Examination  |   |
| pH                            | Acidic              |   |
| Albumin                       | Nil                 |   |
| Glucose                       | Nil                 |   |
| Ketone Bodies                 | Not Done            |   |
| Urobilinogen                  | Not Done            |   |
| Nitrite                       | Not Done            | 1   |
| Bilirubin                     | Not Done            |   |
| Microalbumin                  | Not Done            |   |
| Micr                          | oscopic Examination | A SAME AND |
| Epithelial Cells              | 0-1                 | /HPF  |
| Pus Cells                     | 0-1                 | /HPF  |
| Red Blood Cells (RBC)         | Nil                 | /HPF  |
| Calcium Oxalate               | Nil                 | 15  |
| Amorphous Phosphate Cryastals | / Nil               |   |
| Triple Phosphate Crystals     | Nil                 |   |
| Uric acid crystals            | Nil                 | ,   |
| Granular Cast                 | Nil                 |   |
| Candida                       | .Nil                |   |
| Hayaline Cast                 | Nil                 |   |
| Cysteine Cast                 | Nil                 | <b>A</b>  |

Medical Technologist Radical Hospitals Ltd, Uttara Dhaka



Invoice No : DIA23030283 Bed / Ward No : Outdoor Inv. Date : 11-03-2023

Patient's Name : CHANDAN JAMES PALMA Age : 46Y 0M Gender : Male

Reff. By : Dr. Mir Md. Raihan MBBS,(DU),CCD (BIRDEM),PGT(Eye),DFM (Forensic Medicine) Associate

Specimen : Stool

STOOL EXMAMINATION REPORT

|--|--|--|--|

| PHYSICAL EXAMINATION          |  |  |  |
|-------------------------------|--|--|--|
| Consistency                   | Soft   |  |  |
| Colour                        | Straw  |  |  |
| Mucus                         | Trace  |  |  |
| Blood                         | Nill   |  |  |
| THE RESIDENCE OF THE PARTY OF | CULTURE IN THE STATE OF THE STA |  |  |

|                  | CHEMICAL EXAMINATION |
|------------------|----------------------|
| Reaction         | Not done             |
| Occult Blood Tes | Not done             |
| Reducing substa  | Not done             |

|                  |       | 1100 00110         |      |
|------------------|-------|--------------------|------|
|                  | Micro | scopic Examination | 5 72 |
| Pus cells        |       | 0-1                |      |
| Epithelial Cells |       | 0-1                |      |
| RBC              |       | Nil A              |      |
| Vegetable cells  |       | Nil                |      |
| Starch           |       | Nil                |      |
| Musicle fiber    |       | Nil                |      |
| Protozoa         |       | Nil                |      |
| Cyst             |       | Nil                |      |
| Larva            |       | Nil /              |      |
| Macrophages      |       | Nil                |      |
| Fat Globule      |       | Nil                |      |
| Ova of A.L       |       | Nil                |      |
| Ova of A.D       |       | Nil                |      |
| Candida          |       | Nil                |      |

Sheaked By

Medical Technologist Radical Hospitals Ltd. Uttara Dhaka Dr. Sumaiya Khatun



**Test Name** 



| DIA23030283                                 | Received Dat  | e 11/03/2  | 2023  |
|---|---|--|---|
| CHANDAN JAMES PALMA                         |   |  | 2000000   |
| 46Y 0M 11D                                  | Patie   | nt's Sex   | Male  |
| Dr. Mir Md. Raihan MBBS,(DU),CCD(BIRDEM),PG | T(Eye),DFM  | CDC NO   | C/O/  |
| URINE                                       |   |  |   |
|   | CHANDAN JAMES PALMA 46Y 0M 11D  Dr. Mir Md. Raihan MBBS,(DU),CCD(BIRDEM),PG | CHANDAN JAMES PALMA  46Y 0M 11D Patie  Dr. Mir Md. Raihan MBBS,(DU),CCD(BIRDEM),PGT(Eye),DFM | CHANDAN JAMES PALMA  46Y 0M 11D Patient's Sex  Dr. Mir Md. Raihan MBBS,(DU),CCD(BIRDEM),PGT(Eye),DFM CDC NO |

Result

### DRUG ABUSE TEST

METHOD: Immunochromatographic Assay (Rapid one Step Test)

| Cocaine         | Negative |
|-----------------|----------|
| Morphine        | Negative |
| Marijuana       | Negative |
| Barbiturates    | Negative |
| Amphetamines    | Negative |
| Phencyclidine   | Negative |
| Alcohol         | Negative |
| Benzodiazepines | Negative |
| Methadone       | Negative |
| Propoxyphene    | Negative |

Checked By

Medical Technologis Radical Hospitals Ltd. Dr. Sumaiya Khatun

MBBS, MD (Microbiology)

Associate Professor Dept. of Microbiology

East West Medical College and Hospital



### **DEPARTMENT OF RADIOLOGY & IMAGING**

Sex

ID. No. : 23030283 Receive: Print: 11/03/2023

Patient's Name : CHANDAN JAMES PALMA

Age : 46 YRS

Refd. by : Dr. Mir Md. Raihan MBBS,(DU),CCD(BIRDEM),PGT(Eye),DFM

### **ELECTROCARDIOGRAM (E.C.G) REPORT**

Rate : 72 b/min

Rhythm : Regular

P-Wave : Normal

P-R Interval : Normal

QRS Complex : Normal

ST. Segment : Is electric

T. Wave : Normal

Impression : Findings are within normal limit.

Dr. Debashish Paul

MBBS, MD (Cardiology) Associate Professor Department of Cardiology

Sylhet Women's Medical College Hospital

This report has been electronically signed

Page 1 of 1

| -             | • H                                     | 3 73  |     | Diagnosi                               | Diagnosis Information: | ion: |   |       |   |
|---------------|---|---|-----|--|------------------------|------|---|-------|---|
| Male 40 rears | PR                                      | 4   |     | Normal                                 | 1 ECG                  |      |   |       |   |
|               | QRS<br>QT/QTc<br>P/QRS/T<br>RV5/SVI     | : 98 ms<br>: 370,405<br>: 42/53/35<br>: 1356/0315 | A B |  |                        |      |   |       |   |
|               |   | 1 10 0 W 10 10 10 10 10 10 10 10 10 10 10 10 10   |     | Report (                               | eport Confirmed by:    | by:  |   |       |   |
|               |   | }   | -   | 1                                      | 7                      | 7    | - | 7     | 7 |
|               |   |   |     | \\\\\\\\\\\\\\\\\\\\\\\\\\\\\\\\\\\\\\ |                        | }    | } | }     | } |
| ] #I          |   | \$  |     | \\\\\\\\\\\\\\\\\\\\\\\\\\\\\\\\\\\\\\ |                        | *    | } |       | } |
| J. #VR        | John John John John John John John John | 1   | 3   | \\\\\\\\\\\\\\\\\\\\\\\\\\\\\\\\\\\\\\ |                        |      | } |       |   |
|               | }                                       | <b>\$</b> -                                       | 1   | 3                                      |                        | >    | > |       | } |
| Javr          | }                                       |   |     | V6                                     | >                      |      | > | \[ \] | } |
|               |   |   |     |  |                        |      |   |       |   |

RADICAL HOSPITAL

radical\_hospitals@yahoo.com, www.radicalhospital.com

| Patient's Name     |   | CHANDAN JAMES PALMA               | ID NO | : | 23030283   |
|--------------------|---|-----------------------------------|-------|---|------------|
| Age                | : | 46 Yrs                            | Date  |   | 11/03/2023 |
| Sex                | : | Male                              | Date  | - | 11/00/2020 |
| Referred by        | : | Dr. Mir Md. Raihan MBBS,(DU), DFM |       |   |            |
| Nature of Specimen | : | ,(-),                             |       |   |            |

### PULMONARY FUNCTION TEST (SPIROMETRY)

FVC = 6 FEV = 5 FEV/FVC = 80%

Comments: Normal Lung Function

Checked By

Dr. Mir Md. Raihan

MBBS (DU) CCD(Birdem),PGT (opth), Reg- A55144 BGD-016(MMC) DG Shipping Bangladesh Approved Malaysian Medical Council Approved General Physician Radical Hospitals Limited



Date: 11/03/2023

### EYE EXAMINATION REPORT

| NAME:  | CHANDAN JAMES | PALMA |               |
|--------|---------------|-------|---------------|
| AGE:   | 46 YRS        |       | RANK: STEWARD |
| VISUAL | ACUITY:       | RIGHT | LEFT          |
| UNAIDE | ED.           | 6/6   | 605           |

AIDED

COLOUR VISION: NORMAL/BLIND

OPINION : UNFIT / FIT FOR EMPLOYMENT ON BOARD

Dr. Mir Md. Raihan MBBS, PGT (Ophthalmology) Assistant Registrar (EX) East west Medical College & Hospital



### **AUDIOLOGICAL REPORT**

Patient Name : CHANDAN JAMES PALMA

11/03/2023

Age

: 46 Yrs

Address

: RHL, UTTARA

Referred By : Dr. Mir Md. Raihan , MBBS,(DU), DFM





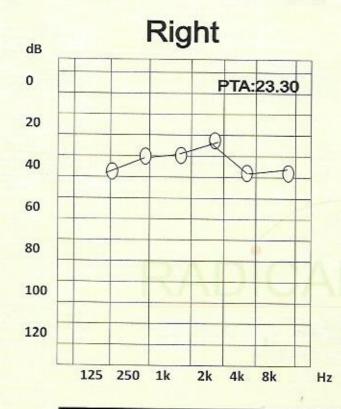

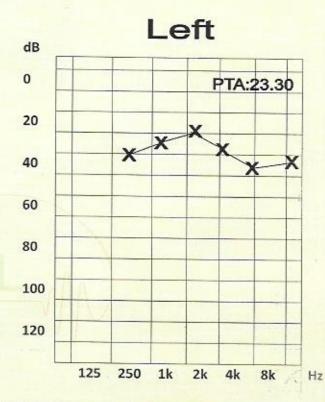

0-25= Normal Hearing.

26-40= Mild Hearing Loss.

41-55= Moderate Hearing Loss.

56-70= Moderately Severe Hearing Loss.

71-90= Severe Hearing Loss.

91-120= Profound Hearing Loss.

Right Ear Left Ear Air Unmasking OX

Bone Unmasking

Right Ear Left Ear

Air MaskingOX

Bone Masking AA

Remark's:-

Right Ear: Normal Hearing.

Left Ear: Normal Hearing.

Hiz



### **DEPARTMENT OF RADIOLOGY & IMAGING**

ID. No. : 23030283 Receive:11/03/2023 Print: 11/03/2023

Patient's Name : CHANDAN JAMES PALMA

Age : 46 Yrs Sex : M

Refd. by : Dr. Mir Md. Raihan MBBS,(DU),CCD(BIRDEM),PGT(Eye),DFM

### X-RAY OF CHEST (DIGITAL)

Diaphragm : Both hemidiaphragm are normal in position.

C-P angles are clear.

Heart : Normal in T.D.

Lung fields are clear.

Bony thorax : Reveals no abnormality.

Comments : Normal chest skiagram.

Prof. Dr. Md. Mojibor Rahman

MBBS. DMRD (Radiology & Imaging)
Head of the Department (Radiology & Imaging)
Sylhet Women's Medical College Hospital