Id No : 0260 **Date** : 10-Mar-2023 **D.Date** : 10-Mar-2023
Patient's Name : MUHAMMAD SIRAJUL ISLAM **Age** : 33Y 11M 25D **Gender** : Male
Specimen : Blood
Doctor Name : Dr. Mir Md. Raihan MBBS,(DU),CCD(BIRDEM),PGT(Eye),DFM CDC NO:C/O/7368

Haematology Report

(Relevant estimations were carried out by Mythic-One Auto Haematology Analyzer & checked manually)

Parameter Name	Results	Reference Range
Hemoglobin (Hb)	15.2 gm/dl	M:13-18 gm/dl. F:11.5-16.5 gm/dl. Child:10-13 gm/dl.
ESR(Westergreen)	07 mm/1st hr	Infant: (One year):8-10 gm/dl. Male:0-10, F:0-20 mm/1st hr.
Total WBC Count(TC)	10,000 /cumm	Adult: 4000 - 11000/cumm. Children: 5,000-15,000/cumm Infant(One Year): 6,000-18,000/cumm
Differential WBC Count (DC)		
Neutrophils	59 %	Child: 25-66 %, Adult: 40-75 %
Lymphocytes	36 %	Child: 52-62 %, Adult: 20-50 %
Monocytes	03 %	Child: 03-07 %, Adult: 02-10 %
Eosinophils	02 %	Child: 01-03 %, Adult: 01-06 %
Basophils	00 %	Adult: 00-01 %
Total Cir. Eosinophils	200 /cumm	50-450/cumm
Total RBC Count	5.05 m/ul	M: 4.5-6.5, F:3.8-5.8 m/ul
HCT/PCV	41.0 %	M: 40-54%, F:37-47%
MCV	81.2 fL	76 - 94 fL
MCH	30.1 pg	27 - 32 pg
MCHC	37.1 g/dL	29 - 34 g/dL
RDW	12.7 %	11 - 16 %
PDW	15.6 fL	35 - 56 fL
Total Platelete Count (PC)	2,97,000 /cumm	150,000-450,000/cumm
MPV	8.2 fL	7.0 - 11.0 fL
PCT	0.244 %	0.1 - 0.4 %
Bleeding Time(BT)	%	10 - 18 %
Cloting Time(CT)	%	0.1- 0.2 %



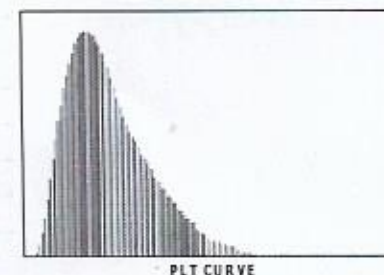

(Signature)

Checked By
Medical Technologist

(Signature)

Dr. Sumaiya Khatun
MBBS,MD(Gold Medalist) (BSMMU)
Associate Professor
Dept. Of Microbiology
East West Medical College & Hospital.



Bill No	DIA23030260	Received Date	10/03/2023
Patient's Name	MUHAMMAD SIRAJUL ISLAM		
Patient's Age	33Y 11M 25D	Patient's Sex	Male
Ref. by	Dr. Mir Md. Raihan MBBS,(DU),CCD(BIRDEM),PGT(Eye),DFM	CDC NO	C/O/ 7368
Sample	BLOOD		

BIOCHEMISTRY REPORT

<u>Test Name</u>	<u>Result</u>	<u>ReferenceRange</u>
<u>Liver Function Test</u>		
Serum Bilirubin (Total)	0.9 mg/dl	0.2 - 1.1 mg/dl
Serum AST (SGOT)	18 U/L	Up to 37 U/L
Random Blood Sugar (RBS)	6.0 mmol/l	4.2 – 6.4 mmol/l
HbA1C	5.4%	4.2 - 6.7 %

REMARKS (IF ANY)

IN VIEW OF THE LIVER FUNCTION TEST RESULT, HIS BLOOD IS FREE FROM TOXIC EFFECT OF CHEMICALS.

Checked By

Medical Technologis
Radical Hospitals Ltd.

Dr. Sumaiya Khatun
MBBS, MD (Microbiology)
Associate Professor
Dept. of Microbiology
East West Medical College and Hospital

Bill No	DIA23030260	Received Date	10/03/2023
Patient's Name	MUHAMMAD SIRAJUL ISLAM		
Patient's Age	33Y 11M 25D	Patient's Sex	Male
Ref. by	Dr. Mir Md. Raihan MBBS,(DU),CCD(BIRDEM),PGT(Eye),DFM CDC NO:C/O/7368		
Sample	BLOOD		

SEROLOGICAL REPORT

HIV 1 & 2 (Method : (ICT)	Negative
VDRL	Non-reactive
HBsAg (Method : (ICT)	Negative

BLOOD GROUPING Result	
ABO Blood Group	"A" (+ve)
Rh(D)Factor	Positive

Checked By

Medical Technologis
Radical Hospitals Ltd.

Dr. Sumaiya Khatun
MBBS, MD (Microbiology)
Associate Professor
Dept. of Microbiology
East West Medical College and Hospital

Bill No	DIA23030260	Received Date	10/03/2023
Patient's Name	MUHAMMAD SIRAJUL ISLAM		
Patient's Age	33Y 11M 25D	Patient's Sex	Male
Ref. by	Dr. Mir Md. Raihan MBBS,(DU),CCD(BIRDEM),PGT(Eye),DFM CDC NO:C/O/7368		
Sample	URINE		

URINE ROUTINE EXAMINATION

PHYSICAL EXAMINATIONMICROSCOPIC EXAMINATION

Quantity	Sufficient	CELLS / HPF	
Color	Straw	R B C	Nil
Appearance	Clear	Pus Cells	1-2/HPF
Sediment	Nil	Epithelial	2-3/HPF

CHEMICAL EXAMINATIONCASTS / LPF

Reaction	Acidic	R B C	Nil
Albumin	NIL	W B C	Nil
Sugar	NIL	Epithelial	Nil
Ex.Phosphate	Nil	Granular	Nil
		Hyaline	Nil

ON REQUESTCRYSTALS & OTHERS

Bile Salt	Not Done	Urates	Nil
Bile Pigment	Not Done	Uric Acid	Nil
Ketones	Not Done	Calcium oxalate	Nil
Urobilinogen	Not Done	Amor. Phos	Nil
B.J. Protein	Not Done	Hippurate crystal	NIL

Checked By

Medical Technologis
Radical Hospitals Ltd.

Dr. Sumaiya Khatun
MBBS, MD (Microbiology)
Associate Professor
Dept. of Microbiology
East West Medical College and Hospital

Bill No	DIA23030260	Received Date	10/03/2023
Patient's Name	MUHAMMAD SIRAJUL ISLAM		
Patient's Age	33Y 11M 25D	Patient's Sex	Male
Ref. by	Dr. Mir Md. Raihan MBBS,(DU),CCD(BIRDEM),PGT(Eye),DFM		CDC NO:C/O/7368
Sample	URINE		

DRUG ABUSE TEST

METHOD: Immunochromatographic Assay (Rapid one Step Test)

Test Name	Result
-----------	--------

Drug Level of Urine

Cocaine	Negative
Morphine	Negative
Marijuana	Negative
Barbiturates	Negative
Amphetamines	Negative
Phencyclidine	Negative
Alcohol	Negative
Benzodiazepines	Negative
Methadone	Negative
Propoxyphene	Negative

Checked By


  Medical Technologist
 Radical Hospitals Ltd.


  Dr. Sumaiya Khatun
 MBBS, MD (Microbiology)
 Associate Professor
 Dept. of Microbiology
 East West Medical College and Hospital

REF: MV. SUMMIT LNG

DATE: 10/03/2023

M/S. HAQUE & SONS LTD.
RUMMANA HAQUE TOWER
1267/A, GOSHAIL DANGA
AGRABAD C/A, CHITTAGONG.

EYE EXAMINATION REPORT

NAME: MUHAMMAD SIRAJUL ISLAM

RANK: ETO

CDC NO: C/O/7368

VISUAL ACUITY:

RIGHT

LEFT

UNAIDED

AIDED

6/6

6/6

COLOUR VISION: NORMAL / ~~BLIND~~

OPINION : ~~UNFIT~~ / FIT FOR EMPLOYMENT ON BOARD



Dr. Mir Md. Raihan
MBBS, PGT (Ophthalmology)
Assistant Registrar (EX)
East west Medical College & Hospital

ID: 23030260
MUHAMMAD SIRAJUJ ISLAM
Male 33Years

10-03-2023 11:15:09 AM

HR	: 81	bpm
P	: 94	ms
PR	: 134	ms
QRS	: 82	ms
QT/QTc	: 362/421	ms
P/QRS/T	: 13/52/47	°
RV5/SV1	: 1.544/1.838	mV

Diagnosis Information:
Sinus rhythm
Normal ECG

Report Confirmed by:



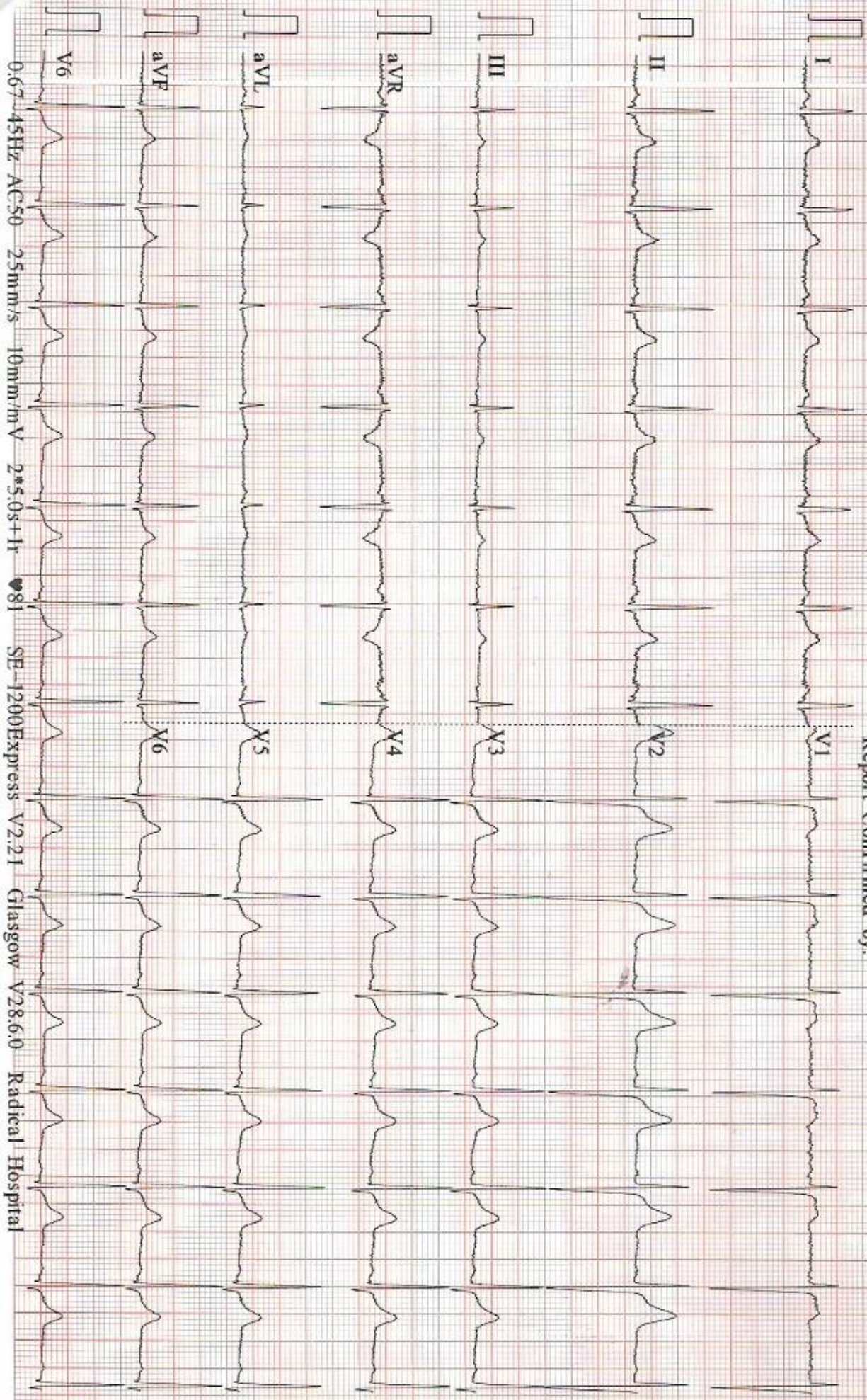

DEPARTMENT OF RADIOLOGY & IMAGING

ID. No. : 23030260 Receive: 10/03/2023 Print: 10/03/2023
Patient's Name : MUHAMMAD SIRAJUL ISLAM
Age : 33 Yrs Sex : M
Refd. by : Dr. Mir Md. Raihan MBBS, (DU), CCD (BIRDEM), PGT (Eye), DFM

X-RAY OF CHEST (DIGITAL)

Diaphragm : Both hemidiaphragm are normal in position.
C-P angles are clear.

Heart : Normal in T.D.

Lung : Lung fields are clear.

Bony thorax : Reveals no abnormality.

Comments : Normal chest skiagram.



Prof. Dr. Md. Mojibor Rahman
MBBS, DMRD (Radiology & Imaging)
Head of the Department (Radiology & Imaging)
Sylhet Women's Medical College Hospital

Bili No	DIA23030260	Received Date	10/03/2023
Patient's Name	MUHAMMAD SIRAJUL ISLAM	Delivery Date	17/03/2023
Patient's Age	33Y 11M 25	Patient's Sex	Male
Ref. by	Dr. Mir Md. Raihan MBBS,(DU),CCD(BIRDEM),PGT(Eye),DFM	CDC NO:C/O/7368	
Sample	BLOOD		

QuantiFERON-TB Gold (TB-IGRA)TEST REPORT

Investigation	Result
QuantiFERON -TB Gold(TB-IGRA)	Negative

Method : ELISA

Interpretation:

1. In this sample positive control (P) is 536.3, Negative control (N) is 7.20, Patient value (T) is 7.37 pg/ml. Result calculation are done according to WANTAI TB -IGRA test protocol.
2. This assay can not be differentiate between latent infection and active tuberculosis.
3. False negative may be obtained if sample is taken prior to development of immune response.
4. Negative result does not preclude the possibility of mycobacterium tuberculosis infection.

-----End of Report -----

Checked By


Medical Technologist
Radical Hospitals Ltd.


Dr. Sumaiya Khatun
MBBS, MD (Microbiology)
Associate Professor
Dept. of Microbiology
East West Medical College and Hospital