

DATE: 02/03/2023

Ref No: 218

TO WHOM IT MAY CONCERN

THIS IS TO CERTIFY THAT HE IS MR. MD ISHAQUE, AGE 61+ YEARS MALE, CDC NO: C/O/1577, PASSPORT NO: EH0377383, SEAMAN CAME TO ME FOR MEDICAL CHECK-UP. ON PHYSICAL EXAMINATION AND ON RELEVANT INVESTIGATIONS HE IS MEDICALLY FIT TO CONTINUE SHIP JOB.

THIS IS FOR YOUR KIND INFORMATION AND TAKE NECESSARY ACTION PLEASE.



DR. MIR MD. RAIHAN
MBBS (DU), Reg. No. A-55144 (BMDC)
Reg. No. BGD-016 (MMC)
DG Shipping Approved (BD)
General Physician
Radical Hospitals Limited



Id No : 0009 **Date** : 01-Mar-2023 **D.Date** : 01-Mar-2023
Patient's Name : MD ISHAQUE **Age** : 61Y 2M 16D **Gender** : Male
Specimen : Blood
Doctor Name : Dr. Mir Md. Raihan MBBS,(DU),CCD(BIRDEM),PGT(Eye),DFM CDC NO:C/O/1577

Haematology Report

(Relevant estimations were carried out by Mythic-One Auto Haematology Analyzer & checked manually)

Parameter Name	Results	Reference Range
Hemoglobin (Hb)	15.9 gm/dl	M:13-18 gm/dl. F:11.5-16.5 gm/dl. Child:10-13 gm/dl.
ESR(Westergreen)	06 mm/1st hr	Infant: (One year):8-10 gm/dl. Male:0-10, F:0-20 mm/1st hr.
Total WBC Count(TC)	7,900 /cumm	Adult: 4000 - 11000/cumm. Children: 5,000-15,000/cumm Infant(One Year): 6,000-18,000/cumm
Differential WBC Count (DC)		
Neutrophils	61 %	Child: 25-66 %, Adult: 40-75 %
Lymphocytes	32 %	Child: 52-62 %, Adult: 20-50 %
Monocytes	05 %	Child: 03-07 %, Adult: 02-10 %
Eosinophils	02 %	Child: 01-03 %, Adult: 01-06 %
Basophils	00 %	Adult: 00-01 %
Total Cir. Eosinophils	158 /cumm	50-450/cumm
Total RBC Count	5.29 m/ul	M: 4.5-6.5, F:3.8-5.8 m/ul
HCT/PCV	46.1 %	M: 40-54%, F:37-47%
MCV	87.1 fL	76 - 94 fL
MCH	30.1 pg	27 - 32 pg
MCHC	34.5 g/dL	29 - 34 g/dL
RDW	13.7 %	11 - 16 %
PDW	14.6 fL	35 - 56 fL
Total Platelete Count (PC)	2,06,000 /cumm	150,000-450,000/cumm
MPV	9.2 fL	7.0 - 11.0 fL
PCT	0.190 %	0.1 - 0.2 %
Bleeding Time(BT)	%	10 - 18 %
Cloting Time(CT)	%	0.1- 0.2 %

Checked By
Medical Technologist

Dr. Sumaiya Khatun
MBBS,MD(Gold Medalist) (BSMMU)
Associate Professor
Dept. Of Microbiology
East West Medical College & Hospital.



Bill No	DIA23030009	Received Date	01/03/2023
Patient's Name	MD ISHAQUE		
Patient's Age	61Y 2M 16D	Patient's Sex	Male
Ref. by	Dr. Mir Md. Raihan MBBS,(DU),CCD(BIRDEM),PGT(Eye),DFM	CDC NO	C/O/1577
Sample	BLOOD		

BIOCHEMISTRY REPORT

Test Name	Result	Reference Range
Random Blood Sugar (RBS)	6.0 mmol/l	4.2 – 6.4 mmol/l
HbA1C	5.6%	4.2 - 6.7 %
Serum Creatinine	1.1 mg/dl	0.3 - 1.3 mg/dl

Lipid profile

Serum Cholesterol	166 mg/dl	up to 200 mg/dl
Serum HDL- Cholesterol	41 mg/dl	>35 mg/dl
Serum Triglyceride	132 mg/dl	50 - 150 mg/dl
Serum LDL- Cholesterol	96 mg/dl	<130 mg/dl

REMARKS (IF ANY)

IN VIEW OF THE LIVER FUNCTION TEST RESULT, HIS BLOOD IS FREE FROM TOXIC EFFECT OF CHEMICALS.

Checked By

Medical Technologist
Radical Hospitals Ltd.

Dr. Sumaiya Khatun
BBS, MD (Microbiology)
Associate Professor
Dept. of Microbiology
East West Medical College and Hospital

Bill No	DIA23030009	Received Date	01/03/2023
Patient's Name	MD ISHAQUE		
Patient's Age	61Y 2M 16D	Patient's Sex	Male
Ref. by	Dr. Mir Md. Raihan MBBS,(DU),CCD(BIRDEM),PGT(Eye),DFM	CDC NO	C/O/1577
Sample	BLOOD		

SEROLOGICAL REPORTTest NameResult

HBsAg (Method : (ICT)	Negative
-----------------------	----------

Checked By

Medical Technologist
Radical Hospitals Ltd.

Dr. Sumaiya Khatun
MBBS, MD (Microbiology)
Associate Professor
Dept. of Microbiology
East West Medical College and Hospital

Bill No	DIA23030009	Received Date	01/03/2023
Patient's Name	MD ISHAQUE		
Patient's Age	61Y 2M 16D	Patient's Sex	Male
Ref. by	Dr. Mir Md. Raihan MBBS,(DU),CCD(BIRDEM),PGT(Eye),DFM	CDC NO	C/O/ 1577
Sample	URINE		

URINE ROUTINE EXAMINATION

PHYSICAL EXAMINATIONMICROSCOPIC EXAMINATION

Quantity	Sufficient	CELLS / HPF	
Color	Straw	R B C	Nil
Appearance	Clear	Pus Cells	1-2/HPF
Sediment	Nil	Epithelial	1-2/HPF

CHEMICAL EXAMINATIONCASTS / LPF

Reaction	Acidic	R B C	Nil
Albumin	NIL	W B C	Nil
Sugar	NIL	Epithelial	Nil
Ex.Phosphate	Nil	Granular	Nil
		Hyaline	Nil

ON REQUESTCRYSTALS & OTHERS

Bile Salt	Not Done	Urates	Nil
Bile Pigment	Not Done	Uric Acid	Nil
Ketones	Not Done	Calcium oxalate	Nil
Urobilinogen	Not Done	Amor. Phos	Nil
B.J. Protein	Not Done	Hippurate crystal	NIL

Checked By



  Medical Technologist
 Radical Hospitals Ltd.



  Dr. Sumaiya Khatun
 MBBS, MD (Microbiology)
 Associate Professor
 Dept. of Microbiology
 East West Medical College and Hospital

DEPARTMENT OF RADIOLOGY & IMAGING

ID. No. : 23030009 Receive: Print: 01/03/2023
Patient's Name : MD ISHAQUE
Age : 61 YRS Sex : M
Refd. by : Dr. Mir Md. Raihan MBBS,(DU),CCD(BIRDEM),PGT(Eye),DFM

ELECTROCARDIOGRAM (E.C.G) REPORT

Rate : 78 b/min

Rhythm : Regular

P-Wave : Normal

P-R Interval : Normal

QRS Complex : Normal

ST. Segment : Is electric

T. Wave : Normal

Impression : Findings are within normal limit.

Dr. Debashish Paul

MBBS, MD (Cardiology)

Associate Professor

Department of Cardiology

Sylhet Women's Medical College Hospital

ID: 1
MD ISHAQUE
Male 61 Years

01-03-2023 02:16:03 PM

Diagnosis Information:

Sinus rhythm
Normal ECG

HR	: 78	bpm
P	: 110	ms
PR	: 142	ms
QRS	: 108	ms
QT/QTc	: 376/429	ms
P/QRS/T	: 51/23/30	°
RV5/SV1	: 1.005/0.231	mV

Report Confirmed by:



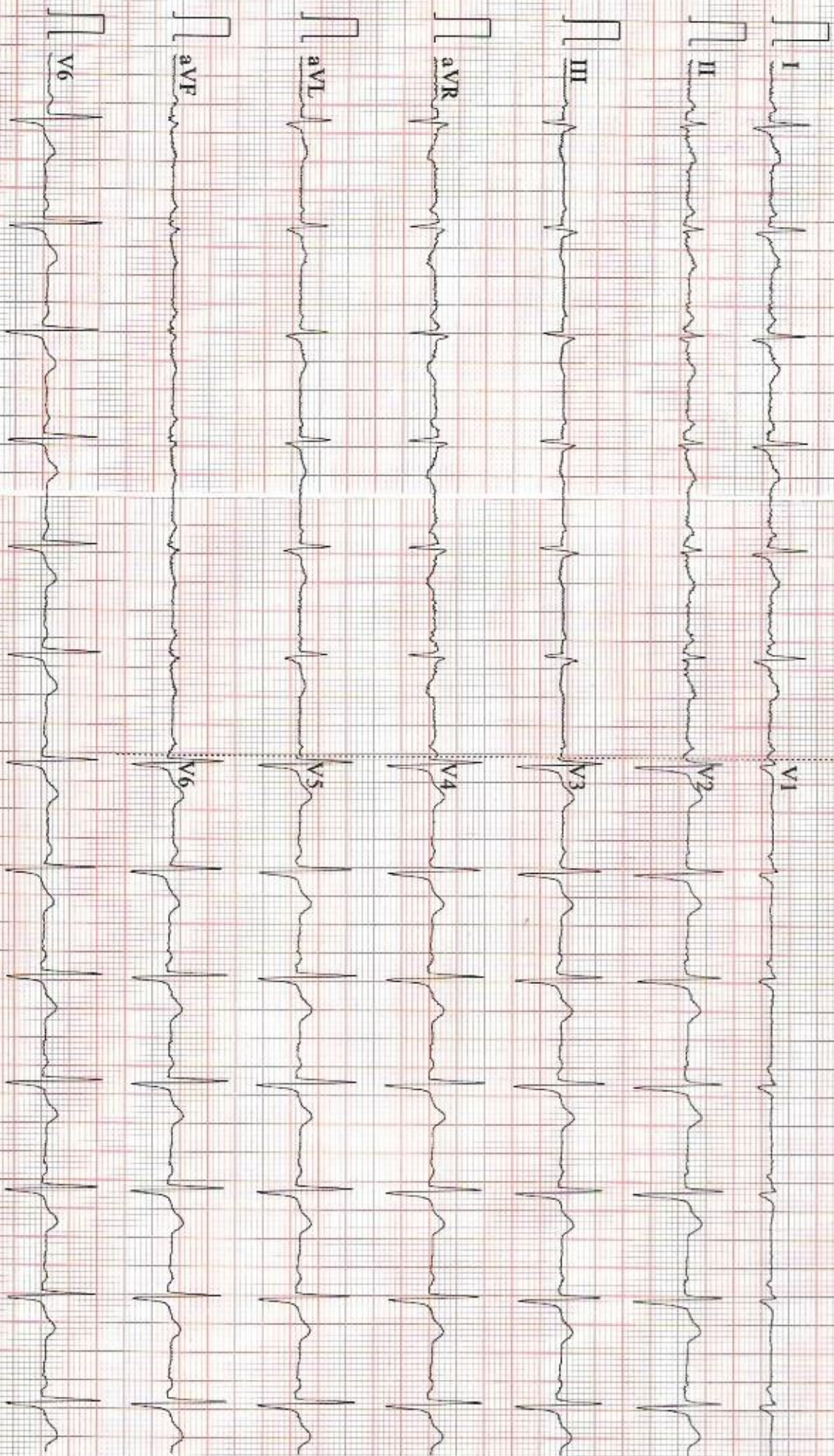

**DEPARTMENT OF RADIOLOGY & IMAGING**

ID. No. : 23030009 Receive: 01/03/2023 Print: 01/03/2023
Patient's Name : MD ISHAQUE
Age : 61 Yrs Sex : M
Refd. by : Dr. Mir Md. Raihan MBBS,(DU),CCD(BIRDEM),PGT(Eye),DFM

X-RAY OF CHEST (DIGITAL)

Diaphragm : Both hemidiaphragm are normal in position.
C-P angles are clear.

Heart : Normal in T.D.

Lung : Lung fields are clear.

Bony thorax : Reveals no abnormality.

Comments : Normal chest skiagram.

Prof. Dr. Md. Mojibor Rahman
MBBS, DMRD (Radiology & Imaging)
Head of the Department (Radiology & Imaging)
Sylhet Women's Medical College Hospital

M.R No.....

Date : 28.2.2023

Name : Md. Ishaque

Age : 61 Yrs. ☒ M ☐ F

Right

Left

	Sph.	Cyl.	Axis.	Corrected Acuity
Distance	P/cur	—	—	6/6
Near	+2.75	—	—	N5
Add				

	Sph.	Cyl.	Axis.	Corrected Acuity
Distance	P/m	—	—	6/6
Near	+2.75	—	—	N5
Add				

Instruction : ☒ Unifocal

☐ High index

☐ Progressive

☒ Bifocal : Kryptok/D-Shape/Executive

☐ CR-39

☐ Two spectacles

☐ Anti-Reflection Coating

☐ Tinted: Brown/Gray/Amber

☐ Photochromic

IPD : RE

LE

Others.....

me

- চশমা খোলা ও ব্যবহারের সময় উভয় হাত ব্যবহার করুন।
- নরম কাপড় দিয়ে লেন্স পরিষ্কার করবেন এবং চশমা বাস্ত্রে রাখবেন।
- চক্ষু ডাক্তারের পরামর্শে চশমা ব্যবহার করবেন।

ডাঃ কর্নেল জাহিদ
এম.বি.বি.এস; এম.সি.ফি.এস; ডিও
একস্পিএস. ফেলো ফ্যাকো এন্ড ল্যাসিক সার্জারি
অধ্যাপক ও বিভাগীয় প্রধান, চক্ষু বিভাগ
আর্মি মেডিকেল কলেজ ও সি এম এইচ, চট্টগ্রাম।

RBS

BP

10P RE- 12
LE- 12

SPT RE-
LE-

Post op — NAD.

color vision — stand I.

Prescription

Rx:

1. Use P/cur

ডান/বাম চোখে সাময়িক কাপসা দেখবেন
ডান/বাম চোখে পানি লাগাবেন না।
কালো চশমা ব্যবহার করবেন।

ডাঃ কর্নেল জাহিদ
এম.বি.বি.এস; এম.সি.ফি.এস; ডিও
একস্পিএস. ফেলো ফ্যাকো এন্ড ল্যাসিক সার্জারি
অধ্যাপক ও বিভাগীয় প্রধান, চক্ষু বিভাগ
আর্মি মেডিকেল কলেজ ও সি এম এইচ, চট্টগ্রাম।

বি: দ্র:- দিন পর দেখা করবেন।

* পরবর্তীতে অবশ্যই ব্যবস্থাপত্র নিয়ে আসবেন।

IBN SINA DIAGNOSTIC & CONSULTATION CENTER, BADDA

ISO 9001:2015 Certified

ETT REPORT

Thank you for the courtesy of this kind referral

I.D. No	: B614729	Received date : 1 Mar 2023	Printed date: 1 Mar 2023 08:51PM
Name of Pt.	: MD ISHAQUE	Age : 60 y(s), 8 m(s)	Sex: Male
Referred by	: SELF		
Part Scanned:	ETT		

Description: E.T.T. was done under bruce protocol. There was positive inotropic & chronotropic responses. Exercise capacity was good. No significant ST-T changes occurred during exercise and recovery phase.

Conclusions: E.T.T. is negative for ECG evidence of provokable myocardial ischemia.



01/03/2023

Dr. Syed Aminul Islam (maruf)
MBBS (Dhaka), MD (Cardiology),
Assistant. Professor of Cardiology
NICVD, Dhaka

IBN SINA DIAGNOSTIC & CONSULTATION CENTER, BADDA

ISO 9001:2015 Certified

ECHOCARDIOGRAM REPORT

Thank you for the courtesy of this kind referral

I.D. No	: B614729	Received date	: 1 Mar 2023	Printed date	: 1 Mar 2023 07:53PM
Name of Pt.	: MD ISHAQUE	Age	: 60 y(s), 8 m(s)	Sex	: Male
Referred by	: SELF				
Part Scanned	: ECHOCARDIOGRAM-2D				

DIMENSIONS

(Figures in the bracket indicate the normal adult values)

LAD	: 30 mm. (20-40mm)	LVIDd	: 51 mm. (35-55mm)
AOD	: 20 mm. (20-40mm)	LVIDs	: 30 mm. (20-40mm)
ACS	: 16 mm. (13-19mm)	RVIDd	: 14 mm (7-22 mm).
IVST (d)	: 11 mm. (7-11mm.)	LVEF	: 71 %. (50-80%) (Teichholz)
PWT (d)	: 11 mm. (7-11mm.)	LVFS	: 41 %.

Description:

No wall motion abnormality at rest. All chambers are normal in dimension. All valves are normal in morphology. Both IAS & IVS are intact. No pericardial effusion, vegetation or thrombus is seen. Good LV systolic function (LVEF is 71 %).

Conclusion:

1. No wall motion abnormality at rest.
2. Good LV systolic function.



01/03/2023

Dr. Syed Aminul Islam (maruf)
MBBS (Dhaka), MD (Cardiology),
Assistant. Professor of Cardiology
NICVD, Dhaka