

As per Merchant Shipping (Medical Examination) Rules 2000 and ISM / STCW code 1/9 and ILO convention 147 (MLC 2006)

RADICAL HOSPITAL LIMITED.

35 SHAH MAKDUM AVENUE, UTTARA, DHAKA-1230

TEL: +88027920116, +88 01955567000. EMAIL: radical_hospitals@yahoo.com

Name: KHAN MD. MONIRUL ISLAM Sex: M Serial No:

Date of Birth: 11/10/1975 PP/CDC: 010/3183 Rank: MASTER

Vessel: AKIT NOBLE Type: BUK Rank: SAFARI
Route: WORLDWIDE

Home Address: H-23, R-32, SECTOR-7, UTTARA, DHAKA

Company Name :

Medical History

Please answer the following to the best of your knowledge.

Is there any past / present history of any of the following	Candidate Declaration		Examiner Record			Candidate Declaration		Examiner Record	
	Yes	No	Yes	No		Yes	No	Yes	No
Severe one-sided headaches (Migraine)					Hernia / Hydrocoele / Appendicitis				
Head Injury / Concussion / Loss of Memory					High / Low blood pressure / Heart disease				
Fits / Epilepsy / Dizziness / Fainting					Asthma / Bronchitis / Tuberculosis				
Eye / Vision Problems (Glasses, etc.)					Allergy / Skin disease				
Hearing Impairment					Infection / Contagious Disease				
Ear / Nose / Throat problems					Addiction to alcohol / drugs / tobacco				
Stomach / Bowel disorders					Fracture / Dislocation / Injury / Amputation				
Gall stones / Kidney disorders					Major / Minor Operation				
Jaundice / Liver Disease					Diabetes				
Piles / Varicose veins					Nervous / Mental disease / Sleep disorder				
Blood Disorder					Malignant disease (Cancer)				
Female Disorder					Signed off on medical grounds / Declared Unfit				

Medical Examination

Height		Weight in Kgs		Chest	Insp-Exp	Blood Pressure in mm of Hg		Pulse-Beats / min		Resp. Rate / min		General Condition								
167cm		73kg		93cm	4-1	130/80 mm		76b/min		19 b/min		Good								
Distant Vision		Uncorrected		Corrected		Field of Vision		Audiometry		Hz	500	1000	2000	3000	4000	5000	6000	8000		
Right Eye		6/6				Normal		Right Ear		dB	20	10	10							
Left Eye		6/6				Abnormal		Left Ear		dB										
Colour Vision		Ishihara			Normal		Abnormal		Hearing		Right Ear								Left ear	
		Other			Normal		Abnormal				9								11	

Systemic Examination

Physical Examination		Notes	Normal	Abnormal
Head & Neck	/	FIT FOR SEA SERVICE AS MASTER AS PER MLC 2006 Enhanced GARD Medicals done	Respiratory system	/
Eyes	/		Cardiovascular system	/
Ears / Nose / Throat	/		Per Abdomen	/
Teeth / Oral Cavity	/		Genito-urinary system	/
Musculo-Skeletal system	/		Others	/
Nervous system	/		Hernia / Hydrocoele	/
Reflexes	/		Varicose Veins	/
Skin	/		Fissure/Fistula/Piles	/

Investigations

Blood	Result	Normal	Urine
Hemoglobin	17.7 gm%	14-16 gm %	Colour
Total WBC count	4700 cu.mm	4000-11000 / cu.mm	Specific Gravity
Neu 50 % Lymph 36 % Eos 02 % Ba 00 % Mo 02 %			pH
Malarial parasite	Not found		Albumin
ESR	07 mm / 1st hour	1 - 15 mm / hr	Sugar
SGPT	25 U/L	9-43 U / L	Bile pigment
S.Cholesterol	176 mg/dl	145-260 mg / dl	Bile salts
S.Triglycerides	176 mg/dl	upto 200 mg /dl	Occult blood
Blood Sugar	RBS 5.0 'PPBS	upto 125 mg %	RBC cells
HbsAg	Not found		Leucocytes
HIV I & II	Not found		Others
VDRL	Not found		
Others		GGTP U/L	Spirometry:
Blood Group			Drugs of

ECG: Normal TMT: 27/0

X-Ray	Chest:	Normal
-------	--------	--------

Result of Medical Examination

On the basis of the examinee's history, clinical examination and diagnostic tests, I, Dr. MIR MD Raihan, hereby declare the examinee medically					
Fit	Unfit	Temporarily unfit	Permanently unfit	Should be re-examined in	days / weeks / months

Remarks / Recommendations

I, Doctor's Name: DR. MER MD, RAJAHMUNDRAM certify that all information required under Annexure E & F of M.S. (Medical Examination) Rules 2000 is incorporated in this Certificate

This certificate is valid till: 25 JUN 2025

Candidate's Signature _____

Date: 26 JUN 2023

Official Stamp

Doctor's signature: _____

DR. MIR. MD. RAHMAN
MBBS (DU), DFM, CCD (Birdem), PGT (Ophth)
BMDC A-55144, MMC-BGD-016
DG Shipping Bangladesh Approved
General Physician
Radical Hospitals Limited.

04 2023 . 4286

Id No : 0682 **Date** : 26-Jun-2023 **D.Date** : 26-Jun-2023
Patient's Name : MD. MONIRUL ISLAM KHAN **Age** : 47Y 8M 14D **Gender** : Male
Specimen : Blood
Doctor Name : Dr. Mir Md. Raihan MBBS,(DU),CCD(BIRDEM),PGT(Eye),DFM CDC NO:C/O/3183

Haematology Report

(Relevant estimations were carried out by Mythic-One Auto Haematology Analyzer & checked manually)

Parameter Name	Results	Reference Range
Hemoglobin (Hb)	17.7 gm/dl	M:13-18 gm/dl. F:11.5-16.5 gm/dl. Child:10-13 gm/dl.
ESR(Westergreen)	07 mm/1st hr	Infant: (One year):8-10 gm/dl. Male:0-10, F:0-20 mm/1st hr.
Total WBC Count(TC)	4,700 /cumm	Adult: 4000 - 11000/cumm. Children: 5,000-15,000/cumm Infant(One Year): 6,000-18,000/cumm
Differential WBC Count (DC)		
Neutrophils	59 %	Child: 25-66 %, Adult: 40-75 %
Lymphocytes	36 %	Child: 52-62 %, Adult: 20-50 %
Monocytes	03 %	Child: 03-07 %, Adult: 02-10 %
Eosinophils	02 %	Child: 01-03 %, Adult: 01-06 %
Basophils	00 %	Adult: 00-01 %
Total Cir. Eosinophils	94 /cumm	50-450/cumm
Total RBC Count	5.45 m/ul	M: 4.5-6.5, F:3.8-5.8 m/ul
HCT/PCV	44.7 %	M: 40-54%, F:37-47%
MCV	82.0 fL	76 - 94 fL
MCH	32.5 pg	27 - 32 pg
MCHC	39.6 g/dL	29 - 34 g/dL
RDW	13.9 %	11 - 16 %
PDW	12.8 fL	35 - 56 fL
Total Platelete Count (PC)	190000 /cumm	150,000-450,000/cumm
MPV	12.5 fL	7.0 - 11.0 fL
PCT	0.036 %	0.1 - 0.0 %
Bledding Time(BT)	%	10 - 18 %
Cloting Time(CT)	%	0.1- 0.2 %



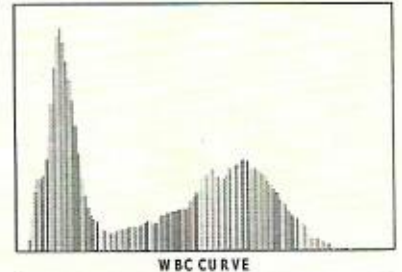

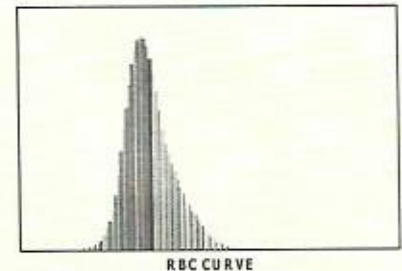

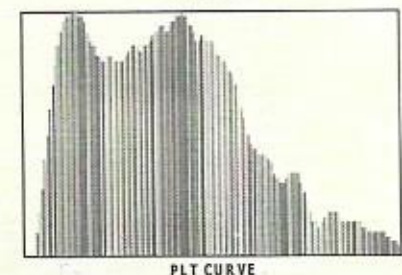

Checked By
 Medical Technologist

Dr. Sumaiya Khatun
 MBBS,MD(Gold Medalist) (BSMMU)
 Associate Professor
 Dept. Of Microbiology
 East West Medical College & Hospital.

Bill No	DIA23060682	Received Date	26/06/2023
Patient's Name	MD MONIRUL ISLAM KHAN		
Patient's Age	47Y 8M 14D	Patient's Sex	Male
Ref. by	Dr. Mir Md. Raihan MBBS,(DU),CCD(BIRDEM),PGT(Eye),DFM		CDC NO:C/O/3183
Sample	BLOOD		

BIOCHEMISTRY REPORT

Test Name	Result	Reference Range
Random Blood Sugar (RBS)	5.9 mmol/l	4.2 – 6.4 mmol/l
Serum Bilirubin (Total)	0.9 mg/dl	0.2 - 1.1 mg/dl
Serum AST (SGOT)	28 U/L	Up to 37 U/L

REMARKS (IF ANY)

IN VIEW OF THE LIVER FUNCTION TEST RESULT, HIS BLOOD IS FREE FROM TOXIC EFFECT OF CHEMICALS.

Checked By



Medical Technologist
Radical Hospitals Ltd.



Dr. Sumaiya Khatun
M BBS, MD (Microbiology)
Associate Professor
Dept. of Microbiology
East West Medical College and Hospital

Bill No	DIA23060682	Received Date	26/06/2023
Patient's Name	MD MONIRUL ISLAM KHAN		
Patient's Age	47Y 8M 14D	Patient's Sex	Male
Ref. by	Dr. Mir Md. Raihan MBBS,(DU),CCD(BIRDEM),PGT(Eye),DFM	CDC NO	C/O/3183
Sample	BLOOD		

SEROLOGICAL REPORT

HBsAg (Method : (ICT)	Negative
-----------------------	----------

RADICAL

Checked By



Medical Technologist
Radical Hospitals Ltd.



Dr. Sumaiya Khatun
MBBS, MD (Microbiology)
Associate Professor
Dept. of Microbiology
East West Medical College and Hospital

Bill No	DIA23060682	Received Date	26/06/2023
Patient's Name	MD MONIRUL ISLAM KHAN		
Patient's Age	47Y 8M 14D	Patient's Sex	Male
Ref. by	Dr. Mir Md. Raihan MBBS, (DU), CCD(BIRDEM), PGT(Eye), DFM CDC NO: C/O/3183		
Sample	URINE		

URINE ROUTINE EXAMINATION

PHYSICAL EXAMINATIONMICROSCOPIC EXAMINATION

Quantity	Sufficient	CELLS / HPF	
Color	Straw	R B C	Nil
Appearance	Clear	Pus Cells	1-2/HPF
Sediment	Nil	Epithelial	1-2/HPF

CHEMICAL EXAMINATIONCASTS / LPF

Reaction	Acidic	R B C	Nil
Albumin	NIL	W B C	Nil
Sugar	NIL	Epithelial	Nil
Ex. Phosphate	Nil	Granular	Nil
		Hyaline	Nil

ON REQUESTCRYSTALS & OTHERS

Bile Salt	Not Done	Urates	Nil
Bile Pigment	Not Done	Uric Acid	Nil
Ketones	Not Done	Calcium oxalate	Nil
Urobilinogen	Not Done	Amor. Phos	Nil
B.J. Protein	Not Done	Hippurate crystal	NIL

Checked By



  Medical Technologist
 Radical Hospitals Ltd.



  Dr. Sumaiya Khatun
 MBBS, MD (Microbiology)
 Associate Professor
 Dept. of Microbiology
 East West Medical College and Hospital



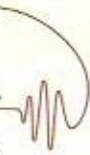

Bill No	DIA23060682	Received Date	26/06/2023
Patient's Name	MD MONIRUL ISLAM KHAN		
Patient's Age	47Y 8M 14D	Patient's Sex	Male
Ref. by	Dr. Mir Md. Raihan MBBS,(DU),CCD(BIRDEM),PGT(Eye),DFM CDC NO:C/O/3183		
Sample	URINE		

DRUG ABUSE TEST

METHOD: Immunochromatographic Assay (Rapid one Step Test)

Test Name	Result
-----------	--------

Drug Level of Urine

Cocaine	Negative
Morphine	Negative
Marijuana	Negative
Barbiturates	Negative
Amphetamines	Negative
Phencyclidine	Negative
Alcohol	Negative
Benzodiazepines	Negative
Methadone	Negative
Propoxyphene	Negative

Checked By


Medical Technologist
Radical Hospitals Ltd.


Dr. Sumaiya Khatun
MBBS, MD (Microbiology)
Associate Professor
Dept. of Microbiology
East West Medical College and Hospital

DEPARTMENT OF RADIOLOGY & IMAGING

ID. No. : 23060682 Receive: 26/06/2023 Print: 26/06/2023
Patient's Name : MD MONIRUL ISLAM KHAN
Age : 48 Yrs Sex : M
Refd. by : Dr. Mir Md. Raihan MBBS, (DU), CCD (BIRDEM), PGT (Eye), DFM

X-RAY OF CHEST (DIGITAL)

Diaphragm : Both hemidiaphragm are normal in position.
C-P angles are clear.

Heart : Normal in T.D.

Lung : Lung fields are clear.

Bony thorax : Reveals no abnormality.

Comments : Normal chest skiagram.



Prof. Dr. Md. Mojibor Rahman
MBBS, DMRD (Radiology & Imaging)
Head of the Department (Radiology & Imaging)
Sylhet Women's Medical College Hospital

Med. Monist. 1938

HR : 61 bpm

Diagnosis Information

$P : 104 \text{ ms}$

Sinus rhythm

PR : 146 ms

Normal ECG

QRS : 100 ms

100

QT/QTc : 430/434

1	2	3	4	5	6	7	8	9	10	11	12	13	14	15	16	17	18	19	20	21	22	23	24	25	26	27	28	29	30	31	32	33	34	35	36	37	38	39	40	41	42	43	44	45	46	47	48	49	50	51	52	53	54	55	56	57	58	59	60	61	62	63	64	65	66	67	68	69	70	71	72	73	74	75	76	77	78	79	80	81	82	83	84	85	86	87	88	89	90	91	92	93	94	95	96	97	98	99	100
---	---	---	---	---	---	---	---	---	----	----	----	----	----	----	----	----	----	----	----	----	----	----	----	----	----	----	----	----	----	----	----	----	----	----	----	----	----	----	----	----	----	----	----	----	----	----	----	----	----	----	----	----	----	----	----	----	----	----	----	----	----	----	----	----	----	----	----	----	----	----	----	----	----	----	----	----	----	----	----	----	----	----	----	----	----	----	----	----	----	----	----	----	----	----	----	----	----	----	-----

PQRS/T : 57/07

RV5/5V1 : 1.039/0.78

100

Report Confirmed by:



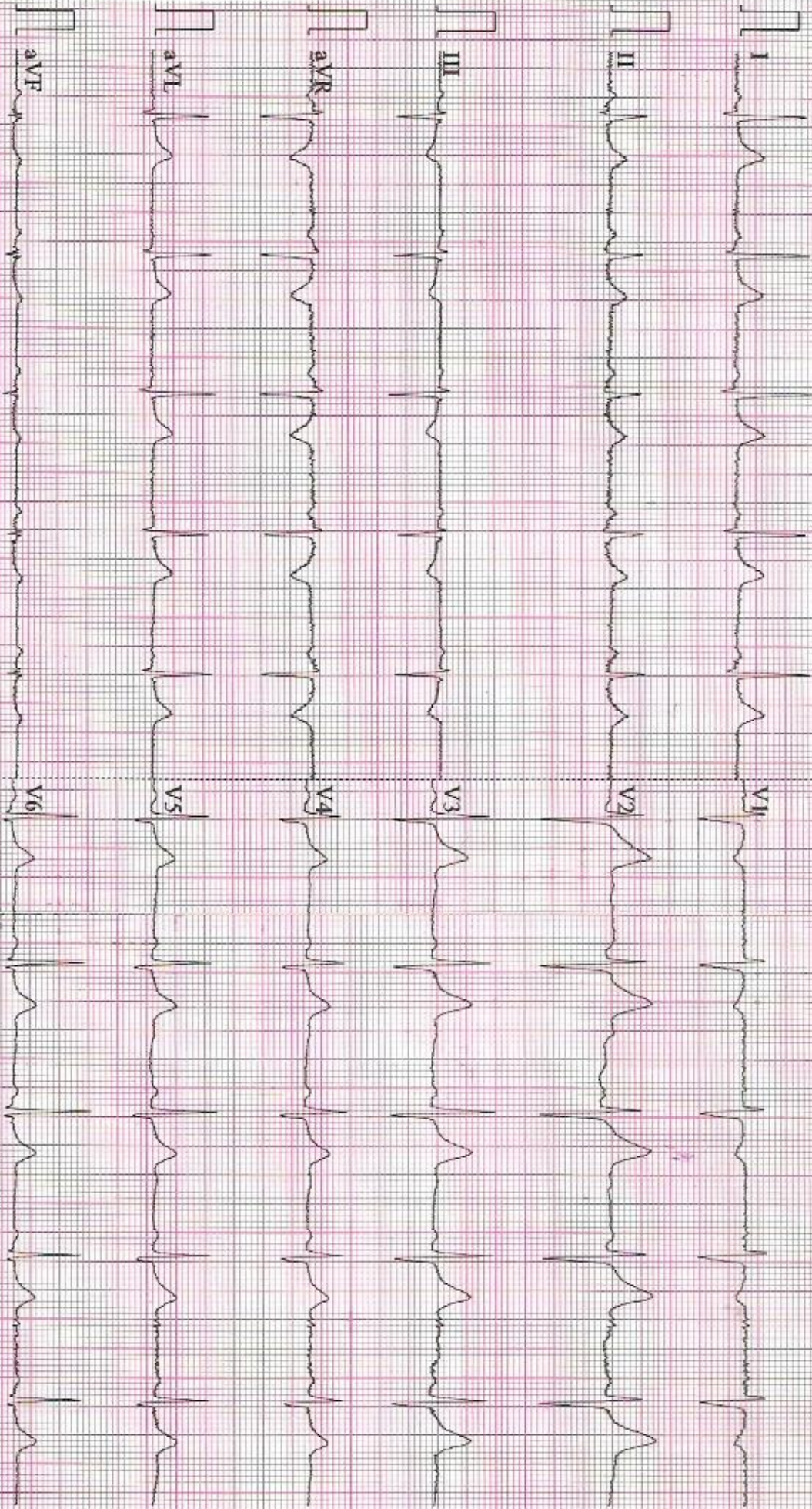

0.67-100Hz AC50 25mm/s 10mm/mV 2*5.0s ●61 SE-1200Express V2.21 Glasgow V28.6.0 Radical Hospital

DEPARTMENT OF RADIOLOGY & IMAGING

ID. No. : 23060682 Receive: Print: 26/06/2023
Patient's Name : MD MONIRUL ISLAM KHAN
Age : 48 YRS Sex : M
Refd. by : Dr. Mir Md. Raihan MBBS,(DU),CCD(BIRDEM),PGT(Eye),DFM

ELECTROCARDIOGRAM (E.C.G) REPORT

Rate : 61 b/min
Rhythm : Regular
P-Wave : Normal
P-R Interval : Normal
QRS Complex : Normal
ST. Segment : Is electric
T. Wave : Normal

Impression : Findings are within normal limit.


Dr. Debashish Paul
MBBS, MD (Cardiology)
Associate Professor
Department of Cardiology
Sylhet Women's Medical College Hospital

This report has been electronically signed

Page 1 of 1

**INTERNATIONAL CERTIFICATE OF VACCINATION OR REVACCINATION
AGAINST YELLOW FEVER
CERTIFICAT INTERNATIONNAUX DE VACCINATION OU DE REVACCINATION
CONTRE LA FIEVRE JAUNE**

MD. MONIRUL ISLAM KHAN
This is to certify that
JE Soussigne' (e) certifie que _____ date of birth
no' (e) le *19/09/1975* Sex *MALE*
Whose signature follows
don't la signature suit _____
has on the Date indicated been vaccinated or revaccinated against cholera
a e'te' vaccine (e) ar revaccine' (e) contre le fièvre jaune a la date indiquée.

Date	Signature and professional Stahtus of Vaccinator Signature et titre du vaccinateur	Manufacturer and batch no of vaccine Fabricant du vaccin et numé- ro du lot	Official stamp of vaccinating centre Cachet officiel du centre de vaccination
<i>26 JUN 2023</i>	<i>[Signature]</i> DR. MIR. MD. RAIHAN MBBS (DU), DFM, CCD (Birdem), PGT (Ophth) BMDC A-55144, MMC-BGD-016 DG Shipping Bangladesh Approved General Physician	<i>[Stamp: YELLOW FEVER VACCINE L NO DAKAR]</i>	<i>[Stamp: CENTER FOR VACCINATION 36, Shah Mahomud Avenue Uttara, Dhaka BANGLADESH]</i>
2			
3			
4			

This certificate is valid only if the vaccine used has been approved by the world health organization and vaccinating centre has been designated by health administration for the territory in which that centre is situated.

The validity of his certificate shall extend for a period of ten years, beginning in days after the date of vaccination or in the event of a revaccination within such period often years, from the date of the revaccination.

This certificate must be signed by a medical practitioner in his own hand; his official stamp is not an accepted substitute for the signature.

Any amendment of this certificate, or erasure, or failure to complete any part of it, may render it invalid.

Ce certificat n'est valable que si le vaccin employé a été approuvé par l'organisation Mondiale de la santé et si le centre où a eu lieu la vaccination a été désigné par l'administration sanitaire du territoire dans lequel ce centre est situé.

La validité de ce certificat couvre une période de dix ans commençant dix jours après la date de la vaccination ou, dans le cas d'une revaccination, ou, à compter de dix ans, le jour de cette revaccination.

Ce certificat doit être signé par un médecin de sa propre main, son cachet officiel ne pouvant être considéré comme remplaçant le lieu de signature.

Toute érection ou rature sur le certificat ou l'omission d'une quelconque des mentions qu'il

**INTERNATIONAL CERTIFICATE OF VACCINATION OR REVACCINATION
AGAINST CHOLERA
CERTIFICAT INTERNATIONAUX DE VACCINATION OU DE REVACCINATION
CONTRE LE CHOLERA**

MD. MONIRUL ISLAM KHAN

This is to certify that JE Soussigne' (e) certifie que _____ date of birth 29/10/1976 Sex MALE
no' (e) le _____ sexe _____

Whose signature follows _____
dont la signature suit _____

has on the Date indicated been vaccinated or revaccinated against cholera
a e'te' vaccine (e) ar revaccine' (e) contre le fievre jaune a la date indiquee.

Date	Signature and professional Status of Vaccinator Signature et qualite profess- sionnelle vaccinateur	Approved Stamp Cechet d'authentification
26 JUN 2023	<i>[Signature]</i> DR. MIR. MD. RAIHAN MBBS (DU), DFM, CCD (Birdem), PGT (Ophth) BMDC A-55144, MMC-BGD-016 DG Shipping Bangladesh Approved General Physician Radical Hospitals Limited.	 

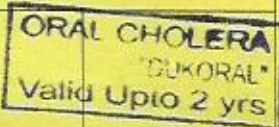

2		
3		
4		

The validity of this certificate shall extend for a period of two years, beginning six days after the first injection of vaccine or in the event of revaccination within such period of two years, on the date of that revaccination.

Notwithstanding the above provision in the case of a pilgrim, this certificate shall indicate that two injections have been given at an interval of seven days and its validity shall commence from the date of the second injection.

The approved stamp mentioned above must be in a form prescribed by the health administration of the territory in which the vaccination is performed.

Any amendment of this certificate or erasure or failure to complete any part of it. May render it invalid.

La validite de ce certificate couvre une periode de six mois commençant six jours apres la premiere injection du vaccin ou, dans le cas d'une revaccination, au cours de la periode de six mois apres la date de cette revaccination.

Nonobstant les dispositions ci-dessus dans le cas d'un pelerin le present certificate doit faire mention de deux injections partiques a sept jours d'interval et sa validite commence le jour de la seconde injection.

De cachet d'authentification doit etre conforme au modele present par l'administration sanitaire du territoire ou la vaccination est effectuee.

Toute correction ou rature sur le certificate ou l'omission d'une quelconque des mentions qui il comporte peut en affecter la validite.