RADICAL HOSPITAL

radical\_hospitals@yahoo.com, www.radicalhospital.com

DATE: 04/07/2023

Ref No: 230

## TO WHOM IT MAY CONCERN

THIS IS TO CERTIFY THAT HE IS MR. MOHAMMED KAMRUL AHSAN, AGE 63+ YEARS MALE, CDC NO: C/O/1384, PASSPORT NO: A07515976, SEAMAN CAME TO ME FOR MEDICAL CHECK-UP. ON PHYSICAL EXAMINATION AND ON RELEVENT INVESTIGATIONS HE IS MEDICALLY FIT TO CONTINUE SHIP JOB.

THIS IS FOR YOUR KIND INFORMATION AND TAKE NECESSARY ACTION PLEASE.

DR. MIR MD. RAIHAN

MBBS (DU), Reg. No. A-55144 (BMDC) Reg. No. BGD-016 (MMC)

DG Shipping Approved (BD)

General Physician

Well

Radical Hospitals Limited





Id No : 0076

Date: 04-Jul-2023 Age: 63Y 5M 19D

D.Date: 04-Jul-2023

Patient's Name: MOHAMMED KAMRUL AHSAN

Gender: Male

Specimen

: Blood

Doctor Name : Dr. Mir Md. Raihan MBBS,(DU),CCD(BIRDEM),PGT(Eye),DFM

CDC NO:C/O/1384

### Haematology Report

(Relevant estimations were carried out by Mythic-One Auto Haematology Analyzer & checked manually)

| Parameter Name              | Results             | Reference Range  |  |
|-----------------------------|---------------------|--|--|
| Hemoglobin (Hb)             | 13.8 gm/dl          | M:13-18 gm/dl. F:11.5-16.5 gm/dl.<br>Child:10-13 gm/dl.<br>Infant: (One year):8-10 gm/dl.          |  |
| ESR(Westergreen)            | <b>05</b> mm/1st hr | Male:0-10, F:0-20 mm/1st hr.   |  |
| Total WBC Count(TC)         | 7,800 /cumm         | Adult: 4000 - 11000/cumm.<br>Children: 5,000-15,000/cumm<br>Infant(One Year):<br>6,000-18,000/cumm |  |
| Differential WBC Count (DC) |                     |  |  |
| Neutrophils                 | 70 %                | Child: 25-66 %, Adult: 40-75 %   |  |
| Lymphocytes                 | 26 %                | Child: 52-62 %, Adult: 20-50 %   |  |
| Monocytes                   | 02 %                | Child: 03-07 %, Adult: 02-10 %   |  |
| Eosinophils                 | 02 %                | Child: 01-03 %, Adult: 01-06 %   |  |
| Basophils                   | 00 %                | Adult: 00-01 %   |  |
| Total Cir. Eosinophils      | 156 /cumm           | 50-450/cumm  |  |
| Total RBC Count             | 4.91 m/ul           | M: 4.5-6.5, F:3.8-5.8 m/ul   |  |
| HCT/PCV                     | 35.9 %              | M: 40-54%, F:37-47%  |  |
| MCV                         | 73.1 fL             | 76 - 94 fL   |  |
| MCH                         | 28.1 pg             | 27 - 32 pg   |  |
| MCHC                        | 38.4 g/dL           | 29 - 34 g/dL   |  |
| RDW                         | 14.1 %              | 11 - 16 %  |  |
| PDW                         | 14.1 fL             | 35 - 56 fl   |  |
| Total Platelete Count (PC)  | 2,95,000 /cumm      | 150,000-450,000/cumm   |  |
| MPV                         | 8.5 fL              | 7.0 - 11.0 fL  |  |
| PCT                         | 0.251 %             | 0.1 - 0.%  |  |
| Bledding Time(BT)           | %                   | 10 - 18 %  |  |
| Cloting Time(CT)            | %                   | 0.1- 0.2 %   |  |



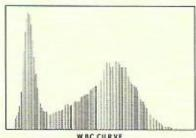

RBC CURVE

Recked By Medical Technologist

Dr. Sumaiya Khatun MBBS, MD(Gold Medalist) (BSMMU)

Associate Professor Dept. Of Microbiology East West Medical College & Hospital.



| Bill No        | DIA23070076                           | Received D        | ate 04/07/2 | 2023     |  |
|----------------|---------------------------------------|-------------------|-------------|----------|--|
| Patient's Name | MOHAMMED KAMRUL AHSAN                 |                   |             |          |  |
| Patient's Age  | 63Y 5M 19D                            | Pat               | tient's Sex | Male     |  |
| Ref. by        | Dr. Mir Md. Raihan MBBS,(DU),CCD(BIRE | DEM),PGT(Eye),DFM | CDC NO      | C/O/1384 |  |
| Sample         | BLOOD                                 |                   | 020110      | 0.011304 |  |

# BIOCHEMISTRY REPORT

| Test Name                                 | Result                | Reference Range               |
|---|-----------------------|-------------------------------|
| Random Blood Sugar (RBS)                  | 6.2 mmol/l            | 4.2 – 6.4 mmol/l              |
| Serum ALT (SGPT)                          | 34 U/L                | Up to 40 U/L                  |
| HbA1C<br>Serum Creatinine                 | 5.9 %<br>1.2 mg/dl    | 4.0- 6.0 %<br>0.3 - 1.3 mg/dl |
| Lipid profile Serum Cholesterol           | 127 (41)              |                               |
| Serum HDL- Cholesterol                    | 137 mg/dl<br>42 mg/dl | up to 200 mg/dl<br>>35 mg/dl  |
| Serum Triglyceride Serum LDL- Cholesterol | 125 mg/dl<br>96 mg/dl | upto 220 mg/dl<br><130 mg/dl  |

Checked By

Medical Technologis Radical Hospitals Ltd. Dr. Sumaiya Khatun M BBS, MD (Microbiology) Associate Professor Dept. of Microbiology East West Medical College and Hospital



| Bill No        | DIA23070076                          | Received                                | Date             | 04/07/2 | 2023     |
|----------------|--------------------------------------|---|------------------|---------|----------|
| Patient's Name | MOHAMMED KAMRUL AHSAN                | Neceived Date 04/07/                    |                  | 2023    |          |
| Patient's Age  | 63Y 5M 19D                           |   | Patient's        | Sex     | Male     |
| Ref. by        | Dr. Mir Md. Raihan MBBS,(DU),CCD(BIF |   | -334377100334780 | DC NO   | C/O/1384 |
| Sample         | BLOOD                                | / - / - / - / - / - / - / - / - / - / - |                  | DONO    | C/O/1384 |

| <u>lest Name</u>      | Result   |
|-----------------------|----------|
| HBsAg (Method : (ICT) | Negative |

RADICAL

Checked By

Medical Technologis Radical Hospitals Ltd. Dr. Sumaiya Khatun MBBS, MD (Microbiology) Associate Professor Dept. of Microbiology East West Medical College and Hospital



| Bill No        | DIA23070076                                | Received      | 1 Date    | 04/07/     | 2022     |
|----------------|--|---------------|-----------|------------|----------|
| Patient's Name | MOHAMMED KAMRUL AHSAN                      | Received Date |           | 04/07/2023 |          |
| Patient's Age  | 63Y 5M 19D                                 |               | Patient's | Sev        | Male     |
| Ref. by        | Dr. Mir Md. Raihan MBBS,(DU),CCD(BIRDEM),F |               |           | DC NO      | 100000   |
| Sample         | URINE                                      | 01(2)c),D1 W  |           | DC NO      | C/O/1384 |

## URINE ROUTINE EXAMINATION

# PHYSICAL EXAMINATIONMICROSCOPIC EXAMINATION

| Quantity   | Sufficient | CELLS / HPF |         |
|------------|------------|-------------|---------|
| Colo       | Straw      | RBC         | Nil     |
| Appearance | Clear      | Pus Cells   | 0-2/HPF |
| Sediment   | Nil        | Epithelial  | 0-1/HPF |

# CHEMICAL EXAMINATIONCASTS / LPF

| Reaction     | Acidic | RBC        | Nil |
|--------------|--------|------------|-----|
| Albumin      | NIL    | WBC        | Nil |
| Sugar        | NIL    | Epithelial | Nil |
| Ex.Phosphate | Nil    | Granular   | Nil |
|              |        | Hyaline    | Nil |

# ON REQUESTCRYSTALS & OTHERS

| Bile Salt    | Not Done | Urates            | Nil |
|--------------|----------|-------------------|-----|
| Bile Pigment | Not Done | Uric Acid         | Nil |
| Ketones      | Not Done | Calcium oxalate   | Nil |
| Urobilinogen | Not Done | Amor. Phos        | Nil |
| B.J. Protein | Not Done | Hippurate crystal | NIL |

Checked By

Medical Technologis Radical Hospitals Ltd. Dr. Sumaiya Khatun
MBBS, MD (Microbiology)
Associate Professor
Dept. of Microbiology
East West Medical College and Hospital

**Test Name** 



| Bill No        | DIA23070076                                 | Received Date 04 |   | 04/07/2023            |          |
|----------------|---|------------------|---|-----------------------|----------|
| Patient's Name | MOHAMMED KAMRUL AHSAN                       |                  |   |                       |          |
| Patient's Age  | 63Y 5M 19D Patient's Sex Ma                 |                  |   |                       | Male     |
| Ref. by        | Dr. Mir Md. Raihan MBBS,(DU),CCD(BIRDEM),Po | GT(Eye),DFM      | С | DC NO                 | C/O/1384 |
| Sample         | Urine                                       |                  |   | ALTERNATION OF STREET |          |

Result

### DRUG ABUSE TEST

METHOD: Immunochromatographic Assay (Rapid one Step Test)

| Cocaine         | Negative |
|-----------------|----------|
| Morphine        | Negative |
| Marijuana       | Negative |
| Barbiturates    | Negative |
| Amphetamines    | Negative |
| Phencyclidine   | Negative |
| Alcohol         | Negative |
| Benzodiazepines | Negative |
| Methadone       | Negative |
| Propoxyphene    | Negative |

Checked By

Medical Technologis Radical Hospitals Ltd. Dr. Sumaiya Khatun MBBS, MD (Microbiology) Associate Professor Dept. of Microbiology East West Medical College and Hospital



### DEPARTMENT OF RADIOLOGY & IMAGING

ID. No. : 23070076 Receive: Print: 04/07/2023

Patient's Name : MOHAMMED KAMRUL AHSAN

Age : 63 YRS Sex : M

Refd. by : Dr. Mir Md. Raihan MBBS,(DU),CCD(BIRDEM),PGT(Eye),DFM

# **ELECTROCARDIOGRAM (E.C.G) REPORT**

Rate : 82 b/min

Rhythm : Regular

P-Wave : Normal

P-R Interval : Normal

QRS Complex : Normal

ST. Segment : Is electric

T. Wave : Normal

Impression : Findings are within normal limit.

Dr. Debashish Paul

MBBS, MD (Cardiology) Associate Professor Department of Cardiology

Sylhet Women's Medical College Hospital

This report has been electronically signed

Page 1 of 1





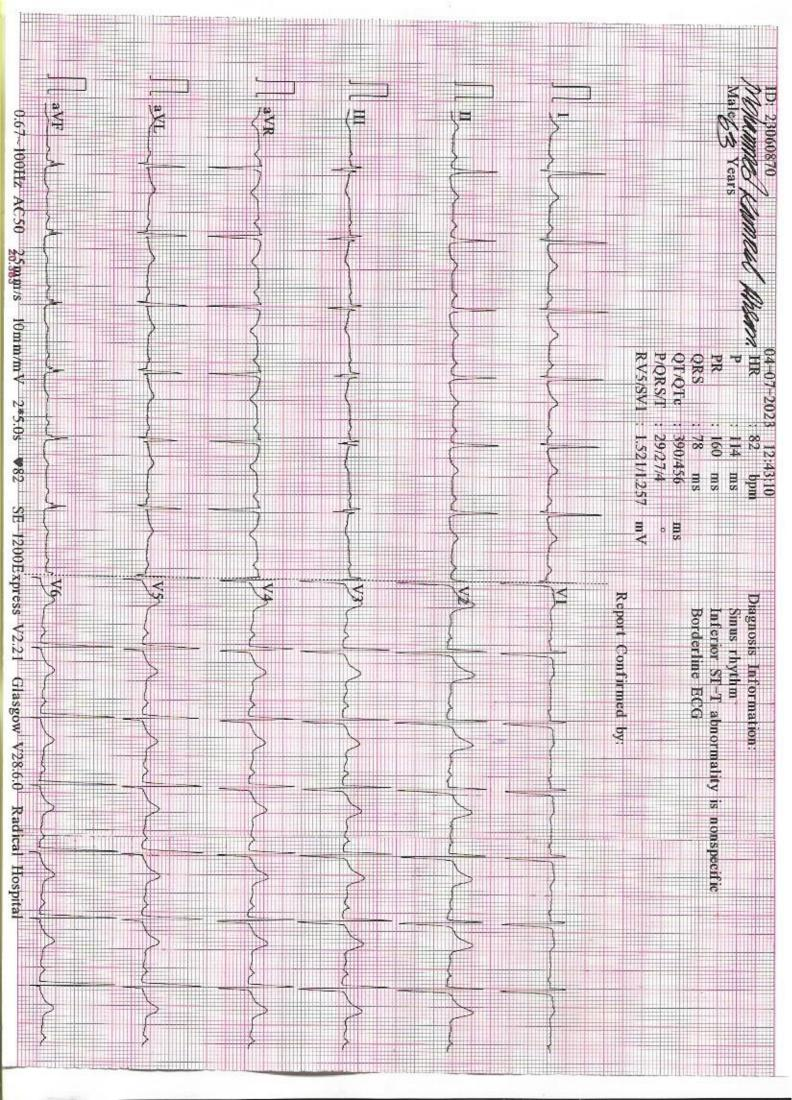

### DEPARTMENT OF RADIOLOGY & IMAGING

ID. No. : 23070076 Receive:04/07/2023 Print: 04/07/2023

Patient's Name : MOHAMMED KAMRUL AHSAN

Age : 63 Yrs Sex : M

Refd. by : Dr. Mir Md. Raihan MBBS,(DU),CCD(BIRDEM),PGT(Eye),DFM

### X-RAY OF CHEST (DIGITAL)

Diaphragm : Both hemidiaphragm are normal in position.

C-P angles are clear.

Heart : Normal in T.D.

Lung fields are clear.

Bony thorax : Reveals no abnormality.

Comments : Normal chest skiagram.

Prof. Dr. Md. Mojibor Rahman

MBBS. DMRD (Radiology & Imaging)
Head of the Department (Radiology & Imaging)
Sylhet Women's Medical College Hospital

This report has been electronically signed.

Page of 1



# BANGLADESH EYE HOSPITAL LASIK SIGHT CENTER



Dr. Rokhshana Reaz MBBS(DU),D.O(BSMMU),MPH(NSU) Consultant Lasik Surgeon

| PID                   | R1022019000002 Prescription No. PRES0021411 |             | R1022019000002 Prescription No. PRES002141157 Date |           | 06-MAY-2023    |
|-----------------------|---|-------------|--|-----------|----------------|
| Name MR. KAMRUL AHSAN |   |             |  | Age       | 64YY,3MM,6DD   |
| Sex                   | Male  | Contact No. | 01554328557  | Appt. No. | A0520232639292 |
| Ref. By               |   |             |  |           | Dhaka          |





# Chief Complaint:

Dimness of vision near DM(+), HTN(+),

Visual Acuity: Unaided Right Eye: 6/9. Left Eye: 6/9

CORNEA: OD: Clear. OS: Clear IOP: OD: 15 mm Hg. OS: 13mm Hg Fundus: OD: NAD. OS: NAD

| Distance | Eye   | Sphere | Cylinder | Axis | Acuity |
|----------|-------|--------|----------|------|--------|
|          | Right | +0.50  |          |      | 6/6    |
|          | Left  | 77     |          |      | 6/6    |

|      | Eye   | Addition | Acuity |
|------|-------|----------|--------|
| Near | Right | +2.50    |        |
|      | Left  | +2.50    |        |

### Rx,

This is to certify that Mr. Kamrul Ahsan, age 63 yrs.
is examined by me today at 10:30 AM. His distant
visual acuity in the right eye is 6/9 without glas and in
the left eye is 6/6 without glass. His colour vision is
trichomatic. His distance vision on right eye is 6/6 with
glass and left is 6/6 with glass. His near vision is N5
with glass.

Dr. Rokhshana Reaz MBBS (DV), Do (BSMMU) Consultant Ophthalmologist & Lask Suspeov Bangladesh Eys Hospital & Institute Bersant, Dhaka

Signature



### LABAID LTD. (DIAGNOSTICS), DHANMONDI

License No: HSM4510309 | Reg, Code: HSM25005

CONTRACTOR OF THE PROPERTY OF



### DEPARTMENT OF RADIOLOGY/CARDIAC TEST

| * 0 P Y D / 2 4 / 1 7 4 9 * |                       |                | 30005572771       |  |
|-----------------------------|-----------------------|----------------|-------------------|--|
| Patient Name :              | MOHAMMAD KAMRUL AHSAN | Report No:     | 300005472         |  |
| UHID / IP NO                | 300146831 (2493)      | Delivery Date: | 02/07/2023 4:53PM |  |
| Age/Gender:                 | 63 Y/M                | Film No:       |                   |  |
| Contact No:                 | 01554328557           | Invoice No:    | OPYD/24/1749      |  |
| Referred By:                | RADICAL HOSPITAL LTD. | Invoice Date:  | 02/07/2023 4:28PM |  |

### (GP0122) ETT (TREADMILL TEST)

### COMMENTS & CONCLUSION:

MOHAMMAD KAMRUL AHSAN. a pleasant gentleman of 63 years under went TMT with Bruce protocol. Total exercise period was 08.16 minutes and achieved 103% of maximum predicted heart rate with a calculated workload of 10.10 METs. There was no significant respiratory, cardiac or neurological symptom related to exercise. Exercise was terminated due to fatigue & achievement of target heart rate.

Resting blood pressure and response to exercise was normal.

Resting ECG - Sinus Tachycardia.

Exercise ECG- There was no significant ST changes during exercise & recovery phase.

There was no arrhythmia during exercise & recovery phase.

### IMPRESSION:

- Good exercise capacity.
- TMT is Negative for ECG evidence of provocable myocardial ischaemia.



## LABAID LTD. (DIAGNOSTICS), DHANMONDI

License No: HSM4510309 | Reg. Code: HSM25005



## DEPARTMENT OF RADIOLOGY/CARDIAC TEST

| Patient Name : | MOHAMMAD KAMRUL AHSAN | Report No:     | 300005472         |  |
|----------------|-----------------------|----------------|-------------------|--|
| UHID / IP NO   | 300146831 (2493)      | Delivery Date: | 02/07/2023 4:53PM |  |
| Age/Gender:    | 63 Y/M                | Film No:       |                   |  |
| Contact No:    | 01554328557           | Invoice No:    | OPYD/24/1749      |  |
| Referred By:   | RADICAL HOSPITAL LTD. | Invoice Date : | 02/07/2023 4:28PM |  |

## (GP0122) ETT (TREADMILL TEST)

| PROTOCOL: | BRUCE: | 1 |
|-----------|--------|---|
|           |        |   |
|           |        |   |

| STAGE   | HR  | BP     | ST-SEGMENT           | ARRHYTHMIA | SYMPTOM |
|---------|-----|--------|----------------------|------------|---------|
| Resting | 113 | 120/80 | Isoelectric          | None       | None    |
| 1       | 134 | 120/80 | Isoelectric          | None       | None    |
| 11      | 148 | 130/80 | Isoelectric          | None       | None    |
| III     | 155 | 140/90 | Depression upsloping | None       | None    |

| RECOVERY |     |        |             |      |      |
|----------|-----|--------|-------------|------|------|
| 2min     | 130 | 140/90 | Isoelectric | None | None |
| 2min     | 123 | 120/80 | Isoelectric | None | None |
| 2min     | 121 | 120/80 | Isoelectric | None | None |

Prepared By: Habibur Rahman

DR. JANNATUL BAKI JANNAT MBBS (Dhaka), MD (Cardiology), NICVD Junior Consultant in Cardiology Labaid Cardiac Hospital, Dhaka