

Date: 11.01.2023

ADD ROLL: 02268

TO WHOM IT MAY CONCERN

THIS IS TO CERTIFY THAT HE **MR KAZI OSAMA RAFI**, AGE-21 YRS, CAME FOR MEDICAL CHECK-UP FROM WESTERN MARITIME ACADEMY (WMA). ON PHYSICAL EXAMINATION AND SOME RELEVANT INVESTIGATIONS HE IS PHYSICALLY AND MENTALLY FIT TO CONTINUE HIS ACADEMIC LIFE.

THIS IS FOR YOUR KIND INFORMATION AND TAKE NECESSARY ACTION PLEASE.



Dr. Mir Md. Raihan

MBBS, (DU) DFM, CCD (Birdem), PGT (Ophth)

Reg- A55144 BGD-016 (MMC)

DG Shipping Bangladesh Approved

Malaysian Medical Council Approved

General Physician

Radical Hospitals Limited

DEPARTMENT OF RADIOLOGY & IMAGING

ID. No. : 23010178 Receive: Print: 10/01/2023
Patient's Name : KAZI OSAMA RAFI
Age : 21 YRS Sex : M
Refd. by : Dr. Mir Md. Raihan MBBS,(DU),CCD(BIRDEM),PGT(Eye),DFM

ELECTROCARDIOGRAM (E.C.G) REPORT

Rate : 67 b/min

Rhythm : Regular

P-Wave : Normal

P-R Interval : Normal

QRS Complex : Normal

ST. Segment : Is electric

T. Wave : Normal

Impression : Findings are within normal limit.



Dr. Debashish Paul

MBBS, MD (Cardiology)

Associate Professor

Department of Cardiology

Sylhet Women's Medical College Hospital

This report has been electronically signed

Page 1 of 1

ID: 23040178

Kazi Osama Raft

Male 21 Years

10-01-2023 04:16:00 PM

HR : 67 bpm

P : 114 ms

PR : 152 ms

QRS : 94 ms

QT/QTc : 382/404 ms

P/QRS/T : 64/57/40 °

RV5/SV1 : 1.89/0.220 mV

Diagnosis Information:

Sinus arrhythmia

Normal ECG

Report Confirmed by:



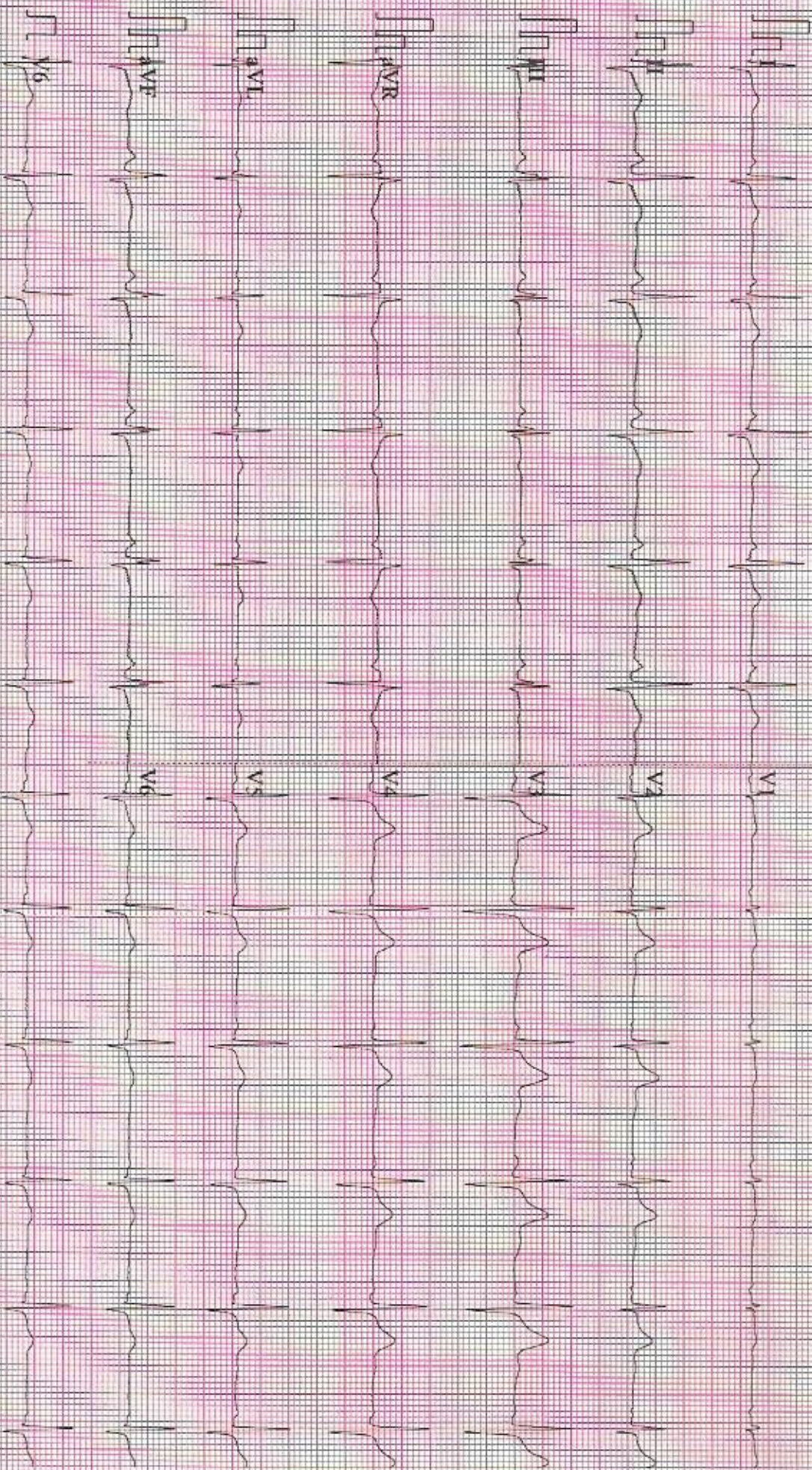

DEPARTMENT OF RADIOLOGY & IMAGING

ID. No. : 23010178 Receive: 10/01/2023 Print: 10/01/2023
Patient's Name : KAZI OSAMA RAFI
Age : 21 Yrs Sex : M
Refd. by : Dr. Mir Md. Raihan MBBS,(DU),CCD(BIRDEM),PGT(Eye),DFM

X-RAY OF CHEST (DIGITAL)

Diaphragm : Both hemidiaphragm are normal in position.
C-P angles are clear.

Heart : Normal in T.D.

Lung : Lung fields are clear.

Bony thorax : Reveals no abnormality.

Comments : Normal chest skiagram.



Prof. Dr. Md. Mojibor Rahman
MBBS, DMRD (Radiology & Imaging)
Head of the Department (Radiology & Imaging)
Sylhet Women's Medical College Hospital

Id No : 0178 **Date** : 10-Jan-2023 **D.Date** : 10-Jan-2023
Patient's Name : KAZI OSAMA RAFI **Age** : 21Y 0M 0D **Gender** : Male
Specimen : Blood
Doctor Name : Dr. Mir Md. Raihan MBBS,(DU),CCD(BIRDEM),PGT(Eye),DFM AD ROLL : 02268

Haematology Report

(Relevant estimations were carried out by Mythic-One Auto Haematology Analyzer & checked manually)

Parameter Name	Results	Reference Range
Hemoglobin (Hb)	15.7 gm/dl	M:13-18 gm/dl. F:11.5-16.5 gm/dl. Child:10-13 gm/dl.
ESR(Westergreen)	10 mm/1st hr	Infant: (One year):8-10 gm/dl. Male:0-10, F:0-20 mm/1st hr.
Total WBC Count(TC)	6,500 /cumm	Adult: 4000 - 11000/cumm. Children: 5,000-15,000/cumm Infant(One Year): 6,000-18,000/cumm
Differential WBC Count (DC)		
Neutrophils	59 %	Child: 25-66 %, Adult: 40-75 %
Lymphocytes	36 %	Child: 52-62 %, Adult: 20-50 %
Monocytes	03 %	Child: 03-07 %, Adult: 02-10 %
Eosinophils	02 %	Child: 01-03 %, Adult: 01-06 %
Basophils	00 %	Adult: 00-01 %
Total Cir. Eosinophils	130 /cumm	50-450/cumm
Total RBC Count	5.34 m/ul	M: 4.5-6.5, F:3.8-5.8 m/ul
HCT/PCV	43.6 %	M: 40-54%, F:37-47%
MCV	81.6 fL	76 - 94 fL
MCH	29.4 pg	27 - 32 pg
MCHC	36.0 g/dL	29 - 34 g/dL
RDW	13.0 %	11 - 16 %
PDW	17.3 fL	35 - 56 fL
Total Platelete Count (PC)	1,87,000 /cumm	150,000-450,000/cumm
MPV	10.3 fL	7.0 - 11.0 fL
PCT	0.193 %	0.1 - 0.2 %
Bleeding Time(BT)	%	10 - 18 %
Cloting Time(CT)	%	0.1- 0.2 %



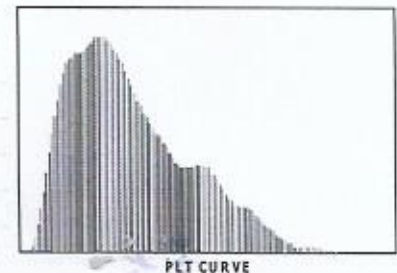

Checked By 

Medical Technologist


Dr. Sumaiya Khatun
MBBS,MD(Gold Medalist) (BSMMU)
Associate Professor
Dept. Of Microbiology
East West Medical College & Hospital.

Bill No	DIA23010178	Received Date	10/01/2023
Patient's Name	KAZI OSAMA RAFI		
Patient's Age	21Y 0M 0D	Patient's Sex	Male
Ref. by	Dr. Mir Md. Raihan MBBS,(DU),CCD(BIRDEM),PGT(Eye),DFM AD ROLL:02268		
Sample	BLOOD		

BIOCHEMISTRY REPORT

Test Name

Result

ReferenceRange

Liver Function Test

Serum Creatinine

0.9 mg/dl

0.3 - 1.3 mg/dl

HbA1C

6.3 %

4.0- 6.0 %

Blood Sugar Random (RBS)

4.8 mmol/L

<7.8 mmol/L

Serum AST (SGOT)

24 U/L

Up to 37 U/L

Checked By

Medical Technologist
Radical Hospitals Ltd.

Dr. Sumaiya Khatun
MBBS, MD (Microbiology)
Associate Professor
Dept. of Microbiology

East West Medical College and Hospital

Bill No	DIA23010178	Received Date	10/01/2023
Patient's Name	KAZI OSAMA RAFI		
Patient's Age	21Y 0M 0D	Patient's Sex	Male
Ref. by	Dr. Mir Md. Raihan MBBS,(DU),CCD(BIRDEM),PGT(Eye),DFM AD ROLL:02268		
Sample	BLOOD		

SEROLOGICAL REPORT

Test Name

Result

HIV 1 & 2 (Method : (ICT)	Negative
HBsAg (Method : (ICT)	Negative
VDRL	Non-reactive
TB (Method : (ICT)	Negative

Checked By

Medical Technologist
Radical Hospitals Ltd.

Dr. Sumaira Khatun
MBBS, MD (Microbiology)
Associate Professor
Dept. of Microbiology
East West Medical College and Hospital

Bill No	DIA23010178	Received Date	10/01/2023
Patient's Name	KAZI OSAMA RAFI		
Patient's Age	21Y 0M 0D	Patient's Sex	Male
Ref. by	Dr. Mir Md. Raihan MBBS,(DU),CCD(BIRDEM),PGT(Eye),DFM		AD ROLL:02268
Sample	URINE		

DRUG ABUSE TEST

METHOD: Immunochromatographic Assay (Rapid one Step Test)

Test Name	Result
-----------	--------

Drug Level of Urine

Cocaine	Negative
Morphine	Negative
Marijuana	Negative
Barbiturates	Negative
Amphetamines	Negative
Phencyclidine	Negative
Alcohol	Negative
Benzodiazepines	Negative
Methadone	Negative
Propoxyphene	Negative

Checked By

Medical Technologist
Radical Hospitals Ltd.

Dr. Sumaiya Khatun
MBBS, MD (Microbiology)
Associate Professor
Dept. of Microbiology

East West Medical College and Hospital

Bill No	DIA23010178	Received Date	10/01/2023
Patient's Name	KAZI OSAMA RAFI		
Patient's Age	21Y 0M 0D	Patient's Sex	Male
Ref. by	Dr. Mir Md. Raihan MBBS,(DU),CCD(BIRDEM),PGT(Eye),DFM AD ROLL:02268		
Sample	URINE		

URINE ROUTINE EXAMINATION

PHYSICAL EXAMINATIONMICROSCOPIC EXAMINATION

Quantity	Sufficient	CELLS / HPF	
Color	Straw	R B C	Nil
Appearance	Clear	Pus Cells	0-2/HPF
Sediment	Nil	Epithelial	1-2/HPF

CHEMICAL EXAMINATIONCASTS / LPF

Reaction	Acidic	R B C	Nil
Albumin	NIL	W B C	Nil
Sugar	NIL	Epithelial	Nil
Ex.Phosphate	Nil	Granular	Nil
		Hyaline	Nil

ON REQUESTCRYSTALS & OTHERS

Bile Salt	Not Done	Urates	Nil
Bile Pigment	Not Done	Uric Acid	Nil
Ketones	Not Done	Calcium oxalate	Nil
Urobilinogen	Not Done	Amor. Phos	Nil
B.J. Protein	Not Done	Hippurate crystal	NIL

Checked By

Medical Technologist
Radical Hospitals Ltd.

Dr. Sumaiya Khatun
MBBS, MD (Microbiology)
Associate Professor
Dept. of Microbiology
East West Medical College and Hospital