Id No : 0248 **Date** : 13-Jan-2023 **D.Date** : 13-Jan-2023
Patient's Name : MRINAL KANTI MONDAL **Age** : 38Y 5M 12D **Gender**: Male
Specimen : Blood
Doctor Name : Dr. Mir Md. Raihan MBBS,(DU),CCD(BIRDEM),PGT(Eye),DFM CDC NO:C/O/4549

Haematology Report

(Relevant estimations were carried out by Mythic-One Auto Haematology Analyzer & checked manually)

Parameter Name	Results	Reference Range
Hemoglobin (Hb)	15.0 gm/dl	M:13-18 gm/dl. F:11.5-16.5 gm/dl. Child:10-13 gm/dl.
ESR(Westergreen)	08 mm/1st hr	Infant: (One year):8-10 gm/dl. Male:0-10, F:0-20 mm/1st hr.
Total WBC Count(TC)	4,900 /cumm	Adult: 4000 - 11000/cumm. Children: 5,000-15,000/cumm Infant(One Year): 6,000-18,000/cumm
Differential WBC Count (DC)		
Neutrophils	56 %	Child: 25-66 %, Adult: 40-75 %
Lymphocytes	40 %	Child: 52-62 %, Adult: 20-50 %
Monocytes	02 %	Child: 03-07 %, Adult: 02-10 %
Eosinophils	02 %	Child: 01-03 %, Adult: 01-06 %
Basophils	00 %	Adult: 00-01 %
Total Cir. Eosinophils	98 /cumm	50-450/cumm
Total RBC Count	5.01 m/ul	M: 4.5-6.5, F:3.8-5.8 m/ul
HCT/PCV	39.3 %	M: 40-54%, F:37-47%
MCV	78.4 fL	76 - 94 fL
MCH	29.9 pg	27 - 32 pg
MCHC	38.2 g/dL	29 - 34 g/dL
RDW	12.1 %	11 - 16 %
PDW	15.4 fL	35 - 56 fL
Total Platelete Count (PC)	2,17000 /cumm	150,000-450,000/cumm
MPV	8.9 fL	7.0 - 11.0 fL
PCT	0.193 %	0.1 - 0.4 %
Bleeding Time(BT)	%	10 - 18 %
Cloting Time(CT)	%	0.1- 0.2 %



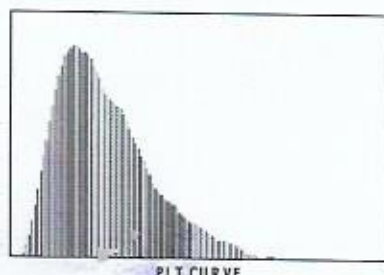

Checked By
Medical Technologist

Dr. Sumaiya Khatun
MBBS,MD(Gold Medalist) (BSMMU)
Associate Professor
Dept. Of Microbiology
East West Medical College & Hospital.

Bill No	DIA23010248	Received Date	13/01/2023
Patient's Name	MRINAL KANTI MONDAL		
Patient's Age	38Y 5M 12D	Patient's Sex	Male
Ref. by	Dr. Mir Md. Raihan MBBS,(DU),CCD(BIRDEM),PGT(Eye),DFM		CDC NO:C/O/4549
Sample	BLOOD		

BIOCHEMISTRY REPORT

<u>Test Name</u>	<u>Result</u>	<u>Reference Range</u>
Random Blood Sugar (RBS)	5.5 mmol/l	4.2 – 6.4 mmol/l
HbA1C	5.4 %	4.2 - 6.7 %
Gamma GT	34 U/L	Adult Males : <55
Total Protein	6.4 g/dl	6.3-7.9 g/dl
<u>Liver Function Test</u>		
Serum Bilirubin (Total)	0.7 mg/dl	0.2 - 1.1 mg/dl
Serum ALT (SGPT)	32 U/L	Up to 40 U/L
Serum AST (SGOT)	29 U/L	Up to 37 U/L
<u>Lipid profile</u>		
Serum Cholesterol	165 mg/dl	up to 200 mg/dl
Serum HDL- Cholesterol	41 mg/dl	>35 mg/dl
Serum Triglyceride	138 mg/dl	50 - 150 mg/dl
Serum LDL- Cholesterol	96 mg/dl	<130 mg/dl
<u>Renal Function Test</u>		
Serum (BUN)	21 mg/dl	7-23 mg/dl
Serum Creatinine	1.2 mg/dl	0.3 - 1.3 mg/dl
Serum Uric Acid	4.3 mg/dl	2.5-6.8 mg/dl

Checked By


Medical Technologist
Radical Hospitals Ltd.

Dr. Sumaiya Khatun
MBBS, MD (Microbiology)
Associate Professor
Dept. of Microbiology
East West Medical College and Hospital

Bill No	DIA23010248	Received Date	13/01/2023
Patient's Name	MRINAL KANTI MONDAL		
Patient's Age	38Y 5M 12D	Patient's Sex	Male
Ref. by	Dr. Mir Md. Raihan MBBS,(DU),CCD(BIRDEM),PGT(Eye),DFM CDC NO:C/O/4549		
Sample	BLOOD		

SEROLOGICAL REPORT

HIV 1 & 2 (Method : (ICT)	Negative
HBsAg (Method : (ICT)	Negative
VDRL	Non-reactive
HCV (Method : (ICT)	Negative



BLOOD GROUPING Result

ABO Blood Group	"O" (+ve)
Rh(D)Factor	Positive

Checked By


Medical Technologis
Radical Hospitals Ltd.


Dr. Sumaiya Khatun
MBBS, MD (Microbiology)
Associate Professor
Dept. of Microbiology
East West Medical College and Hospital

Bill No	DIA23010248	Received Date	13/01/2023
Patient's Name	MRINAL KANTI MONDAL		
Patient's Age	38Y 5M 12D	Patient's Sex	Male
Ref. by	Dr. Mir Md. Raihan MBBS,(DU),CCD(BIRDEM),PGT(Eye),DFM CDC NO:C/O/4549		
Sample	URINE		

URINE ROUTINE EXAMINATION**PHYSICAL EXAMINATIONMICROSCOPIC EXAMINATION**

Quantity	Sufficient	CELLS / HPF	
Color	Straw	R B C	Nil
Appearance	Clear	Pus Cells	1-3/HPF
Sediment	Nil	Epithelial	1-2/HPF

CHEMICAL EXAMINATIONCASTS / LPF

Reaction	Acidic	R B C	Nil
Albumin	NIL	W B C	Nil
Sugar	NIL	Epithelial	Nil
Ex.Phosphate	Nil	Granular	Nil
		Hyaline	Nil

ON REQUESTCRYSTALS & OTHERS

Bile Salt	Not Done	Urates	Nil
Bile Pigment	Not Done	Uric Acid	Nil
Ketones	Not Done	Calcium oxalate	Nil
Urobilinogen	Not Done	Amor. Phos	Nil
B.J. Protein	Not Done	Hippurate crystal	NIL

Checked By


  Medical Technologist
 Radical Hospitals Ltd.


  Dr. Sumaiya Khatun
 MBBS, MD (Microbiology)
 Associate Professor
 Dept. of Microbiology
 East West Medical College and Hospital

Bill No	DIA23010248	Received Date	13/01/2023
Patient's Name	MRINAL KANTI MONDAL		
Patient's Age	38Y 5M 12D	Patient's Sex	Male
Ref. by	Dr. Mir Md. Raihan MBBS,(DU),CCD(BIRDEM),PGT(Eye),DFM CDC NO:C/O/4549		
Sample	URINE		

DRUG ABUSE TEST

METHOD: Immunochromatographic Assay (Rapid one Step Test)

Test Name	Result
-----------	--------

Drug Level of Urine

Cocaine	Negative
Morphine	Negative
Marijuana	Negative
Barbiturates	Negative
Amphetamines	Negative
Phencyclidine	Negative
Alcohol	Negative
Benzodiazepines	Negative
Methadone	Negative
Propoxyphene	Negative

Checked By


Medical Technologist
Radical Hospitals Ltd.


Dr. Sumaiya Khatun
MBBS, MD (Microbiology)
Associate Professor
Dept. of Microbiology
East West Medical College and Hospital

Patient's Name	:	MRINAL KANTI MONDAL	ID NO	:	23010248
Age	:	38 Yrs	Date	:	13/01/2023
Sex	:	Male			
Referred by	:	Dr. Mir Md. Raihan - MBBS (DU), DFM			
Nature of Specimen	:				

Dental Examination Reports

On Examination

1. Dental Caries : Absent
2. Calculus : Absent
3. Missing : Absent
4. Gum Condition : Normal
5. Filling : No
6. Root Canal Treatment : No
7. Any Bridge/Denture/Crown : No
8. Oral Hygiene : Normal

Comments : Normal



Dr. Mir Md. Raihan

MBBS (DU), CCD (Birdem), PGT (ophth)
Reg- A55144 BGD-016(MMC)
DG Shipping Bangladesh Approved
Malaysian Medical Council Approved
General Physician
Radical Hospitals Limited

DEPARTMENT OF RADIOLOGY & IMAGING

ID. No. : 23010248 Receive: 13/01/2023 Print: 13/01/2023
Patient's Name : **MRINAL KANTI MONDAL**
Age : 38 Yrs Sex : M
Refd. by : Dr. Mir Md. Raihan MBBS,(DU),CCD(BIRDEM),PGT(Eye),DFM

X-RAY OF CHEST (DIGITAL)

Diaphragm : Both hemidiaphragm are normal in position.
C-P angles are clear.

Heart : Normal in T.D.

Lung : Lung fields are clear.

Bony thorax : Reveals no abnormality.

Comments : Normal chest skiagram.



Prof. Dr. Md. Mojibor Rahman
MBBS, DMRD (Radiology & Imaging)
Head of the Department (Radiology & Imaging)
Sylhet Women's Medical College Hospital

AUDIOLOGICAL REPORT

Patient Name : MRINAL KANTI MONDAL

13/01/2023

Age : 38 Yrs

Address : RHL, UTTARA

Referred By : Dr. Mir Md. Raihan, MBBS,(DU), DFM

Right



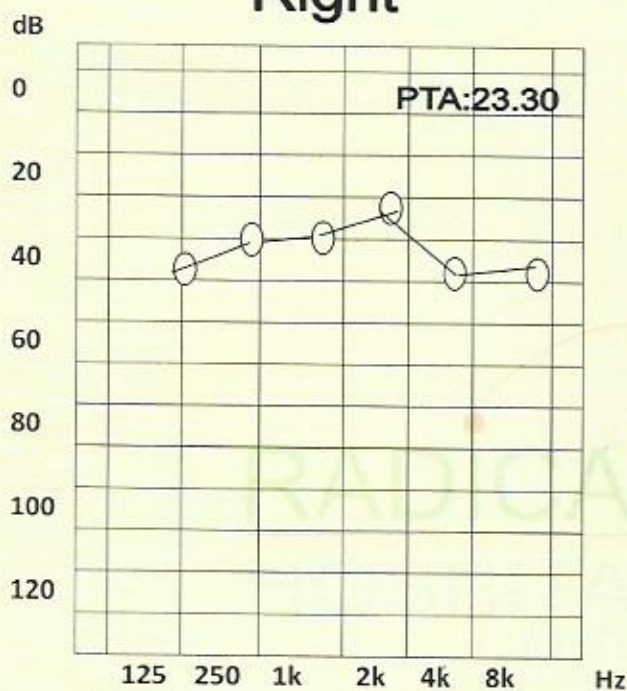

Left



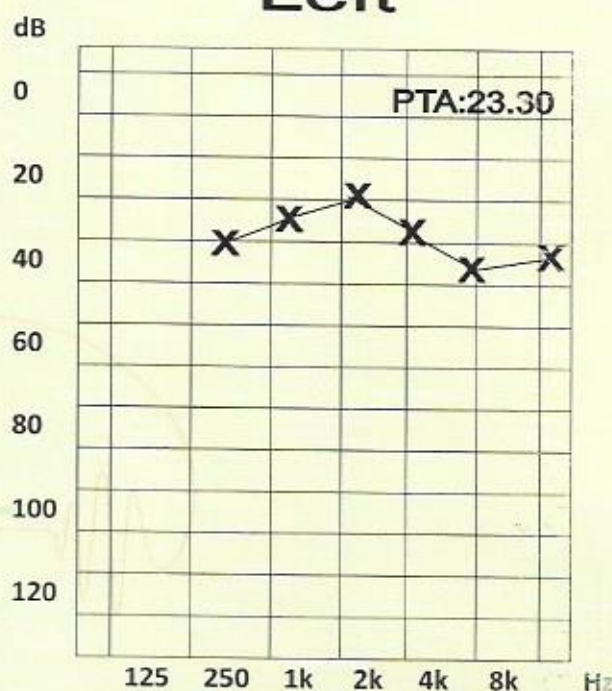

0-25= Normal Hearing.
26-40= Mild Hearing Loss.
41-55= Moderate Hearing Loss.
56-70= Moderately Severe Hearing Loss.
71-90= Severe Hearing Loss.
91-120= Profound Hearing Loss.

	Right Ear	Left Ear
Air Unmasking OX		
Bone Unmasking		
Air Masking OX		
Bone Masking ΔΔ		

Remark's:-

Right Ear: Normal Hearing.

Left Ear: Normal Hearing.

Patient's Name	: MRINAL KANTI MONDAL	ID NO	: 23010248
Age	: 38 Yrs	Date	: 13/01/2023
Sex	: Male		
Referred by	: Dr. Mir Md. Raihan MBBS,(DU), DFM		
Nature of Specimen	:		

PULMONARY FUNCTION TEST (SPIROMETRY)

FVC = 6
FEV = 5
FEV/FVC = 80%

Comments: Normal Lung Function

Checked By

Dr. Mir Md. Raihan

MBBS (DU) CCD(Birdem),PGT (ophth)
Reg- A55144 BGD-016(MMC)
DG Shipping Bangladesh Approved
Malaysian Medical Council Approved
General Physician
Radical Hospitals Limited

DEPARTMENT OF RADIOLOGY & IMAGING

ID. No. : 23010248 Receive: Print: 13/01/2023
 Patient's Name : **MRINAL KANTI MONDAL**
 Age : 38 YRS Sex : M
 Refd. by : Dr. Mir Md. Raihan MBBS,(DU),CCD(BIRDEM),PGT(Eye),DFM

ELECTROCARDIOGRAM (E.C.G) REPORT

Rate : 75 b/min
 Rhythm : Regular
 P-Wave : Normal
 P-R Interval : Normal
 QRS Complex : Normal
 ST. Segment : Is electric
 T. Wave : Normal

Impression : Findings are within normal limit.


Dr. Debashish Paul
 MBBS, MD (Cardiology)
 Associate Professor
 Department of Cardiology
 Sylhet Women's Medical College Hospital

This report has been electronically signed

Page 1 of 1

ID: 13-01-2023 11:41 AM
Male 38 Years
HR : 75 bpm
PR : 194 ms
QRS : 78 ms
QTc : 372 ms
QTc : 492 ms
PQST : 492 ms
RV5SV1 : 0.839/1.14 mV

Diagnosis Information:
Sinus rhythm
Normal ECG

Report Confirmed by:



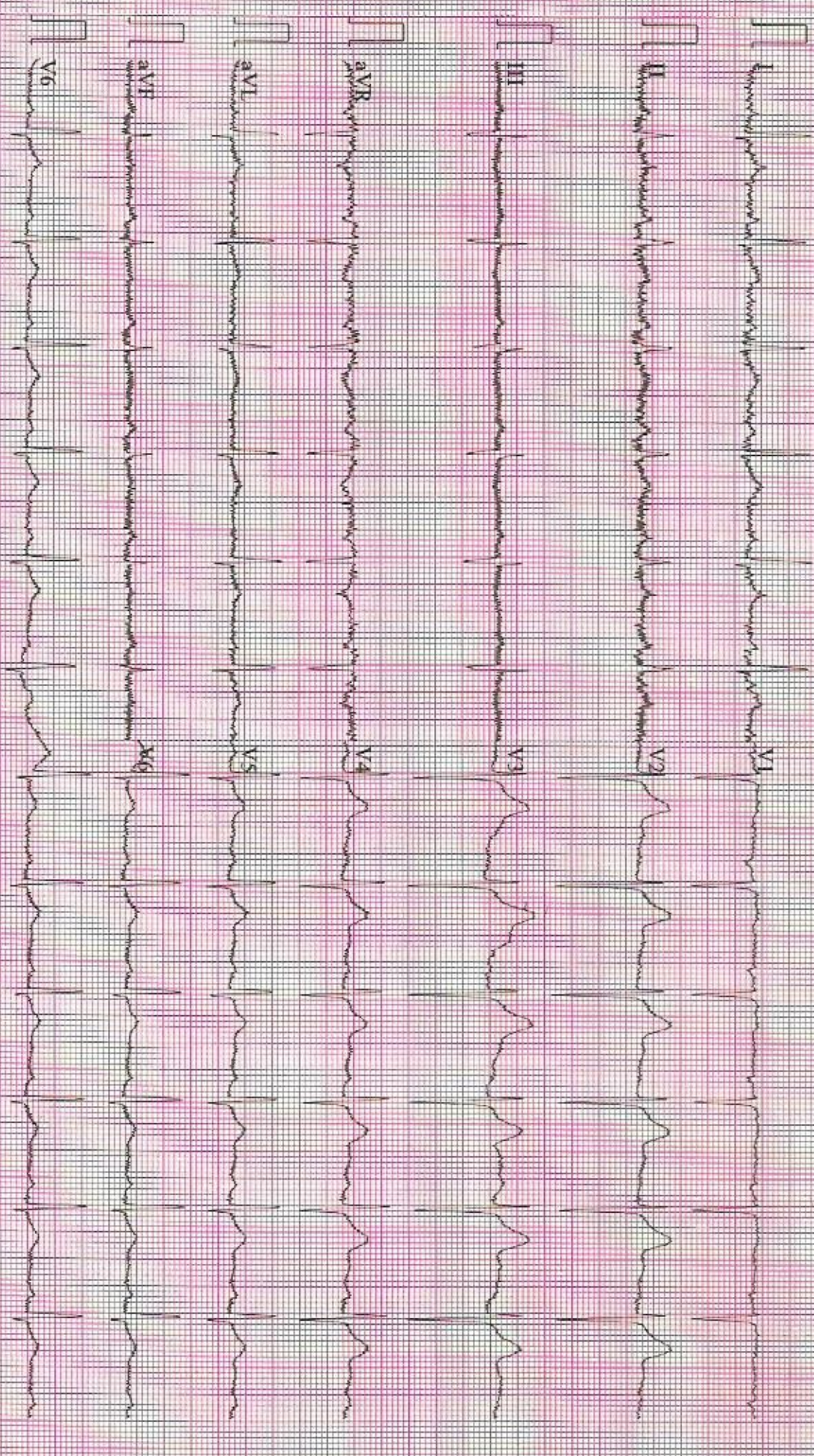

Patient ID	23010248	Voucher No	
Test Name	USG OF WHOLE ABDOMEN	Delivery Date	13/01/2023
Patient Name	MRINAL KANTI MONDAL		
Age	38 YRS	Sex	Male
Refd. By	DR. MIR MD. RAIHAN MBBS,(DU),DFM		

THANK YOU FOR THE COURTESY OF THIS REFERRAL

LIVER :- Is normal in size 13.2cm shape and position. The echogenicity of the parenchyma is normal. Intrahepatic biliary channel are not dilated. No focal lesion is seen.

GALL BLADDER :- Normal size regular in shape. **Lumen is normal.**

Wall thickens is normal.

CBD & Intrahepatic biliary trees are not dilated. Diameter of CBD is normal.

PANCREASE :- Is normal in size margin are regular parenchyma show normal echo-texture pancreatic duct is not dilated. No focal area of altered echogenicity or calcification is seen.

SPLEEN :- Is normal in size and shape uniform in echo-texture.

BOTH KIDNEYS :- Are normal in size. RK-9.0cm, LK-9.3cm The cortical echogenicity are normal with clear cortico-medullary differentiation. The cortical thicknesses are normal. The renal sinus shows normal echogenicity and thickness. P-C systems are not dilated.

URINARY BLADDER : Is well filled. Wall thickness is within normal limit. No intravesicle lesion is seen

Prostate: Normal size regular in shape. Echogenicity is homogenous.

COMMENT: Normal Study.

Sonologist


Dr. Asma Ahmed
 MBBS,CMU,DMU
 PGT(Gynae & obs)
 Advanced Training in TVS

Date: 13/01/2023

EYE EXAMINATION REPORT

NAME:	MRINAL KANTI MONDAL		
AGE:	38 YRS	RANK: CH.ENG	CDC NO: C/O/4549

VISUAL ACUITY:

RIGHT

LEFT

UNAIDED

6/6

6/6.

AIDED

COLOUR VISION:

NORMAL / BLIND

OPINION

: UNFIT / FIT FOR EMPLOYMENT ON BOARD


Dr. Mir Md. Raihan
MBBS, PGT (Ophthalmology)
Assistant Registrar (EX)
East west Medical College & Hospital

TREADMILLSTRESS TEST

Patient ID	23010248	Test Date	13-01-2023	
Patient Name	MRINAL KANTI MONDAL	Age	38 Yrs	Sex
Attending Dr.	Dr. ROSEYAT PERVEEN			Ma-e

Total Exercise Time : 09:10 Min
Max.HR attained : 163 bpm.
% of max.pred. hR : 98 %
Max. Pred HR : 167 bpm.
Maximum BP : 150/90 mmHg.
Max. work load attained :13.10METS.
Indication : Screening for IHD.
Risk Factors :
Reason for Termina : Attainment of THR.
Test Profile : BRUCE
Symptoms :
Summary Result ⇒ **NEGATIVE**
Comments :

- MRINAL KANTI MONDAL performed stress test in Bruce protocol for the evaluation of IHD (angina pectoris).
- Exercise capacity was good.
- Inotropic and chronotropic responses were normal.
- Stress test was terminated because of Attainment of THR
- ECG at rest showed no abnormality.
- ECG during exercise & Recovery showed no significant ST-T changes.

Conclusion : Stress test is **NEGATIVE** for ECG evidence of promotable myocardial ischemia.


Dr. ROSEYAT PERVEEN
 MBBS, MD (Cardiology), NICVD, Dhaka
 Consultant, IBN SINA D-Lab, Uttara, Dhaka

**INTERNATIONAL CERTIFICATE OF VACCINATION OR REVACCINATION
AGAINST CHOLERA
CERTIFICATE INTERNATIONUAUX DE VACCINATION OU DE REVACCINATION
CONTRE LA CHOLERA**

This is to certify that Moinul Kanti Mondal date of birth 01.08.1984 Sex M
JE Soussigne (e) certifie que no (e) le sexe

Whose signature follows
dont la signature suit

Moinul

has on the Date indicated been vaccinated or revaccinated against Cholera
a etc vaccine (e) ar revaccine (e) contre le Cholera a la date indiquee.

Date	Signature and professional Status of Vaccinator Signature et qualite professionnelle Vaccinateur	Approved Stamp Cachet d'authentification
1 03 AUG 2020	  DR. MIR. MD. RAIHAN MBBS (DU), DFM, CCD (Birdem), PGT (Ophth) BMDC A-55144, MMC-BGD-016 DG Shipping Bangladesh Approved General Physician Radical Hospitals Limited.	 

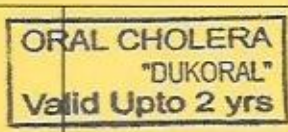

2 31 MAR 2022	  DR. MIR. MD. RAIHAN MBBS (DU), DFM, CCD (Birdem), PGT (Ophth) BMDC A-55144, MMC-BGD-016 DG Shipping Bangladesh Approved General Physician Radical Hospitals Limited.	 

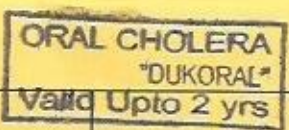

The validity of this certificate shall extend for a period of Two Years, beginning six days after the first injection of vaccine or in the event of a revaccination within such period of six months, on the date of that revaccination.

Notwithstanding the above provision in the case of a pilgrim, this certificate shall indicate that two injections have been given at an interval of seven days and its validity shall commence from the date of the second injection.

The approved stamp mentioned above must be in a form prescribed by the health administration of the territory in which the vaccination is performed.

Any amendment of this certificate or erasure or failure to complete any part, of it, may render it invalid. La validite de ce certificate couvre une periode de six mois commençant six Jours apres la premiere injection du vaccin ou, dans le cas d'une revaccination au cours de cette periode de six mois jour de cette revaccination.

Nonobstant les dispositions ci-dessus dans le cas d'un pelerin le present certificate doit faire mention de deux injections partiques a sept jours d'intervalle et sa validite commence le jour de la seconde injection.

De cachet d'authentification doit etre conforme au modele present per l'administration sanitaire du territoire ou la vaccination est effectuee.

Toute correction ou rature sur le certificate ou l'omission d'une quelconque des mentions qu'il comporte peut affecter sa validite.

**INTERNATIONAL CERTIFICATE OF VACCINATION OR REVACCINATION
AGAINST YELLOW FEVER
CERTIFICATE INTERNATIONAUX DE VACCINATION OU DE REVACCINATION
CONTRE LA FIEVRE JAUNE**

This is to certify that } Mrinal Kanti date of birth } 01.08.1984 Sex } M
JE Soussigne (e) certifie que } Mondal no (e) le } sexe }

Whose signature follows } Mrinal
dont la signature suit }

has on the Date indicated been vaccinated or revaccinated against yellow fever
a e' tc' vaccine (e) ou revaccine' (e) contre le fièvre jaune a la date indiquée.

Date	Signature and professional Status of Vaccinator Signature et titre du vaccinateur	Manufacturer and batch no of vaccine Fabricant du vaccin et numé'ro du lot	Official stamp of vaccinating centre Cachet officiel du centre de vaccination
03 1	  DR. MD. FARHAN MBBS (DU), DFM, CCD (Birdem), PGT (Ophth) BMDC A-55144, MMC-BGD-016 DG Shipping Bangladesh Approved General Physician Radical Hospitals Limited		

2			

This certificate is valid only if the vaccine used has been approved by the world Health Organization and vaccinating centre has been designated by the health administration for the territory in which that centre is situated.

The validity of this certificate shall extend for a period of ten years, beginning ten days after the date of vaccination or, in the event of a revaccination within such period of ten years, from the date of that revaccination.

This certificate must be signed by a medical practitioner in his own hand; his official stamp is not an accepted substitute for the signature.

Any amendment of this certificate, or erasure, or failure to complete any part of it, may render it invalid.

Ce certificat n'est valable que si le vaccin employé a été approuvé par l'Organisation Mondiale de la Santé et si le centre de vaccination a été habilité par l'administration sanitaire du territoire dans lequel ce centre est situé.

La validité de ce certificat couvre une période de dix ans commençant dix jours après la date de la vaccination ou, dans le cas d'une revaccination au cours de cette période de dix ans, le jour de cette revaccination.

Ce certificat doit être signé par un médecin de sa propre main. son cachet officiel ne pouvant être considéré comme remplaçant la signature.

Toute correction ou rature sur le certificat ou l'omission d'une quelconque des mentions qu'il comporte peut affecter sa validité.