

REPORT OF MEDICAL EXAMINATION OF SEAFARER BY AN APPROVED MEDICAL EXAMINER.

As per Merchant Shipping (Medical Examination) Rules 2000 and ISM / STCW code 1/9 and ILO convention 147 (MLC 2006)

DR. MIR MD. RAIHAN MBBS,(DU), DFM

RADICAL HOSPITAL LIMITED,

35 SHAH MAKDUM AVENUE, UTTARA, DHAKA-1230.

TEL: +88027920116, +88 01955567000. EMAIL: radical_hospitals@yahoo.com

Name: SM EBRAHIM Sex: MALE Serial No: _____
 Date of Birth: 25/07/1994 PP/CDC: C108383 Rank: 3/E
 Vessel: MV SUN RUBY Type: BULK Route: WORLD WIDE
 Home Address: RAIPUR, RAIPUR, SIRAJGANJ SADAR, SIRAJGANJ.
 Company Name: PACIFIC BASIN

Medical History

Please answer the following to the best of your knowledge.

Is there any past / present history of any of the following	Candidate Declaration		Examiner Record			Candidate Declaration		Examiner Record	
	Yes	No	Yes	No		Yes	No	Yes	No
Severe one-sided headaches (Migraine)		/		/	Hernia / Hydrocoele / Appendicitis		/		/
Head Injury / Concussion / Loss of Memory		/		/	High / Low blood pressure / Heart disease		/		/
Fits / Epilepsy / Dizziness / Fainting		/		/	Asthma / Bronchitis / Tuberculosis		/		/
Eye / Vision Problems (Glasses, etc.)		/		/	Allergy / Skin disease		/		/
Hearing Impairment		/		/	Infection / Contagious Disease		/		/
Ear / Nose / Throat problems		/		/	Addiction to alcohol / drugs / tobacco		/		/
Stomach / Bowel disorders		/		/	Fracture / Dislocation / Injury / Amputation		/		/
Gall stones / Kidney disorders		/		/	Major / Minor Operation		/		/
Jaundice / Liver Disease		/		/	Diabetes		/		/
Piles / Varicose veins		/		/	Nervous / Mental disease / Sleep disorder		/		/
Blood Disorder		/		/	Malignant disease (Cancer)		/		/
Female Disorder		/		/	Signed off on medical grounds / Declared Unfit		/		/

Notes

Medical Examination

Physical Examination				General Condition											
Height	Weight in Kgs	Chest	Insp-Exp	Blood Pressure in mm of Hg	Pulse-Beats / min	Resp.Rate / min									
167cm	75kg	21	40	110/70mm	72/min	16/min	Good								
Distant Vision		Uncorrected	Corrected	Field of Vision		Audiometry	Hz	500	1000	2000	3000	4000	5000	6000	8000
Right Eye		6/6		Normal		Right Ear	dB	20	20	20	20				
Left Eye		6/6		Abnormal		Left Ear	dB	20	20	20	20				
Colour Vision	Ishihara		Normal	Abnormal		Hearing	Right Ear					Left ear			
Other			Normal	Abnormal			4					4			
Systemic Examination			Normal	Abnormal	Notes										
Head & Neck			/		FIT FOR SEA SERVICE AS 3RD ENAR AS PER MLC 2006 Enhanced GARD Medicals done						Respiratory system				
Eyes			/								Cardiovascular system				
Ears / Nose / Throat			/								Per Abdomen				
Teeth / Oral Cavity			/								Genito-urinary system				
Musculo-Skeletal system			/								Others				
Nervous system			/								Hernia / Hydrocoele				
Reflexes			/								Varicose Veins				
Skin			/		Fissure/Fistula/Piles										

Investigations

Blood	Result	Normal	Urine	
Hemoglobin	14.2 gm%	14-16 gm %	Colour	Straw
Total WBC count	7.500 cu.mm	4000-11000 / cu.mm	Specific Gravity	1.01
Neu 63 % Lymph 32 % Eos 02 % Ba 10 % Mo 02 %			pH	7
Malan parasite	Not Found		Albumin	0
ESR	07 mm / 1st hour	1-15 mm / hr	Sugar	0
SGPT	32U/L	9-43 U / L	Bile pigment	0
S.Cholesterol	165 mg/dl	145-260 mg / dl	Bile salts	0
S.Triglycerides	68 mg/dl	upto 200 mg/dl	Occult blood	0
Blood Sugar	RBS 4.8 PPBS	upto 125 mg %	RBC cells	0
HbsAg	Negative		Leucocytes	0
HIV I & II	Negative		Others	0
VDRL	Negative		Spirometry: Normal	
Others	GGTP U/L		Drugs of Abuse: Negative	
Blood Group	B+ve		USG: Normal	
ECG : Normal	TMT: Negative			
X-Ray Chest: Normal				

Result of Medical Examination

On the basis of the examinee's history, clinical examination and diagnostic tests, I, Dr. MIR MD Raihan, hereby declare the examinee medically Fit Unfit Temporarily unfit Permanently unfit Should be re-examined in _____ days / weeks / months.

Remarks / Recommendations

I, Doctor's Name: DR. MIR MD. RAIHAN certify that all information required under Annexure E & F of M.S. (Medical Examination) Rules 2000 is incorporated in this Certificate

This certificate is valid till: 07 JAN 2025

Candidate's Signature: [Signature]

Doctor's signature: [Signature]

Date: 08.01.2023

08 JAN 2023

04.2023.3102



DR. MIR. MD. RAIHAN
 MBBS (DU), DFM, CCD (Birdem), PGT (Ophth)
 BMDC A-55144, MMC-BGD-016
 DG Shipp.ng Bangladesh Approved
 General Physician
 Radical Hospitals Limited.

Id No : 0137 **Date** : 08-Jan-2023 **D.Date** : 08-Jan-2023
Patient's Name : S M EBRAHIM **Age** : 28Y 5M 14D **Gender** : Male
Specimen : Blood
Doctor Name : Dr. Mir Md. Raihan MBBS,(DU),CCD(BIRDEM),PGT(Eye),DFM **CDC NO**:C/O/8383

Haematology Report

(Relevant estimations were carried out by Mythic-One Auto Haematology Analyzer & checked manually)

Parameter Name	Results	Reference Range
Hemoglobin (Hb)	14.2 gm/dl	M:13-18 gm/dl. F:11.5-16.5 gm/dl. Child:10-13 gm/dl.
ESR(Westergreen)	07 mm/1st hr	Infant: (One year):8-10 gm/dl. Male:0-10, F:0-20 mm/1st hr.
Total WBC Count(TC)	7,500 /cumm	Adult: 4000 - 11000/cumm. Children: 5,000-15,000/cumm Infant(One Year): 6,000-18,000/cumm
Differential WBC Count (DC)		
Neutrophils	63 %	Child: 25-66 %, Adult: 40-75 %
Lymphocytes	32 %	Child: 52-62 %, Adult: 20-50 %
Monocytes	03 %	Child: 03-07 %, Adult: 02-10 %
Eosinophils	02 %	Child: 01-03 %, Adult: 01-06 %
Basophils	00 %	Adult: 00-01 %
Total Cir. Eosinophils	150 /cumm	50-450/cumm
Total RBC Count	4.62 m/ul	M: 4.5-6.5, F:3.8-5.8 m/ul
HCT/PCV	37.2 %	M: 40-54%, F:37-47%
MCV	80.5 fL	76 - 94 fL
MCH	30.7 pg	27 - 32 pg
MCHC	38.2 g/dL	29 - 34 g/dL
RDW	13.2 %	11, - 16 %
PDW	15.8 fL	35 - 56 fL
Total Platelete Count (PC)	1,40,000 /cumm	150,000-450,000/cumm
MPV	9.4 fL	7.0 - 11.0 fL
PCT	0.132 %	0.1 - 0.0%



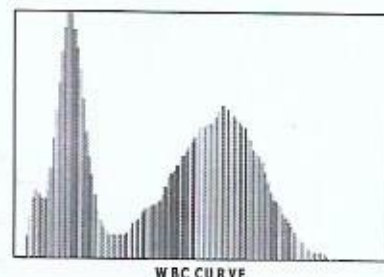

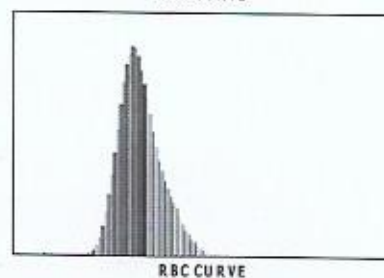

[Signature]

Checked By
Medical Technologist

[Signature]

Dr. Sumaiya Khatun
MBBS,MD(Gold Medalist) (BSMMU)
Associate Professor
Dept. Of Microbiology
East West Medical College & Hospital.

Bill No	DIA23010137	Received Date	08/01/2023
Patient's Name	S M EBRAHIM		
Patient's Age	28Y 5M 14D	Patient's Sex	Male
Ref. by	Dr. Mir Md. Raihan MBBS, (DU), CCD(BIRDEM), PGT(Eye), DFM	CDC NO:	C/O/8383
Sample	BLOOD		

BIOCHEMISTRY REPORT

<u>Test Name</u>	<u>Result</u>	<u>Reference Range</u>
Blood Sugar Random (RBS)	4.8 mmol/L	<7.8 mmol/L
HbA1C	5.4 %	4.2 - 6.7 %
<u>Liver Function Test</u>		
Serum Bilirubin (Total)	0.7 mg/dl	0.2 - 1.1 mg/dl
Serum ALT (SGPT)	32 U/L	Up to 40 U/L
Serum AST (SGOT)	29 U/L	Up to 37 U/L
Gamma GT	34 U/L	Adult Males : <55
Total Protein	6.4 g/dl	6.3-7.9 g/dl
<u>Lipid profile</u>		
Serum Cholesterol	165 mg/dl	up to 200 mg/dl
Serum HDL- Cholesterol	41 mg/dl	>35 mg/dl
Serum Triglyceride	138 mg/dl	50 - 150 mg/dl
Serum LDL- Cholesterol	96 mg/dl	<130 mg/dl
<u>Renal Function Test</u>		
Serum (BUN)	21 mg/dl	7-23 mg/dl
Serum Creatinine	1.2 mg/dl	0.3 - 1.3 mg/dl
Serum Uric Acid	5.4 mg/dl	3.4-7.0 mg/dl

Checked By



  Medical Technologist
 Radical Hospitals Ltd.


  Dr. Sumaiya Khatun
 MBBS, MD (Microbiology)
 Associate Professor
 Dept. of Microbiology

East West Medical College and Hospital

Bill No	DIA2210137	Received Date	08/01/2023
Patient's Name	S M EBRAHIM		
Patient's Age	28Y 5M 14D	Patient's Sex	Male
Ref. by	Dr. Mir Md. Raihan MBBS,(DU),CCD(BIRDEM),PGT(Eye),DFM	CDC NO:	C/O/8383
Sample	BLOOD		

SEROLOGICAL REPORT

Test Name	Result
HIV 1 & 2 (Method : (ICT)	Negative
HBsAg (Method : (ICT)	Negative
HCV (Method : (ICT)	Negative
VDRL	Non-reactive

BLOOD GROUPING Result	
ABO Blood Group	"B" (+ve)
Rh(D)Factor	Positive

Checked By



Medical Technologist,
Radical Hospitals Ltd.



Dr. Sumaiya Khatun
MBBS, MD (Microbiology)
Assistant Professor
Dept. of Microbiology
East West Medical College and Hospital

Bill No	DIA23010137	Received Date	08/01/2023
Patient's Name	S M EBRAHIM		
Patient's Age	28Y 5M 14D	Patient's Sex	Male
Ref. by	Dr. Mir Md. Raihan MBBS,(DU),CCD(BIRDEM),PGT(Eye),DFM		CDC NO:C/O/8383
Sample	URINE		

URINE ROUTINE EXAMINATION

PHYSICAL EXAMINATIONMICROSCOPIC EXAMINATION

Quantity	Sufficient	CELLS / HPF	
Color	Straw	R B C	Nil
Appearance	Clear	Pus Cells	1-3/HPF
Sediment	Nil	Epithelial	1-2/HPF

CHEMICAL EXAMINATIONCASTS / LPF

Reaction	Acidic	R B C	Nil
Albumin	NIL	W B C	Nil
Sugar	NIL	Epithelial	Nil
Ex.Phosphate	Nil	Granular	Nil
		Hyaline	Nil

ON REQUESTCRYSTALS & OTHERS

Bile Salt	Not Done	Urates	Nil
Bile Pigment	Not Done	Uric Acid	Nil
Ketones	Not Done	Calcium oxalate	Nil
Urobilinogen	Not Done	Amor. Phos	Nil
B.J. Protein	Not Done	Hippurate crystal	NIL

Checked By



Medical Technologist
Radical Hospitals Ltd.



Dr. Sumaiya Khatun
MBBS, MD (Microbiology)
Associate Professor
Dept. of Microbiology
East West Medical College and Hospital

Bill No	DIA23010137	Received Date	08/01/2023
Patient's Name	S M EBRAHIM		
Patient's Age	28Y 5M 14D	Patient's Sex	Male
Ref. by	Dr. Mir Md. Raihan MBBS, (DU), CCD(BIRDEM), PGT(Eye), DFM		CDC NO: C/O/8383
Sample	URINE		

DRUG ABUSE TEST

METHOD: Immunochromatographic Assay (Rapid one Step Test)

Test Name	Result
-----------	--------

Drug Level of Urine

Cocaine	Negative
Morphine	Negative
Marijuana	Negative
Barbiturates	Negative
Amphetamines	Negative
Phencyclidine	Negative
Alcohol	Negative
Benzodiazepines	Negative
Methadone	Negative
Propoxyphene	Negative

Checked By


Medical Technologist
Radical Hospitals Ltd.


Dr. Sumaiya Khatun
MBBS, MD (Microbiology)
Associate Professor
Dept. of Microbiology
East West Medical College and Hospital

Bill No	DIA23010137	Received Date	08/01/2023
Patient's Name	S M EBRAHIM		
Patient's Age	28Y 5M 14D	Patient's Sex	Male
Ref. by	Dr. Mir Md. Raihan MBBS,(DU),CCD(BIRDEM),PGT(Eye),DFM CDC NO:C/O/8383		
Sample	STOOL		

STOOL ANALYSIS

Physical Examination:

Color	: Brown
Consistency	: Soft
Worm	: Nil
Mucus	: Nil
Blood	: Nil

Chemical Examination:

Reaction	: Acid
Occult Blood Test (OBT)	: Not done
Reducing Substance (RS)	: Not done

Microscopic Examination:

Ova	: Not found	Mucus flakes	: Nil
Cyst	: Not found	Cyst of Giardia	: Not found
Protozoa (Trophozoite)	: Not found	Macrophage	: Not found
Larva	: Not found	Fat Globules	: (+)
Epithelial Cell	: Nil	Vegetable Cell	: Nil
Pus Cell	: Nil	Starch	: Nil
RBC	: Nil	Muscle fibre	: Nil

Checked By

[Signature]

Medical Technologist
Radical Hospitals Ltd.

[Signature]
Dr. Sumaiya Khatun
MBBS, MD (Microbiology)
Associate Professor
Dept. of Microbiology

East West Medical College and Hospital

DEPARTMENT OF RADIOLOGY & IMAGING

ID. No. : 23010137 Receive: 08/01/2023 Print: 08/01/2023
Patient's Name : S M EBRAHIM
Age : 28 Yrs Sex : M
Refd. by : Dr. Mir Md. Raihan MBBS,(DU),CCD(BIRDEM),PGT(Eye),DFM

X-RAY OF CHEST (DIGITAL)

Diaphragm : Both hemidiaphragm are normal in position.
C-P angles are clear.

Heart : Normal in T.D.

Lung : Lung fields are clear.

Bony thorax : Reveals no abnormality.

Comments : Normal chest skiagram.



Prof. Dr. Md. Mojibor Rahman
MBBS. DMRD (Radiology & Imaging)
Head of the Department (Radiology & Imaging)
Sylhet Women's Medical College Hospital

DEPARTMENT OF RADIOLOGY & IMAGING

ID. No. : 23010137 Receive: Print: 08/01/2023
Patient's Name : S M EBRAHIM
Age : 28 YRS Sex : M
Refd. by : Dr. Mir Md. Raihan MBBS,(DU),CCD(BIRDEM),PGT(Eye),DFM

ELECTROCARDIOGRAM (E.C.G) REPORT

Rate : 70 b/min
Rhythm : Regular
P-Wave : Normal
P-R Interval : Normal
QRS Complex : Normal
ST. Segment : Is electric
T. Wave : Normal

Impression : Findings are within normal limit.



Dr. Debashish Paul
MBBS, MD (Cardiology)
Associate Professor
Department of Cardiology
Sylhet Women's Medical College Hospital

This report has been electronically signed

Page 1 of 1

Patient ID	23010137	Test Date	08/01/2023		
Patient Name	S M EBRAHIM	Age	28 YRS	Sex	Male
Ref. By	Dr. Mir Md. Raihan MBBS (DU),DFM				

BMI REPORT

$$\begin{aligned}
 \text{Body Mass Index} &= \frac{\text{Weight in kg}}{(\text{Height in Meter})^2} \\
 &= \frac{75 \text{ kg}}{(1.67)^2} \\
 &= 26.8
 \end{aligned}$$

BMI Categories

- ❖ Under Weight in = <18.5
- ❖ Normal Weight= 18.5 - 24.9
- ❖ Over Weight=25 - 29.9
- ❖ Obeshyz = BMI of 30 or greater



Dr. Mir Md. Raihan

MBBS (DU,) CCD (Birdem), PGT (ophth)
Reg- A55144 BGD-016(MMC)
DG Shipping Bangladesh Approved
Malaysian Medical Council Approved
General Physician
Radical Hospitals Limited

ID: 22010137
s m ebrahim
Male 28 years

08-01-2023 01:52:32 PM

HR	70	bpm
P	138	ms
PR	180	ms
QRS	78	ms
QT/QTc	356/385	ms
P/QRS/T	13/43/7	ms
RV5/SV1	1.33/2.04/38	mV

Diagnosis Information

Sinus rhythm
Normal ECG

Report Confirmed by:



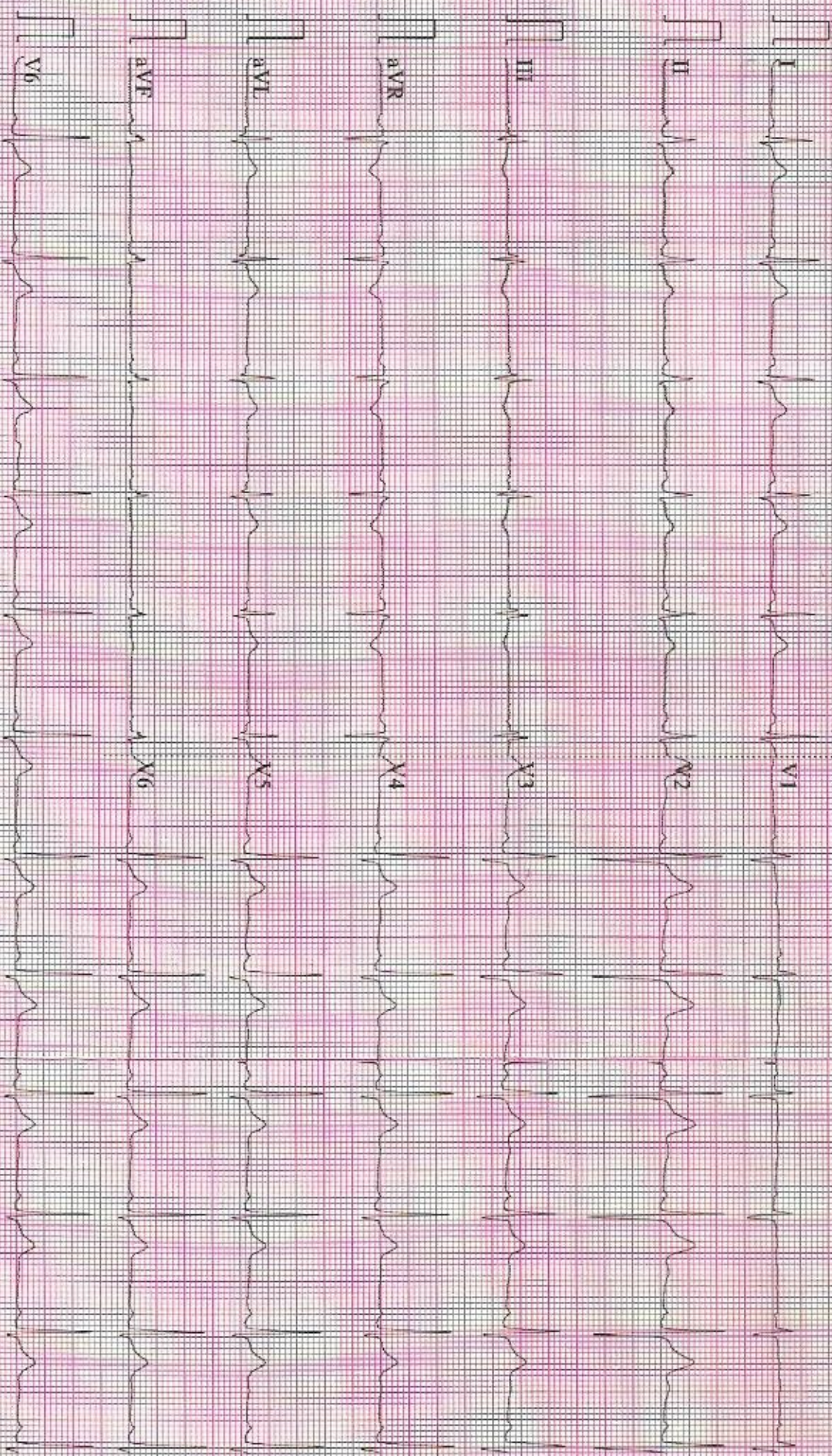

Patient's Name	: S M EBRAHIM	ID NO	: 23010137
Age	: 28 Yrs	Date	: 08/01/2023
Sex	: Male		
Referred by	: Dr. Mir Md. Raihan MBBS,(DU), DFM		
Nature of Specimen	:		

PULMONARY FUNCTION TEST (SPIROMETRY)

FVC = 6
FEV = 5
FEV/FVC = 80%

Comments: Normal Lung Function

Checked By



Dr. Mir Md. Raihan

MBBS (DU) CCD(Birdem),PGT (ophth),
Reg- A55144 BGD-016(MMC)
DG Shipping Bangladesh Approved
Malaysian Medical Council Approved
General Physician
Radical Hospitals Limited

TREADMILLSTRESS TEST

Patient ID	23010137	Test Date	08-01-2023	
Patient Name	S M EBRAHIM	Age	28 Yrs	Sex Male
Attending Dr.	Dr. ROSEYAT PERVEEN			

Total Exercise Time : 09:12 Min **Max.HR attained** : 162 bpm.
% of max.pred. hR : 98 % **Max. Pred HR** : 168 bpm.
Maximum BP : 150/90 mmHg. **Max. work load attained** : 13.12METS.
Indication : Screening for IHD.
Risk Factors :
Reason for Termination : Attainment of THR.
Test Profile : BRUCE
Symptoms :
Summary Result ⇒ **NEGATIVE**
Comments :

- S M EBRAHIM performed stress test in Bruce protocol for the evaluation of IHD (angina pectoris).
- Exercise capacity was good.
- Inotropic and chronotropic responses were normal.
- Stress test was terminated because of Attainment of THR
- ECG at rest showed no abnormality.
- ECG during exercise & Recovery showed no significant ST-T changes.

Conclusion : Stress test is **NEGATIVE** for ECG evidence of promotable myocardial ischemia.


Dr. ROSEYAT PERVEEN
 MBBS, MD (Cardiology), NICVD, Dhaka
 Consultant, IBN SINA D-Lab, Uttara, Dhaka

Date: 08/01/2023

EYE EXAMINATION REPORT

NAME:	S M EBRAHIM		
AGE:	28 YRS	RANK: 3 RD ENG	CDC NO: C/O/8383

VISUAL ACUITY:

RIGHT

LEFT

UNAIDED

6/6

6/6

AIDED

COLOUR VISION: NORMAL / ~~BLIND~~

OPINION : ~~UNFIT~~ / FIT FOR EMPLOYMENT ON BOARD



Dr. Mir Md. Raihan
MBBS, PGT (Ophthalmology)
Assistant Registrar (EX)
East west Medical College & Hospital

AUDIOLOGICAL REPORT

Patient Name : S M EBRAHIM

08/01/2023

Age : 28 Yrs

Address : RHL, UTTARA

Referred By : Dr. Mir Md. Raihan , MBBS,(DU), DFM



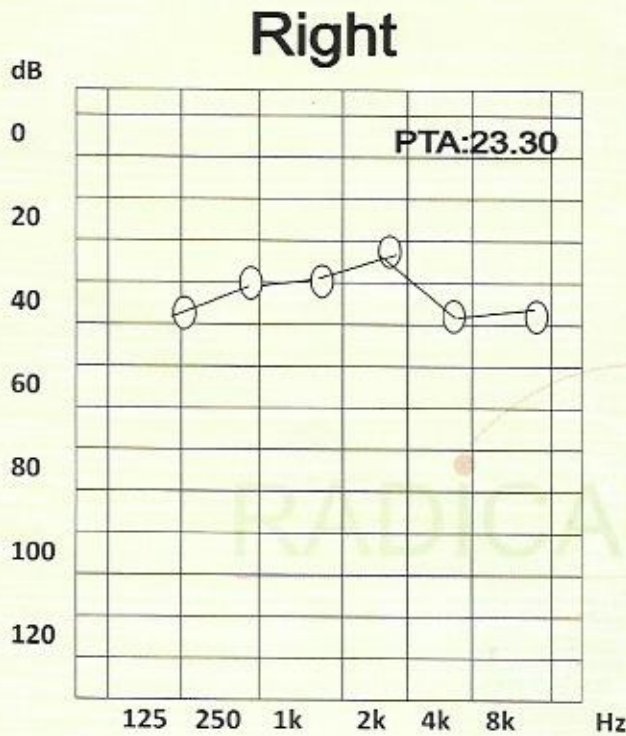

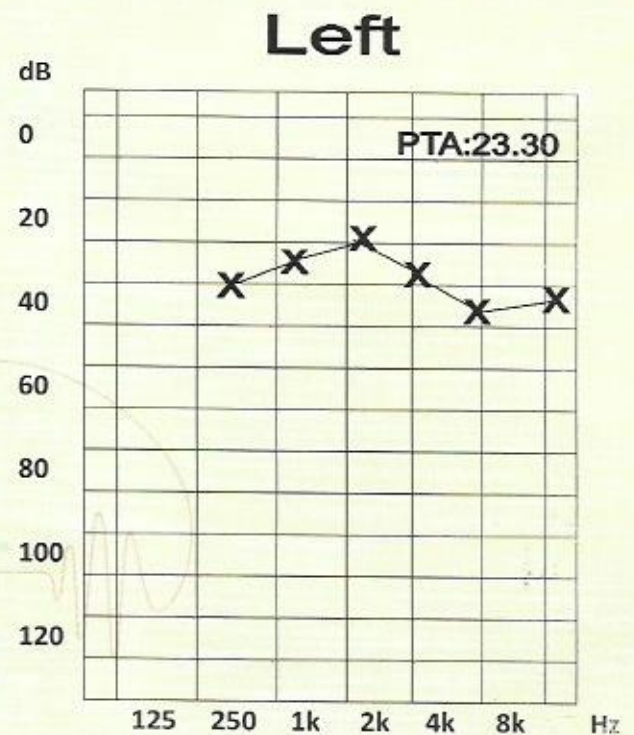

0-25= Normal Hearing.
26-40= Mild Hearing Loss.
41-55= Moderate Hearing Loss.
56-70= Moderately Severe Hearing Loss.
71-90= Severe Hearing Loss.
91-120= Profound Hearing Loss.

	Right Ear	Left Ear
Air Unmasking OX		
Bone Unmasking		
Air Masking OX		
Bone Masking ΔΔ		

Remark's:-

Right Ear: Normal Hearing.

Left Ear: Normal Hearing.



Patient's Name	:	S M EBRAHIM		
Age	:	28 Yrs	Date	: 08/01/2023
Sex	:	Male	CDC NO:C/O/8383	
Referred by	:	Dr. Mir Md. Raihan - MBBS, (DU), DFM		

Psychometric Test

Test Name	Remarks
1.APTITUDE TEST	
Numerical Reasoning test	Poor /Good /very good /excellent
Verbal Reasoning test	Poor /Good /very good /excellent
Inductive reasoning test	Poor /Good /very good /excellent
Diagrammatic Reasoning test	Poor /Good /very good /excellent
Logical Reasoning test.	Poor /Good /very good /excellent
Error checking test	Poor /Good /very good /excellent
2.Skill Test	Poor /Good /very good /excellent
3.Personality Test	INFJ / ENFJ / ISFJ / ENTP/ ESFJ /ESFP
4.Watson Glaser test(Critical Thinking Test)	
Arguments	Poor /Good /very good /excellent
Assumptions	Poor /Good /very good /excellent
Deductions	Poor /Good /very good /excellent
Interpreting Information's	Poor /Good /very good /excellent
Inferences	Poor /Good /very good /excellent
5.Situational Judgment Test.	Poor /Good /very good /excellent

Poor: <6 Good: 6-7 very good: 7-8 excellent: 8-10

COMMENTS: HE IS MENTALLY FIT FOR SHIP JOB

Dr. Mir Md. Raihan

MBBS (DU), DFM, CCD (Birdem), PGT (ophth)
Reg- A55144 BGD-016(MMC)
DG Shipping Bangladesh Approved
Malaysian Medical Council Approved
General Physician
Radical Hospitals Limited

Patient's Name	:	S M EBRAHIM	ID NO	:	23010137
Age	:	28 Yrs	Date	:	08/01/2023
Sex	:	Male			
Referred by	:	Dr. Mir Md. Raihan - MBBS (DU), DFM			
Nature of Specimen	:				

Dental Examination Reports

On Examination

1. Dental Caries : Absent
2. Calculus : Absent
3. Missing : Absent
4. Gum Condition : Normal
5. Filling : No
6. Root Canal Treatment : No
7. Any Bridge/Denture/Crown : No
8. Oral Hygiene : Normal

Comments : Normal


Dr. Mir Md. Raihan

MBBS (DU), CCD (Birdem), PGT (ophth)
 Reg- A55144 BGD-016(MMC)
 DG Shipping Bangladesh Approved
 Malaysian Medical Council Approved
 General Physician
 Radical Hospitals Limited

Patient ID	23010137	Voucher No	
Test Name	USG OF WHOLE ABDOMEN	Delivery Date	08/01/2023
Patient Name	S M EBRAHIM		
Age	28 YRS	Sex	Male
Refd. By	Dr. Mir Md. Raihan MBBS,(DU),CCD(BIRDEM),PGT(Eye),DFM		

THANK YOU FOR THE COURTESY OF THIS REFERRAL

LIVER :- Normal in size 13.8 cm, regular in shape and normal position. The echogenicity of the parenchyma is normal. Intrahepatic biliary channel are not dilated. No focal lesion is seen.

GALL BLADDER : Normal size regular in shape. Lumen is normal. Wall thickens is normal.
No echogenic structure is seen within lumen. CBD is not dilated.

PANCREASE :- Normal size regular in shape. Echogenecity is homogenous. PD not dilated.

SPLEEN :- Is normal in size (9.9 X 3.5)cm and uniform in echo-texture.

BOTH KIDNEYS :- Are normal in siz RK-10.4 cm,LK-11.1 cm regular in shape. The cortical echogenicity are normal with clear cortico-medullar differentiation. The cortical thicknesses are normal. The renal sinus shows normal echogenicity and thickness.
P-C systems are not dilated.

URINARY BLADDER : Is well filled. Wall thickness is normal. No intravesicle lesion is seen

PROSTATE: Normal in size,regular in shape. Echogenicity is homogenous.
No area of calcification is seen.

IMPRESSION: Normal Study.

Sonologist

AS Ahmed
8/1/23

Dr. Asma Ahmed
MBBS,CMU,DMU
PGT(Gynae & obs)
Advanced Training in TVS

**INTERNATIONAL CERTIFICATE OF VACCINATION OR REVACCINATION
AGAINST CHOLERA
CERTIFICAT INTERNATIONUAUX DE VACCINATION OU DE REVACCINATION
CON IRE LE CHOLERA**

S. M EBRAHIM

This is to certify that
JE Soussigne' (e) certifie que _____ date of birth 25/07/1994 Sex MALE
no' (e) le _____ sexe _____

Whose signature follows
dont la signature suit _____

has on the Date indicated been vaccinated or revaccinated against cholera
a e'te' vaccine (e) ar revaccine' (e) contre le fièvre jaune a ia datc indiquee.

Date	Signature and professional Statut of Vaccinator Signature et qualite profess- sionelle vaccineur	Approved Stamp Cechet d'authentification
17 JAN 2022		

2	DR. MIR MD. RAIHAN MBBS (DU), DFM, CCD (Biderm), PGT (Ophth) BMDC A-55144, MMC-BGD-016 DG Shipping Bangladesh Approved General Physician Radical Hospitals Limited.	ORAL CHOLERA "DUKORAL" Valid Upto 2 yrs
3		
4		

The validity of this certificate shall extend for a period of two years, beginning six days after the first injection of vaccine or in the event of revaccination within such period of two years, on the date of that revaccination.

Notwithstanding the above provision in the case of a pilgrim, this certificate shall indicate that two injections have been given at an interval of seven days and its validity shall commence from the date of the second injection.

The approved stamp mentioned above must be in a form prescribed by the health administration of the territory in which the vaccination is performed.

Any amendment of this certificate or erasure or failure to complete any part of it. May render it invalid.

La validite de ce certificate couvre une periode de six mois commençant six Jours apres la premiere injection du vaccin ou, dans le cas d'une revaccination, au cours de la periode de six mois apres la date de cette revaccination.

Nonobstant les dispositions ci-dessus dans le cas d'un pelerin le present certificate doit faire mention de deux injections partielles a sept jours d'intervalle et sa validite commence le jour de la seconde injection.

De cachet d'authentification doit etre conforme au modele present per l'administration sanitaire du territoire ou la vaccination est effectuee.

Toute correction ou rature sur le certificate ou l'omission d'une quelconque des mentions qui il comporte ne peut affecter sa validite.

**INTERNATIONAL CERTIFICATE OF VACCINATION OR REVACCINATION
AGAINST YELLOW FEVER
CERTIFICAT INTERNATIONAUX DE VACCINATION OU DE REVACCINATION
CONTRE LA FIEVRE JAUNE**

S. M EBRAHIM

This is to certify that
JE Soussigne' (e) certifie que _____ date of birth
no' (e) le 25/07/1994 Sex MALE

Whose signature follows
don't la signature suit _____

has on the Date indicated been vaccinated or revaccinated against cholera
a e'te' vaccine (e) ar revaccine' (e) contre le fievre jaune a ia date indiquee.

Date	Signature and professional Stahtus of Vaccinator Signature et titre du vaccinateur	Manufacturer and batch no of vaccine Fabricant du vaccin et numm' ro du lot	Official sump of vaccinating centre Cachet officiel du centre de vaccination
17 JAN 2022			

2	DR. MIR. MD. RAIHAN MBBS (DU), DFM, CCD (Birdem), PGT (Ophth) BMDC A-55144, MMC-BGD-016 DG Shipp.ng Bangladesh Approved General Physician Radical Hospitals Limited.		
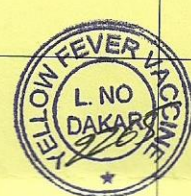

3			
4			

This certificate is valid only if the vaccine used has been approved by the world health organization and vaccinating centre has been designated by health administration for the territory in which that centre is situated.

The validity of his certificate shall extend for a period of ten years, beginning in days after the date of vaccination or in the event of a revaccination within such period of ten years, from the date of the revaccination.

This certificate must be signed by a medical practitioner in his own hand; his official stamp is not an accepted substitute for the signature.

Any amendment of this certificate, or erasure, or failure to complete any part of it, may render it invalid.

Ce certificat n'est valable que si le vaccin employé a été approuvé par l'Organisation Mondiale de la Santé et si le centre a été désigné par l'administration sanitaire du territoire dans lequel ce centre est situé.

La validité de ce certificat couvre une période de dix ans commençant dix jours après la date de la vaccination ou, dans le cas d'une revaccination, ou, à compter de, à dix ans, le jour de cette revaccination.

Ce certificat doit être signé par un médecin de sa propre main, son cachet officiel ne pouvant être considéré comme le lieu de signature.

Toute correction ou rature sur le certificat ou l'omission d'une quelconque des mentions qu'il comporte peut affecter sa validité.