



HAQUE & SONS LTD.

Rummana Haque Tower, 1267/A, Goshaildanga, Agrabad C/A, Chattogram, Bangladesh.
Tel : +880-2-333316214-6, Fax : +880-2-333310530



Accredited By : BMDC
Accreditation No : A55144

PATIENT CONTROL NUMBER:
HS1307FF



MEDICAL EXAMINATION CERTIFICATE

SURNAME KARIM	FIRST NAME AND MOHAMMAD	MIDDLE NAME AMANUL
PLACE AND DATE OF BIRTH DHAKA 19-Sep-1964	PASSPORT NUMBER A06076675	SEAMAN'S BOOK NUMBER CO1307
NATIONALITY: BANGLADESHI SEX: ☒ Male ☐ Female	VESSEL TYPE: BULK CARRIER TRADING AREA: WORLD WIDE	
PERMANENT HOME ADDRESS: 180 MONIPUR, HOLDING-789, MIRPUR, MIRPUR-1216, DHAKA, BANGLADESH		CONTACT NUMBER: 0088 01727-030938
		RANK: CHIEF ENGINEER

Have you ever had any of the following conditions?

Condition	YES	NO	Condition	YES	NO
1 Eye/vision problem	☐	☒	18 Sleep problems	☐	☒
2 High blood pressure	☐	☒	19 Do you smoke?	☐	☒
3 Heart/vascular disease	☐	☒	20 Operation/surgery	☐	☒
4 Heart surgery	☐	☒	21 Epilepsy/seizures	☐	☒
5 Varicose veins	☐	☒	22 Dizziness/fainting	☐	☒
6 Asthma/bronchitis	☐	☒	23 Loss of consciousness	☐	☒
7 Blood disorder	☐	☒	24 Psychiatric problems	☐	☒
8 Diabetes	☐	☒	25 Depression	☐	☒
9 Thyroid problem	☐	☒	26 Attempted suicide	☐	☒
10 Digestive disorder	☐	☒	27 Loss of memory	☐	☒
11 Kidney problem	☐	☒	28 Balance problem	☐	☒
12 Skin problem	☐	☒	29 Severe headaches	☐	☒
13 Allergies	☐	☒	30 Ear/nose/throat problems	☐	☒
14 Infectious/contagious diseases	☐	☒	31 Restricted mobility	☐	☒
15 Hernia	☐	☒	32 Back problems	☐	☒
16 Genital disorders	☐	☒	33 Amputation	☐	☒
17 Pregnancy	☐	☒	34 Fractures/dislocations	☐	☒

If any of the above questions were answered "yes", please give details.

Additional questions

	YES	NO
35 Have you ever been signed off as sick or repatriated from a ship?	☐	☒
36 Have you ever been hospitalised?	☐	☒
37 Have you ever been declared unfit for sea duty?	☐	☒
38 Has your medical certificate ever been restricted or revoked?	☐	☒
39 Are you aware that you have any medical problems, diseases or illnesses?	☒	☐
40 Do you feel healthy and fit to perform the duties of your designated position/occupation?	☒	☐
41 Are you allergic to any medications?	☐	☒

Comments:

FIT FOR DUTY ON BOARD SHIP

42 Are you taking any non-prescription or prescription medications?	☐	☒
---	--------------------------	-------------------------------------

If yes, please list the medications taken and the purpose(s) and dosage(s)

I hereby authorize the release of all my previous medical records from any health professionals, health institutions and public authorities to Dr. Mir Md. Raihan (approved medical practitioner) I also certify that my history contained above is true and any false statement will disqualify me from my employment, benefits and claims.

MD. Amanul Karim
Signature of Seafarer

MEDICAL EXAMINATION

Weight 73 kg	Height (cm) 165	BM 26.8	Blood Pressure: Systolic 80 mm	Diastolic 80 mm	PULSE: 78 /min																								
<table border="1"> <tr> <th colspan="2">Ear</th> <th colspan="4">Audiometry</th> <th colspan="2">Hearing by Whisper Test</th> </tr> <tr> <td>Right</td> <td>☐ Adequate ☐ Inadequate</td> <td>500</td> <td>1000</td> <td>2000</td> <td>3000</td> <td>☐ Adequate ☐ Inadequate</td> <td>☐ Adequate ☐ Inadequate</td> </tr> <tr> <td>Left</td> <td>☐ Adequate ☐ Inadequate</td> <td></td> <td></td> <td></td> <td></td> <td>☒ Adequate ☐ Inadequate</td> <td>☐ Adequate ☐ Inadequate</td> </tr> </table>						Ear		Audiometry				Hearing by Whisper Test		Right	☐ Adequate ☐ Inadequate	500	1000	2000	3000	☐ Adequate ☐ Inadequate	☐ Adequate ☐ Inadequate	Left	☐ Adequate ☐ Inadequate					☒ Adequate ☐ Inadequate	☐ Adequate ☐ Inadequate
Ear		Audiometry				Hearing by Whisper Test																							
Right	☐ Adequate ☐ Inadequate	500	1000	2000	3000	☐ Adequate ☐ Inadequate	☐ Adequate ☐ Inadequate																						
Left	☐ Adequate ☐ Inadequate					☒ Adequate ☐ Inadequate	☐ Adequate ☐ Inadequate																						
Hearing meets the standards as laid down in STCW Code Section A-1/9 ? YES ☒ NO ☐																													

	Visual acuity				Visual fields	
	Unaided		Aided		Normal	Defective
	Right eye	Left eye	Right eye	Left eye		
Distant			6/6	6/6	☒	☐
Near					☒	☐

Visual acuity meets the standard laid down in STCW Code Section A-1/9 ☒ YES / NO ☐ Doubtful ☐ Defective

Colour vision as per STCW CODE Section A-1/9: ☒ Normal ☐ Doubtful ☐ Defective

Date of last colour vision test: Date (day/month/year) 16 JAN 2023

	Normal	Abnormal		Normal	Abnormal
Head	☒	☐	Varicose veins	☒	☐
Sinuses, nose, throat	☒	☐	Vascular (inc. pedal pulses)	☒	☐
Mouth/teeth	☒	☐	Abdomen and viscera	☒	☐
Ears (general)	☒	☐	Hernia	☒	☐
Tympanic membrane	☒	☐	Anus (not rectal exam)	☒	☐
Eyes	☒	☐	G-U system	☒	☐
Ophthalmoscopy	☒	☐	Upper and lower extremities	☒	☐
Pupils	☒	☐	Spine (C/S, T/S and L/S)	☒	☐
Eye movement	☒	☐	Neurologic (full brief)	☒	☐
Lungs and chest	☒	☐	Psychiatric	☒	☐
Breast examination	☒	☐	General appearance	☒	☐
Heart	☒	☐	Skin	☒	☐

RESULTS OF ANCILLARY EXAMINATIONS

Chest X-Ray	<u>NAD</u>	BIO CHEMICAL (LIVER FUNCTION TEST)	Marijuana	☐ Positive ☐ Negative
ECG	<u>NAD</u>	BILIRUBIN	Alcohol Test	☐ Positive ☐ Negative
BLOOD R/E	<u>NAD</u>	SGPT	URINE R/E	<u>NAD</u>
DC(differential count)	<u>NAD</u>	SGOT	OTHERS	
HAEMOGLOBIN (HGB)	<u>13.3</u>	DRUG AND ALCOHOL TEST		HBsAg
ESR (WESTERGREN)	<u>10</u>	Morphine	☐ Positive ☐ Negative	HIV / AIDS Test
WBC	<u>2000</u>	Amphetamine	☐ Positive ☐ Negative	VDRL
BLOOD GLUCOSE LEVEL		Phencyclidine	☐ Positive ☐ Negative	Blood Type
RANDOM	<u>5.0</u>	Barbiturates	☐ Positive ☐ Negative	Psychological Exam
HBA1C	<u>5.6%</u>	Cocaine	☐ Positive ☐ Negative	Others(KUB Ultraso

Hereby I declare that I am in knowledge of the contents of the Physical examinations:

<u>MD. Amanul Karim</u>	MOHAMMAD AMANUL KARIM	<u>16 JAN 2023</u>
Signature of Seafarer	Name of Seafarer	Date

Assessment of fitness for service at sea:

On the basis of the examinee's personal declaration, my clinical examination and the diagnostic test results recorded above, I declare the examinee medically:

☒ Fit for lookout duties	☐ Not fit for lookout duties		
Deck service	Engine service	Catering service	Other services
☒	☒	☐	☐
Unfit	☐	☐	☐
☒ Without restrictions	☐ With restrictions		

Is the Seafarer free from any medical conditions likely to be aggravated by service at sea or to render the seafarer unfit for such service or to endanger the health of other persons on board?

Yes ☒	No ☐
---	-----------------------------

Describe restrictions (e.g., specific position, type of ship, trade area):

Action taken by medical examiner (e.g., referral):

Fitness Date: <u>16 JAN 2023</u>	Valid Until: <u>15 JAN 2024</u>
----------------------------------	---------------------------------

Name and Signature of Authorized Physician

In Accordance with Medical Examination (Seafarers) Regulations, 1996 and STCW 1978/1996 as Amended, MLC 2006

MEDICAL CERTIFICATE FOR PERSONNEL SERVICE ON BOARD

SURNAME: KARIM	GIVEN NAME (S): MOHAMMAD AMANUL	
DATE OF BIRTH: DAY 19 MONTH 9 YEAR 1964	PLACE OF BIRTH CITY DHAKA COUNTRY BANGLADESH	SEX MALE ☒ FEMALE ☐
POSITION ON BOARD: MASTER DECK OFFICER ENGINEERING OFFICER RADIO OPERATOR RATING	MAILING ADDRESS OF APPLICANT: 180 MONIPUR, HOLDING-789, MIRPUR, MIRPUR-1216, DHAKA, BANGLADESH	

DECLARATION OF THE AUTHORIZED PHYSICIAN

VISION		COLOR TEST TYPE	HEARING
	WITHOUT GLASSES	WITH GLASSES	
RIGHT EYE	—	6/6	RIGHT EAR mm
LEFT EYE	—	6/6	LEFT EAR mm

Confirmation that identification documents were checked at the point of examination: ☒ YES ☐ NO

Hearing meets the standards in STCW Code, Section A-1/9? ☒ YES ☐ NO ☐ NOT APPLICABLE

Unaided hearing satisfactory? ☒ YES ☐ NO

Visual acuity meets standards in STCW Code, Section A-1/9? ☒ YES ☐ NO

Colour vision meets standards in STCW Code, Section A-1/9? ☒ YES ☐ NO

(the visual test it is required every six years)

Date of the last colour vision test: (Day/Month/Year) **16 JAN 2023**

Are glasses or contact lenses necessary to meet the required vision standards? ☒ YES ☐ NO

Able for watchkeeping? ☒ YES ☐ NO

Is applicant taking any non-prescription or prescription medications? ☒ YES ☐ NO

Is the seafarer free from any medical condition likely to be aggravated by service at sea or to render the seafarers unfit for such service or to endanger the health of other persons on board? ☒ YES ☐ NO

Hereby I declare that I am in knowledge of the contents of the Physical Examination.

MOHAMMAD AMANUL KARIM

ms. Amanul Karim
Signature of Applicant

Name of Applicant

16 JAN 2023
Date

CIRCLE APPROPRIATE CHOICE: (HE / SHE) IS FOUND TO BE (FIT / NOT FIT) FOR DUTY AS A (MASTER / DECK OFFICER / ENGINEERING OFFICER / RADIO OPERATOR / RATING) (WITHOUT ANY / WITH THE FOLLOWING) RESTRICTIONS:

FIT FOR DUTY ON BOARD SHIP

NAME AND DEGREE OF PHYSICIAN: **DR. MIR MD. RAIHAN; M.B.B.S(D.U.), REG. NO. A-55144**

ADDRESS: **REDICAL HOSPITALS LIMITED, UTTARA, DHAKA-1230.**

NAME OF PHYSICIAN'S CERTIFYING AUTHORITY: **BANGLADESH MEDICAL AND DENTAL COUNCIL (B.M.D.C.)**

DATE OF ISSUE PHYSICIAN'S CERTIFICATE: **06-MAY-2014**

SIGNATURE OF PHYSICIAN: 	 STAMP OF PHYSICIAN: 	 DATE: 16 JAN 2023
---	--	--------------------------

EXPIRY DATE OF CERTIFICATE: **15 JAN 2024**

This certificate is issued in compliance with the requirements of the STCW Convention, 1978, as amended and the Maritime Labour Convention, 2006.

DR. MIR. MD. RAIHAN
MBBS (D.U.) DPM CCB (D.U.) PGD (Ophthalm)
BMDC A-55144, MMC-BGD-016
DG Shipping Bangladesh Approved
General Physician
Redical Hospitals Limited.

Id No : 0333 **Date** : 16-Jan-2023 **D.Date** : 16-Jan-2023
Patient's Name : MOHAMMAD AMANUL KARIM **Age** : 58Y 3M 28D **Gender** : Male
Specimen : Blood
Doctor Name : Dr. Mir Md. Raihan MBBS,(DU),CCD(BIRDEM),PGT(Eye),DFM CDC NO: C/O/1307

Haematology Report

(Relevant estimations were carried out by Mythic-One Auto Haematology Analyzer & checked manually)

Parameter Name	Results	Reference Range
Hemoglobin (Hb)	12.3 gm/dl	M:13-18 gm/dl. F:11.5-16.5 gm/dl. Child:10-13 gm/dl.
ESR(Westergreen)	10 mm/1st hr	Infant: (One year):8-10 gm/dl. Male:0-10, F:0-20 mm/1st hr.
Total WBC Count(TC)	7,900 /cumm	Adult: 4000 - 11000/cumm. Children: 5,000-15,000/cumm Infant(One Year): 6,000-18,000/cumm
Differential WBC Count (DC)		
Neutrophils	67 %	Child: 25-66 %, Adult: 40-75 %
Lymphocytes	29 %	Child: 52-62 %, Adult: 20-50 %
Monocytes	02 %	Child: 03-07 %, Adult: 02-10 %
Eosinophils	02 %	Child: 01-03 %, Adult: 01-06 %
Basophils	00 %	Adult: 00-01 %
Total Cir. Eosinophils	158 /cumm	50-450/cumm
Total RBC Count	4.52 m/ul	M: 4.5-6.5, F:3.8-5.8 m/ul
HCT/PCV	35.0 %	M: 40-54%, F:37-47%
MCV	77.4 fL	76 - 94 fL
MCH	27.2 pg	27 - 32 pg
MCHC	35.1 g/dL	29 - 34 g/dL
RDW	13.5 %	11 - 16 %
PDW	16.0 fL	35 - 56 fL
Total Platelete Count (PC)	2,18,000 /cumm	150,000-450,000/cumm
MPV	10.2 fL	7.0 - 11.0 fL
PCT	0.222 %	0.1 - 0.2 %
Bleeding Time(BT)	%	10 - 18 %
Cloting Time(CT)	%	0.1- 0.2 %



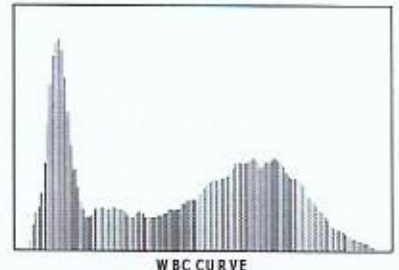

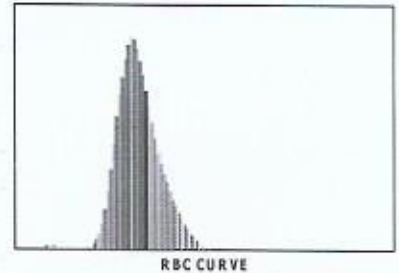

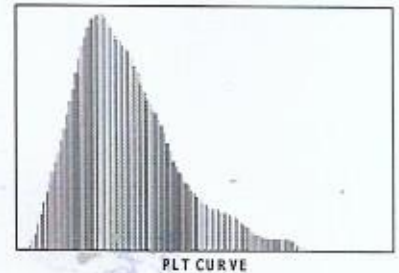

Checked By
Medical Technologist

Dr. Sumaiya Khatun
MBBS,MD(Gold Medalist) (BSMMU)
Associate Professor
Dept. Of Microbiology
East West Medical College & Hospital.

Bill No	DIA23010333	Received Date	16/01/2023
Patient's Name	MOHAMMAD AMANUL KARIM		
Patient's Age	58Y 3M 28D	Patient's Sex	Male
Ref. by	Dr. Mir Md. Raihan MBBS,(DU),CCD(BIRDEM),PGT(Eye),DFM CDC NO:C/O/1307		
Sample	blood		

BIOCHEMISTRY REPORT

<u>Test Name</u>	<u>Result</u>	<u>ReferenceRange</u>
Serum Bilirubin (Total)	0.7 mg/dl	0.2 - 1.1 mg/dl
Serum AST (SGOT)	29 U/L	Up to 37 U/L
Blood Sugar Random (RBS)	5.0 mmol/L	<7.8 mmol/L
HbA1C	5.6 %	4.2 - 6.7 %

REMARKS (IF ANY)

IN VIEW OF THE LIVER FUNCTION TEST RESULT, HIS BLOOD IS FREE FROM TOXIC EFFECT OF CHEMICALS.

Checked By

Medical Technologist
Radical Hospitals Ltd.

Dr. Sumaiya Khatun
MBBS, MD (Microbiology)
Associate Professor
Dept. of Microbiology
East West Medical College and Hospital

Bill No	DIA23010333	Received Date	16/01/2023
Patient's Name	MOHAMMAD AMANUL KARIM		
Patient's Age	58Y 3M 28D	Patient's Sex	Male
Ref. by	Dr. Mir Md. Raihan MBBS,(DU),CCD(BIRDEM),PGT(Eye),DFM CDC NO:C/O/1307		
Sample	blood		

SEROLOGICAL REPORT

Test Name	Result
HIV 1 & 2 (Method : (ICT)	Negative
HBsAg (Method : (ICT)	Negative
VDRL Test	Non-reactive

BLOOD GROUPING Result	
ABO Blood Group	"A" (+ve)
Rh(D)Factor	Positive

Checked By

Medical Technologists
Radical Hospitals Ltd.

Dr. Sumaiya Khatun
MBBS, MD (Microbiology)
Associate Professor
Dept. of Microbiology
East West Medical College and Hospital

Bill No	DIA23010333	Received Date	16/01/2023
Patient's Name	MOHAMMAD AMANUL KARIM		
Patient's Age	58Y 3M 28D	Patient's Sex	Male
Ref. by	Dr. Mir Md. Raihan MBBS,(DU),CCD(BIRDEM),PGT(Eye),DFM CDC NO:C/O/1307		
Sample	URINE		

URINE ROUTINE EXAMINATION

PHYSICAL EXAMINATIONMICROSCOPIC EXAMINATION

Quantity	Sufficient	CELLS / HPF	
Color	Straw	R B C	Nil
Appearance	Clear	Pus Cells	1-2/HPF
Sediment	Nil	Epithelial	0-2/HPF

CHEMICAL EXAMINATIONCASTS / LPF

Reaction	Acidic	R B C	Nil
Albumin	NIL	W B C	Nil
Sugar	NIL	Epithelial	Nil
Ex.Phosphate	Nil	Granular	Nil
		Hyaline	Nil

ON REQUESTCRYSTALS & OTHERS

Bile Salt	Not Done	Urates	Nil
Bile Pigment	Not Done	Uric Acid	Nil
Ketones	Not Done	Calcium oxalate	Nil
Urobilinogen	Not Done	Amor. Phos	Nil
B.J. Protein	Not Done	Hippurate crystal	NIL

Checked By

Medical Technologist
Radical Hospitals Ltd.

Dr. Sumaiya Khatun
MBBS, MD (Microbiology)
Associate Professor

Dept. of Microbiology
East West Medical College and Hospital

REF: MV. MINERAL EDO

DATE: 16/01/2023

M/S. HAQUE & SONS LTD.
 RUMMANA HAQUE TOWER
 1267/A, GOSHAIL DANGA
 AGRABAD C/A, CHITTAGONG.

EYE EXAMINATION REPORT

NAME: MOHAMMAD AMANUL KARIM

RANK: CH.ENG

CDC NO: C/O/1307

VISUAL ACUITY:

RIGHT

LEFT

UNAIDED

AIDED

6/6 6/6

COLOUR VISION: ☒ NORMAL / ☐ BLIND

OPINION

: UNFIT / ☒ FIT FOR EMPLOYMENT ON BOARD


Dr. Mir Md. Raihan
 MBBS, PGT (Ophthalmology)
 Assistant Registrar (EX)
 East west Medical College & Hospital

ID: 3
Amrullah Karim
Male 58 Years

16-01-2023 02:12:00 PM

HR 66 bpm
P 110 ms
PR 136 ms
QRS 86 ms
QT/QTc 402/422 ms
P-QRS/T 60/14/14 °
RV5/SV1 1.46/0.601 mV

Diagnosis Information:
Sinus rhythm
Normal ECG

Report Confirmed by:



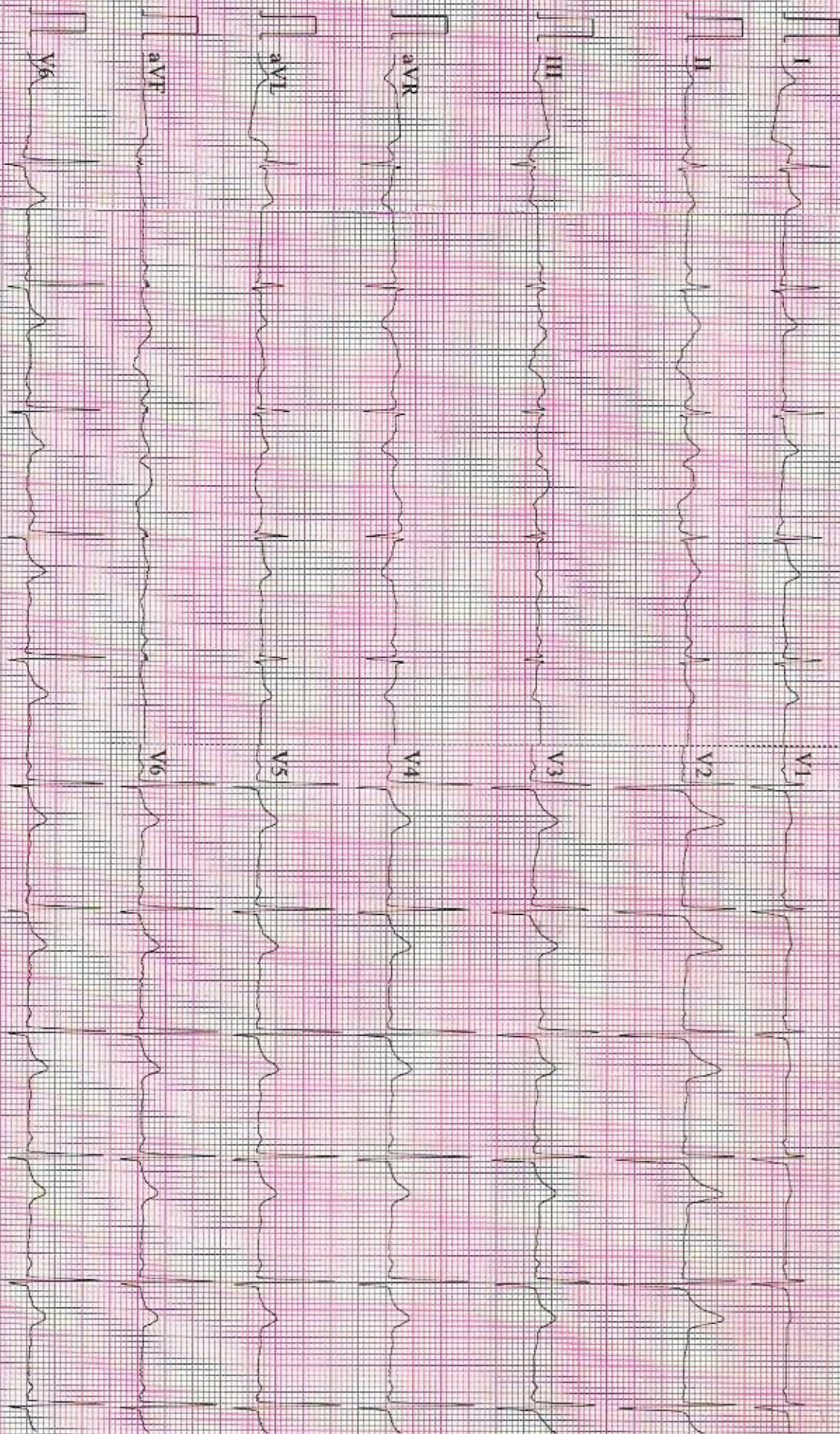

DEPARTMENT OF RADIOLOGY & IMAGING

ID. No.	: 23010333	Receive: 16/01/2023	Print: 16/01/2023
Patient's Name	: MOHAMMAD AMANUL KARIM		
Age	: 58 Yrs	Sex	: M
Refd. by	: Dr. Mir Md. Raihan MBBS,(DU),CCD(BIRDEM),PGT(Eye),DFM		

X-RAY OF CHEST (DIGITAL)

Diaphragm : Both hemidiaphragm are normal in position.
C-P angles are clear.

Heart : Normal in T.D.

Lung : Lung fields are clear.

Bony thorax : Reveals no abnormality.

Comments : Normal chest skiagram.



Prof. Dr. Md. Mojibor Rahman
 MBBS, DMRD (Radiology & Imaging)
 Head of the Department (Radiology & Imaging)
 Sylhet Women's Medical College Hospital

