

## HAQUE & SONS LTD.



Rummana Haque Tower, 1267/A, Goshaildanga, Agrabad C/A, Chattogram, Bangladesh.
Tel: +880 31 716214-6, Fex: +880 31 710530

Accredited By BMDC Accreditation No. A 55144

PATIENT CONTROL NUMBER: HS4315FF

#### MEDICAL EXAMINATION CERTIFICATE

	E	FIRST N	AME			MIDDLE NAME		
100	MULLA		MD. SI		UL		ISLAM	
	ND DATE OF BIRTH IANBARIA 5-May-1980	PASSPO	RT NUMBER A016	₹ 596478		SEAMAN'S BOOK NUMBER CO4315		
TIONA	LITY: BANGLADESHI SEX:	☑ Male	☐ Female	VE	ESSEL TYPE : OIL	JCHEM, TANKER TRA		DRLD WI
	ENT HOME ADDRESS:			6:-	CONT	ACT NUMBER :	01711-2260220	
_SHAP	KHAITY, P.OSHAKHAITY, P.SSA	ARAIL,, DIS	T-BRAHMAN	NBARI.	Λ .		APPLIES DESCRIPTION	Same Son
IGLAD	ESH.				RANK		CHIEF EN	SINEER
Have v	ou ever had any of the following con	ditions?		_				
- 1		2007 YSB 7007						
	Condition	YES	NO	120	Condition		YES	NO
1	Eye/vision problem		1	18	Sleep problems			9
2	High blood pressure		2	19	Do you smoke?			5
3	Heart/vascular disease		4	20	Operation/surge			5
4	Heart surgery		0	21	Epilepsy/seizure			4
5	Varicose veins		1	22	Dizziness/faintin			9
6	Asthma/bronchitis		88	23	Loss of consciou	usness		8
7	Blood disorder		1	24	Psychiatric prob	lems		
8	Diabetes		1	25	Depression		• 🗆	4
9	Thyroid problem	П	A	26	Attempted suicid	le		9
10	Digestive disorder		D	27	Loss of memory		Π.	1
11	Kidney problem		✓	28	Balance problem			
12	Skin problem		8	29	Severe headach			
13	Allergies		8	30	Ear/nose/throat	7717Vi	<u> </u>	1
14	Infectious/contagious diseases	D	1	31	Restricted mobil			
15	Hemia		1	32	Back problems	ity		9
16	Genital disorders	0	1	33	Amputation		0	. 6
17			- NO.	34				
	Pregnancy f the above questions were answere		MAK		Fractures/dislocation	ations	D	5
35 36	Have you ever been signed off as Have you ever been hospitalised?		triated from a	ship?			YES	NO
36 37 38 39 40	Have you ever been hospitalised? Have you ever been declared unfit Has your medical certificate ever be Are you aware that you have any of Do you feel healthy and fit to p	for sea duty been restrict medical prob erform the	/? ed or revoke lems, diseas	d? ses or i	llnesses?	cupation?	00000	0698990
36 37 38 39 40 41	Have you ever been hospitalised? Have you ever been declared unfit Has your medical certificate ever been you aware that you have any r Do you feel healthy and fit to p Are you allergic to any medications.	for sea duty been restrict medical prob erform the	/? ed or revoke lems, diseas	d? ses or i	llnesses?	cupation?	0	69999
36 37 38 39 40 41	Have you ever been hospitalised? Have you ever been declared unfit Has your medical certificate ever been you aware that you have any r Do you feel healthy and fit to p Are you allergic to any medications ents:	t for sea duty been restrict medical prob erform the cos?	/? ed or revoke lems, diseas	d? ses or i	Ilnesses? gnated position/occ	cupation?	00000	0698990
36 37 38 39 40 41	Have you ever been hospitalised? Have you ever been declared unfit Has your medical certificate ever been you aware that you have any r Do you feel healthy and fit to p Are you allergic to any medications ents:	t for sea duty seen restrict medical prob erform the cos?	y? ed or revoker lems, diseas duties of you	d? ses or i ir desig	Ilnesses? gnated position/occ	cupation?	00000	0698990
36 37 38 39 40 41 Comme	Have you ever been hospitalised? Have you ever been declared unfit Has your medical certificate ever t Are you aware that you have any r Do you feel healthy and fit to p Are you allergic to any medications ents:	t for sea duty seen restrict medical prob erform the cos?	ed or revoker lems, diseas duties of you	d? ses or il r desig	Ilnesses? gnated position/occ	cupation?	00000	POPUNO .
36 37 38 39 40 41 Comme	Have you ever been hospitalised? Have you ever been declared unfit Has your medical certificate ever t Are you aware that you have any r Do you feel healthy and fit to p Are you allergic to any medications ents:  FI  Are you taking any non-prescription	t for sea duty seen restrict medical prob erform the cos?	ed or revoker lems, diseas duties of you	d? ses or il r desig	Ilnesses? gnated position/occ	cupation?	00000	POPUNO .
36 37 38 39 40 41 Comme	Have you ever been hospitalised? Have you ever been declared unfit Has your medical certificate ever t Are you aware that you have any r Do you feel healthy and fit to p Are you allergic to any medications ents:  FI  Are you taking any non-prescription	t for sea duty seen restrict medical prob erform the cos?	ed or revoker lems, diseas duties of you	d? ses or il r desig	Ilnesses? gnated position/occ	cupation?	00000	Popular
36 37 38 39 40 41 Comme	Have you ever been hospitalised? Have you ever been declared unfit Has your medical certificate ever to Are you aware that you have any ro Do you feel healthy and fit to po Are you allergic to any medications ents:  FI  Are you taking any non-prescription lease list the medications taken and	t for sea duty seen restrict medical prob erform the c s? T FOR DO n or prescrip the purpose	ed or revoker lems, diseas duties of you TY ON B otion medicate(s) and dosi	d? ses or it ir design OAR tions? age(s)	Ilnesses? gnated position/occ		0000030	4 6069899
36 37 38 39 40 41 Comme	Have you ever been hospitalised? Have you ever been declared unfit Has your medical certificate ever to Are you aware that you have any ro Do you feel healthy and fit to po Are you allergic to any medications ents:  FI  Are you taking any non-prescription please list the medications taken and y authorize the release of all my previous	t for sea duty peen restrict medical prob erform the cos? T FOR DO n or prescrip the purpose	ed or revoker lems, diseas duties of you of the properties of your of the properties of your	d? ses or il r desig OAR tions? age(s)	Ilnesses? gnated position/occ  D SHIP  health professions	als, health institution	as and public author	S S S S S S S S S S S S S S S S S S S
36 37 38 39 40 41 Comme	Have you ever been hospitalised? Have you ever been declared unfit Has your medical certificate ever to Are you aware that you have any ro Do you feel healthy and fit to po Are you allergic to any medications ents:  FI  Are you taking any non-prescription please list the medications taken and y authorize the release of all my previous medical policy.	t for sea duty peen restrict medical prob erform the cos? T FOR DO n or prescrip I the purpose vious medical practioner) I	ed or revoker lems, diseas duties of you the or you of the or you of you	d? ses or il r desig OAR tions? age(s)	Ilnesses? gnated position/occ  D SHIP  health professions	als, health institution	as and public author	S S S S S S S S S S S S S S S S S S S
36 37 38 39 40 41 Comme	Have you ever been hospitalised? Have you ever been declared unfit Has your medical certificate ever to Are you aware that you have any ro Do you feel healthy and fit to po Are you allergic to any medications ents:  FI  Are you taking any non-prescription please list the medications taken and y authorize the release of all my previous	t for sea duty peen restrict medical prob erform the cos? T FOR DO n or prescrip I the purpose vious medical practioner) I	ed or revoker lems, diseas duties of you the or you of the or you of you	d? ses or il r desig OAR tions? age(s)	Ilnesses? gnated position/occ  D SHIP  health professions	als, health institution	as and public author	S S S S S S S S S S S S S S S S S S S
36 37 38 39 40 41 Comme	Have you ever been hospitalised? Have you ever been declared unfit Has your medical certificate ever to Are you aware that you have any ro Do you feel healthy and fit to po Are you allergic to any medications ents:  FI  Are you taking any non-prescription please list the medications taken and y authorize the release of all my previous medical policy.	t for sea duty peen restrict medical prob erform the cos? T FOR DO n or prescrip I the purpose vious medical practioner) I	ed or revoker lems, diseas duties of you the or you of the or you of you	d? ses or il r desig OAR tions? age(s)	Ilnesses? gnated position/occ  D SHIP  health professions	als, health institution	as and public author	S S S S S S S S S S S S S S S S S S S
36 37 38 39 40 41 Comme	Have you ever been hospitalised? Have you ever been declared unfit Has your medical certificate ever to Are you aware that you have any ro Do you feel healthy and fit to po Are you allergic to any medications ents:  FI  Are you taking any non-prescription please list the medications taken and y authorize the release of all my previous medical policy.	t for sea duty peen restrict medical prob erform the cos? T FOR DO n or prescrip I the purpose vious medical practioner) I	ed or revoker lems, diseas duties of you the or you of the or you of you	d? ses or il r desig OAR tions? age(s)	Ilnesses? gnated position/occ  D SHIP  health professions	als, health institution	as and public author	S S S S S S S S S S S S S S S S S S S
36 37 38 39 40 41 Comme 42 f yes, p	Have you ever been hospitalised? Have you ever been declared unfit Has your medical certificate ever to Are you aware that you have any ro Do you feel healthy and fit to po Are you allergic to any medications ents:  FI  Are you taking any non-prescription please list the medications taken and y authorize the release of all my previous medical policy.	t for sea duty peen restrict medical prob erform the cos? T FOR DO n or prescrip I the purpose vious medical practioner) I	ed or revoker lems, diseas duties of you the or you of the or you of you	d? ses or il r desig OAR tions? age(s)	Ilnesses? gnated position/occ  D SHIP  health professions	als, health institution	as and public author	S S S S S S S S S S S S S S S S S S S
36 37 38 39 40 41 Comme 42 If yes, p	Have you ever been hospitalised? Have you ever been declared unfit Has your medical certificate ever to the you aware that you have any of the you allergic to any medications ents:  File Are you taking any non-prescription please list the medications taken and you authorize the release of all my prevalure medical properties.	t for sea duty peen restrict medical prob erform the cos? T FOR DO n or prescrip I the purpose vious medical practioner) I	ed or revoker lems, diseas duties of you the or you of the or you of you	d? ses or il r desig OAR tions? age(s)	Ilnesses? gnated position/occ  D SHIP  health professions	als, health institution	as and public author	S S S S S S S S S S S S S S S S S S S
36 37 38 39 40 41 Comme 42 If yes, p	Have you ever been hospitalised? Have you ever been declared unfit Has your medical certificate ever to the you aware that you have any of the you allergic to any medications ents:  File  Are you taking any non-prescription please list the medications taken and you authorize the release of all my prevalure medical properties.  Signature of Spafarer	t for sea duty peen restrict medical prob erform the cos? T FOR DO n or prescrip I the purpose vious medical practioner) I	ed or revoked lems, disease duties of you of the botton medicate e(s) and dosi	d? DAR ions? age(s) m any nat my	Ilnesses? gnated position/occ  D SHIP  health professional history contained a	als, health institution above is true and ar	as and public authory false statement	S S S S S S S S S S S S S S S S S S S
36 37 38 39 40 41 Comme 42 If yes, p	Have you ever been hospitalised? Have you ever been declared unfit Has your medical certificate ever to any medical certificate ever to any medications and the you allergic to any medications and the you allergic to any medications and the you taking any non-prescription please list the medications taken and you authorize the release of all my prevalent medical properties.  Signature of Seafarer  EXAMINATION	for sea duty peen restrict medical prob erform the of s? T FOR DO n or prescrip I the purpose vious medical practioner) I is a and claims	ed or revoker lems, diseas duties of you the or you of the or you of you	d? DAR ions? age(s) m any nat my	Ilnesses? gnated position/occ  D SHIP  health professional history contained a	als, health institution	as and public authory false statement	S S S S S S S S S S S S S S S S S S S
36 37 38 39 40 41 Comme 42 If yes, p	Have you ever been hospitalised? Have you ever been declared unfit Has your medical certificate ever to any medical certificate ever to any medications and the you allergic to any medications and the you allergic to any medications and the you taking any non-prescription please list the medications taken and you authorize the release of all my prevalent medical properties.  Signature of Seafarer  EXAMINATION	for sea duty peen restrict medical prob erform the of s? T FOR DO n or prescrip I the purpose vious medical practioner) I is a and claims	ed or revoked lems, disease duties of you of the botton medicate e(s) and dosi	d? ses or il or desig one	Ilnesses? pnated position/occ  D SHIP  health professional history contained and an arrangement of the state	als, health institution above is true and an Diastolic 80 hw	as and public authory false statement	S S S S S S S S S S S S S S S S S S S
36 37 38 39 40 41 Comme 42 If yes, p	Have you ever been hospitalised? Have you ever been declared unfit Has your medical certificate ever to the you aware that you have any of the you allergic to any medications ents:  Final Are you taking any non-prescription please list the medications taken and you authorize the release of all my prevalent medical properties.  Signature of Seafarer EXAMINATION  Height (cm)	for sea duty peen restrict medical prob erform the of s? T FOR DO n or prescrip I the purpose vious medical practioner) I is a and claims	ed or revoker lems, diseas duties of you better medicate (s) and dosingly records from also certify the second pressure of the second pre	d? less or il lir desig  OAR lions? age(s)  m any hat my	Ilnesses? Inated position/occ  D SHIP  health professional history contained and an arrangement of the state	als, health institution above is true and ar	as and public authory false statement	S S S S S S S S S S S S S S S S S S S
36 37 38 39 40 41 Comme 42 f yes, p hereby o Dr. M fisqualit	Have you ever been hospitalised? Have you ever been declared unfit Has your medical certificate ever to the you aware that you have any of the you allergic to any medications ents:  FI  Are you taking any non-prescription please list the medications taken and you authorize the release of all my prevalent medications.  Signature of Seafarer  EXAMINATION  Hearing by Audiometry	for sea duty peen restrict medical prob erform the cos?  T FOR Di n or prescrip I the purpose vious medical ractioner) I is and claims	ed or revoker lems, diseas duties of you better medicate (s) and dos:  al records froalso certify the disease Audiomet	d? less or il lir desig  OAR lions? age(s)  m any hat my	Ilnesses? Inated position/occ  D SHIP  health professional history contained and another state of the state o	Diastolic & Maring by Whisper Tedequate In Inade	as and public authory false statement	S S S S S S S S S S S S S S S S S S S
36 37 38 39 40 41 Comme 42 If yes, p	Have you ever been hospitalised? Have you ever been declared unfit Has your medical certificate ever the Are you aware that you have any report to any medications and the you allergic to any medications and the you taking any non-prescription please list the medications taken and you authorize the release of all my prevalent to the property of the property authorize the release of all my prevalent to the property of the proper	for sea duty peen restrict medical prob erform the cos?  T FOR Di n or prescrip I the purpose vious medical ractioner) I is and claims	ed or revoker lems, diseas duties of you better medicate (s) and dos:  al records froalso certify the disease Audiomet	d? less or il lir desig  OAR lions? age(s)  m any hat my	Ilnesses? Inated position/occ  D SHIP  health professional history contained and another state of the state o	Diastolic 80 Maring by Whisper Tedequate	as and public authory false statement	S S S S S S S S S S S S S S S S S S S

		Unaided	sual acuity	Δi	ded		1				Visual fiel	as
	Right ey	0.101000	e Rjoht		Left e	eye.	1			Norm	al	Defective
Distant		= ====	61	6	61	6	IF.	Right e	ve	V	/	500000000000000000000000000000000000000
Near			-		-			eft eye		/		
Visual acuity	meets the	standard laid do	wn in STCW			-1/9		25 /1				
Colour vision	as per ST	CW CODE Sec	tion A-I/9:	J	Normal			Doubtfu	ıl	□ De	fective	
Date of last o	colour vision	n test: Date (day	//month/year	16	JAN/2	023_						
resser.			Normal	Abnor		900 040 000	-0.130.172.000				Norn	
Head							se veins				4	-
Sinuses, nos	e, throat		<u> </u>				ar (inc. ¡				1	_
Mouth/teeth	20						en and	viscera	3		9	0
ars (genera					Q	lemia					P	
ympanic me	embrane		9				not recta	al exan	n)			
yes						3-U sy					19	
)pthalmosco	ру		1				and low					
upils			9				C/S, T/S		JS)		4	
ye moveme							ogic (full	l brief)			Ľ	
ungs and ch						sychia					ď	
Breast exami	ination		NA		G	Genera	al appea	arance				
leart			1		S	Skin					ū	O
SULTS OF A		EXAMINATION		MICAL	(LIVER F	LINICT	ION TE	en l	Madiliana		I m In	
CG		1111		MICAL	LIVER	UNCI	ION TE		Marijuana			☐ Negative
CG	DI OOD D	11110	BILIRUBIN	_	-	2	<u>×</u>		Alcohol Tes		☐ Positive	☐ Negative
OUEE E	BLOOD R	The same of the sa	SGPT		-	56	5		URINE R/E			YIJO
C(differentia		11/8	SGOT			20	,			(	OTHERS	
IAEMOGLO		14.1	150	RUG AI	ND ALCO				HBsAg			□ Nonreac
SD WWEST	ERGREN)	04	Morphine		☐ Posit	IVE-PI	Megativ	ve I	HIV / AIDS	Test	☐ Reactiv	Nonreac
VBC		7.700	Amphetami		☐ Posit	ivs 🗇	Megativ	ve	VDRL		□ Reactiv	Nonreac
VBC BLOO	D GLUCOS		Phencyclidi	ne	□ Posit	ive (	Megativ Negativ	ve ve		- 4	□ Reactiv	Nonreac
VBC BLOOK RANDOM				ne	☐ Positi	ive I	Megativ Negativ Negativ	ve ve ve	VDRL		Z	Nonreac
VBC BLOOK RANDOM			Phencyclidi	ne	☐ Positi	ive I	Megativ Negativ	ve ve ve	VDRL Blood Type	cal Exam	6	Nonreac
VBC BLOOK RANDOM HBA1C by I dechare	D GLUCOS		Phencyclidi Barbiturate: Cocaine	ne s	☐ Positi ☐ Positi ☐ Positi ☐ Positi	ive D	Megativ Negativ Negativ Negativ	ve ve ve	VDRL Blood Type Psychologic	cal Exam	Ø,	
VBC BLOOK RANDOM IBA1C by I declare	D GLUCOS	S.J.	Phencyclidi Barbiturate: Cocaine	ne s of the P	Positi Positi Positi	ive ive ive ive ive	Megativ Negativ Negativ Negativ ntions:	ve ve ve ve	VDRL Blood Type Psychologic Others(KUI	cal Exam	Ø,	
BLOOM RANDOM BBA1C by I dechare	D GLUCOS	S.J.	Phencyclidi Barbiturate: Cocaine	ne s of the P	Posit Posit Posit Posit Posit Sharif	ive Dive Dive Dive Dive Dive Dive Dive D	Negative Neg	ve ve ve ve	VDRL Blood Type Psychologic Others(KUI	cal Exam	Ø,	JAN 2023
VBC BLOOK RANDOM HBA1C by I dechare	D GLUCOS	S.J.	Phencyclidi Barbiturate: Cocaine	ne s of the P	Posit Posit Posit Posit Posit Sharif	ive Dive Dive Dive Dive Dive Dive Dive D	Megativ Negativ Negativ Negativ ntions:	ve ve ve ve	VDRL Blood Type Psychologic Others(KUI	cal Exam	Ø,	
BLOOF BLOOF BLOOF BANDOM BA1C  by I declare	D GLUCOS	knowledge of t	Phencyclidi Barbiturates Cocaine he contents of	of the P	Positi Physical ex	ive	Negation Negation Negations:  SLAM Meafarer  and the di	ve ve ve ve	VDRL Blood Type Psychologii Others(KUI	cal Exam B Ultraso	16 led above, I	JAN 2023 Date
BLOOF BLOOF BANDOM BA1C  By I declare	D GLUCOS	knowledge of t	Phencyclidi Barbiturates Cocaine he contents of the contents o	of the P	Positi Physical ex	ive	Negation Negation Negations:  SLAM Meafarer  and the di	ve ve ve ve	VDRL Blood Type Psychologic Others(KUI	cal Exam B Ultrasor  lits record for lookor	1 6 led above, I ut duties	JAN 2023 Date declare the
BLOOF BLOOF BLOOF BANDOM BA1C  by I declare	D GLUCOS	knowledge of t	Phencyclidi Barbiturates Cocaine he contents of the contents o	of the P	Positi Physical ex	ive	Negation Negation Negations:  SLAM Meafarer  and the di	ve ve ve ve	VDRL Blood Type Psychologic Others(KUI	cal Exam B Ultrasor	1 6 led above, I ut duties	JAN 2023 Date declare the
BLOOF RANDOM IBA1C  by I dechare ature of Sealessment of I	D GLUCOS	knowledge of t	Phencyclidi Barbiturates Cocaine he contents of the contents o	of the P	Positi Physical ex	ive	Negation Negation Negations:  SLAM Meafarer  and the di	ve ve ve ve	VDRL Blood Type Psychologic Others(KUI	cal Exam B Ultrasor	1 6 led above, I ut duties	JAN 2023 Date declare the
BLOOM RANDOM IBA1C  by I declare by I declare stature of Sea	that I am in larer fitness for ne examine ally:	service at sease's personal de	Phencyclidi Barbiturates Cocaine he contents of the contents o	of the P	Positi Po	xamina FUL IS tion an	Megatin Negati	ve ve ve ve iagnos	VDRL Blood Type Psychologic Others(KUI	cal Exam B Ultrasor	1 6 led above, I ut duties	JAN 2023 Date  declare the
BLOOM BA1C  SANDOM BA1C  By I declare  Sature of Sea  Sesment of the basis of the b	that I am in	knowledge of t	Phencyclidi Barbiturates Cocaine he contents of the contents o	ne s of the P ME clinica	Positi Po	ive vive vive vive vive vive vive vive	Megatin Negati	ve ve ve ve ve iagnos	VDRL Blood Type Psychologic Others(KUI	cal Exam B Ultrasor	16 led above, I ut duties	JAN 2023 Date  declare the
BLOOM BA1C  ANDOM BA1C  by I declare  atture of Sea  essment of the basis of the ba	that I am in larer fitness for ne examine ally:	service at sease's personal de	Phencyclidi Barbiturates Cocaine he contents of the contents o	ne s of the P ME clinica	Positi Po	ive vive vive vive vive vive vive vive	Megatin Negati	ve ve ve ve ve iagnos	VDRL Blood Type Psychologic Others(KUI	cal Exam B Ultrasor	16 led above, I ut duties	JAN 2023 Date  declare the
BLOOM BA1C  ANDOM BA1C  Oy I declare  Sature of Sea  Seassent of the basis of the b	bat I am in in in it is	service at sease's personal de  t restrictions  y medical condition persons on boompecific position,	Phencyclidi Barbiturates Cocaine he contents of the contents o	of the P	Positi Po	ive vive vive vive vive vive vive vive	Megatin Negati	ve ve ve ve ve iagnos	VDRL Blood Type Psychologic Others(KUI	cal Exam B Ultrasor	16 led above, I ut duties	JAN 2023 Date  declare the
BLOOM RANDOM IBA1C  by I declare ature of Sea essment of the basis of	bat I am in  fitness for ne examine ally:  Withou ee from any alth of other ons (e.g., s	knowledge of t  service at sease's personal de  Trestrictions  y medical condity persons on book pecific position, miner (e.g., refe	Phencyclidi Barbiturates Cocaine he contents of the contents o	of the P	Positi Po	camina ca	Megatin Negati	ve ve ve ve ve iagnos	VDRL Blood Type Psychologic Others(KUI  tic test resu  Not fit f  Catering	cal Exam B Ultrasor	16 led above, I ut duties	JAN 2023 Date  declare the
BLOOM BA1C  ANDOM BA1C  by I declare  atture of Sea  essment of the basis of the ba	bat I am in  fitness for ne examine ally:  Withou ee from any alth of other ons (e.g., s	service at sease's personal de  t restrictions  y medical condition persons on boompecific position,	Phencyclidi Barbiturates Cocaine he contents of the contents o	of the P	Positi Po	ive vive vive vive vive vive vive vive	Megatin Negati	ve ve ve ve ve iagnos	VDRL Blood Type Psychologic Others(KUI  tic test resu  Not fit f  Catering	cal Exam B Ultrasor	16 led above, I ut duties	JAN 2023 Date  declare the

In Accordance with Medical Examination Recordance with Medical Examination Recordance with Medical Examination Recordance With Topic Bangladesh Approved

General Physician

Revision Date: 24th July 2022

Radical Hospitals Limited.

. 6	MEDICAL CERTIF	ICATE FO	OR PE	RSONNEL SERVICE ON	BOARD		
SURNAME: MULLA			GIVEN NAME (S): MD. SHARIFUL ISLAM				
DATE OF BIDTUR			PLACE	OF BIRTH	SEX		
DATE OF BIRTH: DAY 05 MONTH N	MAY YEAR 1980			AHMANBARIA COUNTRY BANGLAD			
POSITION ON BOARD:	1575		MAILING	ADDRESS OF APPLICANT:			
MASTER  DECK OFFICER  ENGINEERING OFFICER  RADIO OPERATOR  RATING				HAKHAITY, P.OSHAKHAITY, RAHMANBARIA., , BANGLAD			
DECLARATION OF THE	AUTHORIZED PHYSICIA	AN					
	VISION			COLOR TEST TYPE	HEARING		
	WITHOUT GLASSES	WITH GLA	ASSES	₿ воок			
RIGHT EYE		64	5	LANTERN YELLOW MY RED MY	RIGHT EAR MY		
LEFT EYE		60	2	GREEN MY BLUE	LEFT EAR AND		
Confirmation that identifie	cation documents were ch	ecked at the p	point of e	xamination: YES NO			
Hearing meets the standa	ards in STCW Code, Secti	ion A-1/9? YE	ES 🗗	NO NOT APLICA	BLE		
Unaided hearing satisfac	tory? YES NO						
Visual acuity meets stand	dards in STCW Code, Sec	tion A-1/9? Y	ES 🗹	NO 🗆			
(the visual test it is requir Date of the last colour vis Are glasses or contact le	sion test: (Day/Month/Year nses necessary to meet th	) —16	JAN	2023			
Able for watchkeeping? \	res I NO [	00 2000 1000					
Is applicant taking any no	on-prescription or prescript	tion medicatio	ons? YES	□ NO ET			
	any medical condition likel her persons on board? YE		o 🗌	service at sea or to render the seaf	arers unfit for such service or to		
Hereby I declare that I an	n in knowledge of the cont	ents of the Pt	hysical E	xamination.			
	<del>                                     </del>	N	MD. SHA	RIFUL ISLAM MULLA	16 JAN 2023		
Signature of	Applicant		Name of	Applicant	Date		
CIRCLE APPROPIATE ENGINEERING OFFICE	R / RADIO OPERATOR / I	RATING) (WI	THOUT /	FIT / NOT FIT) FOR DUTY AS NY/WITH THE FOLLOWING) RE	A (MASTER / DECK OFFCIER STRICTIONS:		
		FIT FOR I	DUTY (	ON BOARD SHIP			
NAME AND DEGREE OF	PHYSICIAN: DR. MIF	R MD. RAIH	IAN; M.	3.B.S(D.U.), REG. NO. A-5514	4		
ADDRESS: REDICAL H	IOSPITALS LIMITED, UT	TARA, DHAP	KA-1230.		, ,,,,,,,,,,,,,,,,,,,,,,,,,,,,,,,,,,,,,		
NAME OF PHYSICIAN'S	CERTIFICATING AUTHO	RITY: BANG	LADESH	MEDICAL AND DENTAL COUNC	CIL (B,M,D,C,)		
DATE OF ISSUE PHYSIC	CIAN'S CERTIFICATE	72-05-2011		Hospir	/		
SIGNATURE OF PHYSIC	/ //			OF PHYSICIAR AS Per-MLC-2006	DATE.		
EXPIRY DATE OF CERT	TFICATE:	1	5 JAN	2025			
	This cer of the STCW Convent	rtificate is issu tion, 1978, as a	ed in com mended a	oliance with the requirements of and the Maritime Labour Convention	006.		
1.	DR. MIR. MD. R IBBS (DU), DFM, CCD (Birdem) BMDC A-55144, MMC- OG Shipp.ng Bangladesh General Physick Radical Hospitals Li	Approved		2025 Diliance with the requirements and the Maritime Labourt converted by			





Id No : 0334 Date : 16-Jan-2023 D.Date : 16-Jan-2023

Patient's Name: MD SHARIFUL ISLAM MULLA Age: 42Y 4M 29D Gender: Female

Specimen : Blood

Doctor Name : Dr. Mir Md. Raihan MBBS,(DU),CCD(BIRDEM),PGT(Eye),DFM CDC NO :C/O/4315

#### **Haematology Report**

(Relevant estimations were carried out by Mythic-One Auto Haematology Analyzer & checked manually)

Hemoglobin (Hb)	Parameter Name	Results	Reference Range	
Total WBC Count(TC)         7,700 /cumm         Adult: 4000 - 11000/cumm. Children: 5,000-15,000/cumm Infant(One Year): 6,000-18,000/cumm Infant(One Year): 6,000-18,000/cumm           Differential WBC Count (DC)         66 %         Child: 25-66 %, Adult: 40-75 %           Neutrophils         66 %         Child: 25-62 %, Adult: 20-50 %           Lymphocytes         30 %         Child: 03-07 %, Adult: 02-10 %           Eosinophils         03 %         Child: 01-03 %, Adult: 01-06 %           Basophils         00 %         Adult: 00-01 %           Total Cir. Eosinophils         231 /cumm         50-450/cumm           Total RBC Count         5.22 m/ul         M: 4.5-6.5, F:3.8-5.8 m/ul           HCT/PCV         40.5 %         M: 40-54%, F:37-47%           MCV         77.6 fL         76 - 94 fL           MCH         27.0 pg         27 - 32 pg           MCHC         34.8 g/dL         29 - 34 g/dL           RDW         14.3 %         11 ≠ 16 %           PDW         16.5 fL         35 - 56 fl           Total Platelete Count (PC)         4,23,000 /cumm         150,000-450,000/cumm           MPV         7.9 fL         7.0 - 11.0 fL           PCT         0.334 %         0.1 - 0.%           Bledding Time(BT)         0.10 - 18 %		7. S.	Child:10-13 gm/dl. Infant: (One year):8-10 gm/dl.	
Differential WBC Count (DC)           Neutrophils         66 %         Child: 25-66 %, Adult: 40-75 %           Lymphocytes         30 %         Child: 52-62 %, Adult: 20-50 %           Monocytes         01 %         Child: 03-07 %, Adult: 02-10 %           Eosinophils         03 %         Child: 01-03 %, Adult: 01-06 %           Basophils         00 %         Adult: 00-01 %           Total Cir. Eosinophils         231 /cumm         50-450/cumm           Total RBC Count         5.22 m/ul         M: 40-54%, F: 37-47%           MCT/PCV         40.5 %         M: 40-54%, F: 37-47%           MCV         77.6 fL         76 - 94 fL           MCH         27.0 pg         27 - 32 pg           MCHC         34.8 g/dL         29 - 34 g/dL           RDW         14.3 %         11 ± 16 %           PDW         16.5 fL         35 - 56 fl           Total Platelete Count (PC)         4,23,000 /cumm         150,000-450,000/cumm           MPV         7.9 fL         7.0 - 11.0 fL           PCT         0.334 %         0.1 - 0.%           Bledding Time(BT)         %         10 - 18 %	Total WBC Count(TC)	<b>7,700</b> /cumm	Adult: 4000 - 11000/cumm. Children: 5,000-15,000/cumm Infant(One Year):	
Lymphocytes       30 %       Child: 52-62 %, Adult: 20-50 %         Monocytes       01 %       Child: 03-07 %, Adult: 02-10 %         Eosinophils       03 %       Child: 01-03 %, Adult: 01-06 %         Basophils       00 %       Adult: 00-01 %         Total Cir. Eosinophils       231 /cumm       50-450/cumm         Total RBC Count       5.22 m/ul       M: 4.5-6.5, F:3.8-5.8 m/ul         HCT/PCV       40.5 %       M: 40-54%, F:37-47%         MCV       77.6 fL       76 - 94 fL         MCH       27.0 pg       27 - 32 pg         MCHC       34.8 g/dL       29 - 34 g/dL         RDW       14.3 %       11 ± 16 %         PDW       16.5 fL       35 - 56 fl         Total Platelete Count (PC)       4,23,000 /cumm       150,000-450,000/cumm         MPV       7.9 fL       7.0 - 11.0 fL         PCT       0.334 %       0.1 - 0.%         Bledding Time(BT)       %       10 - 18 %	Differential WBC Count (DC)		7,512 23,523,22	
Monocytes         01 %         Child: 03-07 %, Adult: 02-10 %           Eosinophils         03 %         Child: 01-03 %, Adult: 01-06 %           Basophils         00 %         Adult: 00-01 %           Total Cir. Eosinophils         231 /cumm         50-450/cumm           Total RBC Count         5.22 m/ul         M: 4.5-6.5, F:3.8-5.8 m/ul           HCT/PCV         40.5 %         M: 40-54%, F:37-47%           MCV         77.6 fL         76 - 94 fL           MCH         27.0 pg         27 - 32 pg           MCHC         34.8 g/dL         29 - 34 g/dL           RDW         14.3 %         11 + 16 %           PDW         16.5 fL         35 - 56 fl           Total Platelete Count (PC)         4,23,000 /cumm         150,000-450,000/cumm           MPV         7.9 fL         7.0 - 11.0 fL           PCT         0.334 %         0.1 - 0.%           Bledding Time(BT)         %         10 - 18 %	Neutrophils	66 %	Child: 25-66 %, Adult: 40-75 %	j
Eosinophils         03 %         Child: 01-03 %, Adult: 01-06 %           Basophils         00 %         Adult: 00-01 %           Total Cir. Eosinophils         231 /cumm         50-450/cumm           Total RBC Count         5.22 m/ul         M: 4.5-6.5, F:3.8-5.8 m/ul           HCT/PCV         40.5 %         M: 40-54%, F:37-47%           MCV         77.6 fL         76 - 94 fL           MCH         27.0 pg         27 - 32 pg           MCHC         34.8 g/dL         29 - 34 g/dL           RDW         14.3 %         11 ± 16 %           PDW         16.5 fL         35 - 56 fl           Total Platelete Count (PC)         4,23,000 /cumm         150,000-450,000/cumm           MPV         7.0 - 11.0 fL           PCT         0.334 %         0.1 - 0.%           Bledding Time(BT)         %         10 - 18 %	Lymphocytes	30 %	Child: 52-62 %, Adult: 20-50 %	1
Basophils         00 %         Adult: 00-01 %           Total Cir. Eosinophils         231 /cumm         50-450/cumm           Total RBC Count         5.22 m/ul         M: 4.5-6.5, F:3.8-5.8 m/ul           HCT/PCV         40.5 %         M: 40-54%, F:37-47%           MCV         77.6 fL         76 - 94 fL           MCH         27.0 pg         27 - 32 pg           MCHC         34.8 g/dL         29 - 34 g/dL           RDW         14.3 %         11 + 16 %           PDW         16.5 fL         35 - 56 fl           Total Platelete Count (PC)         4,23,000 /cumm         150,000-450,000/cumm           MPV         7.0 - 11.0 fL           PCT         0.334 %         0.1 - 0.%           Bledding Time(BT)         %         10 - 18 %	Monocytes	01 %	Child: 03-07 %, Adult: 02-10 %	
Total Cir. Eosinophils         231 / cumm         50-450 / cumm           Total RBC Count         5.22 m/ul         M: 4.5-6.5, F:3.8-5.8 m/ul           HCT/PCV         40.5 %         M: 40-54%, F:37-47%           MCV         77.6 fL         76 - 94 fL           MCH         27.0 pg         27 - 32 pg           MCHC         34.8 g/dL         29 - 34 g/dL           RDW         14.3 %         11 ± 16 %           PDW         16.5 fL         35 - 56 fl           Total Platelete Count (PC)         4,23,000 / cumm         150,000-450,000 / cumm           MPV         7.9 fL         7.0 - 11.0 fL           PCT         0.334 %         0.1 - 0.%           Bledding Time(BT)         %         10 - 18 %	Eosinophils	03 %	Child: 01-03 %, Adult: 01-06 %	
Total RBC Count         5.22 m/ul         M: 4.5-6.5, F:3.8-5.8 m/ul           HCT/PCV         40.5 %         M: 40-54%, F:37-47%           MCV         77.6 fL         76 - 94 fL           MCH         27.0 pg         27 - 32 pg           MCHC         34.8 g/dL         29 - 34 g/dL           RDW         14.3 %         11 ± 16 %           PDW         16.5 fL         35 - 56 fl           Total Platelete Count (PC)         4,23,000 /cumm         150,000-450,000/cumm           MPV         7.9 fL         7.0 - 11.0 fL           PCT         0.334 %         0.1 - 0.%           Bledding Time(BT)         %         10 - 18 %	Basophils	00 %	Adult: 00-01 %	
HCT/PCV       40.5 %       M: 40-54%, F:37-47%         MCV       77.6 fL       76 - 94 fL         MCH       27.0 pg       27 - 32 pg         MCHC       34.8 g/dL       29 - 34 g/dL         RDW       14.3 %       11 ± 16 %         PDW       16.5 fL       35 - 56 fl         Total Platelete Count (PC)       4,23,000 /cumm       150,000-450,000/cumm         MPV       7.9 fL       7.0 - 11.0 fL         PCT       0.334 %       0.1 - 0.%         Bledding Time(BT)       %       10 - 18 %	Total Cir. Eosinophils	231 /cumm	50-450/cumm	
MCV     77.6 fL     76 - 94 fL       MCH     27.0 pg     27 - 32 pg       MCHC     34.8 g/dL     29 - 34 g/dL       RDW     14.3 %     11 + 16 %       PDW     16.5 fL     35 - 56 fl       Total Platelete Count (PC)     4,23,000 /cumm     150,000-450,000/cumm       MPV     7.9 fL     7.0 - 11.0 fL       PCT     0.334 %     0.1 - 0.%       Bledding Time(BT)     %     10 - 18 %	Total RBC Count	5.22 m/ul	M: 4.5-6.5, F:3.8-5.8 m/ul	
MCH     27.0 pg     27 - 32 pg       MCHC     34.8 g/dL     29 - 34 g/dL       RDW     14.3 %     £1 ± 16 %       PDW     16.5 fL     35 - 56 fl       Total Platelete Count (PC)     4,23,000 /cumm     150,000-450,000/cumm       MPV     7.9 fL     7.0 - 11.0 fL       PCT     0.334 %     0.1 - 0.%       Bledding Time(BT)     %     10 - 18 %	HCT/PCV	40.5 %	M: 40-54%, F:37-47%	
MCHC  RDW  14.3 %  11 + 16 %  PDW  16.5 fL  35 - 56 fl  Total Platelete Count (PC)  MPV  7.9 fL  7.0 - 11.0 fL  PCT  0.334 %  0.1 - 0.%  Bledding Time(BT)  8 34.8 g/dL  29 - 34 g/dL  29 - 34 g/dL  29 - 34 g/dL  29 - 34 g/dL  20 - 16 %  10 - 16 %  10 - 18 %	MCV	77.6 fL	76 - 94 fL	
RDW 14.3 % 11 ± 16 %  PDW 16.5 fL 35 - 56 fl  Total Platelete Count (PC) 4,23,000 /cumm 150,000-450,000/cumm  MPV 7.9 fL 7.0 - 11.0 fL  PCT 0.334 % 0.1 - 0.%  Bledding Time(BT) % 10 - 18 %	MCH	<b>27.0</b> pg	27 - 32 pg	
PDW 16.5 fL 35 - 56 fl  Total Platelete Count (PC) 4,23,000 /cumm 150,000-450,000/cumm  MPV 7.9 fL 7.0 - 11.0 fL  PCT 0.334 % 0.1 - 0.%  Bledding Time(BT) % 10 - 18 %	MCHC	34.8 g/dL	29 - 34 g/dL	
Total Platelete Count (PC)         4,23,000 /cumm         150,000-450,000/cumm           MPV         7.9 fL         7.0 - 11.0 fL           PCT         0.334 %         0.1 - 0.%           Bledding Time(BT)         %         10 - 18 %	RDW	14.3 %	11 ± 16 %	
MPV     7.9 fL     7.0 - 11.0 fL       PCT     0.334 %     0.1 - 0.%       Bledding Time(BT)     %     10 - 18 %	PDW	16.5 fL	35 - 56 fl	
PCT <b>0.334</b> % 0.1 - 0.% Bledding Time(BT) % 10 - 18 %	Total Platelete Count (PC)	4,23,000 /cumm	150,000-450,000/cumm	
Bledding Time(BT) % 10 - 18 %	MPV	7.9 fL	7.0 - 11.0 fL	
	PCT	0.334 %	0.1 - 0.%	
Cloting Time(CT) % 0.1- 0.2 %	Bledding Time(BT)	%	10 - 18 %	
	Cloting Time(CT)	%	0.1- 0.2 %	1



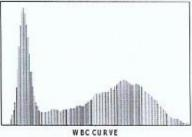

RBCCURVE

PLT CURVE

Checked By Medical Technologist

Dr. Sumaiya Khatun MBBS,MD(Gold Medalist) (BSMMU) Associate Professor Dept. Of Microbiology East West Medical College & Hospital.



Bill No	DIA23010334	Received Date	16/01/2023
Patient's Name	MD SHARIFUL ISLAM MULLA		11
Patient's Age	42Y 4M 29D	Patient's Sex	Male
Ref. by	Dr. Mir Md. Raihan MBBS,(DU),	CCD(BIRDEM),PGT(Eye),DFM	CDC NO:C/O/4315
Sample	BLOOD		

#### BIOCHEMISTRY REPORT

<u>Test Name</u>	Result	Reference Range
Fasting Blood Sugar (FBS)	5.5 mmol/l	4.2 – 6.4 mmol/l
HbA1C	5.4 %	4.2 - 6.7 %
Gamma GT	34 U/L	Adult Males: <55
Total Protein	6.4 g/dl	6.3-7.9 g/dl
Albumin	3.8 g/dl	3.7-5.5g/dl
Liver Function Test		
Serum Bilirubin (Total)	0.7 mg/dl	0.2 - 1.1 mg/dl
Serum ALT (SGPT)	32 U/L	Up to 40 U/L
Serum AST (SGOT)	29 U/L	Up to 37 U/L
Serum Alkaline Phosphatase	155 U/L	98 - 279 U/L
Lipid profile		
Serum Cholesterol	165 mg/dl	up to 200 mg/dl
Serum HDL- Cholesterol	41 mg/dl	>35 mg/dl
Serum Triglyceride	138 mg/dl	50 - 150 mg/dl
Serum LDL- Cholesterol	96 mg/dl	<130 mg/dl
Renal Funtion Test		
Serum (BUN)	21 mg/dl	7-23 mg/dl
Serum Creatinine	1.2 mg/dl	0.3 - 1.3 mg/dl
Serum Uric Acid	4.3 mg/dl	2.5-6.8 mg/dl

Oliccked By

Medical Technologis Radical Hospitals Ltd. Dr. Sumaiya Khatun MBBS, MD (Microbiology) Associate Professor Dept. of Microbiology East West Medical College and Hospital



Test Name

Bill No	DIA23010334	Received Date	16/01/2023
Patient's Name	MD SHARIFUL ISLAM MULLA		10/01/2020
Patient's Age	42Y 4M 29D	Patient's Sex	Male
Ref. by	Dr. Mir Md. Raihan MBBS,(DU),CC	D(BIRDEM),PGT(Eye),DFM	CDC NO:C/O/4315
Sample	BLOOD		

#### SEROLOGYCAL REPORT

Result

Negative
Negative
Non-reactive

OD GROUPINGResult	
ABO Blood Group	"A" (+ve)
Rh(D)Factor	Positive

Checked By

Medical Technologis Radical Hospitals Ltd. Dr. Sumaiya Khatun MBBS, MD (Microbiology) Associate Professor Dept. of Microbiology East West Medical College and Hospital



Bill No	DIA23010334	Received Date	16/01/2023
Patient's Name	MD SHARIFUL ISLAM MULLA	ricontou Dato	10/01/2025
Patient's Age	42Y 4M 29D	Patient's Sex	Male
Ref. by	Dr. Mir Md. Raihan MBBS,(DU),CCD(BIRI	DEM),PGT(Eye),DFM	CDC NO:C/O/4315
Sample	URINE		

#### URINE ROUTINE EXAMINATION

# PHYSICAL EXAMINATIONMICROSCOPIC EXAMINATION

Quantity	Sufficient	CELLS / HPF	
Colo	Straw	RBC	Nil
Appearance	Clear	Pus Cells	1-2/HPF
Sediment	Nil	Epithelial	1-3/HPF

# CHEMICAL EXAMINATIONCASTS / LPF

Reaction	Acidic	RBC	Nil
Albumin	NIL	WBC	Nil
Sugar	NIL	Epithelial	Nil
Ex.Phosphate	Nil	Granular	Nil
		Hyaline	Nil

## ON REQUESTCRYSTALS & OTHERS

Bile Salt	Not Done	Urates	Nil
Bile Pigment	Not Done	Uric Acid	Nil
Ketones	Not Done	Calcium oxalate	Nil
Urobilinogen	Not Done	Amor. Phos	Nil
B.J. Protein	Not Done	Hippurate crystal	NIL _

Checked By

Medical Technologis

Dr. Sumaiya Khatun MBBS, MD (Microbiology) Associate Professor Dept. of Microbiology



**Test Name** 

Bill No	DIA23010334	Received Date	10/04/0000	
Patient's Name	MD SHARIFUL ISLAM MULLA	Received Date	16/01/2023	
Patient's Age	42Y 4M 29D	Patient's Sex	Male	
Ref. by	Dr. Mir Md. Raihan MBBS,(DU),CCD	A STATE OF S	CDC NO:C/O/4315	
Sample	URINE	(//, (Lyc), DI W	CDC NO.C/O/4315	

Result

# DRUG ABUSE TEST

METHOD: Immunochromatographic Assay (Rapid one Step Test)

Cocaine		Negative
Morphine	7/	Negative
Marijuana	VICT AT	Negative
Barbiturates		Negative
Amphetamines		Negative
Phencyclidine	1 19	Negative
Alcohol		Negative
Benzodiazepines	1 7	Negative
Methadone		Negative
Propoxyphene		Negative

Checked By

Medical Technologis Radical Hospitals Ltd. Dr. Sumaiya Khatun MBBS, MD (Microbiology) Associate Professor Dept. of Microbiology East West Medical College and Hospital



Bill No	DIA23010334	Received Date	16/01/2023
Patient's Name	MD SHARIFUL ISLAM MULLA		
Patient's Age	42Y 4M 29D	Patient's Sex	Male
Ref. by	Dr. Mir Md. Raihan MBBS,(DU),CC	D(BIRDEM),PGT(Eye),DFM	CDC NO:C/O/4315
Sample	STOOL		10 TO

STOOL ANALYSIS

Physical Examination:

Color : Brown

Consistency : Soft

Worm : Nil

Mucus : Nil

Blood : Nil

Chemical Examination:

Reaction : Acid

Occult Blood Test (OBT) : Not done

Reducing Substance (RS) : Not done

Microscopic Examination:

Ova : Not found Mucus flakes : Nil

Cyst : Not found Cyst of Giardia : Not found Protozoa (Trophozoite) : Not found

Larva : Not found Fat Globules : (+)

Epithelial Cell : Nil Vegetable Cell

Pus Cell : Nil Starch : Nil

RBC : Nil Muscle fibre : Nil

Checked By

Medical Technologis Radical Hospitals Ltd.

Dr. Sumaiya Khatun MBBS, MD (Microbiology) Associate Professor Dept. of Microbiology East West Medical College and Hospital

: Not found

Macrophage

RADICAL HOSPITAL

radical hospitals@yahoo.com, www.radicalhospital.com

REF: MT. SILVER RAY

DATE: 16/01/2023

M/S. HAQUE & SONS LTD. RUMMANA HAQUE TOWER 1267/A, GOSHAIL DANGA AGRABAD C/A, CHITTAGONG.

## EYE EXAMINATION REPORT

NAME: MD SHARIFUL ISLAM MULLA RANK: CH.ENG CDC NO:C/O/4315

VISUAL ACUITY:

RIGHT

LEFT

616

UNAIDED

AIDED

COLOUR VISION:

NORMAL / BLIND

**OPINION** 

UNFIT / FIT FOR EMPLOYMENT ON BOARD

Dr. Mir Md. Raihan

MBBS, PGT (Ophthalmology)

Assistant Registrar (EX)

East west Medical College & Hospital



# AUDIOLOGICAL REPORT

Patient Name : MD SHARIFUL ISLAM MULLA

16/01/2023

Age

: 42 Yrs

Address

: RHL, UTTARA

Referred By : Dr. Mir Md. Raihan , MBBS,(DU), DFM





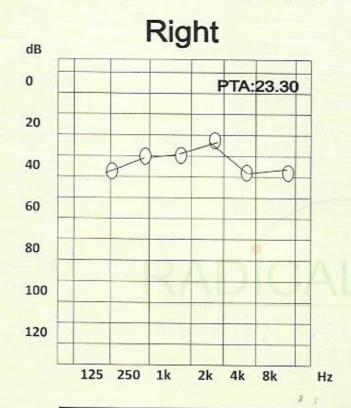

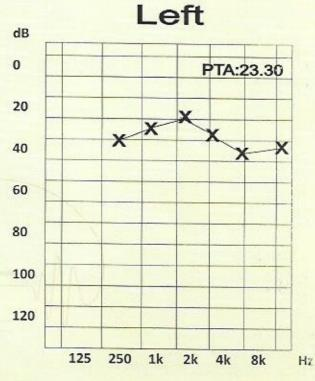

0-25= Normal Hearing.

26-40= Mild Hearing Loss.

41-55= Moderate Hearing Loss.

56-70= Moderately Severe Hearing Loss.

71-90= Severe Hearing Loss.

91-120= Profound Hearing Loss.

Right Ear Left Ear Air Unmasking OX Bone Unmasking Right Ear Left Ear Air MaskingOX

Bone Masking AA

Remark's:-

Right Ear: Normal Hearing.

Left Ear: Normal Hearing.



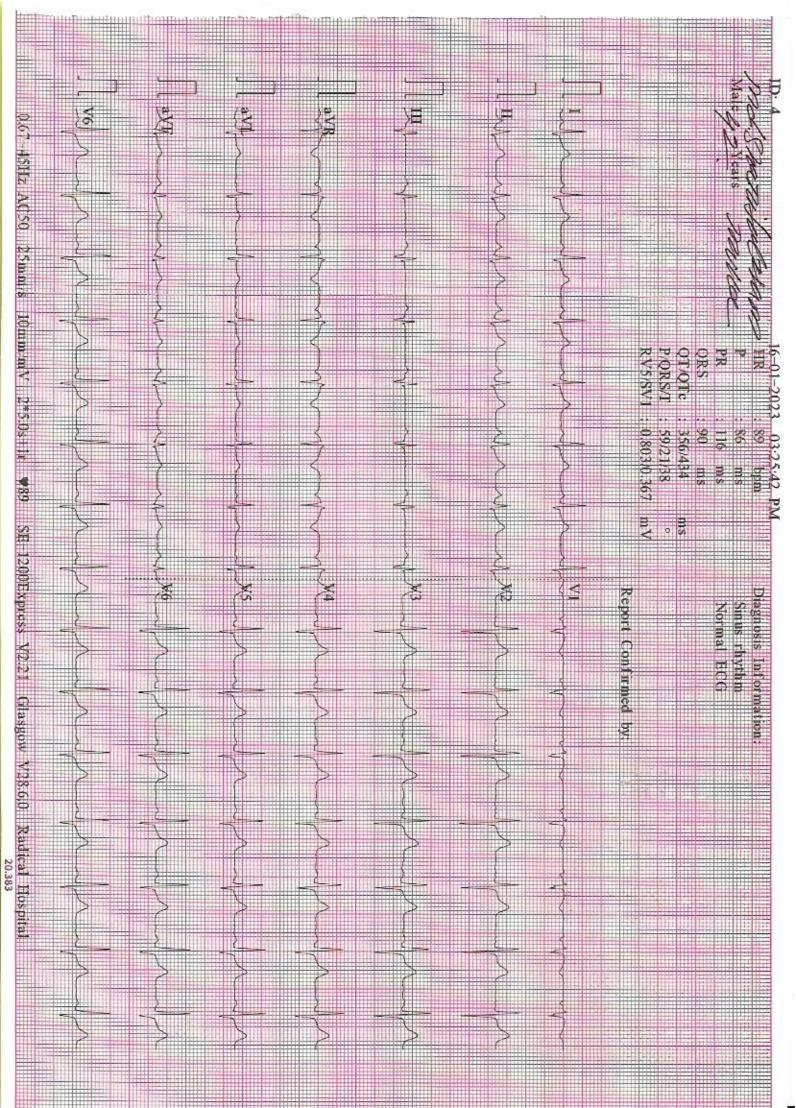

RADICAL HOSPITAL

radical\_hospitals@yahoo.com, www.radicalhospital.com

# **DEPARTMENT OF RADIOLOGY & IMAGING**

ID. No. : 23010334 Receive:16/01/2023 Print:16/01/2023

Patient's Name : MD SHARIFUL ISLAM MULLA

Age : 42 Yrs Sex : M
Refd. by : Dr. Mir Md. Raihan MBBS,(DU),CCD(BIRDEM),PGT(Eye),DFM

## X-RAY OF CHEST (DIGITAL)

Diaphragm : Both hemidiaphragm are normal in position.

C-P angles are clear.

Heart : Normal in T.D.

Lung fields are clear.

Bony thorax : Reveals no abnormality.

Comments : Normal chest skiagram.

Prof. Dr. Md. Mojibor Rahman

MBBS. DMRD (Radiology & Imaging)
Head of the Department (Radiology & Imaging)
Sylhet Women's Medical College Hospital

This report has been electronically signed.



Patient's Name	;	MD SHARIFUL ISLAM MULLA	4 .	100
Age	:	42 Yrs	Date	: 16/01/202
Sex	:	Male CDC NO:C/O		
Referred by	:	Dr. Mir Md. Raihan - MBBS, (DU), I		0.01014313

# Psychometric Test

Test Name	Remarks		
1.APTITUDE TEST			
Numerical Reasoning test	Poor /Good /very good /excellent		
Verbal Reasoning test	Poor /Good /very good /excellent		
Inductive reasoning test	Poor /Good /very good /excellent		
Diagrammatic Reasoning test	Poor /Good /very good /excellent		
Logical Reasoning test.	Poor /Good /very good /excellent		
Error checking test	Poor /Good /very good /excellent		
2.Skill Test	Poor /Good /very good /excellent		
3.Personality Test	INFJ / ENFJ / TSFJ / ENTP/ ESFJ /ESFF		
4.Watson Glaser test(Critical Thinking Test)			
Arguments	Poor /Good /very good /excellen		
Assumptions	Poor /Good /very good /excellent		
Deductions	Poor /Good /very good /excellent		
Interpreting Information's	Poor /Good /very good /excellent		
Inferences	Poor /Good /very good /excellent		
5.Situational Judgment Tiest.	Poor /Good /very good /excellent		
	od: 7-8 excellent: 8-10		

Poor: <6 Good: 6-7

COMMENTS: HE IS MENTALLY FIT FOR SHIP JOB

Dr. Mir Md. Raihan

MBBS (DU), DFM, CCD (Birdem), PGT (opth) Reg- A55144 BGD-016(MMC) DG Shipping Bangladesh Approved Malaysian Medical Council Approved General Physician Radical Hospitals Limited



Patient's Name	:	MD SHARIFUL ISLAM MULLA	ID NO	1:	23010334
Age	:	42 Yrs	Date		16/01/2023
Sex	:	Male	2 000		10/01/2023
Referred by	1:	Dr. Mir Md. Raihan - MBBS (DU), DFM			
Nature of Specimen	:				

# **Dental Examination Reports**

## On Examination

1. Dental Caries : Absent

2. Calculus : Absent

3. Missing : Absent

4. Gum Condition : Normal

5. Filling : No

6. Root Canal Treatment : No

7. Any Bridge/Denture/Crown : No

8. Oral Hygine : Normal

Comments: Normal

Dr. Mir Md. Raihan

MBBS (DU,) CCD (Birdem), PGT (opth) Reg- A55144 BGD-016(MMC)

DG Shipping Bangladesh Approved Malaysian Medical Council Approved

General Physician

Radical Hospitals Limited



Patient ID	23010334	Voucher No	
Test Name	USG OF WHOLE ABDOMEN	Delivery Date	16/01/2023
Patient Name	MD SHARIFUL ISLAM MULLA		10/01/2020
Age	42 YRS	Sex	Male
Refd. By	DR. MIR MD. RAIHAN MBBS,(DU),DF		maio

## THANK YOU FOR THE COURTESY OF THIS REFERRAL

LIVER :- Is normal in size 13.0cm shape and position. The echogenicity of the parenchyma is normal. Intrahepatic biliary channel are not dilated. No focal lesion is seen.

GALL BLADDER: - Normal size regular in shape. Lumen is normal.

Wall thickens is normal.

CBD & Intrahepatic biliary trees are not dilated. Diameter of CBD is normal.

PANCREASE: Is normal in size margin are regular parenchyma show normal echo-texture pancreatic duct is not dilated. No focal area of altered echogenicity or calcification is seen.

SPLEEN: Is normal in size and shape uniform in echo-texture.

BOTH KIDNEYS: - Are normal in size. RK-9.0cm, LK-9.5cm The cortical echogenicity are normal with clear cortico-medullar differentiation. The cortical thicknesses are normal. The renal sinus shows normal echogenicity and thickness. P-C systems are not dilated.

URINARY BLADDER: Is well filled. Wall thickness is within normal limit. No intravesicle lesion is seen Prostate: Normal size regular in shape. Echogenicity is homogenous.

COMMENT: Normal Study.

Sonologist

Dr. Asma Ahmed MBBS,CMU,DMU PGT(Gynae & obs) Advanced Training in TVS



Patient's Name	Ÿ	MD SHARIFUL ISLAM MULLA	ID NO	:	23010334
Age	:	42 Yrs	Date	:	16/01/2023
Sex	:	Male	Date		10/01/2023
Referred by	:	Dr. Mir Md. Raihan MBBS,(DU), DFM			
Nature of Specimen	1:	5,(25), 221.2			

## PULMONARY FUNCTION TEST (SPIROMETRY)

FVC = 6 FEV = 5 FEV/FVC = 80%

Comments: Normal Lung Function

Checked By

Dr. Mir Md. Raihan

MBBS (DU) CCD(Birdem),PGT (opth) Reg- A55144 BGD-016(MMC) DG Shipping Bangladesh Approved Malaysian Medical Council Approved General Physician Radical Hospitals Limited

# INTERNATIONAL CERTIFICATE OF VACCINATION OR REVACCINATION AGAINST CHOLERA

This is to certify that whose signature follows

Date of birth 05-MAY-1980 Sex MACE

has on the date indicated been vaccinated or revaccinated against Cholera

Approved Stamp Signature and Professional Date status of vaccinator 21 MOV 2027 DR. MIR. MD. RAIHAN MBBS (DU), DFM, CCD (Birdem), PGT (Ophth) BMDC A-55144, MMC-BGD-016 Utlaca, Dhalca DG Shipping Bangladesh Approved General Physician
Radical Hagnitals Limited MD. RAIHAN DR. NAR. MD. KAIMAN MBBS (DU), DFM, CCD (Birdem), PGT (Ophth) 35. Shah Makhd BMDC A-55144, MMC-BGD-016 Avenue Untera Dhaka DG Shipping Bangladesh Approved General Physician Radical Hospitals Limited. 3 DR. MIR. MD. RAIHAN MRRS (DU), DFM, CCD (Birdem), PGT (Ophth) BMDC A-55144, MMC-BGD-916 DG Shipping Bangladesh Approved General Physician Radical Hospitals Limited. 5 5 6 8 7 7 8 Continued overleaf Suite our erso

#### INTERNATIONAL CERTIFICATE OF VACCINATION OR REVACCINATION AGAINST YELLOW-FEVER

This is to certify that whose signature follows

to certify that signature follows Date of birth 05-MAY-1980 Sex MALE

MD. SHARIFUL I SLAM MULLA (C/0/43/5)

has on the date indicated been vaccinated or revaccinated against yellow-fever

Date	Signature and Professional status of vaccinator	Origin and batch no, of vaccine	Official stamp of vaccination centre
16 ML B	DR. MIR. MD. RAIHAN MBBS (DU), DFM, CCD (Birdem), PGT (Ophth) BMDC A-55144, MMC-BGD-016 DG Shipping Bangladesh Approved General Physician Radical Hospitals Limited.	L NO DAKARAN	SS, Shah Makhdum Avenue Ultara, Dheka
1/2	THE PROPERTY OF THE PROPERTY O		
3	DG Shiphing Shipping to her ben Guarant are five Berlet over an in higher	- patie	3 4
1.1	DR. MIR. MD. RAIHAN was no vinco biomi 25 tumb	7 17 Harris	

This certificate is valid on only if the vaccine used has been approved by the World Health Organization and if the vaccinating centre has been designated by the health administration for the territory in which that centre is situated.

The validity of this certificate shall extend for a period of ten years, beginning ten days after date vaccination or in the extent of a revaccination within such period of ten years, from the date of that revaccination. assortant-G

Any amendment of this certificate, or erasure, of failure to complete any part of it may render it invalid.