

#### HAQUE & SONS LTD.



Accredited By BMDC Accreditation No. A 55144

Rummana Haque Tower, 1267/A, Goshaildanga, Agrabad C/A, Chattogram, Bangladesh.
Tel: +880 31 716214-6 Fev: +880 31 71620

#### MEDICAL EXAMINATION CERTIFICATE

RNAM	ME NO. AS	FIRST NA	ME				MIDDLE	NAME		
semotori e	SHEIKH	a Toriowich Chicke	MD MO	HIUDD	IN					
	ND DATE OF BIRTH	PASSPOR	RT NUMBER	3			SEAMAN	'S BOOK	NUMBER	
-	ALGANJ 8-Sep-1999			13689			Service districtive		CO11651	
	ALITY: BANGLADESHI SEX:	☑ Male	☐ Female	VE	SSEL TY				NG AREA: W	
	NENT HOME ADDRESS :					CONTA	CT NUMB	ER:	+88016088438	83 (SELF
	O : 394/3, CANTONMENT OBOKAS DHAKA.	SH CANTEE	N, PALLABI	GATE		RANK	±		APP OFFICER	SCHOL
Have y	you ever had any of the following cor	nditions?								V======
86	Condition	YES	NO	588.60	Conditi	on			YES	NO
1	Eye/vision problem		B	18	Sleep pr					1
2	High blood pressure			19	Do you :					0
3	Heart/vascular disease		19	20		n/surger				12
4	Heart surgery		1	21		/seizures				D'
5	Varicose veins			22	Dizzines	s/fainting				
6	Asthma/bronchitis		G.	23	Loss of	conscious	sness		[]	14
7	Blood disorder		19	24		tric proble				9
8	Diabetes		ď	25	Depress				D	0
9	Thyroid problem		e	26		ed suicide				IT.
10	Digestive disorder			27	Loss of					
11	Kidney problem		G'	28		problem				
12	Skin problem			29		headache	e		0	1
13	Allergies			30		e/throat p				
14			d'	31		ed mobilit				PP-R
15	Infectious/contagious diseases Hernia		Ľ,	32			у			
16	Genital disorders			33	Back pro					
9.5%		13,533		100000000000000000000000000000000000000	Amputat			66		旦
17	Pregnancy		MR	34	Fracture	s/disloca	tions			
	of the above questions were answere onal questions	ed "yes", plea	ise give deta	iils.						
	onal questions		7	20007454					YES	NO D
Additio	onal questions  Have you ever been signed off as	sick or repat	7	20007454						D
Additio	onal questions  Have you ever been signed off as Have you ever been hospitalised?	sick or repat	triated from a	20007454						8
Addition 35 36	onal questions  Have you ever been signed off as Have you ever been hospitalised? Have you ever been declared unfi	sick or repat	riated from a	a ship?						9999
35 36 37	onal questions  Have you ever been signed off as Have you ever been hospitalised? Have you ever been declared unfi Has your medical certificate ever le	sick or repat t for sea duty been restricte	triated from a 7 ed or revoke	a ship?					0	9999
35 36 37 38	onal questions  Have you ever been signed off as Have you ever been hospitalised? Have you ever been declared unfi Has your medical certificate ever the control of the con	sick or repat t for sea duty been restricte medical prob	triated from a 7 ed or revoke lems, diseas	a ship? d?』 ses or ill	Inesses?	sition/occ	upation?		0 0 0	98998
35 36 37 38 39	onal questions  Have you ever been signed off as Have you ever been hospitalised? Have you ever been declared unfi Has your medical certificate ever to Are you aware that you have any Do you feel healthy and fit to p	sick or repat t for sea duty been restricte medical prob perform the	triated from a 7 ed or revoke lems, diseas	a ship? d?』 ses or ill	Inesses?	sition/occ	upation?		0 0 0	98996
35 36 37 38 39 40 41	onal questions  Have you ever been signed off as Have you ever been hospitalised? Have you ever been declared unfi Has your medical certificate ever the Are you aware that you have any Do you feel healthy and fit to pare you allergic to any medication.	sick or repat t for sea duty been restricte medical prob perform the	riated from a ? ed or revoke lems, diseas duties of you	a ship? d?』 ses or ill ir design	Inesses? nated pos	sition/occ	upation?		Q a a a a a	98998
35 36 37 38 39 40 41	Have you ever been signed off as Have you ever been hospitalised? Have you ever been declared unfit Has your medical certificate ever the You aware that you have any Do you feel healthy and fit to pare you allergic to any medication ents:	sick or repat t for sea duty been restricte medical prob perform the of \$?	riated from a r? ed or revoke lems, diseas futies of you	a ship? d?i ses or ill ur design	Inesses? nated pos	sition/occ	upation?		Q a a a a a	80 48 9 46
35 36 37 38 39 40 41 Commo	Have you ever been signed off as Have you ever been hospitalised? Have you ever been declared unfit Has your medical certificate ever the Are you aware that you have any Do you feel healthy and fit to pare you allergic to any medication ents:	sick or repate t for sea duty been restricted medical prob perform the of s? FOR DU	riated from a  red or revoke lems, diseas futies of you  TY ON BO  stion medical	a ship?  d?1  bes or ill  or design  DARD	Inesses? nated pos	sition/occ	upation?		Q a a a a a	98996
35 36 37 38 39 40 41 Commo	Have you ever been signed off as Have you ever been hospitalised? Have you ever been declared unfit Has your medical certificate ever the You aware that you have any Do you feel healthy and fit to pare you allergic to any medication ents:	sick or repate t for sea duty been restricted medical prob perform the of s? FOR DU	riated from a  red or revoke lems, diseas futies of you  TY ON BO  stion medical	a ship?  d?1  bes or ill  or design  DARD	Inesses? nated pos	sition/occ	upation?		Q a a a a a	80 ९९ ५६६
35 36 37 38 39 40 41 Commo	Have you ever been signed off as Have you ever been hospitalised? Have you ever been declared unfit Has your medical certificate ever the Are you aware that you have any Do you feel healthy and fit to pare you allergic to any medication ents:	sick or repate t for sea duty been restricted medical prob perform the of s? FOR DU	riated from a  red or revoke lems, diseas futies of you  TY ON BO  stion medical	a ship?  d?1  bes or ill  or design  DARD	Inesses? nated pos	sition/occ	upation?		Q a a a a a	8 - दश्युक्
35 36 37 38 39 40 41 Commo	Have you ever been signed off as Have you ever been hospitalised? Have you ever been declared unfit Has your medical certificate ever the Are you aware that you have any Do you feel healthy and fit to pare you allergic to any medication ents:	sick or repat t for sea duty been restricte medical prob perform the of s? FOR DU	riated from a  red or revoke lems, diseas futies of you  TY ON BO  stion medical	a ship?  d?1  bes or ill  or design  DARD	Inesses? nated pos	sition/occ	upation?		Q a a a a a	8 - दश्युक्
35 36 37 38 39 40 41 Commo	Have you ever been signed off as Have you ever been hospitalised? Have you ever been declared unfit Has your medical certificate ever the Are you aware that you have any the Do you feel healthy and fit to pare you allergic to any medication ents:  Are you taking any non-prescription please list the medications taken and	sick or repat t for sea duty been restricte medical prob perform the of s? FOR DU	riated from a  ?  ed or revoke lems, diseas duties of you  TY ON BO  etion medical e(s) and dos	d?// ses or ill ir design  DARD tions? age(s)	Inesses? nated pos			otifutions	00000	वि विवय्यवि
35 36 37 38 39 40 41 Commo	Have you ever been signed off as Have you ever been hospitalised? Have you ever been declared unfit Has your medical certificate ever the Are you aware that you have any Do you feel healthy and fit to pare you allergic to any medication ents:  Are you taking any non-prescription please list the medications taken and by authorize the release of all my presents.	sick or repat t for sea duty been restricte medical prob perform the c s? FOR DU on or prescrip d the purpose	riated from a  ? ed or revoke lems, diseas futies of you  PY ON BO  etion medical e(s) and dos	a ship?  d?1  ses or ill  ir design  DARD  tions?  age(s)  m any t	Inesses? nated pos SHIP	ofessional	ls, health in		and public author	1888 BBBBBBBBBBBBBBBBBBBBBBBBBBBBBBBBBB
35 36 37 38 39 40 41 Commo	Have you ever been signed off as Have you ever been hospitalised? Have you ever been declared unfit Has your medical certificate ever the Are you aware that you have any the Do you feel healthy and fit to pare you allergic to any medication ents:  Are you taking any non-prescription please list the medications taken and you authorize the release of all my present Mir Md. Raihan (approved medical presents)	sick or repate to for sea duty been restricted medical proberform the cos?  FOR DU  on or prescriped the purpose vious medical ractioner) I all	riated from a  r?  ed or revoke lems, diseas futies of you  TY ON BO  etion medical e(s) and dos	a ship?  d?1  ses or ill  ir design  DARD  tions?  age(s)  m any t	Inesses? nated pos SHIP	ofessional	ls, health in		and public author	1888 D S D D D D D D D D D D D D D D D D
35 36 37 38 39 40 41 Commo	Have you ever been signed off as Have you ever been hospitalised? Have you ever been declared unfit Has your medical certificate ever the Are you aware that you have any Do you feel healthy and fit to pare you allergic to any medication ents:  Are you taking any non-prescription please list the medications taken and by authorize the release of all my presents.	sick or repate to for sea duty been restricted medical proberform the cos?  FOR DU  on or prescriped the purpose vious medical ractioner) I all	riated from a  r?  ed or revoke lems, diseas futies of you  TY ON BO  etion medical e(s) and dos	a ship?  d?1  ses or ill  ir design  DARD  tions?  age(s)  m any t	Inesses? nated pos SHIP	ofessional	ls, health in		and public author	1888 D S D D D D D D D D D D D D D D D D
35 36 37 38 39 40 41 Commo	Have you ever been signed off as Have you ever been hospitalised? Have you ever been declared unfit Has your medical certificate ever the Are you aware that you have any the Do you feel healthy and fit to pare you allergic to any medication ents:  Are you taking any non-prescription please list the medications taken and you authorize the release of all my present Mir Md. Raihan (approved medical presents)	sick or repate to for sea duty been restricted medical proberform the cos?  FOR DU  on or prescriped the purpose vious medical ractioner) I all	riated from a  r?  ed or revoke lems, diseas futies of you  TY ON BO  etion medical e(s) and dos	a ship?  d?1  ses or ill  ir design  DARD  tions?  age(s)  m any t	Inesses? nated pos SHIP	ofessional	ls, health in		and public author	1888 D S D D D D D D D D D D D D D D D D
35 36 37 38 39 40 41 Commo	Have you ever been signed off as Have you ever been hospitalised? Have you ever been declared unfi Has your medical certificate ever have you aware that you have any Do you feel healthy and fit to pare you allergic to any medication ents:  Are you taking any non-prescription please list the medications taken and by authorize the release of all my previous medical properties.  Make Ablimations Ablimations Ablimations Ablimatical Polyment, benefit Make Ablimatical Polyment, benefit Make Ablimatical Polyment Ablimatical Polyment, benefit Make Ablimatical Polyment Polyment, benefit Make Ablimatical Polyment Polyment, benefit Make Ablimatical Polyment Po	sick or repate to for sea duty been restricted medical proberform the cos?  FOR DU  on or prescriped the purpose vious medical ractioner) I all	riated from a  r?  ed or revoke lems, diseas futies of you  TY ON BO  etion medical e(s) and dos	a ship?  d?1  ses or ill  ir design  DARD  tions?  age(s)  m any t	Inesses? nated pos SHIP	ofessional	ls, health in		and public author	1888 D S D D D D D D D D D D D D D D D D
Addition  35 36 37 38 39 40 41 Common  42 f yes, p hereb o Dr. Misqual	Have you ever been signed off as Have you ever been hospitalised? Have you ever been declared unfi Has your medical certificate ever the you aware that you have any the Do you feel healthy and fit to pare you allergic to any medication ents:  Are you taking any non-prescription please list the medications taken and you authorize the release of all my previous medical properties.  Manual Manu	sick or repate to for sea duty been restricted medical proberform the cos?  FOR DU  on or prescriped the purpose vious medical	riated from a  r?  ed or revoke lems, diseas futies of you  TY ON BO  etion medical e(s) and dos	a ship?  d?1  ses or ill  ir design  DARD  tions?  age(s)  m any t	Inesses? nated pos SHIP	ofessional	ls, health in		and public author	1888 D S D D D D D D D D D D D D D D D D
Addition  35 36 37 38 39 40 41 Common	Have you ever been signed off as Have you ever been hospitalised? Have you ever been declared unfit Has your medical certificate ever the Are you aware that you have any Do you feel healthy and fit to pare you allergic to any medication ents:  Are you taking any non-prescription please list the medications taken and by authorize the release of all my preventify me from my employment, benefit the Mohio Lown Signature of Seafarer EXAMINATION	sick or repate to for sea duty been restricted medical proberform the construction or prescriped the purpose vious medical sand claims	riated from a  27 29 29 20 20 20 20 20 20 20 20 20 20 20 20 20	a ship?  d?  bes or ill  r design  DARD  tions?  age(s)  m any hat my his	Inesses? nated pos SHIP	ofessional tained ab	ls, health in	and any t	and public authoralise statement v	1888 BBBBBBBBBBBBBBBBBBBBBBBBBBBBBBBBBB
Addition  35 36 37 38 39 40 41 Common  42 If yes, properties of Dr. Midisqual	Have you ever been signed off as Have you ever been hospitalised? Have you ever been declared unfit Has your medical certificate ever the Are you aware that you have any the Do you feel healthy and fit to pare you allergic to any medication ents:  Are you taking any non-prescription please list the medications taken and authorize the release of all my present Mir Md. Raihan (approved medical pulify me from my employment, benefit and Making Ablum Signature of Seafarer EXAMINATION	sick or repate to for sea duty been restricted medical proberform the construction or prescriped the purpose vious medical sand claims	riated from a  r?  ed or revoke lems, diseas futies of you  TY ON BO  etion medical e(s) and dos	a ship?  d?  bes or ill  r design  DARD  tions?  age(s)  m any hat my his	Inesses? nated pos SHIP	ofessional tained ab	ls, health in	and any t	and public author	1888 D S D D D D D D D D D D D D D D D D
Addition  35 36 37 38 39 40 41 Common  42 If yes, properties of Dr. Molisqual	Have you ever been signed off as Have you ever been hospitalised? Have you ever been declared unfit Has your medical certificate ever the Are you aware that you have any the Do you feel healthy and fit to pare you allergic to any medication ents:  Are you taking any non-prescription please list the medications taken and any authorize the release of all my present Mir Md. Raihan (approved medical public me from my employment, benefit medications taken and Signature of Seafarer EXAMINATION	sick or repate to for sea duty been restricted medical proberform the construction or prescriped the purpose vious medical sand claims	riated from a  ?  ed or revoke lems, diseas futies of you  TY ON BO  etion medical e(s) and dos  al records fro lso certify that  .	a ship?  d?  ses or ill  r design  DARD  tions?  age(s)  m any hat my hi	Inesses? nated pos SHIP	ofessional tained ab	ls, health in ove is true Diastolic &	and any t	and public authoralse statement v	1868 5 5
Addition  35 36 37 38 39 40 41 Common  42 If yes, p  DICAL Weight	Have you ever been signed off as Have you ever been hospitalised? Have you ever been declared unfit Has your medical certificate ever the Are you aware that you have any the Do you feel healthy and fit to pare you allergic to any medication ents:  Are you taking any non-prescription please list the medications taken and authorize the release of all my present Mir Md. Raihan (approved medical property medical pr	sick or repate to for sea duty been restricted medical proberform the cos?  FOR DU  on or prescripted the purpose vious medical ractioner) I all s and claims	riated from a  ?? ed or revoke lems, diseas futies of you  PY ON BO  etion medical e(s) and dos  al records fro lso certify that  Blood Press  Audiome	a ship?  d?  d?  ges or ill  ar design  DARD  tions?  age(s)  m any hat my hi  sure: Sy	ship	ofessional tained ab	ls, health in ove is true Diastolic &	and any to	and public authoralse statement v	1868 5 5
Addition  35 36 37 38 39 40 41 Common  42 If yes, p  DICAL Weight  Ear Right	Have you ever been signed off as Have you ever been hospitalised? Have you ever been declared unfit Has your medical certificate ever the you aware that you have any the you aware that you have any the you aware that you have any the you allergic to any medication ents:  Are you allergic to any medication please list the medications taken and you authorize the release of all my prevolution may be a signature of Seafarer EXAMINATION  Hearing by Audiometry  Hearing by Audiometry  Adequate Inadequate	sick or repate to for sea duty been restricted medical proberform the construction or prescriped the purpose vious medical sand claims	riated from a  ?  ed or revoke lems, diseas futies of you  TY ON BO  etion medical e(s) and dos  al records fro lso certify that  .	a ship?  d?  d?  ges or ill  ar design  DARD  tions?  age(s)  m any hat my hi  sure: Sy	Inesses? nated pos SHIP	ofessional tained ab	Is, health in ove is true Diastolic S ring by Wh	and any f	and public authoralse statement v	18686 S
Addition  35 36 37 38 39 40 41 Common  42 If yes, p  DICAL Weight	Have you ever been signed off as Have you ever been hospitalised? Have you ever been declared unfit Has your medical certificate ever the Are you aware that you have any the Do you feel healthy and fit to pare you allergic to any medication ents:  Are you taking any non-prescription please list the medications taken and authorize the release of all my present Mir Md. Raihan (approved medical property medical pr	sick or repate to for sea duty been restricted medical proberform the cos?  FOR DU  on or prescripted the purpose vious medical ractioner) I all s and claims	riated from a  ?? ed or revoke lems, diseas futies of you  PY ON BO  etion medical e(s) and dos  al records fro lso certify that  Blood Press  Audiome	a ship?  d?  d?  ges or ill  ar design  DARD  tions?  age(s)  m any hat my hi  sure: Sy	ship	ofessional tained ab	Is, health in ove is true Diastolic S ring by Wh	and any to	and public authoralse statement v	1868 5 5

			Vis	sual acuity							Visua	l fields	
		Unaide	7,770		,Ai	ded				Mari		T	
Distant	Right ey	-	Left eye		eye	Left e	ye	-		Nom	nai	1	efective
Distant Near	6/	6	6/-	6				Right		1	-		
	meets the	etanda	rd loid do	wn in STCW	Codo	Contrado	100	Lefte					
Colour vision						Normal	1/9	☐ Doubt	17.57	0.6			
	, and per en	000	JOE 0001	ion A-iro.				LI DOUBL	iui	U De	efective		
Date of last of	colour vision	n test: 1	Date (day	/month/year)	13	JAN ,21	123						
300 30 300 300 300 300 300			,	,,,,,,,,,,,,,,,,,,,,,,,,,,,,,,,,,,,,,,,									
2. (2.)				(1) [1] [1] [1] [1] [1]	Abnor	2002					N	lormal	Abnorma
Head							aricose					4	
Sinuses, nos	e, throat			13				(inc. pedal				0	
Mouth/teeth	n.							and visce	ra			9	П
Ears (genera Tympanic me				177.6	0		lernia						
Eyes	emorane							rectal exa	m)				
Opthalmosco	nv			P*			-U syste		22/2004/02/0				
Pupils	127			D-				d lower ext				سایا	
Eye moveme	ent			<u></u>				S, T/S and ic (full brief					
Lungs and ch							eurologi sychiatri		1			9	
Breast exami				MA				ic ippearance					
Heart	0.000.000			I.			enerara kin	ppearance				P	
1500093507				3800	2270	0	277					Steel :	П
SULTS OF A	NCILLARY	EXAM	INATION			5							
Chest X-Ray	6	111	100	BIO CHEM	<b>IICAL</b>	(LIVER FI	JNCTIC	N TEST)	Marijuana		□ Pos	itive 🗗	Negative
ECG		M	20	BILIRUBIN		0	2.6	>	Alcohol Tes	t			Negative
DOLLER.	BLOOD R	/E	-	SGPT			33		URINE R/E	8		DV	90
DC(differentia		111	1,20	SGOT		2	26			(	OTHERS	-	
HAEMOGLO		-	4		JG AN	ND ALCOH			HBsAg				Nonreactiv
ESR (WESTE	RGREN)	0		Morphine		☐ Positi			HIV / AIDS	Test	□ Rea	ectiv 🖵	Nonfeactiv
	-	17	-			-							-
WBC		8.0	_	Amphetamine			WEN		VDRL		□ Rea	activ 🗗	Nonreactiv
WBC BLOOK	GLUCOS		EL	Phencyclidine		☐ Positi	MEN	egative	Blood Type			octiv <del>E</del>	Nonreactiv
WBC BLOOL RANDOM			-5	Phencyclidine Barbiturates		□ Positi	VE D N	egative egative	Blood Type Psychologic			octiv E	Nonreactiv
WBC BLOOK			-5	Phencyclidine		☐ Positi	VE D N	egative egative	Blood Type			octiv E	Nonreactiv
WBC BLOOU RANDOM HBA1C	) GLUCOS	E LEVI	5/	Phencyclidino Barbiturates Cocaine	0	☐ Positin☐ Positin☐ Positin☐	VE DIN	egative egative egative	Blood Type Psychologic			octiv <del>Li</del>	Nonreactiv
WBC BLOOL RANDOM	) GLUCOS	E LEVI	5/	Phencyclidino Barbiturates Cocaine	0	☐ Positin☐ Positin☐ Positin☐	VE DIN	egative egative egative	Blood Type Psychologic			ectiv Et	Monreactiv
WBC BLOOU RANDOM HBA1C	) GLUCOS	E LEVI	5/2/	Phencyclidino Barbiturates Cocaine	the P	☐ Positin☐ Positin☐ Positin☐ Positin☐ Positin☐	ve Z N ve Z N ve Z N aminatio	egative egative egative ns:	Blood Type Psychologic			12	N 2023
BLOOD RANDOM HBA1C  eby I declare to the supplies of the suppl	GLUCOS That I am in	E LEVI	5/2/	Phencyclidino Barbiturates Cocaine	the P	Positi Positi Positi Positi Rositi Nysical exi	ve Z N ve Z N ve Z N aminatio	egative egative egative ns: SHEIKH	Blood Type Psychologic			13 JA	N 2023
BLOOD RANDOM HBA1C  eby I declare the state of Seaf-	that I am in din	knowle	edge of the	Phencyclidino Barbiturates Cocaine	the P	Positi Positi Positi Positi Rositi Nysical exi	ve Z N ve Z N ve Z N aminatio	egative egative egative ns: SHEIKH	Blood Type Psychologic			13 JA	NED TO
BLOOD RANDOM HBA1C  eby I declare to the statute of Seaf- essment of file	that I am in arer	knowle	edge of the	Phencycliding Barbiturates Cocaine e contents of	the P	Positi Positi Positi Positi Name	ve I Nove	egative egative egative ns: SHEIKH arer	Blood Type Psychologic Others(KUB	Ultraso		13 JA	N 2023
BLOOD RANDOM HBA1C  eby I declare the latter of Seafithe basis of the	that I am in arer	knowle	edge of the	Phencycliding Barbiturates Cocaine e contents of	the P	Positi Positi Positi Positi Name	ve I Nove	egative egative egative ns: SHEIKH arer	Blood Type Psychologic Others(KUB	Ultraso		13 JA	N 2023
BLOOD RANDOM HBA1C  eby I declare to the statute of Seaf- essment of file	that I am in arer	knowle	edge of the	Phencycliding Barbiturates Cocaine e contents of	the P	Positi Positi Positi Positi Name	ve I Nove	egative egative egative ns: SHEIKH arer	Blood Type Psychologic Others(KUB	Ultraso		13 JA	N 2023
BLOOD RANDOM HBA1C  eby I declare the latter of Seafithe basis of the	that I am in arer	knowle	edge of the	Phencycliding Barbiturates Cocaine e contents of	the P	Positi Positi Positi Positi Name	ve I Nove	egative egative egative ns: SHEIKH arer	Blood Type Psychologic Others(KUB	Ultraso	ed above	13 JA	N 2023
BLOOD RANDOM HBA1C  eby I declare the basis of the basis	that I am in arer	knowle	edge of the	Phencycliding Barbiturates Cocaine e contents of laration, my coor lookout dut	the P	Positi Positi Positi Name	ye I Nove	egative egative egative ns: SHEIKH arer	Blood Type Psychologic Others(KUE	Ultraso	ed above	13 JA	N 2023 ate
BLOOD RANDOM HBA1C  eby I declare the latter of Seafithe basis of the	that I am in arer	knowle	edge of the	Phencycliding Barbiturates Cocaine e contents of	the P	Positi Positi Positi Name examinati	JDDIN of Seafa	egative egative egative ns: SHEIKH arer	Blood Type Psychologic Others(KUE	Ultraso	ed above	13 JA	N 2023 ate
BLOOD RANDOM HBA1C  eby I declare to the control of	that I am in arer	knowle	edge of the	Phencycliding Barbiturates Cocaine e contents of laration, my coor lookout dut	the P	Position Pos	JDDIN of Seafa	egative egative egative ns: SHEIKH arer	Blood Type Psychologic Others(KUE	Ultraso	ed above	13 JA	N 2023 ate
BLOOD RANDOM HBA1C  eby I declare the latter of Seafithe basis of the	that I am in arer	knowle	edge of the	Phencycliding Barbiturates Cocaine e contents of laration, my coor lookout dut	the P	Position Pos	JDDIN of Seafa	egative egative egative ns: SHEIKH arer	Blood Type Psychologic Others(KUE	Ultraso	ed above	13 JA	N 2023 ate
BLOOD RANDOM HBA1C  eby I declare to the control of	that I am in din arer itness for a examined lly:	knowled services	edge of the	Phencycliding Barbiturates Cocaine e contents of laration, my coor lookout dut	the P	Positi Positi Positi Positi Name examinati	aminatio	egative egative egative egative egative egative egative egative estative egative eg	Blood Type Psychologic Others(KUE	Ultraso	ed above	13 JA	N 2023 ate
BLOOD RANDOM HBA1C  eby I declare to the control of	that I am in arer	knowled services	edge of the	Phencycliding Barbiturates Cocaine e contents of laration, my coor lookout dut	the P	Positi Positi Positi Positi Name examinati	JDDIN of Seafa	egative egative egative egative egative egative egative egative estative egative eg	Blood Type Psychologic Others(KUE	Ultraso	ed above	13 JA	N 2023 ate
BLOOD RANDOM HBA1C  eby I declare to the basis of the bas	that I am in arer itness for a examined lly:  Without the from any	knowle service e's pers	edge of the eat sea: Fit for Deck	Phencycliding Barbiturates Cocaine e contents of laration, my coor lookout dut service	the Printer and the Printer an	Position Pos	JDDIN of Seafa	egative egative egative ens: SHEIKH erer  ctions	Blood Type Psychologic Others(KUE	s record	ed above	13 JA Da	N 2023 ate lare the
BLOOD RANDOM HBA1C  eby I declare to the control of	that I am in arer itness for a examined lly:  Without the from any	knowle service e's pers	edge of the eat sea: Fit for Deck	Phencycliding Barbiturates Cocaine e contents of laration, my coor lookout dut service	the Printer and the Printer an	Position Pos	JDDIN of Seafa	egative egative egative ens: SHEIKH erer  ctions	Blood Type Psychologic Others(KUE	s record	ed above	13 JA Da	N 2023 ate lare the
BLOOD RANDOM HBA1C  eby I declare to the basis of the bas	that I am in arer itness for a examined lly:  Without the from any	knowle service e's pers	edge of the eat sea: Fit for Deck	Phencycliding Barbiturates Cocaine e contents of laration, my coor lookout dut service	the Printer and the Printer an	Position Pos	JDDIN of Seafa	egative egative egative ens: SHEIKH erer  ctions	Blood Type Psychologic Others(KUE	s record	ed above	13 JA Da	N 2023 ate lare the
BLOOD RANDOM HBA1C  eby I declare to the basis of the bas	that I am in arer itness for a examined lly:  Without the from any	knowle service e's pers	edge of the eat sea: Fit for Deck	Phencycliding Barbiturates Cocaine le contents of laration, my coor lookout dut service	the Printer and the Printer an	Position Pos	JDDIN of Seafa	egative egative egative ens: SHEIKH erer  ctions	Blood Type Psychologic Others(KUE	s record	ed above	13 JA Da	N 2023 ate lare the
BLOOD RANDOM HBA1C  eby I declare to the basis of the bas	that I am in arer itness for see examined lly:  Without the from any the of other	knowle service service restrict medica persons	edge of the edge o	Phencycliding Barbiturates Cocaine le contents of laration, my coor lookout dut service  ons likely to be d?  Yes	the Plus initial initi	Position Pos	JDDIN of Seafa	egative egative egative ens: SHEIKH erer  ctions	Blood Type Psychologic Others(KUE	s record	ed above	13 JA Da	N 2023 ate lare the
BLOOD RANDOM HBA1C  eby I declare to the basis of the bas	that I am in arer itness for see examined lly:  Without the from any the of other	knowle service service restrict medica persons	edge of the edge o	Phencycliding Barbiturates Cocaine le contents of laration, my coor lookout dut service  ons likely to be d?  Yes	the Plus initial initi	Position Pos	JDDIN of Seafa	egative egative egative ens: SHEIKH erer  ctions	Blood Type Psychologic Others(KUE	s record	ed above	13 JA Da	N 2023 ate lare the
BLOOD RANDOM HBA1C  eby I declare to the basis of the bas	that I am in arer itness for see examined lly:  Without the from any the of other are the control of the contro	knowle service e's person ecific p	edge of the edge o	Phencycliding Barbiturates Cocaine le contents of laration, my coor lookout dut service  ons likely to be d? Yes ype of ship, tra	the Plus initial initi	Position Pos	JDDIN of Seafa	egative egative egative ens: SHEIKH erer  ctions	Blood Type Psychologic Others(KUE	s record	ed above	13 JA Da	N 2023 ate lare the
BLOOD RANDOM HBA1C  eby I declare to the basis of the bas	that I am in arer itness for see examined lly:  Without the from any the of other are the control of the contro	knowle service e's person ecific p	edge of the edge o	Phencycliding Barbiturates Cocaine le contents of laration, my coor lookout dut service  yee of ship, tra ral):	the Plus initial initi	Position Pos	JDDIN of Seafa	egative egative egative egative ns: SHEIKH arer	Blood Type Psychologic Others(KUE	s record	ed above	13 JA Da	N 2023 ate lare the
BLOOD RANDOM HBA1C  eby I declare to the basis of the bas	that I am in arer itness for see examined lly:  Without the from any the of other are the control of the contro	knowle service e's person ecific p	edge of the edge o	Phencycliding Barbiturates Cocaine le contents of laration, my coor lookout dut service  yee of ship, tra ral):	the Plus initial initi	Position Pos	JDDIN of Seafa	egative egative egative egative ns: SHEIKH arer	Blood Type Psychologic Others(KUE	s record	ed above	13 JA Da	N 2023 ate lare the
BLOOD RANDOM HBA1C  eby I declare to the basis of the bas	that I am in arer itness for see examined lly:  Without the from any the of other are the control of the contro	knowle service e's person ecific p	edge of the edge o	Phencycliding Barbiturates Cocaine le contents of laration, my coor lookout dut service  yee of ship, tra ral):	the Plus initial initi	Position Pos	JDDIN of Seafa	egative egative egative egative egative egative egative egative estative egative eg	Blood Type Psychologic Others(KUE  Stic test result  Not fit fo  Catering s	s record	ed above at duties	13 JA Da	N 2023 ate lare the
BLOOD RANDOM HBA1C  eby I declare to the basis of the bas	that I am in arer itness for see examined lly:  Without the from any the of other are the control of the contro	knowle service e's person ecific p	edge of the edge o	Phencycliding Barbiturates Cocaine le contents of laration, my coor lookout dut service  yee of ship, tra ral):	the Plus initial initi	Position Pos	aminatio  JDDIN  of Seafa  on and t  service	egative egative egative egative egative egative egative egative estative egative eg	Blood Type Psychologic Others(KUE  Stic test result  Not fit fo  Catering s	s record or lookou ervice	ed above at duties	13 JA Da	N 2023 ate lare the

	MEDICAL CERTIF	ICATE FOR PE	RSONNEL SERVICE ON B	SOARD
SURNAME: SHEIKH		GIVEN	NAME (S): MD MOHIUDDIN	
DATE OF BIRTH:		PLACE	OF BIRTH	SEX
DAY 08 MONTH 09 YEAR 1999			BARISAL COUNTRY BANGLADE	SH MALE FEMALE
POSITION ON BOARD: MASTER DECK OFFICER ENGINEERING OFFICE RADIO OPERATOR RATING		HOUSE OBOKA GATE. BANGE	G ADDRESS OF APPLICANT: E NO : 394/3, CANTONMENT ASH CANTEEN, PALLABI MIRPUR, DHAKA, BANGLADES ADESH	н.
DECLARATION OF THE	AUTHORIZED PHYSICIA	AN		
	VISION		COLOR TEST TYPE	HEARING
	WITHOUT GLASSES	WITH GLASSES	ВООК	
RIGHT EYE	-p(-p			RIGHT EAR
LEFT EYE	6/6.		GREEN AND BLUE AND	LEFT EAR M
Confirmation that identifie	cation documents were che	ecked at the point of e	xamination: YES NO	
Hearing meets the stand	ards in STCW Code, Secti	on A-1/9? YES	NO ☐ NOT APLICABL	E 🗌
Unaided hearing satisfac	tory? YES NO			
Visual acuity meets stand	dards in STCW Code, Sect	tion A-1/9? YES	NO 🗆	
Are glasses or contact le Able for watchkeeping? Y Is applicant taking any no	sion test: (Day/Month/Year nses neceseary to meet th YES NO Don- prescription or prescript	e required vision stand		ers unfit for such service or to
endanger the health of or	ther persons on board? YE	SE NO [		
Hereby I declare that I ar	m in knowledge of the contr	ents of the Physical E	xamination,	
Mohicda	lin	MD MOHIUDE	DIN SHEIKH	13 JAN 2023
Signature of	Applicant	Name of	Applicant	Date
CIRCLE APPROPIATE ENGINEERING OFFICE	CHOICE: (HE / SHE) IS R / RADIO OPERATOR / F	S FOUND TO BE (F RATING) (WITHOUT A	FIT / NOT FIT) FOR DUTY AS A ANY / WITH THE FOLLOWING) REST	(MASTER / DECK OFFCIER /
		FIT FOR DUTY	ON BOARD SHIP	2 0
NAME AND DEGREE OF	PHYSICIAN: DR. MIR	R MD. RAIHAN; M.	B.B.S(D.U.), REG. NO. A-55144	
	OSPITALS LIMITED 35, S	HAH MAKHDUM AVI	BANGLADESH CAL HOSPITAGE	A-1230. BANGLADESH
SIGNATURE OF PHYSIC	CIAN:		OF PHYSICIAN: As Per-MLC-2006	DATE: 13 JAN 2023
EXPIRY DATE OF CERT	This cer	12 JAN 2 tificate is issued in com ion, 1978, as amended a	pliance with the requirements partment and the Maritime Labour Correction, 200	6.
DI	R. MIR. MD. RA	JHAN GT (Ophth)		

BMDC A-55144, MMC-BGD-016 DG Shipping Bangladesh Approved General Physician Radical Hospitals Limited.



Id No : 0249

Patient's Name: MD MOHIUDDIN SHEIKH

Specimen : Blood

Doctor Name : Dr. Mir Md. Raihan MBBS,(DU),CCD(BIRDEM),PGT(Eye),DFM

D.Date: 13-Jan-2023

Gender: Male

CDC NO:C/O/11651

Date: 13-Jan-2023

Age: 23Y 4M 5D

#### **Haematology Report**

(Relevant estimations were carried out by Mythic-One Auto Haematology Analyzer & checked manually)

Parameter Name	Results	Reference Range
Hemoglobin (Hb) ESR(Westergreen)	14.4 gm/dl 06 mm/1st hr	M:13-18 gm/dl. F:11.5-16.5 gm/dl. Child:10-13 gm/dl. Infant: (One year):8-10 gm/dl. Male:0-10, F:0-20 mm/1st hr.
Total WBC Count(TC)	8,000 /cumm	Adult: 4000 - 11000/cumm. Children: 5,000-15,000/cumm Infant(One Year): 6,000-18,000/cumm
Differential WBC Count (DC)		5,555 10,550, caniin
Neutrophils	62 %	Child: 25-66 %, Adult: 40-75 %
Lymphocytes	34 %	Child: 52-62 %, Adult: 20-50 %
Monocytes	02 %	Child: 03-07 %, Adult: 02-10 %
Eosinophils	02 %	Child: 01-03 %, Adult: 01-06 %
Basophils	00 %	Adult: 00-01 %
Total Cir. Eosinophils	160 /cumm	50-450/cumm
Total RBC Count	5.25 m/ul	M: 4.5-6.5, F:3.8-5.8 m/ul
HCT/PCV	40.7 %	M: 40-54%, F:37-47%
MCV	77.5 fL	76 - 94 fL
MCH	<b>27.4</b> pg	27 - 32 pg
MCHC	35.4 g/dL	29 - 34 g/dL
RDW	13.1 %	11 3 16 %
PDW	15.2 fL	35 - 56 fl
Total Platelete Count (PC)	1,61,000 /cumm	150,000-450,000/cumm
MPV	9.6 fL	7.0 - 11.0 fL
PCT	0.155 %	0.1 - 0.%
Bledding Time(BT)	%	10 - 18 %
Clotine Time (CT)		10 - 10 70





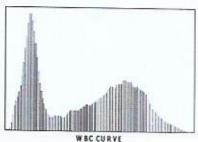

Checked By Medical Technologist

Cloting Time(CT)

Dr. Sumaiya Khatun

MBBS,MD(Gold Medalist) (BSMMU) Associate Professor Dept. Of Microbiology East West Medical College & Hospital.

0.1-0.2 %



Bill No	DIA23010249	Received Date	13/01/2023
Patient's Name	MD MOHIUDDIN SHEIKH		
Patient's Age	23Y 4M 5D	Patient's Sex	Male
Ref. by	Dr. Mir Md. Raihan MBBS,(DU),CCD(BIRD	DEM),PGT(Eye),DFM	CDC NO;C/O/11651
Sample	BLOOD		

# BIOCHEMISTRY REPORT

Test Name	Result	ReferenceRange
Serum Bilirubin (Total)	0.6 mg/dl	0.2 - 1.1 mg/dl
Serum AST (SGOT)	26 U/L	Up to 37 U/L
Serum ALT (SGPT)	33 U/L	Up to 40 U/L
Blood Sugar Random (RBS)	5.5 mmol/L	<7.8 mmol/L
HbA1C	5.2 %	4.2 - 6.7 %

#### REMARKS (IF ANY)

IN VIEW OF THE LIVER FUNCTION TEST RESULT, HIS BLOOD IS FREE FROM TOXIC EFFECT OF CHEMICALS.

Checked By

Medical Technologis Radical Hospitals Ltd. Dr. Sumaiya Khatun MBBS, MD (Microbiology) Associate Professor

Dept. of Microbiology

East West Medical College and Hospital



Bill No	DIA23010249	Received Date	13/01/2023
Patient's Name	MD MOHIUDDIN SHEIKH	ricceived Date	13/01/2023
Patient's Age	23Y 4M 5D	Patient's Sex	Male
Ref. by	Dr. Mir Md. Raihan MBBS,(DU),CC	D(BIRDEM),PGT(Eve) DFM	
Sample	BLOOD	, ,,,,,,,,,,,,,,,,,,,,,,,,,,,,,,,,,,,,,	000 110.0/0/11001

# SEROLOGYCAL REPORT

HIV 1 & 2 (Method : (ICT)	Negative
HBsAg (Method: (ICT)	Negative
VDRL	Non-reactive

RADICAL

OOD GROUPINGResult	7/11/0	
ABO Blood Group	"O" (+ve)	
Rh(D)Factor	Positive	

Checked By

Medical Technologis Radical Hospitals Ltd.

16-

Dr. Sumaiya Khatun MBBS, MD (Microbiology) Associate Professor Dept. of Microbiology

East West Medical College and Hospital

RADICAL HOSPITAL

radical\_hospitals@yahoo.com, www.radicalhospital.com

Bill No	DIA23010249	Received Date	13/01/2023
Patient's Name	MD MOHIUDDIN SHEIKH	received Date	13/01/2023
Patient's Age	23Y 4M 5D	Patient's Sex	Male
Ref. by	Dr. Mir Md. Raihan MBBS,(DU),C		1 1 1 4 2 2 2 2 2 2 2 2 2 2 2 2 2 2 2 2
Sample	URINE	(=10,000,000,000,000,000,000,000,000,000,	000 100.0/0/11651

#### URINE ROUTINE EXAMINATION

# PHYSICAL EXAMINATIONMICROSCOPIC EXAMINATION

Quantity	Sufficient	CELLS / HPF	
Colo	Straw	RBC	Nil
Appearance	Clear	Pus Cells	0-2/HPF
Sediment	Nil	Epithelial	1-2/HPF

# CHEMICAL EXAMINATIONCASTS / LPF

Reaction	Acidic	RBC	Nil
Albumin	NIL	WBC	Nil
Sugar	NIL	Epithelial	Nil
Ex.Phosphate	Nil	Granular	Nil
		Hyaline	Nil

# ON REQUESTCRYSTALS & OTHERS

Bile Salt	Not Done	Úrates	Nil
Bile Pigment	Not Done	Uric Acid	Nil
Ketones	Not Done	Calcium oxalate	Nil
Urobilinogen	Not Done	Amor. Phos	Nil
B.J. Protein	Not Done	Hippurate crystal	NIL

Checked By

Medical Technologis Radical Hospitals Ltd. Dr. Sumaiya Khatun MBBS, MD (Microbiology) Associate Professor Dept. of Microbiology

East West Medical College and Hospital

**Test Name** 



Bill No	DIA23010249	Received Date	13/01/2023
Patient's Name	MD MOHIUDDIN SHEIKH	received Date	13/01/2023
Patient's Age	23Y 4M 5D	Patient's Sex	Male
Ref. by	Dr. Mir Md. Raihan MBBS,(DU),CCD(BIRDEM),PGT(Eye),DFM CDC NO:C/O/11651		
Sample	URINE	( /s, - · (-)-/,-/, W	000 110.0/0/11031

Result

#### DRUG ABUSE TEST

METHOD: Immunochromatographic Assay (Rapid one Step Test)

Cocaine	Negative
Morphine	Negative
Marijuana	Negative
Barbiturates	Negative
Amphetamines	Negative
Phencyclidine	Negative
Alcohol	Negative
Benzodiazepines	Negative
Methadone	Negative
Propoxyphene	Negative

Checked By

Medical Technologis Radical Hospitals Ltd. Dr. Sumaiya Khatun MBBS, MD (Microbiology) Associate Professor Dept. of Microbiology East West Medical College and Hospital



REF: MT. AZALEA GALAXY

DATE: 13/01/2023

M/S. HAQUE & SONS LTD. RUMMANA HAQUE TOWER 1267/A, GOSHAIL DANGA AGRABAD C/A, CHITTAGONG.

#### EYE EXAMINATION REPORT

NAME: MD MOHIUDDIN SHEIKH

RANK: APPOFF

CDC NO:C/O/11651

VISUAL ACUITY: RIGHT

LEFT

GG.

UNAIDED

COLOUR VISION: NORMAL / BLIND

OPINION: UNFIT / FIT FOR EMPLOYMENT ON BOARD

Dr. Mir Md. Raihan

MBBS, PGT (Ophthalmology)

Assistant Registrar (EX)

East west Medical College & Hospital





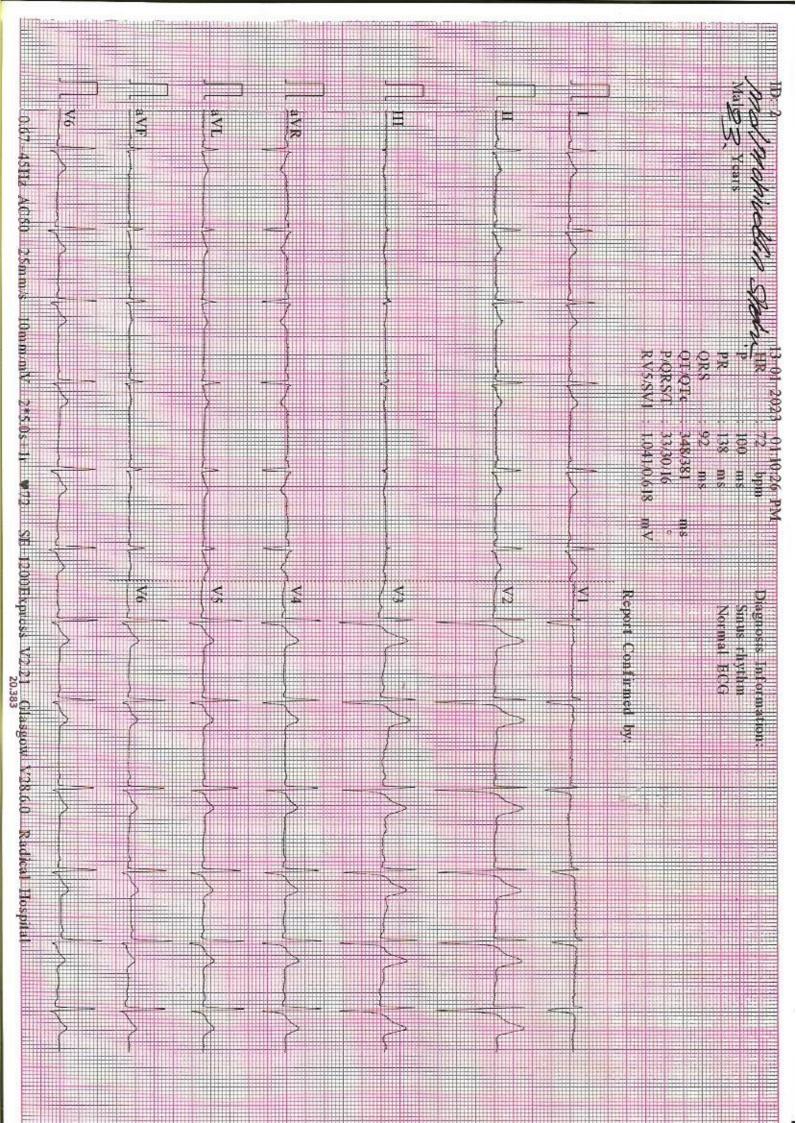

### **DEPARTMENT OF RADIOLOGY & IMAGING**

ID. No. : 23010249 Receive:13/01/2023 Print: 13/01/2023

Patient's Name : MD MOHIUDDIN SHEIKH

Age : 23 Yrs Sex : M

Refd. by : Dr. Mir Md. Raihan MBBS,(DU),CCD(BIRDEM),PGT(Eye),DFM

#### X-RAY OF CHEST (DIGITAL)

Diaphragm : Both hemidiaphragm are normal in position.

C-P angles are clear.

Heart : Normal in T.D.

Lung fields are clear.

Bony thorax : Reveals no abnormality.

Comments : Normal chest skiagram.

Prof. Dr. Md. Mojibor Rahman

MBBS. DMRD (Radiology & Imaging)
Head of the Department (Radiology & Imaging)
Sylhet Women's Medical COllege Hospital





Patient ID	23010249	Voucher No	
Test Name	USG OF KUB	Delivery Date	12/04/2022
Patient Name	MD MOHIUDDIN SHEIKH	Delivery Date	13/01/2023
Age	23 Yrs	Sex	Male
Refd. By	Dr. Mir Md. Raihan MBBS,(DU),(	,CCD(BIRDEM).PGT(Eve) DFM	

# THANK YOU FOR THE COURTESY OF THIS REFERRAL

RT KIDNEY: - Is normal in size regular in shape and position. Bipolar length -9.1cm. The cortical echogenicity are normal with clear cortico-medullar differentiation. The cortical thicknesses are normal. The renal sinus shows normal echogenicity and thickness. P-C systems are not dilated.

LT KIDNEY: - Is normal in size regular in shape and position. Bipolar length -10.6cm. The cortical echogenicity are normal with clear cortico-medullar differentiation. The cortical thicknesses are normal. The renal sinus shows normal echogenicity and thickness. P-C systems are not dilated.

URETER: There is no dilatation in both ureter .

URINARY BLADDER: Is well filled. Wall thickness is regular and within normal limit.

No intravesicle lesion is seen

PROSTATE: Normal in size and volume is 14.4cc, regular in shape. Echogenicity is homogenous.

No area of calcification is seen.

COMMENT: Normal Study.

Dr. Asma Ahmed MBBS,CMU,DMU

PGT(Gynae & obs) Advanced Training on TVS

Consultant Sonologist

### INTERNATIONAL CERTIFICATE OF VACCINATION OR REVACCINATION AGAINST CHOLERA UN MOHICODINSHEIMH This is to certify that Date of birth 08-09-1999 Sex Nole whose signature follows \( \int \mathcal{V} \) has on the date indicated been vaccinated or revaccinated against Cholera Date Signature and Professional Approved Stamp status of vaccinator Day HALE! DR. MTR. MD. RAIHAN MBBS (DU), DFM, CCD (Birdem), PGT (Ophth BMDC A-55144, MMC-BGD-016 Hinn, Dhal DG Shipp.ng Bangladesh Approved General Physician Radical Hospitals Limited. 2 3 3 4 4 5 5 6 6 7 7 8 8

Continued overleaf Suite our erso

#### INTERNATIONAL CERTIFICATE OF VACCINATION OR REVACCINATION AGAINST YELLOW-FEVER

MD MOHIUDDIN

This is to certify that whose signature follows

Date of birth 08-09-1999 Sex

More

has on the date indicated been vaccinated or revaccinated against yellow-fever

Date	Signature and Professional status of vaccinator	Origin and batch no, of vaccine	Official stamp of vaccination centre
SAM	DR. MIR. MD. RAIHAN MBBS (DU), DFM, CCD (Birdem), PGT (Ophth) BMDC A-55144, MMC-BGD-016 DG Shipp.ng Bangladesh Approved General Physician Radical Hospitals Limited.	L NO DAKAR S	S, Sheh Malchdum Avenue Uttern, Dhata
2			
3	Andrew - Marie 1		3 4
4	Berne de la completa del completa de la completa de la completa del completa de la completa del la completa del la completa de la completa del la completa de la completa del la completa de la completa del la complet	State Park	

This certificate is valid on only if the vaccine used has been approved by the World Health Organization and if the vaccinating centre has been designated by the health administration for the territory in which that centre is situated.

The validity of this certificate shall extend for a period of ten years, beginning ten days after date vaccination or in the extent of a revaccination within such period of ten years, from the date of that revaccination.

Any amendment of this certificate, or erasure, of failure to complete any part of it may render it invalid.