

HAQUE & SONS LTD.



Rummana Haque Tower, 1267/A, Goshaildanga, Agrabad C/A, Chattogram, Bangladesh.
Tel: +880 31 716214-6, Fex: +880 31 710530

Accredited By : BMDC Accreditation No. A 55144

PATIENT CONTROL NUMBER: H1474

MEDICAL EXAMINATION CERTIFICATE

	ORIN	FIRST NA	AME AHMED N	OSTA	OHE	MIDDLE NAME	Moneyer	
ACE AN	ND DATE OF BIRTH	PASSPO	RT NUMBER	A CONTRACTOR OF THE PARTY OF TH	QUE	SEAMAN'S BOO	MORSHED	
	SORE 21-Jan-1995	I MOSI O		12640		SEAMAN S BUC	CO9299	
TIONAL	LITY: BANGLADESHI SEX:	☑ Male	☐ Female		SSEL TYPE : CH	EM/OIL TANKER TRA	DING AREA: WO	DRI D W
RMANE	ENT HOME ADDRESS :	111010	- Tomore	-	CONTA	ACT NUMBER :	01727-711688	
GHOPE	NOWAPARA ROAD, P.O. JESSO	ORE MAIN P	OST OFFICE	E. P.S.	9999999			-
rwali,	DIST. JESSORE, BANGLADESH	•)			RANK	1	4TH ENG	INEER
Have yo	ou ever had any of the following con	ditions?						
	Condition	YES	NO.	_	Condition		YES	NO,
1	Eye/vision problem		₩.	18	Sleep problems			0
2	High blood pressure		⊌',	19	Do you smoke?			Ø,
3	Heart/vascular disease		8.	20	Operation/surger	V.	D	ď
4	Heart surgery		8	21	Epilepsy/seizures		0	19
5	Varicose veins		D'.	22	Dizziness/fainting		0	d
6	Asthma/bronchitis		9	23	Loss of consciou			0
7	Blood disorder		⊌′	24	Psychiatric proble			3
8	Diabetes	D		25	Depression	LIIIS		S.
9	Thyroid problem		E.	26	Attempted suicid			ω.
10	Digestive disorder	0	3	27		e		3
11	Kidney problem	0	ď		Loss of memory			
12		П	Ø/	28	Balance problem			2
13	Skin problem		2	29	Severe headache	10000		3
100	Allergies			30	Ear/nose/throat			B
14	Infectious/contagious diseases		8	31	Restricted mobili	ty		1
15	Hernia			32	Back problems			1
16	Genital disorders				Amputation			8
17	Pregnancy the above questions were answere		MA.	34	Fractures/disloca	tions "		
35							_	
36 37	Have you ever been hospitalised? Have you ever been declared unfit	for sea duty				35		8
36 37 38	Have you ever been declared unfit Has your medical certificate ever t	for sea duty been restricte	ed or revoked		000000	22		8
36 37 38 39	Have you ever been declared unfit Has your medical certificate ever t Are you aware that you have any r	for sea duty been restricte nedical prob	ed or revoked lems, diseas	es or ill		**		888
36 37 38 39 40	Have you ever been declared unfit Has your medical certificate ever t Are you aware that you have any r Do you feel healthy and fit to p	for sea duty been restricted medical prob erform the	ed or revoked lems, diseas	es or ill		upation?		9889
36 37 38 39 40 41	Have you ever been declared unfit Has your medical certificate ever the Are you aware that you have any roon you feel healthy and fit to pool and allergic to any medications.	for sea duty been restricted nedical prob erform the cos?	ed or revoked lems, disease duties of you	es or illi design	nated position/occ	upation?		888
36 37 38 39 40 41	Have you ever been declared unfit Has your medical certificate ever the Are you aware that you have any roon you feel healthy and fit to pool and allergic to any medications.	for sea duty been restricted nedical prob erform the cos?	ed or revoked lems, diseas	es or illi design	nated position/occ	upation?		988
36 37 38 39 40	Have you ever been declared unfit Has your medical certificate ever to Are you aware that you have any rough Do you feel healthy and fit to power and allergic to any medication onto:	for sea duty seen restricte nedical prob erform the cos?	ed or revoked lems, disease duties of your	es or iller design	nated position/occ	upation?	0 0 0 \$ 0	90898
36 37 38 39 40 41 Commer	Have you ever been declared unfit Has your medical certificate ever the Are you aware that you have any report to you feel healthy and fit to perform Are you allergic to any medications. Are you taking any non-prescription	for sea duty been restricte nedical prob erform the c s? * IT FOR D	ed or revoked lems, disease duties of your	ons?	nated position/occ	upation?		988
36 37 38 39 40 41 Commer	Have you ever been declared unfit Has your medical certificate ever to Are you aware that you have any rough Do you feel healthy and fit to power and allergic to any medication onto:	for sea duty been restricte nedical prob erform the c s? * IT FOR D	ed or revoked lems, disease duties of your	ons?	nated position/occ	upation?	0 0 0 \$ 0	90898
36 37 38 39 40 41 Commer	Have you ever been declared unfit Has your medical certificate ever the Are you aware that you have any report to you feel healthy and fit to perform Are you allergic to any medications. Are you taking any non-prescription	for sea duty been restricte nedical prob erform the c s? * IT FOR D	ed or revoked lems, disease duties of your	ons?	nated position/occ	upation?	0 0 0 \$ 0	90898
36 37 38 39 40 41 Commer 42 f yes, pl	Have you ever been declared unfit Has your medical certificate ever the Are you aware that you have any report to any medications and the policy of the Are you allergic to any medications and the your taking any non-prescription lease list the medications taken and	for sea duty been restricte nedical prob erform the cos? IT FOR D n or prescrip I the purpose	ed or revoked lems, disease duties of your UTY ON B ption medicati e(s) and dosa	OARI OARI ons?	O SHIP		0 0 0 \$ 0	कि विवर्ध
36 37 38 39 40 41 Commer 42 f yes, pl	Have you ever been declared unfit Has your medical certificate ever the Are you aware that you have any report to any medications and fit to perform the area of the performance of the	for sea duty been restricte nedical prob erform the co s? IT FOR D n or prescrip I the purpose	ed or revoked lems, disease duties of your UTY ON B ption medicati e(s) and dosa	OARI ons? age(s)	D SHIP	ls, health institution	as and public author	S S S S S S S S S S S S S S S S S S S
36 37 38 39 40 41 Commer 42 f yes, pl	Have you ever been declared unfit Has your medical certificate ever to Are you aware that you have any root Do you feel healthy and fit to pour Are you allergic to any medications. Are you taking any non-prescription lease list the medications taken and authorize the release of all my previous Malana (approved medical pour lease).	for sea duty been restricte nedical prob erform the co s? */ IT FOR D n or prescrip I the purpose vious medica ractioner) I s	ed or revoked lems, disease duties of your UTY ON B patient medication medication medication and dosa all records from the re	OARI ons? age(s)	D SHIP	ls, health institution	as and public author	by purities
36 37 38 39 40 41 Commer 42 f yes, pl	Have you ever been declared unfit Has your medical certificate ever the Are you aware that you have any report to any medications and fit to perform the area of the performance of the	for sea duty been restricte nedical prob erform the co s? */ IT FOR D n or prescrip I the purpose vious medica ractioner) I s	ed or revoked lems, disease duties of your UTY ON B patient medication medication medication and dosa all records from the re	OARI ons? age(s)	D SHIP	ls, health institution	as and public author	by parties
36 37 38 39 40 41 Commer 42 f yes, pl	Have you ever been declared unfit Has your medical certificate ever to Are you aware that you have any root Do you feel healthy and fit to pour Are you allergic to any medications. Are you taking any non-prescription lease list the medications taken and authorize the release of all my previous Malana (approved medical pour lease).	for sea duty been restricte nedical prob erform the co s? */ IT FOR D n or prescrip I the purpose vious medica ractioner) I s	ed or revoked lems, disease duties of your UTY ON B patient medication medication medication and dosa all records from the re	OARI ons? age(s)	D SHIP	ls, health institution	as and public author	by parties
36 37 38 39 40 41 Commer 42 f yes, pl	Have you ever been declared unfit Has your medical certificate ever the Are you aware that you have any in Do you feel healthy and fit to put Are you allergic to any medications. Are you taking any non-prescription lease list the medications taken and authorize the release of all my previous fir Md. Raihan (approved medical put form my employment, benefits for the source of th	for sea duty been restricte nedical prob erform the co s? */ IT FOR D n or prescrip I the purpose vious medica ractioner) I s	ed or revoked lems, disease duties of your UTY ON B patient medication medication medication and dosa all records from the re	OARI ons? age(s)	D SHIP	ls, health institution	as and public author	by parties
36 37 38 39 40 41 Commer 42 f yes, pl	Have you ever been declared unfit Has your medical certificate ever the Are you aware that you have any in Do you feel healthy and fit to put Are you allergic to any medications. Are you taking any non-prescription lease list the medications taken and authorize the release of all my previous medical programment. Signature of Seafarer	for sea duty been restricte nedical prob erform the co s? */ IT FOR D n or prescrip I the purpose vious medica ractioner) I s	ed or revoked lems, disease duties of your UTY ON B patient medication medication medication and dosa all records from the re	OARI ons? age(s)	D SHIP	ls, health institution	as and public author	b b b b
36 37 38 39 40 41 Commerca 42 f yes, pl	Have you ever been declared unfit Has your medical certificate ever to Are you aware that you have any root Do you feel healthy and fit to poor Are you allergic to any medications that: Are you taking any non-prescription lease list the medications taken and authorize the release of all my previous fir Md. Raihan (approved medical points from my employment, benefits Signature of Seafarer EXAMINATION	for sea duty been restricte nedical prob erform the cos? IT FOR D n or prescrip I the purpose rious medical ractioner) I as and claims	ed or revoked lems, disease duties of your UTY ON B ption medicati e(s) and dosa al records from also certify that	OARI ons? age(s)	SHIP sealth professional istory contained a	ls, health institution bove is true and a	ns and public authory false statement	b b b b
36 37 38 39 40 41 Commer 42 f yes, pl	Have you ever been declared unfit Has your medical certificate ever the Are you aware that you have any in Do you feel healthy and fit to put Are you allergic to any medications. Are you taking any non-prescription lease list the medications taken and authorize the release of all my previous medical programment. Signature of Seafarer	for sea duty been restricte nedical prob erform the co s? */ IT FOR D n or prescrip I the purpose vious medica ractioner) I s	ed or revoked lems, disease duties of your UTY ON B patient medication medication medication and dosa all records from the re	OARI ons? age(s)	SHIP sealth professional istory contained a	ls, health institution	ns and public authory false statement	b b b b
36 37 38 39 40 41 Commercial 42 f yes, plothereby o Dr. M bisqualif	Have you ever been declared unfit Has your medical certificate ever the Are you aware that you have any in Do you feel healthy and fit to put Are you allergic to any medications ints: Are you taking any non-prescription lease list the medications taken and authorize the release of all my previous from my employment, benefits from my employment, benefits Signature of Seafarer EXAMINATION	for sea duty been restricte nedical prob erform the cos? IT FOR D n or prescrip I the purpose rious medical ractioner) I as and claims	ed or revoked olems, disease duties of your vivon Bettien medicaties) and dosa all records from also certify the Blood Presse	OARI OARI ons? ge(s) m any h at my h	D SHIP Dealth professional istory contained a	ls, health institution bove is true and a	ns and public authory false statement	b b b b
36 37 38 39 40 41 Commer 42 f yes, pl	Have you ever been declared unfit Has your medical certificate ever the Are you aware that you have any in Do you feel healthy and fit to put Are you allergic to any medication onts: Are you taking any non-prescription lease list the medications taken and authorize the release of all my previous from my employment, benefits a signature of Seafarer EXAMINATION Hearing by Audiometry	for sea duty peen restricte nedical prob erform the cos? IT FOR D n or prescrip the purpose rious medica ractioner) I as and claims	ed or revoked lems, disease duties of your vivial o	OARI ons? ons any hat my h	D SHIP Dealth professional istory contained a	ls, health institution bove is true and all Diastolic 20 M	ns and public authory false statement	b b b b
36 37 38 39 40 41 Commer 42 f yes, pl hereby o Dr. M isqualif	Have you ever been declared unfit Has your medical certificate ever the Are you aware that you have any report Do you feel healthy and fit to perform the Are you allergic to any medications. Are you taking any non-prescription lease list the medications taken and authorize the release of all my previous fir Md. Raihan (approved medical programment) was authorized the release of all my previous fir Md. Raihan (approved medical programment) was authorized the release of all my previous fir Md. Raihan (approved medical programment). Signature of Seafarer EXAMINATION Hearing by Audiometry Adequate Inadequate	for sea duty been restricte nedical prob erform the cos? IT FOR D n or prescrip I the purpose rious medical ractioner) I as and claims	ed or revoked lems, disease duties of your british medicati e(s) and dosa al records from also certify the Blood Pressi Audiometi 1000 200	OARI ons? ige(s) in any h at my h	D SHIP Dealth professional istory contained a stolic- 10 mm.	Is, health institution bove is true and a Diastolic 20 Ming by Whisper Tolequate	ns and public authorny false statement	S S S S S S S S S S S S S S S S S S S
36 37 38 39 40 41 Commercial 42 yes, plothereby Dr. Misqualif	Have you ever been declared unfit Has your medical certificate ever the Are you aware that you have any in Do you feel healthy and fit to put Are you allergic to any medication onts: Are you taking any non-prescription lease list the medications taken and authorize the release of all my previous from my employment, benefits a signature of Seafarer EXAMINATION Hearing by Audiometry	for sea duty peen restricte nedical prob erform the cos? IT FOR D n or prescrip the purpose rious medica ractioner) I as and claims	ed or revoked lems, disease duties of your vivial o	OARI ons? ige(s) in any h at my h	D SHIP Dealth professional istory contained a stolic- 10 mm.	ls, health institution bove is true and all Diastolic 20 M	ns and public authorny false statement	S S S S S S S S S S S S S S S S S S S

-	11-	Vis naided	ual acuity	Δ:	ded		-	_		Visual fie	elds
	Right eye	Left eye	Righ	it eye		eft eye	-		Norm	al	Defective
Distant	6/6		C	-			Right	eye	V		
Near	1						Left e		V		and the state of the state of
Visual acuity me							WES /	NO			
Colour vision as Date of last colo				0.7	JAN		☐ Doubt	ful	□ Det	fective	
											-
Disado			Normal	Abnor		Medes	22 502 X 2 20			Non	N
Head Sinuses, nose, t	broat		, वृष्ट्रद्रुष्ठ के			2070225	se veins lor (inc. podel	(nulono)			
Mouth/teeth	illoat		1				lar (inc. pedal	20 20		i.	
						11.271533	nen and visce	ra		L.	
Ears (general)	20000		2			Hemia					
Tympanic memb	brane						not rectal exa	im)		Ų	
Eyes						G-U sy				U	
Opthalmoscopy						100000000000000000000000000000000000000	and lower ext			E	
Pupils			3			7 - 5 - 7 - 7 - 7 - 7	(C/S, T/S and			L.	
Eye movement							logic (full brief	1)			
Lungs and ches			DY.			Psych					, o
Breast examinat	tion		\$PIN				al appearance	е		9	_
Heart			ы		8	Skin				4	i 🗆
ESULTS OF ANO	CILLARY E	XAMINATION	IS								
Chest X-Ray		MADO		EMICAL	(LIVE	R FUNC	TION TEST)	Marijuana	3	Positiv	Negative
ECG		MAN	BILIRUBIN		T	0	<	Alcohol T			ve ⊟ Negative
7-1-1-	OOD R/E	1110	SGPT			N	15	URINE R	7.7.		NAS
DC(differential c		NHI	SGOT	_		120	_	O'MILL IN		THERS	1020
HAEMOGLOBIN		16.0		DUC M	ND AL	COHOL	TEST	HBsAg			iv 2 Nonreacti
ESR (WESTER)		000	Morphine	KUG A			Negative	HIV / AID	C Tost		
	GKEN) 2	2								I I I DECESSION	iv El Nonreactiv
			A same bottom	Alexander .					3 1631		77 11 1
	2LUCOSE	2740	Amphetam		□ F	ositive E	Negative	VDRL			iv 🛘 Nonreacti
BLOOD G	SLUCOSE		Phencyclid	line	□ P	ositive E	Negative Negative	VDRL Blood Typ	oe .	□ React	Nonreacti
BLOOD G RANDOM	SLUCOSE		Phencyclid Barbiturate	line		ositive E ositive E	Negative Negative Negative	VDRL Blood Typ Psycholo	oe gical Exam	React	Nonreacti
BLOOD G RANDOM	SLUCOSE		Phencyclid	line		ositive E ositive E	Negative Negative	VDRL Blood Typ Psycholo	oe .	React	Nonreacti
RANDOM HBA1C reby I declare tha	at I am in k	LEVEL 5.2 5.1 /	Phencyclid Barbiturate Cocaine	ine es of the F	Physical D MO	Positive Pos	Negative Negative Negative Negative ations:	VDRL Blood Typ Psycholo Others(K	oe gical Exam	React	JAN 2023
BLOOD G RANDOM HBA1C reby I declare that	at I am in k	LÉVEL	Phencyclid Barbiturate Cocaine	ine es of the F	Physical D MO	Positive Pos	Negative Negative Negative Negative ations:	VDRL Blood Typ Psycholo Others(K	oe gical Exam	React	190
BLOOD G RANDOM HBA1C	er less for seexaminee's	nowledge of treervice at sea:	Phencyclid Barbiturate Cocaine ne contents	of the F AHME	Physical Phy	Positive Pos	Negative Negative Negative Negative ations: MORSHED eafarer	VDRL Blood Typ Psycholo Others(K) ORIN Not fi	oe gical Exam UB Ultraso	0 2	JAN 2023 Date
BLOOD G RANDOM HBA1C eby I declare tha nature of Seafare sessment of fitn the basis of the e	er less for seexaminee's	nowledge of treervice at sea:	Phencyclid Barbiturate Cocaine ne contents claration, my	of the F AHME	Physical Phy	Positive Pos	Negative Negative Negative Negative ations: MORSHED eafarer	VDRL Blood Typ Psycholo Others(K) ORIN Not fi Caterin	pe gical Exam UB Ultraso sults record	0 2	JAN 2023 Date
BLOOD G RANDOM HBA1C eby I declare that nature of Seafare sessment of fitn the basis of the e minee medically:	er less for seexaminee's	nowledge of treervice at sea:	Phencyclid Barbiturate Cocaine ne contents claration, my	of the F AHME	Physical Phy	Positive Pos	Negative Negative Negative Negative ations: MORSHED eafarer	VDRL Blood Typ Psycholo Others(K) ORIN Not fi	pe gical Exam UB Ultraso sults record t for lookou	0 2	JAN 2023 Date I declare the Other services
BLOOD G RANDOM HBA1C reby I declare tha nature of Seafare sessment of fitn the basis of the e	er ness for se examinee's	nowledge of treervice at sea:	Phencyclid Barbiturate Cocaine ne contents claration, my for lookout of service	of the F AHME	Physical Phy	Positive Pos	Negative Negative Negative Negative ations: MORSHED eafarer	VDRL Blood Typ Psycholo Others(K) ORIN Not fi	pe gical Exam UB Ultrasor sults record t for lookor	0 2	JAN 2023 Date I declare the
BLOOD G RANDOM HBA1C reby I declare that nature of Seafare sessment of fith the basis of the examinee medically: int the Seafarer free that langer the health scribe restrictions	Without refrom any nof other p	nowledge of the price at sea: s personal decidence at sea: s personal deci	Phencyclid Barbiturate Cocaine The contents The	of the F AHME y clinica duties	Physical Phy	Positive Pos	Negative Negative Negative Negative ations: MORSHED eafarer nd the diagno	VDRL Blood Typ Psycholo Others(K) ORIN Stic test res Not fi	pe gical Exam UB Ultrasor sults record t for lookor	0 2 ed above,	JAN 2023 Date I declare the Other services
BLOOD G RANDOM HBA1C reby I declare that nature of Seafare sessment of fith the basis of the eximinee medically: int the Seafarer free that langer the health scribe restrictions ion taken by medically.	Without refrom any nof other p	nowledge of the revice at sea: s personal decircles Pit Deck estrictions nedical conditions ersons on boare ecific position, iner (e.g., refe	Phencyclid Barbiturate Cocaine The contents The	of the F AHME y clinica duties	Physical Phy	Positive Pos	Negative Negative Negative Negative Negative ations: MORSHED eafarer Ind the diagno	VDRL Blood Typ Psycholo Others(K) ORIN Stic test res Not fi	pe gical Exam UB Ultrasor sults record t for lookor	0 2 ed above,	JAN 2023 Date I declare the Other services
BLOOD G RANDOM HBA1C reby I declare that nature of Seafare sessment of fith the basis of the c minee medically: it ne Seafarer free t langer the health scribe restrictions	Without refrom any nof other p	nowledge of the price at sea: s personal decidence at sea: s personal deci	Phencyclid Barbiturate Cocaine The contents The	of the F AHME y clinica duties	Physical Phy	Positive Pos	Negative Negative Negative Negative Negative ations: MORSHED eafarer Ind the diagno	VDRL Blood Typ Psycholo Others(K) ORIN Stic test res Not fi	pe gical Exam UB Ultrasor sults record t for lookor g service	0 2 ed above,	JAN 2023 Date I declare the Other services
BLOOD G RANDOM HBA1C reby I declare that nature of Seafare sessment of fith the basis of the eximinee medically: int the Seafarer free that langer the health scribe restrictions ion taken by medically.	Without refrom any nof other p	nowledge of the revice at sea: s personal decircles Pit Deck estrictions nedical conditions ersons on boare ecific position, iner (e.g., refe	Phencyclid Barbiturate Cocaine The contents The	of the F AHME y clinica duties	Physical Phy	Positive Pos	Negative Negative Negative Negative Negative ations: MORSHED eafarer Ind the diagno vice estrictions vice at sea or	VDRL Blood Typ Psycholo Others(K) ORIN Stic test res Not fi	pe gical Exam UB Ultrasor sults record t for lookor g service	0 2 ed above,	JAN 2023 Date I declare the Other services
BLOOD G RANDOM HBA1C reby I declare that nature of Seafare sessment of fith the basis of the eximinee medically: int the Seafarer free that langer the health scribe restrictions ion taken by medically.	Without refrom any nof other p	nowledge of the revice at sea: s personal decircles Pit Deck estrictions nedical conditions ersons on boare ecific position, iner (e.g., refe	Phencyclid Barbiturate Cocaine	of the F AHME y clinica duties be agg	Physical Phy	Positive Pos	Negative Negative Negative Negative Negative ations: MORSHED eafarer Ind the diagno vice estrictions vice at sea or	VDRL Blood Typ Psycholo Others(K) ORIN Stic test res Not fi Caterin to render th	pe gical Exam UB Ultrasor sults record t for lookor g service	0 2 ed above,	JAN 2023 Date I declare the Other services





Id No : 0016

Date: 02-Jan-2023

D.Date: 02-Jan-2023

Patient's Name: MOAHMED MOSTAQUE MORSHED ORINHAMM#Age: 27Y 11M 12

Gender: Male

Specimen : Blood

Doctor Name : Dr. Mir Md. Raihan MBBS,(DU),CCD(BIRDEM),PGT(Eye),DFM

CDC NO: C/O/9299

Haematology Report

(Relevant estimations were carried out by Mythic-One Auto Haematology Analy

Differential WBC Count (DC) Neutrophils	16.0 gm/dl 07 mm/1st hr 9,500 /cumm	M:13-18 gm/dl. F:11.5-16.5 gm/dl. Child:10-13 gm/dl. Infant: (One year):8-10 gm/dl. Male:0-10, F:0-20 mm/1st hr. Adult: 4000 - 11000/cumm. Children: 5,000-15,000/cumm Infant(One Year):	
Total WBC Count(TC) Differential WBC Count (DC) Neutrophils Lymphocytes		Adult: 4000 - 11000/cumm. Children: 5,000-15,000/cumm Infant(One Year):	
Neutrophils		Infant(One Year):	116
Neutrophils		D URBERS DRUZCHOOO	A. altho
SALES OF SALES DESCRIPTION		6,000-18,000/cumm	phillips of the state of the st
Lymphocytes	68 %	Child: 25-66 %, Adult: 40-75 %	
	28 %	Child: 52-62 %, Adult: 20-50 %	
Monocytes	02 %	Child: 03-07 %, Adult: 02-10 %	WBCCURVE
Eosinophils	02 %	Child: 01-03 %, Adult: 01-06 %	
Basophils	00 %	Adult: 00-01 %	6
Total Cir. Eosinophils	190 /cumm	50-450/cumm	1
Total RBC Count	5.65 m/ul	M: 4.5-6.5, F:3.8-5.8 m/ul	111
HCT/PCV	46.8 %	M: 40-54%, F:37-47%	(M)
MCV	82.8 fL	76 - 94 fL	
MCH	29.9 pg	27 - 32 pg	.000
MCHC	36.1 g/dL	29 - 34 g/dL	RBCCURVE
RDW	13.0 %	11-16%	
PDW	15.7 fL	35 - 56 fl	dilla.
Total Platelete Count (PC)	1,98,000 /cumm	150,000-450,000/cumm	All la.
MPV	11.1 fL	7.0 - 11.0 fL	All IIIA.
PCT	0.168 %	0.1 - 0.%	

PLT CURVE

Checked By Medical Technologist

Dr. Sumaiya Khatun

MBBS,MD(Gold Medalist) (BSMMU) Associate Professor Dept. Of Microbiology East West Medical College & Hospital.



radical	hospitals@val	had com www.r	adicalhospital com
1 4 4 1 5 4 1	nosultais wa	HUU GUIII. WWW.I	anicamospital com

Bill No	DIA23010016	Received Date	02/01/2023
Patient's Name	AHMED MOSTAQUE MORSHED ORIN	The served Butte	02/01/2025
Patient's Age	27Y 11M 12	Patient's Sex	Male
Ref. by	Dr. Mir Md. Raihan MBBS,(DU),CCD(BIRDEM)	,PGT(Eye),DFM	CDC NO:C/O/ 9299
Sample	BLOOD		

BIOCHEMISTRY REPORT

Test Name	Result	ReferenceRange
Blood Sugar Random (RBS)	5.2 mmol/L	<7.8 mmol/L
HbA1C	5.01 %	4.2 - 6.7 %
Serum Creatinine Serum AST (SGOT)	1.1 mg/dl 18 U/L	0.4 - 1.3 mg/dl Up to 37 U/L

Lipid profile

Serum Cholesterol	157 mg/dl	up to 200 mg/dl
SerumTriglyceride	144 mg/dl	50 -150 mg/dl
Serum HDL- Cholesterol	42 mg/dl	>35 mg/dl
Serum LDL- Cholesterol	55 mg/dl	<130 mg/dl

REMARKS (IF ANY)

IN VIEW OF THE LIVER FUNCTION TEST RESULT, HIS BLOOD IS FREE FROM TOXIC EFFECT OF CHEMICALS.

Checked By

Medical Technologist, Radical Hospitals Atd. Uttara, Dhaka Dr. Sumaiya Khatun MBBS, MD (Microbiology) Assistant Professor Dept. of Microbiology East West Medical College and Hospital radical_hospitals@yahoo.com, www.radicalhospital.com



Bill No	DIA23010016	Received Date	02/01/2023
Patient's Name	AHMED MOSTAQUE MORSHED ORIN	L	-
Patient's Age	27Y 11M 12	Patient's Sex	Male
Ref. by	Dr. Mir Md. Raihan MBBS,(DU),CCD(BIRDEM)	L),PGT(Eye),DFM	CDC NO:C/O/ 9299
Sample	BLOOD		

SEROLOGYCAL REPORT

Test NameResult

HIV 1 & 2 (Method : (ICT)	Negative
VDRL	Non-Reactive

Checked By

Medical Technologist, Radical Hospitals Ltd. and Hospital Dr. Sumaiya Khatun MBBS, MD (Microbiology) Assistant Professor Dept. of Microbiology East West Medical College





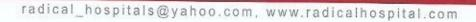

Bill No	DIA23010016	Received Date	02/01/2023
Patient's Name	AHMED MOSTAQUE MORSHED ORIN		300000000000000000000000000000000000000
Patient's Age	27Y 11M 12	Patient's Sex	Male
Ref. by	Dr. Mir Md. Raihan MBBS,(DU),CCD(BIRDEM),PGT(Eye),DFM	CDC NO:C/O/ 9299
Sample	URINE		

URINE ROUTINE EXAMINATION

PHYSICAL EXAMINATIONMICROSCOPIC EXAMINATION

Quantity	Sufficient	CELLS / HPF	
Colo	Straw	RBC	Nil
Appearance	Clear	Pus Cells	1-2/HPF
Sediment	Nil	Epithelial	1-2/HPF

CHEMICAL EXAMINATIONCASTS / LPF

Reaction	Acidic	RBC	Nil
Albumin	NIL	WBC	Nil
Sugar	NIL	Epithelial	Nil
Ex.Phosphate	Nil	Granular	Nil
		Hyaline	Nil

ON REQUESTCRYSTALS & OTHERS

Bile Salt	Not Done	Urates	Nil
Bile Pigment	Not Done	Uric Acid	Nil
Ketones	Not Done	Calcium oxalate	Nil
Urobilinogen	Not Done	Amor. Phos	Nil
B.J. Protein	Not Done	Hippurate crystal	NIL

Checked By

Medical Technologis Radical Hospitals Ltd. Dr. Sumai y Khatun MBBS, MD (Microbiology) Associate Professor Dept. of Microbiology East West Medical College and Hospital



radical hospitals@yahoo.com, www.radicalhospital.com

Test Name

Bill No	DIA23010016	Received Date	02/01/2023
Patient's Name	AHMED MOSTAQUE MORSHED ORIN		
Patient's Age	27Y 11M 12	Patient's Sex	Male
Ref. by	Dr. Mir Md. Raihan MBBS,(DU),CCD(BIRDEM),PGT(Eye),DFM		CDC NO:C/O/ 9299
Sample	URINE		

Result

DRUG ABUSE TEST

METHOD: Immunochromatographic Assay (Rapid one Step Test)

Cocaine	Negative
Morphine	Negative
Marijuana	Negative
Barbiturates	Negative
Amphetamines	Negative
Phencyclidine	Negative
Alcohol	Negative
Benzodiazepines	Negative
Methadone	Negative
Propoxyphene	Negative

Checked By

Medical Technologis Radical Hospitals Ltd. Dr. Sumaiya Khatun MBBS, MD (Microbiology) Associate Professor Dept. of Microbiology East West Medical College and Hospital

OPINION



radical_hospitals@yahoo.com, www.radicalhospital.com

REF: MT. QUEEN OF DORIA

DATE: 02/01/2023

M/S. HAQUE & SONS LTD. RUMMANA HAQUE TOWER 1267/A, GOSHAIL DANGA AGRABAD C/A, CHITTAGONG.

EYE EXAMINATION REPORT

NAME: AHMED MOSTAQUE MORSHED ORIN RANK: 4TH ENG CDC NO:C/O/9299

VISUAL ACUITY: RIGHT LEFT

LOCAL

UNAIDED

AIDED

COLOUR VISION: NORMAL / BLIND

UNFIT / FIT FOR EMPLOYMENT ON BOARD

Dr. Mir Md. Raihan MBBS, PGT (Ophthalmology) Assistant Registrar (EX)

East west Medical College & Hospital



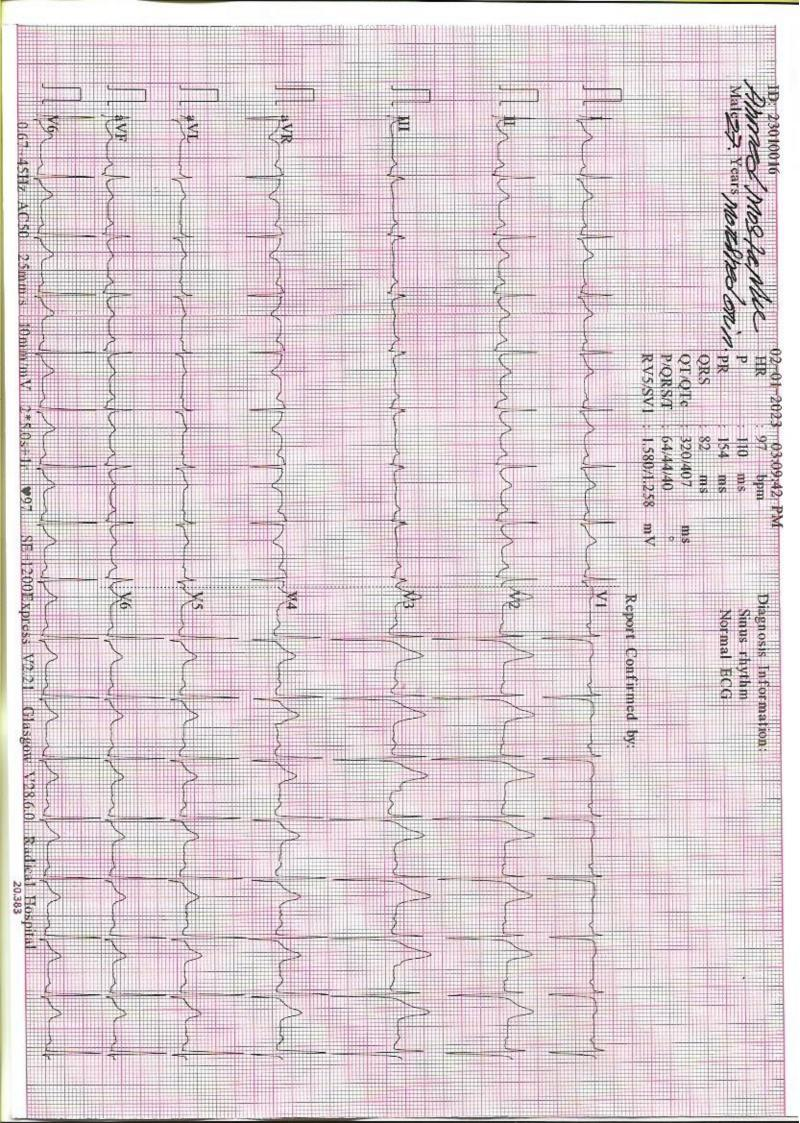

radical_hospitals@yahoo.com, www.radicalhospital.com

DEPARTMENT OF RADIOLOGY & IMAGING

ID. No.

23010016

Receive:02/01/2023

Print: 02/01/2023

Patient's Name

AHMED MOSTAQUE MORSHED ORIN

Age

27 Yrs

Sex

M

Refd. by

Dr. Mir Md. Raihan MBBS,(DU),CCD(BIRDEM),PGT(Eye),DFM

X-RAY OF CHEST (DIGITAL)

Diaphragm

Both hemidiaphragm are normal in position.

C-P angles are clear.

Heart

Normal in T.D.

Lung

Lung fields are clear.

Bony thorax

Reveals no abnormality.

Comments

: Normal chest skiagram.

Prof. Dr. Md. Mojibor Rahman

MBBS. DMRD (Radiology & Imaging) Head of the Department (Radiology & Imaging) Sylhet Women's Medical COllege Hospital





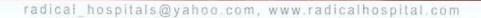

Patient ID	23010016	Voucher No	
Test Name	USG OF WHOLE ABDOMEN	Delivery Date	02/01/2023
Patient Name	AHMED MOSTAQUE MORSHED ORIN		
Age	27 YRS	Sex	Male
Refd. By	Dr. Mir Md. Raihan MBBS,(DU),CCD(BIRDEM),PGT(Eye),DFM		

THANK YOU FOR THE COURTESY OF THIS REFERRAL

LIVER: Normal in size 13.8cm, regular in shape and normal position. The echogenicity of the parenchyma is normal. Intrahepatic biliary channel are not dilated. No focal lesion is seen.

GALL BLADDER: Normal size regular in shape. Lumen is normal. Wall thickens is normal.

No echogenic structure is seen within lumen. CBD is not dilated.

PANCREASE: - Normal size regular in shape. Echogenecity is homogenous. PD not dilated.

SPLEEN: Is normal in size (10.6X4.1)cm and uniform in echo-texture.

BOTH KIDNEYS: - Are normal in size RK-10.3cm, LK-11.4cm regular in shape. The cortical echogenicity are normal with clear cortico—medullar differentiation. The cortical thicknesses are normal. The renal sinus shows normal echogenicity and thickness.

P-C systems are not dilated.

URINARY BLADDER: Is well filled. Wall thickness is normal. No intravesicle lesion is seen
PROSTATE: Normal in size and volume is 10.5cc, regular in shape. Echogenicity is homogenous.
No area of calcification is seen.

201.2023

IMPRESSION: Normal Study.

Sonologist

Dr. Asma Ahmed MBBS,CMU,DMU

PGT(Gynae & obs) Advanced Training in TVS

Ahmod Mostogue mornhad oren Date of birth 210111395 This is to certify that Sex whose signature follows as on the date indicated been vaccinated or revaccinated against Cholera Date Signature and Professional Approved Stamp status of vaccinator DR. M. AYUBUR RAHMAN M.B.B.S; P.G.T (Medicine) Taher Chamber 10, Agrabad C/A, Chittagong Regn. No. A-11820 DR. M. AYUBUR RAHMAN M.B.B.S; P.G.T (Medicine) Taher Chamber 10, Agrabed C/A, Chittagong. Regn. No. A-11820 3 18 11 MBBS (0U), DPM, CCD (Birdem), PGT (Ophth) BMDC A-55144, MMC-BGD-016 DG Shipping Bangladesh Approved General Physician Radicel Hospitale Limited 3 Avenue Uttare, Dhaka 5 DR. MAR. MD. RAIHAN MBBS (DU), DFM, CCD (Birdem), PGT (Ophth) **Jorenue** Utima, Dhaka BMDC A-55144, MMC-BGD-016 DG Shipping Bangladesh Approved General Physician ANGLAD Radical Hospitals Limited 8 MD. RAIHAN MBBS (DU), DFM, CCD (Birdem), PGT (Oghth) BMDC A-55144, MMC-BGD-016 DG Shipping Bangladesh Approved General Physician Radical Hospitals Limited Continued overleaf Suite our erso

INTERNATIONAL CERTIFICATE OF VACCINATION OR REVACCINATION