

PEME – Clinic Selection Worldwide

Medical Examination Record – page 1 of 2

Numbers in brackets (2) refer to EXPLANATORY NOTES



LAST NAME POLASH	FIRST NAME MD.	MIDDLE INITIAL ABU HASNAT	SEX MALE	AGE 35 Y	DATE OF BIRTH 21 FEB 1988
CIVIL STATUS MARRIED	PASSPORT NO. EE 0447307	JOB APPLIED FOR 3RD. /OFF.		MANNING AGENT ASP OMERA	
PRESENT MAILING ADDRESS VILL: DHONTALA, MASTER PARA P.O: SETABGANJ, P.S: BOCHAGANJ DIST: DINAJPUR					TEL. NO. 01717290711
HEIGHT (2) m 166cm. ins	WEIGHT (3) lbs kgs 73	PULSE 78 /min reg irr	BODY BUILD (4) SS MS LS OW	CHEST: INSP (5) 43 CHEST: EXP 41 ABD GIRTH (6) 44	ins ins ins
VISUAL ACUITY UNCORRECTED CORRECTED	FAR VISION L 6/6 R 6/6 L R		NEAR VISION L N5 R N5 L R		COLOUR VISION (7) Normal CLARITY OF SPEECH Normal
DENTAL UPPER 8 7 6 5 4 3 2 1 - L 1 2 3 4 5 6 7 8 LOWER 8 7 6 5 4 3 2 1 - L 1 2 3 4 5 6 7 8			CHEST X-RAY PA ☒ AP ☐ X Ray No. Normal NEGATIVE POSITIVE		
			BLOOD TYPE: B+ve BLOOD PRESSURE: 120/80 mmHg (14) (20) (21)		

FAMILY HISTORY

	Present Age	Present state of health	Age at death	Cause of death
Father	68 Y	GOOD		
Mother	58 Y	GOOD		
Brother/	1			
	2			
	3			
Sister/s	1	GOOD		
	2			
	3			

MEDICAL HISTORY (8) - Has applicant suffered from, or been told they have (or had) any of the following conditions:

1. Asthma or wheezing	YES ☒ NO ☒	12. Nose bleeding	YES ☒ NO ☒	22. Swelling of feet	YES ☒ NO ☒
2. Bronchitis	YES ☒ NO ☒	13. Hearing problems	YES ☒ NO ☒	23. Fainting attacks	YES ☒ NO ☒
3. Pleurisy	YES ☒ NO ☒	14. Rheumatic fever	YES ☒ NO ☒	24. Migraine	YES ☒ NO ☒
4. Tuberculosis	YES ☒ NO ☒	15. High blood pressure	YES ☒ NO ☒	25. Blackouts	YES ☒ NO ☒
5. Pneumonia	YES ☒ NO ☒	16. Heart attack	YES ☒ NO ☒	26. Fits	YES ☒ NO ☒
6. Coughed up blood	YES ☒ NO ☒	17. Chest pain	YES ☒ NO ☒	27. Epilepsy	YES ☒ NO ☒
7. Shortness of breath	YES ☒ NO ☒	18. Palpitations	YES ☒ NO ☒	28. Muscular weakness	YES ☒ NO ☒
8. Other chest complaints	YES ☒ NO ☒	19. Poor circulation	YES ☒ NO ☒	29. Paralysis	YES ☒ NO ☒
9. Sinus trouble	YES ☒ NO ☒	20. Other infections of the heart or circulatory system	YES ☒ NO ☒	30. Stroke	YES ☒ NO ☒
10. Frequent colds	YES ☒ NO ☒			31. T.I.A.	YES ☒ NO ☒
11. Ear infections	YES ☒ NO ☒	21. Varicose veins	YES ☒ NO ☒	32. Tingling	YES ☒ NO ☒

I hereby permit the undersigned physician to furnish such information the company may need pertaining to my health status and other personal medical findings and do hereby release them from any and all legal responsibility by doing so. I also certify that my medical history contained above, is true and any false statements will disqualify me from my employment, benefits and claims.

Signature Examiner

[Signature]

Candidate **MD. Abu Hasnat Blash**

Name of employer **ASP OMERA**

The North of England P&I Association. The Quayside, Newcastle upon Tyne, NE1 3DU, UK

Telephone: +44 191 2325221 Facsimile: +44 191 261 0540 Email: PEME@nepia.com www.nepia.com

Copyright © North of England P&I Association Limited 2018

DR. MIR. MD. RAIHAN
MBBS (DU), DFM, CCD (Birdem), PGT (Ophth)
BMDC A-55144, MMC-BGD-016
DG Shipp.ng Bangladesh Approved
General Physician
Radical Hospitals Limited.

04.2020.0065



14

PEME – Clinic Selection Worldwide

Medical Examination Record - page 2 of 2

Page 2 of 2 for:

LAST NAME POLASH	FIRST NAME MD.	MIDDLE INITIAL ABU HASNAT
----------------------------	--------------------------	-------------------------------------

SYSTEMIC EXAMINATION (9)					
	NORMAL	FINDINGS		NORMAL	FINDINGS
1. Skin	YES/NO		11. Heart	YES/NO	
2. Head, neck, scalp	YES/NO		12. Abdomen	YES/NO	
3. Eyes - external	YES/NO		13. Back	YES/NO	
4. Pupils, ophthalmoscopic	YES/NO		14. Anus - rectum	YES/NO	
5. Ears	YES/NO		15. G - U system	YES/NO	
6. Nose - sinuses	YES/NO		16. Inguinals, genitals	YES/NO	
7. Mouth - throat	YES/NO		17. Reflexes	YES/NO	
8. Neck, L. N. thyroid	YES/NO		18. Extremities	YES/NO	
9. Chest - breast - axilla	YES/NO		19. Dental (teeth)	YES/NO	
10. Lungs	YES/NO		20. Surgical Operations	YES/NO	

AUDIOGRAM		500	1000	2000	4000	6000	8000
Right Ear	KhZ	20	20	20			
	JB						
Left Ear	KhZ	20	20	20			
	JB						

LUNG FUNCTION TESTS	
FEV 1	3.65
FEV 2	2.1
PEFR	8.65

STANDARD EXAMINATION	
1	Chest X-Ray (14x17) (10)
2	Complete Blood count (13)
3	Routine Urinalysis (11)
4	Routine Fecalalysis
5	Blood Typing
6	Dental Check-up
7	Optical Check-up
8	Complete P.E. & History (12) (15) (22)
9	Psychological Examination

ADDITIONAL EXAMINATION	
10	Lipid Profile
	Triglycerides (19)
	Cholesterol (16)
	HDL (17)
	LDL (18)
11	Liver Profile
	Total Bilirubin
	SGOT
	SGPT
	GGTP
12	Kidney Function Test
	BUN
	Creatinine
	Total Protein
13	Others
	Fasting Blood Sugar (24)
	HIV 1 & HIV 2
	Audiometry
	Ishihara
14	Pulmonary Function Test
	VDRL Screening
	ECG
15	Hepa A
	Hepa B Antigen Test
	Hepa C
	Stress Test (if applicable)
	Cardio Profile (if applicable)

It is recommended that the seafarer is given anti-malarial injections and instructions for the taking of appropriate medication throughout the term of the contract.

The North of England P&I Association. The Quayside, Newcastle upon Tyne, NE1 3DU, UK

Telephone: +44 191 2325221 Facsimile: +44 191 261 0540 Email: PEME@nepia.com www.nepia.com

Copyright © North of England P&I Association Limited 2018





**MEDICAL CERTIFICATE FOR PERSONNEL SERVICE ON BOARD
REPUBLIC OF PANAMA**

SURNAME: POLASH		GIVEN NAME (S): MD. ABU HASNAT	
DATE OF BIRTH: DAY 21 MONTH 02 YEAR 1988		PLACE OF BIRTH CITY DINAJPUR COUNTRY BANGLADESH	SEX MALE ☒ FEMALE ☐
POSITION ON BOARD: MASTER ☐ DECK OFFICER ☒ ENGINEERING OFFICER ☐ RADIO OPERATOR ☐ RATING ☐		MAILING ADDRESS OF APPLICANT: VILL: DHONTALA, MASTER PARA P.O: SETABGANJ P.S: BOCHAGANJ DIST: DINAJPUR	

VISION			COLOR TEST TYPE	HEARING
	WITHOUT GLASSES	WITH GLASSES	☒ BOOK	
RIGHT EYE	6/6	—	☒ LANTERN	RIGHT EAR MM
LEFT EYE	6/6	—	YELLOW MM RED MM	LEFT EAR MM
			GREEN MM BLUE MM	
Confirmation that identification documents were checked at the point of examination: YES ☒ NO ☐				
Hearing meets the standards in STCW Code, Section A-1/9? YES ☐ NO ☐ NOT APLICABLE ☐				
Unaided hearing satisfactory? YES ☒ NO ☐				
Visual acuity meets standards in STCW Code, Section A-1/9? YES ☒ NO ☐				
Colour vision meets standards in STCW Code, Section A-1/9? YES ☒ NO ☐ (the visual test it is required every six years)				
Date of the last colour vision test: (Day/Month/Year) 02 JAN 2023				
Are glasses or contact lenses necessary to meet the required vision standards? YES ☐ NO ☒				
Able for watchkeeping? YES ☒ NO ☐				
Is applicant taking any non-prescription or prescription medications? YES ☐ NO ☒				
Is the seafarer free from any medical condition likely to be aggravated by service at sea or to render the seafarers unfit for such service or to endanger the health of other persons on board? YES ☒ NO ☐				
Hereby I declare that I am in knowledge of the contents of the Physical Examination.				

MD. Abu Hagnet Polash
Signature of Applicant

MD. ABU HASNAT POLASH
Name of Applicant

02 JAN 2023
Date

CIRCLE APPROPRIATE CHOICE: (HE / SHE) IS FOUND TO BE (FIT / NOT FIT) FOR DUTY AS A (MASTER / DECK OFFICER / ENGINEERING OFFICER / RADIO OPERATOR / RATING) (WITHOUT ANY / WITH THE FOLLOWING) RESTRICTIONS:

FIT FOR DUTY ON BOARD SHIP

NAME AND DEGREE OF PHYSICIAN: DR. MIR MD. RAIHAN MBBS, (DU), DFM REG: A-55144	
ADDRESS: RADICAL HOSPITAL LIMITED SECTOR-12, UTTARA, DHAKA-1230	
NAME OF PHYSICIAN'S CERTIFICATING AUTHORITY: DG SHIPPING BANGLADESH	
DATE OF ISSUE PHYSICIAN'S CERTIFICATE: 06-MAY-2014	
SIGNATURE OF PHYSICIAN:	STAMP OF PHYSICIAN:
EXPIRY DATE OF CERTIFICATE: 01 JAN 2025	
DATE: 02 JAN 2023	

This certificate is issued by the Panama Maritime Authority in compliance with the requirements of the STCW Convention, 1978, as amended and the Maritime Labour Convention, 2006.

DR. MIR. MD. RAIHAN
MBBS (DU), DFM, CCD (Birdem), PGT (Ophth)
BMDC A-55144, MMC-BGD-016
DG Shipping Bangladesh Approved
General Physician
Radical Hospitals Limited.

Id No : 23010017 **Date** : 02-Jan-2023 **D.Date** : 02-Jan-2023
Patient's Name : MD ABU HASNAT POLASH **Age** : 35Y 5M 14D **Gender** : Male
Specimen : Blood
Doctor Name : Dr. Mir Md. Raihan MBBS,(DU),CCD(BIRDEM),PGT(Eye),DFM CDC NO :C/O/6468

Haematology Report

(Relevant estimations were carried out by Mythic-One Auto Haematology Analyzer & checked manually)

Parameter Name	Results	Reference Range
Hemoglobin (Hb)	13.5 gm/dl	M:13-18 gm/dl. F:11.5-16.5 gm/dl. Child:10-13 gm/dl.
ESR(Westergreen)	08 mm/1st hr	Infant: (One year):8-10 gm/dl. Male:0-10, F:0-20 mm/1st hr.
Total WBC Count(TC)	8,500 /cumm	Adult: 4000 - 11000/cumm. Children: 5,000-15,000/cumm Infant(One Year): 6,000-18,000/cumm
Differential WBC Count (DC)		
Neutrophils	56 %	Child: 25-66 %, Adult: 40-75 %
Lymphocytes	40 %	Child: 52-62 %, Adult: 20-50 %
Monocytes	02 %	Child: 03-07 %, Adult: 02-10 %
Eosinophils	02 %	Child: 01-03 %, Adult: 01-06 %
Basophils	00 %	Adult: 00-01 %
Total Cir. Eosinophils	170 /cumm	50-450/cumm
Total RBC Count	6.14 m/ul	M: 4.5-6.5, F:3.8-5.8 m/ul
HCT/PCV	37.6 %	M: 40-54%, F:37-47%
MCV	61.2 fL	76 - 94 fL
MCH	22.0 pg	27 - 32 pg
MCHC	35.9 g/dL	29 - 34 g/dL
RDW	16.5 %	11- 16 %
PDW	16.4 fL	35 - 56 fL
Total Platelete Count (PC)	2,16,000 /cumm	150,000-450,000/cumm
MPV	9.8 fL	7.0 - 11.0 fL
PCT	0.212 %	0.1 - 0.2 %
Bleeding Time(BT)	%	10 - 18 %
Cloting Time(CT)	%	0.1- 0.2 %

Checked By
Medical Technologist

Dr. Sumaiya Khatun
MBBS,MD(Gold Medalist) (BSMMU)
Associate Professor
Dept. Of Microbiology
East West Medical College & Hospital.

Bill No	DIA-23010017	Received Date	02/01/2023
Patient's Name	MD ABU HASNAT POLASH		
Patient's Age	35Y 5M 14D	Patient's Sex	Male
Ref. by	Dr. Mir Md. Raihan MBBS,(DU),CCD(BIRDEM),PGT(Eye),DFM CDC NO:C/O/6468		
Sample	BLOOD		

BIOCHEMISTRY REPORT

<u>Test Name</u>	<u>Result</u>	<u>ReferenceRange</u>
Fasting Blood Sugar (FBS)	5.5 mmol/l	4.2 – 6.4 mmol/l
Serum Cholesterol	161 mg/dl	up to 200 mg/dl
Serum Triglyceride	142 mg/dl	50 - 150 mg/dl

RADICAL
HOSPITAL
LIMITED

Checked By

Medical Technologists
Radical Hospitals Ltd.

Dr. Sumaiya Khatun
MBBS, MD (Microbiology)
Associate Professor
Dept. of Microbiology
East West Medical College and Hospital

Bill No	DIA-23010017	Received Date	02/01/2023
Patient's Name	MD ABU HASNAT POLASH		
Patient's Age	35Y 5M 14D	Patient's Sex	Male
Ref. by	Dr. Mir Md. Raihan MBBS,(DU),CCD(BIRDEM),PGT(Eye),DFM CDC NO:C/O/6468		
Sample	BLOOD		

SEROLOGICAL REPORT

Test Name

Result

HIV 1 & 2 (Method : (ICT)	Negative
HBsAg (Method : (ICT)	Negative
VDRL	Non-reactive
HAV (Method : (ICT)	Negative
HCV (Method : (ICT)	Negative

BLOOD GROUPING Result

ABO Blood Group	"B" (+ve)
Rh(D)Factor	Positive

Checked By


  Medical Technologist
 Radical Hospitals Ltd.


  Dr. Sumaiya Khatun
 MBBS, MD (Microbiology)
 Associate Professor
 Dept. of Microbiology
 East West Medical College and Hospital



Bill No	DIA-23010017	Received Date	02/01/2023
Patient's Name	MD ABU HASNAT POLASH		
Patient's Age	35Y 5M 14D	Patient's Sex	Male
Ref. by	Dr. Mir Md. Raihan MBBS,(DU),CCD(BIRDEM),PGT(Eye),DFM CDC NO:C/O/6468		
Sample	URINE		

URINE ROUTINE EXAMINATION

PHYSICAL EXAMINATIONMICROSCOPIC EXAMINATION

Quantity	Sufficient	CELLS / HPF	
Color	Straw	R B C	Nil
Appearance	Clear	Pus Cells	1-3/HPF
Sediment	Nil	Epithelial	0-2/HPF

CHEMICAL EXAMINATIONCASTS / LPF

Reaction	Acidic	R B C	Nil
Albumin	NIL	W B C	Nil
Sugar	NIL	Epithelial	Nil
Ex.Phosphate	Nil	Granular	Nil
		Hyaline	Nil

ON REQUESTCRYSTALS & OTHERS

Bile Salt	Not Done	Urates	Nil
Bile Pigment	Not Done	Uric Acid	Nil
Ketones	Not Done	Calcium oxalate	Nil
Urobilinogen	Not Done	Amor. Phos	Nil
B.J. Protein	Not Done	Hippurate crystal	NIL

Checked By

 Medical Technologist
 Radical Hospitals Ltd.

 Dr. Sumaiya Khatun
 MBBS, MD (Microbiology)
 Associate Professor
 Dept. of Microbiology

East West Medical College and Hospital



Bill No	DIA-23010017	Received Date	02/01/2023
Patient's Name	MD ABU HASNAT POLASHI		
Patient's Age	35Y 5M 14D	Patient's Sex	Male
Ref. by	Dr. Mir Md. Raihan MBBS,(DU),CCD(BIRDEM),PGT(Eye),DFM CDC NO:C/O/6468		
Sample	URINE		

DRUG ABUSE TEST

METHOD: Immunochromatographic Assay (Rapid one Step Test)

Test Name	Result
-----------	--------

Drug Level of Urine

Cocaine	Negative
Morphine	Negative
Marijuana	Negative
Barbiturates	Negative
Amphetamines	Negative
Phencyclidine	Negative
Alcohol	Negative
Benzodiazepines	Negative
Methadone	Negative
Propoxyphene	Negative

Checked By

Medical Technologist
Radical Hospitals Ltd.

Dr. Sumaiya Khatun
MBBS, MD (Microbiology)
Associate Professor
Dept. of Microbiology
East West Medical College and Hospital

Bill No	DIA-23010017	Received Date	02/01/2023
Patient's Name	MD ABU HASNAT POLASH		
Patient's Age	35Y 5M 14D	Patient's Sex	Male
Ref. by	Dr. Mir Md. Raihan MBBS,(DU),CCD(BIRDEM),PGT(Eye),DFM CDC NO:C/O/6468		
Sample	STOOL		

STOOL ANALYSIS

Physical Examination:

Color : Brown
 Consistency : Soft
 Worm : Nil
 Mucus : Nil
 Blood : Nil

Chemical Examination:

Reaction : Acid
 Occult Blood Test (OBT) : Not done
 Reducing Substance (RS) : Not done

Microscopic Examination:

Ova : Not found	Mucus flakes : Nil
Cyst : Not found	Cyst of Giardia : Not found
Protozoa (Trophozoite) : Not found	Macrophage : Not found
Larva : Not found	Fat Globules : Nil
Epithelial Cell : Nil	Vegetable Cell : Nil
Pus Cell : Nil	Starch : Nil
RBC : Nil	Muscle fibre : Nil

Checked By



Medical Technologist
 Radical Hospitals Ltd.


  Dr. Sumaiya Khatun
 MBBS, MD (Microbiology)
 Associate Professor
 Dept. of Microbiology
 East West Medical College and Hospital

Patient's Name	:	MD ABU HASNAT POLASH	ID NO	:	23010017
Age	:	35 Yrs	Date	:	02/01/2023
Sex	:	Male			
Referred by	:	Dr. Mir Md. Raihan - MBBS (DU), DFM			
Nature of Specimen	:				

Dental Examination Reports

On Examination

1. Dental Caries : Absent
2. Calculus : Absent
3. Missing : Absent
4. Gum Condition : Normal
5. Filling : No
6. Root Canal Treatment : No
7. Any Bridge/Denture/Crown : No
8. Oral Hygiene : Normal

Comments : Normal



Dr. Mir Md. Raihan

MBBS (DU), CCD (Birdem), PGT (ophth)

Reg- A55144 BGD-016(MMC)

DG Shipping Bangladesh Approved

Malaysian Medical Council Approved

General Physician

Radical Hospitals Limited

Date: 02/01/2023

EYE EXAMINATION REPORT

NAME:	MD ABU HASNAT POLASH		
AGE:	35 YRS	RANK: 3 RD OFF	CDC NO: C/O/6468

VISUAL ACUITY:

RIGHT

LEFT

UNAIDED

6/6

6/6

AIDED

COLOUR VISION:

✓
NORMAL / BLIND

OPINION

: UNFIT / FIT FOR EMPLOYMENT ON BOARD
✓


Dr. Mir Md. Raihan
MBBS, PGT (Ophthalmology)
Assistant Registrar (EX)
East west Medical College & Hospital



Patient's Name	:	MD ABU HASNAT POLASH		
Age	:	35 Yrs	Date	: 01/01/2023
Sex	:	Male	CDC NO:	C/O/6468
Referred by	:	Dr. Mir Md. Raihan - MBBS, (DU), DFM		

Psychometric Test

Test Name	Remarks
1.APTITUDE TEST	
Numerical Reasoning test	Poor / Good / very good / excellent
Verbal Reasoning test	Poor / Good / very good / excellent
Inductive reasoning test	Poor / Good / very good / excellent
Diagrammatic Reasoning test	Poor / Good / very good / excellent
Logical Reasoning test.	Poor / Good / very good / excellent
Error checking test	Poor / Good / very good / excellent
2.Skill Test	Poor / Good / very good / excellent
3.Personality Test	INFJ / ENFJ / ISFJ / ENTP / ESFJ / ESFP
4.Watson Glaser test(Critical Thinking Test)	
Arguments	Poor / Good / very good / excellent
Assumptions	Poor / Good / very good / excellent
Deductions	Poor / Good / very good / excellent
Interpreting Information's	Poor / Good / very good / excellent
Inferences	Poor / Good / very good / excellent
5.Situational Judgment Test.	Poor / Good / very good / excellent
Poor: <6 Good: 6-7 very good: 7-8 excellent: 8-10	

COMMENTS: HE IS MENTALLY FIT FOR SHIP JOB

Dr. Mir Md. Raihan

MBBS (DU), DFM, CCD (Birdem), PGT (ophth)
Reg- A55144 BGD-016(MMC)
DG Shipping Bangladesh Approved
Malaysian Medical Council Approved
General Physician
Radical Hospitals Limited

AUDIOLOGICAL REPORT

Patient Name : MD ABU HASNAT POLASH

01/01/2023

Age : 35 Yrs

Address : RHL, UTTARA

Referred By : Dr. Mir Md. Raihan , MBBS,(DU), DFM



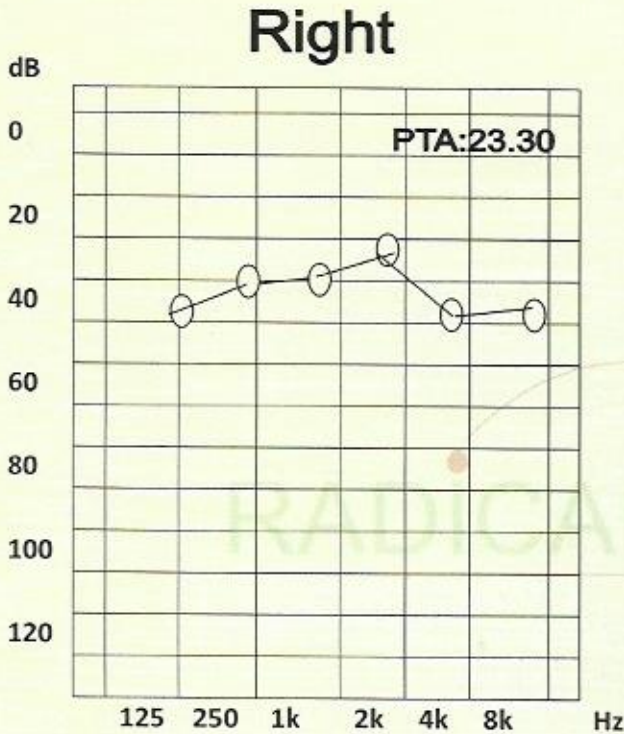

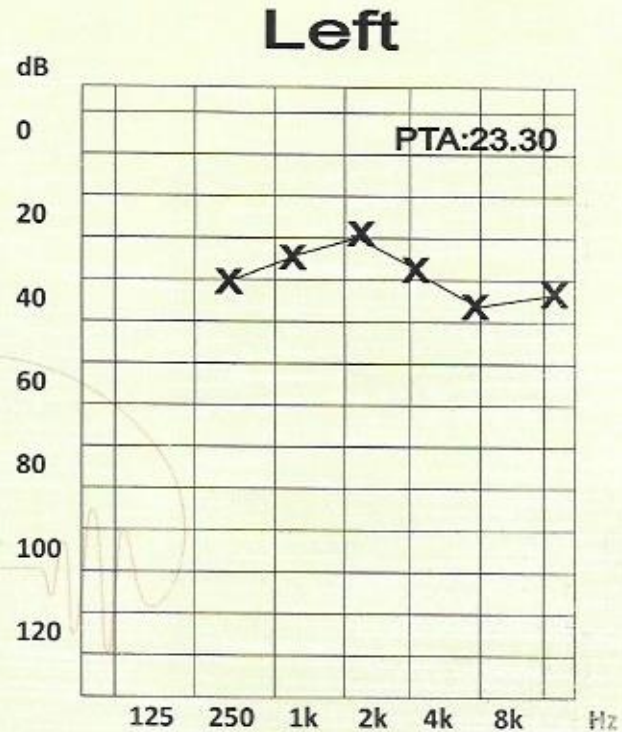

0-25= Normal Hearing.
26-40= Mild Hearing Loss.
41-55= Moderate Hearing Loss.
56-70= Moderately Severe Hearing Loss.
71-90= Severe Hearing Loss.
91-120= Profound Hearing Loss.

	Right Ear	Left Ear
Air Unmasking OX		
Bone Unmasking		
Air Masking OX		
Bone Masking ΔΔ		

Remark's:-

Right Ear: Normal Hearing.

Left Ear: Normal Hearing.



Patient's Name	: MD ABU HASNAT POLASH	ID NO	: 23010017
Age	: 35 Yrs	Date	: 01/01/2023
Sex	: Male		
Referred by	: Dr. Mir Md. Raihan MBBS,(DU), DFM		
Nature of Specimen	:		

PULMONARY FUNCTION TEST (SPIROMETRY)

FVC = 6
 FEV = 5
 FEV/FVC = 80%

Comments: Normal Lung Function

Checked By

Dr. Mir Md. Raihan

MBBS (DU) CCD(Birdem),PGT (ophth)
 Reg- A55144 BGD-016(MMC)
 DG Shipping Bangladesh Approved
 Malaysian Medical Council Approved
 General Physician
 Radical Hospitals Limited

DEPARTMENT OF RADIOLOGY & IMAGING

ID. No. : 23010017 Receive: Print: 01/01/2023
Patient's Name : MD ABU HASNAT POLASH
Age : 35 YRS Sex : M
Refd. by : Dr. Mir Md. Raihan MBBS,(DU),CCD(BIRDEM),PGT(Eye),DFM

ELECTROCARDIOGRAM (E.C.G) REPORT

Rate : 85 b/min

Rhythm : Regular

P-Wave : Normal

P-R Interval : Normal

QRS Complex : Normal

ST. Segment : Is electric

T. Wave : Normal

Impression : Findings are within normal limit.


Dr. Debashish Paul
MBBS, MD (Cardiology)
Associate Professor
Department of Cardiology
Sylhet Women's Medical College Hospital

This report has been electronically signed

Page 1 of 1

**DEPARTMENT OF RADIOLOGY & IMAGING**

ID. No. : 23010017 Receive: 02/01/2023 Print: 02/01/2023
Patient's Name : MD ABU HASNAT POLASH
Age : 35 Yrs Sex : M
Refd. by : Dr. Mir Md. Raihan MBBS, (DU), CCD (BIRDEM), PGT (Eye), DFM

X-RAY OF CHEST (DIGITAL)

Diaphragm : Both hemidiaphragm are normal in position.
C-P angles are clear.

Heart : Normal in T.D.

Lung : Lung fields are clear.

Bony thorax : Reveals no abnormality.

Comments : Normal chest skiagram.

Prof. Dr. Md. Mojibor Rahman
MBBS, DMRD (Radiology & Imaging)
Head of the Department (Radiology & Imaging)
Sylhet Women's Medical College Hospital