

DATE: 25/01/2023

RefNo: 212

TO WHOM IT MAY CONCERN

THIS IS TO CERTIFY THAT HE IS MR. MD ENAMUL HOQUE, AGE 58+ YEARS MALE, CDC NO: C/O/1328(A), PASSPORT NO: EB0754968, SEAMAN CAME TO ME FOR MEDICAL CHECK-UP. ON PHYSICAL EXAMINATION AND ON RELEVANT INVESTIGATIONS HE IS MEDICALLY FIT TO CONTINUE SHIP JOB.

THIS IS FOR YOUR KIND INFORMATION AND TAKE NECESSARY ACTION PLEASE.



DR. MIR MD. RAIHAN
MBBS (DU), DFM, CCD
Reg. No. A-55144 (BMDC)
Reg. No. BGD-016 (MMC)
DG, Shipping Approved (BD)
General Physician
Radical Hospitals Limited.

Id No : 0569 **Date** : 24-Jan-2023 **D.Date** : 24-Jan-2023
Patient's Name : MD ENAMUL HOQUE **Age** : 58Y 0M 13D **Gender** : Male
Specimen : Blood
Doctor Name : Dr. Mir Md. Raihan MBBS,(DU),CCD(BIRDEM),PGT(Eye),DFM CDC NO:C/O/1328(A)

Haematology Report

(Relevant estimations were carried out by Mythic-One Auto Haematology Analyzer & checked manually)

Parameter Name	Results	Reference Range
Hemoglobin (Hb)	13.3 gm/dl	M:13-18 gm/dl. F:11.5-16.5 gm/dl. Child:10-13 gm/dl.
ESR(Westergreen)	08 mm/1st hr	Infant: (One year):8-10 gm/dl. Male:0-10, F:0-20 mm/1st hr.
Total WBC Count(TC)	9,800 /cumm	Adult: 4000 - 11000/cumm. Children: 5,000-15,000/cumm Infant(One Year): 6,000-18,000/cumm
Differential WBC Count (DC)		
Neutrophils	61 %	Child: 25-66 %, Adult: 40-75 %
Lymphocytes	34 %	Child: 52-62 %, Adult: 20-50 %
Monocytes	03 %	Child: 03-07 %, Adult: 02-10 %
Eosinophils	02 %	Child: 01-03 %, Adult: 01-06 %
Basophils	00 %	Adult: 00-01 %
Total Cir. Eosinophils	196 /cumm	50-450/cumm
Total RBC Count	4.49 m/ul	M: 4.5-6.5, F:3.8-5.8 m/ul
HCT/PCV	37.8 %	M: 40-54%, F:37-47%
MCV	84.2 fL	76 - 94 fL
MCH	29.6 pg	27 - 32 pg
MCHC	35.2 g/dL	29 - 34 g/dL
RDW	12.9 %	11 - 16 %
PDW	17.2 fL	35 - 56 fL
Total Platelete Count (PC)	2,79,000 /cumm	150,000-450,000/cumm
MPV	9.5 fL	7.0 - 11.0 fL
PCT	0.265 %	0.1 - 0.2 %
Bleeding Time(BT)	%	10 - 18 %
Clotting Time(CT)	%	0.1- 0.2 %




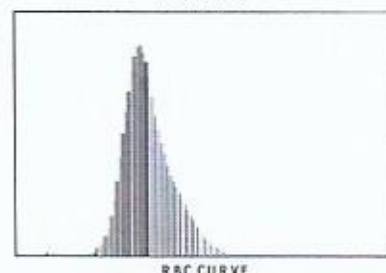

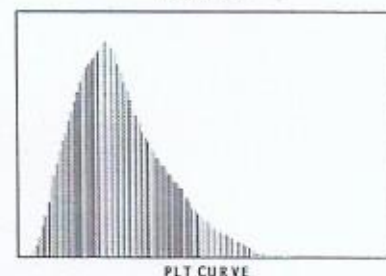

Checked By
 Medical Technologist


Dr. Sumaiya Khatun
 MBBS,MD(Gold Medalist) (BSMMU)
 Associate Professor
 Dept. Of Microbiology
 East West Medical College & Hospital.

Bill No	DIA23010569	Received Date	24/01/2023
Patient's Name	MD ENAMUL HOQUE		
Patient's Age	58Y 0M 13D	Patient's Sex	Male
Ref. by	Dr. Mir Md. Raihan MBBS,(DU),CCD(BIRDEM),PGT(Eye),DFM CDC NO:C/O/1328(A)		
Sample	BLOOD		

BIOCHEMISTRY REPORT

Test Name	Result	Reference Range
Random Blood Sugar (RBS)	5.5 mmol/l	4.2 – 6.4 mmol/l
HbA1C	5.4 %	4.2 - 6.7 %

Lipid profile

Serum Cholesterol	165 mg/dl	up to 200 mg/dl
Serum HDL- Cholesterol	41 mg/dl	>35 mg/dl
Serum Triglyceride	138 mg/dl	50 - 150 mg/dl
Serum LDL- Cholesterol	96 mg/dl	<130 mg/dl

Renal Funtion Test

Serum Creatinine	1.2 mg/dl	0.3 - 1.3 mg/dl
------------------	-----------	-----------------

Checked By



Medical Technologis
Radical Hospitals Ltd.



Dr. Sumaiya Khatun
MBBS, MD (Microbiology)
Associate Professor
Dept. of Microbiology
East West Medical College and Hospital

Bill No	DIA23010569	Received Date	24/01//2023
Patient's Name	MD ENAMUL HOQUE		
Patient's Age	58Y0M 13D	Patient's Sex	Male
Ref. by	Dr. Mir Md. Raihan MBBS,(DU),CCD(BIRDEM),PGT(Eye),DFM CDC NO: C/O/1328(A)		
Sample	BLOOD		

SEROLOGICAL REPORT

Test Name

Result

HBsAg (Method : (ICT))	Negative
------------------------	----------

Checked By



Medical Technologist
Radical Hospitals Ltd.



Dr. Sumaiya Khatun
MBBS, MD (Microbiology)
Associate Professor
Dept. of Microbiology
East West Medical College and Hospital

Bill No	DIA23010569	Received Date	24/01/2023
Patient's Name	MD ENAMUL HOQUE		
Patient's Age	58Y 0M 13D	Patient's Sex	Male
Ref. by	Dr. Mir Md. Raihan MBBS, (DU), CCD(BIRDEM), PGT(Eye), DFM		CDC NO: C/O/1328(A)
Sample	URINE		

URINE ROUTINE EXAMINATION

PHYSICAL EXAMINATIONMICROSCOPIC EXAMINATION

Quantity	Sufficient	CELLS / HPF	
Color	Straw	R B C	Nil
Appearance	Clear	Pus Cells	0-2/HPF
Sediment	Nil	Epithelial	1-3/HPF

CHEMICAL EXAMINATIONCASTS / LPF

Reaction	Acidic	R B C	Nil
Albumin	NIL	W B C	Nil
Sugar	NIL	Epithelial	Nil
Ex. Phosphate	Nil	Granular	Nil
		Hyaline	Nil

ON REQUESTCRYSTALS & OTHERS

Bile Salt	Not Done	Urates	Nil
Bile Pigment	Not Done	Uric Acid	Nil
Ketones	Not Done	Calcium oxalate	Nil
Urobilinogen	Not Done	Amor. Phos	Nil
B.J. Protein	Not Done	Hippurate crystal	NIL

Checked By

Medical Technologist
Radical Hospitals Ltd.

Dr. Sumaiya Khatun
MBBS, MD (Microbiology)
Associate Professor
Dept. of Microbiology
East West Medical College and Hospital

DEPARTMENT OF RADIOLOGY & IMAGING

ID. No. : 23010569 Receive: Print: 24/01/2023
 Patient's Name : **MD ENAMUL HOQUE**
 Age : 58 YRS Sex : M
 Refd. by : Dr. Mir Md. Raihan MBBS,(DU),CCD(BIRDEM),PGT(Eye),DFM

ELECTROCARDIOGRAM (E.C.G) REPORT

Rate : 94 b/min
 Rhythm : Regular
 P-Wave : Normal
 P-R Interval : Normal
 QRS Complex : Normal
 ST. Segment : Is electric
 T. Wave : Normal

Impression : Findings are within normal limit.



Dr. Debashish Paul
 MBBS, MD (Cardiology)
 Associate Professor
 Department of Cardiology
 Sylhet Women's Medical College Hospital

ID: 3 24-01-2023 06:37:57 PM

Mod: ECG/ECG/ECG

Male 68 Years

HR	94	bpm
P	98	ms
PR	140	ms
QRS	94	ms
QT/QTc	364/456	ms
P/QRS/T	56/8/37	°
RV5/SV1	0.844/0.859	mV

Diagnosis Information

Sinus rhythm
Possible left atrial abnormality
Borderline ECG

Report Confirmed by:



DEPARTMENT OF RADIOLOGY & IMAGING

ID. No. : 23010569 Receive: 24/01/2023 Print: 24/01/2023
Patient's Name : MD ENAMUL HOQUE
Age : 58 Yrs Sex : M
Refd. by : Dr. Mir Md. Raihan MBBS, (DU), CCD(BIRDEM), PGT(Eye), DFM

X-RAY OF CHEST (DIGITAL)

Diaphragm : Both hemidiaphragm are normal in position.
C-P angles are clear.

Heart : Normal in T.D.

Lung : Lung fields are clear.

Bony thorax : Reveals no abnormality.

Comments : Normal chest skiagram.


Prof. Dr. Md. Mojibor Rahman
MBBS, DMRD (Radiology & Imaging)
Head of the Department (Radiology & Imaging)
Sylhet Women's Medical College Hospital

This report has been electronically signed.

Page 1 of 1

Bangladesh Eye Hospital Uttara Limited

Plot # 27, Nandan Kanon Orchard point, Sonargaon Janapath Road, Sector # 07, Uttara, Dhaka-1230, Bangladesh,
 Help Line: +88 01787-665944, Phone: +88 02-8933041, 02-8933042, E-mail: info.uttara@bdeyehospital.com, Web: www.bdeyehospital.com

PRESCRIPTION

Name: MD ENAMUL HOQUE

Gender: Male

Date: 25-JAN-23

PID: U4012023001203

Mobile: 01946895051

DOB/Age: 58YY,11MM,30DD

PNO: PRES002054025

Consultant: Asso. Prof. Dr. Md. Ashiqur Rahman Akanda, FCPS(Eye), DO(DU), ICO(UK) Asso. Prof. (Pediatric

Ophthalmology) NIOH, Dhaka., (Pediatric Ophthalmology, Squint & Phaco Surgeon) Refd.By:

Chief Complaint:
 Regular Eye Check up
 Asthenopia
 No H/O DM/HTN
 No other complain

Rx,

1. Aquafresh liquigel eye drop
 1 drop 5 times daily (Both Eyes) 1 month

Visual Acuity: Unaided
 Right Eye: 6/6. Left Eye: 6/6

Distance	Eye	Sphere	Cylinder	Axis	Acuity
	Right	Plain			6/6
	Left	Plain			6/6

Near	Eye	Addition	Acuity
	Right	+2.75	N5
	Left	+2.75	N5

Unifocal For Constant Use For Reading
 IPD - 69/65 mm.

[Signature]
 Dr. Md. Ashiqur Rahman Akanda
 FCPS (Eye), DO (UK), BCS
 Fellow Pediatric Ophthalmology (USA)
 Associate Professor
 National Institute of Ophthalmology & Hospital, Dhaka.

পরবর্তী সাক্ষাত.....
দিন/মাস পর

Consultant Ophthalmologists

- Prof. Dr. Md. Abdul Quader
- Prof. Dr. Md. Anisuzzaman
- Dr. Md. Ashiqur Rahman Akanda
- Dr. A.S.M. Moin Uddin
- Dr. Mohammad Alauddin
- Lt. Col. Dr. Billal Hossain
- Dr. Farhana Younus
- Dr. Farhat Jahan
- Dr. Md. Iftekher Iqbal (Raju)
- Dr. Mukti Rani Mitra
- Dr. Nishat Parveen
- Dr. Nazmus Sakeb
- Prof. Dr. Syed Abdul Wadud
- Prof. Dr. Shawkat Ara Shakoor Milly
- Dr. Shams Mohammed Noman
- Dr. Shah M. Rezaul Karim
- Prof. Dr. Sohana Sharmin Gazi
- Dr. Sabrina Rahmatullah
- Dr. Tanvir Ahmed
- Prof. Zakia Wadud
- Prof. Dr. S.M Munirul Huq
- Dr. Saleha Sultana Pushpo
- Dr. Moin Uddin Ahmed
- Dr. Nasima Ahmed



TREADMILL STRESS TEST CENTER, UTTARA



I.D. No : U887348 Received date : 24 Jan 2023 Printed date: 24 Jan 2023 09:27PM
Name of Pt. : MD.ENAMUL HOQUE Age : 58 y(s) Sex: Male
Ref. By : RADICAL HOSPITAL LTD
Ref. By : ETT

Total Exercise Time : 07.26 Min Max.HR attained : 187 Bpm.
% of max. pred. HR : 116 % Max. Pred HR : 161 Bpm.
Maximum BP : 140/90 mmhg. Max. work load attained : 10.10 METS
Indication : Screening for IHD
Risk Factors : Smoking
Reason for Termina. : Attainment of THR.
Test Profile : BRUCE
Symptoms : Nil

Summary Result ⇒ **NEGATIVE**

Comments:

- ☐ MD.ENAMUL HOQUE performed stress test in Bruce protocol for the evaluation of IHD (angina pectoris).
- ☐ Exercise capacity was good.
- ☐ Inotropic and chronotropic responses were normal.
- ☐ Stress test was terminated because of attainment of THR.
- ☐ ECG at rest shows no abnormality.
- ☐ ECG during exercise & recovery shows no significant ST depression.

Conclusion : Stress test is **NEGATIVE** for ECG evidence of provokable myocardial ischaemia.

Dr. Md. Aminur Razzaque
MBBS. MD (Cardiology) NICVD,
Assistant Professor (Cardiology), NICVD
Advance training on Echocardiography JROP (India)
Consultant, IBN SINA D.Lab & Consultation center, Uttara.