

# REPORT OF MEDICAL EXAMINATION OF SEAFARER BY AN APPROVED MEDICAL EXAMINER.

As per Merchant Shipping (Medical Examination) Rules 2000 and ISM / STCW code 1/9 and ILO convention 147 (MLC 2006)

DR. MIR MD. RAIHAN MBBS, (DU), DFM

RADICAL HOSPITAL LIMITED,

35 SHAH MAKDUM AVENUE, UTTARA, DHAKA-1230.

TEL: +88027920116, +88 01955567000. EMAIL: radical\_hospitals@yahoo.com

Name: AMIN MD SADRUL SADRUL Sex: MALE Serial No:             
 Sumarre First Name Middle Initial  
 Date of Birth: 20 106 1985 PP/CDC: C/O 5130 Rank: CHIEF OFFICER  
 Vessel: GULF FANATIR Type: OIL/CHEM Route:             
 Home Address: 95/1, SHARODA GHOUSH ROAD.  
NONMOHAL, MYMENSINGH.  
 Company Name:           

## Medical History

Please answer the following to the best of your knowledge.

| Is there any past / present history of any of the following | Candidate Declaration |                                     | Examiner Record |                                     |                                                | Candidate Declaration |                                     | Examiner Record |                                     |
|-------------------------------------------------------------|-----------------------|-------------------------------------|-----------------|-------------------------------------|------------------------------------------------|-----------------------|-------------------------------------|-----------------|-------------------------------------|
|                                                             | Yes                   | No                                  | Yes             | No                                  |                                                | Yes                   | No                                  | Yes             | No                                  |
| Severe one-sided headaches (Migraine)                       |                       | <input checked="" type="checkbox"/> |                 | <input checked="" type="checkbox"/> | Hemia / Hydrocoele / Appendicitis              |                       | <input checked="" type="checkbox"/> |                 | <input checked="" type="checkbox"/> |
| Head Injury / Concussion / Loss of Memory                   |                       | <input checked="" type="checkbox"/> |                 | <input checked="" type="checkbox"/> | High / Low blood pressure / Heart disease      |                       | <input checked="" type="checkbox"/> |                 | <input checked="" type="checkbox"/> |
| Fits / Epilepsy / Dizziness / Fainting                      |                       | <input checked="" type="checkbox"/> |                 | <input checked="" type="checkbox"/> | Asthma / Bronchitis / Tuberculosis             |                       | <input checked="" type="checkbox"/> |                 | <input checked="" type="checkbox"/> |
| Eye / Vision Problems (Glasses, etc.)                       |                       | <input checked="" type="checkbox"/> |                 | <input checked="" type="checkbox"/> | Allergy / Skin disease                         |                       | <input checked="" type="checkbox"/> |                 | <input checked="" type="checkbox"/> |
| Hearing Impairment                                          |                       | <input checked="" type="checkbox"/> |                 | <input checked="" type="checkbox"/> | Infection / Contagious Disease                 |                       | <input checked="" type="checkbox"/> |                 | <input checked="" type="checkbox"/> |
| Ear / Nose / Throat problems                                |                       | <input checked="" type="checkbox"/> |                 | <input checked="" type="checkbox"/> | Addiction to alcohol / drugs / tobacco         |                       | <input checked="" type="checkbox"/> |                 | <input checked="" type="checkbox"/> |
| Stomach / Bowel disorders                                   |                       | <input checked="" type="checkbox"/> |                 | <input checked="" type="checkbox"/> | Fracture / Dislocation / Injury / Amputation   |                       | <input checked="" type="checkbox"/> |                 | <input checked="" type="checkbox"/> |
| Gall stones / Kidney disorders                              |                       | <input checked="" type="checkbox"/> |                 | <input checked="" type="checkbox"/> | Major / Minor Operation                        |                       | <input checked="" type="checkbox"/> |                 | <input checked="" type="checkbox"/> |
| Jaundice / Liver Disease                                    |                       | <input checked="" type="checkbox"/> |                 | <input checked="" type="checkbox"/> | Diabetes                                       |                       | <input checked="" type="checkbox"/> |                 | <input checked="" type="checkbox"/> |
| Piles / Varicose veins                                      |                       | <input checked="" type="checkbox"/> |                 | <input checked="" type="checkbox"/> | Nervous / Mental disease / Sleep disorder      |                       | <input checked="" type="checkbox"/> |                 | <input checked="" type="checkbox"/> |
| Blood Disorder                                              |                       | <input checked="" type="checkbox"/> |                 | <input checked="" type="checkbox"/> | Malignant disease (Cancer)                     |                       | <input checked="" type="checkbox"/> |                 | <input checked="" type="checkbox"/> |
| Female Disorder                                             |                       | <input checked="" type="checkbox"/> |                 | <input checked="" type="checkbox"/> | Signed off on medical grounds / Declared Unfit |                       | <input checked="" type="checkbox"/> |                 | <input checked="" type="checkbox"/> |
| Notes                                                       |                       |                                     |                 |                                     |                                                |                       |                                     |                 |                                     |

## Medical Examination

| Height         | Weight in Kgs | Chest Insp-Exp | Blood Pressure in mm of Hg | Pulse-Beats / min | Resp. Rate / min | General Condition |          |
|----------------|---------------|----------------|----------------------------|-------------------|------------------|-------------------|----------|
| 1.78 m         | 80            | 43-41          | 120/80 mmHg                | 78/6/min          | 19/6             | Good              |          |
| Distant Vision | Uncorrected   | Corrected      | Field of Vision            | Audiometry        | Hz               | 500               | 1000     |
| Right Eye      | 6/6           |                | Normal                     | Right Ear         | dB               | 20                | 20       |
| Left Eye       | 6/6           |                | Abnormal                   | Left Ear          | dB               | 20                | 20       |
| Colour Vision  | Ishihara      | Other          | Normal                     | Hearing           | Right Ear        |                   | Left ear |
|                |               |                | Abnormal                   |                   |                  |                   |          |

## Systemic Examination

|                         | Normal                              | Abnormal | Notes                                                                                                           |  | Normal                | Abnormal                            |
|-------------------------|-------------------------------------|----------|-----------------------------------------------------------------------------------------------------------------|--|-----------------------|-------------------------------------|
| Head & Neck             | <input checked="" type="checkbox"/> |          | <b>FIT FOR SEA SERVICE</b><br><b>AS CH. OFF</b><br><b>AS PER MLC 2006</b><br><b>Enhanced GARD Medicals done</b> |  | Respiratory system    | <input checked="" type="checkbox"/> |
| Eyes                    | <input checked="" type="checkbox"/> |          |                                                                                                                 |  | Cardiovascular system | <input checked="" type="checkbox"/> |
| Ears / Nose / Throat    | <input checked="" type="checkbox"/> |          |                                                                                                                 |  | Per Abdomen           | <input checked="" type="checkbox"/> |
| Teeth / Oral Cavity     | <input checked="" type="checkbox"/> |          |                                                                                                                 |  | Genito-urinary system | <input checked="" type="checkbox"/> |
| Musculo-Skeletal system | <input checked="" type="checkbox"/> |          |                                                                                                                 |  | Others                | <input checked="" type="checkbox"/> |
| Nervous system          | <input checked="" type="checkbox"/> |          |                                                                                                                 |  | Hemia / Hydrocoele    | <input checked="" type="checkbox"/> |
| Reflexes                | <input checked="" type="checkbox"/> |          |                                                                                                                 |  | Varicose Veins        | <input checked="" type="checkbox"/> |
| Skin                    | <input checked="" type="checkbox"/> |          |                                                                                                                 |  | Fissure/Fistula/Piles | <input checked="" type="checkbox"/> |

## Investigations

| Blood                                    | Result           | Normal             | Urine            |
|------------------------------------------|------------------|--------------------|------------------|
| Hemoglobin                               | 14.8 gm%         | 14-16 gm %         | Colour           |
| Total WBC count                          | 5.900 cu.mm      | 4000-11000 / cu.mm | Specific Gravity |
| Neu 75 % Lymph 21 % Eos 02 Ba 00 Mo 02 % |                  |                    | pH               |
| Malarial parasite                        | NOT FOUND        |                    | Albumin          |
| ESR                                      | 07 mm / 1st hour | 1-15 mm / hr       | Sugar            |
| SGPT                                     | 31 U/L           | 9-43 U/L           | Bile pigment     |
| S.Cholesterol                            | 202 mg/dl        | 145-260 mg / dl    | Bile salts       |
| S.Triglycerides                          | 112 mg/dl        | upto 200 mg /dl    | Occult blood     |
| Blood Sugar                              | RBS Nil PPBS     | upto 125 mg %      | RBC cells        |
| HbsAg                                    | Negative         |                    | Leucocytes       |
| HIV I & II                               | Negative         |                    | Others           |
| VDRL                                     | Negative         |                    |                  |
| Others                                   |                  | GGTP U/L           |                  |
| Blood Group                              |                  |                    |                  |

ECG : Normal TMT: N/D

X-Ray Chest: Normal

Spirometry: N/D

Drugs of Abuse: Negative

USG: Normal

## Result of Medical Examination

On the basis of the examinee's history, clinical examination and diagnostic tests, I, Dr. MIR MD. RAIHAN, hereby declare the examinee medically  
 Fit Unfit Temporarily unfit Permanently unfit Should be re-examined in days / weeks / months.

Remarks / Recommendations

I, Doctor's Name: DR. MIR MD. RAIHAN certify that all information required under Annexure E & F of M.S. (Medical Examination) Rules 2000 is incorporated in this Certificate

This certificate is valid till: 06 FEB 2023

Candidate's Signature

Date: 07 FEB 2023

Official Stamp



Doctor's Signature:

DR. MIR MD. RAIHAN  
 MBBS (DU), DFM, CCD (Birdem), PGT (Ophth)  
 BMDC A-55144, MMC-BGD-016  
 DG Shipping Bangladesh Approved  
 General Physician  
 Radical Hospitals Limited.

04.2023.3309

**Id No** : 0181 **Date** : 07-Feb-2023 **D.Date** : 07-Feb-2023  
**Patient's Name** : MD SADRUL AMIN **Age** : 37Y 6M 2D **Gender** : Male  
**Specimen** : Blood  
**Doctor Name** : Dr. Mir Md. Raihan MBBS,(DU),CCD(BIRDEM),PGT(Eye),DFM **CDC NO**:C/O/5130

### Haematology Report

(Relevant estimations were carried out by Mythic-One Auto Haematology Analyzer & checked manually)

| Parameter Name                     | Results               | Reference Range                                                                                    |
|------------------------------------|-----------------------|----------------------------------------------------------------------------------------------------|
| <b>Hemoglobin (Hb)</b>             | <b>14.5 gm/dl</b>     | M:13-18 gm/dl. F:11.5-16.5 gm/dl.<br>Child:10-13 gm/dl.                                            |
| <b>ESR(Westergreen)</b>            | <b>07 mm/1st hr</b>   | Infant (One year):8-10 gm/dl.<br>Male:0-10, F:0-20 mm/1st hr.                                      |
| <b>Total WBC Count(TC)</b>         | <b>8,900 /cumm</b>    | Adult: 4000 - 11000/cumm.<br>Children: 5,000-15,000/cumm<br>Infant(One Year):<br>6,000-18,000/cumm |
| <b>Differential WBC Count (DC)</b> |                       |                                                                                                    |
| Neutrophils                        | <b>75 %</b>           | Child: 25-66 %, Adult: 40-75 %                                                                     |
| Lymphocytes                        | <b>21 %</b>           | Child: 52-62 %, Adult: 20-50 %                                                                     |
| Monocytes                          | <b>02 %</b>           | Child: 03-07 %, Adult: 02-10 %                                                                     |
| Eosinophils                        | <b>02 %</b>           | Child: 01-03 %, Adult: 01-06 %                                                                     |
| Basophils                          | <b>00 %</b>           | Adult: 00-01 %                                                                                     |
| Total Cir. Eosinophils             | <b>178 /cumm</b>      | 50-450/cumm                                                                                        |
| <b>Total RBC Count</b>             | <b>5.60 m/ul</b>      | M: 4.5-6.5, F:3.8-5.8 m/ul                                                                         |
| HCT/PCV                            | <b>39.4 %</b>         | M: 40-54%, F:37-47%                                                                                |
| MCV                                | <b>70.4 fL</b>        | 76 - 94 fL                                                                                         |
| MCH                                | <b>25.9 pg</b>        | 27 - 32 pg                                                                                         |
| MCHC                               | <b>36.8 g/dL</b>      | 29 - 34 g/dL                                                                                       |
| RDW                                | <b>13.6 %</b>         | 11 - 16 %                                                                                          |
| PDW                                | <b>13.6 fL</b>        | 35 - 56 fL                                                                                         |
| <b>Total Platelete Count (PC)</b>  | <b>2,25,000 /cumm</b> | 150,000-450,000/cumm                                                                               |
| MPV                                | <b>8.7 fL</b>         | 7.0 - 11.0 fL                                                                                      |
| PCT                                | <b>0.196 %</b>        | 0.1 - 0.6 %                                                                                        |
| Bleeding Time(BT)                  | <b>%</b>              | 10 - 18 %                                                                                          |
| Cloting Time(CT)                   | <b>%</b>              | 0.1- 0.2 %                                                                                         |



*(Signature)*

**Checked By**  
Medical Technologist

*(Signature)*

**Dr. Sumaiya Khatun**  
MBBS,MD(Gold Medalist) (BSMMU)  
Associate Professor  
Dept. Of Microbiology  
East West Medical College & Hospital.

|                |                                                                       |               |            |
|----------------|-----------------------------------------------------------------------|---------------|------------|
| Bill No        | DIA23020181                                                           | Received Date | 07/02/2023 |
| Patient's Name | MD SADRUL AMIN                                                        |               |            |
| Patient's Age  | 37Y 6M 2D                                                             | Patient's Sex | Male       |
| Ref. by        | Dr. Mir Md. Raihan MBBS,(DU),CCD(BIRDEM),PGT(Eye),DFM CDC NO:C/O/5130 |               |            |
| Sample         | Blood                                                                 |               |            |

### BIOCHEMISTRY REPORT

| Test Name | Result | Reference Range |
|-----------|--------|-----------------|
|-----------|--------|-----------------|

#### Liver Function Test

|                            |           |                 |
|----------------------------|-----------|-----------------|
| Serum Bilirubin (Total)    | 0.7 mg/dl | 0.2 - 1.1 mg/dl |
| Serum ALT (SGPT)           | 31 U/L    | Up to 40 U/L    |
| Serum AST (SGOT)           | 25 U/L    | Up to 37 U/L    |
| Serum Alkaline Phosphatase | 130 U/L   | 98 - 279 U/L    |

#### REMARKS (IF ANY)

IN VIEW OF THE LIVER FUNCTION TEST RESULT, HIS BLOOD IS FREE FROM TOXIC EFFECT OF CHEMICALS.

Checked By

Medical Technologist  
Radical Hospitals Ltd.

  
Dr. Sumaiya Khatun  
BBS, MD (Microbiology)  
Associate Professor  
Dept. of Microbiology  
East West Medical College and Hospital

|                |                                                                       |               |            |
|----------------|-----------------------------------------------------------------------|---------------|------------|
| Bill No        | DIA23020181                                                           | Received Date | 07/02/2023 |
| Patient's Name | MD SADRUL AMIN                                                        |               |            |
| Patient's Age  | 37Y 6M 2D                                                             | Patient's Sex | Male       |
| Ref. by        | Dr. Mir Md. Raihan MBBS,(DU),CCD(BIRDEM),PGT(Eye),DFM CDC NO:C/O/5130 |               |            |
| Sample         | Blood                                                                 |               |            |

## SEROLOGICAL REPORT

|                           |          |
|---------------------------|----------|
| HIV 1 & 2 (Method : (ICT) | Negative |
| HBsAg (Method : (ICT)     | Negative |

RADICAL  
HOSPITAL

Checked By

Medical Technologists  
Radical Hospitals Ltd.

Dr. Sumaiya Khatun  
MBBS, MD (Microbiology)  
Associate Professor  
Dept. of Microbiology  
East West Medical College and Hospital

|                |                                                                       |               |            |
|----------------|-----------------------------------------------------------------------|---------------|------------|
| Bill No        | DIA23020181                                                           | Received Date | 07/02/2023 |
| Patient's Name | MD SADRUL AMIN                                                        |               |            |
| Patient's Age  | 37Y 6M 2D                                                             | Patient's Sex | Male       |
| Ref. by        | Dr. Mir Md. Raihan MBBS,(DU),CCD(BIRDEM),PGT(Eye),DFM CDC NO:C/O/5130 |               |            |
| Sample         | URINE                                                                 |               |            |

### DRUG ABUSE TEST

METHOD: Immunochromatographic Assay (Rapid one Step Test)

| Test Name | Result |
|-----------|--------|
|-----------|--------|

Drug Level of Urine

|                 |          |
|-----------------|----------|
| Cocaine         | Negative |
| Morphine        | Negative |
| Marijuana       | Negative |
| Barbiturates    | Negative |
| Amphetamines    | Negative |
| Phencyclidine   | Negative |
| Alcohol         | Negative |
| Benzodiazepines | Negative |
| Methadone       | Negative |
| Propoxyphene    | Negative |

Checked By  


Medical Technologist  
Radical Hospitals Ltd.



Dr. Sumaiya Khatun  
MBBS, MD (Microbiology)  
Associate Professor  
Dept. of Microbiology  
East West Medical College and Hospital

|                |                                                                       |               |            |
|----------------|-----------------------------------------------------------------------|---------------|------------|
| Bill No        | DIA23020181                                                           | Received Date | 07/02/2023 |
| Patient's Name | MD SADRUL AMIN                                                        |               |            |
| Patient's Age  | 37Y 6M 2D                                                             | Patient's Sex | Male       |
| Ref. by        | Dr. Mir Md. Raihan MBBS,(DU),CCD(BIRDEM),PGT(Eye),DFM CDC NO:C/O/5130 |               |            |
| Sample         | BLOOD                                                                 |               |            |

### CHEMICAL TEST

#### TEST NAME

#### RESULTS

|                 |        |
|-----------------|--------|
| CARCINOGENIC    | NORMAL |
| ISOCYANATE      | NORMAL |
| VINYL ACETATE   | NORMAL |
| EPICHLOROHYDRIN | NORMAL |
| PHENOLS CRESOLS | NORMAL |

Checked By  
*[Signature]*

Medical Technologist  
Radical Hospitals Ltd.

*[Signature]*

Dr. Sumaiya Khatun  
MBBS, MD (Microbiology)  
Associate Professor  
Dept. of Microbiology  
East West Medical College and Hospital

Date: 07/02/2023

## EYE EXAMINATION REPORT

|       |                |              |                  |
|-------|----------------|--------------|------------------|
| NAME: | MD SADRUL AMIN |              |                  |
| AGE:  | 37 YRS         | RANK: CH.OFF | CDC NO: C/O/5130 |

VISUAL ACUITY:

RIGHT

LEFT

UNAIDED

6/6

6/6

AIDED

COLOUR VISION:

NORMAL / BLIND

OPINION

: UNFIT / ☒ FIT FOR EMPLOYMENT ON BOARD



Dr. Mir Md. Raihan  
MBBS, PGT (Ophthalmology)  
Assistant Registrar (EX)  
East west Medical College & Hospital

**DEPARTMENT OF RADIOLOGY & IMAGING**

ID. No. : 23020181 Receive: Print: 07/02/2023  
Patient's Name : MD SADRUL AMIN  
Age : 37 YRS Sex : M  
Refd. by : Dr. Mir Md. Raihan MBBS,(DU),CCD(BIRDEM),PGT(Eye),DFM

**ELECTROCARDIOGRAM (E.C.G) REPORT**

Rate : 90 b/min

Rhythm : Regular

P-Wave : Normal

P-R Interval : Normal

QRS Complex : Normal

ST. Segment : Is electric

T. Wave : Normal

Impression : Findings are within normal limit.

  
**Dr. Debashish Paul**  
MBBS, MD (Cardiology)  
Associate Professor  
Department of Cardiology  
Sylhet Women's Medical College Hospital

|              |                                  |               |            |
|--------------|----------------------------------|---------------|------------|
| Patient ID   | 23020181                         | Voucher No    |            |
| Test Name    | USG OF WHOLE ABDOMEN             | Delivery Date | 07/02/2023 |
| Patient Name | MD SADRUL AMIN                   |               |            |
| Age          | 37 YRS                           | Sex           | Male       |
| Refd. By     | DR. MIR MD. RAIHAN MBBS,(DU),DFM |               |            |

**THANK YOU FOR THE COURTESY OF THIS REFERRAL**

**LIVER :-** Is normal in size 13.1cm shape and position. The echogenicity of the parenchyma is normal. Intrahepatic biliary channel are not dilated. No focal lesion is seen.

**GALL BLADDER :-** Normal size regular in shape. **Lumen is normal.**

Wall thickens is normal.

**CBD & Intrahepatic biliary trees** are not dilated. Diameter of CBD is normal.

**PANCREASE :-** Is normal in size margin are regular parenchyma show normal echo-texture pancreatic duct is not dilated. No focal area of altered echogenicity or calcification is seen.

**SPLEEN :-** Is normal in size and shape uniform in echo-texture.

**BOTH KIDNEYS :-** Are normal in size. RK-8.9cm, LK-9.2cm The cortical echogenicity are normal with clear cortico-medullary differentiation. The cortical thicknesses are normal. The renal sinus shows normal echogenicity and thickness. P-C systems are not dilated.

**URINARY BLADDER :** Is well filled. Wall thickness is within normal limit. No intravesicle lesion is seen

**Prostate:** Normal size regular in shape. Echogenicity is homogenous.

**COMMENT:** Normal Study.

Sonologist



**Dr. Asma Ahmed**  
MBBS,CMU,DMU  
PGT(Gynae & obs)  
Advanced Training in TVS

**DEPARTMENT OF RADIOLOGY & IMAGING**

ID. No. : 23020181 Receive: 07/02/2023 Print: 07/02/2023  
Patient's Name : MD SADRUL AMIN  
Age : 37 Yrs Sex : M  
Refd. by : Dr. Mir Md. Raihan MBBS,(DU),CCD(BIRDEM),PGT(Eye),DFM

**X-RAY OF CHEST (DIGITAL)**

**Diaphragm** : Both hemidiaphragm are normal in position.  
C-P angles are clear.

**Heart** : Normal in T.D.

**Lung** : Lung fields are clear.

**Bony thorax** : Reveals no abnormality.

**Comments** : Normal chest skiagram.

  
**Prof. Dr. Md. Mojibor Rahman**  
MBBS, DMRD (Radiology & Imaging)  
Head of the Department (Radiology & Imaging)  
Sylhet Women's Medical College Hospital



|                |                                        |         |              |
|----------------|----------------------------------------|---------|--------------|
| Patient's Name | : MD SADRUL AMIN                       | Date    | : 07/02/2023 |
| Age            | : 37 Yrs                               | CDC NO: | C/O/5130     |
| Sex            | : Male                                 |         |              |
| Referred by    | : Dr. Mir Md. Raihan - MBBS, (DU), DFM |         |              |

## Psychometric Test

| Test Name                                                         | Remarks                                            |
|-------------------------------------------------------------------|----------------------------------------------------|
| <b>1.APTITUDE TEST</b>                                            |                                                    |
| Numerical Reasoning test                                          | Poor / <del>Good</del> / very good / excellent     |
| Verbal Reasoning test                                             | Poor / <del>Good</del> / very good / excellent     |
| Inductive reasoning test                                          | Poor / <del>Good</del> / very good / excellent     |
| Diagrammatic Reasoning test                                       | Poor / <del>Good</del> / very good / excellent     |
| Logical Reasoning test.                                           | Poor / <del>Good</del> / very good / excellent     |
| Error checking test                                               | Poor / <del>Good</del> / very good / excellent     |
| <b>2.Skill Test</b>                                               | Poor / <del>Good</del> / very good / excellent     |
| <b>3.Personality Test</b>                                         | INFJ / ENFJ / <del>ISFJ</del> / ENTP / ESFJ / ESFP |
| <b>4.Watson Glaser test(Critical Thinking Test)</b>               |                                                    |
| Arguments                                                         | Poor / <del>Good</del> / very good / excellent     |
| Assumptions                                                       | Poor / <del>Good</del> / very good / excellent     |
| Deductions                                                        | Poor / <del>Good</del> / very good / excellent     |
| Interpreting Information's                                        | Poor / <del>Good</del> / very good / excellent     |
| Inferences                                                        | Poor / <del>Good</del> / very good / excellent     |
| <b>5.Situational Judgment Test.</b>                               | Poor / <del>Good</del> / very good / excellent     |
| Poor: <6 <del>Good: 6-7</del> very good: 7-8      excellent: 8-10 |                                                    |

**COMMENTS: HE IS MENTALLY FIT FOR SHIP JOB**

**Dr. Mir Md. Raihan**

MBBS (DU), DFM, CCD (Birdem), PGT (ophth)

Reg- A55144 BGD-016(MMC)

DG Shipping Bangladesh Approved

Malaysian Medical Council Approved

General Physician

Radical Hospitals Limited

ID: 0

07-02-2023 01:01:43 PM

JED SADRUL AMIN  
Male 37 Years

Diagnosis Information:

Sinus rhythm  
Normal ECG

|         |                 |     |
|---------|-----------------|-----|
| HR      | : 91            | bpm |
| P       | : 102           | ms  |
| PR      | : 174           | ms  |
| QRS     | : 96            | ms  |
| QT/QTc  | : 348/429       | ms  |
| P/QRS/T | : 61/67/27      | °   |
| RV5/SV1 | : 1.51/2.10/2.1 | mV  |

Report Confirmed by:



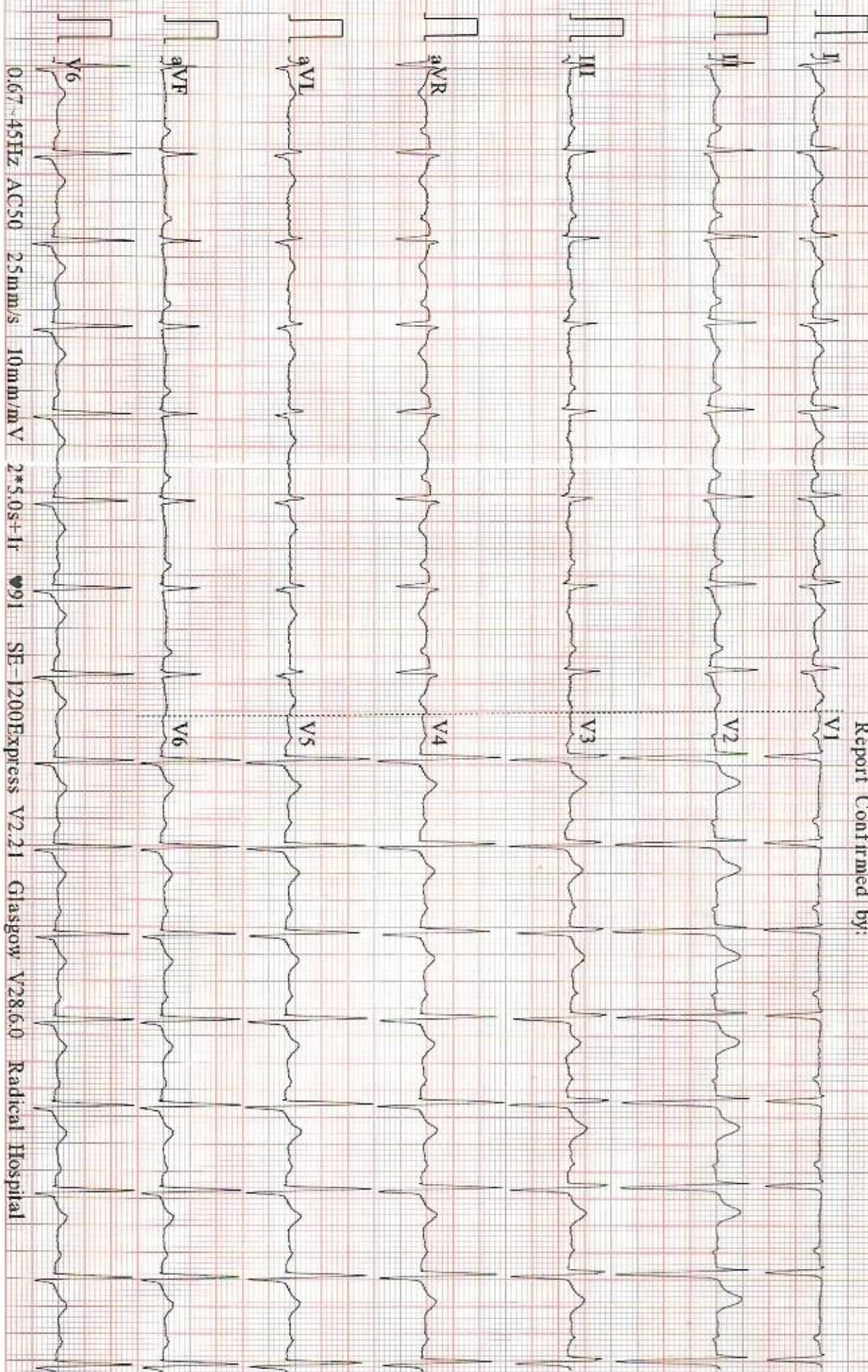

## AUDIOLOGICAL REPORT

Patient Name : MD SADRUL AMIN

07/02/2023

Age : 37 Yrs

Address : RHL, UTTARA

Referred By : Dr. Mir Md. Raihan , MBBS,(DU), DFM



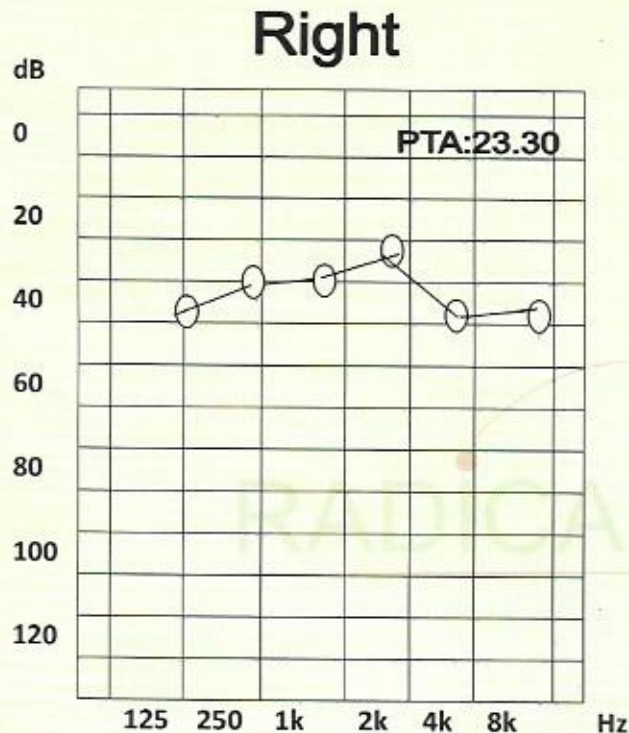

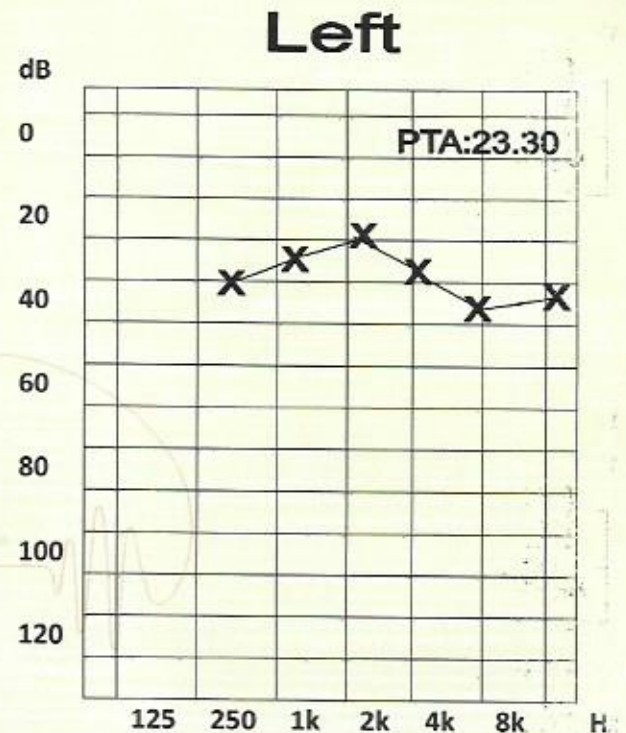

0-25= Normal Hearing.  
26-40= Mild Hearing Loss.  
41-55= Moderate Hearing Loss.  
56-70= Moderately Severe Hearing Loss.  
71-90= Severe Hearing Loss.  
91-120= Profound Hearing Loss.

|                  | Right Ear | Left Ear |
|------------------|-----------|----------|
| Air Unmasking OX |           |          |
| Bone Unmasking   |           |          |
| Air Masking OX   |           |          |
| Bone Masking ΔΔ  |           |          |

Remark's:-

Right Ear: Normal Hearing.

Left Ear: Normal Hearing.

## TREADMILLSTRESS TEST

|               |                     |           |            |     |      |
|---------------|---------------------|-----------|------------|-----|------|
| Patient ID    | 23020181            | Test Date | 07-02-2023 |     |      |
| Patient Name  | MD SADRUL AMIN      | Age       | 37 Yrs     | Sex | Male |
| Attending Dr. | Dr. ROSEYAT PERVEEN |           |            |     |      |

**Total Exercise Time** : 09:10 Min  
**Max.HR attained** : 163 bpm.  
**% of max.pred. hR** : 98 %  
**Max. Pred HR** : 167 bpm.  
**Maximum BP** : 150/90 mmHg.  
**Max. work load attained** : 13.10METS.  
**Indication** : Screening for IHD.  
**Risk Factors** :  
**Reason for Termina** : Attainment of THR.  
**Test Profile** : BRUCE  
**Symptoms** :  
**Summary Result** ⇒ **NEGATIVE**  
**Comments** :

- MD SADRUL AMIN performed stress test in Bruce protocol for the evaluation of IHD (angina pectoris).
- Exercise capacity was good.
- Inotropic and chronotropic responses were normal.
- Stress test was terminated because of Attainment of THR
- ECG at rest showed no abnormality.
- ECG during exercise & Recovery showed no significant ST-T changes.

**Conclusion** : Stress test is **NEGATIVE** for ECG evidence of promotable myocardial ischemia.

  
**Dr. ROSEYAT PERVEEN**  
 MBBS, MD (Cardiology), NICVD, Dhaka  
 Consultant, IBN SINA D-Lab, Uttara, Dhaka