

DATE: 27/02/2023

RefNo: 217

TO WHOM IT MAY CONCERN

THIS IS TO CERTIFY THAT HE IS MR. MOZAMMEL HAQUE, AGE 61+ YEARS MALE, CDC NO: C/O/1115, PASSPORT NO: A00183396, SEAMAN CAME TO ME FOR MEDICAL CHECK-UP. ON PHYSICAL EXAMINATION AND ON RELEVANT INVESTIGATIONS HE IS MEDICALLY FIT TO CONTINUE SHIP JOB.

THIS IS FOR YOUR KIND INFORMATION AND TAKE NECESSARY ACTION PLEASE.



DR. MIR MD. RAIHAN

MBBS (DU), Reg. No. A-55144 (BMDC)

Reg. No. BGD-016 (MMC)

DG Shipping Approved (BD)

General Physician

Radical Hospitals Limited

Id No : 0666 **Date** : 23-Feb-2023 **D.Date** : 23-Feb-2023
Patient's Name : MOZAMMEL HAQUE **Age** : 61Y 2M 21D **Gender** : Male
Specimen : Blood
Doctor Name : Dr. Mir Md. Raihan MBBS,(DU),CCD(BIRDEM),PGT(Eye),DFM **CDC NO**:C/O/1115

Haematology Report

(Relevant estimations were carried out by Mythic-One Auto Haematology Analyzer & checked manually)

Parameter Name	Results	Reference Range
Hemoglobin (Hb)	13.8 gm/dl	M:13-18 gm/dl. F:11.5-16.5 gm/dl. Child:10-13 gm/dl.
ESR(Westergreen)	06 mm/1st hr	Infant: (One year):8-10 gm/dl. Male:0-10, F:0-20 mm/1st hr.
Total WBC Count(TC)	8,400 /cumm	Adult: 4000 - 11000/cumm. Children: 5,000-15,000/cumm Infant(One Year): 6,000-18,000/cumm
Differential WBC Count (DC)		
Neutrophils	62 %	Child: 25-66 %, Adult: 40-75 %
Lymphocytes	33 %	Child: 52-62 %, Adult: 20-50 %
Monocytes	03 %	Child: 03-07 %, Adult: 02-10 %
Eosinophils	02 %	Child: 01-03 %, Adult: 01-06 %
Basophils	00 %	Adult: 00-01 %
Total Cir. Eosinophils	168 /cumm	50-450/cumm
Total RBC Count	4.69 m/ul	M: 4.5-6.5, F:3.8-5.8 m/ul
HCT/PCV	38.9 %	M: 40-54%, F:37-47%
MCV	82.9 fL	76 - 94 fL
MCH	29.4 pg	27 - 32 pg
MCHC	35.5 g/dL	29 - 34 g/dL
RDW	12.7 %	11 - 16 %
PDW	13.7 fL	35 - 56 fl
Total Platelete Count (PC)	2,72,000 /cumm	150,000-450,000/cumm
MPV	7.8 fL	7.0 - 11.0 fL
PCT	0.212 %	0.1 - 0.4 %
Bleeding Time(BT)	%	10 - 18 %
Cloting Time(CT)	%	0.1 - 0.2 %



Checked By
Medical Technologist

Dr. Sumaiya Khatun
MBBS,MD(Gold Medalist) (BSMMU)
Associate Professor
Dept. Of Microbiology
East West Medical College & Hospital.

Bill No	DIA23020666	Received Date	23/02/2023
Patient's Name	MOZAMMEL HAQUE		
Patient's Age	61Y 2M 21D	Patient's Sex	Male
Ref. by	Dr. Mir Md. Raihan MBBS,(DU),CCD(BIRDEM),PGT(Eye),DFM	CDC NO	C/O/1115
Sample	BLOOD		

BIOCHEMISTRY REPORT

Test Name	Result	Reference Range
Random Blood Sugar (RBS)	6.0 mmol/l	4.2 – 6.4 mmol/l
HbA1C	5.6%	4.2 - 6.7 %
Serum Creatinine	1.1 mg/dl	0.3 - 1.3 mg/dl

Lipid profile

Serum Cholesterol	166 mg/dl	up to 200 mg/dl
Serum HDL- Cholesterol	41 mg/dl	>35 mg/dl
Serum Triglyceride	132 mg/dl	50 - 150 mg/dl
Serum LDL- Cholesterol	96 mg/dl	<130 mg/dl

REMARKS (IF ANY)

IN VIEW OF THE LIVER FUNCTION TEST RESULT, HIS BLOOD IS FREE FROM TOXIC EFFECT OF CHEMICALS.

Checked By

Medical Technologis
Radical Hospitals Ltd.


Dr. Sumaiya Khatun
BBS, MD (Microbiology)
Associate Professor
Dept. of Microbiology
East West Medical College and Hospital

Bill No	DIA23020666	Received Date	23/02/2023
Patient's Name	MOZAMMEL HAQUE		
Patient's Age	61Y 2M 21D	Patient's Sex	Male
Ref. by	Dr. Mir Md. Raihan MBBS,(DU),CCD(BIRDEM),PGT(Eye),DFM	CDC NO	C/O/1115
Sample	BLOOD		

SEROLOGICAL REPORT

<u>Test Name</u>	<u>Result</u>
HBsAg (Method : (ICT)	Negative



RADICAL
HOSPITAL
 LIMITED

Checked By

Medical Technologis
 Radical Hospitals Ltd.


  Dr. Sumaiya Khatun
 MBBS, MD (Microbiology)
 Associate Professor
 Dept. of Microbiology
 East West Medical College and Hospital

Bill No	DIA23020666	Received Date	23/02/2023
Patient's Name	MOZAMMEL HAQUE		
Patient's Age	61Y 2M 21D	Patient's Sex	Male
Ref. by	Dr. Mir Md. Raihan MBBS,(DU),CCD(BIRDEM),PGT(Eye),DFM	CDC NO	C/O/1115
Sample	URINE		

URINE ROUTINE EXAMINATION

PHYSICAL EXAMINATIONMICROSCOPIC EXAMINATION

Quantity	Sufficient	CELLS / HPF	
Color	Straw	R B C	Nil
Appearance	Clear	Pus Cells	1-2/HPF
Sediment	Nil	Epithelial	1-2/HPF

CHEMICAL EXAMINATIONCASTS / LPF

Reaction	Acidic	R B C	Nil
Albumin	NIL	W B C	Nil
Sugar	NIL	Epithelial	Nil
Ex.Phosphate	Nil	Granular	Nil
		Hyaline	Nil

ON REQUESTCRYSTALS & OTHERS

Bile Salt	Not Done	Urates	Nil
Bile Pigment	Not Done	Uric Acid	Nil
Ketones	Not Done	Calcium oxalate	Nil
Urobilinogen	Not Done	Amor. Phos	Nil
B.J. Protein	Not Done	Hippurate crystal	NIL

Checked By

 Medical Technologist
 Radical Hospitals Ltd.


  Dr. Sumaiya Khatun
 MBBS, MD (Microbiology)
 Associate Professor
 Dept. of Microbiology
 East West Medical College and Hospital



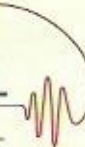

DEPARTMENT OF RADIOLOGY & IMAGING

ID. No. : 23020666 Receive: Print: 23/02/2023
Patient's Name : MOZAMMEL HAQUE
Age : 61 YRS Sex : M
Refd. by : Dr. Mir Md. Raihan MBBS,(DU),CCD(BIRDEM),PGT(Eye),DFM

ELECTROCARDIOGRAM (E.C.G) REPORT

Rate : 85 b/min
Rhythm : Regular
P-Wave : Normal
P-R Interval : Normal
QRS Complex : Normal
ST. Segment : Is electric
T. Wave : Normal

Impression : Findings are within normal limit.

Dr. Debashish Paul
MBBS, MD (Cardiology)
Associate Professor
Department of Cardiology
Sylhet Women's Medical College Hospital

ID: 7

23-02-2023 01:17:39 PM

McDonnell + McNeil
Male
62 Years

HR	: 64	bpm
P	: 104	ms
PR	: 150	ms
QRS	: 82	ms
QT/QTc	: 402/415	ms
P/QRS/T	: 61/43/43	°
RV5/SV1	: 1.672/1.193	mV

Diagnosis Information:
Sinus arrhythmia with PVC(s)
Borderline ECG

Report Confirmed by:



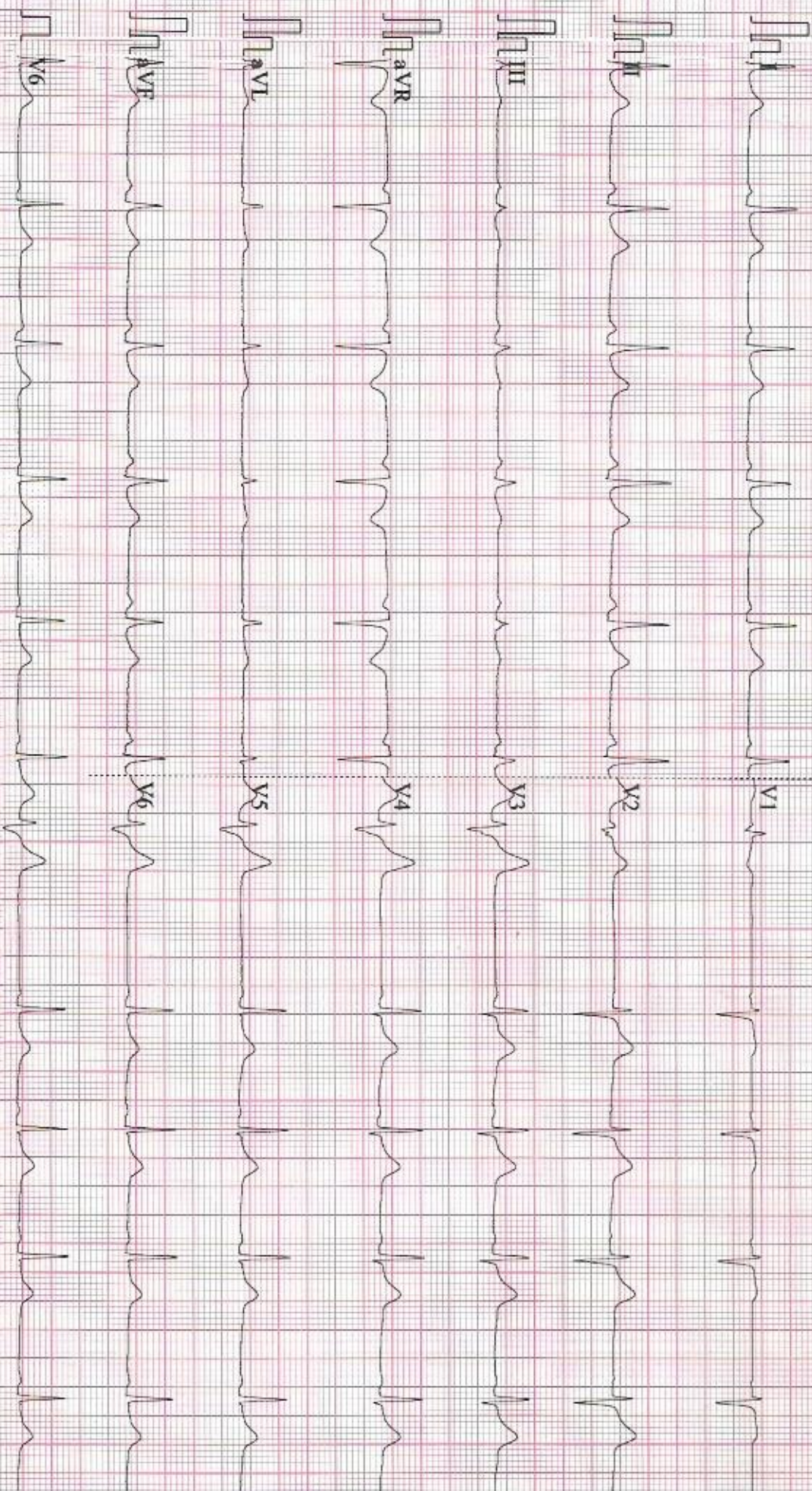

DEPARTMENT OF RADIOLOGY & IMAGING

ID. No. : 23020666 Receive: 23/02/2023 Print: 23/02/2023
Patient's Name : **MOZAMMEL HAQUE**
Age : 61 Yrs Sex : M
Refd. by : Dr. Mir Md. Raihan MBBS,(DU),CCD(BIRDEM),PGT(Eye),DFM

X-RAY OF CHEST (DIGITAL)

Diaphragm : Both hemidiaphragm are normal in position.
C-P angles are clear.

Heart : Normal in T.D.

Lung : Lung fields are clear.

Bony thorax : Reveals no abnormality.

Comments : Normal chest skiagram.



Prof. Dr. Md. Mojibor Rahman
MBBS. DMRD (Radiology & Imaging)
Head of the Department (Radiology & Imaging)
Sylhet Women's Medical College Hospital

Bangladesh Eye Hospital Uttara Limited

Plot # 27, Nandan Kanon Orchard point, Sonargaon Janapath Road, Sector # 07, Uttara, Dhaka-1230, Bangladesh,
 Help Line : +88 01787-665944, Phone : +88 02-8933041, 02-8933042, E-mail : info.uttara@bdeyehospital.com, Web : www.bdeyehospital.com

Mozammel Haque (62 m)

23 FEB 2023

ce

- Routine check up

6/12 (R)
 6/12 | unaided

6/6
 6/6 | BeVA
 B^NS
 e
 glam

SIL finding

WNL

Rx

Aquafresh

2 pairs x

2 15

Name : Mozammel Haque Date : 23 FEB 2023 Age : 62 m

		Sphere	Cylinder	Axis	Acuity
Distance	Right	+1.00	-0.75	70°	6/6
	Left	—	-1.00	85°	6/6

Near Addition	Right	Left
	+2.00	+2.00

UNIFOCAL / BIFOCAL / VARIFOCAL
 FOR CONSTANT USE / FOR READING
 IPD -

Dr. Nishat Parveen
 MBBS, FCPS (Eye), BCS (Health)
 Fellow Oculoplasty & Facial Aesthetics
 Singapore National Eye Centre
 Associate Professor (Oculoplasty)
 National Institute of Ophthalmology & Hospital (NIO & H), Dhaka

61.5, plastic, anti-reflective

- 0.25 - 1.00 86
 - 0.25 - 1.00 86
 S. E. - 0.75

PD: 61.5

TOPCON

BEH UTTARA LTD.

PTO

Consultant Ophthalmologists

- Prof. Dr. Md. Abdul Quader
- Prof. Dr. Md. Anisuzzaman
- Dr. Md. Ashiqur Rahman Akanda
- Dr. A.S.M. Moin Uddin
- Dr. Mohammad Alauddin
- Lt. Col. Dr. Billal Hossain
- Dr. Farhana Yunus
- Dr. Farhat Jahan

- Dr. Md. Irtekar Iqbal (Rajju)
- Dr. Mukti Rani Mitra
- Dr. Nishat Parveen
- Dr. Nazmus Sakeb
- Prof. Dr. Syed Abdul Wadud
- Prof. Dr. Shawkat Ara Shakoor Milly
- Dr. Shams Mohammed Noman
- Dr. Shah M. Rezaul Karim

- Prof. Dr. Sohana Sharmin Gazi
- Dr. Sabrina Rahmatullah
- Dr. Tanvir Ahmed
- Prof. Zakia Wadud
- Prof. Dr. S.M. Munirul Huq
- Dr. Saleha Sultana Pushpo
- Dr. Moin Uddin Ahmed
- Dr. Nasima Ahmed



IBN SINA D. LAB & CONSULTATION CENTER, UTTARA

Exercise Tolerance Test (ETT) (TREADMILL METHOD)



I.D. No	U925434	Received date : 23 Feb 2023	Printed date: 23 Feb 2023 10:11PM
Name of Patient	MOZAMMEL HAQUE	Age : 61 y(s)	Gender: Male
Examination	ETT		
Ref. By	RADICAL HOSPITAL LTD		

Indication	Screening for IHD	Maximum HR attained	157
Risk Factors	Smoking.	Maximum BP achieved	159
Exercise Protocol	BRUCE	Maximum Predictive HR	150/95
Total Exercise Time (Min)	9.04	% of maximum Predictive HR	98
Reason for Termination	Attainment of THR.	Maximum work load attained (METS)	12.0

Summary:

- ☐ MOZAMMEL HAQUE performed stress test in Bruce protocol for the evaluation of IHD (angina pectoris).
- ☐ ECG at rest shows no abnormality.
- ☐ Exercise capacity was good.
- ☐ Inotropic and chronotropic responses were appropriate to exercise.
- ☐ No arrhythmia or electric disturbance was recorded during exercise.
- ☐ Stress test was terminated because of attainment of THR.
- ☐ ECG during exercise & recovery shows no significant ST depression.

Impression: Stress test is NEGATIVE for ECG evidence of provokable myocardial ischaemia.

mak

Dr. Md. Abul Khair

MBBS (DMC) D-Card(NICVD), FCPS (CARD)

CARDIOLOGIST

Associate Professor, Cardiology, NICVD

Advance training on Echocardiography JROP (India)

Consultant, IBN SINA D. Lab & Consultation center, Uttara.