

REPORT OF MEDICAL EXAMINATION OF SEAFARER BY AN APPROVED MEDICAL EXAMINER.

As per Merchant Shipping (Medical Examination) Rules 2000 and ISM / STCW code 1/9 and ILO convention 147 (MLC 2006)

DR. MIR MD. RAIHAN MBBS, (DU), DFM

RADICAL HOSPITAL LIMITED,

35 SHAH MAKDUM AVENUE, UTTARA, DHAKA-1230.

TEL: +88027920116, +88 01955567000. EMAIL: radical_hospitals@yahoo.com

Name: MD SAIFUL ISLAM BHUDYAN

Sex: m

Serial No:

Date of Birth: 30/11/1976

PP/CDC: 21010716

Rank: Third OFF

Vessel: AMT

Type: oil/chem

Route: FGN

Home Address: RAJEURSE, COMILLA

Company Name: V group

Medical History

Please answer the following to the best of your knowledge.

Is there any past / present history of any of the following	Candidate Declaration		Examiner Record			Candidate Declaration		Examiner Record	
	Yes	No	Yes	No		Yes	No	Yes	No
Severe one-sided headaches (Migraine)		☒		☒	Hernia / Hydrocoele / Appendicitis		☒		☒
Head Injury / Concussion / Loss of Memory		☒		☒	High / Low blood pressure / Heart disease		☒		☒
Fits / Epilepsy / Dizziness / Fainting		☒		☒	Asthma / Bronchitis / Tuberculosis		☒		☒
Eye / Vision Problems (Glasses, etc)		☒		☒	Allergy / Skin disease		☒		☒
Hearing Impairment		☒		☒	Infection / Contagious Disease		☒		☒
Ear / Nose / Throat problems		☒		☒	Addiction to alcohol / drugs / tobacco		☒		☒
Stomach / Bowel disorders		☒		☒	Fracture / Dislocation / Injury / Amputation		☒		☒
Gall stones / Kidney disorders		☒		☒	Major / Minor Operation		☒		☒
Jaundice / Liver Disease		☒		☒	Diabetes		☒		☒
Piles / Varicose veins		☒		☒	Nervous / Mental disease / Sleep disorder		☒		☒
Blood Disorder		☒		☒	Malignant disease (Cancer)		☒		☒
Female Disorder		☒		☒	Signed off on medical grounds / Declared Unfit		☒		☒

Medical Examination

Height	Weight in Kgs	Chest Insp-Exp	Blood Pressure in mm of Hg	Pulse-Beats / min	Resp. Rate / min	General Condition							
165cm	75kg	43-41	110/84mm	78/min	19/min	G.W.							
Distant Vision	Uncorrected	Corrected	Field of Vision	Audiometry	Hz	500	1000	2000	3000	4000	5000	6000	8000
Right Eye	6/6		Normal	Right Ear	dB	20	20	20					
Left Eye	6/6		Normal	Left Ear	dB	20	20	20					
Colour Vision	Ishihara	Normal	Abnormal	Hearing	Right Ear								
	Other	Normal	Abnormal		Left ear								

Systemic Examination

Systemic Examination	Normal	Abnormal	Notes		Respiratory system	Cardiovascular system	Per Abdomen	Genito-urinary system	Others	Hernia / Hydrocoele	Varicose Veins	Fissure/Fistula/Piles
Head & Neck	☒		FIT FOR SEA SERVICE AS PER MLC 2006 Enhanced GARD Medicals done		☒	☒	☒	☒	☒	☒	☒	☒
Eyes	☒				☒	☒	☒	☒	☒	☒	☒	☒
Ears / Nose / Throat	☒				☒	☒	☒	☒	☒	☒	☒	☒
Teeth / Oral Cavity	☒				☒	☒	☒	☒	☒	☒	☒	☒
Musculo-skeletal system	☒				☒	☒	☒	☒	☒	☒	☒	☒
Nervous system	☒				☒	☒	☒	☒	☒	☒	☒	☒
Reflexes	☒				☒	☒	☒	☒	☒	☒	☒	☒
Skin	☒				☒	☒	☒	☒	☒	☒	☒	☒

Investigations

Blood	Result	Normal	Urine
Hemoglobin	13.2 gm%	14-16 gm %	Colour
Total WBC count	6.800 cu.mm	4000-11000 / cu.mm	Specific Gravity
Neu 50 % Lymph	25 % Eos 2 % Bas 00 % Mo 02 %		pH
Malaria parasite	Not Found		Albumin
ESR	06 mm / 1st hour	1-15 mm / hr	Sugar
SGPT	21 U/L	9-43 U / L	Bile pigment
S.Cholesterol	NI mg/dl	145-260 mg / dl	Bile salts
S.Triglycerides	NI mg/dl	upto 200 mg / dl	Occult blood
Blood Sugar	NI mg/dl	upto 125 mg %	RBC cells
HbsAg	NI		Leucocytes
HIV I & II	NI		Others
VDRL	NI		
Others	GGTP U/L		
Blood Group			



ECG: Normal TMT: NI

X-Ray: Chest: Normal

Spirometry: NI

Drugs of Abuse: Negative

USG: Normal

Result of Medical Examination

On the basis of the examinee's history, clinical examination and diagnostic tests, I, Dr. MIR MD RAIHAN, hereby declare the examinee medically Fit / Unfit / Temporarily unfit / Permanently unfit / Should be re-examined in days / weeks / months.

Remarks / Recommendations

I, Doctor's Name: DR. MIR MD. RAIHAN certify that all information required under Annexure E & F of M.S. (Medical Examination) Rules 2000 is incorporated in this Certificate

This certificate is valid till: 29 AUG 2025

Candidate's Signature

Date: 30 AUG 2023



Doctor's signature: DR. MIR MD. RAIHAN MBBS (DU), DFM, CCD (Birdem), PGT (Ophth) BMDC A-55144, MMC-BGD-016 DG Shipp.ng Bangladesh Approved General Physician Radical Hospitals Limited.

04.2023.4690



MEDICAL CERTIFICATE FOR PERSONNEL SERVICE ON BOARD REPUBLIC OF PANAMA

SURNAME: MD SHIFUL ISLAM BHUIYAN

GIVEN NAME (S):

DATE OF BIRTH:

DAY 30 MONTH 11 YEAR 1996

PLACE OF BIRTH

CITY COMILLA COUNTRY BANGLADESH

SEX

MALE ☒

FEMALE ☐

POSITION ON BOARD:

MASTER ☐

DECK OFFICER ☒

ENGINEERING OFFICER ☐

RADIO OPERATOR ☐

RATING ☐

MAILING ADDRESS OF APPLICANT:

DECLARATION OF THE AUTHORIZED PHYSICIAN

VISION		COLOR TEST TYPE	HEARING
	WITHOUT GLASSES	WITH GLASSES	
RIGHT EYE	6/6	—	RIGHT EAR
LEFT EYE	6/6	—	LEFT EAR

COLOR TEST TYPE:
☐ BOOK
☒ LANTERN
YELLOW RED
GREEN BLUE

Confirmation that identification documents were checked at the point of examination: YES ☒ NO ☐

Hearing meets the standards in STCW Code, Section A-1/9? YES ☒ NO ☐ NOT APPLICABLE ☐

Unaided hearing satisfactory? YES ☐ NO ☐

Visual acuity meets standards in STCW Code, Section A-1/9? YES ☒ NO ☐

Colour vision meets standards in STCW Code, Section A-1/9? YES ☒ NO ☐
(the visual test is required every six years)

Date of the last colour vision test: (Day/Month/Year) 30 AUG 2023

Are glasses or contact lenses necessary to meet the required vision standards? YES ☐ NO ☒

Able for watchkeeping? YES ☐ NO ☐

Is applicant taking any non-prescription or prescription medications? YES ☐ NO ☒

Is the seafarer free from any medical condition likely to be aggravated by service at sea or to render the seafarers unfit for such service or to endanger the health of other persons on board? YES ☐ NO ☒

Hereby I declare that I am in knowledge of the contents of the Physical Examination.

Signature of Applicant

Name of Applicant

Date

CIRCLE APPROPRIATE CHOICE: (HE / SHE) IS FOUND TO BE (FIT / NOT FIT) FOR DUTY AS A (MASTER / DECK OFFICER / ENGINEERING OFFICER / RADIO OPERATOR / RATING) (WITHOUT ANY / WITH THE FOLLOWING) RESTRICTIONS:

FIT FOR DUTY ON BOARD SHIP

NAME AND DEGREE OF PHYSICIAN: DR. MIR MD. RAIHAN MBBS, (DU), DFM REG: A-55144

ADDRESS: RADICAL HOSPITAL LIMITED SECTOR-12, UTTARA, DHAKA-1230

NAME OF PHYSICIAN'S CERTIFICATING AUTHORITY: DG SHIPPING BANGLADESH

DATE OF ISSUE PHYSICIAN'S CERTIFICATE: 06-MAY-2014

SIGNATURE OF PHYSICIAN:

STAMP OF PHYSICIAN:

DATE:

EXPIRY DATE OF CERTIFICATE:

29 AUG 2025

30 AUG 2023

This certificate is issued by the Panama Maritime Authority in compliance with the requirements of the STCW Convention, 1978, as amended and the Maritime Labour Convention, 2006.

DR. MIR. MD. RAIHAN
MBBS (DU), DFM, CCD (Bitem), PGT (Ophth)
BMDC A-55144, MMC-BGD-016
DG Shipping Bangladesh Approved
General Physician
Radical Hospitals Limited.

Id No : 1434 **Date** : 29-Aug-2023 **D.Date** : 29-Aug-2023
Patient's Name : MD SAIFUL ISALM BHUIYAN **Age** : 27Y 0M 0D **Gender** : Male
Specimen : Blood
Doctor Name : Dr. Mir Md. Raihan MBBS,(DU),CCD(BIRDEM),PGT(Eye),DFM CDC NO:C/O/9716

Haematology Report

(Relevant estimations were carried out by Mythic-One Auto Haematology Analyzer & checked manually)

Parameter Name	Results	Reference Range
Hemoglobin (Hb)	13.3 gm/dl	M:13-18 gm/dl. F:11.5-16.5 gm/dl. Child:10-13 gm/dl.
ESR(Westergreen)	06 mm/1st hr	Infant: (One year):8-10 gm/dl. Male:0-10, F:0-20 mm/1st hr.
Total WBC Count(TC)	6,800 /cumm	Adult: 4000 - 11000/cumm. Children: 5,000-15,000/cumm Infant(One Year): 6,000-18,000/cumm
Differential WBC Count (DC)		
Neutrophils	59 %	Child: 25-66 %, Adult: 40-75 %
Lymphocytes	35 %	Child: 52-62 %, Adult: 20-50 %
Monocytes	04 %	Child: 03-07 %, Adult: 02-10 %
Eosinophils	02 %	Child: 01-03 %, Adult: 01-06 %
Basophils	00 %	Adult: 00-01 %
Total Cir. Eosinophils	136 /cumm	50-450/cumm
Total RBC Count	4.55 m/ul	M: 4.5-6.5, F:3.8-5.8 m/ul
HCT/PCV	34.9 %	M: 40-54%, F:37-47%
MCV	76.7 fL	76 - 94 fL
MCH	29.2 pg	27 - 32 pg
MCHC	38.1 g/dL	29 - 34 g/dL
RDW	14.1 %	11 - 16 %
PDW	15.2 fL	35 - 56 fL
Total Platelete Count (PC)	2,20,000 /cumm	150,000-450,000/cumm
MPV	8.2 fL	7.0 - 11.0 fL
PCT	0.180 %	0.1 - 0.2 %
Bleeding Time(BT)	%	10 - 18 %
Cloting Time(CT)	%	0.1- 0.2 %




   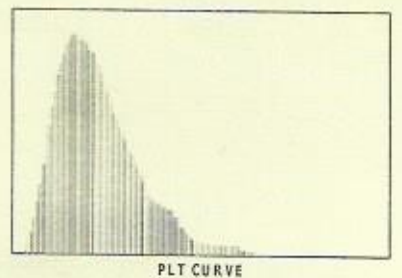  Checked By
 Medical Technologist


Dr. Sumaiya Khatun
 MBBS,MD(Gold Medalist) (BSMMU)
 Associate Professor
 Dept. Of Microbiology
 East West Medical College & Hospital.

Bill No	DIA23081434	Received Date	29/09/2023
Patient's Name	MD SAIFUL ISALM BHUIYAN		
Patient's Age	27Y 0M 0D	Patient's Sex	Male
Ref. by	Dr. Mir Md. Raihan MBBS,(DU),CCD(BIRDEM),PGT(Eye),DFM	CDC NO	C/O/9716
Sample	BLOOD		

BIOCHEMISTRY REPORT

Test Name

Result

Reference Range

Liver Function Test

Serum Bilirubin (Total)	0.9 mg/dl	0.2 - 1.1 mg/dl
Serum ALT (SGPT)	21 U/L	Up to 40 U/L
Serum AST (SGOT)	29 U/L	Up to 37 U/L
Serum Alkaline Phosphatase	128 U/L	98 - 279 U/L

Checked By

Medical Technologist
Radical Hospitals Ltd.

Dr. Sumaiya Khatun
M BBS, MD (Microbiology)
Associate Professor
Dept. of Microbiology
East West Medical College and Hospital

Bill No	DIA23081434	Received Date	29/08/2023
Patient's Name	MD SAIFUL ISALM BHUIYAN		
Patient's Age	27Y 0M 0D	Patient's Sex	Male
Ref. by	Dr. Mir Md. Raihan MBBS,(DU),CCD(BIRDEM),PGT(Eye),DFM CDC NO:C/O/9716		
Sample	Blood		

SEROLOGICAL REPORT

<u>Test Name</u>	<u>Result</u>
HIV 1 & 2 (Method : (ICT)	Negative
VDRL	Non-reactive


RADICAL
HOSPITAL
 LIMITED

Checked By



  Medical Technologist
 Radical Hospitals Ltd.


  Dr. Sumaiya Khatun
 MBBS, MD (Microbiology)
 Associate Professor
 Dept. of Microbiology

East West Medical College and Hospital

Bill No	DIA23081434	Received Date	29/08/2023
Patient's Name	MD SAIFUL ISALM BHUIYAN		
Patient's Age	27Y 0M 0D	Patient's Sex	Male
Ref. by	Dr. Mir Md. Raihan MBBS,(DU),CCD(BIRDEM),PGT(Eye),DFM CDC NO:C/O/9716		
Sample	URINE		

URINE ROUTINE EXAMINATION

PHYSICAL EXAMINATIONMICROSCOPIC EXAMINATION

Quantity	Sufficient	CELLS / HPF	
Color	Straw	R B C	Nil
Appearance	Clear	Pus Cells	0-1/HPF
Sediment	Nil	Epithelial	1-2/HPF

CHEMICAL EXAMINATIONCASTS / LPF

Reaction	Acidic	R B C	Nil
Albumin	NIL	W B C	Nil
Sugar	NIL	Epithelial	Nil
Ex.Phosphate	Nil	Granular	Nil
		Hyaline	Nil

ON REQUESTCRYSTALS & OTHERS

Bile Salt	Not Done	Urates	Nil
Bile Pigment	Not Done	Uric Acid	Nil
Ketones	Not Done	Calcium oxalate	Nil
Urobilinogen	Not Done	Amor. Phos	Nil
B.J. Protein	Not Done	Hippurate crystal	NIL

Checked By


Medical Technologist
Radical Hospitals Ltd.


Dr. Sumaiya Khatun
MBBS, MD (Microbiology)
Associate Professor
Dept. of Microbiology
East West Medical College and Hospital



Bill No	DIA23081434	Received Date	29/08/2023
Patient's Name	MD SAIFUL ISALM BHUIYAN		
Patient's Age	27Y 0M 0D	Patient's Sex	Male
Ref. by	Dr. Mir Md. Raihan MBBS,(DU),CCD(BIRDEM),PGT(Eye),DFM		
Sample	URINE	CDC NO:C/O/9716	

DRUG ABUSE TEST

METHOD: Immunochromatographic Assay (Rapid one Step Test)

Test Name	Result
-----------	--------

Drug Level of Urine

Cocaine	Negative
Morphine	Negative
Marijuana	Negative
Barbiturates	Negative
Amphetamines	Negative
Phencyclidine	Negative
Alcohol	Negative
Benzodiazepines	Negative
Methadone	Negative
Propoxyphene	Negative

Checked By

Medical Technologis
Radical Hospitals Ltd.

Dr. Sumaiya Khatun
MBBS, MD (Microbiology)
Associate Professor
Dept. of Microbiology
East West Medical College and Hospital

AUDIOLOGICAL REPORT

Patient Name : MD SAIFUL ISLAM BHUIYAN

29/08/2023

Age : 27 Yrs

Address : RHL, UTTARA

Referred By : Dr. Mir Md. Raihan , MBBS,(DU), DFM

Right



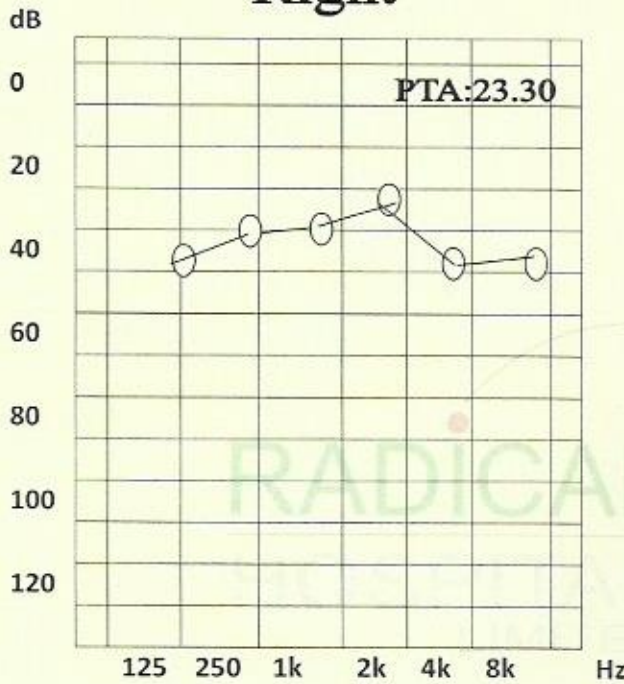

Left



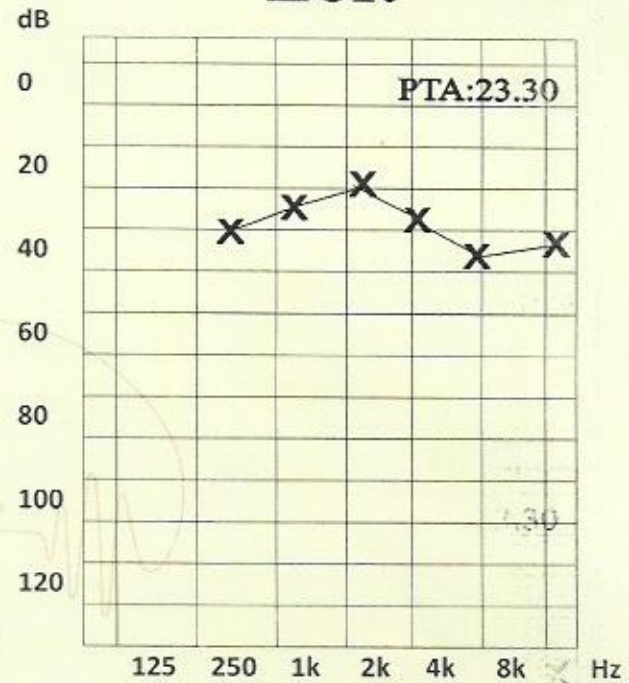

0-25= Normal Hearing.
26-40= Mild Hearing Loss.
41-55= Moderate Hearing Loss.
56-70= Moderately Severe Hearing Loss.
71-90= Severe Hearing Loss.
91-120= Profound Hearing Loss.

	Right Ear	Left Ear
Air Unmasking OX		
Bone Unmasking		
Air Masking OX		
Bone Masking ΔΔ		

Remark's:-

Right Ear: Normal Hearing.

Left Ear: Normal Hearing.

DEPARTMENT OF RADIOLOGY & IMAGING

ID. No.	: 23081434	Receive: 29/08/2023	Print: 29/08/2023
Patient's Name	: MD SAIFUL ISLAM BHUIYAN		
Age	: 27 Yrs	Sex	: M
Refd. by	: Dr. Mir Md. Raihan MBBS,(DU),CCD(BIRDEM),PGT(Eye),DFM		

X-RAY OF CHEST (DIGITAL)

Diaphragm : Both hemidiaphragm are normal in position.
C-P angles are clear.

Heart : Normal in T.D.

Lung : Lung fields are clear.

Bony thorax : Reveals no abnormality.

Comments : Normal chest skiagram.



Prof. Dr. Md. Mojibor Rahman
 MBBS. DMRD (Radiology & Imaging)
 Head of the Department (Radiology & Imaging)
 Sylhet Women's Medical College Hospital

Date: 29/08/2023

EYE EXAMINATION REPORT

NAME:	MD SAIFUL ISLAM BHUIYAN		
AGE:	27 YRS	RANK: 3 RD OFF	CDC NO: C/O/9716

VISUAL ACUITY:

RIGHT

LEFT

UNAIDED

6/6

6/6

AIDED

COLOUR VISION:

NORMAL / BLIND

OPINION

: UNFIT / FIT FOR EMPLOYMENT ON BOARD


  Dr. Mir Md. Raihan
 MBBS, PGT (Ophthalmology)
 Assistant Registrar (EX)
 East west Medical College & Hospital