



HAQUE & SONS LTD.



Rummana Haque Tower, 1267/A, Goshaidanga, Agrabad C/A, Chattogram, Bangladesh.
Tel : +880 2-333316214-6, Fax : +880-2 333310530

Accredited By : BMDC
Accreditation No : 68208

PATIENT CONTROL NUMBER
HS4606FF

MEDICAL EXAMINATION CERTIFICATE

SURNAME HOSSEN	FIRST NAME AND MUHAMMAD	MIDDLE NAME IQBAL
PLACE AND DATE OF BIRTH GAZIPUR 10-Jan-1981	PASSPORT NUMBER EF0770804	SEAMAN'S BOOK NUMBER CO4606
NATIONALITY : BANGLADESHI SEX : ☒ Male ☐ Female	VISIT TYPE	TRADING AREA : WORLD WIDE
PERMANENT HOME ADDRESS BALDHA, KALNI MADRASA, GAZIPUR SADAR, GAZIPUR, BANGLADESH	CONTACT NUMBER : 0088 01732234085	
	RANK : 1ST ASST ENGINEER	

Have you ever had any of the following conditions?

Condition	YES	NO	Condition	YES	NO
1 Eye/vision problem	☐	☒	18 Sleep problems	☐	☒
2 High blood pressure	☐	☒	19 Do you smoke?	☐	☒
3 Heart/vascular disease	☐	☒	20 Operation/surgery	☐	☒
4 Heart surgery	☐	☒	21 Epilepsy/seizures	☐	☒
5 Varicose veins	☐	☒	22 Dizziness/fainting	☐	☒
6 Asthma/bronchitis	☐	☒	23 Loss of consciousness	☐	☒
7 Blood disorder	☐	☒	24 Psychiatric problems	☐	☒
8 Diabetes	☐	☒	25 Depression	☐	☒
9 Thyroid problem	☐	☒	26 Attempted suicide	☐	☒
10 Digestive disorder	☐	☒	27 Loss of memory	☐	☒
11 Kidney problem	☐	☒	28 Balance problem	☐	☒
12 Skin problem	☐	☒	29 Severe headaches	☐	☒
13 Allergies	☐	☒	30 Ear/nose/throat problems	☐	☒
14 Infectious/contagious diseases	☐	☒	31 Restricted mobility	☐	☒
15 Hernia	☐	☒	32 Back problems	☐	☒
16 Genital disorders	☐	☒	33 Amputation	☐	☒
17 Pregnancy	☐	☒	34 Fractures/dislocations	☐	☒

If any of the above questions were answered "yes", please give details

Additional questions

	YES	NO
35 Have you ever been signed off as sick or repatriated from a ship?	☐	☒
36 Have you ever been hospitalised?	☐	☒
37 Have you ever been declared unfit for sea duty?	☐	☒
38 Has your medical certificate ever been restricted or revoked?	☐	☒
39 Are you aware that you have any medical problems, diseases or illnesses?	☐	☒
40 Do you feel healthy and fit to perform the duties of your designated position/occupation?	☒	☐
41 Are you allergic to any medications?	☐	☒

Comments:

FIT FOR DUTY ON BOARD SHIP

42 Are you taking any non-prescription or prescription medications?

If yes, please list the medications taken and the purpose(s) and dosage(s)

I hereby authorize the release of all my previous medical records from any health professionals, health institutions and public authorities to **Dr. Mir Md. Raihan** (approved medical practitioner) I also certify that my history contained above is true and any false statement will disqualify me from my employment, benefits and claims.

Signature of Seafarer

MEDICAL EXAMINATION

Weight 72kg	Height (cm) 165	BMI 26.4	Blood Pressure: Systolic 120 Diastolic 80	PULSE 78/min																								
<table border="1"> <tr> <th colspan="2">Ear</th> <th colspan="4">Audiometry</th> <th colspan="2">Hearing by Whisper Test</th> </tr> <tr> <td>Right</td> <td>☐ Adequate ☐ Inadequate</td> <td>500</td> <td>1000</td> <td>2000</td> <td>3000</td> <td>☒ Adequate ☐ Inadequate</td> <td>☐ Adequate ☐ Inadequate</td> </tr> <tr> <td>Left</td> <td>☐ Adequate ☐ Inadequate</td> <td></td> <td></td> <td></td> <td></td> <td>☒ Adequate ☐ Inadequate</td> <td>☐ Adequate ☐ Inadequate</td> </tr> </table>					Ear		Audiometry				Hearing by Whisper Test		Right	☐ Adequate ☐ Inadequate	500	1000	2000	3000	☒ Adequate ☐ Inadequate	☐ Adequate ☐ Inadequate	Left	☐ Adequate ☐ Inadequate					☒ Adequate ☐ Inadequate	☐ Adequate ☐ Inadequate
Ear		Audiometry				Hearing by Whisper Test																						
Right	☐ Adequate ☐ Inadequate	500	1000	2000	3000	☒ Adequate ☐ Inadequate	☐ Adequate ☐ Inadequate																					
Left	☐ Adequate ☐ Inadequate					☒ Adequate ☐ Inadequate	☐ Adequate ☐ Inadequate																					
Hearing meets the standards as laid down in STCW Code Section A-1/9? YES ☐ NO ☒																												

	Visual acuity				Visual fields	
	Unaided		Aided		Normal	Defective
	Right eye	Left eye	Right eye	Left eye	Right eye	Left eye
Distant			6/6	6/6		
Near						

Visual acuity meets the standard laid down in STCW Code Section A 1/9

Colour vision as per STCW CODE Section A 1/9:

☒ Normal☐ Doubtful☐ Defective

Date of last colour vision test: Date (day/month/year)

22 AUG 2023

	Normal	Abnormal		Normal	Abnormal
Head	☒	☐	Varicose veins	☒	☐
Sinuses, nose, throat	☒	☐	Vascular (inc. pedal pulses)	☒	☐
Mouth/teeth	☒	☐	Abdomen and viscera	☒	☐
Ears (general)	☒	☐	Hernia	☒	☐
Tympanic membrane	☒	☐	Anus (not rectal exam)	☒	☐
Eyes	☒	☐	G-U system	☒	☐
Ophthalmoscopy	☒	☐	Upper and lower extremities	☒	☐
Pupils	☒	☐	Spine (C/S, T/S and L/S)	☒	☐
Eye movement	☒	☐	Neurologic (full brief)	☒	☐
Lungs and chest	☒	☐	Psychiatric	☒	☐
Breast examination	☒	☐	General appearance	☒	☐
Heart	☒	☐	Skin	☒	☐

RESULTS OF ANCILLARY EXAMINATIONS

Chest X-Ray	<i>NAD</i>	BIO CHEMICAL (LIVER FUNCTION TEST)				Marijuana	☐ Positive	☒ Negative	
ECG	<i>NAD</i>	BILIRUBIN	<i>0.71</i>				Alcohol Test	☐ Positive	☒ Negative
BLOOD R/E:		SGPT	<i>N/E</i>				URINE R/E:	<i>NAD</i>	
DC(differential count)	<i>NAD</i>	SGOT	<i>25</i>				OTHERS		
HAEMOGLOBIN (HGB)	<i>12.1</i>	DRUG AND ALCOHOL TEST					HBsAg	☐ Reactive	☒ Nonreactive
ESR (WESTERGREN)	<i>05</i>	Morphine	☐ Positive	☐ Negative	HIV / AIDS Test		☐ Reactive	☒ Nonreactive	
WBC	<i>6.600</i>	Amphetamine	☐ Positive	☐ Negative	VDRL		☐ Reactive	☒ Nonreactive	
BLOOD GLUCOSE LEVEL		Phencyclidine	☐ Positive	☐ Negative	Blood Type		B+(VE)		
RANDOM	<i>5.2</i>	Barbiturates	☐ Positive	☐ Negative	Psychological Exam		<i>NAD</i>		
HBA1C	<i>5.57</i>	Cocaine	☐ Positive	☐ Negative	Others(KUB Ultrasound)		<i>N/E</i>		

Hereby I declare that I am in knowledge of the contents of the Physical examinations:

MUHAMMAD IQBAL HOSSEN

22 AUG 2023

Signature of Seafarer

Name of Seafarer

Date

Assessment of fitness for service at sea:

On the basis of the examinee's personal declaration, my clinical examination and the diagnostic test results recorded above, I declare the examinee medically:

☒ Fit for lookout duties☐ Not fit for lookout duties

	Deck service	Engine service	Catering service	Other services
Fit	☐	☒	☐	☐
Unfit	☐	☐	☐	☐
☒ Without restrictions		☐ With restrictions		

Is the Seafarer free from any medical conditions likely to be aggravated by service at sea or to render the seafarer unfit for such service or to endanger the health of other persons on board?

☒ Yes	☐ No
---	-----------------------------

Describe restrictions (e.g., specific position, type of ship, trade area):

Action taken by medical examiner (e.g., referral):

Fitness Date:

22 AUG 2023

21 AUG 2025

Name and Signature of Authorized Physician

In Accordance with Medical Examination (Seafarers) Convention 1946 (NG-16) and STCW 1978/1996 as Amended, MLC 2006

MEDICAL CERTIFICATE FOR PERSONNEL SERVICE ON BOARD

SURNAME: HOSSEN		GIVEN NAME (S): MUHAMMAD IQBAL	
DATE OF BIRTH: DAY 10 MONTH 1 YEAR 1981		PLACE OF BIRTH: CITY GAZIPUR COUNTRY BANGLADESH	SEX: MALE ☐ FEMALE ☒
POSITION ON BOARD: MASTER DECK OFFICER ENGINEERING OFFICER RADIO OPERATOR RATING		MAILING ADDRESS OF APPLICANT: BLOCK-B, HOUSE NO-9, SOUTH CHAYA BITHI GAZIPUR SADAR, GAZIPUR BANGLADESH.	

DECLARATION OF THE AUTHORIZED PHYSICIAN

VISION			COLOR TEST TYPE	HEARING
	WITHOUT GLASSES	WITH GLASSES		
RIGHT EYE	—	6/6	BOOK LANTERN YELLOW mm RED mm GREEN mm BLUE mm	RIGHT EAR mm
LEFT EYE	—	6/6		LEFT EAR mm

Confirmation that identification documents were checked at the point of examination: YES ☒ NO ☐

Hearing meets the standards in STCW Code, Section A-1/9? YES ☒ NO ☐ NOT APPLICABLE ☐

Unaided hearing satisfactory? YES ☒ NO ☐

Visual acuity meets standards in STCW Code, Section A-1/9? YES ☒ NO ☐

Colour vision meets standards in STCW Code, Section A-1/9? YES ☒ NO ☐

(the visual test is required every six years)

Date of the last colour vision test: (Day/Month/Year)

22 AUG 2023

Are glasses or contact lenses necessary to meet the required vision standards? YES ☒ NO ☐

Able for watchkeeping? YES ☒ NO ☐

Is applicant taking any non prescription or prescription medications? YES ☒ NO ☐

Is the seafarer free from any medical condition likely to be aggravated by service at sea or to render the seafarers unfit for such service or to endanger the health of other persons on board? YES ☒ NO ☐

Hereby I declare that I am in knowledge of the contents of the Physical Examination.

MUHAMMAD IQBAL HOSSEN

22 AUG 2023

Signature of Applicant

Name of Applicant

Date

CIRCLE APPROPRIATE CHOICE: (HE / SHE) IS FOUND TO BE (FIT / NOT FIT) FOR DUTY AS A (MASTER / DECK OFFICER / ENGINEERING OFFICER / RADIO OPERATOR / RATING) (WITHOUT ANY / WITH THE FOLLOWING) RESTRICTIONS:

Fit for duty on board ship

NAME AND DEGREE OF PHYSICIAN: **DR. MIR MD. RAIHAN; M.B.B.S(D.U.)**

ADDRESS: **REDICAL HOSPITALS LIMITED, UTTARA, DHAKA-1230**

NAME OF PHYSICIAN'S CERTIFYING AUTHORITY: **REG NO.: A-55144, BANGLADESH MEDICAL AND DENTAL COUNCIL (B.M.D.C.)**

DATE OF ISSUE PHYSICIAN'S CERTIFICATE: **06-MAY-2014**

SIGNATURE OF PHYSICIAN

STAMP OF PHYSICIAN

DATE: **22 AUG 2023**

EXPIRY DATE OF CERTIFICATE:

21 AUG 2025

This certificate is issued in compliance with the requirements

of the STCW Convention, 1978, as amended and the Maritime Labour Convention, 2006.

DR. MIR MD. RAIHAN
MBBS (DU), DFM, CCD (Geriatr), PGT (Ophth)
BMDC A-55144, MMC-BGD-016
DG Shipping Bangladesh Approved
General Physician
Radical Hospitals Limited

Id No : 23081066 **Date** : 22-Aug-2023 **D.Date** : 22-Aug-2023
Patient's Name : MUHAMMAD IQBAL HOSSEN **Age** : 42Y 7M 12D **Gender** : Male
Specimen : Blood
Doctor Name : Dr. Mir Md. Raihan MBBS,(DU),CCD(BIRDEM),PGT(Eye),DFM CDC NO:C/O/4606

Haematology Report

(Relevant estimations were carried out by Mythic-One Auto Haematology Analyzer & checked manually)

Parameter Name	Results	Reference Range
Hemoglobin (Hb)	12.1 gm/dl	M:13-18 gm/dl. F:11.5-16.5 gm/dl. Child:10-13 gm/dl. Infant: (One year):8-10 gm/dl. Male:0-10, F:0-20 mm/1st hr.
ESR(Westergreen)	05 mm/1st hr	Adult: 4000 - 11000/cumm. Children: 5,000-15,000/cumm Infant(One Year): 6,000-18,000/cumm
Total WBC Count(TC)	6,600 /cumm	
Differential WBC Count (DC)		
Neutrophils	68 %	Child: 25-66 %, Adult: 40-75 %
Lymphocytes	27 %	Child: 52-62 %, Adult: 20-50 %
Monocytes	03 %	Child: 03-07 %, Adult: 02-10 %
Eosinophils	02 %	Child: 01-03 %, Adult: 01-06 %
Basophils	00 %	Adult: 00-01 %
Total Cir. Eosinophils	132 /cumm	50-450/cumm
Total RBC Count	4.06 m/ul	M: 4.5-6.5, F:3.8-5.8 m/ul
HCT/PCV	33.0 %	M: 40-54%, F:37-47%
MCV	81.3 fL	76 - 94 fL
MCH	29.8 pg	27 - 32 pg
MCHC	36.7 g/dL	29 - 34 g/dL
RDW	12.9 %	11 - 16 %
PDW	17.7 fL	35 - 56 fL
Total Platelete Count (PC)	2,73,000 /cumm	150,000-450,000/cumm
MPV	8.4 fL	7.0 - 11.0 fL
PCT	0.229 %	0.1 - 0.5 %
Bleeding Time(BT)	%	10 - 18 %
Cloting Time(CT)	%	0.1- 0.2 %



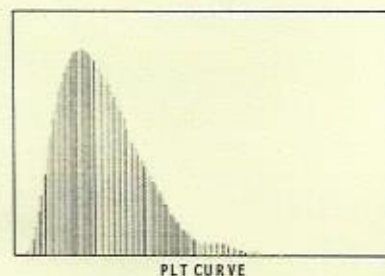

Checked By
Medical Technologist

Dr. Sumaiya Khatun
MBBS,MD(Gold Medalist) (BSMMU)
Associate Professor
Dept. Of Microbiology
East West Medical College & Hospital.

Bill No	DIA23081066	Received Date	22/08/2023
Patient's Name	MUHAMMAD IQBAL HOSSEN		
Patient's Age	42Y 7M 12D	Patient's Sex	Male
Ref. by	Dr. Mir Md. Raihan MBBS,(DU),CCD(BIRDEM),PGT(Eye),DFM CDC NO:C/O/4606		
Sample	BLOOD		

BIOCHEMISTRY REPORT

<u>Test Name</u>	<u>Result</u>	<u>Reference Range</u>
Serum Bilirubin (Total)	0.71 mg/dl	0.2 - 1.1 mg/dl
Serum AST (SGOT)	25 U/L	Up to 37 U/L
HbA1C	5.5 %	4.2 - 6.7 %

REMARKS (IF ANY)

IN VIEW OF THE LIVER FUNCTION TEST RESULT, HIS BLOOD IS FREE FROM TOXIC EFFECT OF CHEMICALS.

Checked By


  Medical Technologist
 Radical Hospitals Ltd.


  Dr. Sumaiya Khatun
 M BBS, MD (Microbiology)
 Associate Professor
 Dept. of Microbiology
 East West Medical College and Hospital

Bill No	DIA23081066	Received Date	22/08/2023
Patient's Name	MUHAMMAD IQBAL HOSSEN		
Patient's Age	42Y 7M 12D	Patient's Sex	Male
Ref. by	Dr. Mir Md. Raihan MBBS,(DU),CCD(BIRDEM),PGT(Eye),DFM CDC NO:C/O/4606		
Sample	BLOOD		

SEROLOGICAL REPORT

<u>Test Name</u>	<u>Result</u>
HIV 1 & 2 (Method : (ICT)	Negative
HBsAg (Method : (ICT)	Negative
VDRL	Non-reactive

RADICAL
HOSPITAL
LIMITED

Checked By

Medical Technologist
Radical Hospitals Ltd.


Dr. Sumaiya Khatun
MBBS, MD (Microbiology)
Associate Professor
Dept. of Microbiology
East West Medical College and Hospital

Bill No	DIA23081066	Received Date	22/08/2023
Patient's Name	MUHAMMAD IQBAL HOSSEN		
Patient's Age	42Y 7M 12D	Patient's Sex	Male
Ref. by	Dr. Mir Md. Raihan MBBS,(DU),CCD(BIRDEM),PGT(Eye),DFM CDC NO:C/O/4606		
Sample	URINE		

URINE ROUTINE EXAMINATION

PHYSICAL EXAMINATIONMICROSCOPIC EXAMINATION

Quantity	Sufficient	CELLS / HPF	
Color	Straw	R B C	Nil
Appearance	Clear	Pus Cells	2-3/HPF
Sediment	Nil	Epithelial	1-2/HPF

CHEMICAL EXAMINATIONCASTS / LPF

Reaction	Acidic	R B C	Nil
Albumin	NIL	W B C	Nil
Sugar	NIL	Epithelial	Nil
Ex.Phosphate	Nil	Granular	Nil
		Hyaline	Nil

ON REQUESTCRYSTALS & OTHERS

Bile Salt	Not Done	Urates	Nil
Bile Pigment	Not Done	Uric Acid	Nil
Ketones	Not Done	Calcium oxalate	Nil
Urobilinogen	Not Done	Amor. Phos	Nil
B.J. Protein	Not Done	Hippurate crystal	NIL

Checked By

Medical Technologist
Radical Hospitals Ltd.

Dr. Sumaiya Khatun
MBBS, MD (Microbiology)
Associate Professor
Dept. of Microbiology
East West Medical College and Hospital



REF: MV. RED LILY

DATE: 22/08/2023

M/S. HAQUE & SONS LTD.
RUMMANA HAQUE TOWER
1267/A, GOSHAIL DANGA
AGRABAD C/A, CHITTAGONG.

EYE EXAMINATION REPORT

NAME: MUHAMMAD IQBAL HOSSEN

RANK: 1A/ENG

CDC NO: C/O/4606

VISUAL ACUITY:

RIGHT

LEFT

UNAIDED

AIDED

6/6

6/6

COLOUR VISION:

NORMAL / ~~BLIND~~

OPINION

: ~~UNFIT~~ / FIT FOR EMPLOYMENT ON BOARD

Dr. Mir Md. Raihan
MBBS, PGT (Ophthalmology)
Assistant Registrar (EX)
East west Medical College & Hospital

ID: 124

22-08-2023 17:05:03

Mukhammad Subul Hossain
Male 22 Years

Diagnosis Information:

Sinus rhythm
Normal ECG

P	: 75 bpm
PR	: 102 ms
QRS	: 152 ms
QT/QTc	: 86 ms
P/QRS/T	: 378/423 ms
RV5/SV1	: 29/42/18 °
	: 1.884/0.913 mV

Report Confirmed by:



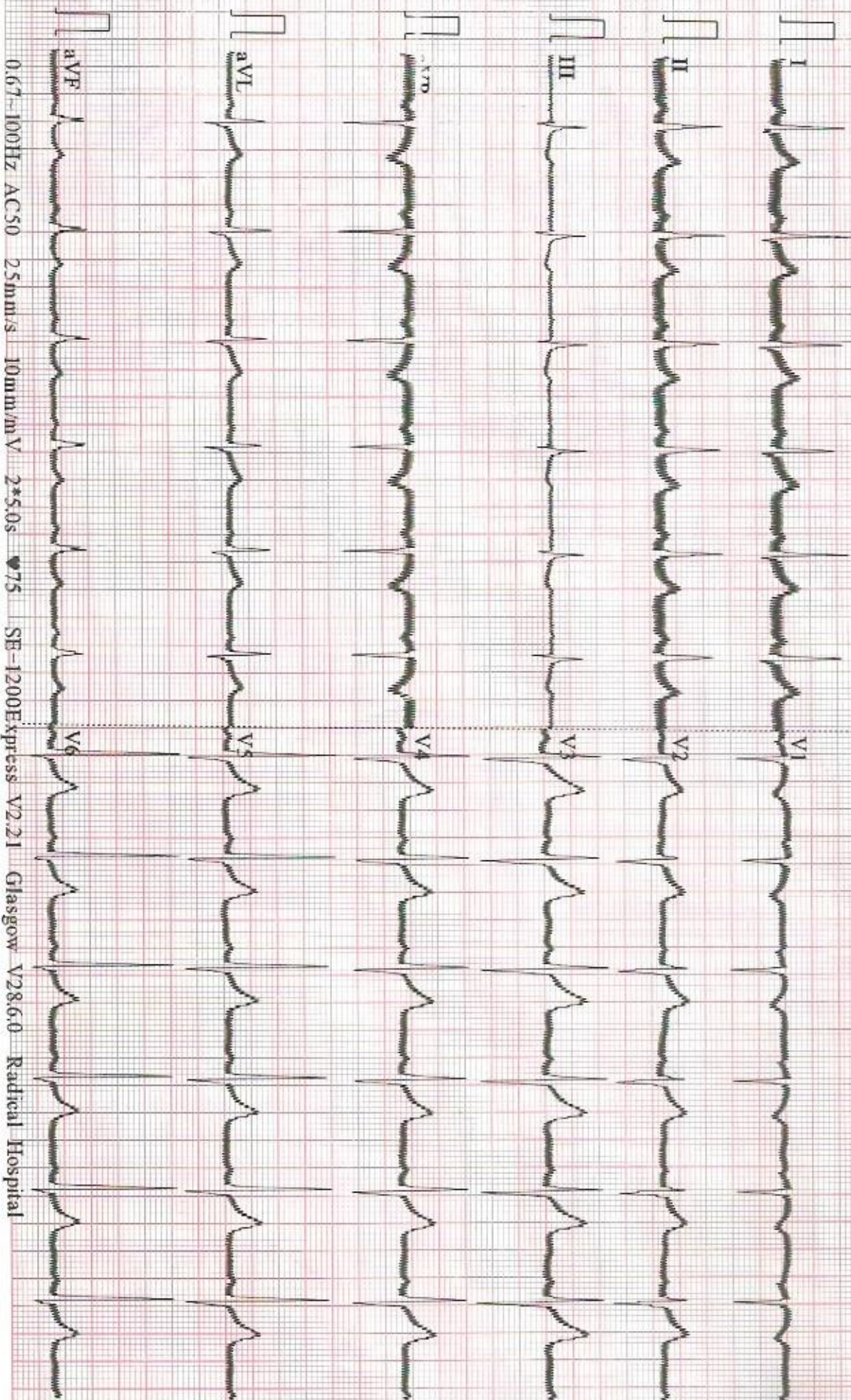

DEPARTMENT OF RADIOLOGY & IMAGING

ID. No.	: 23081068	Receive: 22/08/2023	Print: 22/08/2023
Patient's Name	: MUHAMMAD IQBAL HOSSEN		
Age	: 42 Yrs	Sex	: M
Refd. by	: Dr. Mir Md. Raihan MBBS,(DU),CCD(BIRDEM),PGT(Eye),DFM		

X-RAY OF CHEST (DIGITAL)

Diaphragm : Both hemidiaphragm are normal in position.
C-P angles are clear.

Heart : Normal in T.D.

Lung : Lung fields are clear.

Bony thorax : Reveals no abnormality.

Comments : Normal chest skiagram.



Prof. Dr. Md. Mojibor Rahman
 MBBS, DMRD (Radiology & Imaging)
 Head of the Department (Radiology & Imaging)
 Sylhet Women's Medical College Hospital

