

DATE: 30/08/2023

Ref No: 235

TO WHOM IT MAY CONCERN

THIS IS TO CERTIFY THAT HE IS MR. MD MOMTAZ UDDIN, AGE 58+ YEARS MALE, CDC NO: C/O/1963, PASSPORT NO: A01693641, SEAMAN CAME TO ME FOR MEDICAL CHECK-UP. ON PHYSICAL EXAMINATION AND ON RELEVANT INVESTIGATIONS HE IS MEDICALLY FIT TO CONTINUE SHIP JOB.

THIS IS FOR YOUR KIND INFORMATION AND TAKE NECESSARY ACTION PLEASE.



DR. MIR MD. RAIHAN

MBBS (DU), Reg. No. A-55144 (BMDC)

Reg. No. BGD-016 (MMC)

DG Shipping Approved (BD)

General Physician

Radical Hospitals Limited

Id No : 1428 **Date** : 29-Aug-2023 **D.Date** : 29-Aug-2023
Patient's Name : MD MOMTAZ UDDIN **Age** : 57Y 10M 13D **Gender** : Male
Specimen : Blood
Doctor Name : Dr. Mir Md. Raihan MBBS,(DU),CCD(BIRDEM),PGT(Eye),DFM CDC NO:C/O/1963

Haematology Report

(Relevant estimations were carried out by Mythic-One Auto Haematology Analyzer & checked manually)

Parameter Name	Results	Reference Range
Hemoglobin (Hb)	16.6 gm/dl	M:13-18 gm/dl, F:11.5-16.5 gm/dl. Child:10-13 gm/dl.
ESR(Westergreen)	06 mm/1st hr	Infant: (One year):8-10 gm/dl. Male:0-10, F:0-20 mm/1st hr.
Total WBC Count(TC)	9,400 /cumm	Adult: 4000 - 11000/cumm. Children: 5,000-15,000/cumm Infant(One Year): 6,000-18,000/cumm
Differential WBC Count (DC)		
Neutrophils	63 %	Child: 25-66 %, Adult: 40-75 %
Lymphocytes	32 %	Child: 52-62 %, Adult: 20-50 %
Monocytes	03 %	Child: 03-07 %, Adult: 02-10 %
Eosinophils	02 %	Child: 01-03 %, Adult: 01-06 %
Basophils	00 %	Adult: 00-01 %
Total Cir. Eosinophils	188 /cumm	50-450/cumm
Total RBC Count	5.43 m/ul	M: 4.5-6.5, F:3.8-5.8 m/ul
HCT/PCV	43.0 %	M: 40-54%, F:37-47%
MCV	79.2 fL	76 - 94 fL
MCH	30.6 pg	27 - 32 pg
MCHC	38.6 g/dL	29 - 34 g/dL
RDW	13.1 %	11 - 16 %
PDW	16.3 fL	35 - 56 fL
Total Platelete Count (PC)	3,93,000 /cumm	150,000-450,000/cumm
MPV	7.6 fL	7.0 - 11.0 fL
PCT	0.299 %	0.1 - 0.4 %
Bleeding Time(BT)	%	10 - 18 %
Cloting Time(CT)	%	0.1- 0.2 %



Checked By
 Medical Technologist

Dr. Sumaiya Khatun
 MBBS,MD(Gold Medalist) (BSMMU)
 Associate Professor
 Dept. Of Microbiology
 East West Medical College & Hospital.



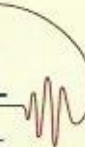

Bill No	DIA23081428	Received Date	29/08/2023
Patient's Name	MD MOMTAZ UDDIN		
Patient's Age	57Y 10M 13D	Patient's Sex	Male
Ref. by	Dr. Mir Md. Raihan MBBS, (DU), CCD(BIRDEM), PGT(Eye), DFM CDC NO: C/O/1963		
Sample	Blood		

BIOCHEMISTRY REPORT

<u>Test Name</u>	<u>Result</u>	<u>Reference Range</u>
Random Blood Sugar (RBS)	6.2 mmol/l	4.2 – 6.4 mmol/l
Serum Creatinine	1.0 mg/dl	0.3 - 1.3 mg/dl
HbA1C	5.8 %	4.0- 6.0 %
<u>Lipid profile</u>		
Serum Cholesterol	154 mg/dl	up to 200 mg/dl
Serum HDL- Cholesterol	44 mg/dl	>35 mg/dl
Serum Triglyceride	136 mg/dl	upto 220 mg/dl
Serum LDL- Cholesterol	82 mg/dl	<130 mg/dl

Checked By


Medical Technologist
Radical Hospitals Ltd.


Dr. Sumaiya Khatun
M BBS, MD (Microbiology)
Associate Professor
Dept. of Microbiology
East West Medical College and Hospital

Bill No	DIA23081428	Received Date	29/08/2023
Patient's Name	MD MOMTAZ UDDIN		
Patient's Age	57Y 10M 13D	Patient's Sex	Male
Ref. by	Dr. Mir Md. Raihan MBBS,(DU),CCD(BIRDEM),PGT(Eye),DFM CDC NO:C/O/1963		
Sample	BLOOD		

SEROLOGICAL REPORT

Test Name

Result

HBsAg (Method : (ICT))	Negative
------------------------	----------

Checked By


Medical Technologist
Radical Hospitals Ltd.


Dr. Sumaiya Khatun
MBBS, MD (Microbiology)
Associate Professor
Dept. of Microbiology
East West Medical College and Hospital



Bill No	DIA23081428	Received Date	29/08/2023
Patient's Name	MD MOMTAZ UDDIN		
Patient's Age	57Y 10M 13D	Patient's Sex	Male
Ref. by	Dr. Mir Md. Raihan MBBS,(DU),CCD(BIRDEM),PGT(Eye),DFM		CDC NO:C/O/1963
Sample	URINE		

URINE ROUTINE EXAMINATION

PHYSICAL EXAMINATIONMICROSCOPIC EXAMINATION

Quantity	Sufficient	CELLS / HPF	
Color	Straw	R B C	Nil
Appearance	Clear	Pus Cells	0-1/HPF
Sediment	Nil	Epithelial	1-2/HPF

CHEMICAL EXAMINATIONCASTS / LPF

Reaction	Acidic	R B C	Nil
Albumin	NIL	W B C	Nil
Sugar	NH	Epithelial	Nil
Ex.Phosphate	Nil	Granular	Nil
		Hyaline	Nil

ON REQUESTCRYSTALS & OTHERS

Bile Salt	Not Done	Urates	Nil
Bile Pigment	Not Done	Uric Acid	Nil
Ketones	Not Done	Calcium oxalate	Nil
Urobilinogen	Not Done	Amor. Phos	Nil
B.J. Protein	Not Done	Hippurate crystal	NIL

Checked By

Medical Technologis
Radical Hospitals Ltd.

Dr. Sumaiya Khatun
MBBS, MD (Microbiology)
Associate Professor
Dept. of Microbiology
East West Medical College and Hospital

DEPARTMENT OF RADIOLOGY & IMAGING

ID. No. : 23081428 Receive: Print: 29/08/2023
 Patient's Name : MD MOMTAZ UDDIN
 Age : 58 YRS Sex : M
 Refd. by : Dr. Mir Md. Raihan MBBS,(DU),CCD(BIRDEM),PGT(Eye),DFM

ELECTROCARDIOGRAM (E.C.G) REPORT

Rate : 82 b/min

Rhythm : Regular

P-Wave : Normal

P-R Interval : Normal

QRS Complex : Normal

ST. Segment : Is electric

T. Wave : Normal

Impression : Findings are within normal limit.


Dr. Debashish Paul
 MBBS, MD (Cardiology)
 Associate Professor
 Department of Cardiology
 Sylhet Women's Medical College Hospital

28-08-2023 14:02:26

Diagnosis Information:

Sinus rhythm

Normal ECG

P : 98 ms

APC 82

Q1016 : 342/400

RV5/SV1 : 1.314/0.325

Report Confirmed by:



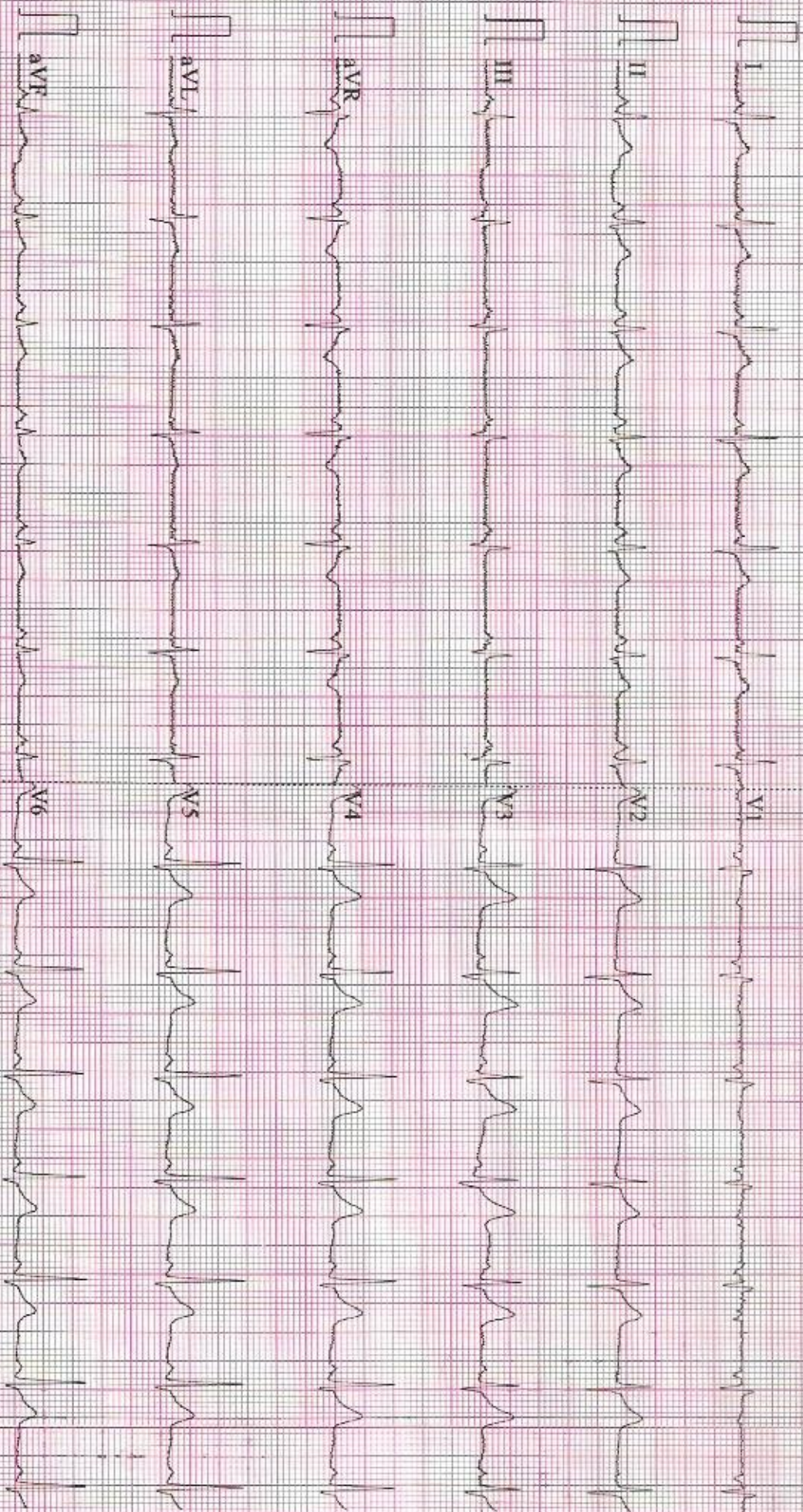

SE 1200Express V2.21 Glasgow V28.6.0 Radical Hospital

DEPARTMENT OF RADIOLOGY & IMAGING

ID. No. : 23081428 Receive: 29/08/2023 Print: 29/08/2023
Patient's Name : MD MOMTAZ UDDIN
Age : 58 Yrs Sex : M
Refd. by : Dr. Mir Md. Raihan MBBS,(DU),CCD(BIRDEM),PGT(Eye),DFM

X-RAY OF CHEST (DIGITAL)

Diaphragm : Both hemidiaphragm are normal in position.
C-P angles are clear.

Heart : Normal in T.D.

Lung : Lung fields are clear.

Bony thorax : Reveals no abnormality.

Comments : Normal chest skiagram.

Prof. Dr. Md. Mojibor Rahman
MBBS, DMRD (Radiology & Imaging)
Head of the Department (Radiology & Imaging)
Sylhet Women's Medical College Hospital

IBN SINA D. LAB & CONSULTATION CENTER, UTTARA TREADMILL STRESS TEST



I.D. No	: U1185033	Received date	: 29 Aug 2023	Printed date:	: 29 Aug 2023 10:55PM
Name of Pt.	: MD. MOMTAZ UDDIN	Age	: 58 y(s)	Sex:	: Male
Ref. By	: RADICAL HOSPITAL LTD				
Ref. By	: ETT				

Total Exercise Time : 09.01 Min
% of max. pred. HR : 88 %
Maximum BP : 140/90 mmhg.
Indication : Screening for IHD.
Risk Factors : Nil
Reason for Termina. : Attainment of THR.
Test Profile : BRUCE
Symptoms : Nil.

Max.HR attained : 144 Bpm.
Max. Pred HR : 163 Bpm.
Max. work load attained : 10.10 METS

Summary Result ⇒ NEGATIVE

Comments:

- ☐ MD. MOMTAZ UDDIN performed stress test in Bruce protocol for the evaluation of IHD (angina pectoris).
- ☐ Exercise capacity was good.
- ☐ Inotropic and chronotropic responses were normal.
- ☐ Stress test was terminated because of attainment of THR.
- ☐ ECG at rest shows no abnormality.
- ☐ ECG during exercise & recovery shows no significant ST depression.

Conclusion: Stress test is **NEGATIVE** for ECG evidence of provokable myocardial ischaemia.

Dr. Md. Aminur Razzaque
 MBBS, MD (Cardiology) NICVD,
 Assistant Professor (Cardiology), NICVD
 Advance training on Echocardiography JROP (India)
 Consultant, IBN SINA D.Lab & Consultation center, Uttara.



GUK EYE HOSPITAL

গাক চক্ষু হাসপাতাল

প্লট-৩১, রোড নং-১৪, সেক্টর-১৩, উত্তরা, ঢাকা

মোবাইল নম্বরঃ ০১৩২৪-৪৪৯১৩৫

Optical Advice

M.R. No. 3832

Date 30.8.23

Patient's Name: Md Momtaz Uddin

Age: 58y ☒ Male ☐ Female

	OD (RE)					OS (LE)				
	SPH	CYL	AXIS	V/A	PRISM	SPH	CYL	AXIS	V/A	PRISM
DV	+2.50	+0.25	170°	6/6	|	+2.75	—	—	6/6	|
NV	+5.00	+0.25	170°	N.5	|	+5.25	—	—	N.5	|

Dist PD RE: 31 mm LE: 31 mm Near PD RE: 29 mm LE: 29 mm

Lens: ☐ Glass ☒ Plastic ☒ White ☐ Tint ☐ Photochromic ☐ AR Coat ☒ Blue CoatMultifocal: ☒ PAL ☐ Kryptop ☐ Executive ☐ Univis-DInstructions: ☐ Distance only ☐ NV only ☒ Constant wear ☐ Vocational use

“ছোট চোখের বৃহৎ দান, সময় থাকতে চোখ বাঁচান”

রোগী দেখার সময়ঃ শুক্রবার ব্যতিত প্রতিদিন সকাল ৭.৩০ থেকে বিকাল ৫.০০টা পর্যন্ত

A
Ophthalmologist