

RE-EMPLOYMENT & SHIPBOARD EMPLOYEE MEDICAL EXAM FORM B

(for returning crew)

This Seafarer Medical Certificate complies with STWC 1/9 or ILO-73, Panama and Maltese Medical Standards or as approved by Countries with a Reciprocal Recognition Agreement, "Guidance for conducting Medical Fitness Examination for Seafarers"

Last Name: HASAN First Name: ABUL Birth Date (mm/dd/yyyy): 25-MAY-1982 Exam Date: 03 APR 2023

Temp: 98.0F Pulse: 78 1/2/min Resp: 19 b/min B/P: 120/80 Height: 163 Weight: 58 Body Mass Index (BMI): 22.8

Chest X-Ray		Field Vision		Colour Vision		Vision adequate for position as per standards? ☒ Yes ☐ No
☐ WNL	<u>Normal</u>	R = WNL	<u>Normal</u>	☐ Ishihara	☐ Bostrom Kugelberg	
☐ Other		L = WNL	<u>Normal</u>	☐ Snellen	☒ Passed ☐ Not Passed	

EAR	500hz	1000hz	2000hz	3000hz	4000hz	6000hz	8000hz
Right	<u>20</u>	<u>20</u>	<u>20</u>				
Left	<u>20</u>	<u>20</u>	<u>20</u>				

Whisper Test: ☒ Yes ☐ No **If ABNORMAL perform audiogram**
 Information on the use of hearing protection provided? ☐ Yes ☒ No
 Any subjective signs of impaired hearing or dizziness? ☐ Yes ☒ No

Name of Vaccination	Date of last vaccination	Name of Vaccination	Date of last vaccination
Diphtheria		Polio	
Tetanus		Varicella	<u>25 MAY 2022</u>
Typhoid		MMR	<u>24 MAY 2022</u>
Pertussis		Hepatitis A, B	<u>25 MAY 2022</u>
Yellow fever	<u>28 MAY 2022</u>	Tuberculosis	
SARS CoV2	<u>When Available</u>		

REQUIRED TESTS - Attach ALL LAB TESTS to Original
 All results must be in **ENGLISH**

VDRL/RPR/FTA (use one)	O&P + Stool Culture (All Food, Beverage and Housekeeping positions)	Comprehensive Metabolic Panel
CBC (complete blood count)	Hepatitis AlgM, HBsAg & Anti HCV	Lipid Panel
Routine Urinalysis	Urine Drug Test (Benzodiazepines, Amphetamines, THC, Opiates, Cocaine, Barbiturates)	Electrocardiogram
Results requiring investigation		
RT-PCR SARS-CoV2 Swab		

HEENT		THORAX LUNGS		ABDOMEN		RECTAL	
Normal	Abnormal	Normal	Abnormal	Normal	Abnormal	Normal	Abnormal
Mouth	☒	Percussion	☒	Shape	☒	Haemorrhoid	☒
Tonsils	☒	Auscultation	☒	Tenderness	☒	Prostate	☒
Pharynx	☒	EXTREMITIES		Masses	☒	Fistula	☒
Ears	☒	Varicose veins	☒	Scars	☒	NECK	
Eyes	☒	Oedema	☒	Hernia	☒	Nodes	☒
Head	☒	Scars	☒	Circumcised	☒	Motion	☒
Nose	☒	Discolouration	☒	Testicles	☒	Thyroid	☒
EMOTIONAL		Deformities	☒	PELVIC		CoV2	
Status	☒	NEURO		Status	☒	Fever	☒
HEART		Motor	☒	BREASTS		Chills	☒
Rhythm	☒	Sensory	☒	Tenderness	☒	Muscle Pain	☒
Murmurs	<u>(Absent)</u>	Reflexes	☒	Masses	☒	Headache	☒
						Sore Throat	☒
						Loss of Taste or Smell	☒

CERVICAL		ELBOW		LUMBAR		WRIST	
Normal	Abnormal	Normal	Abnormal	Normal	Abnormal	Normal	Abnormal
Forward flex	☒	Retained flex	☒	Forward flex	☒	Pronation	☒
Extension	☒	Extension	☒	Extension	☒	Supination	☒
Lateral flexion	☒	Pronation	☒	Lat. Flex	☒	Dorsiflexion	☒
Rotation	☒	Supination	☒	Rotation	☒	Planer flexion	☒
Scars	☒	Scars	☒	Sitting rotation	☒	Abduct	☒
HIP		FEET		Supine rotation	☒	Adduct	☒
Flexion	☒	Inspection	☒	Scars	☒	KNEE	
Extension	☒	Arch status	☒	SHOULDER		Retained flex	☒
Abduction	☒	Deformities	☒	Forward elev.	☒	Extension	☒
Adduction	☒	ANKLE		Backward elev.	☒	Scars	☒
Internal rotation	☒	Dorsal flex	☒	Abduction	☒	Comments:	
External rotation	☒	Plantar flex	☒	Adduction	☒	FIT FOR DUTY ON BOARD SHIP	
FINGERS		Inversion	☒	Int. Rotation	☒		
Flexion	☒	Eversion	☒	Ext. Rotation	☒		
Extension	☒	Scars	☒	Scars	☒		

JOB SPECIFIC PERFORMANCE
 Work Restrictions: ☐ Yes ☒ No Are they able to perform all activities of their job? ☒ Yes ☐ No

DECISION
☒ **FIT FOR WORK:** (crew member is not believed to be suffering from any sickness or physical or mental ailment making him unfit for service or which may endanger the health of the other persons onboard.)
☐ **UNFIT FOR WORK** for the following reason(s):
☐ **FIT AFTER DEFECT CORRECTED** (Describe):

SIGNATURE
Abul Hasan 03 APR 2023
 CREW MEMBER'S SIGNATURE PHYSICIAN NAME & SIGNATURE DATE

Forms without physician contact information are not acceptable
35, SHAH MAKH DUM AVENUE SECTOR-12
UTTARA, DHAKA-1230, BANGLADESH +8801716134074
 ADDRESS PHONE NUMBER

Id No : 0043 **Date** : 03-Apr-2023 **D.Date** : 03-Apr-2023
Patient's Name : ABUL HASAN **Age** : 40Y 10M 9D **Gender** : Male
Specimen : Blood
Doctor Name : Dr. Mir Md. Raihan MBBS,(DU),CCD(BIRDEM),PGT(Eye),DFM PASSPORT NO:A00422269

Haematology Report

(Relevant estimations were carried out by Mythic-One Auto Haematology Analyzer & checked manually)

Parameter Name	Results	Reference Range
Hemoglobin (Hb)	15.5 gm/dl	M:13-18 gm/dl, F:11.5-16.5 gm/dl. Child:10-13 gm/dl.
ESR(Westergreen)	06 mm/1st hr	Infant: (One year):8-10 gm/dl. Male:0-10, F:0-20 mm/1st hr.
Total WBC Count(TC)	6,900 /cumm	Adult: 4000 - 11000/cumm. Children: 5,000-15,000/cumm Infant(One Year): 6,000-18,000/cumm
Differential WBC Count (DC)		
Neutrophils	63 %	Child: 25-66 %, Adult: 40-75 %
Lymphocytes	31 %	Child: 52-62 %, Adult: 20-50 %
Monocytes	04 %	Child: 03-07 %, Adult: 02-10 %
Eosinophils	02 %	Child: 01-03 %, Adult: 01-06 %
Basophils	00 %	Adult: 00-01 %
Total Cir. Eosinophils	138 /cumm	50-450/cumm
Total RBC Count	5.10 m/ul	M: 4.5-6.5, F:3.8-5.8 m/ul
HCT/PCV	42.1 %	M: 40-54%, F:37-47%
MCV	82.5 fL	76 - 94 fL
MCH	30.4 pg	27 - 32 pg
MCHC	36.8 g/dL	29 - 34 g/dL
RDW	13.5 %	11 - 16 %
PDW	15.7 fL	35 - 56 fL
Total Platelete Count (PC)	2,22,000 /cumm	150,000-450,000/cumm
MPV	8.6 fL	7.0 - 11.0 fL
PCT	0.191 %	0.1 - 0.2 %
Bleeding Time(BT)	%	10 - 18 %
Cloting Time(CT)	%	0.1- 0.2 %



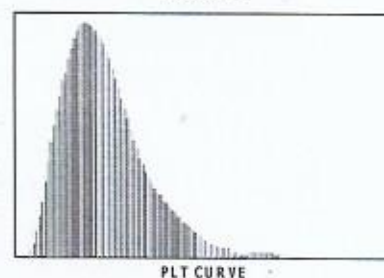

Checked By
Medical Technologist

Dr. Sumaiya Khatun
MBBS,MD(Gold Medalist) (BSMMU)
Associate Professor
Dept. Of Microbiology
East West Medical College & Hospital.



Bill No	DIA23040043	Received Date	03/04/2023
Patient's Name	ABUL HASAN		
Patient's Age	40Y 10M 9D	Patient's Sex	Male
Ref. by	Dr. Mir Md. Raihan MBBS,(DU),CCD(BIRDEM),PGT(Eye),DFM	CDC NO	PASSPORT NO:AOO42 2269
Sample	BLOOD		

BIOCHEMISTRY REPORT

Test Name

Result

Reference Range

Lipid profile

Serum Cholesterol	163 mg/dl	up to 200 mg/dl
Serum HDL- Cholesterol	41 mg/dl	>35 mg/dl
Serum Triglyceride	139 mg/dl	upto 220 mg/dl
Serum LDL- Cholesterol	90 mg/dl	<130 mg/dl

REMARKS (IF ANY)

IN VIEW OF THE LIVER FUNCTION TEST RESULT, HIS BLOOD IS FREE FROM TOXIC EFFECT OF CHEMICAL

Checked By

Medical Technologist
Radical Hospitals Ltd.

Dr. Sumaiya Khatun
M BBS, MD (Microbiology)
Associate Professor
Dept. of Microbiology
East West Medical College and Hospital

Bill No	DIA23040043	Received Date	03/04/2023
Patient's Name	ABUL HASAN		
Patient's Age	40Y 10M 9D	Patient's Sex	Male
Ref. by	Dr. Mir Md. Raihan MBBS,(DU),CCD(BIRDEM),PGT(Eye),DFM	PASS NO	A00422269
Sample	BLOOD		

SEROLOGICAL REPORT

HBsAg (Method : ICT)	Negative
HCV (Method : ICT)	Negative
HAV (Method : ICT)	Negative
VDRL	Non-reactive

Checked By

Medical Technologist
 Radical Hospitals Ltd.


  Dr. Sumaiya Khatun
 MBBS, MD (Microbiology)
 Associate Professor
 Dept. of Microbiology
 East West Medical College and Hospital

Bill No	DIA23040043	Received Date	03/04/2023
Patient's Name	ABUL HASAN		
Patient's Age	40Y 10M 9D	Patient's Sex	Male
Ref. by	Dr. Mir Md. Raihan MBBS,(DU),CCD(BIRDEM),PGT(Eye),DFM	CDC NO	PASSPORT NO:AOO42 2269
Sample	URINE		

URINE ROUTINE EXAMINATION

PHYSICAL EXAMINATIONMICROSCOPIC EXAMINATION

Quantity	Sufficient	CELLS / HPF	
Color	Straw	R B C	Nil
Appearance	Clear	Pus Cells	1-3/HPF
Sediment	Nil	Epithelial	1-2/HPF

CHEMICAL EXAMINATIONCASTS / LPF

Reaction	Acidic	R B C	Nil
Albumin	NIL	W B C	Nil
Sugar	NIL	Epithelial	Nil
Ex.Phosphate	Nil	Granular	Nil
		Hyaline	Nil

ON REQUESTCRYSTALS & OTHERS

Bile Salt	Not Done	Urates	Nil
Bile Pigment	Not Done	Uric Acid	Nil
Ketones	Not Done	Calcium oxalate	Nil
Urobilinogen	Not Done	Amor. Phos	Nil
B.J. Protein	Not Done	Hippurate crystal	NIL

Checked By

Sh

Medical Technologis
Radical Hospitals Ltd.

d

Dr. Sumaiya Khatun
MBBS, MD (Microbiology)
Associate Professor
Dept. of Microbiology

East West Medical College and Hospital



Bill No	DIA2303040043	Received Date	03/04/2023
Patient's Name	ABUL HASAN		
Patient's Age	40Y 10M 9D	Patient's Sex	Male
Ref. by	Dr. Mir Md. Raihan MBBS,(DU),CCD(BIRDEM),PGT(Eye),DFM	CDC NO	PASSPORT NO:AOO42 2269
Sample	URINE		

DRUG ABUSE TEST

METHOD: Immunochromatographic Assay (Rapid one Step Test)

Test Name	Result
-----------	--------

Drug Level of Urine

Cocaine	Negative
Morphine	Negative
Marijuana	Negative
Barbiturates	Negative
Amphetamines	Negative
Phencyclidine	Negative
Alcohol	Negative
Benzodiazepines	Negative
Methadone	Negative
Propoxyphene	Negative

Checked By

Medical Technologist
Radical Hospitals Ltd.

Dr. Sumaiya Khatun
MBBS, MD (Microbiology)
Associate Professor
Dept. of Microbiology
East West Medical College and Hospital

Bill No	DIA23040043	Received Date	03/04/2023
Patient's Name	ABUL HASAN		
Patient's Age	40Y 10M 9D	Patient's Sex	Male
Ref. by	Dr. Mir Md. Raihan MBBS,(DU),CCD(BIRDEM),PGT(Eye),DFM	CDC NO	PASSPORT NO:AOO42 2269
Sample	stool		

STOOL ANALYSIS

Physical Examination:

Color : Brown
 Consistency : Soft
 Worm : Nil
 Mucus : Nil
 Blood : Nil

Chemical Examination:

Reaction : Acid
 Occult Blood Test (OBT) : Not done
 Reducing Substance (RS) : Not done

Microscopic Examination:

Ova	: Not found	Mucus flakes	: Nil
Cyst	: Not found	Cyst of Giardia	: Not found
Protozoa (Trophozoite)	: Not found	Macrophage	: Not found
Larva	: Not found	Fat Globules	: (+)
Epithelial Cell	: Nil	Vegetable Cell	: Nil
Pus Cell	: Nil	Starch	: Nil
RBC	: Nil	Muscle fibre	: Nil

Checked By


  Medical Technologist
 Radical Hospitals Ltd.

Dr. Sumaiya Khatun 
  MBBS, MD (Microbiology)
 Associate Professor
 Dept. of Microbiology
 East West Medical College and Hospital

AUDIOLOGICAL REPORT

Patient Name : ABUL HASAN

03/04/2023

Age : 40 Yrs

Address : RHL, UTTARA

Referred By : Dr. Mir Md. Raihan, MBBS,(DU), DFM

Right



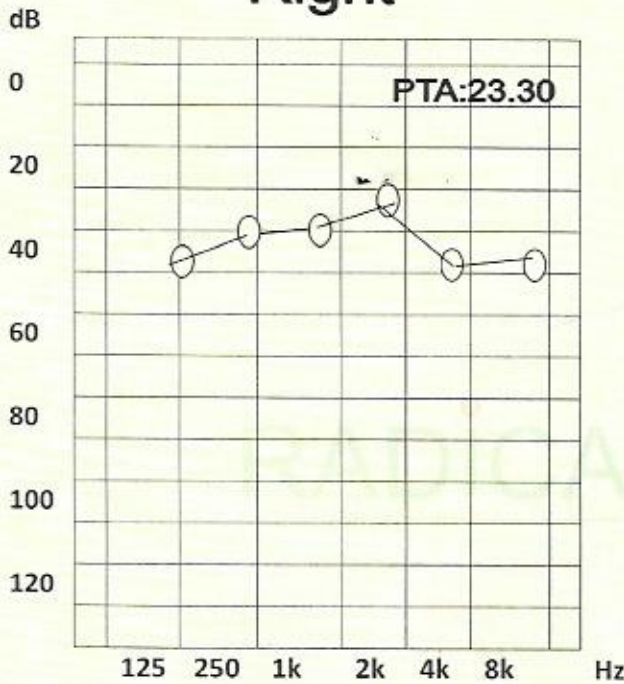

Left



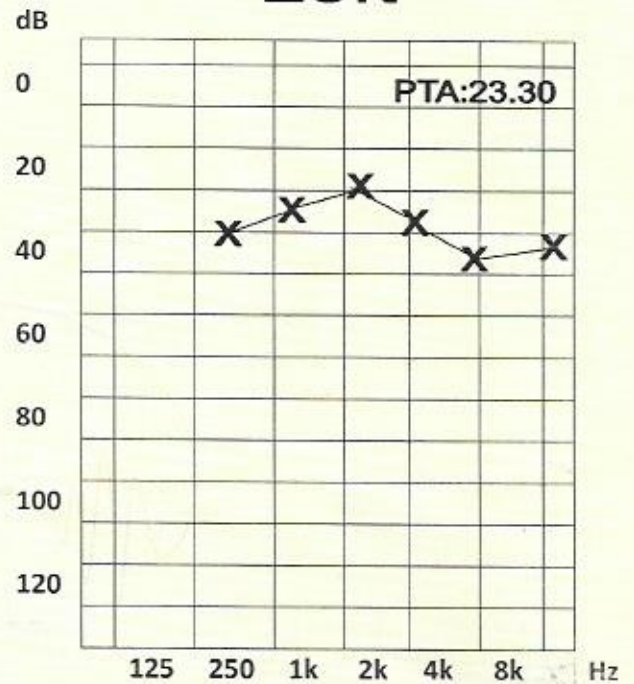

0-25= Normal Hearing.
26-40= Mild Hearing Loss.
41-55= Moderate Hearing Loss.
56-70= Moderately Severe Hearing Loss.
71-90= Severe Hearing Loss.
91-120= Profound Hearing Loss.

	Right Ear	Left Ear
Air Unmasking OX		
Bone Unmasking		
Air Masking OX		
Bone Masking ΔΔ		

Remark's:-

Right Ear: Normal Hearing.

Left Ear: Normal Hearing.

(Signature)
DR. MIR. MD. RAIHAN
MBBS (DU), DFM, CCD (Bircem), PGT (Ophth)
BMDC A-55144, MMC-BGD-016
DG Shipp.ng Bangladesh Approved
General Physician
Radical Hospitals Limited.

DEPARTMENT OF RADIOLOGY & IMAGING

ID. No.	: 23040043	Receive: 03/04/2023	Print: 03/04/2023
Patient's Name	: ABUL HASAN		
Age	: 40 Yrs	Sex	: M
Refd. by	: Dr. Mir Md. Raihan MBBS,(DU),CCD(BIRDEM),PGT(Eye),DFM		

X-RAY OF CHEST (DIGITAL)

Diaphragm : Both hemidiaphragm are normal in position.
C-P angles are clear.

Heart : Normal in T.D.

Lung : Lung fields are clear.

Bony thorax : Reveals no abnormality.

Comments : Normal chest skiagram.



Prof. Dr. Md. Mojibor Rahman
 MBBS. DMRD (Radiology & Imaging)
 Head of the Department (Radiology & Imaging)
 Sylhet Women's Medical College Hospital

DEPARTMENT OF RADIOLOGY & IMAGING

ID. No. : 23040043 Receive: Print: 03/04/2023
Patient's Name : ABUL HASAN
Age : 40 YRS Sex : M
Refd. by : Dr. Mir Md. Raihan MBBS,(DU),CCD(BIRDEM),PGT(Eye),DFM

ELECTROCARDIOGRAM (E.C.G) REPORT

Rate : 74 b/min

Rhythm : Regular

P-Wave : Normal

P-R Interval : Normal

QRS Complex : Normal

ST. Segment : Is electric

T. Wave : Normal

Impression : Findings are within normal limit.


Dr. Debashish Paul
MBBS, MD (Cardiology)
Associate Professor
Department of Cardiology
Sylhet Women's Medical College Hospital

ID: 000000001
ABUL HASAN
Male 40Ycars

03-04-2023 03:35:33 PM

HR : 74 bpm
P : 100 ms
PR : 142 ms
QRS : 88 ms
QT/QTc : 358/398 ms
P/QRS/T : 56/73/47 °
RV5/SV1 : 2.15/0.546 mV

Diagnosis Information:

Sinus rhythm
Lateral ST elevation - possible early repolarization
Borderline ECG

Report Confirmed by:



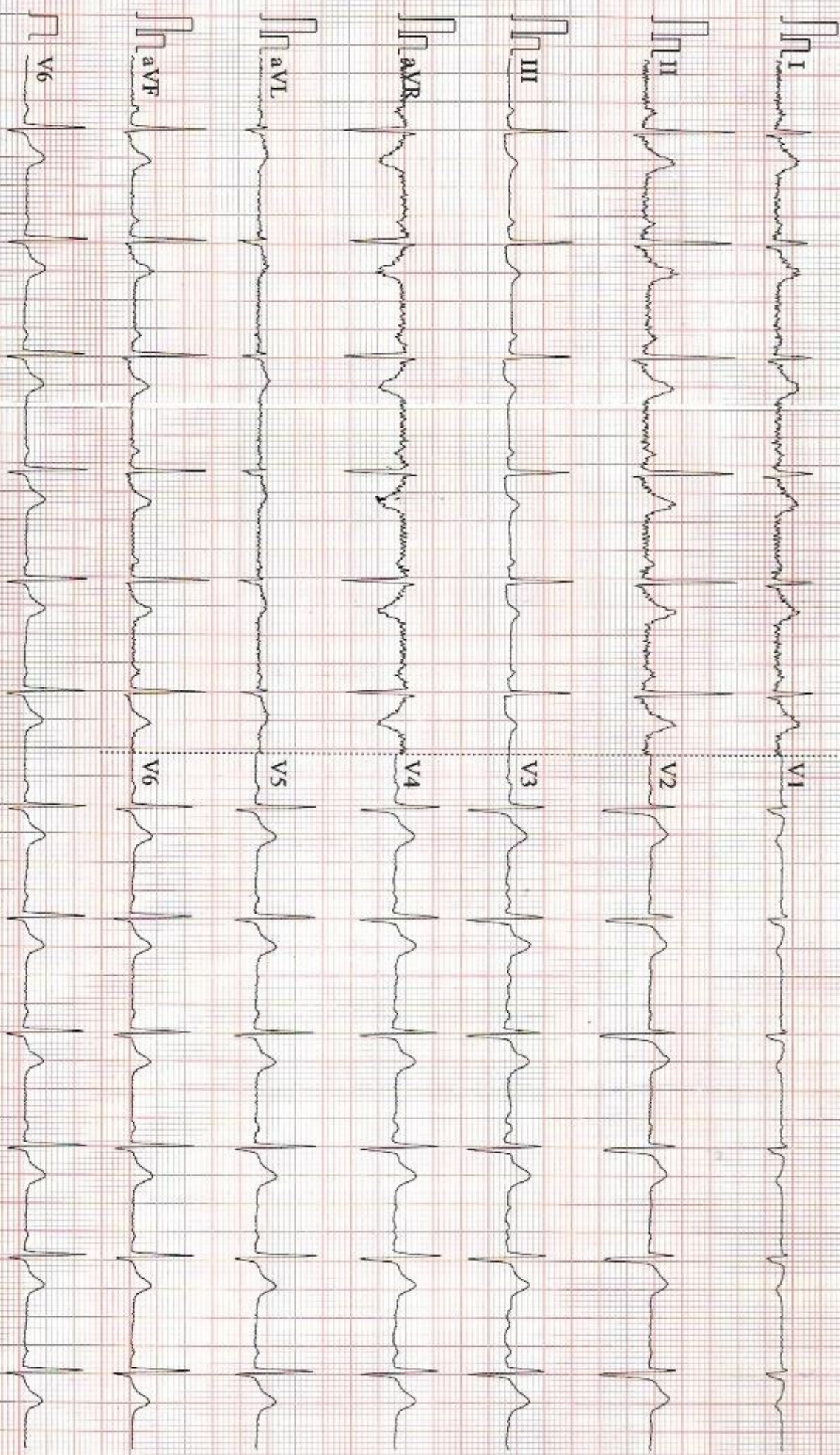

Date: 03/04/2023

EYE EXAMINATION REPORT

NAME:	ABUL HASAN		
AGE:	40 YRS	RANK: CREW	

VISUAL ACUITY:

RIGHT

LEFT

UNAIDED

6/6

6/6

AIDED

COLOUR VISION:

NORMAL / BLIND

OPINION

: UNFIT / FIT FOR EMPLOYMENT ON BOARD


Dr. Mir Md. Raihan
MBBS, PGT (Ophthalmology)
Assistant Registrar (EX)
East west Medical College & Hospital

Patient's Name	: ABUL HASAN	ID NO	: 23040043
Age	: 40 Yrs	Date	: 03/04/2023
Sex	: Male		
Referred by	: Dr. Mir Md. Raihan MBBS,(DU), DFM		
Nature of Specimen	:		

PULMONARY FUNCTION TEST (SPIROMETRY)

FVC = 6
 FEV = 5
 FEV/FVC = 80%

Comments: Normal Lung Function

Checked By



Dr. Mir Md. Raihan

MBBS (DU) CCD(Birdem),PGT (ophth)
 Reg- A55144 BGD-016(MMC)
 DG Shipping Bangladesh Approved
 Malaysian Medical Council Approved
 General Physician
 Radical Hospitals Limited