

REPORT OF MEDICAL EXAMINATION OF SEAFARER BY AN APPROVED MEDICAL EXAMINER.

As per Merchant Shipping (Medical Examination) Rules 2000 and ISM / STCW code 1/9 and ILO convention 147 (MLC 2006)

DR. MIR MD. RAIHAN MBBS, (DU), DFM

RADICAL HOSPITAL LIMITED,

35 SHAH MAKDUM AVENUE, UTTARA, DHAKA-1230.

TEL: +88027920116, +88 01955567000. EMAIL: radical_hospitals@yahoo.com

Name: RAHMAN MD SAJEDUR Sex: M Serial No:

Date of Birth: 13/09/1981 PP/CDC: C/O 4748 Rank: 2/E

Vessel: WEST BAY Type: BULK CARRIER Route: WORLD WIDE

Home Address: VILL: KORUJARI, P.O: BISHIA, P.S: ADAMDIGHI, DIST: BOGURA

Company Name: PACIFIC BASIN SHIPPING (HK) LTD.

Medical History Please answer the following to the best of your knowledge.

Is there any past / present history of any of the following	Candidate Declaration		Examiner Record			Candidate Declaration		Examiner Record	
	Yes	No	Yes	No		Yes	No	Yes	No
Severe one-sided headaches (Migraine)		☒		☒	Hernia / Hydrocoele / Appendicitis		☒		☒
Head Injury / Concussion / Loss of Memory		☒		☒	High / Low blood pressure / Heart disease		☒		☒
Fits / Epilepsy / Dizziness / Fainting		☒		☒	Asthma / Bronchitis / Tuberculosis		☒		☒
Eye / Vision Problems (Glasses, etc.)		☒		☒	Allergy / Skin disease		☒		☒
Hearing Impairment		☒		☒	Infection / Contagious Disease		☒		☒
Ear / Nose / Throat problems		☒		☒	Addiction to alcohol / drugs / tobacco		☒		☒
Stomach / Bowel disorders		☒		☒	Fracture / Dislocation / Injury / Amputation		☒		☒
Gall stones / Kidney disorders		☒		☒	Major / Minor Operation		☒		☒
Jaundice / Liver Disease		☒		☒	Diabetes		☒		☒
Piles / Varicose veins		☒		☒	Nervous / Mental disease / Sleep disorder		☒		☒
Blood Disorder		☒		☒	Malignant disease (Cancer)		☒		☒
Female Disorder		☒		☒	Signed off on medical grounds / Declared Unfit		☒		☒

Notes

Medical Examination

Height	Weight in Kgs	Chest Insp-Exp	Blood Pressure in mm of Hg	Pulse-Beats / min	Resp. Rate / min	General Condition							
<u>163cm</u>	<u>68kg</u>	<u>43-41</u>	<u>130/80 mm/Hg</u>	<u>72 b/min</u>	<u>19 b/min</u>	<u>Good</u>							
Distant Vision	Uncorrected	Corrected	Field of Vision	Audiometry	Hz	500	1000	2000	3000	4000	5000	6000	8000
Right Eye	<u>6/6</u>		Normal	Right Ear	dB	<u>20</u>	<u>20</u>	<u>20</u>					
Left Eye	<u>6/6</u>		Abnormal	Left Ear	dB	<u>20</u>	<u>20</u>	<u>20</u>					
Colour Vision	Ishihara	Other	Normal	Hearing	Right Ear				Left ear				
			Normal		<u>4</u>				<u>4</u>				

Systemic Examination	Normal	Abnormal	Notes		Normal	Abnormal
Head & Neck	☒		FIT FOR SEA SERVICE AS AS PER MLC 2006 Enhanced GARD Medicals done		Respiratory system	☒
Eyes	☒				Cardiovascular system	☒
Ears / Nose / Throat	☒				Per Abdomen	☒
Teeth / Oral Cavity	☒				Genito-urinary system	☒
Musculo-Skeletal system	☒				Others	☒
Nervous system	☒				Hernia / Hydrocoele	☒
Reflexes	☒				Varicose Veins	☒
Skin	☒				Fissure/Fistula/Piles	☒

Investigations

Blood	Result	Normal	Urine
Hemoglobin	<u>14.3 gm%</u>	14-16 gm %	Colour <u>STRAW</u>
Total WBC count	<u>6000 cu.mm</u>	4000-11000 / cu.mm	Specific Gravity <u>NIL</u>
Neu <u>53</u> % Lymph	<u>40</u> % Eos <u>02</u> % Bas <u>00</u> % Mono <u>02</u> %		pH <u>7.4</u>
Malarial parasite	<u>Not Found</u>		Albumin <u>0</u>
ESR	<u>11 mm / 1st hour</u>	1-15 mm / hr	Sugar <u>0</u>
SGPT	<u>29 U/L</u>	9-43 U / L	Bile pigment <u>0</u>
S.Cholesterol	<u>153 mg/dl</u>	145-260 mg / dl	Bile salts <u>0</u>
S.Triglycerides	<u>133 mg/dl</u>	upto 200 mg / dl	Occult blood <u>0</u>
Blood Sugar	<u>9.9</u> RBS <u>9.9</u> PBBS	upto 125 mg %	RBC cells <u>0</u>
HbsAg	<u>Not Found</u>		Leucocytes <u>0</u>
HIV 1 & II	<u>Not Found</u>		Others <u>0</u>
VDRL	<u>Not Found</u>		
Others		GGTP U/L	
Blood Group			

ECG: <u>Normal</u>	TMT: <u>N/D</u>	Spirometry: <u>N/D</u>
X-Ray Chest: <u>Normal</u>	Drugs of Abuse: <u>Negative</u>	USG: <u>Normal</u>

Result of Medical Examination

On the basis of the examinee's history, clinical examination and diagnostic tests, I, Dr. MIR MD Raihan, hereby declare the examinee medically Fit Unfit Temporarily unfit Permanently unfit Should be re-examined in days / weeks / months.

Remarks / Recommendations

I, Doctor's Name: DR. MIR MD. RAIHAN certify that all information required under Annexure E & F of M.S. (Medical Examination) Rules 2000 is incorporated in this Certificate

This certificate is valid till: 12 APR 2025

Candidate's Signature

Date: 13 APR 2023



Doctor's signature:

DR. MIR MD. RAIHAN
MBBS (DU), DFM, CCD (Birdem), PGT (Opht)
BMDC A-55144, MMC-BGD-016
DG Shipp.ng Bangladesh Approved
General Physician
Radical Hospitals Limited.

04.2023.3767

Id No : 0324 **Date** : 13-Apr-2023 **D.Date** : 13-Apr-2023
Patient's Name : MD SAJEDUR RAHMAN **Age** : 41Y 7M 0D **Gender** : Male
Specimen : Blood
Doctor Name : Dr. Mir Md. Raihan MBBS,(DU),CCD(BIRDEM),PGT(Eye),DFM **CDC NO:** C/O/ 4748

Haematology Report

(Relevant estimations were carried out by Mythic-One Auto Haematology Analyzer & checked manually)

Parameter Name	Results	Reference Range
Hemoglobin (Hb)	13.3 gm/dl	M:13-18 gm/dl. F:11.5-16.5 gm/dl. Child:10-13 gm/dl. Infant: (One year):8-10 gm/dl.
ESR(Westergreen)	11 mm/1st hr	Male:0-10, F:0-20 mm/1st hr.
Total WBC Count(TC)	6,900 /cumm	Adult: 4000 - 11000/cumm. Children: 5,000-15,000/cumm Infant(One Year): 6,000-18,000/cumm
Differential WBC Count (DC)		
Neutrophils	56 %	Child: 25-66 %, Adult: 40-75 %
Lymphocytes	40 %	Child: 52-62 %, Adult: 20-50 %
Monocytes	02 %	Child: 03-07 %, Adult: 02-10 %
Eosinophils	02 %	Child: 01-03 %, Adult: 01-06 %
Basophils	00 %	Adult: 00-01 %
Total Cir. Eosinophils	138 /cumm	50-450/cumm
Total RBC Count	4.73 m/ul	M: 4.5-6.5, F:3.8-5.8 m/ul
HCT/PCV	37.5 %	M: 40-54%, F:37-47%
MCV	79.3 fL	76 - 94 fL
MCH	28.1 pg	27 - 32 pg
MCHC	35.5 g/dL	29 - 34 g/dL
RDW	14.8 %	11 - 16 %
PDW	12.8 fL	35 - 56 fL
Total Platelete Count (PC)	1,44,000 /cumm	150,000-450,000/cumm
MPV	14.3 fL	7.0 - 11.0 fL
PCT	0.077 %	0.1 - 0.2 %
Bleeding Time(BT)	%	10 - 18 %
Cloting Time(CT)	%	0.1- 0.2 %

Checked By
Medical Technologist

Dr. Sumaiya Khatun
MBBS,MD(Gold Medalist) (BSMMU)
Associate Professor
Dept. Of Microbiology
East West Medical College & Hospital.

Bill No	DIA23040324	Received Date	13/04/2023
Patient's Name	MD SAJEDUR RAHMAN		
Patient's Age	41Y 7M 0D	Patient's Sex	Male
Ref. by	Dr. Mir Md. Raihan MBBS,(DU),CCD(BIRDEM),PGT(Eye),DFM	CDC NO	C/O/4748
Sample	BLOOD		

BIOCHEMISTRY REPORT

Test Name	Result	Reference Range
Fasting Blood Sugar (FBS)	4.9 mmol/l	4.2 – 6.4 mmol/l
Serum Creatinine	0.76 mg/dl	0.3 - 1.3 mg/dl
HbA1C	5.0 %	4.0- 6.0 %
Uric Acid	4.9 mg/dl	3.8 - 8.0 mg/dl
Liver Function Test		
Serum Bilirubin (Total)	0.6 mg/dl	0.2 - 1.1 mg/dl
Serum ALT (SGPT)	29 U/L	Up to 40 U/L
Serum AST (SGOT)	21 U/L	Up to 37 U/L
Serum Alkaline Phosphatase	182 U/L	98 - 279 U/L
Lipid profile		
Serum Cholesterol	163 mg/dl	up to 200 mg/dl
Serum HDL- Cholesterol	41 mg/dl	>35 mg/dl
Serum Triglyceride	139 mg/dl	upto 220 mg/dl
Serum LDL- Cholesterol	90 mg/dl	<130 mg/dl

Checked By

Medical Technologist
Radical Hospitals Ltd.

Dr. Sumaiya Khatun
M BBS, MD (Microbiology)
Associate Professor
Dept. of Microbiology
East West Medical College and Hospital

Bill No	DIA23040324	Received Date	13/04/2023
Patient's Name	MD SAJEDUR RAHMAN		
Patient's Age	41Y 7M 0D	Patient's Sex	Male
Ref. by	Dr. Mir Md. Raihan MBBS,(DU),CCD(BIRDEM),PGT(Eye),DFM	CDC NO	C/O/4748
Sample	BLOOD		

SEROLOGYCAL REPORT

HIV 1 & 2 (Method : (ICT)	Negative
HBsAg (Method : (ICT)	Negative
VDRL	Non-reactive

RADICAL
HOSPITAL
LIMITED

Checked By

Medical Technologists
Radical Hospitals Ltd.

Dr. Sumaiya Khatun
MBBS, MD (Microbiology)
Associate Professor
Dept. of Microbiology
East West Medical College and Hospital



Bill No	DIA23040324	Received Date	13/04/2023
Patient's Name	MD SAJEDUR RAHMAN		
Patient's Age	41Y 7M 0D	Patient's Sex	Male
Ref. by	Dr. Mir Md. Raihan MBBS,(DU),CCD(BIRDEM),PGT(Eye),DFM	CDC NO	C/O/4748
Sample	URINE		

URINE ROUTINE EXAMINATION

PHYSICAL EXAMINATIONMICROSCOPIC EXAMINATION

Quantity	Sufficient	CELLS / HPF	
Color	Straw	R B C	Nil
Appearance	Clear	Pus Cells	1-2/HPF
Sediment	Nil	Epithelial	2-3/HPF

CHEMICAL EXAMINATIONCASTS / LPF

Reaction	Acidic	R B C	Nil
Albumin	NIL	W B C	Nil
Sugar	NIL	Epithelial	Nil
Ex.Phosphate	Nil	Granular	Nil
		Hyaline	Nil

ON REQUESTCRYSTALS & OTHERS

Bile Salt	Not Done	Urates	Nil
Bile Pigment	Not Done	Uric Acid	Nil
Ketones	Not Done	Calcium oxalate	Nil
Urobilinogen	Not Done	Amor. Phos	Nil
B.J. Protein	Not Done	Hippurate crystal	NIL

Checked By

Medical Technologis
Radical Hospitals Ltd.

Dr. Sumaiya Khatun
MBBS, MD (Microbiology)
Associate Professor
Dept. of Microbiology

East West Medical College and Hospital



Bill No	DIA23040324	Received Date	13/04/2023
Patient's Name	MD SAJEDUR RAHMAN		
Patient's Age	41Y 7M 0D	Patient's Sex	Male
Ref. by	Dr. Mir Md. Raihan MBBS,(DU),CCD(BIRDEM),PGT(Eye),DFM	CDC NO	C/O/4748
Sample	URINE		

DRUG ABUSE TEST

METHOD: Immunochromatographic Assay (Rapid one Step Test)

Test Name	Result
-----------	--------

Drug Level of Urine

Cocaine	Negative
Morphine	Negative
Marijuana	Negative
Barbiturates	Negative
Amphetamines	Negative
Phencyclidine	Negative
Alcohol	Negative
Benzodiazepines	Negative
Methadone	Negative
Propoxyphene	Negative

Checked By

Medical Technologist
Radical Hospitals Ltd.

Dr. Sumaiya Khatun
MBBS, MD (Microbiology)
Associate Professor
Dept. of Microbiology

East West Medical College and Hospital

Patient's Name	:	MD SAJEDUR RAHMAN	ID NO	:	23040324
Age	:	42 Yrs	Date	:	13/04/2023
Sex	:	Male			
Referred by	:	Dr. Mir Md. Raihan - MBBS (DU), DFM			
Nature of Specimen	:				

Dental Examination Reports

On Examination

1. Dental Caries : Absent
2. Calculus : Absent
3. Missing : Absent
4. Gum Condition : Normal
5. Filling : No
6. Root Canal Treatment : No
7. Any Bridge/Denture/Crown : No
8. Oral Hygiene : Normal

Comments : Normal



Dr. Mir Md. Raihan

MBBS (DU), CCD (Birdem), PGT (ophth)
Reg- A55144 BGD-016(MMC)
DG Shipping Bangladesh Approved
Malaysian Medical Council Approved
General Physician
Radical Hospitals Limited



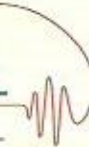

DEPARTMENT OF RADIOLOGY & IMAGING

ID. No.	: 23040324	Receive: 13/04/2023	Print: 13/04/2023
Patient's Name	: MD SAJEDUR RAHMAN		
Age	: 42 Yrs	Sex	: M
Refd. by	: Dr. Mir Md. Raihan MBBS,(DU),CCD(BIRDEM),PGT(Eye),DFM		

X-RAY OF CHEST (DIGITAL)

Diaphragm : Both hemidiaphragm are normal in position.
C-P angles are clear.

Heart : Normal in T.D.

Lung : Lung fields are clear.

Bony thorax : Reveals no abnormality.

Comments : Normal chest skiagram.

Prof. Dr. Md. Mojibor Rahman
MBBS. DMRD (Radiology & Imaging)
Head of the Department (Radiology & Imaging)
Sylhet Women's Medical College Hospital



Patient's Name	:	MD SAJEDUR RAHMAN		
Age	:	42 Yrs	Date	: 13/04/2023
Sex	:	Male	CDC NO:	C/O/4748
Referred by	:	Dr. Mir Md. Raihan - MBBS, (DU), DFM		

Psychometric Test

Test Name	Remarks
1.APTITUDE TEST	
Numerical Reasoning test	Poor /Good /very good /excellent
Verbal Reasoning test	Poor /Good /very good /excellent
Inductive reasoning test	Poor /Good /very good /excellent
Diagrammatic Reasoning test	Poor /Good /very good /excellent
Logical Reasoning test.	Poor /Good /very good /excellent
Error checking test	Poor /Good /very good /excellent
2.Skill Test	Poor /Good /very good /excellent
3.Personality Test	INFJ / ENFJ / ISFJ / ENTP/ ESFJ /ESFP
4.Watson Glaser test(Critical Thinking Test)	
Arguments	Poor /Good /very good /excellent
Assumptions	Poor /Good /very good /excellent
Deductions	Poor /Good /very good /excellent
Interpreting Information's	Poor /Good /very good /excellent
Inferences	Poor /Good /very good /excellent
5.Situational Judgment Test.	Poor /Good /very good /excellent

Poor: <6

Good: 6-7

very good: 7-8

excellent: 8-10

COMMENTS: HE IS MENTALLY FIT FOR SHIP JOB

Dr. Mir Md. Raihan

MBBS (DU), DFM, CCD (Birdem), PGT (ophth)

Reg- A55144 BGD-016(MMC)

DG Shipping Bangladesh Approved

Malaysian Medical Council Approved

General Physician

Radical Hospitals Limited

AUDIOLOGICAL REPORT

Patient Name : MD SAJEDUR RAHMAN

13/04/2023

Age : 42 Yrs

Address : RHL, UTTARA

Referred By : Dr. Mir Md. Raihan , MBBS,(DU), DFM



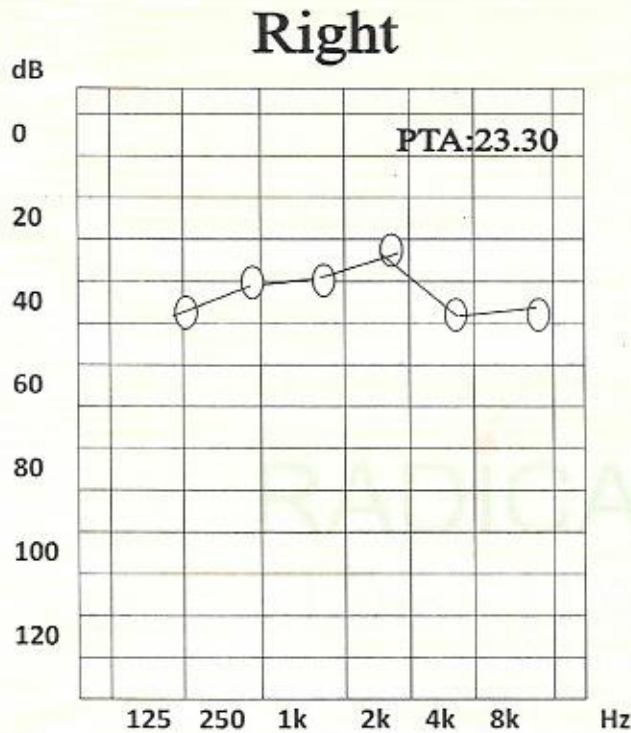

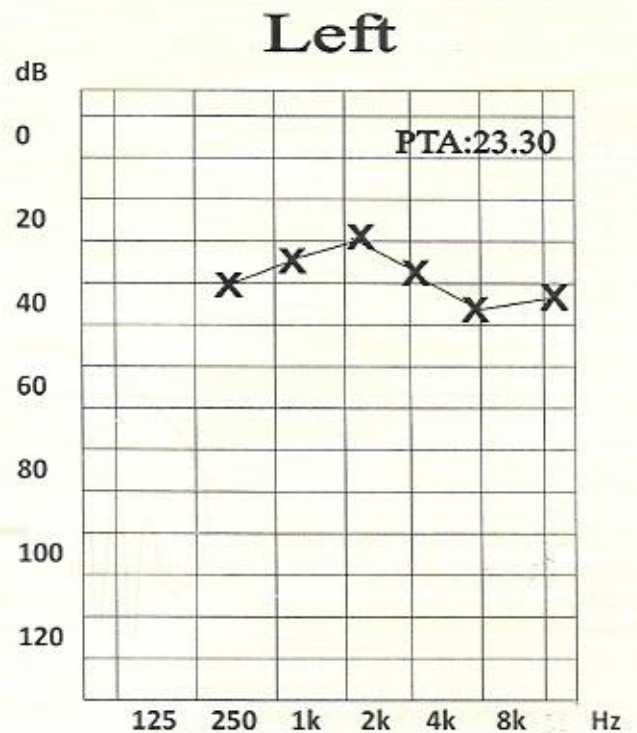

0-25= Normal Hearing.
26-40= Mild Hearing Loss.
41-55= Moderate Hearing Loss.
56-70= Moderately Severe Hearing Loss.
71-90= Severe Hearing Loss.
91-120= Profound Hearing Loss.

	Right Ear	Left Ear
Air Unmasking OX		
Bone Unmasking		
Air Masking OX		
Bone Masking ΔΔ		

Remark's:-

Right Ear: Normal Hearing.

Left Ear: Normal Hearing.

[Signature]

Date: 13/04/2023

EYE EXAMINATION REPORT

NAME:	MD SAJEDUR RAHMAN		
AGE:	42 YRS	RANK: 2 ND ENG	CDC NO: C/O/4748

VISUAL ACUITY:

RIGHT

LEFT

6/6

6/6

UNAIDED

AIDED

COLOUR VISION:

✓
NORMAL / BLIND

OPINION

: ✓
UNFIT / FIT FOR EMPLOYMENT ON BOARD

  Dr. Mir Md. Raihan
 MBBS, PGT (Ophthalmology)
 Assistant Registrar (EX)
 East west Medical College & Hospital

DEPARTMENT OF RADIOLOGY & IMAGING

ID. No. : 23040324 Receive: Print: 13/04/2023
 Patient's Name : MD SAJEDUR RAHMAN
 Age : 42 YRS Sex : M
 Refd. by : Dr. Mir Md. Raihan MBBS,(DU),CCD(BIRDEM),PGT(Eye),DFM

ELECTROCARDIOGRAM (E.C.G) REPORT

Rate : 75 b/min
 Rhythm : Regular
 P-Wave : Normal
 P-R Interval : Normal
 QRS Complex : Normal
 ST. Segment : Is electric
 T. Wave : Normal

Impression : Findings are within normal limit.



Dr. Debashish Paul
 MBBS, MD (Cardiology)
 Associate Professor
 Department of Cardiology
 Sylhet Women's Medical College Hospital

This report has been electronically signed

Page 1 of 1

ID: 79
Mr. *Stephen King*
Male 42 Years

10-04-2023 04:44:02 PM

HR : 75 bpm
P : 116 ms
PR : 156 ms
QRS : 98 ms
QT/QTc : 386/432 ms
P/QRS/T : 49/32/11 °
RV5/SV1 : 1.723/0.454 mV

Diagnosis Information:

Sinus rhythm
Normal ECG

Report Confirmed by:

[Signature]





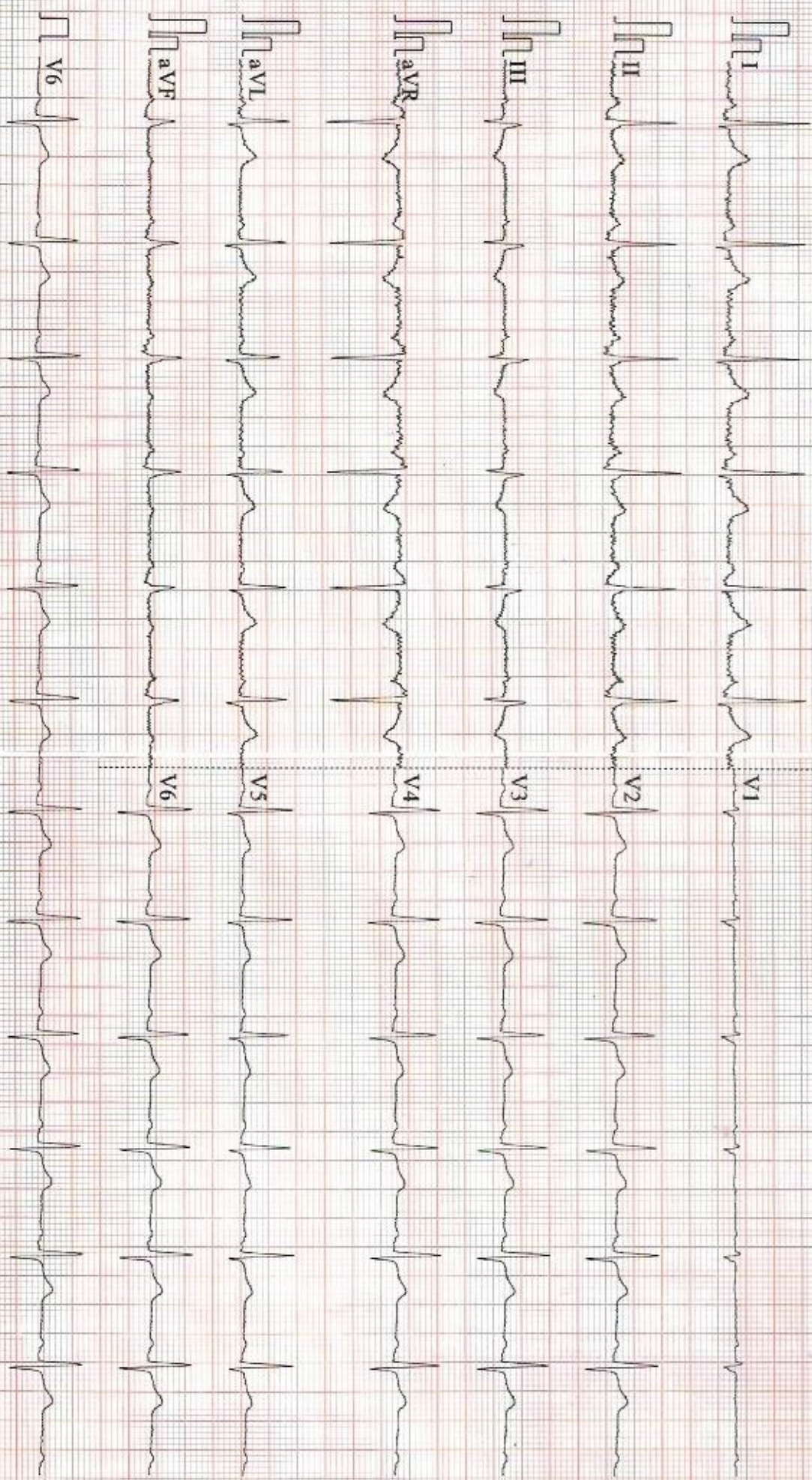

Patient's Name	: MD SAJEDUR RAHMAN	ID NO	: 23040324
Age	: 42 Yrs	Date	: 13/04/2023
Sex	: Male		
Referred by	: Dr. Mir Md. Raihan MBBS,(DU), DFM		
Nature of Specimen	:		

PULMONARY FUNCTION TEST (SPIROMETRY)

FVC = 6
FEV = 5
FEV/FVC = 80%

Comments: Normal Lung Function

Checked By

Dr. Mir Md. Raihan

MBBS (DU) CCD(Birdem),PGT (ophth)
Reg- A55144 BGD-016(MMC)
DG Shipping Bangladesh Approved
Malaysian Medical Council Approved
General Physician
Radical Hospitals Limited



Patient ID	23030324	Test Date	13/04/2023		
Patient Name	MD SAJEDUR RAHMAN	Age	42 YRS	Sex	Male
Ref. By	Dr. Mir Md. Raihan MBBS (DU),DFM				

BMI REPORT

Body Mass Index = $\frac{\text{Weight in kg}}{(\text{Height in Meter})^2}$

= $\frac{58\text{kg}}{(1.63)^2}$

= 21.8

BMI Categories

- ❖ Under Weight in = <18.5
- ❖ Normal Weight= 18.5 - 24.9
- ❖ Over Weight=25 - 29.9
- ❖ Obeshyz = BMI of 30 or greater.

Dr. Mir Md. Raihan

MBBS (DU,) CCD (Birdem), PGT (ophth)
Reg- A55144 BGD-016(MMC)
DG Shipping Bangladesh Approved
Malaysian Medical Council Approved
General Physician
Radical Hospitals Limited

Patient ID	23040324	Voucher No	
Test Name	USG OF WHOLE ABDOMEN	Delivery Date	13/04/2023
Patient Name	MD SAJEDUR RAHMAN		
Age	42 YRS	Sex	Male
Refd. By	DR. MIR MD. RAIHAN MBBS,(DU),DFM		

THANK YOU FOR THE COURTESY OF THIS REFERRAL

LIVER :- Is normal in size 13.0cm shape and position. The echogenicity of the parenchyma is normal. Intrahepatic biliary channel are not dilated. No focal lesion is seen.

GALL BLADDER :- Normal size regular in shape. **Lumen is normal.**

Wall thickens is normal.

CBD & Intrahepatic biliary trees are not dilated. Diameter of CBD is normal.

PANCREASE :- Is normal in size margin are regular parenchyma show normal echo-texture pancreatic duct is not dilated. No focal area of altered echogenicity or calcification is seen.

SPLEEN :- Is normal in size and shape uniform in echo-texture.

BOTH KIDNEYS :- Are normal in size. RK-9.0cm, LK-9.3cm The cortical echogenicity are normal with clear cortico-medullary differentiation. The cortical thicknesses are normal. The renal sinus shows normal echogenicity and thickness. P-C systems are not dilated.

URINARY BLADDER : Is well filled. Wall thickness is within normal limit. No intravesicle lesion is seen

Prostate: Normal size regular in shape. Echogenicity is homogenous.

COMMENT: Normal Study.

Sonologist


Dr. Asma Ahmed
MBBS,CMU,DMU
PGT(Gynae & obs)
Advanced Training in TVS

TREADMILLSTRESS TEST

Patient ID	23040324	Test Date	13-04-2023	
Patient Name	MD SAJEDUR RAHMAN	Age	42 Yrs	Sex Male
Attending Dr.	Dr. ROSEYAT PERVEEN			

Total Exercise Time : 09:10 Min **Max.HR attained** : 163 bpm.
% of max.pred. hR : 98 % **Max. Pred HR** : 167 bpm.
Maximum BP : 140/80 mmHg. **Max. work load attained** : 13.10METS.
Indication : Screening for IHD.
Risk Factors :
Reason for Termination : Attainment of THR.
Test Profile : BRUCE
Symptoms :

Summary Result ⇒ **NEGATIVE**

Comments :

- MD SAJEDUR RAHMAN performed stress test in Bruce protocol for the evaluation of IHD (angina pectoris).
- Exercise capacity was good.
- Inotropic and chronotropic responses were normal.
- Stress test was terminated because of Attainment of THR
- ECG at rest showed no abnormality.
- ECG during exercise & Recovery showed no significant ST-T changes.

Conclusion : Stress test is **NEGATIVE** for ECG evidence of promotable myocardial ischemia.

Dr. ROSEYAT PERVEEN

MBBS, MD (Cardiology), NICVD, Dhaka
Consultant, IBN SINA D-Lab, Uttara, Dhaka

**INTERNATIONAL CERTIFICATE OF VACCINATION OR REVACCINATION
AGAINST CHOLERA
CERTIFICAT INTERNATIONAUX DE VACCINATION OU DE REVACCINATION
CON IRE LE CHOLERA**

MD SAJEDUR RAHMAN

This is to certify that
JE Soussigne (e) certifie que Jah date of birth 13.09.1981 Sex M
no (e) le _____ sexe _____

Whose signature follows
dont la signature suit _____

has on the Date indicated been vaccinated or revaccinated against cholera
a e'te vaccine (e) ar revaccine (e) contre le fievre jaune a la date indiquee.

Date	Signature and professional Status of Vaccinator Signature et qualite profess- sionelle vaccinateur	Approved Stamp Cechet d'authentification
14 SEP 2022		 

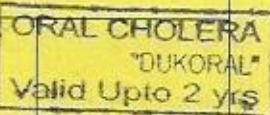

2	DR. MIR. MD. RAIHAN MBBS (DU), DFM, CCD (Birdem), PGT (Ophth) BMDC A-55144, MMC-BGD-016 DG Shipping Bangladesh Approved General Physician Radical Hospitals Limited.	
13 APR 2023		 

3	DR. MIR. MD. RAIHAN MBBS (DU), DFM, CCD (Birdem), PGT (Ophth) BMDC A-55144, MMC-BGD-016 DG Shipping Bangladesh Approved General Physician Radical Hospitals Limited.	

The validity of this certificate shall extend for a period of two years, beginning six days after the first injection of vaccine or at the date of revaccination within such period of two years, on the date of that revaccination.

Notwithstanding the above provision in the case of a pilgrim, this certificate shall indicate that two injections have been given at an interval of seven days and its validity shall commence from the date of the second injection.

The approved stamp mentioned above must be in a form prescribed by the health administration of the territory in which the vaccination is performed.

Any amendment of this certificate or erasure or failure to complete any part of it. May render it invalid.

La validite de ce certificate couvre une periode de six mois commençant six jours apres la premiere injection du vaccin ou, dans le cas d'une revaccination, a compter de la date de cette revaccination.

Nonobstant les dispositions ci-dessus dans le cas d'un pelerin le present certificate doit faire mention de deux injections partielles a sept jours d'intervalle et sa validite commence le jour de la seconde injection.

Le cachet d'authentification doit etre conforme au modele present pour l'administration sanitaire du territoire ou la vaccination est effectuee.

Toute correction ou rature sur le certificate ou l'omission d'une quelconque des mentions qui le compose peut en affecter la validite.

**INTERNATIONAL CERTIFICATE OF VACCINATION OR REVACCINATION
AGAINST YELLOW FEVER
CERTIFICAT INTERNATIONAUX DE VACCINATION OU DE REVACCINATION
CONTRE LA FIEVRE JAUNE**

MD SAJEDUR RAHMAN

This is to certify that
JE Soussigne' (e) certifie que | [Signature] | date of birth | 13.09.1981 | Sex | M
no' (e) le | |
Whose signature follows
don't la signature suit | [Signature] |

has on the Date indicated been vaccinated or revaccinated against cholera
a e'te' vaccine (e) ar revaccine' (e) contre le fièvre jaune a la date indiquée.

Date	Signature and professional Status of Vaccinator Signature et titre du vaccinateur	Manufacturer and batch no of vaccine Fabricant du vaccin et numéro du lot	Official stamp of vaccinating centre Cachet officiel du centre de vaccination
14 SEP 2022	  DR. MIR. MD. RAIHAN MBBS (DU), DPM, CCD (Biomeds), PGT (Ophth) 2MDC A-55144, MMC-BGD-016 DG Shipping Bangladesh Approved General Physician Medical Hospital Limited.		
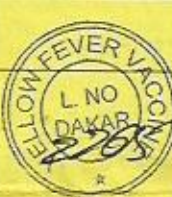

3			
4			

This certificate is valid only if the vaccine used has been approved by the world health organization and vaccinating centre has been designated by health administration for the territory in which that centre is situated.

The validity of this certificate shall extend for a period of ten years, beginning in days after the date of vaccination or in the event of a revaccination within such period of ten years, from the date of the revaccination.

This certificate must be signed by a medical practitioner in his own hand; his official stamp is not an accepted substitute for the signature.

Any amendment of this certificate, or erasure, or failure to complete any part of it, may render it invalid.

Ce certificat n'est valable que si le vaccin employé a été approuvé par l'Organisation Mondiale de la Santé et si le centre a été désigné par l'administration de santé publique du territoire dans lequel ce centre est situé.

La validité de ce certificat couvre une période de dix ans commençant dix jours après la date de la vaccination ou, dans le cas d'une ré vaccination, ou, à dix ans, le jour de cette vaccination.

Ce certificat doit être signé par un médecin de sa propre main, son cachet officiel ne pouvant être considéré comme remplaçant le lieu de signature.

Toute altération ou omission sur le certificat ou l'omission d'une quelconque des mentions qu'il comporte peut affecter sa validité.