

Date: 13.03.2024

ADD ROLL: 04677

TO WHOM IT MAY CONCERN

THIS IS TO CERTIFY THAT HE **MR TANVIR AHMED HILALI**, AGE-22 YRS, CAME FOR MEDICAL CHECK-UP FROM WESTERN MARITIME ACADEMY (WMA). ON PHYSICAL EXAMINATION AND SOME RELEVANT INVESTIGATIONS HE IS PHYSICALLY AND MENTALLY FIT TO CONTINUE HIS ACADEMIC LIFE.

THIS IS FOR YOUR KIND INFORMATION AND TAKE NECESSARY ACTION PLEASE.



DR. MIR MD. RAIHAN
MBBS (DU), Reg. No. A-55144 (BMDC)
Reg. No. BGD-016 (MMC)
DG Shipping Approved (BD)
General Physician
Radical Hospitals Limited





ID NO : 24030328

Date : 13/03/2024

Patient's Name : TANVIR AHMED HILALI

Age : 22Y 2M 11D

Ref. By : Dr. Mir Md. Raihan MBBS,(DU),CCD(BIRDEM),PGT(Eye),DMF - ADD ROLL- 046; Sex : Male

Specimen : Blood

(Relevant estimations were carried out by KT-44 Haematology Analyzer with checked manually)

HAEMATOLOGY REPORT

Parameter	Results	Reference Values	Histogram
Haemoglobin(Hb)	16.7 g/dl	M:12-16, F:10-14.0 g/dl	

ESR(Westergren)	07 mm/1st hr	M:0-10, F:0-20 mm/1st hr	
TOTAL WBC COUNT	9,500 /cumm	4,000 - 11,000 /cumm	

DIFFERENTIAL COUNT			
Neutrophils	68 %	(40 - 75)%	

Lymphocytes	24 %	(20-45)%	
Monocytes	05 %	(2-10)%	
Eosinophils	03 %	(1-6)%	
Basophil	00 %	0-1 %	
TOTAL CIR. EOSINOPHIL COUNT	285 /cumm	40 - 450 /cumm	
TOTAL PLATELET COUNT(PC)	329,000 /cumm	1,50,000-4,50,000 /cumm	
MPV	10.1 fL	7.0 -11.0 fL	
PDW-CV	16.3 %	10 - 18 %	
PCT	0.33 %	0.10 - 0.28	
P-LCR	28.1 %	9.00 - 45.00%	
P-LCC	93 x10 ³ /uL	13 - 129 x10 ³ /uL	
RBC COUNT	6.13 m/uL	M: 4.5-6.5, F: 3.8-5.8 m/uL	
HCT/PCV	54.2 %	M: 40-54%, F: 37-47%	
MCV	88.4 fL	76-94 fL	
MCH	27.3 pg	27-32 pg	
MCHC	30.9 g/dL	29-34 g/dL	
RDW SD	46 fL	30.0-57.0 fL	
RDW CV	15.8 %	10-16%	

Checked By.....
Medical Technologist.
Radical Hospital Ltd.
Uttara,Dhaka.


Dr. Sumaiya Khatun
MBBS,MD (Gold Medilist) (BSMMU)
Associate Professor
Dept.Of Microbiology
East West Medical College & Hospital.



Bill No	DIA24030328	Received Date	13/03/2024
Patient's Name	TANVIR AHMED HILALI		
Patient's Age	22Y 2M 11D	Patient's Sex	Male
Ref. by	Dr. Mir Md. Raihan MBBS,(DU),CCD(BIRDEM),PGT(Eye),DFM	AD ROLL	04677
Sample	BLOOD		

BIOCHEMISTRY REPORT

<u>Test Name</u>	<u>Result</u>	<u>Reference Range</u>
Random Blood Sugar (RBS)	5.5 mmol/L	4.2 – 6.4 mmol/L

REMARKS (IF ANY)

IN VIEW OF THE LIVER FUNCTION TEST RESULT, HIS BLOOD IS FREE FROM TOXIC EFFECT OF CHEMICALS.

Checked By

Medical Technologist.
Radical Hospital Ltd.

Dr. Sumaiya Khatun

MBBS, MD (Microbiology)

Associate Professor

Dept. of Microbiology

East West Medical College and Hospital.



Bill No	DIA24030328	Received Date	13/03/2024
Patient's Name	TANVIR AHMED HILALI		
Patient's Age	22Y 2M 11D	Patient's Sex	Male
Ref. by	Dr. Mir Md. Raihan MBBS,(DU),CCD(BIRDEM),PGT(Eye),DFM	AD ROLL	04677
Sample	BLOOD		

SEROLOGICAL REPORT

Test Name

Result

HBs Ag (Method : (ICT)	Negative
HIV 1 & 2 (Method : (ICT)	Negative
VDRL	Non-reactive

RADICAL

Checked By

Medical Technologist.
Radical Hospital Ltd.**Dr. Sumaiya Khatun**

MBBS, MD (Microbiology)

Associate Professor

Dept. of Microbiology

East West Medical College and Hospital.



Bill No	DIA24030328	Received Date	13/03/2024
Patient's Name	TANVIR AHMED HILALI		
Patient's Age	22Y 2M 11D	Patient's Sex	Male
Ref. by	Dr. Mir Md. Raihan MBBS,(DU),CCD(BIRDEM),PGT(Eye),DFM	AD ROLL	04677
Sample	URINE		

URINE ROUTINE EXAMINATION

PHYSICAL EXAMINATIONMICROSCOPIC EXAMINATION

Quantity	Sufficient	CELLS / HPF	
Color	Straw	RBC	Nil
Appearance	Clear	Pus Cells	0-2/HPF
Sediment	Nil	Epithelial	0-1/HPF

CHEMICAL EXAMINATION CASTS / LPF

Reaction	Acidic	RBC	Nil
Albumin	Nil	WBC	Nil
Sugar	Nil	Epithelial	Nil
Ex.Phosphate	Nil	Granular	Nil
		Hyaline	Nil

ON REQUESTCRYSTALS & OTHERS

Bile Salt	Not Done	Urates	Nil
Bile Pigment	Not Done	Uric Acid	Nil
Ketones	Not Done	Calcium oxalate	Nil
Urobilinogen	Not Done	Amor. Phos	Nil
B.J. Protein	Not Done	Hippurate crystal	Nil

Checked By

Medical Technologist.
Radical Hospital Ltd.

Dr. Sumaiya Khatun
MBBS, MD (Microbiology)
Associate Professor
Dept. of Microbiology
East West Medical College and Hospital.

Bill No	DIA24030328	Received Date	13/03/2024
Patient's Name	TANVIR AHMED HILALI		
Patient's Age	22Y 2M 11D	Patient's Sex	Male
Ref. by	Dr. Mir Md. Raihan MBBS,(DU),CCD(BIRDEM),PGT(Eye),DFM	AD ROLL	04677
Sample	URINE		

DRUG ABUSE TEST

METHOD: Immunochromato graphic Assay (Rapid one Step Test)

Test Name	Result
-----------	--------

Drug Level of Urine

Cocaine	Negative
Morphine	Negative
Marijuana	Negative
Barbiturates	Negative
Amphetamines	Negative
Phencyclidine	Negative
Alcohol	Negative
Benzodiazepines	Negative
Methadone	Negative
Propoxyphene	Negative

Checked By

Medical Technologist.
Radical Hospital Ltd.



Dr. Sumaiya Khatun
 MBBS, MD (Microbiology)
 Associate Professor
 Dept. of Microbiology
 East West Medical College and Hospital.

DEPARTMENT OF RADIOLOGY & IMAGING

ID. No. : 24030328 Receive: Print: 13/03/2024
Patient's Name : TANVIR AHMED HILALI
Age : 22 YRS Sex : M
Refd. by : Dr. Mir Md. Raihan MBBS,(DU),CCD(BIRDEM),PGT(Eye),DFM

ELECTROCARDIOGRAM (E.C.G) REPORT

Rate : 64 b/min
Rhythm : Regular
P-Wave : Normal
P-R Interval : Normal
QRS Complex : Normal
ST. Segment : Is electric
T. Wave : Normal

Impression : Findings are within normal limit.


Dr. Debashish Paul
MBBS, MD (Cardiology)
Associate Professor
Department of Cardiology
Sylhet Women's Medical College Hospital

This report has been electronically signed

Page 1 of 1

ID: 24020576

Male 23 Years *Amir Hossain*

13-03-2024 14:24:16

Diagnosis Information:

Sinus rhythm
Normal ECG

HR	64	bpm
P	108	ms
PR	166	ms
QRS	86	ms
QT/QTc	388/401	ms
P/QRS/T	42/57/10	°
RV5/SV1	2.562/0.978	mV

Report Confirmed by:



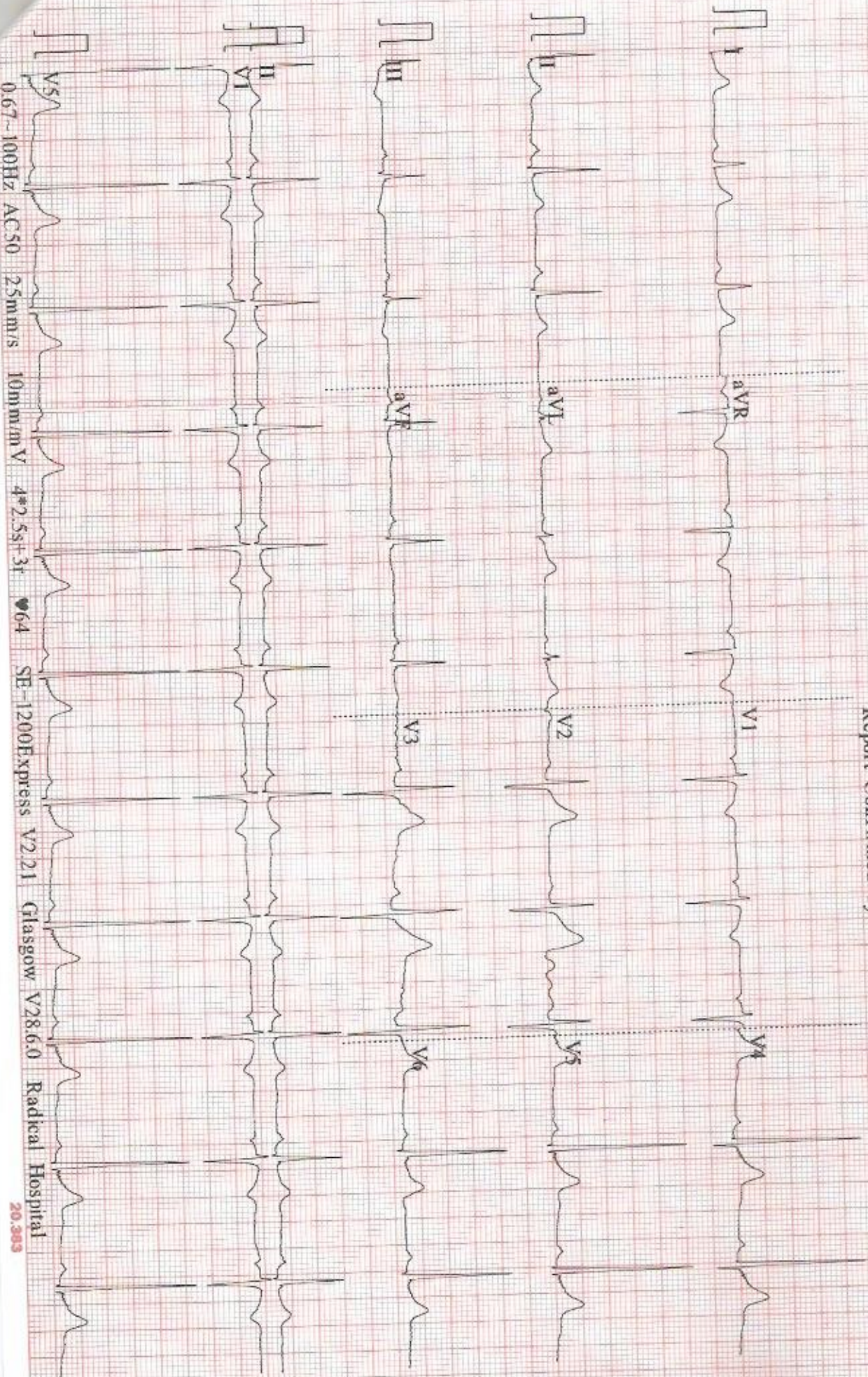

0.67-100Hz AC50 25mm/s 10mm/mV 4*2.5s+3r

64

SE-1200Express V2.21

Glasgow

V28.6.0

Radical Hospital

20.383

DEPARTMENT OF RADIOLOGY & IMAGING

ID No : 24030328 Receive: 13/03/2024 Print: 13/03/2024
Patient's Name : **TANVIR AHMED HILALI**
Age : 22 YRS Sex : M
Refd. by : Dr. Mir Md. Raihan MBBS, (DU), CCD (BIRDEM), PGT (Eye), DFM

X-RAY OF CHEST (DIGITAL)

Diaphragm : Both hemidiaphragm are normal in position.
C-P angles are clear.

Heart : Normal in T.D.

Lung : Lung fields are clear.

Bony thorax : Reveals no abnormality.

Comments : Normal chest skiagram.



Prof. Dr. Md. Mojibor Rahman
MBBS, DMRD (Radiology & Imaging)
Head of the Department (Radiology & Imaging)
Sylhet Women's Medical College Hospital