

Date: 13.03.2024

ADD ROLL: 3850

TO WHOM IT MAY CONCERN

THIS IS TO CERTIFY THAT HE **MR NAWSHED AHMED**, AGE-20 YRS, CAME FOR MEDICAL CHECK-UP FROM WESTERN MARITIME ACADEMY (WMA). ON PHYSICAL EXAMINATION AND SOME RELEVANT INVESTIGATIONS HE IS PHYSICALLY AND MENTALLY FIT TO CONTINUE HIS ACADEMIC LIFE.

THIS IS FOR YOUR KIND INFORMATION AND TAKE NECESSARY ACTION PLEASE.



DR. MIR MD. RAIHAN
MBBS (DU), Reg. No. A-55144 (BMDC)
Reg. No. BGD-016 (MMC)
DG Shipping Approved (BD)
General Physician
Radical Hospitals Limited



ID NO : 24030324

Patient's Name : NAWSHED AHMED

Date : 13/03/2024

Ref. By : Dr. Mir Md. Raihan MBBS,(DU),CCD(BIRDEM),PGT(Eye),DMF - AD ROLL - 3850 Sex : Male

Specimen : Blood

(Relevant estimations were carried out by KT-44 Haematology Analyzer with checked manually)

HAEMATOLOGY REPORT

Parameter	Results	Reference Values	Histogram
Haemoglobin(Hb)	13.9	g/dl	M:12-16, F:10-14.0 g/dl
ESR(Westergren)	05	mm/1st hr	M:0-10, F:0-20 mm/1st hr
TOTAL WBC COUNT	5,900	/cumm	4,000 - 11,000 /cumm
DIFFERENTIAL COUNT			
Neutrophils	59	%	(40 - 75)%
Lymphocytes	28	%	(20-45)%
Monocytes	08	%	(2-10)%
Eosinophils	05	%	(1-6)%
Basophil	00	%	0-1 %
TOTAL CIR. EOSINOPHIL COUNT	295	/cumm	40 - 450 /cumm
TOTAL PLATELET COUNT(PC)	377,000	/cumm	1,50,000-4,50,000 /cumm
MPV	10.5	fL	7.0 -11.0 fL
PDW-CV	16.4	%	10 - 18 %
PCT	0.4	%	0.10 - 0.28
P-LCR	30.8	%	9.00 - 45.00%
P-LCC	116	$\times 10^3/\mu\text{L}$	13 - 129 $\times 10^3/\mu\text{L}$
RBC COUNT	6.45	m/ μL	M: 4.5-6.5, F: 3.8-5.8 m/ μL
HCT/PCV	49.1	%	M: 40-54%, F: 37-47%
MCV	76.1	fL	76-94 fL
MCH	21.6	pg	27-32 pg
MCHC	28.4	g/dL	29-34 g/dL
RDW SD	46	fL	30.0-57.0 fL
RDW CV	17.8	%	10-16%



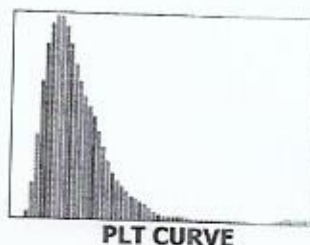

Checked By.....
Medical Technologist
Radical Hospital Ltd.
Uttara,Dhaka.

Dr. Sumaiya Khatun
MBBS,MD (Gold Medilist) (BSMMU)
Associate Professor
Dept.Of Microbiology
East West Medical College & Hospital.

Bill No	DIA24030324	Received Date	13/03/2024
Patient's Name	NAWSHAD AHMED		
Patient's Age	19Y 11M 6D	Patient's Sex	Male
Ref. by	Dr. Mir Md. Raihan MBBS,(DU),CCD(BIRDEM),PGT(Eye),DFM	AD ROLL	3850
Sample	BLOOD		

BIOCHEMISTRY REPORT

<u>Test Name</u>	<u>Result</u>	<u>Reference Range</u>
Random Blood Sugar (RBS)	5.3 mmol/L	4.2 – 6.4 mmol/L

REMARKS (IF ANY)

IN VIEW OF THE LIVER FUNCTION TEST RESULT, HIS BLOOD IS FREE FROM TOXIC EFFECT OF CHEMICALS.

Checked By

Medical Technologist.
Radical Hospital Ltd.


Dr. Sumaiya Khatun
MBBS, MD (Microbiology)
Associate Professor
Dept. of Microbiology
East West Medical College and Hospital.

Bill No	DIA24030324	Received Date	13/03/2024
Patient's Name	NAWSHAD AHMED		
Patient's Age	19Y 11M 6D	Patient's Sex	Male
Ref. by	Dr. Mir Md. Raihan MBBS,(DU),CCD(BIRDEM),PGT(Eye),DFM	AD ROLL	3850
Sample	BLOOD		

SEROLOGICAL REPORT

Test Name

Result

HBs Ag (Method : (ICT)	Negative
HIV 1 & 2 (Method : (ICT)	Negative
VDRL	Non-reactive

RADICAL

Checked By



Medical Technologist,
Radical Hospital Ltd.



Dr. Sumaiya Khatun
MBBS, MD (Microbiology)
Associate Professor
Dept. of Microbiology
East West Medical College and Hospital.

Bill No	DIA24030324	Received Date	13/03/2024
Patient's Name	NAWSHAD AHMED		
Patient's Age	19Y 11M 6D	Patient's Sex	Male
Ref. by	Dr. Mir Md. Raihan MBBS,(DU),CCD(BIRDEM),PGT(Eye),DFM	AD ROLL	3850
Sample	URINE		

URINE ROUTINE EXAMINATION

PHYSICAL EXAMINATIONMICROSCOPIC EXAMINATION

Quantity	Sufficient	CELLS / HPF	
Color	Straw	RBC	Nil
Appearance	Clear	Pus Cells	0-2/HPF
Sediment	Nil	Epithelial	0-1/HPF

CHEMICAL EXAMINATION CASTS / LPF

Reaction	Acidic	RBC	Nil
Albumin	Nil	WBC	Nil
Sugar	Nil	Epithelial	Nil
Ex.Phosphate	Nil	Granular	Nil
		Hyaline	Nil

ON REQUESTCRYSTALS & OTHERS

Bile Salt	Not Done	Urates	Nil
Bile Pigment	Not Done	Uric Acid	Nil
Ketones	Not Done	Calcium oxalate	Nil
Urobilinogen	Not Done	Amor. Phos	Nil
B.J. Protein	Not Done	Hippurate crystal	Nil

Checked By

Medical Technologist.
Radical Hospital Ltd.

Dr. Sumaiya Khatun
MBBS, MD (Microbiology)
Associate Professor
Dept. of Microbiology
East West Medical College and Hospital.

Bill No	DIA24030324	Received Date	13/03/2024
Patient's Name	NAWSHAD AHMED		
Patient's Age	19Y 11M 6D	Patient's Sex	Male
Ref. by	Dr. Mir Md. Raihan MBBS,(DU),CCD(BIRDEM),PGT(Eye),DFM	AD ROLL	3850
Sample	URINE		

DRUG ABUSE TEST

METHOD: Immunochromato graphic Assay (Rapid one Step Test)

Test Name	Result
-----------	--------

Drug Level of Urine

Cocaine	Negative
Morphine	Negative
Marijuana	Negative
Barbiturates	Negative
Amphetamines	Negative
Phencyclidine	Negative
Alcohol	Negative
Benzodiazepines	Negative
Methadone	Negative
Propoxyphene	Negative

Checked By

Medical Technologist.
Radical Hospital Ltd.

Dr. Sumaiya Khatun

Dr. Sumaiya Khatun
MBBS, MD (Microbiology)
Associate Professor
Dept. of Microbiology
East West Medical College and Hospital.

DEPARTMENT OF RADIOLOGY & IMAGING

ID. No. : 24030334 Receive: 13/03/2024 Print: 13/03/2024
Patient's Name : **NAWSHED AHMED**
Age : 20 YRS Sex : M
Refd. by : Dr. Mir Md. Raihan MBBS,(DU),CCD(BIRDEM),PGT(Eye),DFM

X-RAY OF CHEST (DIGITAL)

Diaphragm : Both hemidiaphragm are normal in position.
C-P angles are clear.

Heart : Normal in T.D.

Lung : Lung fields are clear.

Bony thorax : Reveals no abnormality.

Comments : Normal chest skiagram.



Prof. Dr. Md. Mojibor Rahman
MBBS, DMRD (Radiology & Imaging)
Head of the Department (Radiology & Imaging)
Sylhet Women's Medical College Hospital

ID: 24020576
Male 20 Years

13-03-2024 11:34:39
HR : 77 bpm
P : 90 ms
PR : 116 ms
QRS : 92 ms
QT/QTc : 328/372 ms
P/QRS/T : 72/62/54 °
RV5/SV1 : 3.318/0.916 mV

Diagnosis Information:
Sinus arrhythmia
Normal ECG

Report Confirmed by:



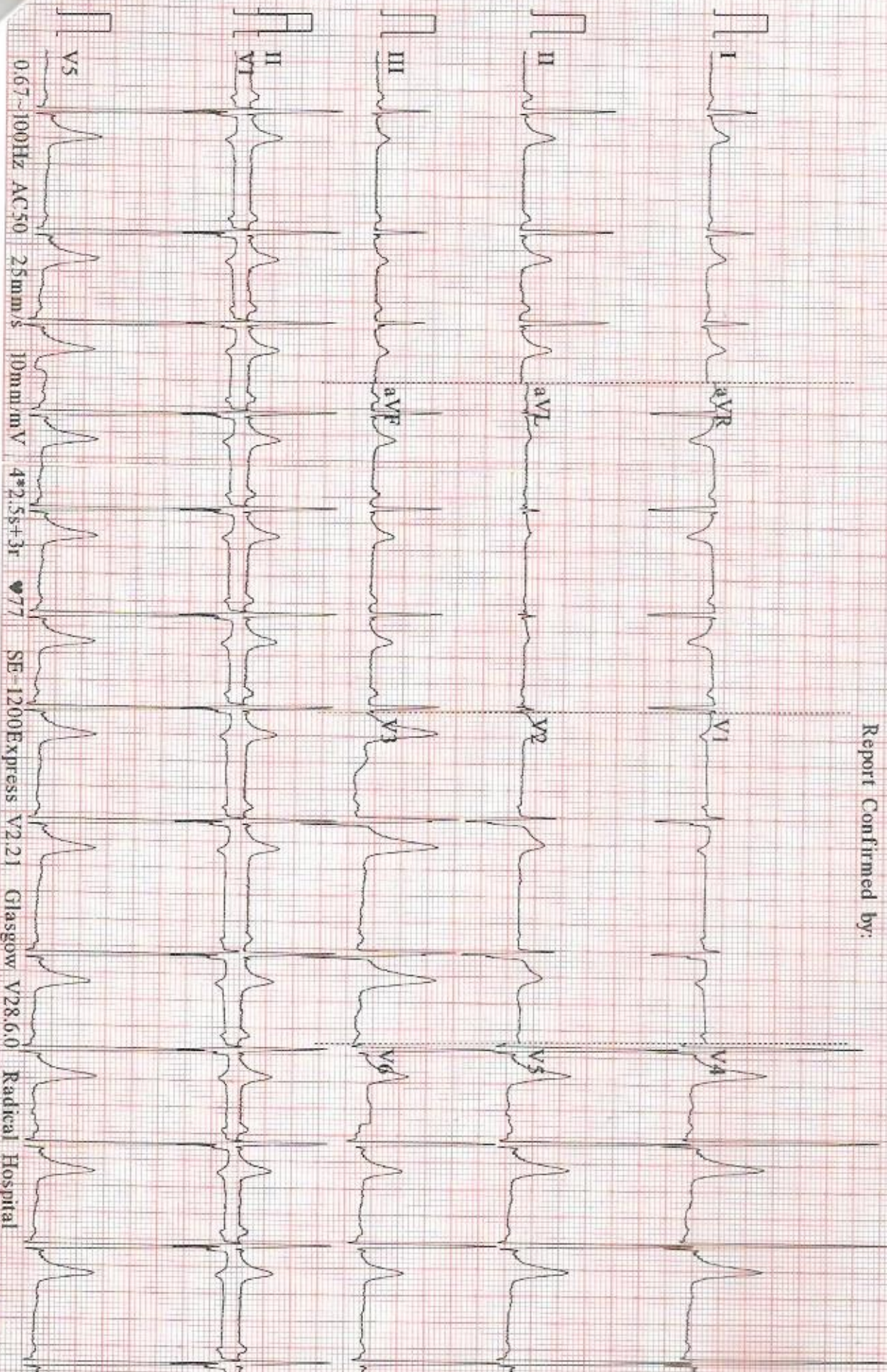

DEPARTMENT OF RADIOLOGY & IMAGING

ID. No.	: 24030334	Receive: Print: 13/03/2024
Patient's Name	: NAWSHED AHMED	
Age	: 20 YRS	Sex : M
Refd. by	: Dr. Mir Md. Raihan MBBS,(DU),CCD(BIRDEM),PGT(Eye),DFM	

ELECTROCARDIOGRAM (E.C.G) REPORT

Rate : 77 b/min

Rhythm : Regular

P-Wave : Normal

P-R Interval : Normal

QRS Complex : Normal

ST. Segment : Is electric

T. Wave : Normal

Impression : Findings are within normal limit.



Dr. Debashish Paul
MBBS, MD (Cardiology)
Associate Professor
Department of Cardiology
Sylhet Women's Medical College Hospital

This report has been electronically signed

Page 1 of 1