

Date: 11.03.2024

ADD ROLL: 691

TO WHOM IT MAY CONCERN

THIS IS TO CERTIFY THAT HE **MR MD SHEHAB SHARAR**, AGE-18 YRS, CAME FOR MEDICAL CHECK-UP FROM WESTERN MARITIME ACADEMY (WMA). ON PHYSICAL EXAMINATION AND SOME RELEVANT INVESTIGATIONS HE IS PHYSICALLY AND MENTALLY FIT TO CONTINUE HIS ACADEMIC LIFE.

THIS IS FOR YOUR KIND INFORMATION AND TAKE NECESSARY ACTION PLEASE.



Dr. Mir Md. Raihan

MBBS, (DU) DFM, CCD (Birdem), PGT (Ophth)

Reg- A55144 BGD-016 (MMC)

DG Shipping Bangladesh Approved

Malaysian Medical Council Approved

General Physician

Radical Hospitals Limited

ID NO : 24030287

Date : 11/03/2024

Patient's Name : MD.SHEHAB SHARAR

Age : 18Y9M10D

Ref. By : DR.MIR MD.RAIHAN MBBS,(DU),CCD(BIRDEM),PGT(EYE),DFM-691

Sex : Male

Specimen : Blood

(Relevant estimations were carried out by KT-44 Haematology Analyzer with checked manually)

HAEMATOLOGY REPORT

Parameter	Results	Reference Values	Histogram
Haemoglobin(Hb)	15.9	g/dl	M:12-16, F:10-14.0 g/dl
ESR(Westergren)	01	mm/1st hr	M:0-10, F:0-20 mm/1st hr
TOTAL WBC COUNT	10,800	/cumm	4,000 - 11,000 /cumm
DIFFERENTIAL COUNT			
Neutrophils	72	%	(40 - 75)%
Lymphocytes	21	%	(20-45)%
Monocytes	04	%	(2-10)%
Eosinophils	03	%	(1-6)%
Basophil	00	%	0-1 %
TOTAL CIR. EOSINOPHIL COUNT	324	/cumm	40 - 450 /cumm
TOTAL PLATELET COUNT(PC)	199,000	/cumm	1,50,000-4,50,000 /cumm
MPV	16	fL	7.0 -11.0 fL
PDW-CV	18.5	%	10 - 18 %
PCT	0.32	%	0.10 - 0.28
P-LCR	60.6	%	9.00 - 45.00%
P-LCC	121	$\times 10^3/\mu\text{L}$	13 - 129 $\times 10^3/\mu\text{L}$
RBC COUNT	5.95	m/ul	M: 4.5-6.5, F: 3.8-5.8 m/ul
HCT/PCV	52.9	%	M: 40-54%, F: 37-47%
MCV	88.9	fL	76-94 fL
MCH	26.7	pg	27-32 pg
MCHC	30.1	g/dL	29-34 g/dL
RDW SD	54	fL	30.0-57.0 fL
RDW CV	18.1	%	10-16%



WBC CURVE



PLT CURVE



RBC CURVE

Checked By.....

Medical Technologist.
Radical Hospital Ltd.
Uttara,Dhaka.

Dr. Sumaiya Khatun

MBBS,MD (Gold Medalist) (BSMMU)
Associate Professor
Dept.Of Microbiology
East West Medical College & Hospital.

Bill No	DIA24030287	Received Date	11/03/2024
Patient's Name	MD SHEHAB SHARAR		
Patient's Age	18Y 9M 10D	Patient's Sex	Male
Ref. by	Dr. Mir Md. Raihan MBBS,(DU),CCD(BIRDEM),PGT(Eye),DFM	CDC NO	691
Sample	BLOOD		

BIOCHEMISTRY REPORT

Test Name	Result	Reference Range
Random Blood Sugar (RBS)	5.2 mmol/l	4.2 – 6.4 mmol/l

REMARKS (IF ANY)

IN VIEW OF THE LIVER FUNCTION TEST RESULT, HIS BLOOD IS FREE FROM TOXIC EFFECT OF CHEMICALS.

Checked By

Medical Technologist
Radical Hospitals Ltd.

Dr. Sumaiya Khatun
MBBS, MD (Microbiology)
Associate Professor
Dept. of Microbiology
East West Medical College and Hospital

Bill No	DIA24030287	Received Date	11/03/2024
Patient's Name	MD SHEHAB SHARAR		
Patient's Age	18Y 9M 10D	Patient's Sex	Male
Ref. by	Dr. Mir Md. Raihan MBBS, (DU), CCD(BIRDEM), PGT(Eye), DFM	CDC NO	691
Sample	BLOOD		

SEROLOGICAL REPORT

Test Name	Result
HIV 1 & 2 (Method : (ICT)	Negative
HBsAg (Method : (ICT)	Negative
VDRL Test	Non-reactive

Checked By

Medical Technologists
Radical Hospitals Ltd.

Dr. Sumaiya Khatun
MBBS, MD (Microbiology)
Associate Professor
Dept. of Microbiology
East West Medical College and Hospital

Bill No	DIA24030287	Received Date	11/03/2024
Patient's Name	MD SHEHAB SHARAR		
Patient's Age	18Y 9M 10D	Patient's Sex	Male
Ref. by	Dr. Mir Md. Raihan MBBS,(DU),CCD(BIRDEM),PGT(Eye),DFM	CDC NO	691
Sample	URINE		

URINE ROUTINE EXAMINATION

PHYSICAL EXAMINATIONMICROSCOPIC EXAMINATION

Quantity	Sufficient	CELLS / HPF	
Color	Straw	R B C	Nil
Appearance	Clear	Pus Cells	1-2/HPF
Sediment	Nil	Epithelial	0-1/HPF

CHEMICAL EXAMINATIONCASTS / LPF

Reaction	Acidic	R B C	Nil
Albumin	NIL	W B C	Nil
Sugar	NIL	Epithelial	Nil
Ex.Phosphate	Nil	Granular	Nil
		Hyaline	Nil

ON REQUESTCRYSTALS & OTHERS

Bile Salt	Not Done	Urates	Nil
Bile Pigment	Not Done	Uric Acid	Nil
Ketones	Not Done	Calcium oxalate	Nil
Urobilinogen	Not Done	Amor. Phos	Nil
B.J. Protein	Not Done	Hippurate crystal	NIL

Checked By

Medical Technologis
Radical Hospitals Ltd.

Dr. Sumaiya Khatun
MBBS, MD (Microbiology)
Associate Professor
Dept. of Microbiology
East West Medical College and Hospital

Bill No	DIA24030287	Received Date	11/03/2024
Patient's Name	MD SHEHAB SHARAR		
Patient's Age	18Y 9M 10D	Patient's Sex	Male
Ref. by	Dr. Mir Md. Raihan MBBS,(DU),CCD(BIRDEM),PGT(Eye),DFM	CDC NO	691
Sample	URINE		

DRUG ABUSE TEST

METHOD: Immunochromatographic Assay (Rapid one Step Test)

Test Name	Result
-----------	--------

Drug Level of Urine

Cocaine	Negative
Morphine	Negative
Marijuana	Negative
Barbiturates	Negative
Amphetamines	Negative
Phencyclidine	Negative
Alcohol	Negative
Benzodiazepines	Negative
Methadone	Negative
Propoxyphene	Negative

Checked by

Medical Technologis
Radical Hospitals Ltd.

Dr. Sumaiya Khatun
MBBS, MD (Microbiology)
Associate Professor
Dept. of Microbiology
East West Medical College and Hospital

DEPARTMENT OF RADIOLOGY & IMAGING

ID. No. : 24030287 Receive: Print: 11/03/2024
Patient's Name : MD SHEHAB SHARAR
Age : 18 YRS Sex : M
Refd. by : Dr. Mir Md. Raihan MBBS,(DU),CCD(BIRDEM),PGT(Eye),DFM

ELECTROCARDIOGRAM (E.C.G) REPORT

Rate : 77 b/min
Rhythm : Regular
P-Wave : Normal
P-R Interval : Normal
QRS Complex : Normal
ST. Segment : Is electric
T. Wave : Normal

Impression : Findings are within normal limit.


Dr. Debashish Paul
MBBS, MD (Cardiology)
Associate Professor
Department of Cardiology
Sylhet Women's Medical College Hospital

This report has been electronically signed

Page 1 of 1

ID: 24020576

11-03-2024 12:30:29

Mr. Shehab Sharaf
Male 48 Years

HR : 77 bpm

P : 112 ms

PR : 126 ms

QRS : 78 ms

QT/QTc : 340/385 ms

P/QRS/T : 68/34/7 °

RV5/SV1 : 1.79/2.0.893 mV

Diagnosis Information:
Sinus rhythm
Normal ECG

Report Confirmed by:



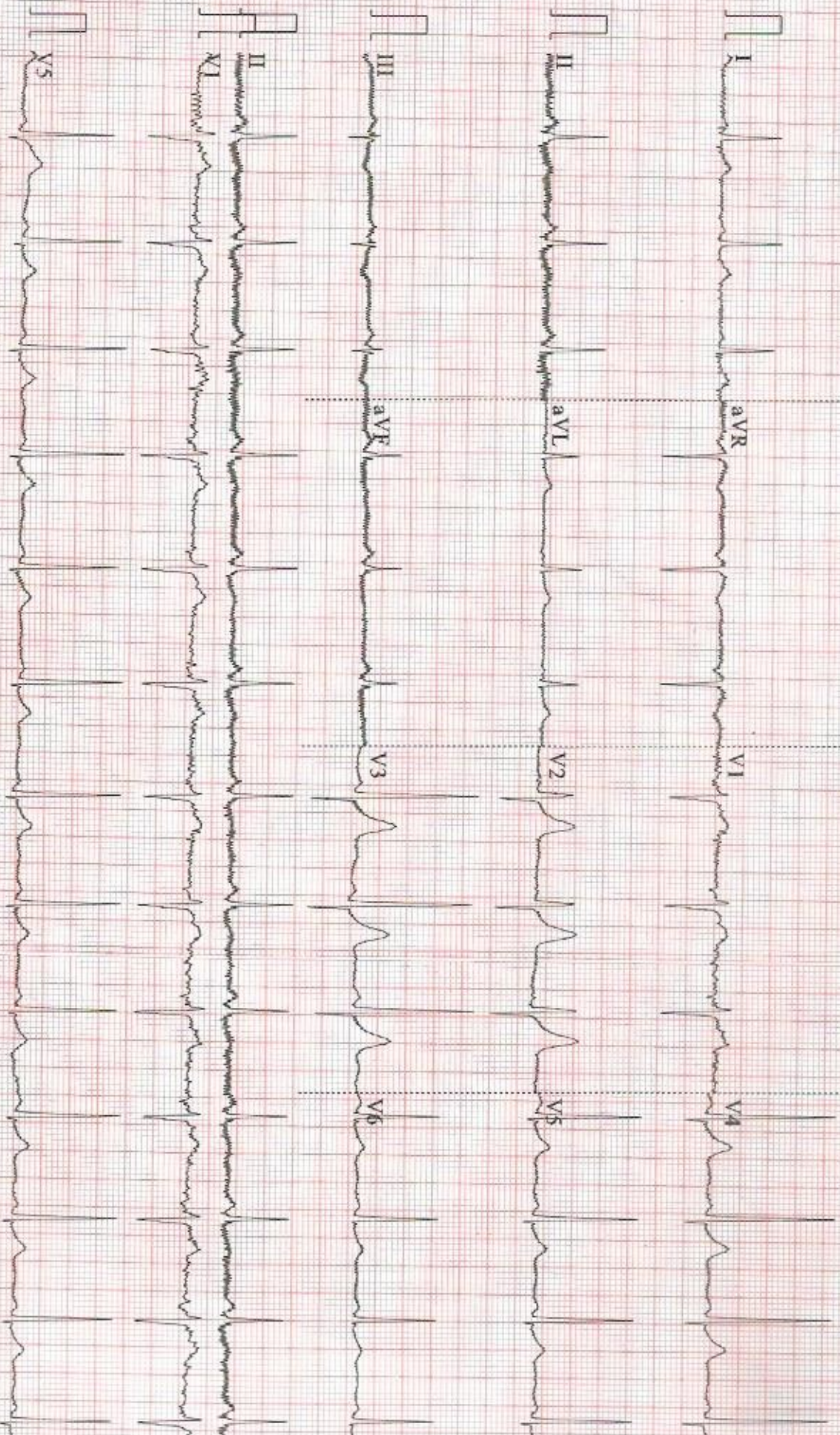

0.67-100Hz AC50 2.5mm/s 10mm/mV 4*2.5s-3r 77

SE-1200Express V2.21 Glasgow V28.6.0 Radical Hospital

20.383

DEPARTMENT OF RADIOLOGY & IMAGING

ID. No. : 24030287 Receive: 11/03/2024 Print: 11/03/2024
Patient's Name : MD SHEHAB SHARAR
Age : 18 YRS Sex : M
Refd. by : Dr. Mir Md. Raihan MBBS, (DU), CCD (BIRDEM), PGT (Eye), DFM

X-RAY OF CHEST (DIGITAL)

Diaphragm : Both hemidiaphragm are normal in position.
C-P angles are clear.

Heart : Normal in T.D.

Lung : Lung fields are clear.

Bony thorax : Reveals no abnormality.

Comments : Normal chest skiagram.


Prof. Dr. Md. Mojibor Rahman
MBBS, DMRD (Radiology & Imaging)
Head of the Department (Radiology & Imaging)
Sylhet Women's Medical College Hospital