

Date: 11.03.2024**ADD ROLL: 04973****TO WHOM IT MAY CONCERN**

THIS IS TO CERTIFY THAT HE **MR MD SHAHED ABRAR**, AGE-20 YRS, CAME FOR MEDICAL CHECK-UP FROM WESTERN MARITIME ACADEMY (WMA). ON PHYSICAL EXAMINATION AND SOME RELEVANT INVESTIGATIONS HE IS PHYSICALLY AND MENTALLY FIT TO CONTINUE HIS ACADEMIC LIFE.

THIS IS FOR YOUR KIND INFORMATION AND TAKE NECESSARY ACTION PLEASE.

**Dr. Mir Md. Raihan**

MBBS, (DU) DFM, CCD (Birdem), PGT (Ophth)

Reg- A55144 BGD-016 (MMC)

DG Shipping Bangladesh Approved**Malaysian Medical Council Approved**

General Physician

Radical Hospitals Limited

ID NO : 24030286

Patient's Name : MD.SHAHED ABRAR

Ref. By : DR.MIR MD.RAIHAN MBBS,(DU),CCD(BIRDEM),PGT(EYE),DFM--04973

Specimen : Blood

Date : 11/03/2024

Age : 20Y2M9D

Sex : Male

(Relevant estimations were carried out by KT-44 Haematology Analyzer with checked manually)

HAEMATOLOGY REPORT

Parameter	Results	Reference Values	Histogram
Haemoglobin(Hb)	16.1	g/dl	M:12-16, F:10-14.0 g/dl
ESR(Westergren)	04	mm/1st hr	M:0-10, F:0-20 mm/1st hr
TOTAL WBC COUNT	12,800	/cumm	4,000 - 11,000 /cumm
DIFFERENTIAL COUNT			
Neutrophils	72	%	(40 - 75)%
Lymphocytes	20	%	(20-45)%
Monocytes	05	%	(2-10)%
Eosinophils	03	%	(1-6)%
Basophil	00	%	0-1 %
TOTAL CIR. EOSINOPHIL COUNT	384	/cumm	40 - 450 /cumm
TOTAL PLATELET COUNT(PC)	182,000	/cumm	1,50,000-4,50,000 /cumm
MPV	15.3	fL	7.0 -11.0 fL
PDW-CV	17.8	%	10 - 18 %
PCT	0.23	%	0.10 - 0.28
P-LCR	59.6	%	9.00 - 45.00%
P-LCC	90	x10 ³ /uL	13 - 129 x10 ³ /uL
RBC COUNT	5.86	m/uL	M: 4.5-6.5, F: 3.8-5.8 m/uL
HCT/PCV	54.0	%	M: 40-54%, F: 37-47%
MCV	92.1	fL	76-94 fL
MCH	27.5	pg	27-32 pg
MCHC	29.9	g/dL	29-34 g/dL
RDW SD	56	fL	30.0-57.0 fL
RDW CV	18.6	%	10-16%



Checked By:
Medical Technologist.
Radical Hospital Ltd.
Uttara,Dhaka.

Dr. Sumaiya Khatun
MBBS,MD (Gold Medilist) (BSMMU)
Associate Professor
Dept.Of Microbiology
East West Medical College & Hospital.

Bill No	DIA24030286	Received Date	11/03/2024
Patient's Name	MD SHAHED ABRAR		
Patient's Age	20Y 2M 9D	Patient's Sex	Male
Ref. by	Dr. Mir Md. Raihan MBBS,(DU),CCD(BIRDEM),PGT(Eye),DFM	CDC NO	04973
Sample	BLOOD		

BIOCHEMISTRY REPORT

Test Name	Result	Reference Range
Random Blood Sugar (RBS)	5.5 mmol/l	4.2 – 6.4 mmol/l

REMARKS (IF ANY)

IN VIEW OF THE LIVER FUNCTION TEST RESULT, HIS BLOOD IS FREE FROM TOXIC EFFECT OF CHEMICALS.

Checked By

Medical Technologist
Radical Hospitals Ltd.

Dr. Sumaiya Khatun
MBBS, MD (Microbiology)
Associate Professor
Dept. of Microbiology
East West Medical College and Hospital

Bill No	DIA24030286	Received Date	11/03/2024
Patient's Name	MD SHAHED ABRAR		
Patient's Age	20Y 2M 9D	Patient's Sex	Male
Ref. by	Dr. Mir Md. Raihan MBBS,(DU),CCD(BIRDEM),PGT(Eye),DFM	CDC NO	04973
Sample	BLOOD		

SEROLOGICAL REPORT

Test Name	Result
HIV 1 & 2 (Method : (ICT)	Negative
HBsAg (Method : (ICT)	Negative
VDRL Test	Non-reactive

Checked By

Medical Technologist
Radical Hospitals Ltd.

Dr. Sumaiya Khatun
MBBS, MD (Microbiology)
Associate Professor
Dept. of Microbiology
East West Medical College and Hospital

Bill No	DIA24030286	Received Date	11/03/2024
Patient's Name	MD SHAHED ABRAR		
Patient's Age	20Y 2M 9D	Patient's Sex	Male
Ref. by	Dr. Mir Md. Raihan MBBS,(DU),CCD(BIRDEM),PGT(Eye),DFM	CDC NO	04973
Sample	URINE		

URINE ROUTINE EXAMINATION

PHYSICAL EXAMINATIONMICROSCOPIC EXAMINATION

Quantity	Sufficient	CELLS / HPF	
Color	Straw	R B C	Nil
Appearance	Clear	Pus Cells	1-2/HPF
Sediment	Nil	Epithelial	0-1/HPF

CHEMICAL EXAMINATIONCASTS / LPF

Reaction	Acidic	R B C	Nil
Albumin	NIL	W B C	Nil
Sugar	NIL	Epithelial	Nil
Ex.Phosphate	Nil	Granular	Nil
		Hyaline	Nil

ON REQUESTCRYSTALS & OTHERS

Bile Salt	Not Done	Urates	Nil
Bile Pigment	Not Done	Uric Acid	Nil
Ketones	Not Done	Calcium oxalate	Nil
Urobilinogen	Not Done	Amor. Phos	Nil
B.J. Protein	Not Done	Hippurate crystal	NIL

Checked By

Medical Technologis
Radical Hospitals Ltd.

Dr. Sumaiya 

MBBS, MD (Microbiology)
Associate Professor
Dept. of Microbiology
East West Medical College and Hospital



Bill No	DIA24030286	Received Date	11/03/2024
Patient's Name	MD SHAHED ABRAR		
Patient's Age	20Y 2M 9D	Patient's Sex	Male
Ref. by	Dr. Mir Md. Raihan MBBS,(DU),CCD(BIRDEM),PGT(Eye),DFM	CDC NO	04973
Sample	URINE		

DRUG ABUSE TEST

METHOD: Immunochromatographic Assay (Rapid one Step Test)

Test Name	Result
-----------	--------

Drug Level of Urine

Cocaine	Negative
Morphine	Negative
Marijuana	Negative
Barbiturates	Negative
Amphetamines	Negative
Phencyclidine	Negative
Alcohol	Negative
Benzodiazepines	Negative
Methadone	Negative
Propoxyphene	Negative

Checked By

Medical Technologis
Radical Hospitals Ltd.

Dr. Sumaiya Khatun
MBBS, MD (Microbiology)
Associate Professor
Dept. of Microbiology
East West Medical College and Hospital

DEPARTMENT OF RADIOLOGY & IMAGING

ID. No. : 24030286 Receive: 11/03/2024 Print: 11/03/2024
Patient's Name : MD SHAHED ABRAR
Age : 20 YRS Sex : M
Refd. by : Dr. Mir Md. Raihan MBBS,(DU),CCD(BIRDEM),PGT(Eye),DFM

X-RAY OF CHEST (DIGITAL)

Diaphragm : Both hemidiaphragm are normal in position.
C-P angles are clear.

Heart : Normal in T.D.

Lung : Lung fields are clear.

Bony thorax : Reveals no abnormality.

Comments : Normal chest skiagram.

Prof. Dr. Md. Mojibor Rahman
MBBS, DMRD (Radiology & Imaging)
Head of the Department (Radiology & Imaging)
Sylhet Women's Medical College Hospital

ID: 24020576
Male 20 Years

11-03-2024 19:22:31
HR : 78 bpm
P : 106 ms
PR : 124 ms
QRS : 80 ms
QT/QTc : 346/395 ms
P/QRS/T : 41/63/29 °
RV5/SV1 : 2.015/0.941 mV

Diagnosis Information:
Sinus rhythm
Normal ECG

Report Confirmed by:



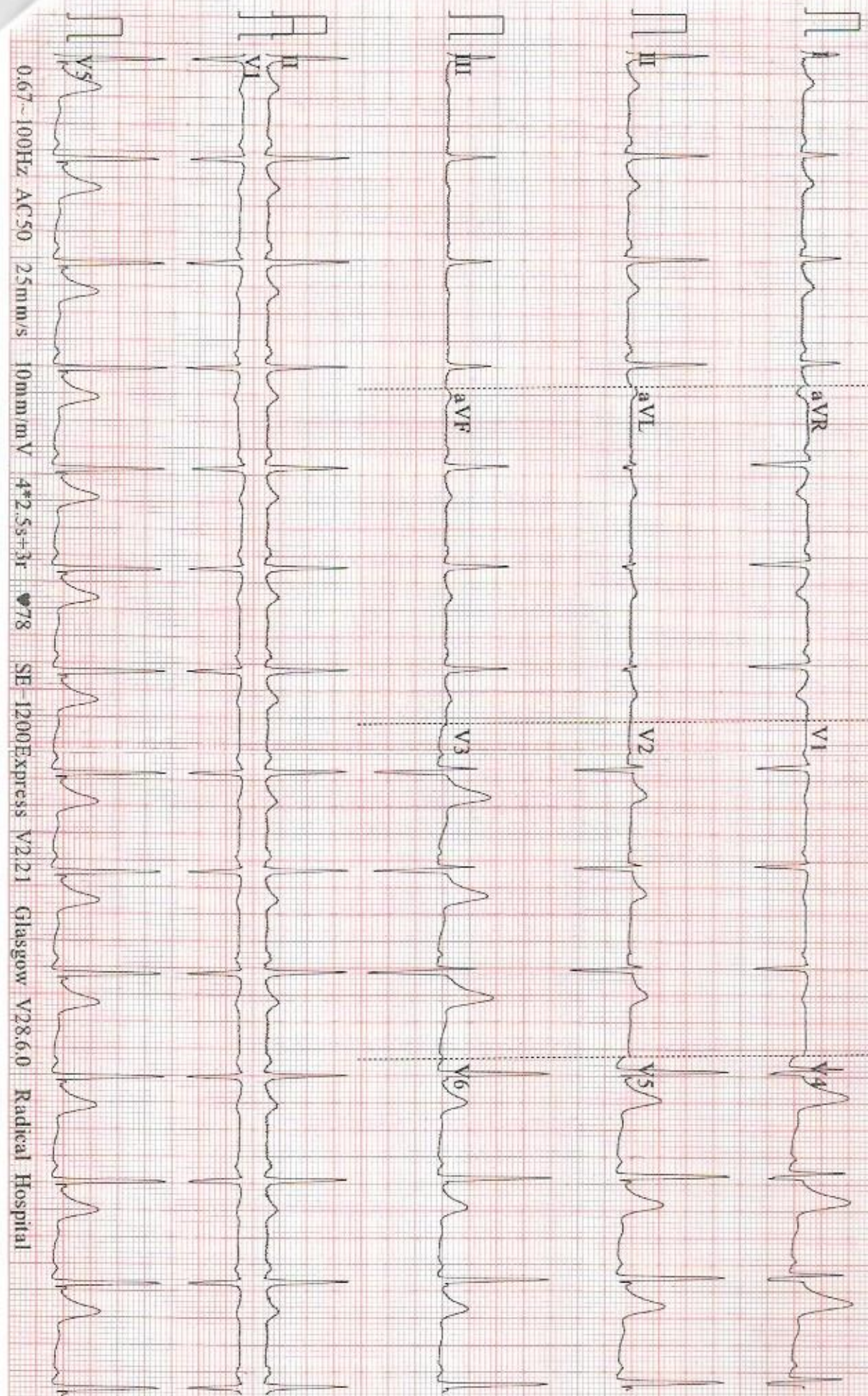

DEPARTMENT OF RADIOLOGY & IMAGING

ID. No. : 24030286 Receive: Print: 11/03/2024
Patient's Name : MD SHAHED ABRAR
Age : 20 YRS Sex : M
Refd. by : Dr. Mir Md. Raihan MBBS,(DU),CCD(BIRDEM),PGT(Eye),DFM

ELECTROCARDIOGRAM (E.C.G) REPORT

Rate : 78 b/min
Rhythm : Regular
P-Wave : Normal
P-R Interval : Normal
QRS Complex : Normal
ST. Segment : Is electric
T. Wave : Normal

Impression : Findings are within normal limit.



Dr. Debashish Paul
MBBS, MD (Cardiology)
Associate Professor
Department of Cardiology
Sylhet Women's Medical College Hospital

This report has been electronically signed

Page 1 of 1