

Date: 09.03.2024

TO WHOM IT MAY CONCERN

THIS IS TO CERTIFY THAT HE **MR. MD SUJON MIA**, CAME FOR MEDICAL CHECK-UP. ON PHYSICAL EXAMINATION AND SOME RELEVANT INVESTIGATIONS HE IS PHYSICALLY AND MENTALLY FIT TO CONTINUE HIS ACADEMIC LIFE.

THIS IS FOR YOUR KIND INFORMATION AND TAKE NECESSARY ACTION PLEASE.



Dr. Mir Md. Raihan

MBBS, (DU) DFM, CCD (Birdem), PGT (Ophth)

Reg- A55144 BGD-016 (MMC)

DG Shipping Bangladesh Approved

Malaysian Medical Council Approved

General Physician

Radical Hospitals Limited



ID NO : 24030210

Patient's Name : MD.SUJON MIA

Ref. By : Dr. Mir Md. Raihan MBBS,(DU),CCD(BIRDEM),PGT(Eye),DMF

Specimen : Blood

Date : 09/03/2024

Age : 19Y 8M 28D

Sex : Male

(Relevant estimations were carried out by KT-44 Haematology Analyzer with checked manually)

HAEMATOLOGY REPORT

Parameter	Results	Reference Values	Histogram
Haemoglobin(Hb)	16.6	g/dl	M:12-16, F:10-14.0 g/dl
ESR(Westergren)	05	mm/1st hr	M:0-10, F:0-20 mm/1st hr
TOTAL WBC COUNT	8,700	/cumm	4,000 - 11,000 /cumm
DIFFERENTIAL COUNT			  WBC CURVE
Neutrophils	78	%	(40 - 75)%
Lymphocytes	16	%	(20-45)%
Monocytes	04	%	(2-10)%
Eosinophils	02	%	(1-6)%
Basophil	00	%	0-1 %
TOTAL CIR. EOSIONOPHIL COUNT	174	/cumm	40 - 450 /cumm
TOTAL PLATELET COUNT(PC)	209,000	/cumm	1,50,000-4,50,000 /cumm
MPV	11.3	fL	7.0 -11.0 fL
PDW-CV	16.6	%	10 - 18 %
PCT	0.24	%	0.10 - 0.28
P-LCR	36.5	%	9.00 - 45.00%
P-LCC	76	x10 ³ /uL	13 - 129 x10 ³ /uL
RBC COUNT			  PLT CURVE
HCT/PCV	51.9	%	M: 4.5-6.5, F: 3.8-5.8 m/ul
MCV	93	fL	M: 40-54%, F: 37-47%
MCH	29.7	pg	27-32 pg
MCHC	31.9	g/dL	29-34 g/dL
RDW SD	46	fL	30.0-57.0 fL
RDW CV	14.8	%	10-16%
			  RBC CURVE

Checked By: 

Medical Technologist
Radical Hospital Ltd
Uttara, Dhaka.

Dr. Sumaiya Khatun
MBBS, MD (Gold Medilist) (BSMMU)
Associate Professor
Dept. Of Microbiology
East West Medical College & Hospital.



Bill No	DIA24030210	Received Date	09/03/2024
Patient's Name	MD SUJON MIA		
Patient's Age	19Y 8M 28D	Patient's Sex	Male
Ref. by	Dr. Mir Md. Raihan MBBS,(DU),CCD(BIRDEM),PGT(Eye),DFM		
Sample	BLOOD		

BIOCHEMISTRY REPORT

Test Name	Result	Reference Range
Random Blood Sugar (RBS)	4.7 mmol/l	4.2 – 6.4 mmol/l
Liver Function Test		
Serum Bilirubin (Total)	0.53 mg/dl	0.2 - 1.1 mg/dl
Serum ALT (SGPT)	22 U/L	Up to 40 U/L
Serum AST (SGOT)	19 U/L	Up to 37 U/L
Serum Alkaline Phosphatase	135 U/L	98 - 279 U/L

REMARKS (IF ANY)

IN VIEW OF THE LIVER FUNCTION TEST RESULT, HIS BLOOD IS FREE FROM TOXIC EFFECT OF CHEMICALS.

Checked By

Medical Technologist
Radical Hospitals Ltd.


Dr. Sumaiya Khatun
MBBS, MD (Microbiology)
Associate Professor
Dept. of Microbiology
East West Medical College and Hospital

Bill No	DIA24030210	Received Date	09/03/2024
Patient's Name	MD SUJON MIA		
Patient's Age	19Y 8M 28D	Patient's Sex	Male
Ref. by	Dr. Mir Md. Raihan MBBS,(DU),CCD(BIRDEM),PGT(Eye),DFM		
Sample	BLOOD		

SEROLOGICAL REPORT

HBsAg (Method : (ICT)	Negative
-----------------------	----------

RADICAL

Checked By

Medical Technologis
Radical Hospitals Ltd.

Dr. Sunaiya Khatun
MBBS, MD (Microbiology)
Associate Professor
Dept. of Microbiology

East West Medical College and Hospital

Bill No	DIA24030210	Received Date	09/03/2024
Patient's Name	MD SUJON MIA		
Patient's Age	19Y 8M 28D	Patient's Sex	Male
Ref. by	Dr. Mir Md. Raihan MBBS,(DU),CCD(BIRDEM),PGT(Eye),DFM		
Sample	URINE		

URINE ROUTINE EXAMINATION

PHYSICAL EXAMINATIONMICROSCOPIC EXAMINATION

Quantity	Sufficient	CELLS / HPF	
Color	Straw	RBC	Nil
Appearance	Clear	Pus Cells	0-1/HPF
Sediment	Nil	Epithelial	0-1/HPF

CHEMICAL EXAMINATION CASTS / LPE

Reaction	Acidic	RBC	Nil
Albumin	Nil	WBC	Nil
Sugar	Nil	Epithelial	Nil
Ex.Phosphate	Nil	Granular	Nil
		Hyaline	Nil

ON REQUESTCRYSTALS & OTHERS

Bile Salt	Not Done	Urates	Nil
Bile Pigment	Not Done	Uric Acid	Nil
Ketones	Not Done	Calcium oxalate	Nil
Urobilinogen	Not Done	Amor. Phos	Nil
B.J. Protein	Not Done	Hippurate crystal	Nil

Checked By

Medical Technologist
Radical Hospital Ltd.

Dr. Sumaiya Khatun

MBBS, MD (Microbiology)

Associate Professor

Dept. of Microbiology

East West Medical College and Hospital.

Bill No	DIA24030210	Received Date	09/03/2024
Patient's Name	MD SUJON MIA		
Patient's Age	19Y 8M 28D	Patient's Sex	Male
Ref. by	Dr. Mir Md. Raihan MBBS,(DU),CCD(BIRDEM),PGT(Eye),DFM		
Sample	URINE		

DRUG ABUSE TEST

METHOD: Immunochromato graphic Assay (Rapid one Step Test)

Test Name	Result
Drug Level of Urine	
Cocaine	Negative
Morphine	Negative
Marijuana	Negative
Barbiturates	Negative
Amphetamines	Negative
Phencyclidine	Negative
Alcohol	Negative
Benzodiazepines	Negative
Methadone	Negative
Propoxyphene	Negative

Checked By

Medical Technologist.
Radical Hospital Ltd.

Dr. Sunaiya Khatun
MBBS, MD (Microbiology)

Associate Professor
Dept. of Microbiology
East West Medical College and Hospital.

DEPARTMENT OF RADIOLOGY & IMAGING

ID. No. : 24030210 Receive: Print: 09/03/2024
Patient's Name : MD SUJON MIA
Age : 19 YRS Sex : M
Refd. by : Dr. Mir Md. Raihan MBBS,(DU),CCD(BIRDEM),PGT(Eye),DFM

ELECTROCARDIOGRAM (E.C.G) REPORT

Rate : 72 b/min
Rhythm : Regular
P-Wave : Normal
P-R Interval : Normal
QRS Complex : Normal
ST. Segment : Is electric
T. Wave : Normal
Impression : Findings are within normal limit.


Dr. Debashish Paul
MBBS, MD (Cardiology)
Associate Professor
Department of Cardiology
Sylhet Women's Medical College Hospital

This report has been electronically signed

Page 1 of 1

AD: 24029-76
 Md. Sultain Raza
 Male 40 yrs

Lead	P	PR	QRS	QT/QTc	P/QRS/T	RV5/SV1
Duration	120 ms	120 ms	100 ms	364/399 ms	85/85/52 °	1.6/3.0/4.75 mV

Diagnosis Information:
 Sinus arrhythmia
 Normal ECG

Report Confirmed by:



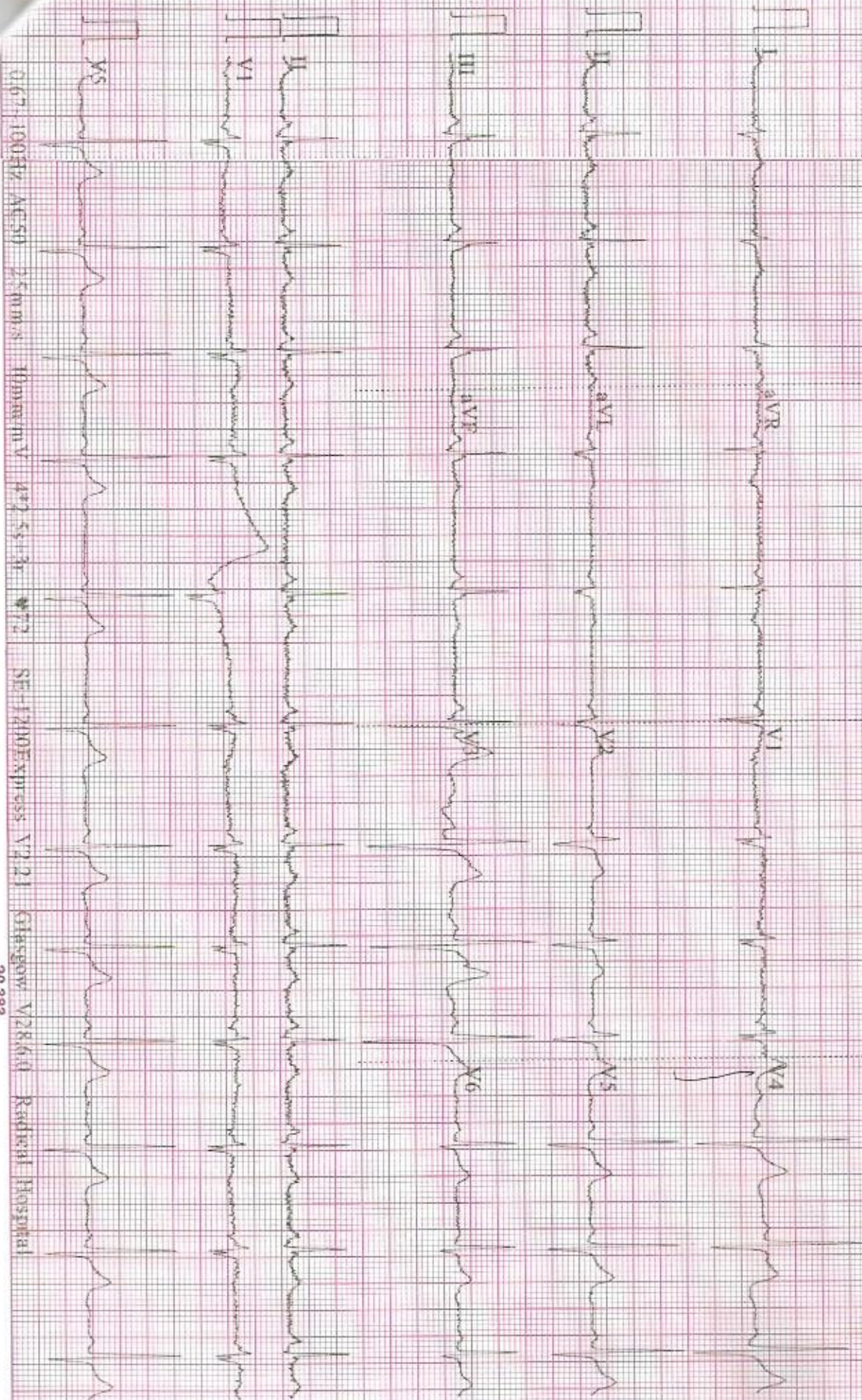

0.67-100Hz AC50 25mm/s 10mm/mV 4*2.5s 3p #72 SE-1210Express V12.1 Glasgow V2860 Radical Hospital

20.383

DEPARTMENT OF RADIOLOGY & IMAGING

ID. No. : 24030210 Receive: 09/03/2024 Print: 09/03/2024
Patient's Name : MD SUJON MIA
Age : 19 Yrs Sex : M
Refd. by : Dr. Mir Md. Raihan MBBS, (DU), CCD(BIRDEM), PGT(Eye), DFM

X-RAY OF CHEST (DIGITAL)

Diaphragm : Both hemidiaphragm are normal in position.
C-P angles are clear.

Heart : Normal in T.D.

Lung : Lung fields are clear.

Bony thorax : Reveals no abnormality.

Comments : Normal chest skiagram.



Prof. Dr. Md. Mojibor Rahman
MBBS, DMRD (Radiology & Imaging)
Head of the Department (Radiology & Imaging)
Sylhet Women's Medical College Hospital

AUDIOLOGICAL REPORT

Patient Name : MD SUJON MIA

09/03/2024

Age : 19 YRS

Address : RHL, UTTARA

Referred By : Dr. Mir Md. Raihan , MBBS,(DU), DFM



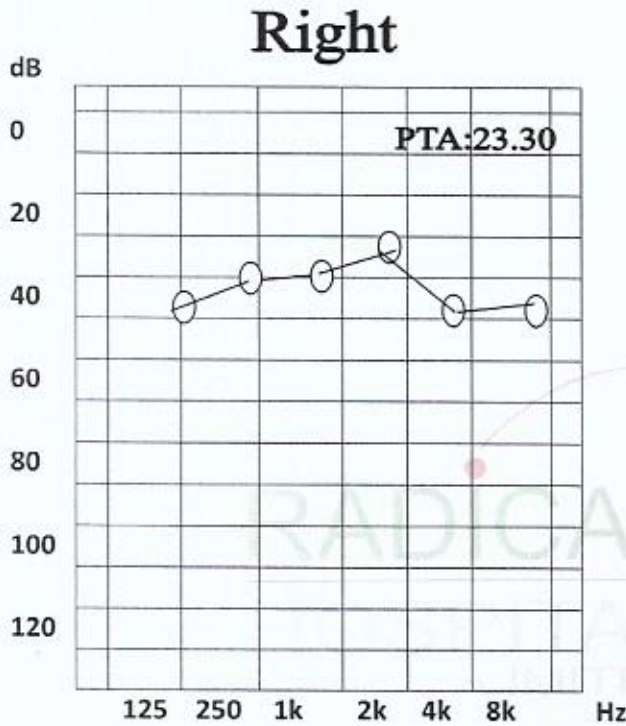

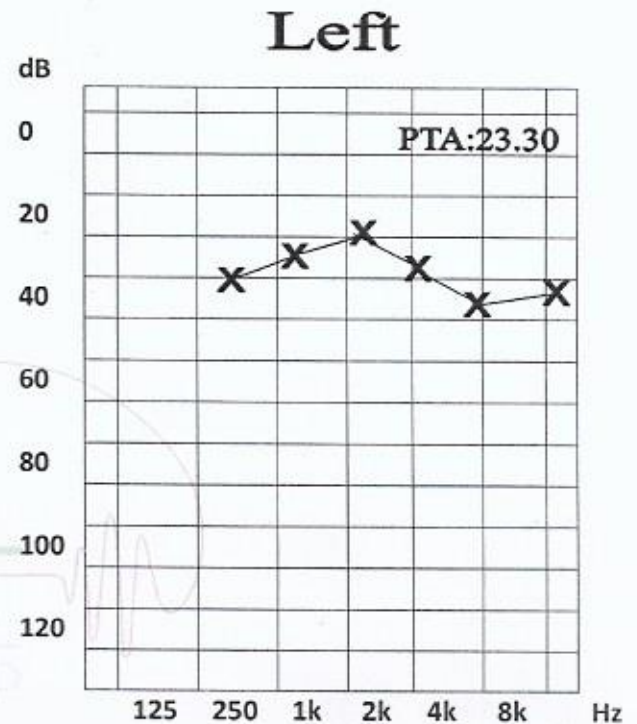

0-25= Normal Hearing.
26-40= Mild Hearing Loss.
41-55= Moderate Hearing Loss.
56-70= Moderately Severe Hearing Loss.
71-90= Severe Hearing Loss.
91-120= Profound Hearing Loss.

	Right Ear	Left Ear
Air Unmasking OX		
Bone Unmasking		
Air Masking OX		
Bone Masking ΔΔ		

Remark's:-

Right Ear: Normal Hearing.

Left Ear: Normal Hearing.

Date: 09/03/2024

EYE EXAMINATION REPORT

NAME:	MD SUJON MIA
AGE:	19 YRS

VISUAL ACUITY:

RIGHT

LEFT

UNAIDED

6/6

6/6

AIDED

COLOUR VISION: NORMAL / ~~BLIND~~OPINION : ~~UNFIT~~ / FIT FOR EMPLOYMENT ON BOARD

Dr. Mir Md. Raihan
MBBS, PGT (Ophthalmology)
Assistant Registrar (EX)
East west Medical College & Hospital