

Date: 22.03.2024

ADD ROLL: 01209

TO WHOM IT MAY CONCERN

THIS IS TO CERTIFY THAT HE **MR. MOHAMMAD OSMAN SHARIF**, AGE-20 YRS, CAME FOR MEDICAL CHECK-UP FROM MAS MARINE ACADEMY ON PHYSICAL EXAMINATION AND SOME RELEVANT INVESTIGATIONS HE IS PHYSICALLY AND MENTALLY FIT TO CONTINUE HIS ACADEMIC LIFE.

THIS IS FOR YOUR KIND INFORMATION AND TAKE NECESSARY ACTION PLEASE.



Dr. Mir Md. Raihan

MBBS, (DU) DFM, CCD (Birdem), PGT (Ophth)

Reg- A55144 BGD-016 (MMC)

DG Shipping Bangladesh Approved

Malaysian Medical Council Approved

General Physician

ID NO : 24030571

Patient's Name : MOHAMMAD OSMAN SHARIF

Ref. By : DR.MIR MD.RAIHAN MBBS,(DU),CCD(BIRDEM),PGT(EYE),DFM-01209

Specimen : Blood

Date : 22/03/2024

Age : 20Y1M22D

Sex : Male

(Relevant estimations were carried out by KT-44 Haematology Analyzer with checked manually)

HAEMATOLOGY REPORT

Parameter	Results		Reference Values	Histogram
Haemoglobin(Hb)	17.6	g/dl	M:12-16, F:10-14.0 g/dl	
ESR(Westergren)	05	mm/1st hr	M:0-10, F:0-20 mm/1st hr	
TOTAL WBC COUNT	7,400	/cumm	4,000 - 11,000 /cumm	
<u>DIFFERENTIAL COUNT</u>				
Neutrophils	48	%	(40 - 75)%	
Lymphocytes	45	%	(20-45)%	
Monocytes	04	%	(2-10)%	
Eosinophils	03	%	(1-6)%	
Basophil	00	%	0-1 %	
TOTAL CIR. EOSIONOPHIL COUNT	222	/cumm	40 - 450 /cumm	
TOTAL PLATELET COUNT(PC)	252,000	/cumm	1,50,000-4,50,000 /cumm	
MPV	13.3	fL	7.0 - 11.0 fL	
PDW-CV	17.4	%	10 - 18 %	
PCT	0.34	%	0.10 - 0.28	
P-LCR	47.1	%	9.00 - 45.00%	
P-LCC	118	x10 ³ /uL	13 - 129 x10 ³ /uL	
RBC COUNT				
HCT/PCV	6.32	m/ul	M: 4.5-6.5, F: 3.8-5.8 m/ul	
MCV	56.8	%	M: 40-54%, F: 37-47%	
MCH	89.8	fL	76-94 fL	
MCHC	27.9	pg	27-32 pg	
RDW SD	31	q/dL	29-34 g/dL	
RDW CV	46	fL	30.0-57.0 fL	
	15.8	%	10-16%	

Checked By.....
Medical Technologist.
Radical Hospital Ltd.
Uttara,Dhaka.

Dr. S.M.Shariar Rizvi
MBBS,MD(BSMMU)
Consultant
Dept.Of Microbiology
Radical Hospital Ltd.

Bill No	DIA24030571	Received Date	22/03/2024
Patient's Name	MOHAMMAD OSMAN SHARIF		
Patient's Age	20Y 1M 22D	Patient's Sex	Male
Ref. by	Dr. Mir Md. Raihan MBBS,(DU),CCD(BIRDEM),PGT(Eye),DFM	CDC NO	01209
Sample	BLOOD		

BIOCHEMISTRY REPORT

Test Name	Result	Reference Range
Random Blood Sugar (RBS)	4.9 mmol/l	4.2 – 6.4 mmol/l

REMARKS (IF ANY)

IN VIEW OF THE LIVER FUNCTION TEST RESULT, HIS BLOOD IS FREE FROM TOXIC EFFECT OF CHEMICALS.

Checked By

Medical Technologist.
Radical Hospital Ltd.

Dr. Sumaiya Khatun
MBBS, MD (Microbiology)
Associate Professor
Dept. of Microbiology
East West Medical College and Hospital.

Bill No	DIA24030571	Received Date	22/03/2024
Patient's Name	MOHAMMAD OSMAN SHARIF		
Patient's Age	20Y 1M 22D	Patient's Sex	Male
Ref. by	Dr. Mir Md. Raihan MBBS,(DU),CCD(BIRDEM),PGT(Eye),DFM	CDC NO	01209
Sample	BLOOD		

SEROLOGICAL REPORT

<u>Test Name</u>	<u>Result</u>
HIV 1 & 2 (Method : (ICT)	Negative
HBsAg (Method : (ICT)	Negative
VDRL Test	Non-reactive

Checked By

Medical Technologists
Radical Hospitals Ltd.

Dr. Sumaiya Khatun
MBBS, MD (Microbiology)
Associate Professor
Dept. of Microbiology
East West Medical College and Hospital

Bill No	DIA24030571	Received Date	22/03/2024
Patient's Name	MOHAMMAD OSMAN SHARIF		
Patient's Age	20Y 1M 22D	Patient's Sex	Male
Ref. by	Dr. Mir Md. Raihan MBBS,(DU),CCD(BIRDEM),PGT(Eye),DFM	CDC NO	01209
Sample	URINE		

URINE ROUTINE EXAMINATION

PHYSICAL EXAMINATIONMICROSCOPIC EXAMINATION

Quantity	Sufficient	CELLS / HPF	
Color	Straw	RBC	Nil
Appearance	Clear	Pus Cells	1-2/HPF
Sediment	Nil	Epithelial	0-1/HPF

CHEMICAL EXAMINATION CASTS / LPF

Reaction	Acidic	RBC	Nil
Albumin	Nil	WBC	Nil
Sugar	Nil	Epithelial	Nil
Ex.Phosphate	Nil	Granular	Nil
		Hyaline	Nil

ON REQUESTCRYSTALS & OTHERS

Bile Salt	Not Done	Urates	Nil
Bile Pigment	Not Done	Uric Acid	Nil
Ketones	Not Done	Calcium oxalate	Nil
Urobilinogen	Not Done	Amor. Phos	Nil
B.J. Protein	Not Done	Hippurate crystal	Nil

Checked By

Medical Technologist.
Radical Hospital Ltd.

Dr. Sumaiya Khatun
MBBS, MD (Microbiology)
Associate Professor
Dept. of Microbiology
East West Medical College and Hospital.

Bill No	DIA24030571	Received Date	22/03/2024
Patient's Name	MOHAMMAD OSMAN SHARIF		
Patient's Age	20Y 1M 22D	Patient's Sex	Male
Ref. by	Dr. Mir Md. Raihan MBBS,(DU),CCD(BIRDEM),PGT(Eye),DFM	CDC NO	01209
Sample	URINE		

DRUG ABUSE TEST

METHOD: Immunochromato graphic Assay (Rapid one Step Test)

Test Name	Result
-----------	--------

Drug Level of Urine

Cocaine	Negative
Morphine	Negative
Marijuana	Negative
Barbiturates	Negative
Amphetamines	Negative
Phencyclidine	Negative
Alcohol	Negative
Benzodiazepines	Negative
Methadone	Negative
Propoxyphene	Negative

Checked By 

Medical Technologist.
Radical Hospital Ltd.


Dr. Sumaiya Khatun
MBBS, MD (Microbiology)
Associate Professor
Dept. of Microbiology
East West Medical College and Hospital.

DEPARTMENT OF RADIOLOGY & IMAGING

ID. No. : 24030571 Receive: Print: 22/03/2024
Patient's Name : **MOHAMMAD OSMAN SHARIF**
Age : 20 YRS Sex : M
Refd. by : Dr. Mir Md. Raihan MBBS,(DU),CCD(BIRDEM),PGT(Eye),DFM

ELECTROCARDIOGRAM (E.C.G) REPORT

Rate : 60 b/min
Rhythm : Regular
P-Wave : Normal
P-R Interval : Normal
QRS Complex : Normal
ST. Segment : Is electric
T. Wave : Normal

Impression : Findings are within normal limit.


Dr. Debashish Paul
MBBS, MD (Cardiology)
Associate Professor
Department of Cardiology
Sylhet Women's Medical College Hospital

This report has been electronically signed

Page 1 of 1

ID: 24020577

22-03-2024 11:46:48

Prathama Sharma
Malabo, Years *Sharma*

HR	: 60	bpm
P	: 100	ms
PR	: 160	ms
QRS	: 104	ms
QT/QTc	: 398/398	ms
PQRST	: 62/72/38	°
RV5/SVI	: 1.584/0.596	mV

Diagnosis Information:
Sinus rhythm
Normal ECG

Report Confirmed by:



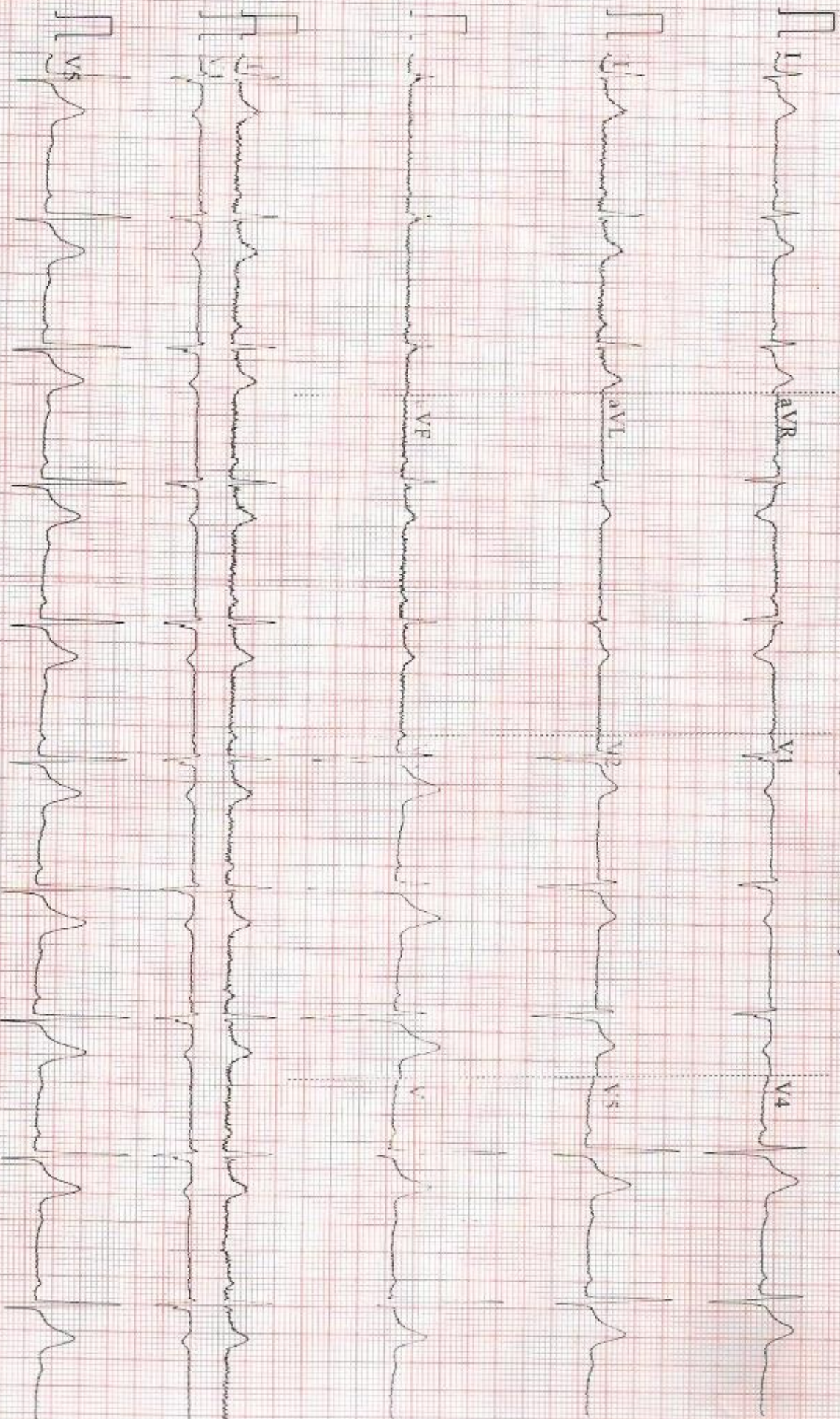

DEPARTMENT OF RADIOLOGY & IMAGING

Id No. : 24030571

Print : 22/03/24 07:26 PM

Name : Mohammad Osman Sharif

Age : 20Y 0M 0D

Sex :

Male

Refd. by : Dr. Mir Md. Raihan MBBS,(DU),CCD(BIRDEM),PGT(Eye),DFM

X-RAY OF CHEST P/A (DIGITAL)

Trachea : Central in position.

Diaphragm : Both hemidiaphragm are normal in position.
C-P angles are clear.

Heart : Normal in T.D.

Lung : Lung fields are clear.

Bony thorax : Reveals no abnormality.

Comments : **Normal chest skiagram.**

N. Zahan

Dr. Nusrat Zahan

MBBS, MD(Radiology and Imaging)

Consultant Radiologist

BMDC Reg No : A-46271