

DATE: 23.03.2024

ADD ROLL: 01071

TO WHOM IT MAY CONCERN

THIS IS TO CERTIFY THAT HE **MR. AL ZADID BIN ALAM**, AGE-19 YRS, CAME FOR MEDICAL CHECK-UP FROM INTERNATIONAL MARITIME ACADEMY (IMA). ON PHYSICAL EXAMINATION AND SOME RELEVANT INVESTIGATIONS HE IS PHYSICALLY AND MENTALLY FIT TO CONTINUE HIS ACADEMIC LIFE.

THIS IS FOR YOUR KIND INFORMATION AND TAKE NECESSARY ACTION PLEASE.



Dr. Mir Md. Raihan

MBBS, (DU) DFM, CCD (Birdem), PGT (Ophth)

Reg- A55144 BGD-016 (MMC)

DG Shipping Bangladesh Approved

Malaysian Medical Council Approved

General Physician

Radical Hospitals Limited

ID NO : 24030578

Patient's Name : AL ZADID BIN ALAM

Ref. By : DR.MIR MD.RAIHAN MBBS,(DU),CCD(BIRDEM),PGT(EYE),DFM-01071

Specimen : Blood

Date : 22/03/2024

Age : 18Y11M20D

Sex : Male

(Relevant estimations were carried out by KT-44 Haematology Analyzer with checked manually)

HAEMATOLOGY REPORT

Parameter	Results	Reference Values	Histogram
Haemoglobin(Hb)	14.7	g/dl	M:12-16, F:10-14.0 g/dl
ESR(Westergren)	08	mm/1st hr	M:0-10, F:0-20 mm/1st hr
TOTAL WBC COUNT	6,400	/cumm	4,000 - 11,000 /cumm
<u>DIFFERENTIAL COUNT</u>			
Neutrophils	66	%	(40 - 75)%
Lymphocytes	26	%	(20-45)%
Monocytes	05	%	(2-10)%
Eosinophils	03	%	(1-6)%
Basophil	00	%	0-1 %
TOTAL CIR. EOSINOPHIL COUNT	192	/cumm	40 - 450 /cumm
TOTAL PLATELET COUNT(PC)	166,000	/cumm	1,50,000-4,50,000 /cumm
MPV	16.7	fL	7.0 -11.0 fL
PDW-CV	16.7	%	10 - 18 %
PCT	0.23	%	0.10 - 0.28
P-LCR	65.2	%	9.00 - 45.00%
P-LCC	88	$\times 10^3/\mu\text{L}$	13 - 129 $\times 10^3/\mu\text{L}$
RBC COUNT	5.18	m/μL	M: 4.5-6.5, F: 3.8-5.8 m/ μL
HCT/PCV	48.8	%	M: 40-54%, F: 37-47%
MCV	94.2	fL	76-94 fL
MCH	28.3	pg	27-32 pg
MCHC	30.1	g/dL	29-34 g/dL
RDW SD	64	fL	30.0-57.0 fL
RDW CV	20.5	%	10-16%



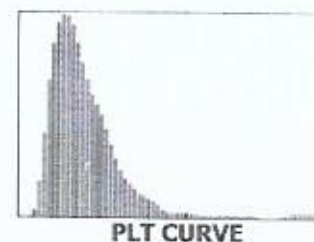

Checked By.....
Medical Technologist.
Radical Hospital Ltd.
Uttara,Dhaka.

Dr. Sumaiya Khatun
MBBS,MD (Gold Medilist) (BSMMU)
Associate Professor
Dept.Of Microbiology
East West Medical College & Hospital.

Bill No	DIA24030578	Received Date	22/03/2024
Patient's Name	AL ZADID BIN ALAM		
Patient's Age	18Y 11M 20	Patient's Sex	Male
Ref. by	Dr. Mir Md. Raihan MBBS,(DU),CCD(BIRDEM),PGT(Eye),DFM	CDC NO	01071
Sample	BLOOD		

BIOCHEMISTRY REPORT

Test Name	Result	Reference Range
Random Blood Sugar (RBS)	5.9 mmol/L	4.2 – 6.4 mmol/L
Serum Bilirubin (Total)	0.45 mg/dl	0.2 - 1.1 mg/dl
Serum Creatinine	0.65 mg/dl	0.3 - 1.3 mg/dl
Serum AST (SGOT)	18.0 U/L	Up to 37 U/L
HbA1C	4.9 %	4.0- 6.0 %

REMARKS (IF ANY)

IN VIEW OF THE LIVER FUNCTION TEST RESULT, HIS BLOOD IS FREE FROM TOXIC EFFECT OF CHEMICALS.

Checked By

Medical Technologist.
Radical Hospital Ltd.

Dr. Sumaiya Khatun
MBBS, MD (Microbiology)
Associate Professor
Dept. of Microbiology
East West Medical College and Hospital.

Bill No	DIA24030578	Received Date	22/03/2024
Patient's Name	AL ZADID BIN ALAM		
Patient's Age	18Y 11M 20	Patient's Sex	Male
Ref. by	Dr. Mir Md. Raihan MBBS,(DU),CCD(BIRDEM),PGT(Eye),DFM	CDC NO	01071
Sample	BLOOD		

SEROLOGICAL REPORT

Test Name
Result

HIV 1 & 2 (Method : (ICT)	Negative
HBsAg (Method : (ICT)	Negative
VDRL	Non-reactive
TB (Method : (ICT)	Negative


  Checked By

 Medical Technologist
 Radical Hospitals Ltd.


  Dr. Sumaiya Khatun
 MBBS, MD (Microbiology)
 Associate Professor
 Dept. of Microbiology

East West Medical College and Hospital



Bill No	DIA24030578	Received Date	22/03/2024
Patient's Name	AL ZADID BIN ALAM		
Patient's Age	18Y 11M 20	Patient's Sex	Male
Ref. by	Dr. Mir Md. Raihan MBBS,(DU),CCD(BIRDEM),PGT(Eye),DFM	CDC NO	01071
Sample	URINE		

URINE ROUTINE EXAMINATION

PHYSICAL EXAMINATIONMICROSCOPIC EXAMINATION

Quantity	Sufficient	CELLS / HPF	
Color	Straw	RBC	Nil
Appearance	Clear	Pus Cells	1-2/HPF
Sediment	Nil	Epithelial	0-1/HPF

CHEMICAL EXAMINATION CASTS / LPF

Reaction	Acidic	RBC	Nil
Albumin	Nil	WBC	Nil
Sugar	Nil	Epithelial	Nil
Ex.Phosphate	Nil	Granular	Nil
		Hyaline	Nil

ON REQUESTCRYSTALS & OTHERS

Bile Salt	Not Done	Urates	Nil
Bile Pigment	Not Done	Uric Acid	Nil
Ketones	Not Done	Calcium oxalate	Nil
Urobilinogen	Not Done	Amor. Phos	Nil
B.J. Protein	Not Done	Hippurate crystal	Nil

Checked By

Medical Technologist.
Radical Hospital Ltd.

Dr. Sumaiya Khatun
MBBS, MD (Microbiology)
Associate Professor
Dept. of Microbiology
East West Medical College and Hospital.



Bill No	DIA24030578	Received Date	22/03/2024
Patient's Name	AL ZADID BIN ALAM		
Patient's Age	18Y 11M 20	Patient's Sex	Male
Ref. by	Dr. Mir Md. Raihan MBBS,(DU),CCD(BIRDEM),PGT(Eye),DFM	CDC NO	01071
Sample	URINE		

DRUG ABUSE TEST

METHOD: Immunochromato graphic Assay (Rapid one Step Test)

Test Name	Result
-----------	--------

Drug Level of Urine

Cocaine	Negative
Morphine	Negative
Marijuana	Negative
Barbiturates	Negative
Amphetamines	Negative
Phencyclidine	Negative
Alcohol	Negative
Benzodiazepines	Negative
Methadone	Negative
Propoxyphene	Negative

Checked By 

Medical Technologist,
Radical Hospital Ltd.


Dr. Sumaiya Khatun
MBBS, MD (Microbiology)
Associate Professor
Dept. of Microbiology
East West Medical College and Hospital.

DEPARTMENT OF RADIOLOGY & IMAGING

ID. No. : 24030578 Receive: Print: 23/03/2024
Patient's Name : AL ZADID BIN ALAM
Age : 19 YRS Sex : M
Refd. by : Dr. Mir Md. Raihan MBBS,(DU),CCD(BIRDEM),PGT(Eye),DFM

ELECTROCARDIOGRAM (E.C.G) REPORT

Rate : 76 b/min

Rhythm : Regular

P-Wave : Normal

P-R Interval : Normal

QRS Complex : Normal

ST. Segment : Is electric

T. Wave : Normal

Impression : Findings are within normal limit.


Dr. Debashish Paul
MBBS, MD (Cardiology)
Associate Professor
Department of Cardiology
Sylhet Women's Medical College Hospital

This report has been electronically signed

Page 1 of 1

ID: 24020577
Male 29 Years

Dr. Zahid Bin Alam

22-03-2024 14:41:31

HR	: 76	bpm
P	: 94	ms
PR	: 136	ms
QRS	: 98	ms
QT/QTc	: 360/405	ms
P/QRS/T	: 42/33/6	°
RV5/SV1	: 1944/1119	mV

Diagnosis Information:
Sinus rhythm
rSr(V1) - probable normal variant
Normal ECG

Report Confirmed by:



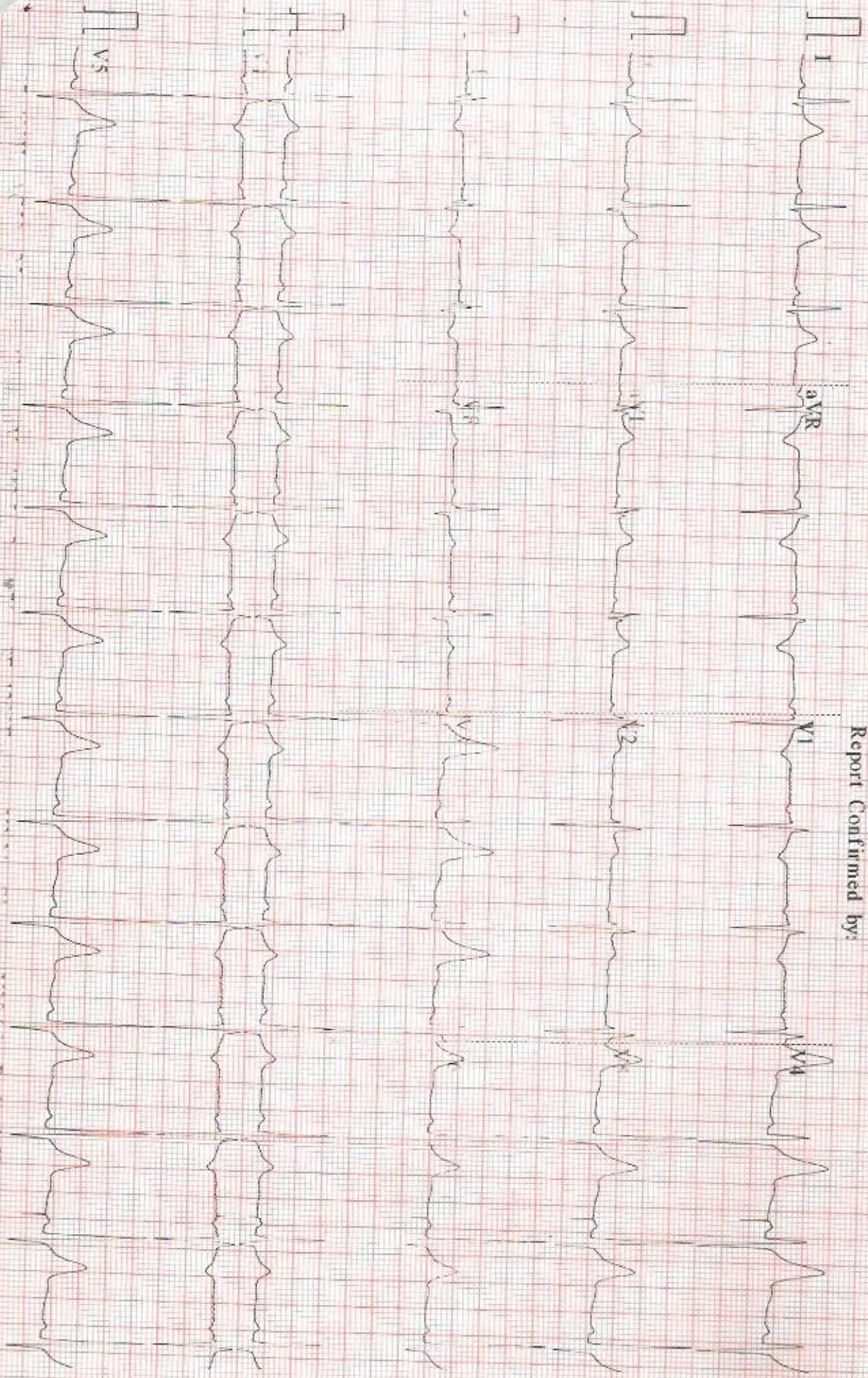

20.383

DEPARTMENT OF RADIOLOGY & IMAGING

ID. No. : 24030578 Receive: 23/03/2024 Print: 23/03/2024
Patient's Name : **AL ZADID BIN ALAM**
Age : 19 YRS Sex : M
Refd. by : Dr. Mir Md. Raihan MBBS,(DU),CCD(BIRDEM),PGT(Eye),DFM

X-RAY OF CHEST (DIGITAL)

Diaphragm : Both hemidiaphragm are normal in position.
C-P angles are clear.

Heart : Normal in T.D.

Lung : Lung fields are clear.

Bony thorax : Reveals no abnormality.

Comments : Normal chest skiagram.


Prof. Dr. Md. Mojibor Rahman
MBBS, DMRD (Radiology & Imaging)
Head of the Department (Radiology & Imaging)
Sylhet Women's Medical College Hospital

This report has been electronically signed.

Page of 1