

DATE: 23.03.2024

ADD ROLL: 01718

TO WHOM IT MAY CONCERN

THIS IS TO CERTIFY THAT HE **MR. TAHMIN MAHMUD SHITAB**, AGE-19 YRS, CAME FOR MEDICAL CHECK-UP FROM INTERNATIONAL MARITIME ACADEMY (IMA). ON PHYSICAL EXAMINATION AND SOME RELEVANT INVESTIGATIONS HE IS PHYSICALLY AND MENTALLY FIT TO CONTINUE HIS ACADEMIC LIFE.

THIS IS FOR YOUR KIND INFORMATION AND TAKE NECESSARY ACTION PLEASE.



Dr. Mir Md. Raihan

MBBS, (DU) DFM, CCD (Birdem), PGT (Ophth)

Reg- A55144 BGD-016 (MMC)

DG Shipping Bangladesh Approved

Malaysian Medical Council Approved

General Physician

Radical Hospitals Limited

ID NO : 24030597

Patient's Name : TAHMIM MAHMUD SHITAB

Ref. By : DR.MIR MD.RAIHAN MBBS,(DU),CCD(BIRDEM),PGT(EYE),DFM-01718

Specimen : Blood

Date : 23/03/2024

Age : 19Y 10M 18D

Sex : Male

(Relevant estimations were carried out by KT-44 Haematology Analyzer with checked manually)

HAEMATOLOGY REPORT

Parameter	Results	Reference Values	Histogram
Haemoglobin(Hb)	15.7	g/dl	M:12-16, F:10-14.0 g/dl
ESR(Westergren)	05	mm/1st hr	M:0-10, F:0-20 mm/1st hr
TOTAL WBC COUNT	6,600	/cumm	4,000 - 11,000 /cumm
DIFFERENTIAL COUNT			
Neutrophils	50	%	(40 - 75)%
Lymphocytes	40	%	(20-45)%
Monocytes	06	%	(2-10)%
Eosinophils	04	%	(1-6)%
Basophil	00	%	0-1 %
TOTAL CIR. EOSIONOPHIL COUNT	264	/cumm	40 - 450 /cumm
TOTAL PLATELET COUNT(PC)	266,000	/cumm	1,50,000-4,50,000 /cumm
MPV	9.7	fL	7.0 -11.0 fL
PDW-CV	16.2	%	10 - 18 %
PCT	0.26	%	0.10 - 0.28
P-LCR	25.6	%	9.00 - 45.00%
P-LCC	68	x10 ³ /uL	13 - 129 x10 ³ /uL
RBC COUNT	5.95	m/uL	M: 4.5-6.5, F: 3.8-5.8 m/uL
HCT/PCV	52.5	%	M: 40-54%, F: 37-47%
MCV	88.3	fL	76-94 fL
MCH	26.4	pg	27-32 pg
MCHC	29.9	g/dL	29-34 g/dL
RDW SD	52	fL	30.0-57.0 fL
RDW CV	18	%	10-16%



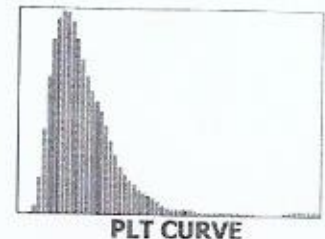

Checked By:
Medical Technologist.
Radical Hospital Ltd.
Uttara,Dhaka.

Dr. Sumaiya Khatun
MBBS,MD (Gold Medilist) (BSMMU)
Associate Professor
Dept.Of Microbiology
East West Medical College & Hospital.

Bill No	DIA24030597	Received Date	23/03/2024
Patient's Name	TAHMIM MAHMUD SHITAB		
Patient's Age	19Y 10M 18	Patient's Sex	Male
Ref. by	Dr. Mir Md. Raihan MBBS,(DU),CCD(BIRDEM),PGT(Eye),DFM	AD ROLL	01718
Sample	BLOOD		

BIOCHEMISTRY REPORT

Test Name	Result	Reference Range
Random Blood Sugar (RBS)	5.1 mmol/L	4.2 – 6.4 mmol/L
Serum Creatinine	0.87 mg/dl	0.3 - 1.3 mg/dl
Serum Bilirubin (Total)	0.51 mg/dl	0.2 - 1.1 mg/dl
Serum AST (SGOT)	19.0 U/L	Up to 37 U/L
HbA1C	5.0 %	4.0- 6.0 %

REMARKS (IF ANY)

IN VIEW OF THE LIVER FUNCTION TEST RESULT, HIS BLOOD IS FREE FROM TOXIC EFFECT OF CHEMICALS.

Checked By

Medical Technologist,
Radical Hospital Ltd.

Dr. Sumaiya Khatun

MBBS, MD (Microbiology)

Associate Professor

Dept. of Microbiology

East West Medical College and Hospital.

Bill No	DIA24030597		Received Date		23/03/2024	
Patient's Name	TAHMIM MAHMUD SHITAB					
Patient's Age	19Y 10M 18			Patient's Sex	Male	
Ref. by	Dr. Mir Md. Raihan MBBS,(DU),CCD(BIRDEM),PGT(Eye),DFM			AD ROLL	01718	
Sample	BLOOD					

SEROLOGICAL REPORT

Test NameResult

HBs Ag (Method : (ICT)	Negative
HIV 1 & 2 (Method : (ICT)	Negative
VDRL	Non-reactive
TB (M.T.)	Negative

RADICAL

Checked By

Medical Technologist,
Radical Hospital Ltd.

Dr. Sumaiya Khatun
MBBS, MD (Microbiology)
Associate Professor
Dept. of Microbiology
East West Medical College and Hospital.

Bill No	DIA24030597	Received Date	23/03/2024
Patient's Name	TAHMIM MAHMUD SHITAB		
Patient's Age	19Y 10M 18	Patient's Sex	Male
Ref. by	Dr. Mir Md. Raihan MBBS,(DU),CCD(BIRDEM),PGT(Eye),DFM	AD ROLL	01718
Sample	URINE		

URINE ROUTINE EXAMINATION

PHYSICAL EXAMINATIONMICROSCOPIC EXAMINATION

Quantity	Sufficient	CELLS / HPF	
Color	Straw	RBC	Nil
Appearance	Clear	Pus Cells	0-1/HPF
Sediment	Nil	Epithelial	0-1/HPF

CHEMICAL EXAMINATION CASTS / LPF

Reaction	Acidic	RBC	Nil
Albumin	Nil	WBC	Nil
Sugar	Nil	Epithelial	Nil
Ex.Phosphate	Nil	Granular	Nil
		Hyaline	Nil

ON REQUESTCRYSTALS & OTHERS

Bile Salt	Not Done	Urates	Nil
Bile Pigment	Not Done	Uric Acid	Nil
Ketones	Not Done	Calcium oxalate	Nil
Urobilinogen	Not Done	Amor. Phos	Nil
B.J. Protein	Not Done	Hippurate crystal	Nil

Checked By

Medical Technologist,
Radical Hospital Ltd.

Dr. Sumaiya Khatun
MBBS, MD (Microbiology)
Associate Professor

Dept. of Microbiology
East West Medical College and Hospital.

Bill No	DIA24030597	Received Date	23/03/2024
Patient's Name	TAHMIM MAHMUD SHITAB		
Patient's Age	19Y 10M 18	Patient's Sex	Male
Ref. by	Dr. Mir Md. Raihan MBBS,(DU),CCD(BIRDEM),PGT(Eye),DFM	AD ROLL	01718
Sample	URINE		

DRUG ABUSE TEST

METHOD: Immunochromato graphic Assay (Rapid one Step Test)

Test Name	Result
-----------	--------

Drug Level of Urine

Cocaine	Negative
Morphine	Negative
Marijuana	Negative
Barbiturates	Negative
Amphetamines	Negative
Phencyclidine	Negative
Alcohol	Negative
Benzodiazepines	Negative
Methadone	Negative
Propoxyphene	Negative

Checked By

Medical Technologist.
Radical Hospital Ltd.

Dr. Sumaiya Khatun
MBBS, MD (Microbiology)

Associate Professor
Dept. of Microbiology
East West Medical College and Hospital.

DEPARTMENT OF RADIOLOGY & IMAGING

Id No. : 24030597

Print : 23/03/24 08:34 PM

Name : Tahmin Mahmud Shitab

Age : 19Y 0M 0D

Sex: Male

Refd. by : Dr. Mir Md. Raihan MBBS,(DU),CCD(BIRDEM),PGT(Eye),DFM

ELECTROCARDIOGRAM (E.C.G) REPORT

Rate : 75 b/min

Rhythm : Regular

P-Wave : Normal

P-R Interval : Normal

QRS Complex : Normal

ST. Segment : Isoelectric

T. Wave : Normal

Impression : RBBB



PROF. DR. SHAH JAMAL HOSSAIN

MD.Ph.D (Cardiology)

Professor, Dept. of Cardiology

JRR Medical College Hospital, Sylhet

Reg. No : A 13191

Tamim Mahmud
Male 29 Years SMILE

HR	: 74	bpm
P	: 100	ms
PR	: 162	ms
QRS	: 116	ms
QT/QTc	: 360/400	ms
PQRS/T	: 76/11/50	°
RV5/SV1	: 1.53/0.366	mV

Diagnosis Information:
Sinus arrhythmia
Incomplete RBBB
Borderline ECG

Report Confirmed by:



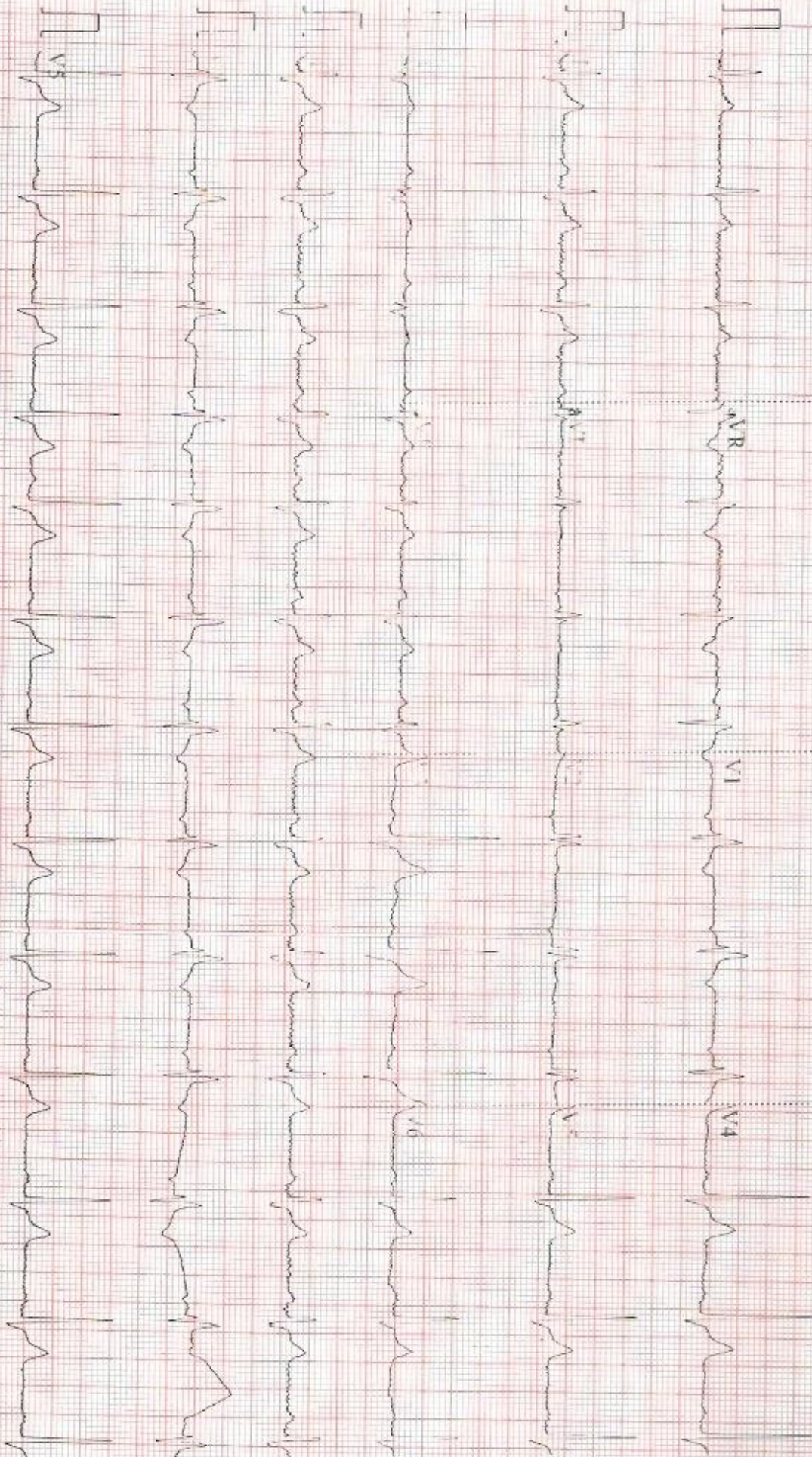

DEPARTMENT OF RADIOLOGY & IMAGING

ID. No. : 24030597 Receive: 23/03/2024 Print: 23/03/2024
Patient's Name : **TAHMIN MAHMUD SHITAB**
Age : 19 YRS Sex : M
Refd. by : Dr. Mir Md. Raihan MBBS,(DU),CCD(BIRDEM),PGT(Eye),DFM

X-RAY OF CHEST (DIGITAL)

Diaphragm : Both hemidiaphragm are normal in position.
C-P angles are clear.

Heart : Normal in T.D.

Lung : Lung fields are clear.

Bony thorax : Reveals no abnormality.

Comments : Normal chest skiagram.


Prof. Dr. Md. Mojibor Rahman
MBBS, DMRD (Radiology & Imaging)
Head of the Department (Radiology & Imaging)
Sylhet Women's Medical College Hospital

This report has been electronically signed.

Page of 1