

DATE: 24.03.2024

ADD ROLL: 00874

TO WHOM IT MAY CONCERN

THIS IS TO CERTIFY THAT HE **MR. SHAHBAJ SHIKDER SHIBLO**, AGE-21 YRS, CAME FOR MEDICAL CHECK-UP FROM INTERNATIONAL MARITIME ACADEMY (IMA). ON PHYSICAL EXAMINATION AND SOME RELEVANT INVESTIGATIONS HE IS PHYSICALLY AND MENTALLY FIT TO CONTINUE HIS ACADEMIC LIFE.

THIS IS FOR YOUR KIND INFORMATION AND TAKE NECESSARY ACTION PLEASE.



Dr. Mir Md. Raihan

MBBS, (DU) DFM, CCD (Birdem), PGT (Ophth)

Reg- A55144 BGD-016 (MMC)

DG Shipping Bangladesh Approved

Malaysian Medical Council Approved

General Physician

Radical Hospitals Limited

ID NO : 24030650

Date : 24/03/2024

Patient's Name : SHAHBAJ SHIKDER SHIBLO

Age : 21Y 6M 23D

Ref. By : Dr. Mir Md. Raihan MBBS,(DU),CCD(BIRDEM),PGT(Eye),DMF-AD ROLL 874

Sex : Male

Specimen : Blood

(Relevant estimations were carried out by KT-44 Haematology Analyzer with checked manually)

HAEMATOLOGY REPORT

Parameter	Results	Reference Values	Histogram
Haemoglobin(Hb)	16.2 g/dl	M:12-16, F:10-14.0 g/dl	

ESR(Westergren)	04 mm/1st hr	M:0-10, F:0-20 mm/1st hr	
TOTAL WBC COUNT	6,000 /cumm	4,000 - 11,000 /cumm	
<u>DIFFERENTIAL COUNT</u>			

Neutrophils	70 %	(40 - 75)%	
Lymphocytes	24 %	(20-45)%	
Monocytes	04 %	(2-10)%	

Eosinophils	02 %	(1-6)%	
Basophil	00 %	0-1 %	
TOTAL CIR. EOSIONOPHIL COUNT	120 /cumm	40 - 450 /cumm	
TOTAL PLATELET COUNT(PC)	166,000 /cumm	1,50,000-4,50,000 /cumm	
MPV	16.2 fL	7.0 -11.0 fL	
PDW-CV	18.8 %	10 - 18 %	
PCT	0.27 %	0.10 - 0.28	
P-LCR	63.1 %	9.00 - 45.00%	
P-LCC	105 x10 ³ /uL	13 - 129 x10 ³ /uL	
RBC COUNT	5.86 m/uL	M: 4.5-6.5, F: 3.8-5.8 m/uL	
HCT/PCV	53.4 %	M: 40-54%, F: 37-47%	
MCV	91.2 fL	76-94 fL	
MCH	27.7 pg	27-32 pg	
MCHC	30.3 g/dL	29-34 g/dL	
RDW SD	52 fL	30.0-57.0 fL	
RDW CV	17.2 %	10-16%	

Checked By.....
Medical Technologist.
Radical Hospital Ltd.
Uttara,Dhaka.

Dr. Sumaiya Khatun
MBBS,MD (Gold Medilist) (BSMMU)
Associate Professor
Dept.Of Microbiology
East West Medical College & Hospital.

Bill No	DIA24030650	Received Date	24/03/2024
Patient's Name	SHAHBAJ SHIKDER SHIBLO		
Patient's Age	21Y 6M 23D	Patient's Sex	Male
Ref. by	Dr. Mir Md. Raihan MBBS,(DU),CCD(BIRDEM),PGT(Eye),DFM	AD ROLL	874
Sample	BLOOD		

BIOCHEMISTRY REPORT

Test Name	Result	Reference Range
Random Blood Sugar (RBS)	5.0 mmol/L	4.2 – 6.4 mmol/L
Serum Creatinine	0.79 mg/dl	0.3 - 1.3 mg/dl
Serum Bilirubin (Total)	0.50 mg/dl	0.2 - 1.1 mg/dl
Serum AST (SGOT)	21.0 U/L	Up to 37 U/L
HbA1C	4.8 %	4.0- 6.0 %

REMARKS (IF ANY)

IN VIEW OF THE LIVER FUNCTION TEST RESULT, HIS BLOOD IS FREE FROM TOXIC EFFECT OF CHEMICALS.

Checked By

Medical Technologist,
Radical Hospital Ltd.


Dr. Sumaiya Khatun
MBBS, MD (Microbiology)
Associate Professor
Dept. of Microbiology
East West Medical College and Hospital.

Bill No	DIA24030650	Received Date	24/03/2024
Patient's Name	SHAHBAJ SHIKDER SHIBLO		
Patient's Age	21Y 6M 23D	Patient's Sex	Male
Ref. by	Dr. Mir Md. Raihan MBBS,(DU),CCD(BIRDEM),PGT(Eye),DFM	AD ROLL	874
Sample	BLOOD		

SEROLOGICAL REPORT

Test Name	Result
HBs Ag (Method : (ICT)	Negative
HIV 1 & 2 (Method : (ICT)	Negative
VDRL	Non-reactive
TB (M.T.)	Negative

Checked By

Medical Technologist.
Radical Hospital Ltd.


Dr. Sumaiya Khatun
MBBS, MD (Microbiology)
Associate Professor
Dept. of Microbiology
East West Medical College and Hospital.

Bill No	DIA24030650	Received Date	24/03/2024
Patient's Name	SHAHBAJ SHIKDER SHIBLO		
Patient's Age	21Y 6M 23D	Patient's Sex	Male
Ref. by	Dr. Mir Md. Raihan MBBS,(DU),CCD(BIRDEM),PGT(Eye),DFM	AD ROLL	874
Sample	URINE		

DRUG ABUSE TEST

METHOD: Immunochromato graphic Assay (Rapid one Step Test)

Test Name	Result
-----------	--------

Drug Level of Urine

Cocaine	Negative
Morphine	Negative
Marijuana	Negative
Barbiturates	Negative
Amphetamines	Negative
Phencyclidine	Negative
Alcohol	Negative
Benzodiazepines	Negative
Methadone	Negative
Propoxyphene	Negative

Checked By

Medical Technologist.
Radical Hospital Ltd.

Dr. Sumaiya Khatun
Dr. Sumaiya Khatun
MBBS, MD (Microbiology)
Associate Professor
Dept. of Microbiology
East West Medical College and Hospital.

Bill No	DIA24030650	Received Date	24/03/2024
Patient's Name	SHAHBAJ SHIKDER SHIBLO		
Patient's Age	21Y 6M 23D	Patient's Sex	Male
Ref. by	Dr. Mir Md. Raihan MBBS,(DU),CCD(BIRDEM),PGT(Eye),DFM	AD ROLL	874
Sample	URINE		

URINE ROUTINE EXAMINATION

PHYSICAL EXAMINATIONMICROSCOPIC EXAMINATION

Quantity	Sufficient	CELLS / HPF	
Color	Straw	RBC	Nil
Appearance	Clear	Pus Cells	0-1/HPF
Sediment	Nil	Epithelial	1-2/HPF

CHEMICAL EXAMINATION CASTS / LPF

Reaction	Acidic	RBC	Nil
Albumin	Nil	WBC	Nil
Sugar	Nil	Epithelial	Nil
Ex.Phosphate	Nil	Granular	Nil
		Hyaline	Nil

ON REQUESTCRYSTALS & OTHERS

Bile Salt	Not Done	Urates	Nil
Bile Pigment	Not Done	Uric Acid	Nil
Ketones	Not Done	Calcium oxalate	Nil
Urobilinogen	Not Done	Amor. Phos	Nil
B.J. Protein	Not Done	Hippurate crystal	Nil

Checked By

Medical Technologist.
Radical Hospital Ltd.

Dr. Sumaiya Khatun
MBBS, MD (Microbiology)
Associate Professor
Dept. of Microbiology
East West Medical College and Hospital.

DEPARTMENT OF RADIOLOGY & IMAGING

ID. No. : 240306650 Receive: 24/03/2024 Print: 24/03/2024
Patient's Name : **SHAHBAJ SHIKDER SHIBLO**
Age : 21 YRS Sex : M
Refd. by : Dr. Mir Md. Raihan MBBS,(DU),CCD(BIRDEM),PGT(Eye),DFM

X-RAY OF CHEST (DIGITAL)

Diaphragm : Both hemidiaphragm are normal in position.
C-P angles are clear.

Heart : Normal in T.D.

Lung : Lung fields are clear.

Bony thorax : Reveals no abnormality.

Comments : Normal chest skiagram.


Prof. Dr. Md. Mojibor Rahman
MBBS. DMRD (Radiology & Imaging)
Head of the Department (Radiology & Imaging)
Sylhet Women's Medical College Hospital

This report has been electronically signed.

Page of 1

Manabjit Shukla
Male
24 Years
SMIB/10

HR	: 78	bpm
P	: 84	ms
PR	: 140	ms
QRS	: 82	ms
QT/QTc	: 336/383	ms
P/QRS/T	: 78/72/64	°
RV5/SV1	: 2.04/2.0666	mV

Diagnosis Information:
Sinus rhythm
Normal ECG

Report Confirmed by:



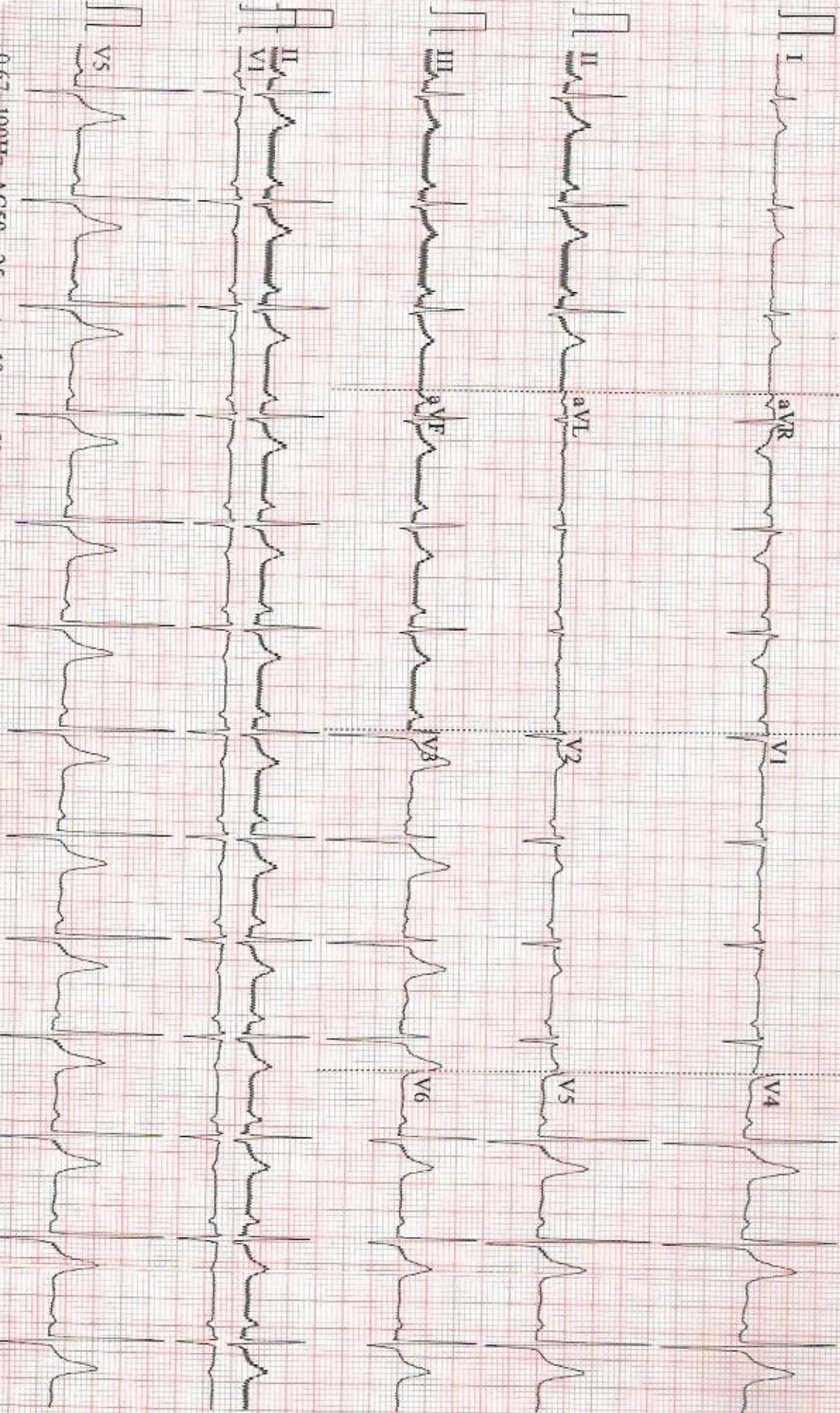

0.67~100Hz AC50 25mm/s 10mm/mV 4*2.5s+3r

78

SE-1200Express V2.21 Glasgow V28.6.0 Radical Hospital

DEPARTMENT OF RADIOLOGY & IMAGING

ID. No. : 24030650 Receive: Print: 24/03/2024
Patient's Name : SHAHBAJ SHIKDER SHIBLO
Age : 21 YRS Sex : M
Refd. by : Dr. Mir Md. Raihan MBBS,(DU),CCD(BIRDEM),PGT(Eye),DFM

ELECTROCARDIOGRAM (E.C.G) REPORT

Rate : 78 b/min

Rhythm : Regular

P-Wave : Normal

P-R Interval : Normal

QRS Complex : Normal

ST. Segment : Is electric

T. Wave : Normal

Impression : Findings are within normal limit.



Dr. Debashish Paul

MBBS, MD (Cardiology)

Associate Professor

Department of Cardiology

Sylhet Women's Medical College Hospital

This report has been electronically signed

Page 1 of 1