

DATE: 23.03.2024

ADD ROLL: 04004

TO WHOM IT MAY CONCERN

THIS IS TO CERTIFY THAT HE **MR. NILOY SAHA DURJOY**, AGE-20 YRS, CAME FOR MEDICAL CHECK-UP FROM INTERNATIONAL MARITIME ACADEMY (IMA). ON PHYSICAL EXAMINATION AND SOME RELEVANT INVESTIGATIONS HE IS PHYSICALLY AND MENTALLY FIT TO CONTINUE HIS ACADEMIC LIFE.

THIS IS FOR YOUR KIND INFORMATION AND TAKE NECESSARY ACTION PLEASE.



Dr. Mir Md. Raihan

MBBS, (DU) DFM, CCD (Birdem), PGT (Ophth)

Reg- A55144 BGD-016 (MMC)

DG Shipping Bangladesh Approved

Malaysian Medical Council Approved

General Physician

Radical Hospitals Limited

ID NO : 24030296

Patient's Name : NILOY SAHA DURJOY

Ref. By : Dr. Mir Md. Raihan MBBS,(DU),CCD(BIRDEM),PGT(Eye),DMF -04004

Specimen : Blood

Date : 11/03/2024

Age : 20 YRS

Sex : Male

(Relevant estimations were carried out by KT-44 Haematology Analyzer with checked manually)

HAEMATOLOGY REPORT

Parameter	Results	Reference Values	Histogram
Haemoglobin(Hb)	14.4 g/dl	M:12-16, F:10-14.0 g/dl	

ESR(Westergren)	06 mm/1st hr	M:0-10, F:0-20 mm/1st hr	
TOTAL WBC COUNT	9,000 /cumm	4,000 - 11,000 /cumm	
<u>DIFFERENTIAL COUNT</u>			

Neutrophils	56 %	(40 - 75)%	
Lymphocytes	30 %	(20-45)%	
Monocytes	08 %	(2-10)%	

Eosinophils	06 %	(1-6)%	
Basophil	00 %	0-1 %	
TOTAL CIR. EOSINOPHIL COUNT	540 /cumm	40 - 450 /cumm	
TOTAL PLATELET COUNT(PC)	295,000 /cumm	1,50,000-4,50,000 /cumm	
MPV	9.8 fL	7.0 -11.0 fL	
PDW-CV	16.2 %	10 - 18 %	
PCT	0.29 %	0.10 - 0.28	
P-LCR	25.8 %	9.00 - 45.00%	
P-LCC	76 x10 ³ /uL	13 - 129 x10 ³ /uL	
RBC COUNT	5.48 m/uL	M: 4.5-6.5, F: 3.8-5.8 m/uL	
HCT/PCV	48.8 %	M: 40-54%, F: 37-47%	
MCV	89 fL	76-94 fL	
MCH	26.2 pg	27-32 pg	
MCHC	29.5 g/dL	29-34 g/dL	
RDW SD	56 fL	30.0-57.0 fL	
RDW CV	19.1 %	10-16%	

Checked By: 

Medical Technologist
Radical Hospital Ltd.
Uttara, Dhaka.


Dr. Sumaiya Khatun
MBBS, MD (Gold Medilist) (BSMMU)
Associate Professor
Dept. Of Microbiology
East West Medical College & Hospital.

Bill No	DIA24030296	Received Date	11/03/2024
Patient's Name	NILOY SAHA DURJOY		
Patient's Age	20Y 00M 0D	Patient's Sex	Male
Ref. by	Dr. Mir Md. Raihan MBBS,(DU),CCD(BIRDEM),PGT(Eye),DFM -04004		
Sample	BLOOD		

BIOCHEMISTRY REPORT

<u>Test Name</u>	<u>Result</u>	<u>Reference Range</u>
Serum Creatinine	0.84 mg/dl	0.3 - 1.3 mg/dl
Serum Bilirubin (Total)	0.61 mg/dl	0.2 - 1.1 mg/dl
Serum AST (SGOT)	21 U/L	Up to 37 U/L
HbA1C	5.0 %	4.2 - 6.7 %

REMARKS (IF ANY)

IN VIEW OF THE LIVER FUNCTION TEST RESULT, HIS BLOOD IS FREE FROM TOXIC EFFECT OF CHEMICALS.

Checked By

Medical Technologist
Radical Hospitals Ltd.

Dr. Supriya Khatun
MBBS, MD (Microbiology)
Associate Professor
Dept. of Microbiology
East West Medical College and Hospital

Bill No	DIA24030296	Received Date	11/03/2024
Patient's Name	NILOY SAHA DURJOY		
Patient's Age	20Y 00M 0D	Patient's Sex	Male
Ref. by	Dr. Mir Md. Raihan MBBS,(DU),CCD(BIRDEM),PGT(Eye),DFM -04004		
Sample	BLOOD		

SEROLOGICAL REPORT

Test Name

Result

HBs Ag (Method : (ICT)	Negative
HIV 1 & 2 (Method : (ICT)	Negative
VDRL (Method : (ICT)	Non-reactive
TB (Method : (ICT)	Negative

RADICAL

Checked By

Medical Technologist.
Radical Hospital Ltd.

Dr. Sumaiya Khatun

MBBS, MD (Microbiology)

Associate Professor

Dept. of Microbiology

East West Medical College and Hospital.

Bill No	DIA24030296	Received Date	11/03/2024
Patient's Name	NILOY SAHA DURJOY		
Patient's Age	20Y 00M 0D	Patient's Sex	Male
Ref. by	Dr. Mir Md. Raihan MBBS,(DU),CCD(BIRDEM),PGT(Eye),DFM -04004		
Sample	URINE		

DRUG ABUSE TEST

METHOD: Immunochromatographic Assay (Rapid one Step Test)

Test Name	Result
-----------	--------

Drug Level of Urine

Cocaine	Negative
Morphine	Negative
Marijuana	Negative
Barbiturates	Negative
Amphetamines	Negative
Phencyclidine	Negative
Alcohol	Negative
Benzodiazepines	Negative
Methadone	Negative
Propoxyphene	Negative

Checked By

Medical Technologist
Radical Hospitals Ltd.


Dr. Supriya Khatun
MBBS, MD (Microbiology)
Associate Professor
Dept. of Microbiology
East West Medical College and Hospital

Bill No	DIA24030296	Received Date	11/03/2024
Patient's Name	NILOY SAHA DURJOY		
Patient's Age	20Y 00M 0D	Patient's Sex	Male
Ref. by	Dr. Mir Md. Raihan MBBS,(DU),CCD(BIRDEM),PGT(Eye),DFM -04004		
Sample	URINE		

URINE ROUTINE EXAMINATION**PHYSICAL EXAMINATIONMICROSCOPIC EXAMINATION**

Quantity	Sufficient	CELLS / HPF	
Color	Straw	R B C	Nil
Appearance	Clear	Pus Cells	0-1/HPF
Sediment	Nil	Epithelial	0-1/HPF

CHEMICAL EXAMINATIONCASTS / LPF

Reaction	Acidic	R B C	Nil
Albumin	NIL	W B C	Nil
Sugar	NIL	Epithelial	Nil
Ex.Phosphate	Nil	Granular	Nil
		Hyaline	Nil

ON REQUESTCRYSTALS & OTHERS

Bile Salt	Not Done	Urates	Nil
Bile Pigment	Not Done	Uric Acid	Nil
Ketones	Not Done	Calcium oxalate	Nil
Urobilinogen	Not Done	Amor. Phos	Nil
B.J. Protein	Not Done	Hippurate crystal	NIL

Checked By


  Medical Technologist
 Radical Hospitals Ltd.


  Dr. Sumaiya Khatun
 MBBS, MD (Microbiology)
 Associate Professor
 Dept. of Microbiology

East West Medical College and Hospital

DEPARTMENT OF RADIOLOGY & IMAGING

ID. No. : 24030296 Receive: Print: 11/03/2024
Patient's Name : **NILOY SAHA DURJOY**
Age : 20 YRS Sex : M
Refd. by : Dr. Mir Md. Raihan MBBS,(DU),CCD(BIRDEM),PGT(Eye),DFM

ELECTROCARDIOGRAM (E.C.G) REPORT

Rate : 78 b/min

Rhythm : Regular

P-Wave : Normal

P-R Interval : Normal

QRS Complex : Normal

ST. Segment : Is electric

T. Wave : Normal

Impression : Findings are within normal limit.


Dr. Debashish Paul
MBBS, MD (Cardiology)
Associate Professor
Department of Cardiology
Sylhet Women's Medical College Hospital

This report has been electronically signed

Page 1 of 1

ID: 24020576

11-03-2024 19:22:55

Mioy Saha Dey
Male 20 Years

HR	: 78	bpm
P	: 104	ms
PR	: 124	ms
QRS	: 78	ms
QT/QTc	: 346/395	ms
P/QRS/T	: 43/63/29	°
RV5/SV1	: 2.01/0.952	mV

Diagnosis Information:

Sinus rhythm
Normal ECG

Report Confirmed by:



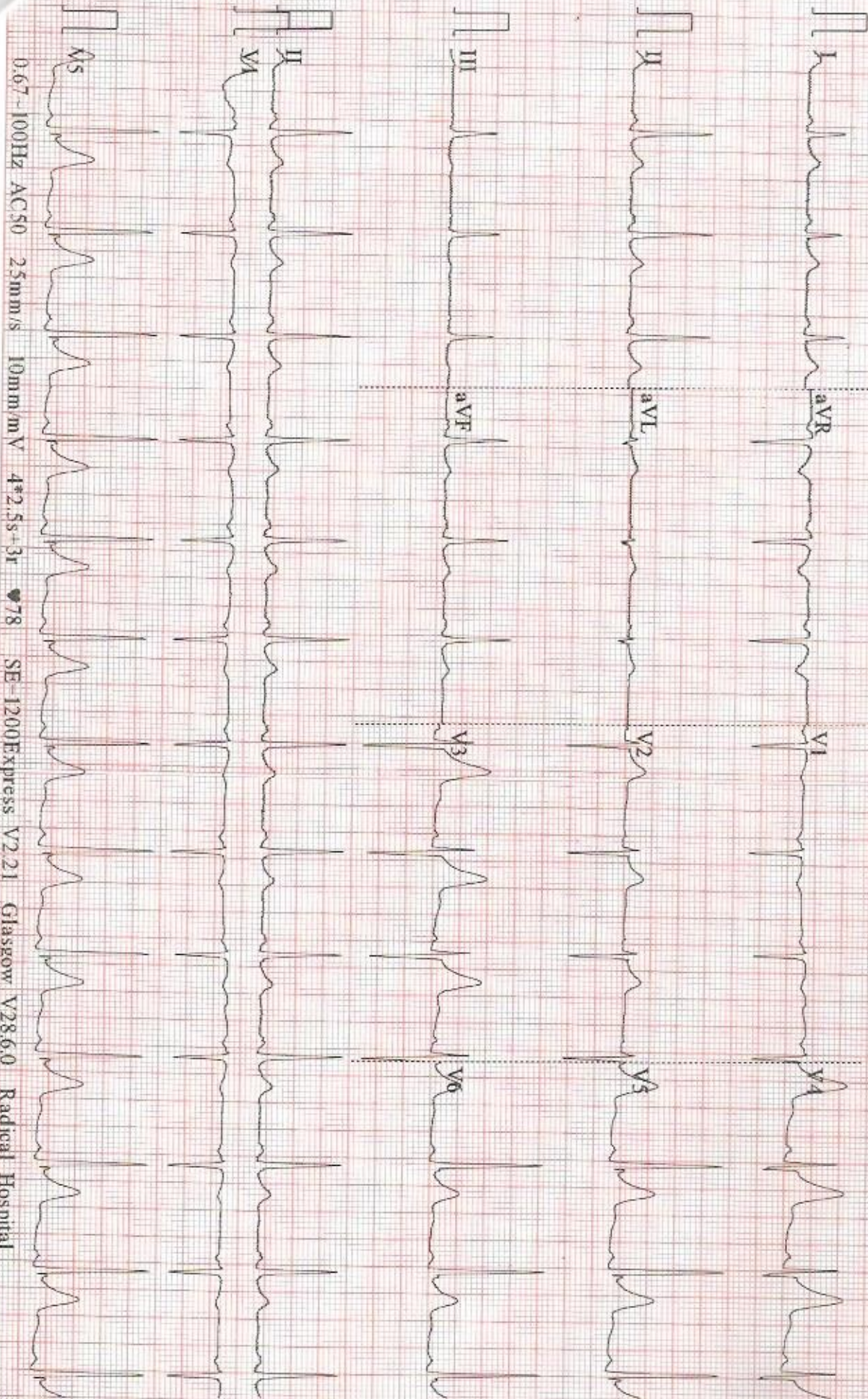

DEPARTMENT OF RADIOLOGY & IMAGING

ID. No. : 24030296 Receive: 11/03/2024 Print: 11/03/2024
Patient's Name : **NILOY SAHA DURJOY**
Age : 20 YRS Sex : M
Refd. by : Dr. Mir Md. Raihan MBBS,(DU),CCD(BIRDEM),PGT(Eye),DFM

X-RAY OF CHEST (DIGITAL)

Diaphragm : Both hemidiaphragm are normal in position.
C-P angles are clear.

Heart : Normal in T.D.

Lung : Lung fields are clear.

Bony thorax : Reveals no abnormality.

Comments : Normal chest skiagram.

Prof. Dr. Md. Mojibor Rahman
MBBS, DMRD (Radiology & Imaging)
Head of the Department (Radiology & Imaging)
Sylhet Women's Medical College Hospital