

DATE: 23.03.2024

ADD ROLL: 05093

TO WHOM IT MAY CONCERN

THIS IS TO CERTIFY THAT HE **MR. MOINUL ISLAM**, AGE-21 YRS, CAME FOR MEDICAL CHECK-UP FROM INTERNATIONAL MARITIME ACADEMY (IMA). ON PHYSICAL EXAMINATION AND SOME RELEVANT INVESTIGATIONS HE IS PHYSICALLY AND MENTALLY FIT TO CONTINUE HIS ACADEMIC LIFE.

THIS IS FOR YOUR KIND INFORMATION AND TAKE NECESSARY ACTION PLEASE.



Dr. Mir Md. Raihan

MBBS, (DU) DFM, CCD (Birdem), PGT (Ophth)

Reg- A55144 BGD-016 (MMC)

DG Shipping Bangladesh Approved

Malaysian Medical Council Approved

General Physician

Radical Hospitals Limited

ID NO : 24030297

Patient's Name : MOINUL ISLAM

Ref. By : Dr. Mir Md. Raihan MBBS,(DU),CCD(BIRDEM),PGT(Eye),DMF -05093

Specimen : Blood

Date : 11/03/2024

Age : 21 YRS

Sex : Male

(Relevant estimations were carried out by KT-44 Haematology Analyzer with checked manually)

HAEMATOLOGY REPORT

Parameter		Results	Reference Values	Histogram
Haemoglobin(Hb)	14.5	g/dl	M:12-16, F:10-14.0 g/dl	

ESR(Westergren)	06	mm/1st hr	M:0-10, F:0-20 mm/1st hr	
TOTAL WBC COUNT	9,300	/cumm	4,000 - 11,000 /cumm	
DIFFERENTIAL COUNT				
Neutrophils	56	%	(40 - 75)%	

Lymphocytes	26	%	(20-45)%	
Monocytes	11	%	(2-10)%	
Eosinophils	07	%	(1-6)%	
Basophil	00	%	0-1 %	
TOTAL CIR. EOSIONOPHIL COUNT	651	/cumm	40 - 450 /cumm	

TOTAL PLATELET COUNT(PC)	259,000	/cumm	1,50,000-4,50,000 /cumm	
MPV	11.8	fL	7.0 -11.0 fL	
PDW-CV	17.1	%	10 - 18 %	
PCT	0.31	%	0.10 - 0.28	
P-LCR	38.3	%	9.00 - 45.00%	
P-LCC	99	x10^3/uL	13 - 129 x10^3/uL	
RBC COUNT	5.15	m/uL	M: 4.5-6.5, F: 3.8-5.8 m/uL	
HCT/PCV	47.3	%	M: 40-54%, F: 37-47%	
MCV	91.9	fL	76-94 fL	
MCH	28.1	pg	27-32 pg	
MCHC	30.6	g/dL	29-34 g/dL	
RDW SD	60	fL	30.0-57.0 fL	
RDW CV	19.8	%	10-16%	

Checked By

 Medical Technologist
 Radical Hospital Ltd.
 Uttara, Dhaka.

Dr. Sumaiya Khatun

MBBS, MD (Gold Medilist) (BSMMU)

Associate Professor

Dept. Of Microbiology

East West Medical College & Hospital.



Bill No	DIA24030297	Received Date	11/03/2024
Patient's Name	MOINUL ISLAM		
Patient's Age	21Y 00M 0D	Patient's Sex	Male
Ref. by	Dr. Mir Md. Raihan MBBS,(DU),CCD(BIRDEM),PGT(Eye),DFM -05093		
Sample	BLOOD		

BIOCHEMISTRY REPORT

<u>Test Name</u>	<u>Result</u>	<u>Reference Range</u>
Serum Creatinine	0.79 mg/dl	0.3 - 1.3 mg/dl
Serum Bilirubin (Total)	0.59 mg/dl	0.2 - 1.1 mg/dl
Serum AST (SGOT)	23 U/L	Up to 37 U/L
HbA1C	5.1 %	4.2 - 6.7 %

RADICAL

REMARKS (IF ANY)

IN VIEW OF THE LIVER FUNCTION TEST RESULT, HIS BLOOD IS FREE FROM TOXIC EFFECT OF CHEMICALS.

Checked By


Medical Technologist
Radical Hospitals Ltd.

Dr. Sumaiya Khatun
MBBS, MD (Microbiology)
Associate Professor
Dept. of Microbiology
East West Medical College and Hospital

Bill No	DIA24030297	Received Date	11/03/2024
Patient's Name	MOINUL ISLAM		
Patient's Age	21Y 00M 0D	Patient's Sex	Male
Ref. by	Dr. Mir Md. Raihan MBBS,(DU),CCD(BIRDEM),PGT(Eye),DFM -05093		
Sample	BLOOD		

SEROLOGICAL REPORT

<u>Test Name</u>	<u>Result</u>
HBs Ag (Method : (ICT)	Negative
HIV 1 & 2 (Method : (ICT)	Negative
VDRL (Method : (ICT)	Non-reactive
TB (Method : (ICT)	Negative

RADICAL

Checked By

Medical Technologist.
Radical Hospital Ltd.

Dr. Supriya Khatun
MBBS, MD (Microbiology)
Associate Professor
Dept. of Microbiology
East West Medical College and Hospital.

Bill No	DIA24030297	Received Date	11/03/2024
Patient's Name	MOINUL ISLAM		
Patient's Age	21Y 00M 0D	Patient's Sex	Male
Ref. by	Dr. Mir Md. Raihan MBBS,(DU),CCD(BIRDEM),PGT(Eye),DFM -05093		
Sample	URINE		

DRUG ABUSE TEST

METHOD: Immunochromatographic Assay (Rapid one Step Test)

Test Name	Result
-----------	--------

Drug Level of Urine

Cocaine	Negative
Morphine	Negative
Marijuana	Negative
Barbiturates	Negative
Amphetamines	Negative
Phencyclidine	Negative
Alcohol	Negative
Benzodiazepines	Negative
Methadone	Negative
Propoxyphene	Negative

Checked By

Medical Technologist
Radical Hospitals Ltd.

Dr. Sumaiya Khatun
MBBS, MD (Microbiology)
Associate Professor
Dept. of Microbiology

East West Medical College and Hospital

Bill No	DIA24030297	Received Date	11/03/2024
Patient's Name	MOINUL ISLAM		
Patient's Age	21Y 00M 0D	Patient's Sex	Male
Ref. by	Dr. Mir Md. Raihan MBBS,(DU),CCD(BIRDEM),PGT(Eye),DFM -05093		
Sample	URINE		

URINE ROUTINE EXAMINATION

PHYSICAL EXAMINATIONMICROSCOPIC EXAMINATION

Quantity	Sufficient	CELLS / HPF	
Color	Straw	R B C	Nil
Appearance	Clear	Pus Cells	0-1/HPF
Sediment	Nil	Epithelial	1-2HPF

CHEMICAL EXAMINATIONCASTS / LPF

Reaction	Acidic	R B C	Nil
Albumin	NIL	W B C	Nil
Sugar	NIL	Epithelial	Nil
Ex.Phosphate	Nil	Granular	Nil
		Hyaline	Nil

ON REQUESTCRYSTALS & OTHERS

Bile Salt	Not Done	Urates	Nil
Bile Pigment	Not Done	Uric Acid	Nil
Ketones	Not Done	Calcium oxalate	Nil
Urobilinogen	Not Done	Amor. Phos	Nil
B.J. Protein	Not Done	Hippurate crystal	NIL

Checked By


  Medical Technologist
 Radical Hospitals Ltd.


  Dr. Samaiya Khatun
 MBBS, MD (Microbiology)
 Associate Professor
 Dept. of Microbiology

East West Medical College and Hospital

DEPARTMENT OF RADIOLOGY & IMAGING

ID. No. : 24030297 Receive: Print: 11/03/2024
Patient's Name : **MOINUL ISLAM**
Age : 21 YRS Sex : M
Refd. by : Dr. Mir Md. Raihan MBBS,(DU),CCD(BIRDEM),PGT(Eye),DFM

ELECTROCARDIOGRAM (E.C.G) REPORT

Rate : 75 b/min

Rhythm : Regular

P-Wave : Normal

P-R Interval : Normal

QRS Complex : Normal

ST. Segment : Is electric

T. Wave : Normal

Impression : Findings are within normal limit.



Dr. Debashish Paul

MBBS, MD (Cardiology)

Associate Professor

Department of Cardiology

Sylhet Women's Medical College Hospital

This report has been electronically signed

Page 1 of 1

ID: 24020576

Male 22 Years

Minimul 23/02/23

11-03-2024 12:15:36

HR : 75 bpm
P : 114 ms
PR : 156 ms
QRS : 106 ms
QT/QTc : 344/385 ms
P/QRS/T : 53/72/43 °
RV5/SV1 : 1.617/1.002 mV

Diagnosis Information:

Sinus arrhythmia
Normal ECG

Report Confirmed by:



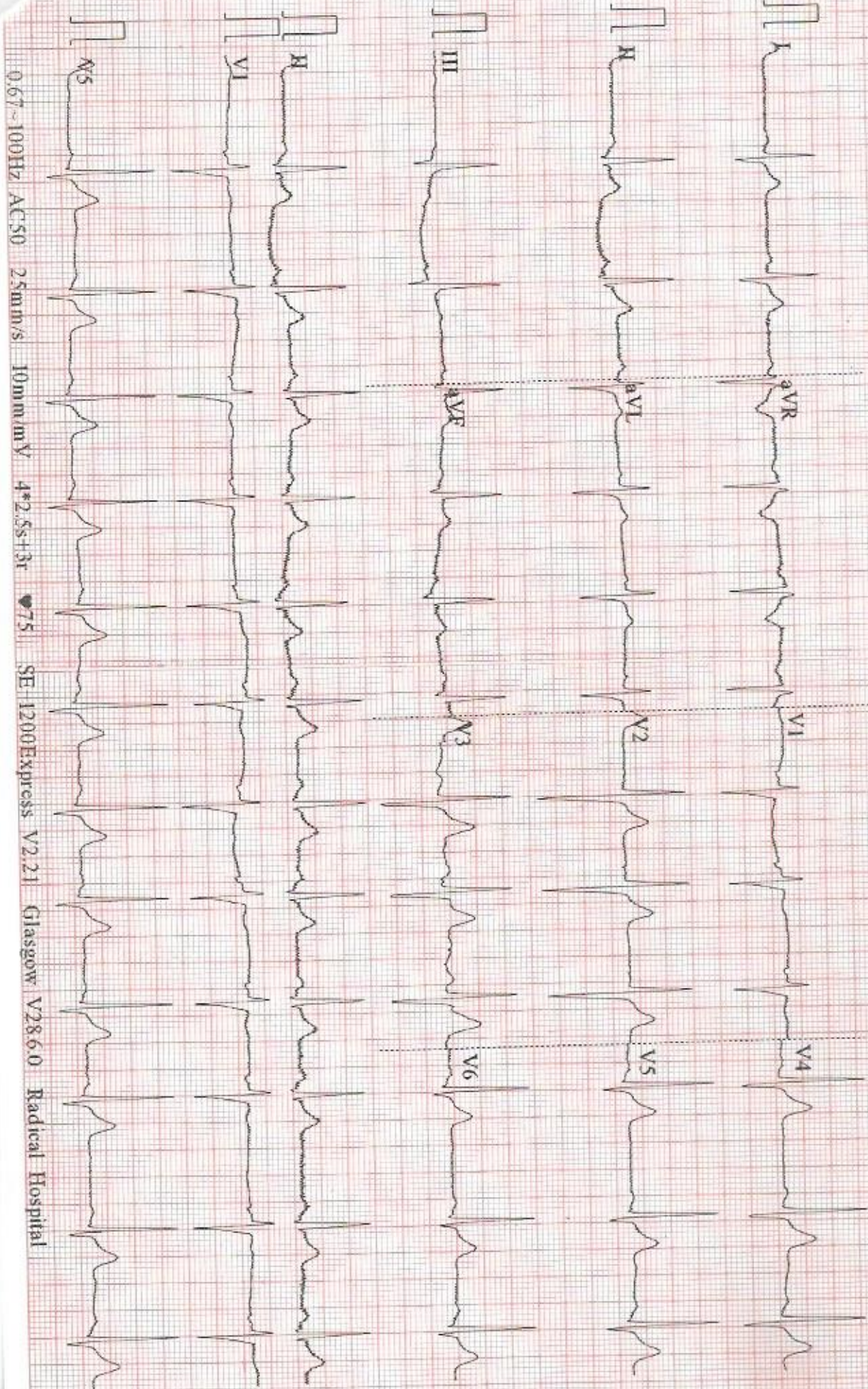

0.67~100Hz AC/50 2.5mm/s 10mm/mV 4*2.5s+3r 75

SE 1200Express V2.21 Glasgow V28.6.0 Radical Hospital

DEPARTMENT OF RADIOLOGY & IMAGING

ID. No.	: 24030297	Receive: 11/03/2024	Print: 11/03/2024
Patient's Name	: MOINUL ISLAM		
Age	: 21 YRS	Sex	: M
Refd. by	: Dr. Mir Md. Raihan MBBS,(DU),CCD(BIRDEM),PGT(Eye),DFM		

X-RAY OF CHEST (DIGITAL)

Diaphragm : Both hemidiaphragm are normal in position.
C-P angles are clear.

Heart : Normal in T.D.

Lung : Lung fields are clear.

Bony thorax : Reveals no abnormality.

Comments : Normal chest skiagram.



Prof. Dr. Md. Mojibor Rahman
 MBBS, DMRD (Radiology & Imaging)
 Head of the Department (Radiology & Imaging)
 Sylhet Women's Medical College Hospital

This report has been electronically signed.

Page of 1