

DATE: 29.03.2024**ADD ROLL: 02395****TO WHOM IT MAY CONCERN**

THIS IS TO CERTIFY THAT HE **MR. MOHAMMAD IBRAHIM**, AGE-20 YRS, CAME FOR MEDICAL CHECK-UP FROM INTERNATIONAL MARITIME ACADEMY (IMA). ON PHYSICAL EXAMINATION AND SOME RELEVANT INVESTIGATIONS HE IS PHYSICALLY AND MENTALLY FIT TO CONTINUE HIS ACADEMIC LIFE.

THIS IS FOR YOUR KIND INFORMATION AND TAKE NECESSARY ACTION PLEASE.

**Dr. Mir Md. Raihan**

MBBS, (DU) DFM, CCD (Birdem), PGT (Ophth)

Reg- A55144 BGD-016 (MMC)

DG Shipping Bangladesh Approved**Malaysian Medical Council Approved**

General Physician

Radical Hospitals Limited

ID NO : 24030793

Patient's Name : MOHAMMAD IBRAHIM

Ref. By : DR.MIR MD.RAIHAN MBBS,(DU),CCD(BIRDEM),PGT(EYE),DFM-C/O/2395

Specimen : Blood

Date : 28/03/2024

Age : 20Y1M3D

Sex : Male

(Relevant estimations were carried out by KT-44 Haematology Analyzer with checked manually)

HAEMATOLOGY REPORT

Parameter	Results	Reference Values	Histogram
Haemoglobin(Hb)	15.7	g/dl	M:12-16, F:10-14.0 g/dl
ESR(Westergren)	06	mm/1st hr	M:0-10, F:0-20 mm/1st hr
TOTAL WBC COUNT	8,900	/cumm	4,000 - 11,000 /cumm
DIFFERENTIAL COUNT			
Neutrophils	75	%	(40 - 75)%
Lymphocytes	20	%	(20-45)%
Monocytes	03	%	(2-10)%
Eosinophils	02	%	(1-6)%
Basophil	00	%	0-1 %
TOTAL CIR. EOSINOPHIL COUNT	178	/cumm	40 - 450 /cumm
TOTAL PLATELET COUNT(PC)	300,000	/cumm	1,50,000-4,50,000 /cumm
MPV	11.6	fL	7.0 -11.0 fL
PDW-CV	17.2	%	10 - 18 %
PCT	0.35	%	0.10 - 0.28
P-LCR	37.4	%	9.00 - 45.00%
P-LCC	112	$\times 10^3/\mu\text{L}$	13 - 129 $\times 10^3/\mu\text{L}$
RBC COUNT	5.88	m/ul	M: 4.5-6.5, F: 3.8-5.8 m/ul
HCT/PCV	51.8	%	M: 40-54%, F: 37-47%
MCV	88.1	fL	76-94 fL
MCH	26.8	pg	27-32 pg
MCHC	30.4	g/dL	29-34 g/dL
RDW SD	44	fL	30.0-57.0 fL
RDW CV	15.3	%	10-16%



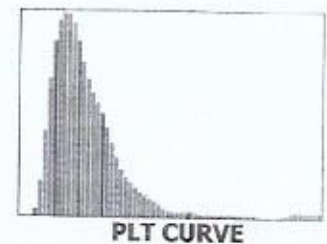

Checked By.....
Medical Technologist.
Radical Hospital Ltd.
Uttara,Dhaka.

Dr. Sumaiya Khatun
MBBS,MD (Gold Medilist) (BSMMU)
Associate Professor
Dept.Of Microbiology
East West Medical College & Hospital.

Bill No	DIA24030793	Received Date	28/03/2024
Patient's Name	MOHAMMAD IBRAHIM		
Patient's Age	20Y 1M 3D	Patient's Sex	Male
Ref. by	Dr. Mir Md. Raihan MBBS,(DU),CCD(BIRDEM),PGT(Eye),DFM CDC NO:C/O/2395		
Sample	BLOOD		

BIOCHEMISTRY REPORT

Test Name	Result	Reference Range
Random Blood Sugar (RBS)	5.5 mmol/l	4.2 – 6.4 mmol/l
Serum Bilirubin (Total)	0.7 mg/dl	0.2 - 1.1 mg/dl
Serum AST (SGOT)	25 U/L	Up to 37 U/L
Serum Creatinine	0.80 mg/dl	0.3 - 1.3 mg/dl
HbA1C	5.4%	4.2 - 6.7 %

RADICAL
HOSPITAL

REMARKS (IF ANY)

IN VIEW OF THE LIVER FUNCTION TEST RESULT, HIS BLOOD IS FREE FROM TOXIC EFFECT OF CHEMICALS.

Checked By

Medical Technologist
Radical Hospitals Ltd.

Dr. Sumaiya Khatun
MBBS, MD (Microbiology)
Associate Professor
Dept. of Microbiology
East West Medical College and Hospital

Bill No	DIA24030793	Received Date	28/03/2024
Patient's Name	MOHAMMAD IBRAHIM		
Patient's Age	20Y 1M 3D	Patient's Sex	Male
Ref. by	Dr. Mir Md. Raihan MBBS, (DU), CCD(BIRDEM), PGT(Eye), DFM		CDC NO: C/O/2395
Sample	BLOOD		

SEROLOGICAL REPORT

<u>Test Name</u>	<u>Result</u>
HBs Ag (Method : (ICT)	Negative
HIV 1 & 2 (Method : (ICT)	Negative
VDRL	Non-reactive
TB (M.T.)	Negative


Checked By

Medical Technologist.


Dr. Sumaiya Khatun
MBBS, MD (Microbiology)
Associate Professor
Dept. of Microbiology

Bill No	DIA24030793	Received Date	28/03/2024
Patient's Name	MOHAMMAD IBRAHIM		
Patient's Age	20Y 1M 3D	Patient's Sex	Male
Ref. by	Dr. Mir Md. Raihan MBBS,(DU),CCD(BIRDEM),PGT(Eye),DFM		CDC NO:C/O/2395
Sample	URINE		

URINE ROUTINE EXAMINATION**PHYSICAL EXAMINATIONMICROSCOPIC EXAMINATION**

Quantity	Sufficient	CELLS / HPF	
Color	Straw	RBC	Nil
Appearance	Clear	Pus Cells	1-2/HPF
Sediment	Nil	Epithelial	0-1/HPF

CHEMICAL EXAMINATION CASTS / LPF

Reaction	Acidic	RBC	Nil
Albumin	Nil	WBC	Nil
Sugar	Nil	Epithelial	Nil
Ex.Phosphate	Nil	Granular	Nil
		Hyaline	Nil

ON REQUESTCRYSTALS & OTHERS

Bile Salt	Not Done	Urates	Nil
Bile Pigment	Not Done	Uric Acid	Nil
Ketones	Not Done	Calcium oxalate	Nil
Urobilinogen	Not Done	Amor. Phos	Nil
B.J. Phos	Not Done	Hippurate crystal	Nil

Checked by

Medical Technologist
Radical Hospital Ltd.

Dr. Sumaira Khatun
 MBBS, MD (Microbiology)
 Associate Professor
 Dept. of Microbiology
 East West Medical College and Hospital.

Bill No	DIA24030793	Received Date	28/03/2024
Patient's Name	MOHAMMAD IBRAHIM		
Patient's Age	20Y 1M 3D	Patient's Sex	Male
Ref. by	Dr. Mir Md. Raihan MBBS,(DU),CCD(BIRDEM),PGT(Eye),DFM		CDC NO:C/O/2395
Sample	URINE		

DRUG ABUSE TEST

METHOD: Immunochromato graphic Assay (Rapid one Step Test)

Test Name	Result
-----------	--------

Drug Level of Urine

Cocaine	Negative
Morphine	Negative
Marijuana	Negative
Barbiturates	Negative
Amphetamines	Negative
Phencyclidine	Negative
Alcohol	Negative
Benzodiazepines	Negative
Methadone	Negative
Propoxyphene	Negative

Checked By

Medical Technologist,
Radical Hospital Ltd.

Dr. Sumaiya Khatun
MBBS, MD (Microbiology)
Associate Professor
Dept. of Microbiology
East West Medical College and Hospital.

DEPARTMENT OF RADIOLOGY & IMAGING

ID. No. : 24030793 Receive: 29/03/2024 Print: 29/03/2024
Patient's Name : **MOHAMMAD IBRAHIM**
Age : 20 YRS Sex : M
Refd. by : Dr. Mir Md. Raihan MBBS,(DU),CCD(BIRDEM),PGT(Eye),DFM

X-RAY OF CHEST (DIGITAL)

Diaphragm : Both hemidiaphragm are normal in position.
C-P angles are clear.

Heart : Normal in T.D.

Lung : Lung fields are clear.

Bony thorax : Reveals no abnormality.

Comments : Normal chest skiagram.



Prof. Dr. Md. Mojibor Rahman
MBBS, DMRD (Radiology & Imaging)
Head of the Department (Radiology & Imaging)
Sylhet Women's Medical College Hospital

This report has been electronically signed.

Page of 1

ID: 24020579

28-03-2024 17:47:25

Male 20 Years

Diagnosis Information:

Sinus rhythm
Normal ECG

HR	90	bpm
P	88	ms
PR	120	ms
QRS	80	ms
QT/QTc	320/392	ms
P/QRS/T	31/51/24	°
RV5/SV1	2.132/0.908	mV

Report Confirmed by:



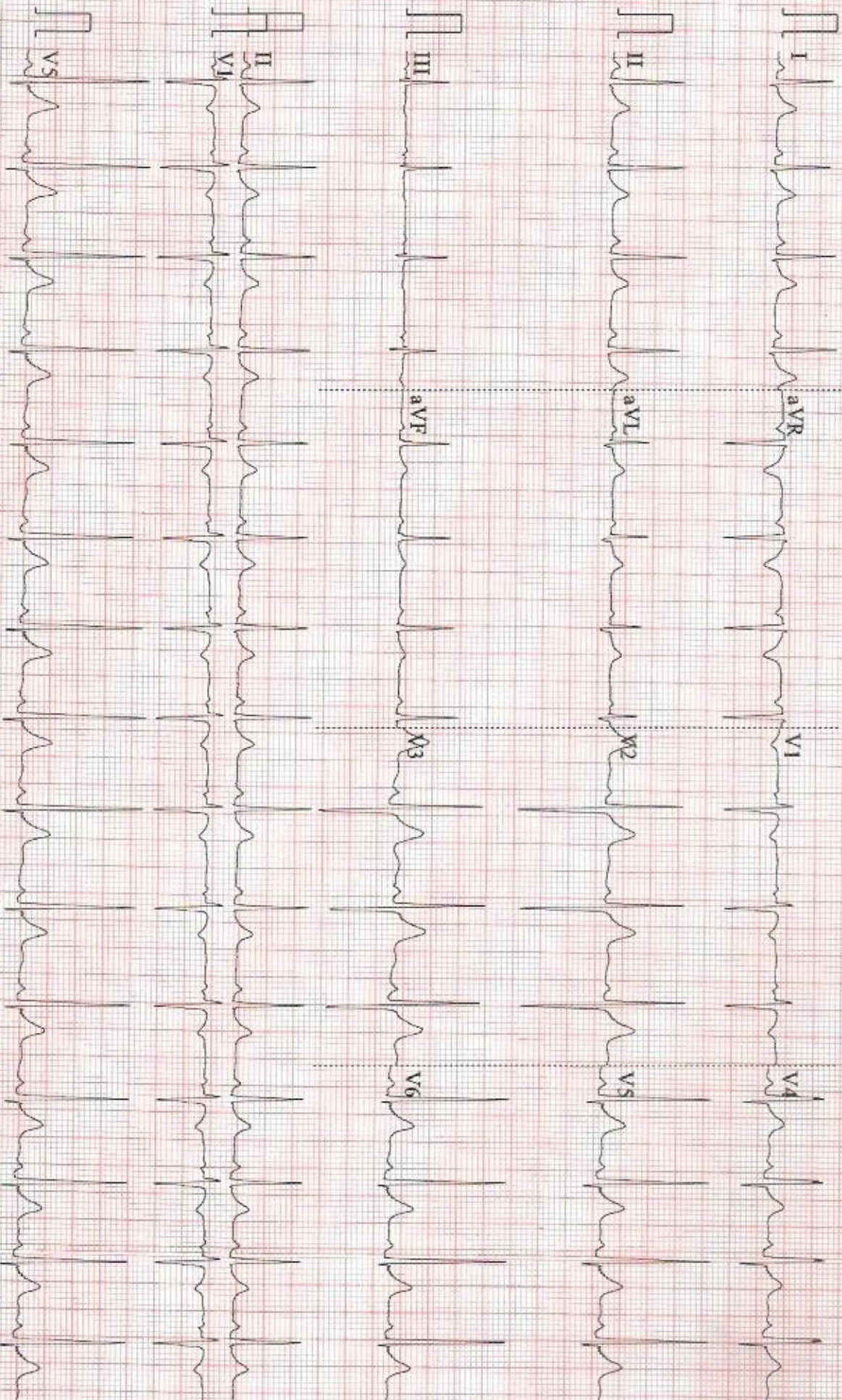

DEPARTMENT OF RADIOLOGY & IMAGING

ID. No. : 24030793 Receive: Print: 29/03/2024
Patient's Name : **MOHAMMAD IBRAHIM**
Age : 20 YRS Sex : M
Refd. by : Dr. Mir Md. Raihan MBBS,(DU),CCD(BIRDEM),PGT(Eye),DFM

ELECTROCARDIOGRAM (E.C.G) REPORT

Rate : 90 b/min

Rhythm : Regular

P-Wave : Normal

P-R Interval : Normal

QRS Complex : Normal

ST. Segment : Is electric

T. Wave : Normal

Impression : Findings are within normal limit.



Dr. Debashish Paul
MBBS, MD (Cardiology)
Associate Professor
Department of Cardiology
Sylhet Women's Medical College Hospital

This report has been electronically signed

Page 1 of 1