

DATE: 23.03.2024

ADD ROLL: 02614

TO WHOM IT MAY CONCERN

THIS IS TO CERTIFY THAT HE **MR. MD SHIHAB ZAMAN**, AGE-21 YRS, CAME FOR MEDICAL CHECK-UP FROM INTERNATIONAL MARITIME ACADEMY (IMA). ON PHYSICAL EXAMINATION AND SOME RELEVANT INVESTIGATIONS HE IS PHYSICALLY AND MENTALLY FIT TO CONTINUE HIS ACADEMIC LIFE.

THIS IS FOR YOUR KIND INFORMATION AND TAKE NECESSARY ACTION PLEASE.



Dr. Mir Md. Raihan

MBBS, (DU) DFM, CCD (Birdem), PGT (Ophth)

Reg- A55144 BGD-016 (MMC)

DG Shipping Bangladesh Approved

Malaysian Medical Council Approved

General Physician

Radical Hospitals Limited

ID NO : 24030327

Patient's Name : MD. SHIHAB ZAMAN

Date : 13/03/2024

Ref. By : Dr. Mir Md. Raihan MBBS,(DU),CCD(BIRDEM),PGT(Eye),DMF-ADD ROLL-02614 Sex : Male

Specimen : Blood

Age : 20Y 11M 12D

(Relevant estimations were carried out by KT-44 Haematology Analyzer with checked manually)

HAEMATOLOGY REPORT

Parameter	Results		Reference Values	Histogram
Haemoglobin(Hb)	15.3	g/dl	M:12-16, F:10-14.0 g/dl	

ESR(Westergren)	06	mm/1st hr	M:0-10, F:0-20 mm/1st hr	
TOTAL WBC COUNT	8,000	/cumm	4,000 - 11,000 /cumm	
<u>DIFFERENTIAL COUNT</u>				
Neutrophils	71	%	(40 - 75)%	

Lymphocytes	24	%	(20-45)%	
Monocytes	03	%	(2-10)%	
Eosinophils	02	%	(1-6)%	
Basophil	00	%	0-1 %	
TOTAL CIR. EOSINOPHIL COUNT	160	/cumm	40 - 450 /cumm	

TOTAL PLATELET COUNT(PC)	286,000	/cumm	1,50,000-4,50,000 /cumm	
MPV	11.6	fL	7.0 -11.0 fL	
PDW-CV	17	%	10 - 18 %	
PCT	0.33	%	0.10 - 0.28	
P-LCR	38.5	%	9.00 - 45.00%	
P-LCC	110	x10 ³ /uL	13 - 129 x10 ³ /uL	
RBC COUNT				
HCT/PCV	6.52	m/ul	M: 4.5-6.5, F: 3.8-5.8 m/ul	
MCV	51.1	%	M: 40-54%, F: 37-47%	
MCH	78.4	fL	76-94 fL	
MCHC	23.5	pg	27-32 pg	
RDW SD	30	g/dL	29-34 g/dL	
RDW CV	46	fL	30.0-57.0 fL	
	17.6	%	10-16%	

Checked By.....
Medical Technologist.
Radical Hospital Ltd.
Uttara,Dhaka.

Dr. Sumaiya Khatun
MBBS,MD (Gold Medilist) (BSMMU)
Associate Professor
Dept.Of Microbiology
East West Medical College & Hospital.



Bill No	DIA24030327	Received Date	13/03/2024
Patient's Name	MD SHIHAB ZAMAN		
Patient's Age	20Y 11M 12	Patient's Sex	Male
Ref. by	Dr. Mir Md. Raihan MBBS,(DU),CCD(BIRDEM),PGT(Eye),DFM	AD ROLL	02614
Sample	BLOOD		

BIOCHEMISTRY REPORT

Test Name	Result	Reference Range
Random Blood Sugar (RBS)	5.3 mmol/L	4.2 – 6.4 mmol/L
Serum Bilirubin (Total)	0.56 mg/dl	0.2 - 1.1 mg/dl
Serum Creatinine	0.8 mg/dl	0.3 - 1.3 mg/dl
Serum AST (SGOT)	24.0 U/L	Up to 37 U/L
HbA1C	5.2 %	4.0- 6.0 %

REMARKS (IF ANY)

IN VIEW OF THE LIVER FUNCTION TEST RESULT, HIS BLOOD IS FREE FROM TOXIC EFFECT OF CHEMICALS.

Checked By

Medical Technologist.
Radical Hospital Ltd.

Dr. Sumaiya Khatun
MBBS, MD (Microbiology)
Associate Professor
Dept. of Microbiology
East West Medical College and Hospital.

Bill No	DIA24030327	Received Date	13/03/2024
Patient's Name	MD SHIHAB ZAMAN		
Patient's Age	20Y 11M 12	Patient's Sex	Male
Ref. by	Dr. Mir Md. Raihan MBBS,(DU),CCD(BIRDEM),PGT(Eye),DFM	AD ROLL	02614
Sample	BLOOD		

SEROLOGICAL REPORT

<u>Test Name</u>	<u>Result</u>
HBs Ag (Method : (ICT)	Negative
HIV 1 & 2 (Method : (ICT)	Negative
VDRL	Non-reactive
TB (M.T.)	Negative

Checked By



Medical Technologist.
Radical Hospital Ltd.



Dr. Sumaiya Khatun
MBBS, MD (Microbiology)
Associate Professor
Dept. of Microbiology
East West Medical College and Hospital.



Bill No	DIA24030327	Received Date	13/03/2024
Patient's Name	MD SHIHAB ZAMAN		
Patient's Age	20Y 11M 12	Patient's Sex	Male
Ref by	Dr. Mir Md. Raihan MBBS,(DU),CCD(BIRDEM),PGT(Eye),DFM	AD ROLL	02614
Sample	URINE		

DRUG ABUSE TEST

METHOD: Immunochromato graphic Assay (Rapid one Step Test)

Test Name	Result
-----------	--------

Drug Level of Urine

Cocaine	Negative
Morphine	Negative
Marijuana	Negative
Barbiturates	Negative
Amphetamines	Negative
Phencyclidine	Negative
Alcohol	Negative
Benzodiazepines	Negative
Methadone	Negative
Propoxyphene	Negative

Checked By

Medical Technologist.
Radical Hospital Ltd.

Dr. Sumaiya Khatun
MBBS, MD (Microbiology)
Associate Professor
Dept. of Microbiology
East West Medical College and Hospital.

Bill No	DIA24030327	Received Date	13/03/2024
Patient's Name	MD SHIHAB ZAMAN		
Patient's Age	20Y 11M 12	Patient's Sex	Male
Ref. by	Dr. Mir Md. Raihan MBBS,(DU),CCD(BIRDEM),PGT(Eye),DFM	AD ROLL	02614
Sample	URINE		

URINE ROUTINE EXAMINATION

PHYSICAL EXAMINATION MICROSCOPIC EXAMINATION

Quantity	Sufficient	CELLS / HPF	
Color	Straw	RBC	Nil
Appearance	Clear	Pus Cells	0-2/HPF
Sediment	Nil	Epithelial	0-1/HPF

CHEMICAL EXAMINATION CASTS / LPF

Reaction	Acidic	RBC	Nil
Albumin	Nil	WBC	Nil
Sugar	Nil	Epithelial	Nil
Ex.Phosphate	Nil	Granular	Nil
		Hyaline	Nil

ON REQUEST CRYSTALS & OTHERS

Bile Salt	Not Done	Urates	Nil
Bile Pigment	Not Done	Uric Acid	Nil
Ketones	Not Done	Calcium oxalate	Nil
Urobilinogen	Not Done	Amor. Phos	Nil
B.J. Protein	Not Done	Hippurate crystal	Nil

Checked By

Medical Technologist.
Radical Hospital Ltd.



Dr. Sumaiya Khatun
 MBBS, MD (Microbiology)
 Associate Professor
 Dept. of Microbiology
 East West Medical College and Hospital.

DEPARTMENT OF RADIOLOGY & IMAGING

ID. No. : 24030327 Receive: 23/03/2024 Print: 23/03/2024
Patient's Name : MD SHIHAB ZAMAN
Age : 21 YRS Sex : M
Refd. by : Dr. Mir Md. Raihan MBBS,(DU),CCD(BIRDEM),PGT(Eye),DFM

X-RAY OF CHEST (DIGITAL)

Diaphragm : Both hemidiaphragm are normal in position.
C-P angles are clear.

Heart : Normal in T.D.

Lung : Lung fields are clear.

Bony thorax : Reveals no abnormality.

Comments : Normal chest skiagram.


Prof. Dr. Md. Mojibor Rahman
MBBS, DMRD (Radiology & Imaging)
Head of the Department (Radiology & Imaging)
Sylhet Women's Medical College Hospital

This report has been electronically signed.

Page of 1

ID: 24020576
Male 29 Years

13-03-2024 12:54:34
Dr. Shahiduzzaman

HR : 97 bpm
P : 88 ms
PR : 110 ms
QRS : 74 ms
QT/QTc : 324/412 ms
P/QRS/T : 73/49/34 °
RV5/SV1 : 1.55/1.062 mV

Diagnosis Information:
Sinus rhythm
Normal ECG

Report Confirmed by:



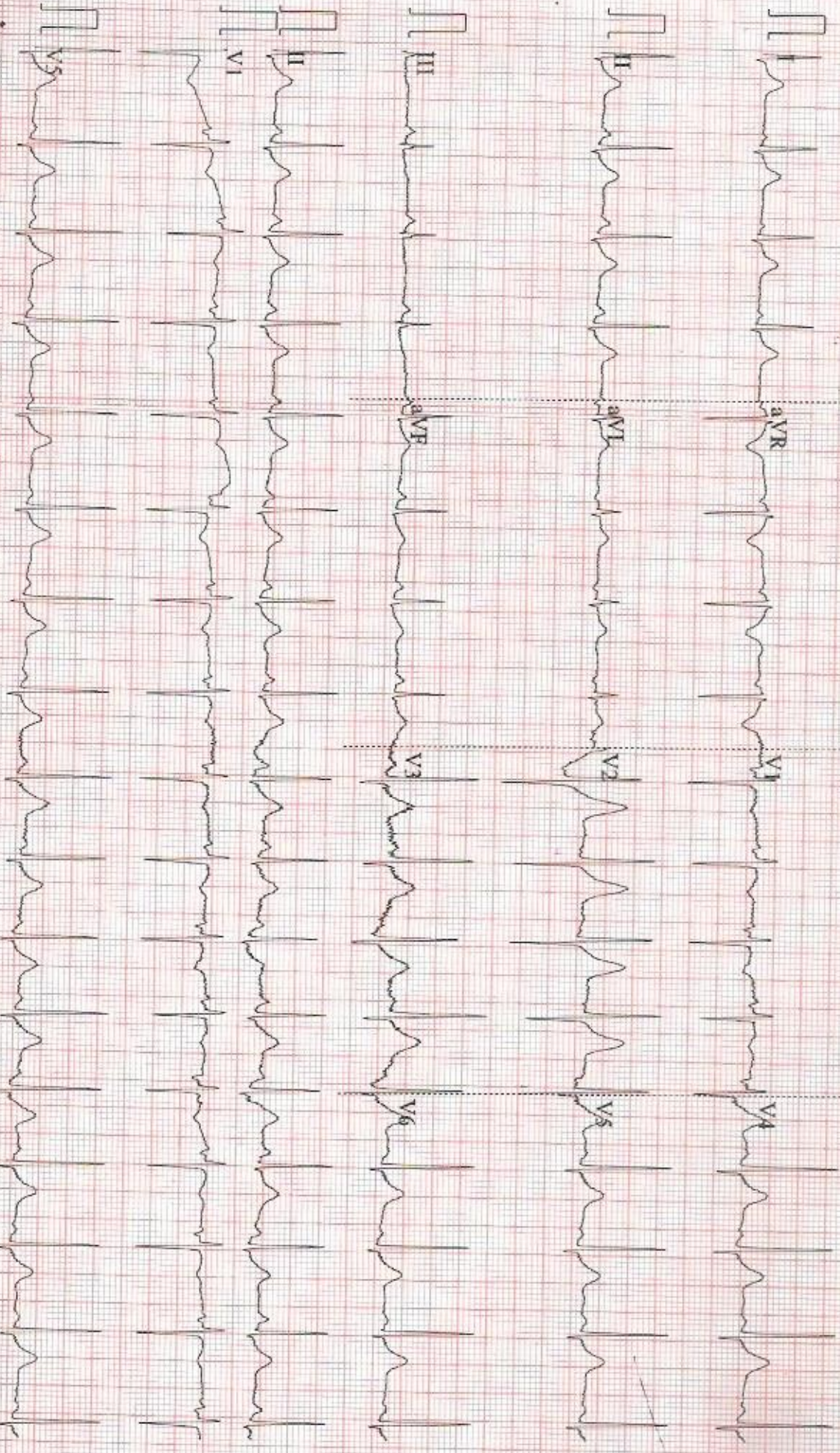

0.67-100Hz AC50 25mm/s 10mm/mV 4*2.5s+3r 97 SE-1200Express V2/21 Glasgow V28.6.0 Radical Hospital

DEPARTMENT OF RADIOLOGY & IMAGING

ID. No. : 24030327 Receive: Print: 23/03/2024
Patient's Name : MD SHIHAB ZAMAN
Age : 21 YRS Sex : M
Refd. by : Dr. Mir Md. Raihan MBBS,(DU),CCD(BIRDEM),PGT(Eye),DFM

ELECTROCARDIOGRAM (E.C.G) REPORT

Rate : 97 b/min

Rhythm : Regular

P-Wave : Normal

P-R Interval : Normal

QRS Complex : Normal

ST. Segment : Is electric

T. Wave : Normal

Impression : Findings are within normal limit.


Dr. Debashish Paul
MBBS, MD (Cardiology)
Associate Professor
Department of Cardiology
Sylhet Women's Medical College Hospital

This report has been electronically signed

Page 1 of 1