

DATE: 23.03.2024

ADD ROLL: 02827

TO WHOM IT MAY CONCERN

THIS IS TO CERTIFY THAT HE **MR. MD RAHAT JALIL POROSH**, AGE-18 YRS, CAME FOR MEDICAL CHECK-UP FROM INTERNATIONAL MARITIME ACADEMY (IMA). ON PHYSICAL EXAMINATION AND SOME RELEVANT INVESTIGATIONS HE IS PHYSICALLY AND MENTALLY FIT TO CONTINUE HIS ACADEMIC LIFE.

THIS IS FOR YOUR KIND INFORMATION AND TAKE NECESSARY ACTION PLEASE.



Dr. Mir Md. Raihan

MBBS, (DU) DFM, CCD (Birdem), PGT (Ophth)

Reg- A55144 BGD-016 (MMC)

DG Shipping Bangladesh Approved

Malaysian Medical Council Approved

General Physician

Radical Hospitals Limited

ID NO : 24030499

Date : 20/03/2024

Patient's Name : MD.RAHAT JALIL POROSH

Age : 17Y5M13D

Ref. By : DR.MIR MD.RAIHAN MBBS,(DU),CCD(BIRDEM),PGT(EYE),DFM-C/O/02827

Sex : Male

Specimen : Blood

(Relevant estimations were carried out by KT-44 Haematology Analyzer with checked manually)

HAEMATOLOGY REPORT

Parameter	Results	Reference Values	Histogram
Haemoglobin(Hb)	15.6 g/dl	M:12-16, F:10-14.0 g/dl	
ESR(Westergren)	06 mm/1st hr	M:0-10, F:0-20 mm/1st hr	
TOTAL WBC COUNT	5,800 /cumm	4,000 - 11,000 /cumm	
<u>DIFFERENTIAL COUNT</u>			
Neutrophils	61 %	(40 - 75)%	
Lymphocytes	31 %	(20-45)%	
Monocytes	05 %	(2-10)%	
Eosinophils	03 %	(1-6)%	
Basophil	00 %	0-1 %	
TOTAL CIR. EOSINOPHIL COUNT	174 /cumm	40 - 450 /cumm	
TOTAL PLATELET COUNT(PC)	216,000 /cumm	1,50,000-4,50,000 /cumm	
MPV	12.8 fL	7.0 -11.0 fL	
PDW-CV	17.1 %	10 - 18 %	
PCT	0.28 %	0.10 - 0.28	
P-LCR	43.8 %	9.00 - 45.00%	
P-LCC	95 x10 ³ /uL	13 - 129 x10 ³ /uL	
RBC COUNT	5.77 m/uL	M: 4.5-6.5, F: 3.8-5.8 m/uL	
HCT/PCV	50.9 %	M: 40-54%, F: 37-47%	
MCV	88.2 fL	76-94 fL	
MCH	27 pg	27-32 pg	
MCHC	30.6 g/dL	29-34 g/dL	
RDW SD	48 fL	30.0-57.0 fL	
RDW CV	16.6 %	10-16%	

Checked By.....
Medical Technologist.
Radical Hospital Ltd.
Uttara,Dhaka.

Dr. S.M.Shariar Rizvi
MBBS,MD(BSMMU)
Consultant
Dept.Of Microbiology
Radical Hospital Ltd.

Bill No	DIA24030499	Received Date	20/03/2024
Patient's Name	MD RAHAT JALIL POROSH		
Patient's Age	17Y 5M 13D	Patient's Sex	Male
Ref. by	Dr. Mir Md. Raihan MBBS,(DU),CCD(BIRDEM),PGT(Eye),DFM	CDC NO	02827
Sample	BLOOD		

BIOCHEMISTRY REPORT

Test Name	Result	Reference Range
Random Blood Sugar (RBS)	5.5 mmol/l	4.2 – 6.4 mmol/l
Serum Bilirubin (Total)	0.45 mg/dl	0.2 - 1.1 mg/dl
Serum Creatinine	0.80 mg/dl	0.3 - 1.3 mg/dl
Serum ALT (SGPT)	27.0 U/L	Up to 40 U/L
HbA1C	5.0 %	4.2 - 6.7 %

REMARKS (IF ANY)

IN VIEW OF THE LIVER FUNCTION TEST RESULT, HIS BLOOD IS FREE FROM TOXIC EFFECT OF CHEMICALS.

Checked By

Medical Technologist.
Radical Hospital Ltd.

Dr. Sumaiya Khatun

MBBS, MD (Microbiology)

Associate Professor

Dept. of Microbiology

East West Medical College and Hospital.

Bill No	DIA24030499	Received Date	20/03/2024
Patient's Name	MD RAHAT JALIL POROSH		
Patient's Age	17Y 5M 13D	Patient's Sex	Male
Ref. by	Dr. Mir Md. Raihan MBBS,(DU),CCD(BIRDEM),PGT(Eye),DFM	CDC NO	02827
Sample	BLOOD		

SEROLOGICAL REPORT

Test Name	Result
HBs Ag (Method : (ICT)	Negative
HIV 1 & 2 (Method : (ICT)	Negative
VDRL	Non-reactive
TB (ICT)	Negative

Checked By

Medical Technologist.
Radical Hospital Ltd.

Dr. Sumaiya Khatun

MBBS, MD (Microbiology)

Associate Professor

Dept. of Microbiology

East West Medical College and Hospital.

Bill No	DIA24030499	Received Date	20/03/2024
Patient's Name	MD RAHAT JALIL POROSH		
Patient's Age	17Y 5M 13D	Patient's Sex	Male
Ref. by	Dr. Mir Md. Raihan MBBS,(DU),CCD(BIRDEM),PGT(Eye),DFM	CDC NO	02827
Sample	URINE		

URINE ROUTINE EXAMINATION

PHYSICAL EXAMINATIONMICROSCOPIC EXAMINATION

Quantity	Sufficient	CELLS / HPF	
Color	Straw	RBC	Nil
Appearance	Clear	Pus Cells	1-2/HPF
Sediment	Nil	Epithelial	0-1/HPF

CHEMICAL EXAMINATION CASTS / LPF

Reaction	Acidic	RBC	Nil
Albumin	Nil	WBC	Nil
Sugar	Nil	Epithelial	Nil
Ex.Phosphate	Nil	Granular	Nil
		Hyaline	Nil

ON REQUESTCRYSTALS & OTHERS

Bile Salt	Not Done	Urates	Nil
Bile Pigment	Not Done	Uric Acid	Nil
Ketones	Not Done	Calcium oxalate	Nil
Urobilinogen	Not Done	Amor. Phos	Nil
B.J. Protein	Not Done	Hippurate crystal	Nil

Checked By

Medical Technologist.
Radical Hospital Ltd.

Dr. Sumaiya Khatun

MBBS, MD (Microbiology)

Associate Professor

Dept. of Microbiology

East West Medical College and Hospital.

Bill No	DIA24030499	Received Date	20/03/2024
Patient's Name	MD RAHAT JALIL POROSH		
Patient's Age	17Y 5M 13D	Patient's Sex	Male
Ref. by	Dr. Mir Md. Raihan MBBS,(DU),CCD(BIRDEM),PGT(Eye),DFM	CDC NO	02827
Sample	URINE		

DRUG ABUSE TEST

METHOD: Immunochromato graphic Assay (Rapid one Step Test)

Test Name	Result
-----------	--------

Drug Level of Urine

Cocaine	Negative
Morphine	Negative
Marijuana	Negative
Barbiturates	Negative
Amphetamines	Negative
Phencyclidine	Negative
Alcohol	Negative
Benzodiazepines	Negative
Methadone	Negative
Propoxyphene	Negative

Checked By

Medical Technologist.
Radical Hospital Ltd.

Dr. Sumaiya Khatun
MBBS, MD (Microbiology)
Associate Professor
Dept. of Microbiology
East West Medical College and Hospital.

DEPARTMENT OF RADIOLOGY & IMAGING

ID. No. : 24030499 Receive: Print: 23/03/2024
Patient's Name : MD RAHAT JALIL POROSH
Age : 18 YRS Sex : M
Refd. by : Dr. Mir Md. Raihan MBBS,(DU),CCD(BIRDEM),PGT(Eye),DFM

ELECTROCARDIOGRAM (E.C.G) REPORT

Rate : 62 b/min

Rhythm : Regular

P-Wave : Normal

P-R Interval : Normal

QRS Complex : Normal

ST. Segment : Is electric

T. Wave : Normal

Impression : Findings are within normal limit.



Dr. Debashish Paul
MBBS, MD (Cardiology)
Associate Professor
Department of Cardiology
Sylhet Women's Medical College Hospital

This report has been electronically signed

Page 1 of 1

ID: 24020576

20-03-2024 13:42:57

Mr. *Kamrul Hossain*
Male
28 Years

HR	: 62	bpm
P	: 84	ms
PR	: 122	ms
QRS	: 80	ms
QT/QTc	: 360/366	ms
P/QRS/T	: 167/114/121	°
RV5/SV1	: 1.27/0.702	mV

Diagnosis Information:
Sinus rhythm— Possible arm lead reversal - hence only aVF, V1-V6
analyzed —

Normal ECG based on available leads

Report Confirmed by:



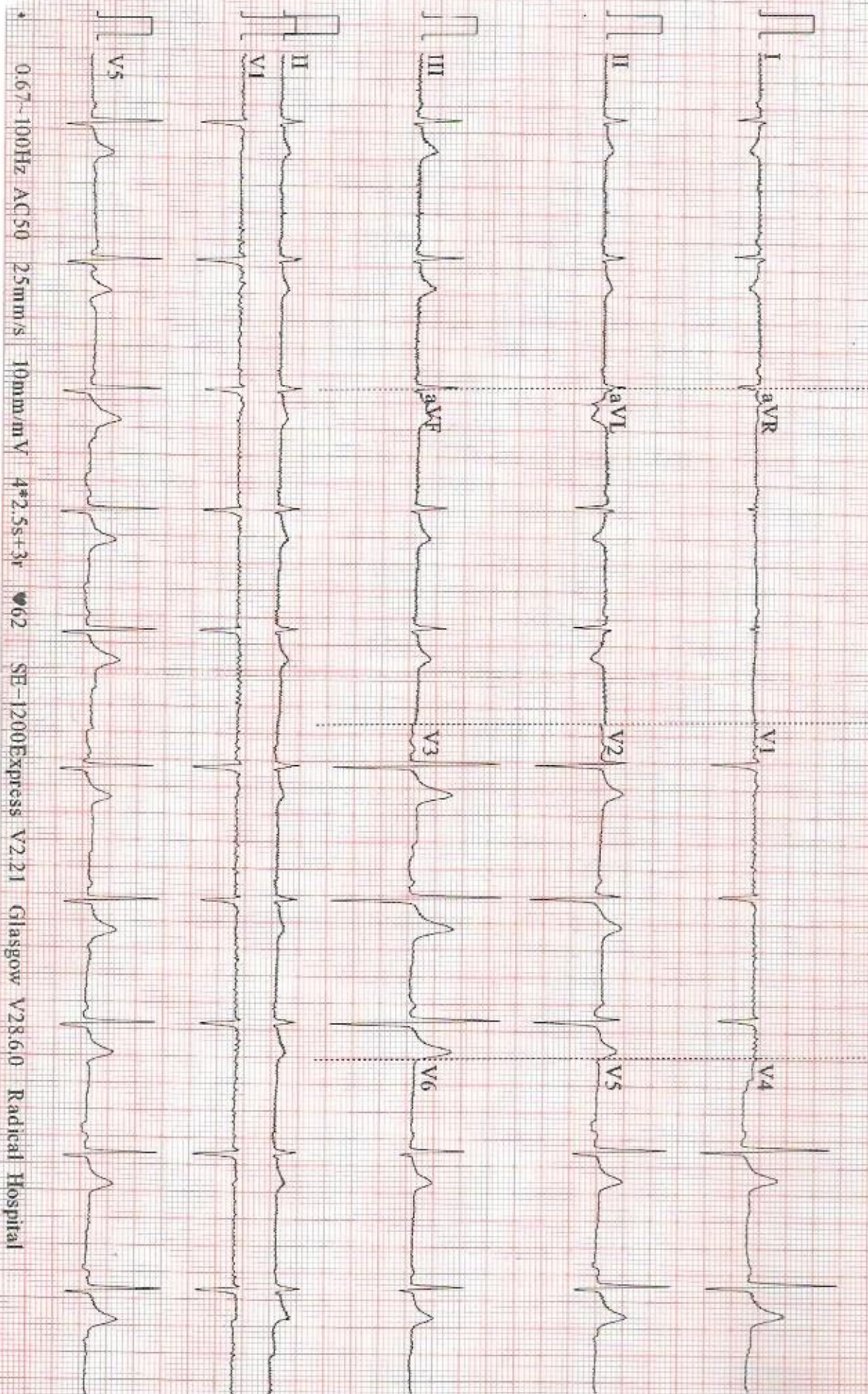

DEPARTMENT OF RADIOLOGY & IMAGING

ID. No. : 24030499 Receive: 23/03/2024 Print: 23/03/2024
Patient's Name : MD RAHAT JALIL POROSH
Age : 18 YRS Sex : M
Refd. by : Dr. Mir Md. Raihan MBBS,(DU),CCD(BIRDEM),PGT(Eye),DFM

X-RAY OF CHEST (DIGITAL)

Diaphragm : Both hemidiaphragm are normal in position.
C-P angles are clear.

Heart : Normal in T.D.

Lung : Lung fields are clear.

Bony thorax : Reveals no abnormality.

Comments : Normal chest skiagram.


Prof. Dr. Md. Mojibor Rahman
MBBS, DMRD (Radiology & Imaging)
Head of the Department (Radiology & Imaging)
Sylhet Women's Medical College Hospital