

DATE: 23.03.2024

ADD ROLL: 02854

TO WHOM IT MAY CONCERN

THIS IS TO CERTIFY THAT HE **MR. MD ASHFAQ UDDIN AYON**, AGE-20 YRS, CAME FOR MEDICAL CHECK-UP FROM INTERNATIONAL MARITIME ACADEMY (IMA). ON PHYSICAL EXAMINATION AND SOME RELEVANT INVESTIGATIONS HE IS PHYSICALLY AND MENTALLY FIT TO CONTINUE HIS ACADEMIC LIFE.

THIS IS FOR YOUR KIND INFORMATION AND TAKE NECESSARY ACTION PLEASE.



Dr. Mir Md. Raihan

MBBS, (DU) DFM, CCD (Birdem), PGT (Ophth)

Reg- A55144 BGD-016 (MMC)

DG Shipping Bangladesh Approved

Malaysian Medical Council Approved

General Physician

Radical Hospitals Limited



ID NO : 24030298

Date : 11/03/2024

Patient's Name : MD.ASHFAQ UDDIN AYON

Age : 20 YRS

Ref. By : Dr. Mir Md. Raihan MBBS,(DU),CCD(BIRDEM),PGT(Eye),DMF-02854

Sex : Male

Specimen : Blood

(Relevant estimations were carried out by KT-44 Haematology Analyzer with checked manually)

HAEMATOLOGY REPORT

Parameter	Results	Reference Values	Histogram
Haemoglobin(Hb)	14.2	g/dl	M:12-16, F:10-14.0 g/dl
ESR(Westergren)	10	mm/1st hr	M:0-10, F:0-20 mm/1st hr
TOTAL WBC COUNT	12,300	/cumm	4,000 - 11,000 /cumm
DIFFERENTIAL COUNT			
Neutrophils	25	%	(40 - 75)%
Lymphocytes	63	%	(20-45)%
Monocytes	07	%	(2-10)%
Eosinophils	05	%	(1-6)%
Basophil	00	%	0-1 %
TOTAL CIR. EOSINOPHIL COUNT	615	/cumm	40 - 450 /cumm
TOTAL PLATELET COUNT(PC)	232,000	/cumm	1,50,000-4,50,000 /cumm
MPV	10.6	fL	7.0 -11.0 fL
PDW-CV	16.7	%	10 - 18 %
PCT	0.24	%	0.10 - 0.28
P-LCR	30.9	%	9.00 - 45.00%
P-LCC	72	$\times 10^3/\mu\text{L}$	13 - 129 $\times 10^3/\mu\text{L}$
RBC COUNT	5.28	m/μL	M: 4.5-6.5, F: 3.8-5.8 m/ μL
HCT/PCV	48.3	%	M: 40-54%, F: 37-47%
MCV	91.5	fL	76-94 fL
MCH	26.8	pg	27-32 pg
MCHC	29.3	g/dL	29-34 g/dL
RDW SD	58	fL	30.0-57.0 fL
RDW CV	19.2	%	10-16%



Checked By.....
Medical Technologist,
Radical Hospital Ltd.
Uttara, Dhaka.

Dr. Sumaiya Khatun
MBBS,MD (Gold Medilist) (BSMMU)
Associate Professor
Dept.Of Microbiology
East West Medical College & Hospital.



Bill No	DIA24030298	Received Date	11/03/2024
Patient's Name	MD ASHFAQ UDDIN AYON		
Patient's Age	20Y 00M 0D	Patient's Sex	Male
Ref. by	Dr. Mir Md. Raihan MBBS,(DU),CCD(BIRDEM),PGT(Eye),DFM -02854		
Sample	BLOOD		

BIOCHEMISTRY REPORT

Test Name	Result	Reference Range
Serum Creatinine	0.81 mg/dl	0.3 - 1.3 mg/dl
Serum Bilirubin (Total)	0.56 mg/dl	0.2 - 1.1 mg/dl
Serum AST (SGOT)	19 U/L	Up to 37 U/L
HbA1C	4.7 %	4.2 - 6.7 %

REMARKS (IF ANY)

IN VIEW OF THE LIVER FUNCTION TEST RESULT, HIS BLOOD IS FREE FROM TOXIC EFFECT OF CHEMICALS.

Checked By

Medical Technologist
Radical Hospitals Ltd.

Dr. Sumaiya Khatun
MBBS, MD (Microbiology)
Associate Professor
Dept. of Microbiology
East West Medical College and Hospital

Bill No	DIA24030298	Received Date	11/03/2024
Patient's Name	MD ASHFAQ UDDIN AYON		
Patient's Age	20Y 00M 0D	Patient's Sex	Male
Ref. by	Dr. Mir Md. Raihan MBBS,(DU),CCD(BIRDEM),PGT(Eye),DFM -02854		
Sample	BLOOD		

SEROLOGICAL REPORT

<u>Test Name</u>	<u>Result</u>
HBs Ag (Method : (ICT)	Negative
HIV 1 & 2 (Method : (ICT)	Negative
VDRL (Method : (ICT)	Non-reactive
TB (Method : (ICT)	Negative

RADICAL

Checked By

Medical Technologist,
Radical Hospital Ltd.

Dr. Sumaiya Khatun

MBBS, MD (Microbiology)

Associate Professor

Dept. of Microbiology

East West Medical College and Hospital.



Bill No	DIA24030298	Received Date	11/03/2024
Patient's Name	MD ASHFAQ UDDIN AYON		
Patient's Age	20Y 00M 0D	Patient's Sex	Male
Ref. by	Dr. Mir Md. Raihan MBBS,(DU),CCD(BIRDEM),PGT(Eye),DFM -02854		
Sample	URINE		

DRUG ABUSE TEST

METHOD: Immunochromatographic Assay (Rapid one Step Test)

Test Name	Result
-----------	--------

Drug Level of Urine

Cocaine	Negative
Morphine	Negative
Marijuana	Negative
Barbiturates	Negative
Amphetamines	Negative
Phencyclidine	Negative
Alcohol	Negative
Benzodiazepines	Negative
Methadone	Negative
Propoxyphene	Negative

Checked By

Medical Technologist
Radical Hospitals Ltd.

Dr. Sumaiya Khatun
MBBS, MD (Microbiology)
Associate Professor
Dept. of Microbiology

East West Medical College and Hospital

Bill No	DIA24030298	Received Date	11/03/2024
Patient's Name	MD ASHFAQ UDDIN AYON		
Patient's Age	20Y 00M 0D	Patient's Sex	Male
Ref. by	Dr. Mir Md. Raihan MBBS,(DU),CCD(BIRDEM),PGT(Eye),DFM -02854		
Sample	URINE		

URINE ROUTINE EXAMINATION

PHYSICAL EXAMINATIONMICROSCOPIC EXAMINATION

Quantity	Sufficient	CELLS / HPF	
Color	Straw	R B C	Nil
Appearance	Clear	Pus Cells	0-1/HPF
Sediment	Nil	Epithelial	0-2HPF

CHEMICAL EXAMINATIONCASTS / LPF

Reaction	Acidic	R B C	Nil
Albumin	NIL	W B C	Nil
Sugar	NIL	Epithelial	Nil
Ex.Phosphate	Nil	Granular	Nil
		Hyaline	Nil

ON REQUESTCRYSTALS & OTHERS

Bile Salt	Not Done	Urates	Nil
Bile Pigment	Not Done	Uric Acid	Nil
Ketones	Not Done	Calcium oxalate	Nil
Urobilinogen	Not Done	Amor. Phos	Nil
B.J. Protein	Not Done	Hippurate crystal	NIL

Checked By


Medical Technologist
Radical Hospitals Ltd.


Dr. Sumaiya Khatun
MBBS, MD (Microbiology)
Associate Professor
Dept. of Microbiology

East West Medical College and Hospital

DEPARTMENT OF RADIOLOGY & IMAGING

ID. No. : 24030298 Receive: 11/03/2024 Print: 11/03/2024
Patient's Name : MD ASHFAQ UDDIN AYON
Age : 20 YRS Sex : M
Refd. by : Dr. Mir Md. Raihan MBBS.(DU), CCD(BIRDEM), PGT(Eye), DFM

X-RAY OF CHEST (DIGITAL)

Diaphragm : Both hemidiaphragm are normal in position.
C-P angles are clear.

Heart : Normal in T.D.

Lung : Lung fields are clear.

Bony thorax : Reveals no abnormality.

Comments : Normal chest skiagram.



Prof. Dr. Md. Mojibor Rahman
MBBS. DMRD (Radiology & Imaging)
Head of the Department (Radiology & Imaging)
Sylhet Women's Medical College Hospital

ID: 24020576

Male 20 Years

A. Ashfaquddin Ayon

11-03-2024 12:10:53

HR : 105 bpm

P : 94 ms

PR : 130 ms

QRS : 88 ms

QT/QTc : 312/413 ms

P/QRS/T : 60/88/12 °

RV5/SV1 : 1.315/1.162 mV

Diagnosis Information:

Sinus tachycardia

Normal ECG except for rate

Report Confirmed by:



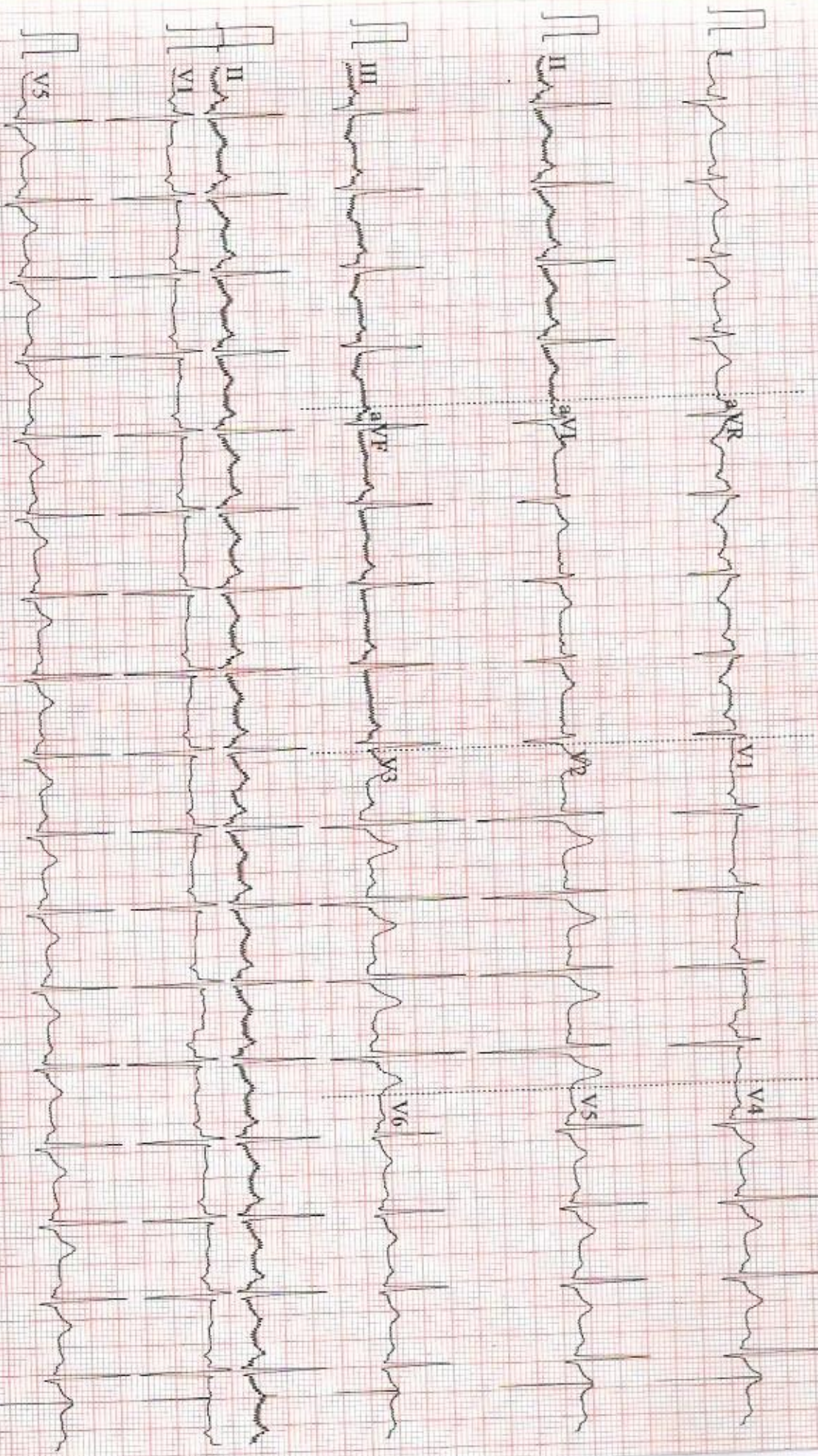

0.67-100Hz AC/50 25mm/s 10mm/mV 4*2.5s+3r 105

SE-1200Express V2.21 Glasgow V28.60 Radical Hospital

DEPARTMENT OF RADIOLOGY & IMAGING

Id No. : 24030298 Print : 11/03/24 10:01 PM
Name : Md Ashfaq Uddin Ayon
Age : 20Y 0M 0D Sex: Male
Refd. by : Dr. Mir Md. Raihan MBBS,(DU),CCD(BIRDEM),PGT(Eye),DFM

EELECTROCARDIOGRAM (E.C.G) REPORT

Rate : 105 b/min
Rhythm : Regular
P-Wave : Normal
P-R Interval : Normal
QRS Complex : Normal
ST. Segment : Isoelectric
T. Wave : Normal

Impression : Sinustachycardia


Dr. Md. Akhtaruzzaman
MBBS. MD (Cardiology)
Assistant Professor, Cardiology
Mugda Medical College Hospital, Dhaka